# **Original Article**

Clin Shoulder Elbow 2024;27(2):169-175 https://doi.org/10.5397/cise.2023.00836



elSSN 2288-8721

# Rate of incidental findings on routine preoperative computed tomography for shoulder arthroplasty

Daniel G. Meeker, Maria F. Bozoghlian, Taylor Den Hartog, Jill Corlette, James V. Nepola, Brendan M. Patterson

Department of Orthopedics and Rehabilitation, University of Iowa, Iowa City, IA, USA

**Background:** Incidental findings are commonly noted in advanced imaging studies. Few data exist regarding the rate of incidental findings on computed tomography (CT) for preoperative shoulder arthroplasty planning. This study aims to identify the incidence of these findings and the rate at which they warrant further work-up to help guide orthopedic surgeons in counseling patients.

**Methods:** A retrospective review was performed to identify patients with available preoperative shoulder CT who subsequently underwent shoulder arthroplasty procedures at a single institution between 2015 and 2021. Data including age, sex, and smoking status were obtained. Radiology reports for CTs were reviewed for incidental findings and categorized based on location, tissue type, and/or body system. The rate of incidental findings and the rate at which further follow-up was recommended by the radiologist were determined.

**Results:** A total of 617 patients was identified. There were 173 incidental findings noted in 146 of these patients (23.7%). Findings ranged from pulmonary (59%), skin/soft tissue (16%), thyroid (13%), vascular (9%), spinal (2%), and abdominal (1%) areas. Of the pulmonary findings, 50% were pulmonary nodules and 47% were granulomatous disease. Overall, the final radiology report recommended further follow-up for 50% of the patients with incidental findings.

**Conclusions:** Incidental findings are relatively common in preoperative CTs obtained for shoulder arthroplasty, occurring in nearly one-quarter of patients. Most of these findings are pulmonary in nature. Overall, half of the patients with incidental findings were recommended for further follow-up. These results establish population data to guide orthopedic surgeons in patient counseling. **Level of evidence:** III.

Keywords: Shoulder; Arthroplasty; Incidental findings; Pulmonary nodule; Radiology

## **INTRODUCTION**

Incidental imaging findings, commonly referred to as incidentalomas, are increasingly identified in advanced imaging studies. The increasing identification of such findings is likely due to a growth in the demand for advanced imaging studies as well as improvements in imaging [1]. This is particularly relevant to procedures in orthopedics for which advanced imaging is routinely obtained preoperatively. Specifically, it has become common practice to obtain computed tomography (CT) scans for preoperative planning/templating in the setting of anatomic total shoulder arthroplasty (TSA), reverse total shoulder arthroplasty (RSA), and even hemiarthroplasty (HA) [2-4]. Incidental findings commonly are reported by the reading radiologist in the final report. Improvements in resolution quality, coupled with the growing number of shoulder arthroplasty procedures performed

Received: September 23, 2023 Revised: November 18, 2023 Accepted: December 17, 2023

Correspondence to: Brendan M. Patterson

Department of Orthopedics and Rehabilitation, University of Iowa, 200 Hawkins Drive, Iowa City, IA 52242, USA

Tel: +1-31-9678-8451, E-mail: brendan-patterson@uiowa.edu, ORCID: https://orcid.org/0000-0001-6373-2258

© 2024 Korean Shoulder and Elbow Society.

This is an Open Access article distributed under the terms of the Creative Commons Attribution Non-Commercial License (http://creativecommons.org/licenses/by-nc/4.0/) which permits unrestricted non-commercial use, distribution, and reproduction in any medium, provided the original work is properly cited.

every year in the United States [5-7], will likely contribute to an increased number of incidental findings. This poses a very specific challenge to surgeons, as they attempt to counsel patients on findings that may be unrelated to the underlying indication for a given imaging study.

There are many factors that may contribute to the challenge of incidental imaging findings to shoulder surgeons. First, there is limited study regarding the rate of incidental findings on preoperative shoulder CT scans performed prior to shoulder arthroplasty. Some of the available published research on this topic focuses on pulmonary images or aims to investigate incidental findings of different CT techniques [8,9]. The limited nature of the literature on this topic limit conversations with patients regarding the significance and prevalence of incidental findings, particularly those outside of the pulmonary system. Additionally, although shoulder CTs are windowed to include the entire glenohumeral joint, incidental findings may be noted within lung fields, the neck, the axilla, chest wall, and/or the brachium. Unfortunately, there can be wide variability with respect to the amount of adjacent fields included in shoulder CT scans. Thus, for example, the likelihood of an incidental lung nodule being identified on a given shoulder CT is highly dependent on how much of the lung field is included in the study. Furthermore, wide variability in the experience, training, and diligence of the reading radiologist may impact the rate at which incidental findings are noted, particularly when they are unrelated to the primary indication for that imaging study [10].

Another factor complicating the reporting of incidental findings to patients is that some orthopedic surgeons may not read the radiology report for imaging studies that they order. One study found that 20% of surveyed orthopedic surgeons indicated that they never read the radiology report for an x-ray study and 4% of surveyed orthopedic surgeons indicated that they never read the radiology report for CT scans [11]. The same study reported that only 19% of surveyed orthopedic surgeons always read the complete radiology report for x-ray studies and only 36% did so for CT scans [11]. Thus, even when incidental findings are noted by radiologists, these may go unreported to patients if surgeons are never aware of their existence. There are, of course, radiologists who communicate significant imaging findings with surgeons directly. However, there is significant variability in this process, which is dependent on the institution, radiologist, surgeon, and situation, among other factors.

Taken together, the issues highlighted above demonstrate the specific challenge of orthopedic surgeons when an incidental finding is noted on preoperative shoulder CT. Therefore, this study aims to identify and explore the incidence of incidental findings in CT scans performed for shoulder arthroplasty procedures and to assess the rate at which they warrant further follow-up.

## **METHODS**

A retrospective study was conducted, for which Institutional Review Board of University of Iowa approval was obtained (No. 202103242). Informed consent was waived. Using an electronic medical record system, patients who had undergone anatomic TSA, RSA, or shoulder HA at a single institution between 2015 and 2021 were identified. Patients were identified utilizing current procedural terminology (CPT) codes for TSA or HA. Once these patients were identified, their medical records were reviewed, the procedure was confirmed, and all patients who had undergone a preoperative CT study of the operative shoulder were selected. For the purposes of this study, a preoperative CT was defined as one of the operative shoulder that had been performed within six months prior to the arthroplasty procedure. Patients who underwent a CT scan more than 6 months prior to surgery were excluded. Surgical indication or preoperative diagnosis were not utilized for inclusion or exclusion criteria in this study. Therefore, all patients that underwent TSA, RSA, or HA for fracture, primary glenohumeral osteoarthritis, or rotator cuff arthropathy, among other diagnoses, and who underwent a preoperative CT were included in this study. This generated a total cohort of 617 patients (Fig. 1).



**Fig. 1.** Cohort selection. CPT: current procedural terminology, CT: computed tomography.

The following demographic factors were collected for each patient based on review of each patient's electronic medical record: age, sex, and smoking status at the time of surgery. The final radiology report for each preoperative shoulder CT was individually reviewed by the authors of this study. These radiology reports were categorized by presence or absence of incidental findings, generating two cohorts, one with incidental findings in their preoperative CT scans and another without incidental findings. For the purposes of this study, an incidental finding was defined as any finding noted in the final radiology report that was unrelated to the indication listed for the imaging study. Incidental findings were then sub-categorized based on tissue type, location, and/or organ system. These categories include pulmonary, skin/soft tissue, thyroid, vascular, spine, and abdominal areas. Given their predominance, pulmonary findings were further sub-classified based on finding type. Final radiology reports were reviewed for interpretation of the noted incidental findings as well as recommendations for further follow-up or work-up for that particular incidental finding. All CT images were acquired using a 0.6-mm collimator, which allows a spatial resolution less than 1 mm with matrix dimensions of 512×512 pixels. Shoulder images were reconstructed at  $0.5 \times 0.5$  on this particular scanner utilizing dual energy. The scans were windowed by anatomical landmarks.

Statistical analysis of all collected data was performed using MATLAB (The MathWorks Inc.). Statistical significance was determined using a two-tailed Student t-test between two groups of continuous data (mean age) and a chi-square test to compare categorical values between two groups (sex and smoking status). Statistical significance was defined as P < 0.05.

## RESULTS

Patients were divided into cohorts of those with and those without incidental findings on preoperative CT scans. There were no statistical differences in age and sex between these two cohorts (P=0.152, P=0.111, respectively) (Table 1). These cohorts did dif-

fer significantly with respect to reported smoking status as patients with incidental findings on CT were more likely to be current smokers and less likely to be never smokers than patients without incidental findings on CT. In the cohort with incidental findings, 22.6% of patients were current smokers, compared to 14.0% in the cohort without incidental findings (P=0.021) (Table 1).

Of our total patient cohort of 617, there were 173 incidental findings noted in 146 patients (23.7%). These findings were noted in pulmonary (59.0%, 102/173), skin/soft tissue (15.6%, 27/173), thyroid (12.7%, 22/173), and vascular (9.2%, 16/173) areas. Less common were incidental findings involving the spine (2.3%) and abdomen (1.2%) (Fig. 2). The most commonly noted pulmonary findings were pulmonary nodules and granulomatous disease, representing 50.0% (51/102) and 47.1% (48/102) of pulmonary findings, respectively (Fig. 3). Further follow-up or work-up was recommended in the final radiology report for 73 of the 146 patients (50.0%) with incidental findings on preoperative shoulder CT. When the need for further follow-up was analyzed by type of incidental finding, radiologists suggested further follow-up for 47% (48/102) of pulmonary findings. Suggested

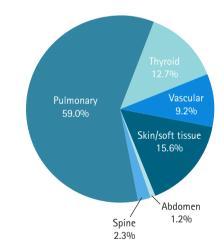

Fig. 2. Proportion of incidental findings by location.

<b>T 11 1 D</b> 1 · 1	1	1, ,1, , 1,
Table 1. Demographic and sr	moking status comparison	between the two cohorts

Variable	Patient with incidental findings on CT	Patient with incidental findings on CT	P-value
Age (yr), mean ± SD	$66.3 \pm 10.3$	$64.9 \pm 10.1$	0.152
Sex (male:female) (%)	56.2:43.8	48.6:51.4	0.111
Smoking status (%)			0.021
Never	35.6	45.6	
Formal	41.8	40.3	
Current	22.6	14.0	

CT: computed tomography, SD: standard deviation.

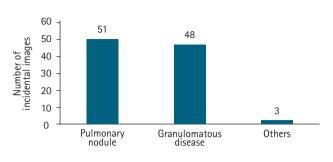

Fig. 3. Types of pulmonary findings.

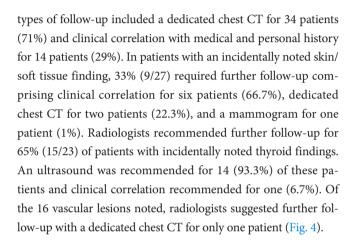

## DISCUSSION

Incidental findings are commonly noted on advanced imaging studies. The data reported above demonstrate the commonality of these findings in preoperative shoulder CT scans obtained for shoulder arthroplasty. Based on our data, almost one-quarter of patients who undergo shoulder arthroplasty have incidental finding on preoperative shoulder CT. Even more surprising was the 50% rate at which radiologists recommended further follow-up or work up for patients with incidental findings. Therefore, one in eight patients undergoing shoulder arthroplasty have incidental findings on imaging warranting further work-up or evaluation. This represents a potentially large portion of a shoulder surgeon's practice as well as a significant time commitment to appropriately and adequately counsel patients.

A large portion of the incidental findings identified in this study was pulmonary nodules. This is not surprising given the rate at which pulmonary nodules are incidentally noted on other imaging studies and the predicted prevalence with which they occur in the general population [12,13]. In fact, pulmonary nodules are common enough that guidelines exist for categorization based on need for further work-up, management, and risk of lung cancer [14,15]. There also exists literature in orthopedics

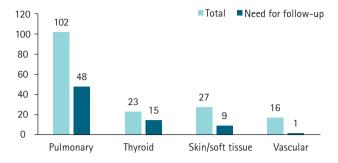

Fig. 4. Need for follow-up by incidental image type.

pertaining to the identification of certain lung tumors, predominately with radiographs of the spine [16-18]. This literature may prove invaluable to the orthopedic surgeon and the radiologist with whom they collaborate as they counsel patients on incidentally identified pulmonary nodules.

One significant difference between cohorts identified in this study is that patients with incidental findings on CT were significantly more likely to be current smokers and significantly less likely to be never smokers than patients without incidental findings on CT. This finding is not particularly surprising given established associations between tobacco use and pulmonary pathology [19-21]. However, this is the only demographic factor of those evaluated that demonstrated significant difference between cohorts.

The rate of shoulder arthroplasty has increased significantly in recent decades and is projected to increase further [7,22-24]. This increase in shoulder arthroplasty has also contributed to multiple innovations, such as preoperative planning software and patient-specific implants and instrumentation [25,26]. In their current form, preoperative planning software platforms utilize three-dimensional reconstructions of two-dimensional shoulder CT scans [27]. Preoperative planning software can be utilized to calculate glenoid retroversion and humeral head subluxation with varying degrees of accuracy [2,28-30]. Preoperative planning software can aid in surgical preparation and implant selection for anatomic and reverse shoulder arthroplasty [31,32]. Advancements in preoperative planning software platforms have also contributed to an understanding of how component selection and implant positioning can influence impingement-free range of motion following reverse shoulder arthroplasty [33]. Given the potential benefits of preoperative planning software, it is expected that surgeons performing shoulder arthroplasty will be more likely to rely on preoperative CT scans. With the increased prevalence of shoulder arthroplasty and the increasing use of preoperative CT scans, it is very likely that incidental findings on shoulder CT scans will become a more common point of discussion for surgeons and patients prior to shoulder arthroplasty.

Although the literature is limited, previous studies have been published on incidental findings on shoulder CT. Most published studies have focused on pulmonary incidental findings or aimed to compare the incidence of these findings on different imaging techniques. Lopez et al. [8] demonstrated that 22.8% of patients undergoing TSA had pulmonary nodules incidentally detected on preoperative shoulder CT. Although this rate is similar to our reported overall rate of incidental findings (23.7%), the study by Lopez et al. [8] was limited to pulmonary nodules and did not account for alternative incidental findings. Thus, the rate of pulmonary nodules reported by Lopez et al. [8] is much higher than what was observed in our patient cohort, as only 59% of incidental findings were pulmonary in nature. Given our inclusion of all types of incidental findings, our study represents a valuable addition to the current literature on this subject. Another study by Chen et al. [9] assessed the rate of incidental findings and potentially pathologic incidental findings on shoulder CT. A primary goal of their study was to assess the rate of incidental findings on standard CT scans (2.5-mm slices) vs. thin-cut CT scans (1.25mm slices). Interestingly, they demonstrated a rate of incidental findings in their standard CT scan group (22%) similar to the rate reported in our study (23.7%). However, Chen et al. [9] found that only 15.6% of incidental findings on CT scans were classified as "potentially pathologic." This rate is substantially lower than the 50% rate at which incidental findings warrant further work-up according to our study. Multiple possible explanations exist for this disparity including the specific definition used for potentially pathologic, differences in patient populations, and variability in the interpretations of the radiologists reading these CT scans.

There are limitations of our study. This study was performed retrospectively and is limited by the biases inherent to retrospective studies. Selection bias may play a role in our results as only patients who went on to undergo shoulder arthroplasty were included in this study. There may have been patients who had been indicated for such a procedure, had undergone preoperative shoulder CT, and did not ultimately undergo the surgical procedure. It is also possible that some of these patients may have chosen to forego arthroplasty or been deemed to not be candidates for arthroplasty secondary to a condition related to an incidental imaging finding. However, this is not discernable given our methodology. Given that the patients included in this study were treated at an academic tertiary medical center, the possibility exists that our patient cohort is not representative of the general population, particularly with regard to demographic factors. Finally, original radiology reports were reviewed for incidental findings, and we did not reinterpret the included images. Therefore, the possibility exists that there are additional incidental findings that were not originally identified by the radiologists and are thus not included in this data. However, we would argue that this more accurately reflects the clinical scenario in which incidental findings are typically identified and reported, as radiologists are not alerted to look for incidental findings specifically for the purpose of a study. Thus, we would consider this method a strength of the study, as it allows us to minimize confirmation bias.

The goal of this study was to evaluate the incidence of incidentally noted findings on preoperative shoulder CT for shoulder arthroplasty. Our hope is that this information can help orthopedic surgeons in considering the likelihood of encountering an incidental finding and, above all, to help guide them in counseling affected patients.

## CONCLUSIONS

Incidental findings are commonly noted in imaging studies and could be found in about one-quarter of patients undergoing shoulder arthroplasty. Furthermore, half of incidental images might warrant further follow-up. The findings of this study provide useful information for orthopedic surgeons counseling patients regarding incidental imaging findings unrelated to the primary purpose of imaging study prior to shoulder arthroplasty. This study represents an important addition to the literature to help guide orthopedic surgeons as they counsel patients regarding incidental imaging findings.

## NOTES

#### ORCID

Daniel G. Meeker Maria F. Bozoghlian Taylor Den Hartog Jill Corlette James V. Nepola Brendan M. Patterson https://orcid.org/0000-0003-4704-1021 https://orcid.org/0000-0002-9729-0926 https://orcid.org/0000-0001-8856-0376 https://orcid.org/0000-0002-9119-487X https://orcid.org/0000-0001-8128-6597 https://orcid.org/0000-0001-6373-2258

#### Author contributions

Conceptualization: DGM, JVN, BMP. Data curation: DGM, MFB, TDH, JC. Investigation: DGM, MFB, JC. Methodology: MFB, JVN, BMP. Project administration: BMP. Supervision: MFB, BMP. Validation: JC. Writing – original draft: DGM. Writing – review & editing: MFB, TDH, JVN, BMP.

#### **Conflict of interest**

BMP has the following financial disclosures listed in the Funding section. No other potential conflicts of interest relevant to this article were reported.

#### Funding

BMP received research funding from Stryker Orthopedics and is a paid consultant for Stryker Orthopedics.

#### Data availability

Contact the corresponding author for data availability.

#### Acknowledgments

None.

## REFERENCES

- Smith-Bindman R, Miglioretti DL, Larson EB. Rising use of diagnostic medical imaging in a large integrated health system. Health Aff (Millwood) 2008;27:1491–502.
- Iannotti JP, Walker K, Rodriguez E, Patterson TE, Jun BJ, Ricchetti ET. Accuracy of 3-dimensional planning, implant templating, and patient-specific instrumentation in anatomic total shoulder arthroplasty. J Bone Joint Surg Am 2019;101:446–57.
- **3.** Werner BS, Hudek R, Burkhart KJ, Gohlke F. The influence of three-dimensional planning on decision-making in total shoulder arthroplasty. J Shoulder Elbow Surg 2017;26:1477–83.
- 4. Gates S, Sager B, Khazzam M. Preoperative glenoid considerations for shoulder arthroplasty: a review. EFORT Open Rev 2020;5:126–37.
- Kim SH, Wise BL, Zhang Y, Szabo RM. Increasing incidence of shoulder arthroplasty in the United States. J Bone Joint Surg Am 2011;93:2249–54.
- **6.** Jain NB, Yamaguchi K. The contribution of reverse shoulder arthroplasty to utilization of primary shoulder arthroplasty. J Shoulder Elbow Surg 2014;23:1905–12.
- Christensen GV, O'Reilly OC, Bozoghlian MF, An Q, Nepola JV, Patterson BM. Trends in the treatment of proximal humerus fractures in the United States Medicare population. Semin Arthroplasty 2023;33:331–6.
- **8.** Lopez CD, Ding J, Peterson JR, et al. Incidental pulmonary nodules found on shoulder arthroplasty preoperative CT scans. J Shoulder Elb Arthroplast 2022;6:24715492221090762.
- **9.** Chen Y, Shah SS, Roche AM, et al. Prevalence and clinical impact of incidental findings on preoperative 3D planning computed tomography for total shoulder arthroplasty. J Am Acad Orthop Surg Glob Res Rev 2022;6:e21.00291

- 10. Petraszko A, Chagarlamudi K, Ramaiya N. Enhancing the value of radiology reports: a primer for residents. Emerg Radiol 2022;29:671–82.
- Donners R, Gutzeit A, Gehweiler JE, Manneck S, Kovacs BK, Harder D. Orthopaedic surgeons do not consult radiology reports: fact or fiction. Eur J Radiol 2021;142:109870.
- 12. Gould MK, Tang T, Liu IL, et al. Recent trends in the identification of incidental pulmonary nodules. Am J Respir Crit Care Med 2015;192:1208–14.
- 13. Gould MK, Altman DE, Creekmur B, et al. Guidelines for the evaluation of pulmonary nodules detected incidentally or by screening: a survey of radiologist awareness, agreement, and adherence from the watch the spot trial. J Am Coll Radiol 2021;18:545–53.
- Alpert JB, Ko JP. Management of incidental lung nodules: current strategy and rationale. Radiol Clin North Am 2018;56:339– 51.
- 15. Farjah F, Monsell SE, Smith-Bindman R, et al. Fleischner Society guideline recommendations for incidentally detected pulmonary nodules and the probability of lung cancer. J Am Coll Radiol 2022;19:1226–35.
- 16. Spengler DM, Kirsh MM, Kaufer H. Orthopaedic aspects and early diagnosis of superior sulcus tumor of lung (Pancoast). J Bone Joint Surg Am 1973;55:1645–50.
- Bisbinas I, Langkamer VG. Pitfalls and delay in the diagnosis of Pancoast tumour presenting in orthopaedic units. Ann R Coll Surg Engl 1999;81:291–5.
- Ichinohe K, Ushio T, Ookawa Y, Sugiyama M, Ishihara M. Cases presenting to orthopedists with manifestations of lung cancer on skeletal radiographs. Eur J Orthop Surg Traumatol 2013;23:273–9.
- He YT, Zhang YC, Shi GF, et al. Risk factors for pulmonary nodules in north China: a prospective cohort study. Lung Cancer 2018;120:122–9.
- **20.** Kwon M, Lee SH, Lee YS, et al. Clinical implications of nonspecific pulmonary nodules identified during the initial evaluation of patients with head and neck squamous cell carcinoma. Eur Radiol 2017;27:3725–32.
- 21. Sangani RG, Deepak V, Anwar J, Patel Z, Ghio AJ. Cigarette smoking, and blood monocyte count correlate with chronic lung injuries and mortality. Int J Chron Obstruct Pulmon Dis 2023;18:431–46.
- 22. Dillon MT, Chan PH, Inacio MC, Singh A, Yian EH, Navarro RA. Yearly trends in elective shoulder arthroplasty, 2005-2013. Arthritis Care Res (Hoboken) 2017;69:1574–81.
- 23. Lopez CD, Boddapati V, Anderson MJ, Ahmad CS, Levine WN, Jobin CM. Recent trends in Medicare utilization and surgeon reimbursement for shoulder arthroplasty. J Shoulder Elbow

Surg 2021;30:120-6.

- 24. Day JS, Lau E, Ong KL, Williams GR, Ramsey ML, Kurtz SM. Prevalence and projections of total shoulder and elbow arthroplasty in the United States to 2015. J Shoulder Elbow Surg 2010;19:1115–20.
- 25. Leafblad N, Asghar E, Tashjian RZ. Innovations in shoulder arthroplasty. J Clin Med 2022;11:2799.
- **26.** Burns DM, Frank T, Whyne CM, Henry PD. Glenoid component positioning and guidance techniques in anatomic and reverse total shoulder arthroplasty: a systematic review and meta-analysis. Shoulder Elbow 2019;11(2 Suppl):16–28.
- Baumgarten KM, Radtke L. The accuracy of three-dimensional CT scan software in predicting prosthetic utilization in total shoulder arthroplasty. J Am Acad Orthop Surg 2022;30:e223– 32.
- 28. Reid JJ, Kunkle BF, Greene AT, Eichinger JK, Friedman RJ. Variability and reliability of 2-dimensional vs. 3-dimensional glenoid version measurements with 3-dimensional preoperative planning software. J Shoulder Elbow Surg 2022;31:302–9.
- 29. Boileau P, Cheval D, Gauci MO, Holzer N, Chaoui J, Walch G.

Automated three-dimensional measurement of glenoid version and inclination in arthritic shoulders. J Bone Joint Surg Am 2018;100:57–65.

- **30.** Kwon YW, Powell KA, Yum JK, Brems JJ, Iannotti JP. Use of three-dimensional computed tomography for the analysis of the glenoid anatomy. J Shoulder Elbow Surg 2005;14:85–90.
- Aleem AW, Orvets ND, Patterson BC, Chamberlain AM, Keener JD. Risk of perforation is high during corrective reaming of retroverted glenoids: a computer simulation study. Clin Orthop Relat Res 2018;476:1612–9.
- 32. Raiss P, Walch G, Wittmann T, Athwal GS. Is preoperative planning effective for intraoperative glenoid implant size and type selection during anatomic and reverse shoulder arthroplasty. J Shoulder Elbow Surg 2020;29:2123–7.
- 33. Keener JD, Patterson BM, Orvets N, Aleem AW, Chamberlain AM. Optimizing reverse shoulder arthroplasty component position in the setting of advanced arthritis with posterior glenoid erosion: a computer-enhanced range of motion analysis. J Shoulder Elbow Surg 2018;27:339–49.