# Buccal gland within the bucinator muscle

## Emma R. Lesser<sup>1</sup>, Arada Chaiyamoon<sup>1,2</sup>, R. Shane Tubbs<sup>1,3,4</sup>, Joe Iwanaga<sup>1,5,6</sup>

<sup>1</sup>Department of Neurosurgery, Tulane University School of Medicine, New Orleans, LA, USA, <sup>2</sup>Department of Anatomy, Faculty of Medicine, Khon Kaen University, Khon Kaen, Thailand, <sup>3</sup>Department of Neurosurgery and Ochsner Neuroscience Institute, Ochsner Health System, New Orleans, LA, USA, <sup>4</sup>Department of Anatomical Sciences, St. George's University, St. George's, Grenada, <sup>5</sup>Department of Oral and Maxillofacial Anatomy, Graduate School of Medical and Dental Sciences, Tokyo Medical and Dental University, Tokyo, <sup>6</sup>Division of Gross and Clinical Anatomy, Department of Anatomy, Kurume University School of Medicine, Kurume, Japan

**Abstract:** There are major and minor salivary glands that aid in the digestive process. Major glands are discrete and exist in predictable locations; minor salivary glands are more widespread and usually found dispersed in the mucosa of the mouth. Glands have their own contractile abilities, which allow them to secrete products without the assistance of vasculature or skeletal, or smooth muscle. This study will describe a cadaveric histological specimen in which an ectopic buccal gland was embedded within bucinator muscle fibers. Potential causes and explanations for this finding will be discussed, as well.

Key words: Anatomy, Cadaver, Buccal mucosa, Minor salivary glands, Muscle

Received August 29, 2023; 1st Revised October 18, 2023; 2nd Revised November 16, 2023; Accepted November 20, 2023

## Introduction

Salivary glands in the mouth produce saliva to aid food digestion, lubricate the bolus and oral cavity, initiate chemical digestion, and provide immune defenses [1]. Glands are clusters of secretory cells intermixed within the epithelial lining of tissues [1]. Since the salivary glands are exocrine, the secretory portions are invaginations of epithelium, called acini, that form ducts through which the secretions from the secretory cells may travel. Myoepithelial cells are the contractile units found at the base of and encase the secretory portions of glands [1, 2]. The actin and myosin-rich myoepithelial cells contract around acini to squeeze secretions into the ductal system [1].

There are two types of salivary glands: major and minor glands. The major glands are encased in a fibrous capsule, are paired, and include the submandibular, sublingual, and

**Corresponding author:** 

Emma R. Lesser () Department of Neurosurgery, Tulane University School of Medicine, New Orleans, LA 70112, USA E-mail: elesser1@tulane.edu parotid glands. The minor salivary glands are more diffuse and numerous than the major salivary glands. They are found sporadically within the submucosal lining of the oral cavity and features.

Clusters of minor salivary glands are located around the labia, buccal region, palatoglossal region, and palate of the oral cavity [3]. In the second edition of *Terminologia Anatomica*, five minor salivary glands are listed, *i.e.*, labial, buccal, palatine, molar, and lingual glands [4].

Molar glands are also called retromolar glands [5]. The buccal gland is a group of small glands near the area where the parotid duct pierces the bucinator. The labial and buccal glands are mixed, while those found deeper within the pharyngeal recesses are lined with relatively higher concentrations of mucous tubules [3, 6]. Ectopic minor glands are not frequently reported in the literature because their presence is highly variable and their functional contribution to saliva production is minimal compared to the major glands [3]. Though minor salivary glands generally are not responsible for much of the saliva production, the buccal glands are among the biggest contributors of the minor glands [7]. This case report will describe an accessory ectopic buccal gland found within the bucinator muscle.

#### Copyright © 2024. Anatomy & Cell Biology

This is an Open Access article distributed under the terms of the Creative Commons Attribution Non-Commercial License (http://creativecommons.org/licenses/by-nc/4.0/) which permits unrestricted non-commercial use, distribution, and reproduction in any medium, provided the original work is properly cited.

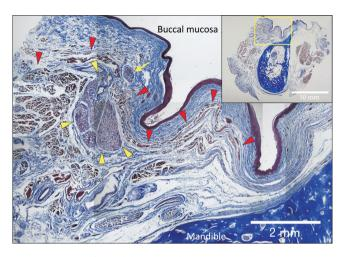

**Fig. 1.** Section of mandible stained with Masson's trichrome stain. The ectopic buccal gland (yellow arrowheads) is within the bucinator (red arrowheads). The smaller gland is also seen between the bucinator and buccal mucosa (yellow arrow).

## **Case Report**

During the histological observations of sections made through a cadaveric mandible (premolar and molar areas), an ectopic buccal gland was identified in the mandibular premolar area (Fig. 1). The cadaver specimen was from a female whose age at the time of death was 92 years. Massontrichrome staining was used for slide preparation. The plane of the slide was a coronal section. The gland was located within the bucinator muscle nearby the mandibular origin of the bucinator. The size of the gland was approximately 1.2  $mm \times 2.0$  mm. Adjacent to this gland, a smaller gland was also found between the bucinator and the buccal mucosa. The ectopic gland was not found in other coronal sections of the molar area from the same cadaver.

The present study was performed in accordance with the requirements of the Declaration of Helsinki (64th WMA General Assembly, Fortaleza, Brazil, October 2013). The authors state that every effort was made to follow all local and international ethical guidelines and laws that pertain to the use of human cadaveric donors in anatomical research [8].

## Discussion

Minor salivary glands have been described as "spontaneous secretors" [9]. These glands produce and release their secretions asynchronously, and it has been hypothesized that they can function independently of nervous stimulation. Given this, perhaps the finding of a minor salivary gland within muscle tissue would aid in its secretory function rather than disrupt the normal functioning of the gland. Thus, the mucous gland would be subject to the routine contraction of the bucinator.

Though minor salivary glands have not been extensively studied in humans, they have been well documented in other mammals, namely rodents. Rats have a major salivary gland called the anterior buccal gland anterior to the third molar [10]. The buccal gland found in murine models is purely mucous, which is thought to be due to differences in mesenchyme induction during development. The positioning of this gland is similar to the location of the accessory parotid gland, which is commonly found in humans [2].

There are few anatomical studies on the human buccal glands. According to Kamijo [11], the human buccal glands are always located on the lateral surface of the bucinator. However, others have stated they are between the buccal mucosa and the bucinator (*i.e.*, medial to the bucinator).

The flow rate of the buccal glands is significantly lower in children than in adults [12]. In elderly individuals, the buccal glands as well as the labial glands might show a decreased, unstimulated salivary flow [12]. The flow of the buccal gland is higher than the labial gland [13].

Salivary glands derive from embryonic ectoderm and endoderm tissues [2]. Anatomical variations in exocrine glands, like the salivary glands, can result from congenital defects.

Developmental abnormalities are a result of aberrant invaginations of mesenchyme that are either too close or far from the still developing lymphatic tissue [14]. Such variations may result in ectopic glands—glands found in locations other than typical and with an associated duct system separate from the typical gland's main duct system [14]. In the present case, the continuous contraction of the bucinator might cause chronic injury to the ectopic gland.

To our knowledge, the present case is the first histological evidence of an ectopic buccal gland within the bucinator muscle. Further studies are now necessary to discern the prevalence of such glands.

#### ORCID

- Emma R. Lesser: https://orcid.org/0009-0008-8160-3669 Arada Chaiyamoon:
- https://orcid.org/0000-0002-4748-9021
- R. Shane Tubbs: https://orcid.org/0000-0003-1317-1047

Joe Iwanaga: https://orcid.org/0000-0002-8502-7952

#### **Author Contributions**

Conceptualization: RST, JI. Data acquisition: JI. Data analysis or interpretation: ERL. Drafting of the manuscript: ERL. Critical revision of the manuscript: AC, RST, JI. Approval of the final version of the manuscript: all authors.

## **Conflicts of Interest**

No potential conflict of interest relevant to this article was reported.

## Funding

None.

## Acknowledgements

The authors sincerely thank those who donated their bodies to science so that anatomical research could be performed. Results from such research can potentially increase mankind's overall knowledge that can then improve patient care. Therefore, these donors and their families deserve our highest gratitude [15].

## References

- Mescher AL. Junqueira's basic histology: text and atlas. 15th ed. McGraw Hill Education; 2018.
- 2. Standring S. Gray's anatomy: the anatomical basis of clinical practice. 41st ed. Elsevier; 2016.
- 3. Anniko M, Bernal-Sprekelsen M, Bonkowsky V, Bradley P, Iurato S. Otorhinolaryngology, head and neck surgery. Springer;

2010.

- Federative International Programme for Anatomical Terminology (FIPAT). Terminologia anatomica. 2nd ed. FIPAT; 2019.
- Iwanaga J, Nakamura K, Alonso F, Kirkpatrick C, Oskouian RJ, Watanabe K, Tubbs RS. Anatomical study of the so-called "retromolar gland": distinguishing normal anatomy from oral cavity pathology. Clin Anat 2018;31:462-5.
- Riva A, Valentino L, Lantini MS, Floris A, Testa Riva F. 3Dstructure of cells of human salivary glands as seen by SEM. Microsc Res Tech 1993;26:5-20.
- 7. Riva A, Loffredo F, Puxeddu R, Testa Riva F. A scanning and transmission electron microscope study of the human minor salivary glands. Arch Oral Biol 1999;44 Suppl 1:S27-31.
- 8. Iwanaga J, Singh V, Takeda S, Ogeng'o J, Kim HJ, Moryś J, Ravi KS, Ribatti D, Trainor PA, Sañudo JR, Apaydin N, Sharma A, Smith HF, Walocha JA, Hegazy AMS, Duparc F, Paulsen F, Del Sol M, Adds P, Louryan S, Fazan VPS, Boddeti RK, Tubbs RS. Standardized statement for the ethical use of human cadaveric tissues in anatomy research papers: recommendations from Anatomical Journal Editors-in-Chief. Clin Anat 2022;35:526-8.
- Harrison JD. Minor salivary glands of man: enzyme and mucosubstance histochemical studies. Histochem J 1974;6:633-47.
- Redman RS. The anterior buccal gland of the rat: a mucous salivary gland which develops as a branch of Stensen's duct. Anat Rec 1972;172:167-77.
- 11. Kamijo Y. [Oral anatomy]. Anatom; 1969-1970. Japanese.
- Sonesson M. On minor salivary gland secretion in children, adolescents and adults. Swed Dent J Suppl 2011;(215):9-64.
- Sivarajasingam V, Drummond JR. Measurements of human minor salivary gland secretions from different oral sites. Arch Oral Biol 1995;40:723-9.
- 14. Borji S, Moharrami Yeganeh P. Ectopic parotid gland in the left cheek: a case report. J Med Case Rep 2023;17:159.
- 15. Iwanaga J, Singh V, Ohtsuka A, Hwang Y, Kim HJ, Moryś J, Ravi KS, Ribatti D, Trainor PA, Sañudo JR, Apaydin N, Şengül G, Albertine KH, Walocha JA, Loukas M, Duparc F, Paulsen F, Del Sol M, Adds P, Hegazy A, Tubbs RS. Acknowledging the use of human cadaveric tissues in research papers: recommendations from anatomical journal editors. Clin Anat 2021;34:2-4.