# Management of Pediatric Intracranial Arteriovenous Malformations

#### Alfred Pokmeng See, Edward R. Smith

Department of Neurosurgery, Boston Children's Hospital, Harvard Medical School, Boston, MA, USA

Pediatric intracranial arteriovenous malformations (AVMs) are challenging lesions managed by pediatric neurosurgeons. The high risk of hemorrhage and neurologic injury is compounded by the unique anatomy of each malformation that requires individualizing treatment options. This article reviews the current status of pediatric AVM epidemiology, pathophysiology and clinical care, with a specific focus on the rationale and methodology of surgical resection.

Key Words : Arteriovenous malformations · Pediatrics · Perioperative care · Stroke.

# **INTRODUCTION**

Vascular malformations of the central nervous system (CNS) can be classified according to rheologic characteristics (fast-flow and slow-flow) and by channel composition, i.e., arteriovenous malformation (AVM), capillary malformation (CM), and venous malformation (VM) and may occur either independently or in association with syndromic conditions. AVM is arguably the most important vascular anomaly in the nervous system in children; it is relatively common and usually requires treatment.

# PEDIATRIC EPIDEMIOLOGY AND PATHOPHYSI-OLOGY

AVM is the most common symptomatic intracranial vascu-

lar abnormality<sup>12)</sup>. In a large autopsy series the overall frequency of detection for AVMs was 1.4% (46 among 3200 brain tumor cases)<sup>59)</sup>. In another report, the annual incidence of symptomatic AVMs was 1.1 per 100000 and about one-in-five AVMs will present in children<sup>16,36)</sup>. CNS AVMs are present in about 1/5000 children with no sex preference and represent about one sixth of AVMs in the general population<sup>13,14,40,41)</sup>.

AVMs of the CNS are largely sporadic, but familial AVMs – often with multiple lesions in a given patient – can be present in hereditary hemorrhagic telangiectasia (HHT) or mutations in *RASA1*<sup>9,36</sup>. HHT often has germline mutations in *ACVRL1* or *ENG*, while spontaneous AVMs are associated with mutations in *KRAS*, *BRAF* and other molecules in the ephrin (EPHB4) pathway<sup>26,42)</sup>. These mutations often share a common end pathway activating *RAS*, leading to poor vessel tube formation and dysregulated migration – helping to shed light on the pathophysiology of AVM.

Address for correspondence : Edward R. Smith

<sup>•</sup> Received : January 23, 2024 • Revised : February 24, 2024 • Accepted : February 27, 2024

Department of Neurological Surgery, Boston Children's Hospital, Harvard Medical School, 300 Longwood Ave., Boston, MA 02115, USA Tel : +1-617-355-8414, Fax : +1-617-730-0906, E-mail : Edward.smith@childrens.harvard.edu, ORCID : https://orcid.org/0000-0002-6317-8450

This is an Open Access article distributed under the terms of the Creative Commons Attribution Non-Commercial License (http://creativecommons.org/licenses/by-nc/4.0) which permits unrestricted non-commercial use, distribution, and reproduction in any medium, provided the original work is properly cited.

#### J Korean Neurosurg Soc 67 | May 2024

The primary high-flow lesion implicated in a spontaneous intracranial hemorrhage (ICH) in pediatric patients is an AVM<sup>3,4,7,11,39,51</sup>. Each bleed has a 12–25% probability of fatality, and rate of bleeding is substantially higher after hemorrhage, which have been estimated at 6% in the immediate period after bleeding for the first 6 months, versus 1–6% annually if there was no bleeding<sup>5,17,24,28,51</sup>. These sobering data validate aggressive approaches to treatment in many cases. Children may also experience seizure, headache and loss of function secondary to pressure from the vessels or hemodynamic steal<sup>27,32,35,38</sup>. It is presumed that the majority of AVMs are asymptomatic—although not without hemorrhagic risk, making management of incidentally found AVMs controversial.

### DIAGNOSIS

As with all CNS diseases, a thorough review of systems, bedside examination and dedicated imaging are first steps in the diagnostic effort<sup>58</sup>. As most children present with symptoms, the nature of the findings should guide the speed and approach of the workup. In an emergency, particularly when a bleed is suspected, the use of computed tomography (CT) and CT angiography (CTA) is an expedient and highly informative first test<sup>75</sup>.

Diagnosis is typically initially made with CTA or – if not emergent – magnetic resonance imaging and angiography (MRI/MRA), and subsequent digital subtraction angiography (DSA) should be considered in most cases, as it offers the greatest resolution of nidal anatomy, with CTA having 91% accuracy compared to DSA in the setting of spontaneous  $ICH^{64,81}$ .

DSA is low risk and high yield. Analysis of pediatric patients revealed only a 0.4% post-procedural complication rate<sup>50,60</sup>. Up to 15% of cerebral AVMs receive some blood supply from ipsilateral or contralateral meningeal arteries, typically not visible on MRA<sup>57</sup>. Importantly, DSA can offer important predictive data on the risk of hemorrhage, including outflow stenosis, smaller size and deep venous drainage<sup>21,66</sup>. Because blood and swelling from rupture may hide parts of the AVM by compression or spasm, angiography may be delayed or repeated weeks later to ensure nothing is missed<sup>19</sup>.

As noted in the prior section, a small fraction of patients may have germline mutations that can cause multiple lesions

# CLASSIFICATION METHODS FOR INTRACRANIAL AVMS

Once an AVM has been identified, it is helpful to understand the potential risks of various treatment options. Consequently, a number of grading and classification schema have been developed.

#### Microsurgery

Understanding the potential risk of surgery is important for both patient and treating physician. The Spetzler-Martin system incorporates bigger size (<3 cm, 3-6 cm, and >6 cm), eloquence of adjacent brain and presence of deep venous drainage as factors that adversely impact outcome from surgery<sup>31,71</sup>). The total possible score is 5 points and each point adds approximately 10% greater risk of deficits. Follow-up papers in 2010 and 2011 added a tiering system (graded A–C, from lower to higher risk) and additional points incorporating unruptured status, age (older being greater risk) and whether the nidus was compact (lower risk) or diffuse (higher risk)<sup>47,48,72</sup>.

#### Radiation

The Radiosurgery based AVM grading scale (RBAS) is currently well-adopted<sup>6)</sup>. The RBAS calculates a score with this formula :  $0.1 \times$  volume (in cm<sup>3</sup>) +  $0.02 \times$  age (in years) +  $0.5 \times$  location (1 for basal ganglia, brain stem, or thalamus)<sup>61,63,78)</sup>. This score is then associated with outcome that both includes extent of obliteration at a median follow-up of 39 months, and occurrence of complication. When the score is broken down into four groups (1 or less, 1–1.5, 1.5–2, and more than 2), it is correlated with obliteration rates of 62%, between 51–53%, and as low as 32%, all without complications. The Virginia score considers the AVM size (0–2 points, with higher assigned to larger lesions), eloquence (1 point), and history of hemorrhage (1 point)<sup>74</sup>). Each point has the same value and the cumulative score correlates with a proportion of favorable outcome (obliteration of AVM without post-treatment hem-

orrhage and without treatment-associated symptoms) from 83% to 39%. An additional system is the Pollock-Flickinger score, used in some centers to predict patient outcomes after radiosurgery<sup>62</sup>.

#### Intervention

Several scoring systems have been proposed since 2010 for predicting response to embolization, but vary greatly<sup>18,22,30,37,52,65)</sup>. The Puerto Rico score incorporates arterial feeders (0–6, with more feeders assigned a higher score), whether the adjacent brain has eloquence, and if an arteriovenous fistula is present<sup>22)</sup>. Another system from Buffalo is very similar, adding the factor of looking at the size of the pedicles as measured by diameter<sup>18)</sup>. Lastly the AVM embocure score adds in consideration of two factors – how many draining veins are present and the size of the nidus (bigger being greater risk)<sup>52)</sup>. It is worth noting that these reports came prior to the widespread use of transvenous approaches, and future efforts may need to account for these evolutions.

# INDICATIONS FOR TREATMENT

Most centers endorse an aggressive approach toward the treatment of AVMs in the pediatric population, due to devastating impact of bleeding and cognizance that the long lifespan of a child confers a greater cumulative risk over time. Fundamental to any treatment is the acknowledgement that the primary endpoint of an intervention is total shutdown or removal of the AVM, as anything less than total cure means that the lesion can recanalize in the future and – with this return of flow – still kill the patient by rupture<sup>58</sup>. This treatment can be open resection with surgery, radiation to induce fibrosis/thrombosis or embolization to occlude nidal vasculature. It is important to note that in some complex cases, careful assessment by the medical team may determine that the "cure may be worse than the disease," and observation may be recommended to offer better odds of a good quality of life. Given the individualized nature of AVMs - especially in the pediatric population with growing and developing patients - multimodality therapy may be especially important and referral to high-volume, experienced centers is encouraged<sup>33,34,49,76)</sup>.

In children, the first line therapy supported by the preponderance of evidence is surgical resection (with or without embolization) for most simple AVMs (Spetzler-Martin, 1–3), and this included unruptured, asymptomatic lesions in many cases, due to the remarkably high rates of cure (>95%) and plasticity of the pediatric nervous system in recovering from potential deficits<sup>28,29,54</sup>. Data from the ARUBA trial (A Randomised trial of Unruptured Brain Arteriovenous malformations - which assessed asymptomatic AVMs) when the pediatric cohort is isolated for analysis, demonstrates a significant benefit for surgical resection, with a childhood natural history worse than adults – supporting surgery as a first line therapy<sup>28</sup>.

Stereotactic radiosurgery is well-established as a successful way of treating AVMs, and it is evident that there are a population of lesions that sit in a "gray zone" that can likely be treated with similar outcomes by either radiation or surgery. While not the focus of this review, radiosurgery can be an effective treatment for intracranial AVMs, with concerns centering largely on the concern for re-bleeding in hemorrhagic AVMs (as radiosurgery has a latent period of delay between treatment and cure) and the generally lower cure rates versus surgery. One of the benefits of radiosurgery is the ability to treat diffuse, large AVMs, with some literature suggesting modest success for these otherwise challenging lesions, including combined therapy<sup>1,15,70</sup>. In any radiosurgery case, the effect of radiation on adjacent brain - "radiation effect" - consisting of potential edema and tissue injury, should be considered and monitored.

Pediatric data suggests that embolization alone may increase the rate of post-treatment hemorrhage relative to the natural history, leading to the recommendation to avoid embolization as a stand-alone therapy for pediatric AVM<sup>8,28,54</sup>. However, in combination with other treatments, embolization is a critical component contributing to the successful multimodal management of brain AVMs that is utilized by interdisciplinary teams<sup>29,50,67,79</sup>. Overall, most pediatric AVMs should be considered for treatment, including incidentally found, asymptomatic lesions, including with data from the recent American Heart/Stroke Association guidelines<sup>23</sup>.

#### Areas of evolution

One of the areas of controversy is the management of cerebral proliferative angiopathy (CPA). This entity differs from typical brain AVMs by its diffuse, large, slower-flow angioarchitecture and – clinically – appears to have a greater likelihood of causing ischemic injury<sup>25,46)</sup>. Unlike more compact nidal AVMs (as reviewed in this manuscript), these CPA lesions are often considered to be unresectable, due to their large size and involvement with normal parenchyma. Given their potential to damage healthy brain due to steal with associated ischemic injury, a number of centers have started to advocate the use of revascularization surgery, such as pial synangiosis<sup>20)</sup>. While seemingly counterintuitive to add blood supply to a vascular malformation, the hypothesis is that this operation can improve perfusion to eloquent brain adjacent to the lesion. This approach has had some encouraging initial success and remains under investigation.

# SURGICAL MANAGEMENT OF PEDIATRIC AVMS

The decision on whether to treat an AVM and how to treat a given lesion is best done at high-volume centers, ideally where multimodality care can be employed if indicated<sup>33,34,49,76)</sup>. This team approach, coupled with high-volume experience, has been reported to result in better outcomes<sup>67)</sup>. As reviewed previously, surgery is generally recommended for most low- and moderate-risk AVMs found in children.

#### Decision on timing of surgery

It is obvious that the presentation of the AVM dictates the timing of intervention in the majority of cases. For asymptomatic lesions, because the risk of a bleed is relatively minimal for most lesions (approximately 1–3% per year for an unruptured AVM), many centers are comfortable with allowing weeks or even months to proceed through a workup. If there are worrisome radiographic features – rapid change in the size of the lesion, evidence of severe outflow stenosis or concerning aneurysms found with the AVM – then more urgent treatment may be warranted.

For those lesions that have bled, immediate surgery may be needed to relieve mass effect from a clot and/or manage hydrocephalus. In some emergencies, DSA and MRI may not be safe due to the time required to perform the study and CTA can be a rapid and informative imaging option<sup>68</sup>. If the AVM anatomy is unclear or the patient is unstable, a reasonable operative goal may center on controlling intracranial pressure (ICP) and deferring definitive resection of the AVM until a later time. Care should be taken to remove clot only, leaving the vascular malformation undisturbed. A helpful technique may include a large bone flap removal, followed by a very

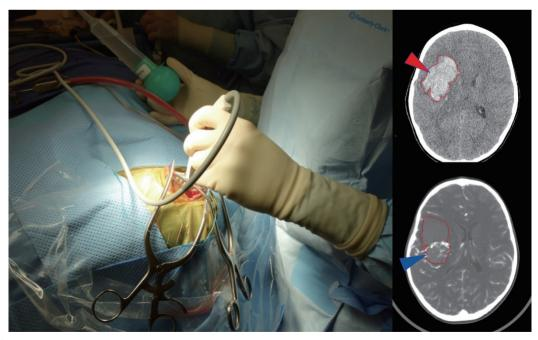

Fig. 1. Use of an intraoperative ultrasound to help localize clot (red arrowhead on CT) and AVM nidus (blue arrowhead on CTA) in order to guide controlled decompression of the clot through a small dural opening in advance of a wider exposure. Using the Doppler flow settings can be particularly helpful to visualize AVM, especially when paired with CT/CTA studies. CT : computed tomography, AVM : arteriovenous malformation, CTA : computed tomography angiography.

small dural slit to decompress clot in a controlled fashion using ultrasound guidance, followed by subsequent wide dural opening and exploration (Fig. 1). This method can reduce the risk of re-rupture from sudden loss of vessel tamponade potentially precipitated by immediate wide dural opening.

Following decompression, definitive surgical treatment to resect the AVM may be scheduled in a more elective fashion, coincident with the imaging studies when the anatomy of the AVM can be delineated by formal angiography with decreased hematoma mass effect. Rebleeding rates are about 6% for the first 6 months and 3% per year afterwards, making timing of treatment in these cases more pressing – although many centers will allow several weeks for swelling to recede before operating if the child is otherwise well<sup>27,80)</sup>. The judgment of the team and the clinical status of the child are critical to the individual decision-making around planning.

#### Perioperative and anesthetic considerations

There is little data around the specific risk of AVM rupture during the onset of anesthesia, but major swings in arterial blood pressure should be avoided as much as possible<sup>58,82)</sup>. Of particular importance is the control of blood pressure during placement of cranial pin fixation to minimize risk of AVM rupture. Once induction is over and the case has started, anesthesia should communicate with the surgical team about how to minimize physiological perturbations that may affect bleeding or swelling throughout the procedure. Anesthesia should be ready for blood loss, with good intravenous access, blood available to transfuse and access to osmotic diuretics if needed.

With larger high-flow AVMs, the risk of hyperperfusion is greater, so steps to mitigate this problem – such as preoperative embolization to effect a stepwise re-routing of blood flow – can be helpful<sup>69</sup>. Postoperatively, careful blood pressure control and frequent neurological examinations are important.

#### **Operative techniques**

The profound variability in anatomy and clinical presentation for pediatric AVMs means that it is impossible to standardize operative approaches. Rather, the core principles described below should be applied. Overall, every AVM surgery should share general strategies but individualize tactics to conform to the unique aspects of the case.

Equipment should include the drill, a microscope, stereotactic guidance, ultrasound, multiple suctions, bipolar electrocautery, and vascular clips. One of the most critical parts of the surgery is the opening, since rupture can occur with removal of the bone flap or injury to vessels with dural dissection. Consequently, heightened attention during this stage, including pre-selecting appropriate clips and having the microscope sterile, is key. A large opening can be helpful to fully appreciate the relevant anatomy and deliberate, careful dural reflection is important to minimize the risk of inadvertent bleeding from damage caused by tearing adhesions to the AVM - and this sometimes means cutting windows of dura and leaving scarred areas alone until better control of the AVM is achieved. It is common to encounter a tight brain upon opening the dura. Key maneuvers such as elevating the head of the bed, mild hyperventilation or use of osmotic diuretics may help resolve this problem. Drainage of CSF can be useful, but it is important not to tear vessels while doing so.

Once the AVM is exposed, the following strategies are helpful in most cases, including : 1) a primary surgical principle for AVM resection is the obliteration of feeding arteries before occlusion of draining veins, as premature closure of outflow can lead to unexpected AVM rupture with uncontrolled bleeding. This is a key advantage and goal of pre-operative embolization when applied; some philosophical approaches eschew embolization but require violating the second principle and performing deep approaches early on to control the common deep arterial feeder. 2) AVMs are usually conical and awareness of the three-dimensional shape of the lesion is crucial to avoid veering into the nidus (Fig. 2). 3) The cone or linear shape of many pediatric AVMs often correlates with the base of the malformation contacting the ependyma of a ventricle, underscoring the need to ensure that the ventricle is seen at surgery to fully resect the lesion (Fig. 3)<sup>53</sup>. 4) When under the microscope, it is easy to get too focused on the immediate area of work; it is important to periodically zoom out to see the whole field and check for swelling, bleeding or inappropriate retraction that might be otherwise missed. 5) Nidal vessels are dysplastic and often do not coagulate well. It is recommended to stay out of the body of the AVM and manage bleeding with clips or gelfoam/cottonoid when possible. And 6) an intra/perioperative angiogram (DSA) is recommended to ensure complete resection $^{23)}$ .

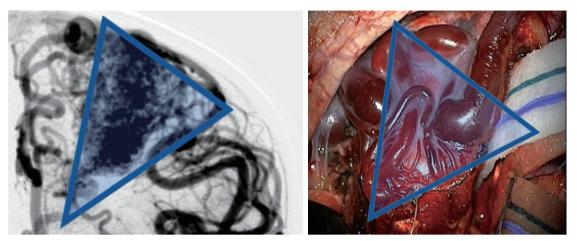

Fig. 2. Angiographic correlation with intraoperative photograph highlighting conical shape of arteriovenous malformation, including both surface findings and surgical technique of working around the "cone" of the nidus, walling the margins off with cottonoids.

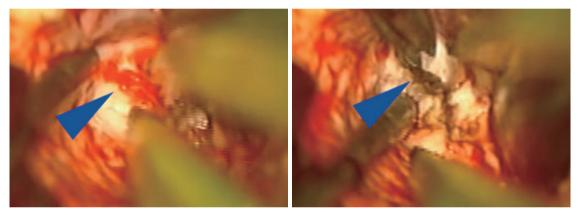

**Fig. 3.** Intraoperative microscope images demonstrating small tuft of arterial vessels near ependyma of ventricle at base of arteriovenous malformation (left image, blue arrowhead) with subsequent cauterization and division of these feeders (right image). In addition, this image also highlights the utility of having an assistant working under the microscope to improve visualization and minimize prolonged retraction on adjacent brain.

#### Closure

After the concentration and effort expended in resecting an AVM, it is easy to be fatigued at the end of the case, which can lead to complications if not resisted. Blood in the ventricle may cause hydrocephalus and swelling may also result from unrecognized bleeding in the cavity, incomplete resection or hyperperfusion. Use of ultrasound (if available) can help identify these problems, as can a perioperative angiogram, which is recommended in the USA guidelines<sup>23)</sup>. Closure can often be performed with a resorbable skin stitch, particularly help-ful for children.

#### Complications

Intraoperative rupture with blood loss is the most feared

risk, especially in the pediatric population that cannot tolerate volume loss like adults. There may be rapid decompensation in children, which mandates careful monitoring and replacement of blood products by the operative team.

Normal perfusion pressure breakthrough is a phenomenon that is thought to occur after resection of high flow AVMs. This can result in brain swelling, increased ICP, seizure, neurologic dysfunction or hemorrhage. The problem may be minimized by staged preoperative embolization and rigorous blood pressure control and sedation/anesthesia postoperatively.

Sometimes a normal artery is damaged with treatment, by off-target embolization or operative injury. Management focuses on improving supply by supporting blood flow to the region and adjacent collaterals, typically with blood pressure increases in the intensive care setting<sup>83)</sup>. Obviously the benefits of this approach have to be weighed against the risk of rupture of an incompletely treated AVM, but it appears to be a well-tolerated strategy in most patients<sup>58)</sup>.

One of the most common complications after AVM surgery is a new neurological deficit. Many times these are anticipated preoperatively due to the location of the AVM and it can be important to communicate and set expectations with the patient and family before the case. In general, deficits for pediatric AVM resection are reported around  $0-12\%^{3,33,34,43,55}$ . If present, evaluation with imaging, such as MRI, can be helpful, as well as assessing for functional problems like seizure or electrolyte imbalances, particularly sodium levels.

#### **Outcomes and follow-up**

It is difficult to generalize outcomes for AVMs, given the overwhelming heterogeneity of anatomy, clinical presentation, and plasticity of the developing brain. Overall, close to 95% of surgical cases demonstrate long-term cure, although recurrence can happen even years later and one of the most common permanent deficits is a visual field cut, reported in about one out of seven cases<sup>28,29</sup>. Comparing the efficacy of radiation for similar grade AVMs, roughly 75% long-term control is average<sup>10,73</sup>.

A growing area of concern is the appreciation that children treated for AVMs can experience recurrence/regrowth, even years later, with as many as one in 10 cases affected and recurrence estimated at 1% after 5 years for all comers<sup>2,29,56</sup>. This emerging body of evidence has highlighted the value of ensuring complete removal at surgery, including the use of intra/ peri-operative DSA (which has revealed up to 1/5th of cases may have unsuspected residual at time of surgery), as well as continued radiographic follow-up for the long term postoperatively, especially for AVMs with indistinct margins and those that presented with hemorrhage<sup>23,29,44</sup>. While a uniform protocol for following pediatric AVM patients remains in evolution, many centers consider annual imaging with MRI/MRA, complemented by DSA at greater intervals (often at 1 or 5 years postop)<sup>8,29,56</sup>.

# CONCLUSIONS

While pediatric AVMs are potentially devastating lesions,

the rapid evolution of radiographic, endovascular, and surgical advances have substantially improved the prognosis of affected children. Critical to this ongoing progress is the need for collaboration across disciplines and leveraging talent and innovation by fostering the development of high-volume centers of excellence. As a surgeon, the most important decision is whether to operate or not. Maximize the odds for success by formulating a detailed surgical plan and fully engaging the entire operative team. In experienced hands, outcomes for pediatric AVMs can be excellent but require attentive long-term follow-up to ensure the durability of cure.

# **AUTHORS' DECLARATION**

#### **Conflicts of interest**

No potential conflict of interest relevant to this article was reported.

#### Informed consent

This type of study does not require informed consent.

#### Author contributions

Conceptualization : ERS; Data curation : ERS, APS; Writing - original draft : APS; Writing - review & editing : ERS, APS

#### Data sharing

None

#### Preprint

None

## ORCID

Alfred Pokmeng Seehttps://orcid.org/0000-0003-3634-4692Edward R. Smithhttps://orcid.org/0000-0002-6317-8450

# References

 Abla AA, Rutledge WC, Seymour ZA, Guo D, Kim H, Gupta N, et al. : A treatment paradigm for high-grade brain arteriovenous malformations: volume-staged radiosurgical downgrading followed by microsurgical resection. J Neurosurg 122 : 419-432, 2015

#### J Korean Neurosurg Soc 67 | May 2024

- Aboukaïs R, Vinchon M, Quidet M, Bourgeois P, Leclerc X, Lejeune JP : Reappearance of arteriovenous malformations after complete resection of ruptured arteriovenous malformations: true recurrence or falsenegative early postoperative imaging result? J Neurosurg 126 : 1088-1093, 2017
- Adil MM, Qureshi AI, Beslow LA, Malik AA, Jordan LC : Factors associated with increased in-hospital mortality among children with intracerebral hemorrhage. J Child Neurol 30 : 1024-1028, 2015
- Al-Jarallah A, Al-Rifai MT, Riela AR, Roach ES : Nontraumatic brain hemorrhage in children: etiology and presentation. J Child Neurol 15 : 284-289, 2000
- Altschuler E, Lunsford LD, Kondziolka D, Wu A, Maitz AH, Sclabassi R, et al. : Radiobiologic models for radiosurgery. Neurosurg Clin N Am 3 : 61-77, 1992
- Andrade-Souza YM, Zadeh G, Ramani M, Scora D, Tsao MN, Schwartz ML : Testing the radiosurgery-based arteriovenous malformation score and the modified Spetzler-Martin grading system to predict radiosurgical outcome. J Neurosurg 103: 642-648, 2005
- Beslow LA, Licht DJ, Smith SE, Storm PB, Heuer GG, Zimmerman RA, et al. : Predictors of outcome in childhood intracerebral hemorrhage: a prospective consecutive cohort study. Stroke 41 : 313-318, 2010
- Blauwblomme T, Bourgeois M, Meyer P, Puget S, Di Rocco F, Boddaert N, et al. : Long-term outcome of 106 consecutive pediatric ruptured brain arteriovenous malformations after combined treatment. Stroke 45 : 1664-1671, 2014
- Boon LM, Mulliken JB, Vikkula M : RASA1: variable phenotype with capillary and arteriovenous malformations. Curr Opin Genet Dev 15 : 265-269, 2005
- Börcek AÖ, Emmez H, Akkan KM, Öcal Ö, Kurt G, Aykol S, et al. : Gamma Knife radiosurgery for arteriovenous malformations in pediatric patients. Childs Nerv Syst 30 : 1485-1492, 2014
- Broderick J, Talbot GT, Prenger E, Leach A, Brott T : Stroke in children within a major metropolitan area: the surprising importance of intracerebral hemorrhage. J Child Neurol 8 : 250-255, 1993
- Brown RD Jr, Wiebers DO, Torner JC, O'Fallon WM : Incidence and prevalence of intracranial vascular malformations in Olmsted County, Minnesota, 1965 to 1992. Neurology 46: 949-952, 1996
- Celli P, Ferrante L, Palma L, Cavedon G : Cerebral arteriovenous malformations in children. Clinical features and outcome of treatment in children and in adults. Surg Neurol 22: 43-49, 1984
- D'Aliberti G, Talamonti G, Versari PP, Todaro C, Bizzozero L, Arena O, et al. : Comparison of pediatric and adult cerebral arteriovenous malformations. J Neurosurg Sci 41 : 331-336, 1997
- Dawson RC 3rd, Tarr RW, Hecht ST, Jungreis CA, Lunsford LD, Coffey R, et al.: Treatment of arteriovenous malformations of the brain with combined embolization and stereotactic radiosurgery: results after 1 and 2 years. AJNR Am J Neuroradiol 11: 857-864, 1990
- Di Rocco C, Tamburrini G, Rollo M : Cerebral arteriovenous malformations in children. Acta Neurochir (Wien) 142 : 145-156; discussion 156-158, 2000
- 17. Ding D, Starke RM, Kano H, Mathieu D, Huang PP, Feliciano C, et al. :

International multicenter cohort study of pediatric brain arteriovenous malformations. Part 1: predictors of hemorrhagic presentation. J Neurosurg Pediatr 19: 127-135, 2017

- Dumont TM, Kan P, Snyder KV, Hopkins LN, Siddiqui AH, Levy EI : A proposed grading system for endovascular treatment of cerebral arteriovenous malformations: Buffalo score. Surg Neurol Int 6 : 3, 2015
- Elhadi AM, Zabramski JM, Almefty KK, Mendes GA, Nakaji P, McDougall CG, et al. : Spontaneous subarachnoid hemorrhage of unknown origin: hospital course and long-term clinical and angiographic follow-up. J Neurosurg 122 : 663-670, 2015
- Ellis MJ, Armstrong D, Dirks PB : Large vascular malformation in a child presenting with vascular steal phenomenon managed with pial synangiosis. J Neurosurg Pediatr 7: 15-21, 2011
- Ellis MJ, Armstrong D, Vachhrajani S, Kulkarni AV, Dirks PB, Drake JM, et al. : Angioarchitectural features associated with hemorrhagic presentation in pediatric cerebral arteriovenous malformations. J Neurointerv Surg 5: 191-195, 2013
- Feliciano CE, de León-Berra R, Hernández-Gaitán MS, Rodríguez-Mercado R : A proposal for a new arteriovenous malformation grading scale for neuroendovascular procedures and literature review. P R Health Sci J 29 : 117-120, 2010
- Ferriero DM, Fullerton HJ, Bernard TJ, Billinghurst L, Daniels SR, DeBaun MR, et al. : Management of stroke in neonates and children: a scientific statement from the American Heart Association/American Stroke Association. Stroke 50 : e51-e96, 2019
- Fullerton HJ, Achrol AS, Johnston SC, McCulloch CE, Higashida RT, Lawton MT, et al. : Long-term hemorrhage risk in children versus adults with brain arteriovenous malformations. Stroke 36: 2099-2104, 2005
- Gold JJ, Crawford JR : Acute hemiparesis in a child as a presenting symptom of hemispheric cerebral proliferative angiopathy. Case Rep Neurol Med 2013 : 920859, 2013
- Goss JA, Huang AY, Smith E, Konczyk DJ, Smits PJ, Sudduth CL, et al. : Somatic mutations in intracranial arteriovenous malformations. PLoS One 14 : e0226852, 2019
- Graf CJ, Perret GE, Torner JC : Bleeding from cerebral arteriovenous malformations as part of their natural history. J Neurosurg 58 : 331-337, 1983
- Gross BA, Scott RM, Smith ER : Management of brain arteriovenous malformations. Lancet 383 : 1635, 2014
- Gross BA, Storey A, Orbach DB, Scott RM, Smith ER : Microsurgical treatment of arteriovenous malformations in pediatric patients: the Boston Children's Hospital experience. J Neurosurg Pediatr 15 : 71-77, 2015
- Gupta R, Adeeb N, Moore JM, Motiei-Langroudi R, Griessenauer CJ, Patel AS, et al. : Validity assessment of grading scales predicting complications from embolization of cerebral arteriovenous malformations. Clin Neurol Neurosurg 151 : 102-107, 2016
- Hamilton MG, Spetzler RF : The prospective application of a grading system for arteriovenous malformations. Neurosurgery 34 : 2-6; discussion 6-7, 1994
- 32. Heros RC, Korosue K, Diebold PM : Surgical excision of cerebral arte-

riovenous malformations: late results. **Neurosurgery 26 :** 570-577; discussion 577-578, 1990

- Hoh BL, Chapman PH, Loeffler JS, Carter BS, Ogilvy CS : Results of multimodality treatment for 141 patients with brain arteriovenous malformations and seizures: factors associated with seizure incidence and seizure outcomes. Neurosurgery 51 : 303-309; discussion 309-311, 2002
- Humphreys RP, Hoffman HJ, Drake JM, Rutka JT : Choices in the 1990s for the management of pediatric cerebral arteriovenous malformations.
  Pediatr Neurosurg 25 : 277-285, 1996
- Itoyama Y, Uemura S, Ushio Y, Kuratsu J, Nonaka N, Wada H, et al. : Natural course of unoperated intracranial arteriovenous malformations: study of 50 cases. J Neurosurg 71: 805-809, 1989
- Jessurun GA, Kamphuis DJ, van der Zande FH, Nossent JC : Cerebral arteriovenous malformations in The Netherlands Antilles. High prevalence of hereditary hemorrhagic telangiectasia-related single and multiple cerebral arteriovenous malformations. Clin Neurol Neurosurg 95: 193-198, 1993
- Jin H, Jiang Y, Ge H, Luo J, Li C, Wu H, et al. : Comparison of grading scales regarding perioperative complications and clinical outcomes of brain arteriovenous malformations after endovascular therapy-multicenter study. World Neurosurg 106 : 394-401, 2017
- Jomin M, Lesoin F, Lozes G : Prognosis for arteriovenous malformations of the brain in adults based on 150 cases. Surg Neurol 23 : 362-366, 1985
- Jordan LC, Kleinman JT, Hillis AE : Intracerebral hemorrhage volume predicts poor neurologic outcome in children. Stroke 40 : 1666-1671, 2009
- Kader A, Goodrich JT, Sonstein WJ, Stein BM, Carmel PW, Michelsen WJ: Recurrent cerebral arteriovenous malformations after negative postoperative angiograms. J Neurosurg 85: 14-18, 1996
- Kahl W, Kessel G, Schwarz M, Voth D : Arterio-venous malformations in childhood: clinical presentation, results after operative treatment and long-term follow-up. Neurosurg Rev 12 : 165-171, 1989
- Kahle KT, Duran D, Smith ER : Increasing precision in the management of pediatric neurosurgical cerebrovascular diseases with molecular genetics. J Neurosurg Pediatr 31: 228-237, 2023
- Kiriş T, Sencer A, Sahinbaş M, Sencer S, Imer M, Izgi N : Surgical results in pediatric Spetzler-Martin grades I-III intracranial arteriovenous malformations. Childs Nerv Syst 21: 69-74; discussion 75-76, 2005
- Lang SS, Beslow LA, Bailey RL, Vossough A, Ekstrom J, Heuer GG, et al. : Follow-up imaging to detect recurrence of surgically treated pediatric arteriovenous malformations. J Neurosurg Pediatr 9: 497-504, 2012
- 45. Lasjaunias P : Vascular Diseases in Neonates, Infants and Children. Berlin : Springer Verlag, 1997
- Lasjaunias PL, Landrieu P, Rodesch G, Alvarez H, Ozanne A, Holmin S, et al. : Cerebral proliferative angiopathy: clinical and angiographic description of an entity different from cerebral AVMs. **Stroke 39 :** 878-885, 2008
- Lawton MT; UCSF Brain Arteriovenous Malformation Study Project : Spetzler-Martin grade III arteriovenous malformations: surgical results

and a modification of the grading scale. **Neurosurgery 52 :** 740-748; discussion 748-749, 2003

- Lawton MT, Kim H, McCulloch CE, Mikhak B, Young WL : A supplementary grading scale for selecting patients with brain arteriovenous malformations for surgery. Neurosurgery 66 : 702-713; discussion 713, 2010
- Lee BB, Do YS, Yakes W, Kim DI, Mattassi R, Hyon WS : Management of arteriovenous malformations: a multidisciplinary approach. J Vasc Surg 39: 590-600, 2004
- Lin N, Smith ER, Scott RM, Orbach DB : Safety of neuroangiography and embolization in children: complication analysis of 697 consecutive procedures in 394 patients. J Neurosurg Pediatr 16: 432-438, 2015
- Liu J, Wang D, Lei C, Xiong Y, Yuan R, Hao Z, et al. : Etiology, clinical characteristics and prognosis of spontaneous intracerebral hemorrhage in children: a prospective cohort study in China. J Neurol Sci 358 : 367-370, 2015
- Lopes DK, Moftakhar R, Straus D, Munich SA, Chaus F, Kaszuba MC : Arteriovenous malformation embocure score: AVMES. J Neurointerv Surg 8: 685-691, 2016
- 53. Maher CO, Scott RM : Linear vein-based arteriovenous malformations in children. J Neurosurg Pediatr 4 : 12-16, 2009
- Mohr JP, Parides MK, Stapf C, Moquete E, Moy CS, Overbey JR, et al. : Medical management with or without interventional therapy for unruptured brain arteriovenous malformations (ARUBA): a multicentre, nonblinded, randomised trial. Lancet 383 : 614-621, 2014
- Morgan MK, Rochford AM, Tsahtsarlis A, Little N, Faulder KC : Surgical risks associated with the management of grade I and II brain arteriovenous malformations. Neurosurgery 54 : 832-837; discussion 837-839, 2004
- Morgenstern PF, Hoffman CE, Kocharian G, Singh R, Stieg PE, Souweidane MM : Postoperative imaging for detection of recurrent arteriovenous malformations in children. J Neurosurg Pediatr 17 : 134-140, 2015
- 57. Newton TH, Cronqvist S : Involvement of dural arteries in intracranial arteriovenous malformations. **Radiology 93 :** 1071-1078, 1969
- Ogilvy CS, Stieg PE, Awad I, Brown RD Jr, Kondziolka D, Rosenwasser R, et al. : Recommendations for the management of intracranial arteriovenous malformations: a statement for healthcare professionals from a special writing group of the Stroke Council, American Stroke Association. Circulation 103 : 2644-2657, 2001
- Olivecrona H, Riives J : Arteriovenous aneurysms of the brain, their diagnosis and treatment. Arch Neurol Psychiatry 59 : 567-603, 1948
- Orbach DB, Stamoulis C, Strauss KJ, Manchester J, Smith ER, Scott RM, et al. : Neurointerventions in children: radiation exposure and its import. AJNR Am J Neuroradiol 35 : 650-656, 2014
- Pollock BE : Development and testing of a radiosurgery-based arteriovenous malformation grading system. Prog Neurol Surg 27 : 58-66, 2013
- 62. Pollock BE, Flickinger JC : A proposed radiosurgery-based grading system for arteriovenous malformations. J Neurosurg 96 : 79-85, 2002
- Pollock BE, Flickinger JC : Modification of the radiosurgery-based arteriovenous malformation grading system. Neurosurgery 63 : 239-243;

discussion 243, 2008

- Pott M, Huber M, Assheuer J, Bewermeyer H : Comparison of MRI, CT and angiography in cerebral arteriovenous malformations. Bildgebung 59: 98-102, 1992
- Pulli B, Stapleton CJ, Walcott BP, Koch MJ, Raymond SB, Leslie-Mazwi TM, et al. : Comparison of predictive grading systems for procedural risk in endovascular treatment of brain arteriovenous malformations: analysis of 104 consecutive patients. J Neurosurg 133 : 342-350, 2019
- Rangwala SD, Albanese JS, Slingerland AL, Papadakis JE, Weber DS, Smith ER, et al. : External validation of the R2eD AVM scoring system to assess rupture risk in pediatric AVM patients. J Neurosurg Pediatr 31 : 469-475, 2023
- Ravindra VM, Karsy M, Lanpher A, Bollo RJ, Griauzde J, Scott RM, et al. : A national analysis of 9655 pediatric cerebrovascular malformations: effect of hospital volume on outcomes. J Neurosurg Pediat 24 : 397-406, 2019
- Rieger J, Hosten N, Neumann K, Langer R, Molsen P, Lanksch WR, et al. : Initial clinical experience with spiral CT and 3D arterial reconstruction in intracranial aneurysms and arteriovenous malformations. Neuroradiology 38 : 245-251, 1996
- See AP, Mohammaden MH, Rizko M, Stapleton CJ, Amin-Hanjani S, Charbel FT, et al. : Morbidity and mortality associated with sequential flow reduction embolization technique of cerebral arteriovenous malformations using n-butyl cyanoacrylate. J Neurointerv Surg 13: 237-241, 2021
- Seymour ZA, Sneed PK, Gupta N, Lawton MT, Molinaro AM, Young W, et al. : Volume-staged radiosurgery for large arteriovenous malformations: an evolving paradigm. J Neurosurg 124 : 163-174, 2016
- Spetzler RF, Martin NA : A proposed grading system for arteriovenous malformations. J Neurosurg 65: 476-483, 1986
- 72. Spetzler RF, Ponce FA : A 3-tier classification of cerebral arteriovenous malformations. Clinical article. J Neurosurg 114 : 842-849, 2011
- 73. Starke RM, Ding D, Kano H, Mathieu D, Huang PP, Feliciano C, et al. :

International multicenter cohort study of pediatric brain arteriovenous malformations. Part 2: outcomes after stereotactic radiosurgery. J Neurosurg Pediatr 19: 136-148, 2017

- Starke RM, Yen CP, Ding D, Sheehan JP : A practical grading scale for predicting outcome after radiosurgery for arteriovenous malformations: analysis of 1012 treated patients. J Neurosurg 119 : 981-987, 2013
- 75. Tan CL, Li DT, Shen SB : Detection of brain vascular diseases with CT angiography. Hunan Yi Ke Da Xue Xue Bao 26 : 460-462, 2001
- Ter Brugge K, Lasjaunias P, Chiu M, Flodmark O, Chuang S, Burrows P : Pediatric surgical neuroangiography. A multicentre approach. Acta Radiol Suppl 369 : 692-693, 1986
- Thiex R, Mulliken JB, Revencu N, Boon LM, Burrows PE, Cordisco M, et al.: A novel association between RASA1 mutations and spinal arteriovenous anomalies. AJNR Am J Neuroradiol 31: 775-779, 2010
- Wegner RE, Oysul K, Pollock BE, Sirin S, Kondziolka D, Niranjan A, et al. : A modified radiosurgery-based arteriovenous malformation grading scale and its correlation with outcomes. Int J Radiat Oncol Biol Phys 79 : 1147-1150, 2011
- Weinstock P, Prabhu SP, Flynn K, Orbach DB, Smith E : Optimizing cerebrovascular surgical and endovascular procedures in children via personalized 3D printing. J Neurosurg Pediatr 16: 584-589, 2015
- Wilkins RH : Natural history of intracranial vascular malformations: a review. Neurosurgery 16: 421-430, 1985
- Yeung R, Ahmad T, Aviv RI, de Tilly LN, Fox AJ, Symons SP : Comparison of CTA to DSA in determining the etiology of spontaneous ICH. Can J Neurol Sci 36 : 176-180, 2009
- Young WL, Pile-Spellman J : Anesthetic considerations for interventional neuroradiology. Anesthesiology 80 : 427-456, 1994
- Young WL, Pile-Spellman J, Prohovnik I, Kader A, Stein BM : Evidence for adaptive autoregulatory displacement in hypotensive cortical territories adjacent to arteriovenous malformations. Columbia University AVM study project. Neurosurgery 34 : 601-610; discussion 610-611, 1994