

# State of the Art Review

( Check for updates



 Received:
 Dec 9, 2022

 Revised:
 Mar 14, 2023

 Accepted:
 Apr 5, 2023

 Published online:
 May 3, 2023

#### Correspondence to

#### Jeong-Wook Seo, MD, PhD

Department of Pathology, Incheon Sejong Hospital, 20, Gyeyangmunhwa-ro, Gyeyanggu, Incheon 21080, Korea. Email: jwseo@snu.ac.kr

# **Copyright** © 2023. The Korean Society of Cardiology

This is an Open Access article distributed under the terms of the Creative Commons Attribution Non-Commercial License (https:// creativecommons.org/licenses/by-nc/4.0) which permits unrestricted noncommercial use, distribution, and reproduction in any medium, provided the original work is properly cited.

### ORCID iDs

Jiwon Koh D https://orcid.org/0000-0002-7687-6477 Hyun Keun Chee D https://orcid.org/0000-0001-7041-352X Kyung-Hee Kim D https://orcid.org/0000-0003-0708-8685 In-Seok Jeong D https://orcid.org/0000-0002-2249-0667 Jung-Sun Kim D https://orcid.org/0000-0002-7221-2737 Chang-Ha Lee D https://orcid.org/0000-0002-8401-7971 Jeong-Wook Seo D https://orcid.org/0000-0003-0242-1805

# Historical Review and Future of Cardiac Xenotransplantation

Jiwon Koh (b, MD, PhD<sup>1</sup>, Hyun Keun Chee (b, MD, PhD<sup>2</sup>, Kyung-Hee Kim (b, MD, PhD<sup>3</sup>, In-Seok Jeong (b, MD, PhD<sup>4</sup>, Jung-Sun Kim (b, MD, PhD<sup>5</sup>, Chang-Ha Lee (b, MD, PhD<sup>6</sup>, and Jeong-Wook Seo (b, MD, PhD<sup>7</sup>)

<sup>1</sup>Department of Pathology, Seoul National University Hospital, Seoul National University College of Medicine, Seoul, Korea <sup>2</sup>Department of Thoracic and Cardiovascular Surgery, Konkuk University Medical Center, Konkuk University School of Medicine, Seoul, Korea <sup>3</sup>Division of Cardiology, Incheon Sejong Hospital, Incheon, Korea <sup>4</sup>Department of Thoracic and Cardiovascular Surgery, Chonnam National University Hospital and Medical

School, Gwangju, Korea <sup>5</sup>Department of Pathology and Translational Genomics, Sungkyunkwan University School of Medicine, Samsung Medical Center, Seoul, Korea

<sup>6</sup>Department of Thoracic and Cardiovascular Surgery, Bucheon Sejong Hospital, Bucheon, Korea <sup>7</sup>Department of Pathology, Incheon Sejong Hospital, Incheon, Korea

# **AUTHOR'S SUMMARY**

On January 7th, 2022, a historical event of pig-to-human cardiac xenotransplantation was performed using genetically engineered porcine xenograft and co-stimulation blockadebased immunosuppression. Though the patient developed xenograft failure and succumbed to death on post-operative day 60, this event shed light on the cumulative effect of scientists and physicians who worked hard to unveil the underlying immunobiology of cross-species organ transplantation. In this review, we will summarize major advances along the history of cardiac xenotransplantation, current status in Korea, and remaining challenges.

# ABSTRACT

Along with the development of immunosuppressive drugs, major advances on xenotransplantation were achieved by understanding the immunobiology of xenograft rejection. Most importantly, three predominant carbohydrate antigens on porcine endothelial cells were key elements provoking hyperacute rejection: α1,3-galactose, SDa blood group antigen, and N-glycolylneuraminic acid. Preformed antibodies binding to the porcine major xenoantigen causes complement activation and endothelial cell activation, leading to xenograft injury and intravascular thrombosis. Recent advances in genetic engineering enabled knock-outs of these major xenoantigens, thus producing xenografts with less hyperacute rejection rates. Another milestone in the history of xenotransplantation was the development of co-stimulation blockaded strategy. Unlike allotransplantation, xenotransplantation requires blockade of CD40-CD40L pathway to prevent T-cell dependent B-cell activation and antibody production. In 2010s, advanced genetic engineering of xenograft by inducing the expression of multiple human transgenes became available. So-called 'multi-gene' xenografts expressing human transgenes such as thrombomodulin and endothelial protein C receptor were introduced, which resulted in the reduction of thrombotic events and improvement of xenograft survival. Still, there are many limitations to

#### Funding

The author(s) received no financial support for the research, authorship, and/or publication of this article.

#### Conflict of Interest

The authors have no financial conflicts of interest

#### **Data Sharing Statement**

The data generated in this study is available from the corresponding author(s) upon reasonable request.

#### Author Contributions

Conceptualization: Koh J, Seo JW; Data curation: Koh J, Chee HK, Kim KH, Jeong IS, Kim JS, Lee CH, Seo JW; Formal analysis: Koh J, Chee HK, Kim KH, Jeong IS, Kim JS, Lee CH; Supervision: Seo JW; Visualization: Koh J; Writing - original draft: Koh J, Chee HK, Kim KH, Jeong IS, Kim JS, Lee CH, Seo JW; Writing - review & editing: Koh J, Chee HK, Kim KH, Jeong IS, Kim JS, Lee CH, Seo JW.

clinical translation of cardiac xenotransplantation. Along with technical challenges, zoonotic infection and physiological discordances are major obstacles. Social barriers including healthcare costs also need to be addressed. Although there are several remaining obstacles to overcome, xenotransplantation would surely become the novel option for millions of patients with end-stage heart failure who have limited options to traditional therapeutics.

Keywords: Xenotransplantation; Genetic engineering; Rejection; Immunosuppressant

# INTRODUCTION

Xenotransplantation refers to transplantation of tissues or organs between different species.<sup>1)</sup> On January 7th, 2022, a historical event of pig-to-human cardiac xenotransplantation was performed using genetically engineered porcine xenograft and co-stimulation blockadebased immunosuppression.<sup>2)</sup> Though the patient developed xenograft failure and succumbed to death on post-operative day  $60^{2}$ , this event shed light on the cumulative effect of scientists and physicians who worked hard to unveil the underlying immunobiology of cross-species organ transplantation.

In this review, we aimed to summarize the historical landmarks of cardiac transplantation (Figure 1, Table 1), to discuss current understandings on the immunobiology of xenotransplantation, and to assess the current limitations to clinical translation.

# **HISTORY OF CARDIAC TRANSPLANTATION**

### Early days before modern understanding of transplantation

The first cardiac transplantation was a xenotransplantation using chimpanzee heart into a 68-year-old male with a long history of hypertensive cardiovascular disease, which took place on January 23, 1964 by Dr. Hardy.<sup>3)</sup> The chimpanzee heart was too small to handle the large venous return and support the circulation, therefore, this innovative movement lasted for 90 minutes. The first heart allotransplantation was performed three years later in Cape Town,

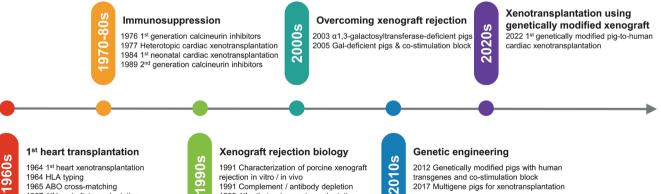

1964 1st heart xenotransplantation 1964 HLA typing 1965 ABO cross-matching 1967 1st heart allotransplantation 1967 1st neonatal allotransplantation

rejection in vitro / in vivo 1991 Complement / antibody depletion 1998 1st orthotropic xenotransplantation using DAF-transgenic pigs

2012 Genetically modified pigs with human transgenes and co-stimulation block

2017 Multigene pigs for xenotransplantation

Figure 1. Historical landmarks of cardiac xenotransplantation.

History of cardiac xenotransplantation rooted from the 1960s, and cumulating advances on immunosuppressive strategies, cross-species rejection biology, and genetic engineering provided solid grounds for the modern history of heart xenotransplantation. DAF = decay accelerating factor; Gal =  $\alpha$ 1,3-galactose; HLA = human leukocyte antigen.

#### **History of Cardiac Xenotransplantation**

Table 1. Key events throughout the history of cardiac xenotransplantation

Year	Summary	
1964	First cardiac xenotransplantation (chimpanzee-to-human) <sup>3)</sup>	
1964	HLA typing technology <sup>4)</sup>	
1965	ABO cross-matching technology <sup>5)</sup>	
1967	T-cell depletion using anti-thymocyte globulin <sup>6)</sup>	
1967	First cardiac allotransplantation <sup>7)</sup>	
1967	First cardiac allotransplantation in neonate®	
1976	Discovery of cyclosporine <sup>9)10)</sup>	
1982	Use of cyclosporine after heart allotransplantation <sup>11)</sup>	
1984	First neonatal cardiac xenotransplantation (baboon-to-human; "Baby Fae") <sup>12)</sup>	
1987	Discovery of tacrolimus <sup>14)</sup>	
1991	Use of tacrolimus in heart allotransplantation <sup>15)</sup>	
1991	Detailed description of mechanism of cross-species transplantation rejection <sup>16)</sup>	
1995	First genetic engineering to combat hyperacute rejection <sup>17)</sup>	
1998	First orthotopic cardiac xenotransplantation using transgenic human CD55 expressing xenograft (pig-to-baboon) <sup>18)</sup>	
2003	Production of $\alpha$ 1,3-galactosyltransferase-deficient pigs <sup>19)</sup>	
2005	Xenotransplantation using $lpha 1$ ,3-galactosyltransferase-deficient pigs and CD40-CD40L costimulation blockade (pig-to-baboon) $^{20}$	
2016	Heterotopic cardiac xenotransplantation using TKO pig with transgenic expression of human CD46 and human thrombomodulin along with anti-CD40 antibody: graft survival up to 945 days (pig-to-baboon) <sup>21)</sup>	
2017	Production of inactivated porcine endogenous retrovirus pigs <sup>22)</sup>	
2018	Introduction of non-ischemic continuous preservation of porcine xenograft to overcome perioperative cardiac xenograft dysfunction in orthotopic heart xenotransplantation (pig-to-baboon): graft survival up to 195 days <sup>22)</sup>	
2021	Introduction of growth hormone receptor knockout to prevent post-transplantation xenograft overgrowth (pig-to-baboon) <sup>23)</sup>	
2022	Orthotopic xenotransplantation using multigene edited pigs: graft survival up to 264 days (pig-to-baboon) <sup>24)</sup>	
2022	First porcine-to-human cardiac xenotransplantation using 10 gene modified source $^{2)}$	

HLA = human leukocyte antigen; TKO = triple knock out.

South Africa. On December 3, 1967, historical surgery was performed by Dr. Barnard,<sup>7)</sup> and the 54-year-old male patient survived for 18 days. However, lack of immunosuppression and knowledge on allograft immunology resulted in rapid deterioration, and the patient was succumb to death. Another cardiac allotransplantation took place in Brooklyn, New York, 3 days after Dr. Barnard's adventure; this was the 1st allotransplantation performed in a cyanotic infant, and the patient died 6 and a half hours postoperatively in severe metabolic and respiratory acidosis.<sup>8)</sup>

Along with endeavors of cardiac surgeons of the 1960s, the period of time was also noted for milestone discoveries on ABO compatibility, human leukocyte antigen (HLA) typing,<sup>4)</sup> and immunosuppressive agents. Especially, understanding of ABO compatibility and cross-matching resulted in an improved early clinical outcome of renal transplantation.<sup>5)</sup> Moreover, after the clinical introduction of 6-mercaptopurine,<sup>25)</sup> azathioprine was developed and was proved to have a superior impact on the survival of organ graft in animal models.<sup>26)</sup> Introduction of lymphodepletion using antilymphoid products (nowadays antithymocyte globulin; ATG) further aided in prolongation of canine renal allograft survival.<sup>6)</sup>

The remarkable discovery of the first generation calcineurin inhibitor (cyclosporine) was a game changer<sup>9]10]</sup> in the history of cardiac transplantation. By the year of 1982, it was proved that the use of cyclosporine with low-dose steroid is superior to azathioprine and high-dose steroid, in the means of not only early morbid rejection of allotransplanted heart but also infectious complications.<sup>11</sup>

# The legendary challenge - "Baby Fae" and the first success

On the grounds of medical achievements in 1960s and 1970s, the first cardiac xenotransplantation of baboon heart in a neonate born with hypoplastic left heart syndrome

(HLHS) took place on October 26, 1984.<sup>12)</sup> The infant's blood type was O, Rh+, which is a very rare phenotype among baboons.<sup>27)</sup> Pretransplant immunologic testing including lymphocytotoxic crossmatching and mixed lymphocyte cultures showed that the infant's serum was compatible and was predicted to be a weak responder to xenogeneic lymphocytes. The infant survived for 20 days, becoming the icon of organ xenotransplantation, named as "Baby Fae". However, the patient ultimately succumbed to humoral factors refractory to cyclosporine-based immunosuppression. Postmortem examination of xenograft showed microvascular occlusions and interstitial hemorrhage, supporting the contribution of humoral rejection.<sup>13)</sup>

Meanwhile, another historic heart allotransplantation took place a year after "Baby Fae". The recipient was a male infant born with HLHS, and orthotropic heart allotransplantation was performed using the heart from a brain-dead, ABO compatible infant on November 20, 1985.<sup>28)</sup> Histocompatibility testing demonstrated compatible lymphocytotoxic crossmatching, and immunosuppression using cyclosporine, azathioprine and prednisone followed. The patient – also known as "Baby Moses" – grew up to be a healthy adult and is still living today.

# MODERN-DAY UNDERSTANDING OF XENOTRANSPLANT REJECTION AND OVERCOMING STRATEGIES

Critical breakthrough on cardiac xenotransplantation was achieved by enhanced understanding on the immunobiology of xenograft rejection, novel immunosuppressive drugs, and utilization of advanced genetic engineering (**Figure 2**). In this section, we will discuss the key obstacles and means to overcome them (**Table 2**).

# **Overcoming hyperacute rejection**

Hyperacute rejection occurs immediately after transplantation, and the culprit factor of this rejection is the natural, preformed antibody in human serum against carbohydrate antigens on xenogeneic endothelial cells.<sup>29)</sup> The major carbohydrates of porcine endothelial cells are three xenoantigens:  $\alpha$ 1,3-galactose (Gal),<sup>30)</sup> SDa blood group antigen (SDa), and N-glycolylneuraminic acid (Neu5Gc).<sup>31)32)</sup> Following the binding of natural antibodies into these xenoantigens, human complement activation ensues,<sup>16)</sup> resulting in endothelial cell activation, intravascular thrombosis, and eventually leading to xenograft injury. Histopathologic features of hyperacute rejection includes intravascular thrombosis, interstitial hemorrhage and myocyte death.<sup>33)</sup>

This antibody-mediated rejection represents inherent immunologic barriers of crossspecies transplantation. Endeavors to overcome this obstacle had started as early as 1990s and accelerated by rapid development of novel gene editing technologies including zinc finger nuclease,<sup>34</sup> transcription activator-like effector nucleases,<sup>35</sup> and clustered regularly interspaced short palindromic repeats (CRISPR).<sup>36)37</sup>

Considering the 3 predominant porcine xenoantigens (Gal, SDa, and Neu5Gc) are produced by  $\alpha$ 1,3-galactosyltransferase (GGTA1),  $\beta$ 1,4-N-acetylgalactosyltransferase ( $\beta$ 4GalNT2), and N-acetylneuraminic acid hydroxylase (CMAH) respectively, efforts were taken to eliminate these enzymes from the potential xenograft animal models using gene editing technologies. First effort was taken in 2003, producing GGAT1 deficient pigs,<sup>19)20)</sup> and subsequent pig-tobaboon renal xenograft experiments using GGAT1-knock out donors resulted in prolonged

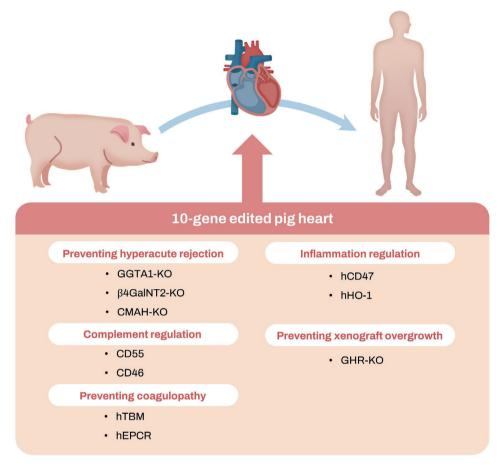

**Figure 2.** Schematic illustration of the genetically engineered cardiac xenograft. Four genes were knocked out and six human genes were knocked in to produce the genetically engineered cardiac xenograft. This model has overcome major obstacles including hyperacute xenograft rejection and xenograft overgrowth, and proper regulation of complement pathway, coagulation cascade, and inflammatory further aided in the prolonged xenograft survival.

#### Table 2. Key obstacles of cross-species heart transplantation and solutions

Obstacles and mechanism	Solution
Hyperacute rejection	
Porcine carbohydrate antigens	- Knock-out of responsible enzymes: GGTA1, $eta$ 4GalNT2, and CMAH
Complement cascade	- Transgenic expression of human CD55 (DAF) and CD46 (membrane cofactor protein)
Coagulation abnormality	- Transgenic expression of human TBM and EPCR
Antibody mediated rejection	
T-cell dependent antibody production by activated B-cells	- CD40-CD40L co-stimulation blockade using anti-CD40 antibody
Cellular rejection	
B-cell and T-cell activation	- B- and T-cell depletion at induction
	- Immunosuppressant
Macrophage activation	- Transgenic expression of human CD47
Post-transplantation management	
Perioperative cardiac xenograft dysfunction	- Non-ischemic continuous preservation
Post-transplantation xenograft growth	- Strict blood pressure control
	- Early steroid tapering
	- mTOR inhibitor administration
	- Growth hormone receptor knockout
Zoonotic viral transmission	
PERV	- PERV polymerase knockout pigs

 $CMAH = N-acetylneuraminic acid hydroxylase; DAF = decay accelerating factor; EPCR = endothelial protein C receptor; GGTA1 = \alpha1,3-galactosyltransferase; PERV = porcine endogenous retrovirus; mTOR = mammalian target of rapamycin; TBM = thrombomodulin; <math>\beta4GalNT2 = \beta1,4-N-acetylgalactosyltransferase.$ 

survival of up to 83 days.<sup>38)</sup> Additional knock out of other major porcine carbohydrate ensued, producing triple knock out (TKO) pig models which lacks GGTA1/β4GalNT2/CMAH genes.<sup>39)</sup>

Meanwhile, different approaches were also taken by scientists to tackle the step after antibody binding to xenoantigens—the complement cascade. Complement activation and endothelial cell activation still occurred, even in the setting of TKO xenograft model, presumably due to residual antibody binding to minor xenoantigens or as a result of ischemic/reperfusion injury.<sup>40</sup> Classical pathway of complement activation starts with antibody binding to xenograft's endothelial cells and activation of C1 esterase by antibody's Fc portion; subsequent activation of C3 convertase results in the production of C3b which in turn activates C5 convertase, finally forming the membrane attack complex, which destroys endothelial cells.<sup>41</sup> Physiologically, human CD55 (decay accelerating factor; DAF) and CD46 (membrane cofactor protein) cleaves C3 and C5 convertase, thereby maintaining homeostasis. Therefore, to reduce complement-mediated xenograft injury, efforts were taken for transgenic expression of human CD55 and CD46 in pigs, which resulted in improved xenograft rejection-free survival in animal models.<sup>18)42-44</sup>

Beyond complement cascade, additional genetic engineering technologies were implemented to inhibit porcine endothelial cell activation itself. Under physiologic circumstances, whenever endothelial cell injury happens, heparin sulfate is released from the endothelial cells and human thrombomodulin (TBM) prevent thrombus formation in vivo by activating anticoagulant protein C.<sup>45)</sup> Endothelial protein C receptor (EPCR) on endothelial cells also augment activation of protein C. To mimic this physiological counterbalance system in the porcine xenograft,<sup>46)</sup> transgenic expression of human TBM and EPCR was tried, which resulted in significant augmentation of protein C, reduction of graft thrombosis, and prolongation of xenograft survival.<sup>47)48)</sup>

### **Overcoming antibody-mediated rejection**

After abrogation of risk for hyperacute rejection, major obstacle against successful xenotransplantation lies within the possibility of antibody-mediate rejection<sup>49</sup> which occurs within days to weeks after transplantation. This type of rejection is mediated by sensitized antibody-producing cells; antibody production occurs through recognition, processing and presentation of xenoantigens by antigen presenting cells (APCs) by means of major histocompatibility complex (MHC)-peptide complexes. Production of xenoantigen specific antibodies is done by interaction between B cells and CD4<sup>+</sup> helper T cells. Throughout this T-cell dependent antibody production by activated B-cells, CD40-CD40L signaling plays the most critical role;<sup>50/51</sup> CD40 is expressed on B cells and CD4<sup>+</sup> helper T cells express CD40L, and this interaction results in activation of B-cells and production of humoral antibody against the processed antigen.<sup>52</sup>

The importance of CD40-CD40L in xenotransplant immunobiology was highlighted by the experiences suggesting the immunosuppressive strategies used in allotransplantation (maintenance therapy using mycophenolate mofetil [MMF], tacrolimus,<sup>14</sup> and corticosteroid) were not enough to avoid xenograft.<sup>49)53)</sup> Instead, xenotransplantation requires blockade of CD40-CD40L pathway; preclinically, this blockade resulted in impaired B-cell activation by xenoantigens, immunoglobulin class switching and germinal center reaction.<sup>54</sup> Accordingly, blockade of CD40-CD40L co-stimulation using chimeric 2C10R4 anti-CD40 monoclonal antibody,<sup>21)</sup> along with MMF, B- and T-cell depletion, and complement depletion has resulted in a marked prolongation of xenograft survival, up to 945 days in a heterotopic xenograft model.<sup>55</sup>

### **Overcoming cellular rejection**

Cellular rejection is a T-cell mediated mechanism which occurs when processed xenoantigens by APCs are recognized by cognate receptors, followed by T-cell activation and tissue injury. Swine leukocyte antigen (SLA) is swine counterpart of MHC, and it is known that SLA can provoke and induce human T-cell proliferation, for there exists 70% sequence homology between SLA and HLA.<sup>39)56)57)</sup>

In addition to T-cells, macrophages also contribute to xenogenic graft rejection. Macrophage activation is physiologically controlled by the inhibitory interaction between signal-regulatory protein alpha (SIRPα) and CD47<sup>58</sup> (also known as 'do not eat me signal'); lack of CD47 on porcine endothelial cells can induce macrophage activation. To ameliorate the actions of macrophages, transgenic expression human CD47 xenografts is implemented in multigene animal models.<sup>24</sup>

# **RECENT SUCCESS AND REMAINING CHALLENGES**

### Porcine to baboon heterotopic cardiac xenotransplantation

In 2016, a significant improvement was reported in the history of cardiac xenotransplantation. Mohiuddin et al.<sup>55)</sup> reported that they heterotopically xenotransplanted the hearts from TKO pigs with transgenic expression of human CD46 and human TBM into baboons. Regarding immunosuppressive regimen, they used ATG and anti-CD20 before transplantation to deplete T- and B-cells, and anti-CD40 monoclonal antibody (clone 2C10R4) was also administered for co-stimulation blockade at induction phase. During the maintenance, anti-CD40 antibody, MMF, and corticosteroid administered.

A total of 5 baboons received porcine hearts and marked prolonged graft survivals (median 298 days and longest 945 days) were noted.<sup>55)</sup> Specifically, humoral rejection and systemic coagulopathy were significantly reduced, which was confirmed by graft biopsy. This success highlighted the key importance of TKO approach, transgenic complement regulation protein expression, and CD40-CD40L blockade in the prevention of xenorejection, paving the way for additional trials including life-supporting, orthotopic cardiac xenotransplantation.

### Porcine to baboon orthotopic cardiac xenotransplantation

Subsequent success in orthotopic cardiac xenotransplantation from porcine to baboon followed.<sup>22)24)</sup> Längin et al.<sup>22)</sup> used TKO pig model with human CD46 and TBM expression and preserved the graft into non-ischemic preservation with continuous perfusion (NICP) before implantation surgery. NICP was introduced to reduce a complication called perioperative cardiac xenograft dysfunction (PCXD), which will be described in detail later in this review. This approach using NICP resulted in consistent life-supporting function of orthotopic xenograft up to 195 days.<sup>22)</sup>

Another milestone success used a novel multigene modified pig. TKO model was used as backbone, and additional strategies were implemented<sup>24)59</sup>: transgenic expression of human CD46 and DAF for complement regulation, human TBM and EPCR for coagulation regulation, and human CD47, and hemeoxygenase 1 (HO-1) for inflammatory modulation. Moreover, knock out of growth hormone receptor (GHR) was also performed to control post-transplantation xenograft growth, which will be discussed later in this review. Immunosuppression was largely similar to the regimen previously used in heterotopic model<sup>55</sup>: B-, T-cell and complement depletion along with CD40-CD40L signaling blockade during the induction phase, and maintenance using anti-CD40 antibody, MMF, corticosteroids, and anti-inflammatory agents (interleukin-6 inhibitor and tumor necrosis factor  $\alpha$  inhibitor). This orthotopic multi-gene xenografts remained highly functional up to 264 days; however, post-transplantation xenograft growth was inevitable despite GHR knockout, still leaving additional challenges behind.<sup>24</sup>

### Porcine to non-human primate heterotopic cardiac xenotransplantation in Korea

The current research on the cardiac xenotransplantation in Korea will be summarized in 3 aspects. The first is the status of production and breeding of transgenic pigs to be used as donors of the xenotransplantation. The second will be in-vivo testing of the immunocompatibility of pig hearts and the final step would be orthotopic cardiac graft to check the physiologic and functional aspect of the graft heart.

The first part of the research was performed by the National Institute of Animal Science of Rural Development Administration and 2 companies, Optipharm Inc and Mgenplus. They produced various kinds of transgenic pigs for xenotransplantation and the current available transgenic pigs are listed in the review paper.<sup>60)</sup> Park and associates in 2019<sup>60)</sup> reviewed the history of the research on xenotransplantation in Korea and summarized the contribution of Xenotransplantation Research Center at the Seoul National University Hospital.

The second part of the research was on the heterotopic cardiac graft using porcine hearts to non-human primates. Lee et al.<sup>61</sup> started xenotransplantation in 2012 to place the pig heart to Cynomolgus monkey, heterotopically. The aorta of the pig heart was anastomosed to abdominal aorta and the pulmonary trunk of pig heart was connected to the inferior vena cava of the recipients such that the bold perfused coronary arteries through aorta drained to the coronary sinus, right atrial and ventricular chambers to the pulmonary trunk to drain back to the venous system of the monkey. The left ventricular chamber therefore was not used as a pump but the porcine myocardium was perfused by the monkey's blood. In their experiment 22 monkeys received genetically manipulated pigs' hearts. The genetic status of pigs was GGTA1 knockout (GalT KO) pigs and 6 of those pigs were additionally expressed with human CD46 or CD39 or CD73. The pigs weighed from 3 to 10 kg, with the hearts weighing 23 to 71 g. Recipients were Cynomolgus monkey, and their body weights were 3 to 7 kg. For transplantation, ABO blood types were matched. For the induction of immune suppression, ATG and rituximab were given preoperatively, followed by maintenance therapy with tacrolimus, mycophenolate mofetil and methylprednisone. Anti-CD154 monoclonal antibody as costimulation blockade and cobra venom factor to inhibit the complement activation were also used postoperatively. The mean graft survival has been  $16\pm16.27$  days and the longest survival was 60 days. The mean graft survival was significantly longer in cases since 2014. Double or triple genetic manipulated hearts exhibited significantly better survival (11.63±11.29 days in GalT KO pig; 30.83±20.34 days in double or triple genetic edited pigs; p=0.03). For example, the GalT KO pig with human CD46 expression resulted in the longest survival up to 60 days. Investigation of effective and optimal target genes is important for further progression toward better results is important.

The third part is planned as the orthotopic cardiac xenotransplanation experiments, for which large size non-human primates, such as baboon or chimpanzee, should be available in Korea. Because the body size of Cynomolgus monkeys is small compared to baboon, their chest cage is not enough for the rapid growing pig's heart. Multiple transgenic pigs especially expressing human thrombomodulin are another obstacle.

### The first porcine to human orthotopic cardiac xenotransplantation

On January 7, 2022, a historical first porcine to human orthotopic cardiac xenotransplantation took place.<sup>2)</sup> A 57-year-old man with a history of hypertension and nonischemic cardiomyopathy developed severe heart failure. Left ventricular ejection fraction was only 10% at presentation, and despite multiple measures including inotropic and intraaortic balloon pump, the patient was subject to venoarterial extracorporeal membrane oxygenation (ECMO). After the approval from the United States Food and Drug Administration, hospital ethics committee, and institutional review board, the patient provided the written informed consent for receiving the first genetically engineered pig heart.

The porcine heart was harvested from the 10-gene edited pig. Four pig genes were knocked out including GGTA1,  $\beta$ 4GalNT2, and CMAH to eliminate major pig xenoantigens, and GHR to prevent xenograft overgrowth. Six human genes (CD55, CD46, CD47, HO1, EPCR, and TBM) were knocked-in to control complement cascade, inflammatory reaction, and abnormal coagulation. Immunosuppression regimen included rituximab and ATG for B- and T-cell depletion, and C1 esterase inhibitor to control complement pathway. Anti-CD40 monoclonal antibody (KPL-404) was administered as the mainstay regimen to block CD40-CD40L co-stimulation pathway, accompanied by methylprednisolone pulse. Maintenance by MMT, KPL-404 and tapered methylprednisolone ensued.

Hospital course after xenotransplantation is summarized in **Table 3**. The first endomyocardial biopsy performed at postoperative day (POD) 34 showed normal histologic characteristics with no evidence of rejection. Starting from POD 43, the patient became more somnolent, and weekly plasma microbial cell-free DNA (mcfDNA) monitoring gradually revealed rising titer of porcine cytomegalovirus (pCMV), suggestive of infection. Diffuse airway ulcerations were noted on bronchoscopy, however, bronchoscopic biopsy did not reveal and viropathic effect with negative staining for Grocott methenamine silver. Intense treatments including antiviral agents ensued, resulting in clinical improvement by POD 47.

 Table 3. Clinical course of the first porcine-to-human cardiac xenotransplantation

Postoperative day	Event	
2	Extubation	
4	Decannulation of extracorporeal membrane oxygenation	
10	Exploratory laparotomy due to sudden abdominal pain • Small bowel thickening without acute ischemia/perforation • Bacterial peritonitis	
20	pCMV first detected in mcfDNA	
34	1st endomyocardial biopsy • Normal histologic characteristics • No evidence of rejection	
43	Intubation; diffuse ulceration on airways with no histopathologic evidence of viral infection	
47	Extubation; improved airway ulceration	
49	Intubation and vasopressors due to hypotension → ECMO • Echocardiography: increased LV wall thickness and reduced LV chamber size	
50	2nd endomyocardial biopsy • Focal capillary damage but no C4d staining • No cellular infiltrate Rising titers of xenograft-specific IgM and IgG	
56	<ul> <li>3rd endomyocardial biopsy</li> <li>C4d staining and antibody-mediated rejection grade 1</li> <li>Capillary damage and myocyte necrosis</li> </ul>	
60	Withdrawal of life sustaining modalities	

ECMO = extracorporeal membrane oxygenation; Ig = immunoglobulin; LV = left ventricle; mcfDNA = microbial cell-free DNA; pCMV = porcine cytomegalovirus.

However, by POD 49, sudden deterioration of cardiac function became apparent; left ventricle (LV) thickness was markedly increased leaving reduced LV chamber size. Venoarterial ECMO was initiated, and second endomyocardial biopsy was performed the day after, which showed no evidence of antibody mediated rejection (AMR)<sup>62</sup> or acute cellular rejection.<sup>63</sup> Instead, focal capillary damage with extravasated red blood cells (RBCs) and interstitial edema were noted, raising concern for the atypical manifestation of AMR, therefore, plasmapheresis was performed along with intravenous immune globulin and rituximab administration.

The third biopsy was performed at day 56, which showed AMR of International Society for Heart and Lung Transplantation grade 1<sup>62)</sup> and myocyte necrosis. Despite the support from ECMO, there was no evidence of change in the graft status by echocardiography, suggesting the irreversibly injury to the xenograft. At POD 60, life sustaining modalities were withdrawn. Postmortem examination of the xenograft was noted by markedly increased heart weight, scattered myocyte necrosis, thin fibrosis, and endothelial cell damage with RBC extravasation.

Though immunologic rejection still remains as the major culprit causing the graft failure, the postmortem findings were inconsistent with traditional knowledge of AMR, in that capillary injury occurred without concomitant complement (C4d) deposition and that no evidence of activated CD68<sup>+</sup> mononuclear cells were seen. Moreover, a sudden increase in LV thickness with diastolic dysfunction without systolic failure remains unexplained.<sup>2)64)</sup> Zoonotic infection by pCMV may have contributed to the failure; though no evidence of viral infection was found at bronchoscopic biopsy, postmortem in situ hybridization revealed the evidence of pCMV infection in the xenograft.<sup>64)</sup> Though there remain unresolved problems, this historical event illustrates the power of genetic engineering and provides the hope for clinical application of xenotransplantation.

# LIMITATIONS TO CLINICAL TRANSLATION

# Perioperative cardiac xenograft dysfunction

Apart from immunologic rejections, previous work on xenotransplantation also addressed some important pitfalls and limitations that hinder clinical application of xenotransplantation. One of the limitations include PCXD. PCXD refers to a phenomenon of rapidly developing loss of cardiac function within the first 48 hours of implantation.<sup>22)</sup> The reported incidence of PCXD ranges from 40% to 60%. PCXD occurs independently of hyperacute of acute rejection, and inflammatory insult from cardiopulmonary bypass system and ischemic-reperfusion injury are regarded as the potential cause of PCXD.<sup>22)(55)66)</sup>

Exciting breakthrough of PCXD emerged by applying NICP when preserving the harvested xenograft until implantation. Xenografts are preserved with hyperoncotic cardioplegic solution which contains packed RBCs, human serum albumin, dextran 40, inotropes, and hormones.<sup>22)65)66)</sup> The NICP method was the key technique which enabled up to 195 days of orthotopic porcine to baboon graft survival,<sup>22)</sup> and clinical superiority of this method over crystalloid mediated preservation was further supported by the recent clinical trial of NICP during heart allotransplantation process.<sup>67)</sup>

### Post-transplantation xenograft growth

One of the important reasons why pigs have become the ideal donors for cardiac xenotransplantation is that pigs have similar heart size and anatomy. In the first porcine-to-human heart xenotransplantation, the donor pig weighed 110 kg, and it was assumed that the pig's heart would be suitable for the 85 kg weighing recipient.<sup>2)</sup>

However, it is reported that the porcine xenograft continues to grow in the recipient's body after implantation due to both intrinsic and extrinsic factors.<sup>22)68)</sup> Variable measures were introduced to reduce this detrimental overgrowth: stringent control of blood pressure, early tapering of corticosteroids to reduce cardiac hypertrophy, and administration of mTOR inhibitor to minimize myocardial hypertrophy.<sup>22)</sup>

More recently, GHR-knock out strategies were developed, and was proved to be effective even without concurrent administration of additional medications.<sup>68)</sup> On the grounds of these experiences, the GHR was knocked out in the xenograft in the first porcine-to-human heart xenotransplantation.<sup>2)</sup> Since the long term data on the growth of this xenograft is lacking, the post-transplantation xenograft growth in human recipients remains to be elucidated.

## Zoonotic viral transmission

Zoonotic viral transmission is another obstacle of clinical translation of xenotransplantation,<sup>69)</sup> for this is closely related with social barriers and major public health concerns. Specific pathogens of concern include porcine endogenous retroviruses (PERVs), pCMV, porcine lymphotropic herpesvirus, and porcine circoviruses. PERVs are most studied microorganism and they are endemic to pigs, thus cannot be eliminated. There are 3 types of PERVs – PERV-A, PERV-B, and PERV-C. Until now, there is no evidence of harmful risk of PERVs to humans, and PERV transmission from porcine to baboon has never been documented.<sup>70-73)</sup> However, PERV-A and PERV-B can infect human cells, therefore, concern for zoonotic transmission cannot be underestimated.

Evidence of pCMV in xenografts is associated with reduced xenograft survival according to studies on non-human primates.<sup>74)75)</sup> pCMV was also detected in the first porcine-to-human heart xenotransplantation by weekly mcfDNA monitoring during the hospital course<sup>2)</sup> and postmortem in situ hybridization assay,<sup>64)</sup> however, the contribution of this virus on the clinical deterioration of the patient still remains to be elucidated.

Possible solutions to reduce the risk of zoonotic viral transmission includes production of low-virus-producing pigs, RNA interference targeting the PERV activity in porcine cells, and knocking out PERV polymerase gene by genetic engineering.<sup>22)75)</sup>

### Social and ethical barriers

Major ethical concern regarding xenotransplantation is about animal rights.<sup>76)</sup> Specifically, putting the rights of human beings above all the rights of the other species could be viewed as too anthropocentric, and growing concern lies on the magnitude and extent of genetic modification. Porcine organs are the most well studied xenograft models, however, handling pigs is forbidden in certain cultural and religious background, therefore fair and proper allocation of porcine xenografts would be very challenging.

Though overall disease burden of heart failure is significant, clinical implementation of xenotransplantation would require markedly higher amount of medical expenditure, for it

is based on the combined efforts of complex genetic engineering, donor animal care, costly immunosuppressive medications, and post-operative monitoring and care. In depth cost-effectiveness and cost-benefit analyses should be addressed.

# CONCLUSIONS

History of cardiac xenotransplantation rooted from the 1960s. Major advances on xenotransplantation were achieved by understanding the immunobiology of xenograft rejection, the development of immunosuppressive drugs, and the utilization of advanced genetic engineering. Multigene xenograft preparation along with CD40-CD40L blockade successfully resulted in the 60 days of survival in the first pig-to-human cardiac xenotransplantation. The cause of graft failure in this historical challenge is to be elucidated. Although there are several remaining obstacles to overcome, xenotransplantation would become the novel option for millions of patients with end-stage heart failure who have limited options to traditional therapeutics.

# REFERENCES

- Pierson RN 3rd, Fishman JA, Lewis GD, et al. Progress toward cardiac xenotransplantation. *Circulation* 2020;142:1389-98.
   PUBMED | CROSSREF
- Griffith BP, Goerlich CE, Singh AK, et al. Genetically modified porcine-to-human cardiac xenotransplantation. N Engl J Med 2022;387:35-44.
- PUBMED | CROSSREF 3. Hardy JD, Kurrus FD, Chavez CM, et al. Heart transplantation in man: developmental studies and report
- Hardy JD, Kurrus FD, Chavez CM, et al. Heart transplantation in man: developmental studies and report of a case. JAMA 1964;188:1132-40.
   PUBMED | CROSSREF
- 4. Terasaki PI, McClelland JD. Microdroplet assay of human serum cytotoxins. *Nature* 1964;204:998-1000. PUBMED | CROSSREF
- Terasaki PI, Vredevoe DL, Mickey MR, et al. Serotyping for homotransplantation. VII. Selection of kidney donors for thirty-two recipients. *Ann N Y Acad Sci* 1966;129:500-20.
   PUBMED | CROSSREF
- Starzl TE, Marchioro TL, Porter KA, Iwasaki Y, Cerilli GJ. The use of heterologous antilymphoid agents in canine renal and liver homotransplantation and in human renal homotransplantation. *Surg Gynecol Obstet* 1967;124:301-8.
   PUBMED | CROSSREF
- 7. Barnard CN. The operation. A human cardiac transplant: an interim report of a successful operation performed at Groote Schuur Hospital, Cape Town. S Afr Med J 1967;41:1271-4.
  PUBMED
- Kantrowitz A, Haller JD, Joos H, Cerruti MM, Carstensen HE. Transplantation of the heart in an infant and an adult. *Am J Cardiol* 1968;22:782-90.
   PUBMED I CROSSREF
- Calne RY, White DJ, Rolles K, Smith DP, Herbertson BM. Prolonged survival of pig orthotopic heart grafts treated with cyclosporin A. *Lancet* 1978;1:1183-5.
   PUBMED | CROSSREF
- Borel JF, Feurer C, Gubler HU, Stähelin H. Biological effects of cyclosporin A: a new antilymphocytic agent. *Agents Actions* 1976;6:468-75.
   PUBMED | CROSSREF
- Griffith BP, Hardesty RL, Deeb GM, Starzl TE, Bahnson HT. Cardiac transplantation with cyclosporin A and prednisone. *Ann Surg* 1982;196:324-9.
   PUBMED | CROSSREF
- Bailey LL, Nehlsen-Cannarella SL, Concepcion W, et al. Baboon-to-human cardiac xenotransplantation in a neonate. JAMA 1985;254:3321-9.
   PUBMED

- Kino T, Hatanaka H, Miyata S, et al. FK-506, a novel immunosuppressant isolated from a Streptomyces. II. Immunosuppressive effect of FK-506 in vitro. *J Antibiot (Tokyo)* 1987;40:1256-65.
   PUBMED | CROSSREF
- 14. Armitage JM, Kormos RL, Fung J, et al. Preliminary experience with FK506 in thoracic transplantation. *Transplantation* 1991;52:164-7.
   PUBMED | CROSSREF
- Dalmasso AP, Platt JL, Bach FH. Reaction of complement with endothelial cells in a model of xenotransplantation. *Clin Exp Immunol* 1991;86 Suppl 1:31-5.
   PUBMED | CROSSREF
- White DJ, Cozzi E, Langford G, et al. The control of hyperacute rejection by genetic engineering of the donor species. *Eye (Lond)* 1995;9:185-9.
   PUBMED | CROSSREF
- Byrne GW, McCurry KR, Martin MJ, McClellan SM, Platt JL, Logan JS. Transgenic pigs expressing human CD59 and decay-accelerating factor produce an intrinsic barrier to complement-mediated damage. *Transplantation* 1997;63:149-55.
   PUBMED | CROSSREF
- Phelps CJ, Koike C, Vaught TD, et al. Production of α1,3-galactosyltransferase-deficient pigs. *Science* 2003;299:411-4.

- Kuwaki K, Tseng YL, Dor FJ, et al. Heart transplantation in baboons using α1,3-galactosyltransferase gene-knockout pigs as donors: initial experience. *Nat Med* 2005;11:29-31.
   PUBMED | CROSSREF
- Lowe M, Badell IR, Thompson P, et al. A novel monoclonal antibody to CD40 prolongs islet allograft survival. *Am J Transplant* 2012;12:2079-87.
   PUBMED | CROSSREF
- 21. Niu D, Wei HJ, Lin L, et al. Inactivation of porcine endogenous retrovirus in pigs using CRISPR-Cas9. Science 2017;357:1303-7.
   PUBMED | CROSSREF
- Längin M, Mayr T, Reichart B, et al. Consistent success in life-supporting porcine cardiac xenotransplantation. *Nature* 2018;564:430-3.
   PUBMED | CROSSREF
- Hinrichs A, Riedel EO, Klymiuk N, et al. Growth hormone receptor knockout to reduce the size of donor pigs for preclinical xenotransplantation studies. *Xenotransplantation* 2021;28:e12664.
   PUBMED | CROSSREF
- 24. Mohiuddin MM, Goerlich CE, Singh AK, et al. Progressive genetic modifications of porcine cardiac xenografts extend survival to 9 months. *Xenotransplantation* 2022;29:e12744.
  PUBMED | CROSSREF
- Hitchings GH, Elion GB. The chemistry and biochemistry of purine analogs. Ann N Y Acad Sci 1954;60:195-9.
   PUBMED | CROSSREF
- Calne RY, Alexandre GP, Murray JE. A study of the effects of drugs in prolonging survival of homologous renal transplants in dogs. *Ann N Y Acad Sci* 1962;99:743-61.
   PUBMED | CROSSREF
- Socha WW, Moor-Jankowski J, Ruffié J. Blood groups of primates: present status, theoretical implications and practical applications: a review. *J Med Primatol* 1984;13:11-40.
   PUBMED | CROSSREF
- Bailey LL, Nehlsen-Cannarella SL, Doroshow RW, et al. Cardiac allotransplantation in newborns as therapy for hypoplastic left heart syndrome. *N Engl J Med* 1986;315:949-51.
- Platt JL, Lindman BJ, Geller RL, et al. The role of natural antibodies in the activation of xenogenic endothelial cells. *Transplantation* 1991;52:1037-43.
   PUBMED I CROSSREF
- 30. Sandrin MS, McKenzie IF. Gal α (1,3)Gal, the major xenoantigen(s) recognised in pigs by human natural antibodies. *Immunol Rev* 1994;141:169-90.
   PUBMED | CROSSREF
- Good AH, Cooper DK, Malcolm AJ, et al. Identification of carbohydrate structures that bind human antiporcine antibodies: implications for discordant xenografting in humans. *Transplant Proc* 1992;24:559-62.
   PUBMED
- Byrne GW, Stalboerger PG, Du Z, Davis TR, McGregor CG. Identification of new carbohydrate and membrane protein antigens in cardiac xenotransplantation. *Transplantation* 2011;91:287-92.
   PUBMED | CROSSREF

- Rose AG, Cooper DK, Human PA, Reichenspurner H, Reichart B. Histopathology of hyperacute rejection of the heart: experimental and clinical observations in allografts and xenografts. *J Heart Lung Transplant* 1991;10:223-34.
   PUBMED
- 34. Beerli RR, Dreier B, Barbas CF 3rd. Positive and negative regulation of endogenous genes by designed transcription factors. *Proc Natl Acad Sci U S A* 2000;97:1495-500.
- 35. Zhang F, Cong L, Lodato S, Kosuri S, Church GM, Arlotta P. Efficient construction of sequence-specific TAL effectors for modulating mammalian transcription. *Nat Biotechnol* 2011;29:149-53. PUBMED | CROSSREF
- 36. Jinek M, Chylinski K, Fonfara I, Hauer M, Doudna JA, Charpentier E. A programmable dual-RNA-guided DNA endonuclease in adaptive bacterial immunity. *Science* 2012;337:816-21.
  PUBMED | CROSSREF
- 37. Doudna JA, Charpentier E. Genome editing. The new frontier of genome engineering with CRISPR-Cas9. Science 2014;346:1258096.
   PUBMED | CROSSREF
- 38. Yamada K, Yazawa K, Shimizu A, et al. Marked prolongation of porcine renal xenograft survival in baboons through the use of α1,3-galactosyltransferase gene-knockout donors and the cotransplantation of vascularized thymic tissue. *Nat Med* 2005;11:32-4.
  PUBMED | CROSSREF
- 39. Estrada JL, Martens G, Li P, et al. Evaluation of human and non-human primate antibody binding to pig cells lacking GGTA1/CMAH/β4GalNT2 genes. *Xenotransplantation* 2015;22:194-202.
   PUBMED | CROSSREF
- Gorsuch WB, Chrysanthou E, Schwaeble WJ, Stahl GL. The complement system in ischemia-reperfusion injuries. *Immunobiology* 2012;217:1026-33.
   PUBMED | CROSSREF
- Garcia BL, Zwarthoff SA, Rooijakkers SH, Geisbrecht BV. Novel evasion mechanisms of the classical complement pathway. *J Immunol* 2016;197:2051-60.
   PUBMED | CROSSREF
- Waterworth PD, Dunning J, Tolan M, et al. Life-supporting pig-to-baboon heart xenotransplantation. J Heart Lung Transplant 1998;17:1201-7.
   PUBMED
- Diamond LE, Quinn CM, Martin MJ, Lawson J, Platt JL, Logan JS. A human CD46 transgenic pig model system for the study of discordant xenotransplantation. *Transplantation* 2001;71:132-42.
   PUBMED | CROSSREF
- 44. Loveland BE, Milland J, Kyriakou P, et al. Characterization of a CD46 transgenic pig and protection of transgenic kidneys against hyperacute rejection in non-immunosuppressed baboons. *Xenotransplantation* 2004;11:171-83.

- 45. Platt JL, Vercellotti GM, Lindman BJ, Oegema TR Jr, Bach FH, Dalmasso AP. Release of heparan sulfate from endothelial cells. Implications for pathogenesis of hyperacute rejection. *J Exp Med* 1990;171:1363-8. PUBMED | CROSSREF
- 46. Roussel JC, Moran CJ, Salvaris EJ, Nandurkar HH, d'Apice AJ, Cowan PJ. Pig thrombomodulin binds human thrombin but is a poor cofactor for activation of human protein C and TAFI. *Am J Transplant* 2008;8:1101-12.
  PUBMED | CROSSREF
- Iwase H, Ekser B, Hara H, et al. Regulation of human platelet aggregation by genetically modified pig endothelial cells and thrombin inhibition. *Xenotransplantation* 2014;21:72-83.
   PUBMED | CROSSREF
- Bongoni AK, Klymiuk N, Wolf E, Ayares D, Rieben R, Cowan PJ. Transgenic expression of human thrombomodulin inhibits HMGB1-induced porcine aortic endothelial cell activation. *Transplantation* 2016;100:1871-9.
   PUBMED | CROSSREF
- Bühler L, Awwad M, Basker M, et al. High-dose porcine hematopoietic cell transplantation combined with CD40 ligand blockade in baboons prevents an induced anti-pig humoral response. *Transplantation* 2000;69:2296-304.
   PUBMED | CROSSREF
- Elgueta R, Benson MJ, de Vries VC, Wasiuk A, Guo Y, Noelle RJ. Molecular mechanism and function of CD40/CD40L engagement in the immune system. *Immunol Rev* 2009;229:152-72.
   PUBMED | CROSSREF

- Ezzelarab MB, Ekser B, Isse K, et al. Increased soluble CD154 (CD40 ligand) levels in xenograft recipients correlate with the development of de novo anti-pig IgG antibodies. *Transplantation* 2014;97:502-8.
   PUBMED | CROSSREF
- 52. Noelle RJ, Roy M, Shepherd DM, Stamenkovic I, Ledbetter JA, Aruffo A. A 39-kDa protein on activated helper T cells binds CD40 and transduces the signal for cognate activation of B cells. *Proc Natl Acad Sci U S A* 1992;89:6550-4.
   PUBMED | CROSSREF
- 53. Yamamoto T, Hara H, Foote J, et al. Life-supporting kidney xenotransplantation from genetically engineered pigs in baboons: a comparison of two immunosuppressive regimens. *Transplantation* 2019;103:2090-104.
  PUBMED | CROSSREF
- 54. Kim EJ, Kwun J, Gibby AC, et al. Costimulation blockade alters germinal center responses and prevents antibody-mediated rejection. *Am J Transplant* 2014;14:59-69.
  PUBMED | CROSSREF
- Mohiuddin MM, Singh AK, Corcoran PC, et al. Chimeric 2C10R4 anti-CD40 antibody therapy is critical for long-term survival of GTKO.hCD46.hTBM pig-to-primate cardiac xenograft. *Nat Commun* 2016;7:11138.
   PUBMED | CROSSREF
- 56. Dorling A, Lombardi G, Binns R, Lechler RI. Detection of primary direct and indirect human anti-porcine T cell responses using a porcine dendritic cell population. *Eur J Immunol* 1996;26:1378-87. PUBMED | CROSSREF
- 57. Martens GR, Reyes LM, Li P, et al. Humoral reactivity of renal transplant-waitlisted patients to cells from GGTA1/CMAH/B4GalNT2, and SLA class I knockout pigs. *Transplantation* 2017;101:e86-92.
  PUBMED | CROSSREF
- Barclay AN, Brown MH. The SIRP family of receptors and immune regulation. *Nat Rev Immunol* 2006;6:457-64.

- 59. Chan JL, Singh AK, Corcoran PC, et al. Encouraging experience using multi-transgenic xenografts in a pig-to-baboon cardiac xenotransplantation model. *Xenotransplantation* 2017;24:e12330.
  PUBMED | CROSSREF
- Park CG, Shin JS, Min BH, Kim H, Yeom SC, Ahn C. Current status of xenotransplantation in South Korea. *Xenotransplantation* 2019;26:e12488.
   PUBMED | CROSSREF
- Lee SJ, Kim JS, Chee HK, et al. Seven years of experiences of preclinical experiments of xeno-heart transplantation of pig to non-human primate (Cynomolgus monkey). *Transplant Proc* 2018;50:1167-71.
   PUBMED | CROSSREF
- Berry GJ, Burke MM, Andersen C, et al. The 2013 International Society for Heart and Lung Transplantation Working Formulation for the standardization of nomenclature in the pathologic diagnosis of antibody-mediated rejection in heart transplantation. *J Heart Lung Transplant* 2013;32:1147-62.
   PUBMED | CROSSREF
- 63. Stewart S, Winters GL, Fishbein MC, et al. Revision of the 1990 working formulation for the standardization of nomenclature in the diagnosis of heart rejection. *J Heart Lung Transplant* 2005;24:1710-20.
  PUBMED | CROSSREF
- Boulet J, Cunningham JW, Mehra MR. Cardiac xenotransplantation: challenges, evolution, and advances. JACC Basic Transl Sci 2022;7:716-29.
   PUBMED | CROSSREF
- Längin M, Reichart B, Steen S, et al. Cold non-ischemic heart preservation with continuous perfusion prevents early graft failure in orthotopic pig-to-baboon xenotransplantation. *Xenotransplantation* 2021;28:e12636.
   PUBMED | CROSSREF
- 66. DiChiacchio L, Singh AK, Lewis B, et al. Early experience with preclinical perioperative cardiac xenograft dysfunction in a single program. *Ann Thorac Surg* 2020;109:1357-61.
  PUBMED | CROSSREF
- Nilsson J, Jernryd V, Qin G, et al. A nonrandomized open-label phase 2 trial of nonischemic heart preservation for human heart transplantation. *Nat Commun* 2020;11:2976.
   PUBMED | CROSSREF
- Goerlich CE, Griffith B, Hanna P, et al. The growth of xenotransplanted hearts can be reduced with growth hormone receptor knockout pig donors. *J Thorac Cardiovasc Surg* 2023;165:e69-81.
   PUBMED | CROSSREF
- Fishman JA, Scobie L, Takeuchi Y. Xenotransplantation-associated infectious risk: a WHO consultation. *Xenotransplantation* 2012;19:72-81.
   PUBMED | CROSSREF

- 70. Switzer WM, Michler RE, Shanmugam V, et al. Lack of cross-species transmission of porcine endogenous retrovirus infection to nonhuman primate recipients of porcine cells, tissues, or organs. *Transplantation* 2001;71:959-65.
   PUBMED | CROSSREF
- Valdes-Gonzalez R, Dorantes LM, Bracho-Blanchet E, Rodríguez-Ventura A, White DJ. No evidence of porcine endogenous retrovirus in patients with type 1 diabetes after long-term porcine islet xenotransplantation. *J Med Virol* 2010;82:331-4.
   PUBMED | CROSSREF
- 72. Porrett PM, Orandi BJ, Kumar V, et al. First clinical-grade porcine kidney xenotransplant using a human decedent model. *Am J Transplant* 2022;22:1037-53.
  PUBMED | CROSSREF
- 73. Denner J. Recent progress in xenotransplantation, with emphasis on virological safety. *Ann Transplant* 2016;21:717-27.

- Yamada K, Tasaki M, Sekijima M, et al. Porcine cytomegalovirus infection is associated with early rejection of kidney grafts in a pig to baboon xenotransplantation model. *Transplantation* 2014;98:411-8.
   PUBMED | CROSSREF
- 75. Denner J, Längin M, Reichart B, et al. Impact of porcine cytomegalovirus on long-term orthotopic cardiac xenotransplant survival. *Sci Rep* 2020;10:17531.
  PUBMED | CROSSREF
- 76. Cengiz N, Wareham CS. Ethical considerations in xenotransplantation: a review. *Curr Opin Organ Transplant* 2020;25:483-8.