# Case report

eISSN 2799-8010 J Yeungnam Med Sci 2023;40(4):423-425 https://doi.org/10.12701/jyms.2022.00549



# Porokeratosis ptychotropica: a case report

Young-Wook Ryoo, Yura Kim, Ji-Min Yun, Sung-Ae Kim

Department of Dermatology, Keimyung University School of Medicine, Daegu, Korea

Porokeratosis ptychotropica is an uncommon form of porokeratosis, which was initially described in 1995. It is clinically characterized by symmetrical reddish to brown-colored hyperkeratotic, verrucous, or psoriasiform plaques on the perianal and gluteal regions. The lesions tend to integrate and expand centrally, with small peripheral satellite lesions. Early skin biopsy and appropriate diagnosis are essential because malignant change occurs in 7.5% of porokeratotic lesions. Conventional treatment options include topical steroid, retinoid, imiquimod, 5-fluorouracil, isotretinoin, excimer laser, photodynamic therapy, intralesional steroid or bleomycin injection, cryotherapy, carbon dioxide (CO<sub>2</sub>) laser, and dermatome and excision, but none seem to achieve complete clearance. A 68-year-old woman presented with diffuse hyperkeratotic scaly lichenoid plaques on the buttocks that had persisted for several years. A skin biopsy of the buttocks revealed multiple cornoid lamellae and intense hyperkeratosis. There were some dyskeratotic cells beneath the cornoid lamellae and the granular layer was absent. Porokeratosis ptychotropica was diagnosed based on the characteristic clinical appearance and typical histopathological manifestations. She was treated with a CO<sub>2</sub> laser in one session and topical application of urea and imiquimod cream for 1 month. The lesions slightly improved at the 1-month follow-up. We herein present a rare case of porokeratosis ptychotropica.

**Keywords:** Gas lasers; Porokeratosis; Porokeratosis ptychotropica

## Introduction

Porokeratosis ptychotropica was initially described in 1995; it is an uncommon form of porokeratosis with a special predisposition to affect body folds [1]. Porokeratosis ptychotropica is clinically characterized by symmetrical reddish to brown-colored hyperkeratotic, verrucous, or psoriasiform plaques on the perianal and gluteal regions. The lesions tend to coalesce and expand centrally, with small peripheral satellite lesions. This is sometimes described as butterfly-shaped appearance [2,3]. Currently, there is no standard treatment for porokeratosis ptychotropica. We report a rare form of porokeratosis that was treated with a carbon dioxide (CO<sub>2</sub>) laser and topical imiquimod application.

#### Case

**Ethical statements:** This study was exempted from review by the Institutional Review Board (IRB) of Keimyung University Dongsan Medical Center (IRB No: 2022-09-012). Written informed consent was obtained from the patient for publication of this case report and any accompanying images.

A 68-year-old female patient presented with diffuse hyperkeratotic scaly lichenoid plaques on the buttock that had persisted for several years (Fig. 1A). She had a history of hypertension, chronic kidney disease, heart failure, and hypothyroidism, but no family history of a similar skin lesion. A skin biopsy of the buttocks revealed

Received: August 10, 2022 • Revised: October 2, 2022 • Accepted: October 17, 2022 • Published online: December 5, 2022 Corresponding author: Sung-Ae Kim, MD, PhD

Department of Dermatology, Keimyung University Dongsan Medical Center, 1035 Dalgubeol-daero, Dalseo-gu, Daegu 42601, Korea Tel: +82-53-258-4572 • Fax: +82-53-258-4566 • E-mail: skksasf@hanmail.net

 $\textbf{Copyright} @ 2023 \ \textbf{Yeungnam University College of Medicine, Yeungnam University Institute of Medical Science} \\$ 

This is an Open Access article distributed under the terms of the Creative Commons Attribution Non-Commercial License (http://creativecommons.org/licenses/by-nc/4.0/) which permits unrestricted non-commercial use, distribution, and reproduction in any medium, provided the original work is properly cited.

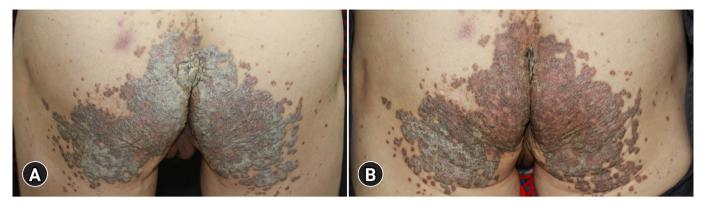

**Fig. 1.** (A) Asymptomatic diffuse hyperkeratotic scaly lichenoid plaques on the buttock that had persisted for several years. (B) The lesions are slightly improved at the 1-month follow-up.

multiple cornoid lamellae and intense hyperkeratosis (Fig. 2A). There were some dyskeratotic cells under the cornoid lamellae, and the granular layer was absent (Fig. 2B). A diagnosis of porokeratosis ptychotropica was based on the characteristic clinical appearance and typical histopathological manifestations. She was treated with a  $\rm CO_2$  laser in one session and topical application of urea and imiquimod cream for 1 month. The lesion thickness and scale slightly improved and the number of satellite lesions was reduced at the 1-month follow-up appointment (Fig. 1B). She denied further treatment because her general condition related to her medical history had worsened.

#### Discussion

Porokeratosis ptychotropica is a rare disease and can mimic viral warts, inverse psoriasis, chronic contact dermatitis, dermatophytosis, candidiasis, squamous cell carcinoma, and condyloma acuminata [4,5]. When encountering an adult with slowly progressing hyperkeratotic verrucous plaques on the buttocks, which had responded poorly to previous treatments, porokeratosis ptychotropica should be considered.

The exact etiology and predisposing factors are unclear. It appears the most reported cases have arisen sporadically [2]. However, as with the classic type of porokeratosis, multiple factors such as ultraviolet light exposure, chronic renal failure, hepatic failure, hepatitis C infection, human immunodeficiency virus infection, organ transplantation, prior chemotherapy, and other immunosuppression-related disorders could be associated with the disease [3].

Skin biopsy is important for an accurate diagnosis and exclusion of other conditions. The histopathological characteristics of porokeratosis ptychotropica do not remarkably differ from those of other porokeratosis variants, including hyperkeratosis of the epi-

dermis, multiple cornoid lamellae in the stratum corneum, focal hypogranulosis, and dyskeratotic cells beneath the parakeratosis. The important feature that distinguishes porokeratosis ptychotropica from typical cases is that in the classic variants, the cornoid lamellae are typically located at the periphery, whereas in porokeratosis ptychotropica, the cornoid lamellae are observed throughout the lesion [3,4].

Malignant transformation occurs in 7.5% of porokeratotic lesions. It is common in large, long-standing lesions and the linear subtype [4]. There is a reported case of development of invasive squamous cell carcinoma in a porokeratosis ptychotropica lesion, and this malignant transformation occurred 18 years after diagnosis of the porokeratosis ptychotropica [6]. Therefore, long-term follow-up of porokeratosis ptychotropica seems important considering its chronic nature, large size, and potential for malignant transformation [4,6].

There are no established treatment alternatives for porokeratosis ptychotropica [7,8]. Conventional treatment options include topical steroid, retinoid, imiquimod, 5-fluorouracil, isotretinoin, excimer laser, photodynamic therapy, intralesional steroid or bleomycin injection, cryotherapy,  $CO_2$  laser, and dermatome and excision. None of these options seems to achieve complete clearance [9,10].

There are only three reports of porokeratosis ptychotropica in the Korean literature [11-13], and 45 cases have been reported in the dermatologic literature. Therefore, in this case report, we attempted to highlight the awareness of this condition and emphasize that clinicians should consider porokeratosis ptychotropica in their differential diagnosis when encountering pruritic eruptions in the gluteal regions. Early skin biopsy and appropriate diagnosis are essential because long-term monitoring of such patients is warranted, considering the potential malignant transformation of these lesions [10].

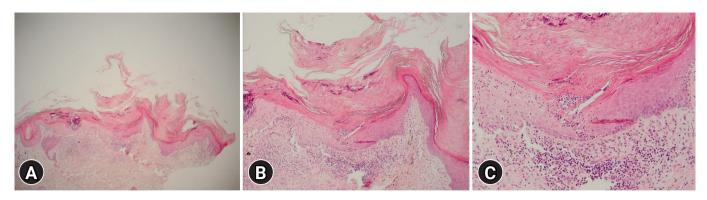

Fig. 2. (A) Skin biopsy of the buttocks reveals multiple cornoid lamellae and intense hyperkeratosis (hematoxylin and eosin [H&E] stain, x40). (B, C) Beneath the cornoid lamellae, there are some dyskeratotic cells and the granular layer is absent (H&E stain; [B] x100, [C] x200).

## **Notes**

#### **Conflicts of interest**

No potential conflict of interest relevant to this article was reported.

# **Funding**

None.

#### **Author contributions**

Conceptualization: all authors; Data curation: YK, JMY, SAK; Formal analysis: YK, SAK; Methodology: YWR; Resources: YWR, YK; Software: YK, JMY; Supervision: SAK; Validation: YWR, SAK; Writing-original draft: YK, JMY; Writing-review & editing: YWR, YK.

#### **ORCID**

Young-Wook Ryoo, https://orcid.org/0000-0002-2477-6263 Yura Kim, https://orcid.org/0000-0003-2963-6144 Ji-Min Yun, https://orcid.org/0000-0002-5714-9522 Sung-Ae Kim, https://orcid.org/0000-0002-6040-6630

# References

- Lucker GP, Happle R, Steijlen PM. An unusual case of porokeratosis involving the natal cleft: porokeratosis ptychotropica? Br J Dermatol 1995;132:150–1.
- Yeo J, Winhoven S, Tallon B. Porokeratosis ptychotropica: a rare and evolving variant of porokeratosis. J Cutan Pathol 2013; 40:1042–7.
- 3. McGuigan K, Shurman D, Campanelli C, Lee JB. Porokeratosis ptychotropica: a clinically distinct variant of porokeratosis. J Am

Acad Dermatol 2009;60:501-3.

- 4. Wang Q, Wan H, Liu W, Zhang L. Porokeratosis ptychotropica: a giant lesion in a Chinese man. Australas J Dermatol 2017; 58:e149–50.
- Liu W, Liu JW, Ma DL. Porokeratosis ptychotropica. JAMA Dermatol 2019;155:845.
- Mazori DR, Shvartsbeyn M, Meehan SA, Tarsis SL. Transformation of porokeratosis ptychotropica into invasive squamous cell carcinoma. Int J Dermatol 2017;56:679–80.
- 7. Kawakami Y, Mitsui S. A case of porokeratosis ptychotropica: successful treatment with topical 5% imiquimod cream. Clin Exp Dermatol 2017;42:839–41.
- 8. Fustà-Novell X, Podlipnik S, Combalia A, Morgado-Carrasco D, Ferrando J, Mascar JM Jr, et al. Porokeratosis ptychotropica responding to photodynamic therapy: an alternative treatment for a refractory disease. Photodermatol Photoimmunol Photomed 2017;33:271–4.
- 9. Ho T, Schwentker AR, Barron DR, Lucky AW. Clinical course of porokeratosis ptychotropica over 7 years in an otherwise healthy child. Pediatr Dermatol 2020;37:248–50.
- **10.** Pitney L, Weedon D, Pitney M. Porokeratosis ptychotropica: a rare variant with discrete lesions. Australas J Dermatol 2015; 56:e28–9.
- 11. Choi HM, Kim SM, Kang JW, Ro BI, Cho HK. Porokeratosis ptychotropica: a lesser-known variant of porokeratosis. Korean J Dermatol 2019;57:562–3.
- 12. Cho YM, Lee JS, Koo DW, Jung KE. Porokeratosis ptychotropica—a rare variant of porokeratosis: a case report. Korean J Dermatol 2018;56:653–5.
- **13.** Lee S, Choe SJ, Ahn SK. Porokeratosis ptychotropica coexisting with tinea corporis. Ann Dermatol 2017;29:506–8.