# **Case Report**

J Trauma Inj 2023;36(4):451-453 https://doi.org/10.20408/jti.2023.0047



nISSN 2799-4317 • eISSN 2287-1683

# A method of bedside urethrography before catheterization in pelvic trauma in Korea: a case report

Hojun Lee, MD<sup>1</sup>, Sung Yub Jeong, MD<sup>2</sup>, Kun Hwang, MD<sup>2,3</sup>

Received: July 11, 2023 Revised: September 8, 2023 Accepted: October 10, 2023

# Correspondence to

Kun Hwang, MD Department of Plastic Surgery, Armed Forces Capital Hospital, 81 Saemaeulro 177 beon-gil, Bundang-gu, Seongnam 13574, Korea Tel: +82-31-725-6406 Email: jokerhg@naver.com

We introduce a convenient method of urethrography before catheterization for patients with pelvic trauma that can be used in a resuscitation area. A 10-mL syringe without a needle was used. X-ray contrast medium (Iohexol, 300 mg I/mL) was administered through the urethral orifice using a 10mL syringe without needle and a simple pelvic anteroposterior film was taken (70 kilovolt [peak], 50 mAs). A 36-year-old soldier with a saddle injury from a gun barrel was taken to a trauma center. He had a pelvic fracture and complained of hematuria. Bedside urethrography above described was performed. The anterior urethra showed nonspecific findings, but dye leaked from the posterior urethra. Bedside Foley catheter insertion was attempted, but the catheter could not be advanced past the membranous urethra. Thereafter, suprapubic catheterization was performed. On the day of the injury, iliac artery embolization was carried out. The dislocated sacroiliac joint was also treated using open reduction and internal fixation. On hospital day 7, guidewire Foley insertion was performed. This bedside urethrography technique is simple and useful for pelvic fractures in which urethral injury is suspected.

Keywords: Urethra; Diagnostic imaging; Pelvic bones; Wounds and injuries; Case reports

# INTRODUCTION

Urethral injury is a common complication of pelvic trauma, and significant long-term morbidity can occur if it is undiagnosed. Segments of the urethra that are near the pubic rami and the puboprostatic ligaments are particularly vulnerable. Although computed tomography is commonly used for the initial imaging evaluation of patients with polytrauma, urethral injury is better assessed and classified using urethrography. Complete urethral imaging is especially important at presentation because the insertion of a transurethral bladder catheter may exacerbate an existing injury (e.g., by causing a partial urethral tear to become a complete transection). However, urethrography after pelvic trauma may be difficult because the patient is immobile or a surgical fixation device is present [1].

We introduce a convenient method of urethrography before catheterization for patients with pelvic trauma that can be used in a resuscitation area. A 10-mL syringe without a needle was used. X-ray contrast medium (Iohexol, 300 mg I/mL) was administered through the urethral orifice using a 10-mL syringe without

This is an Open Access article distributed under the terms of the Creative Commons Attribution Non-Commercial License (http://creativecommons.org/licenses/by-nc/4.0/) which permits unrestricted non-commercial use, distribution, and reproduction in any medium, provided the original work is properly cited.

<sup>&</sup>lt;sup>1</sup>Department of General Surgery, Armed Forces Capital Hospital, Seongnam, Korea

<sup>&</sup>lt;sup>2</sup>Department of Plastic Surgery, Armed Forces Capital Hospital, Seongnam, Korea

<sup>&</sup>lt;sup>3</sup>Ewha Medical Academy, Ewha Womans University Medical Center, Seoul, Korea

<sup>© 2023</sup> The Korean Society of Traumatology



needle (Fig. 1) and a simple pelvic anteroposterior (AP) film was taken (70 kilovolt [peak], 50 mAs).

# **CASE REPORT**

A 36-year-old soldier with a saddle injury from a gun barrel was taken to the Armed Forces Trauma Center (Seongnam, Korea). He had a pelvic fracture and complained of hematuria.

Bedside urethrography was performed. X-ray contrast medium was administered through the urethral orifice using a 10-mL syringe without a needle, and a simple pelvic AP film was taken. The anterior urethra showed nonspecific findings, but dye leaked from the posterior urethra (Fig. 2). Bedside Foley catheter insertion was attempted, but the catheter could not be advanced past the membranous urethra. Thereafter, suprapubic catheterization was performed.

On the day of the injury, iliac artery embolization was carried out. The dislocated sacroiliac joint was also treated using open reduction and internal fixation. On hospital day 7, guidewire Foley insertion was performed.

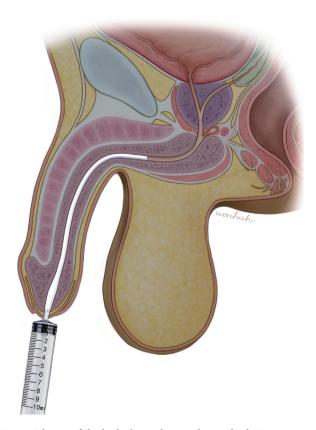

**Fig. 1.** Schema of the bedside urethrography method. X-ray contrast medium was administered through urethral orifice using a 10-mL syringe without a needle. Illustration drawn by Hye Won Hu.

#### **Ethics statement**

This study adhered to the principles outlined in the Declaration of Helsinki. Written informed consent for publication of the research details and clinical images was obtained from the patient.

#### DISCUSSION

Urethral injury is a common complication of pelvic trauma, occurring in as many as 24% of adults with pelvic fractures [2]. The most common site of these injuries by far is the posterior urethra. These injuries occur in 3% to 25% of patients with pelvic fractures [3].

The usage of a Foley catheter in ascending urethrography has several disadvantages: trauma to the urethra, inability to examine the anterior urethra, and slipping of the catheter out of the urethra during the examination, especially in cases of impassable urethral strictures [4]. Researchers have invented devices for retrograde urethrography; however, they were primarily suitable for prostatic calculi, calcification in the bladder, urethral calculi, or radio-opaque foreign bodies [4,5]. For male infants, a 5F or 8F end-hole polyethylene catheter was bound to the meatal orifice with a surgical tape during retrograde urethrography [6].

However, the above instruments and techniques were not convenient for the examination of pelvic injuries, especially in the resuscitation theater. As described in the present paper, x-ray contrast medium was administered through the urethral orifice using a 10-mL syringe without a needle, and a simple pelvis AP film was taken.

In our case, after the surgery, interventional radiologist recommended guidewire Foley insertion to prevent urethral stricture.

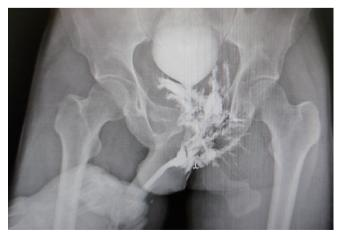

**Fig. 2.** A case of bedside urethrography in a 36-year-old patient. Dye leaked from the posterior urethra.



Urologist preferred spontaneous urethral healing. Thereafter, guidewire Foley was inserted on the 7th hospital day.

This bedside urethrography technique is simple and useful for pelvic fractures in which urethral injury is suspected.

#### ARTICLE INFORMATION

#### **Author contributions**

Conceptualization: HL; Funding acquisition: KH; Investigation: SYL, KH; Methodology: SYL; Project administration: HL, KH; Supervision: SYL; Visualization: KH; Writing-original draft: HL, KH; Writing-review & editing: all authors. All authors read and approved the final manuscript.

#### Conflicts of interest

Kun Hwang is an Editorial Board member of the Journal of Trauma and Injury, but was not involved in the peer reviewer selection, evaluation, or decision process of this article. The authors have no other conflicts of interest to declare.

# **Funding**

This study was supported by the Korean Military Medical Research Project funded by the Korean Ministry of National Defense (No. ROK-MND-2023-KMMRP-020).

# Acknowledgments

The authors thank Hye Won Hu, MA (Department of Oral Biology, Yonsei University College of Dentistry, Seoul, Korea) for her illustration.

# Data availability

Data sharing is not applicable as no new data were created or analyzed in this study.

# **REFERENCES**

- 1. Ingram MD, Watson SG, Skippage PL, Patel U. Urethral injuries after pelvic trauma: evaluation with urethrography. Radiographics 2008;28:1631-43.
- 2. Koraitim MM. Pelvic fracture urethral injuries: evaluation of various methods of management. J Urol 1996;156:1288-91.
- 3. Patel U, Rickards D. Imaging and urodynamics of the lower urinary tract. Taylor & Francis; 2005.
- 4. Kwi NK. A simple instrument for ascending urethrography in males. Med J Malaya 1972;26:291-2.
- 5. Berna-Mestre JD Jr, Berna-Serna J. A perfected device for performing retrograde urethrography. Med Devices (Auckl) 2008;1:19-21.
- 6. Lucaya J. A simple technique of retrograde urethrography in male infants. Radiology 1972;102:402.