Review Article

J Trauma Inj 2023;36(4):315-321 https://doi.org/10.20408/jti.2023.0038



Delayed union of a pediatric lunate fracture in the United Kingdom: a case report and a review of current concepts of non-scaphoid pediatric carpal fractures

Timothy P. Davis, MRCS¹, Elizabeth Headon, MRCS², Rebecca Morgan, MRCS³, Ashley I. Simpson, FRCS¹

Received: May 15, 2023 Revised: September 23, 2023 Accepted: October 5, 2023

Correspondence to

Ashley I. Simpson, FRCS Department of Trauma and Orthopaedics, Guy's and St. Thomas' NHS Foundation Trust, Westminster Bridge Rd, London SE1 7EH, UK Tel: +44-20-7188-7188 Email: ashley.simpson@nhs.net

Pediatric carpal fractures are rare and often difficult to detect. This paper reviews the current literature on pediatric non-scaphoid carpal fractures, with a case report of a lunate fracture associated with a distal radius and ulnar styloid fracture, managed nonoperatively in a 12-year-old boy. There is lack of consensus regarding the management of these fractures due to the low number of reported cases. A frequent lack of long-term follow-up limits our understanding of the outcomes, but good outcomes have been reported for both nonoperative and operative management. This case report brings attention to the current time period for the definition of delayed union in pediatric carpal fractures, and emphasizes the need for prolonged follow-up for the detection of delayed complications leading to functional impairment.

Keywords: Pediatrics; Lunate bone; Carpal bones; Closed fractures; Ununited fractures

INTRODUCTION

Pediatric carpal fractures are clinically rare due to anatomical factors and diagnostic challenges. The carpal bones develop via secondary ossification, meaning that at birth, the ossification centers are surrounded by spherical growth plates, which act as protective barriers against injury. The lunate has no calcification until after the age of 2 years. As a child reaches adolescence, the critical bone to cartilage ratio is attained, resulting in an increased risk of carpal bone fractures. These injuries are difficult to detect due to the low sensitivity of radiographs in the cartilaginous immature skeleton, potential obscuration with physeal lines, and incompletely ossified carpal bones; therefore, subtle pathology may be easily missed. Furthermore, this particular patient group may struggle to express and localize pain, and may be difficult to examine.

Pediatric carpal fractures are commonly seen in combination with other fractures or dislocations [1,2], particularly distal radius fractures; therefore, the initial assessment requires a thorough review for secondary injuries. Damage to pediatric bones, particularly around the physeal plates and growth centers, may have long-term consequences with the potential for delayed complications [3]. The most appropriate management pathway in pediatric patients remains elusive, as does the understanding of the long-term sequalae of carpal delayed unions or nonunions in this cohort, due to their rarity.

This is an Open Access article distributed under the terms of the Creative Commons Attribution Non-Commercial License (http://creativecommons.org/licenses/by-nc/4.0/) which permits unrestricted non-commercial use, distribution, and reproduction in any medium, provided the original work is properly cited.

¹Department of Trauma and Orthopaedics, Guy's and St. Thomas' NHS Foundation Trust, London, UK

²Department of Trauma and Orthopaedics, Queen Elizabeth Hospital, London, UK

³Department of Trauma and Orthopaedics, Royal National Orthopaedic Hospital, London, UK

^{© 2023} The Korean Society of Traumatology



This paper reviews the current literature on pediatric carpal fractures, utilizing our own case report as an example of delayed complications after nonoperative management. It highlights the need for long-term follow-up and vigilance for possible complications resulting from injury to the immature bones.

CASE REPORT

A 12-year-old boy presented following a fall onto his dominant hand from his bicycle with a closed right wrist injury (Figs. 1, 2). Radiographs demonstrated a dorsally displaced Salter-Harris type III fracture of the distal radius associated with a displaced lunate (equivalent to type IV in the Teisen classification) and ulnar styloid fracture. The patient complained of reduced sensation and "tingling" in the median nerve territory; however, the motor power remained Medical Research Council grade 5 in all muscle

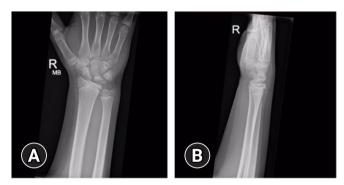

Fig. 1. Wrist x-ray images at presentation. Salter-Harris III fracture of distal radius dorsally displaced, ulnar styloid fracture, and lunate fracture. (A) Anteroposterior view. (B) Lateral view.

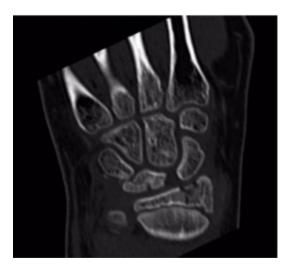

Fig. 2. Coronal computed tomography image of wrist confirming distal radius and lunate fracture.

groups. The wrist was placed in a dorsal back-slab, after which computed tomography (CT) scanning further delineated the fracture pattern.

The following morning, the patient underwent manipulation under anesthesia with reapplication of a dorsal plaster as demonstrated in Fig. 3. Satisfactory reduction of the distal radius fracture was achieved; however, the lunate and ulnar styloid fractures remained displaced. Sensation started to return to normal the next day, but it did not settle completely.

Ten days postoperation, radiographs demonstrated maintained reduction of the distal radius (Fig. 4); therefore, the patient was switched to a lightweight cast for 5 further weeks. At 7 weeks, radiographs demonstrated satisfactory union of the distal radius but no signs of healing of the ulnar styloid or lunate fractures.

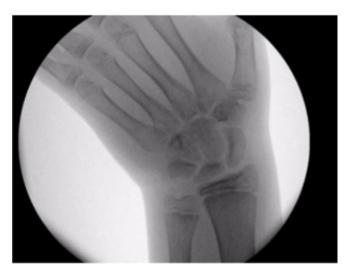

Fig. 3. Intraoperative fluoroscopy demonstrating reduction of distal radius.

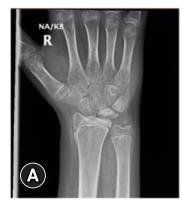

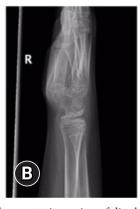

Fig. 4. Wrist x-ray images at 6 weeks, demonstrating union of distal radius fracture with no evidence of healing of lunate and ulnar styloid fractures. (A) Anteroposterior view. (B) Lateral view.



The median nerve sensory symptoms had completely resolved. The cast was removed, and range of motion exercises began. The wrist was initially stiff, with no tenderness to palpation over the distal radius, ulnar or lunate and movements were pain-free. The patient and parents declined physiotherapy input.

Eight weeks postinjury, magnetic resonance imaging demonstrated a nonunited fracture of the lunate without signs of avascular necrosis (Fig. 5). At 6 months the patient had no symptoms, with a full, pain-free range of motion at the wrist, without tenderness. The patient returned to sports without any functional deficit. Radiographs were deemed unnecessary due to the absence of any symptoms.

Three years following the injury, the patient developed pain in the ipsilateral wrist. His Disabilities of the Arm, Shoulder and Hand (DASH) questionnaire score was 8.3 and his Mayo Wrist Score was 90, with moderate pain in the arm and hand, mild difficulty during recreational activities requiring force or impact through bone, and slight limitation to social activities. His range of movement was limited in flexion and extension compared to the noninjured side. Pronation and supination were unaffected. These results are demonstrated in Table 1.

Radiographs revealed abnormal posttraumatic morphology (Fig. 6): partial closure of the distal radial physeal plate or posttraumatic bony bridging with evidence of distal radius growth arrest resulting in a (new) positive ulnar variance.

It should be noted that the case we present was additionally complex due to the presence of a concomitant distal radius fracture. The standard management of distal radius fractures was described by Carson et al. in 2006, who stated that "fractures of the distal radial physis ... heal quickly ... requiring only 3 to 4 weeks of immobilization" [4,5]. In addition, the evidence suggests that 4 to 8 weeks of immobilization is appropriate for conservative scaphoid fracture management [4,6]. There is very sparse further research available to recommend how to manage other carpal fractures in the pediatric population; therefore, we used this evidence. Furthermore, a clinical examination is preferred to a radiographic evaluation in young children with hand and wrist injuries for two reasons: (1) reducing exposure of the patient to ionizing radiation; and (2) incomplete ossification of the carpal bones, which makes fracture assessment difficult on plain radiographs. Thus, we provided immobilization until clinical union (i.e., the absence of pain at the fracture site on palpation, stressing of the fracture, or during range of motion exercises).

Ethics statement

Informed consent for publication of the research details and clinical images was obtained from the patient.

Table 1. Range of movement in the noninjured limb versus the injured limb, 3 years after injury

Movement	Range of movement (°)						
Movement	Left (noninjured)	Right (injured)					
Flexion	85	75					
Extension	70	60					
Pronation	90	90					
Supination	90	90					

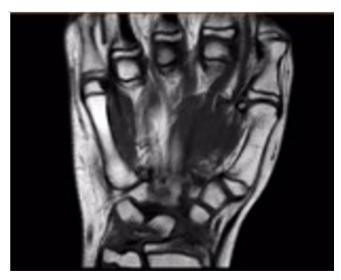

Fig. 5. Coronal magnetic resonance imaging of the wrist confirming no evidence of healing of lunate fracture.

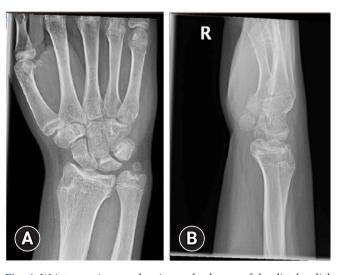

Fig. 6. Wrist x-ray images showing early closure of the distal radial growth plate and consequent ulnar variance. (A) Anteroposterior view. (B) Lateral view.



DISCUSSION

The lunate's anatomical position and surrounding structures may explain why lunate fractures are often associated with other bony and soft tissue injuries, and may result in instability and pain. The lunate is the central carpal bone in the proximal row, and its position makes it difficult to view radiographically as there is significant overlap with other carpals on many radiographic views [7]. It is crescent-shaped, with a convex articular facet facing the radius, and a concave single or dual articular surface distally, facing the capitate. Along with the triquetrum and scaphoid, the lunate forms the distal articular surface of the radiocarpal joint and it articulates with the triangular fibrocartilage complex. Multiple ligamentous attachments of the lunate, including the scapholunate and lunotriquetral ligaments, indicate dislocation as an inherently severe injury. One proposed mechanism of lunate fracture is direct axial compression, driving the capitate into the lunate. There are few evidence-supported risk factors for lunate fractures, but one appears to be positive ulnar variance [8].

Adult lunate fractures are categorized using the Teisen classification system, based on the anatomic orientation of fracture patterns [9]; however, these do not provide prognostic value. They can be recognized by disruption of the radius-lunate-capitate axis on a lateral radiograph (normal axis demonstrated in Fig. 7), if it is not clear on the anteroposterior view [10].

In adults, the lunate is mainly covered in cartilage, and it is therefore relatively insensate [11]. Its vascular supply is often twofold, with dorsal and palmar surfaces supplied by the radiocarpal and intercarpal arch; however, 20% of all lunates have a single-vessel supply [12]. This means that missed lunate fractures may lead to avascular necrosis and resulting chronic pain, which is termed Kienböck disease [13]. Only one case report [14] thus far has documented the progression of a pediatric lunate fracture to Kienböck disease, with unclear original pathology. However, there may be reporting bias regarding this possibility due to a lack of thorough follow-up.

Pediatric fractures involve a growth plate in 15% to 30% of cases [15], often at the distal radius. The most commonly fractured carpal bone in children is the scaphoid, with an incidence of 0.4% of all pediatric fractures [16]. Of carpal bone fractures, scaphoid fractures are the most common (73.5%), followed by triquetral fractures (18.0%), with lunate fractures making up a significantly smaller proportion of the total (0.5%) [9].

Pediatric lunate fractures are rare, and as a result, little high-level evidence has been published. The evidence found in a literature search is presented in Table 2 [14,17–27]. Current manage-

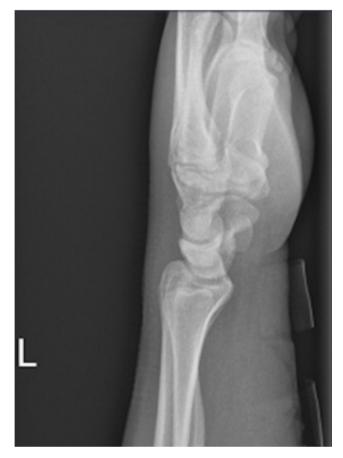

Fig. 7. Demonstrating the radius-lunate-capitate view on a lateral anatomically normal x-ray.

ment is often based on case series and reports of other carpal fractures, often in adult populations.

Nonunion of pediatric carpal fractures is extremely rare, with the first reported nonunion of a pediatric scaphoid fracture described by Southcott and Rosman [28] in 1977. Despite their scarcity in the literature, more recently, Rodriguez-Alejandro et al. [27] reported the case of a hook of hamate nonunion in a 12-year-old baseball player. This case likely resulted in nonunion due to repeated misdiagnoses on sequential plain radiographs by multiple healthcare professionals. The definitive and successful management involves surgical excision of the hook of hamate. That case report described a full return of function and no patient complaints 2 years after operation.

Previous case reports have demonstrated good long-term results from both nonoperative and operative management of pediatric carpal fractures, but the length of follow-up has often been a limitation. Most reports only have a 3-year follow-up, which may not be sufficient to understand the long-term consequences of these injuries.



Table 2. Case reports of pediatric carpal fractures (excluding scaphoid fractures)

of 1)°) 5°) P	° 45°						
Range of motion	Full	Full	1	1	1	1	1	Flexion, 70° (vs. 90°) Extension, 85° (vs. 95°) Normal grip strength	Flexion, 68° Extension, 45°	Full	Full	1	Full	1	Full
X-ray finding	Union	Union	Sclerosis	Union	Union	Union	Union	Union	Union	Union	Union	Delayed union post-ORIF	Union		Nonunion (excised hook of hamate)
Outcome		3 mo	3.5 wk	6 wk	4 wk	4 wk	3 wk	3 yr	30 mo	14 mo	6 wk	$18\mathrm{wk}^\mathrm{a)}$	3 mo	No mention of fol- low-up	Excision of hook of hamate after non-
Management	O	C	O	O	O	O	O	ω	S	O	C	C + delayed S + bone graft	S	O	W
Mechanism of injury	Fall	Fall (from 2 m)	FOOSH	MTC	Fall (from 1 m)	MTC	MTC	MTC	Nontraumatic	Wrist caught in iron gates	FOOSH	FOOSH	MTC	Nontraumatic	Hitting ball with a baseball bat
Imaging	X-ray	X-ray	X-ray	1	1	1	1	X-ray	ion X-ray + MRI	ion X-ray + MRI	MRI	ion X-ray + CT	CI	ion MRI	ion MRI
Detection	Immediate	Immediate	Delay of 24 day	Female Immediate	Female Immediate	Female Immediate	Immediate	Delay of 24 hr	Delayed presentation X-ray + (6 mo) MRI	Delayed presentation X-ray + (3 mo) MRI	Immediate	Delayed presentation X-ray + CT FOOSH (2 mo)	Immediate	Delayed presentation MRI (3 mo)	Delayed presentation MRI (3 mo)
Sex	Male	Male]	Male	Female 1	Female]	Female 1	Male	Male	Male	Male	Male]	Male	Male]	Male	Male
Age (yr)	17	10	6	13	12	14	16	12	13	9	14	16	11	13	12
Displacement	None	None	None	None	None	None	None	1	None	None	Yes	Minimal	Yes	Yes	None
Carpal		Capitate	Capitate	Capitate	Triquetrum	Trapezoid	Hamate	Capitate		Capitate		Capitate	Pisiform	Pisiform	
Study	Adler and Shaftan [17] Capitate (1962)	Young [18] (1986)	Gibbon and Jackson [19] (1989)	Wulff and Schmidt [20] (1998)	Sawant and Miller [21] Capitate (2000)	Ferlic et al. [14] (2003) Lunate	Kuniyoshi et al. [22] (2005)	Horras et al. [23] (2012) Triquetrum	Cooney and Stuart [24] (2013)	Hurni et al. [25] (2015) Pisiform	Covelli et al. [26] (2018) Pisiform	Rodriguez-Alejandro Hamate et al. [27] (2021)			

C, conservative; FOOSH, fall on an outstretched hand; MTC, motor traffic collision; S, surgical; MRI, magnetic resonance imaging; CT, computed tomography; ORIF, open reduction and internal fixation.

^{a)}Sclerosis only; delayed ORIF + bone grafting to union, 38 weeks postfixation union + wrist flexion to 80°, wrist extension to 60°.



A case report by Bhatnagar et al. [29] highlighted a good clinical outcome following nonoperative management of an active 11-year-old boy with multiple carpal fractures. They demonstrated asymptomatic full range of motion of the wrist at a 3-year follow-up, despite CT scanning at this stage showing nonunion of the hamate fracture.

Clarke et al. [30] reported a case of an 11-year-old boy with spontaneous union 2 years following a conservatively managed waist-of-scaphoid fracture. This caused persistent wrist pain between 18 and 24 months, prior to radiographic evidence of union. This may highlight the need to review the pediatric definition of healing timelines when defining delayed union and nonunion in children.

Similarly, there have been good clinical outcomes with operative management. Kamano et al. [31] showed effective results in a child with multiple carpal fractures treated with wire fixation and followed for 29 months. In 2009, Foley and Patel [32] also demonstrated similar outcomes in a 10-year-old boy treated with Kirschner wires for scaphoid, capitate, and triquetrum fractures. In this patient, bone union was achieved and there was pain-free full range of movement of the wrist at a 1-year follow-up. DeCoster et al. [33] also reported initial good clinical outcomes following open reduction with internal fixation of distal radius, scaphoid, lunate, and triquetral fractures with gross displacement in a 10-year-old boy at 1 year, but described delayed abnormal carpal development. Ferlic et al. [14] operatively managed a delayed presentation of Kienböck disease with radial shortening.

There is evidence for management of other carpal injuries, with established protocols for scaphoid nonunion in the pediatric population to be anatomically reduced with stable fixation, with or without bone grafting. The management of other types of carpal nonunion in children, and particularly the lunate, is much less clear. Wyrick et al. [34] advocated for open reduction and internal fixation in all displaced pediatric carpal fractures.

In our case, the patient was nonoperatively managed following the initial reduction of the distal radius fracture. However, the following questions remain: (1) What follow-up time is appropriate for pediatric carpal fractures to identify delayed consequences of injury, and delayed union? (2) Should lunate fixation be performed at the primary operation? (3) Is lunate nonunion detrimental to wrist function and does it cause chronic pain? (4) Should delayed open reduction with internal fixation, with or without bone grafting, be performed simply to achieve union or only in the presence of symptoms?

CONCLUSIONS

Pediatric carpal fractures are rare and easily missed, and their long-term impact remains unknown. A high index of suspicion is required in order to make an accurate diagnosis and ensure that occult injuries are not missed. No evidence exists regarding the specific management of pediatric lunate fractures, and good outcomes have been reported in both operatively and nonoperatively managed cases. The rate of Kienböck disease is unclear in the pediatric population. We present a case of nonoperative management based on the patient's symptoms. Although successful in the short to mid-term, this has resulted in some limitation of function after 3 years. We are still unable to comment on the long-term prognosis of this injury, but will continue to follow his progress. If a nonoperative approach is to be taken, we recommend immobilization in a cast for a minimum of 4 weeks and a maximum of 8 weeks.

ARTICLE INFORMATION

Author contributions

Conceptualization: all authors; Formal analysis: all authors; Methodology: al authors; Project administration: all authors; Visualization: all authors; Writing-original draft: all authors; Writing-review & editing: all authors. All authors read and approved the final manuscript.

Conflicts of interest

The authors have no conflicts of interest to declare.

Funding

The authors received no financial support for this study.

Data availability

Data sharing is not applicable as no new data were created or analyzed in this study.

REFERENCES

- 1. Goddard N. Carpal fractures in children. Clin Orthop Relat Res 2005;(432):73-6.
- 2. Vigler M, Aviles A, Lee SK. Carpal fractures excluding the scaphoid. Hand Clin 2006;22:501-16.
- 3. Nellans KW, Chung KC. Pediatric hand fractures. Hand Clin 2013;29:569-78.
- 4. Woolridge DP, Kilgore K. Pediatric upper extremity injuries.



- Pediatr Clin North Am 2006;53:41-67.
- 5. Bochang C, Jie Y, Zhigang W, Weigl D, Bar-On E, Katz K. Immobilisation of forearm fractures in children. J Bone Joint Surg Br 2005;87:994-6.
- 6. Vahvanen V, Westerlund M. Fracture of the carpal scaphoid in children: a clinical and roentgenological study of 108 cases. Acta Orthop Scand 1980;51:909-13.
- 7. Welling RD, Jacobson JA, Jamadar DA, Chong S, Caoili EM, Jebson PJ. MDCT and radiography of wrist fractures: radiographic sensitivity and fracture patterns. AJR Am J Roentgenol 2008;190:10-6.
- 8. Titus SJ, Deitche WS. Chapter 18: wrist and hand fractures. In: Seidenberg PH, Beutler AI, editors. The sports medicine resource manual. Saunders; 2008.
- 9. Teisen H, Hjarbaek J. Classification of fresh fractures of the lunate. J Hand Surg Br 1988;13:458-62.
- 10. Kannikeswaran N, Sethuraman U. Lunate and perilunate dislocations. Pediatr Emerg Care 2010;26:921-4.
- 11. Cooney WP. The wrist: diagnosis and operative treatment. 2nd ed. Lippincott Williams & Wilkins; 2010.
- 12. Kaewlai R, Avery LL, Asrani AV, Abujudeh HH, Sacknoff R, Novelline RA. Multidetector CT of carpal injuries: anatomy, fractures, and fracture-dislocations. Radiographics 2008;28: 1771-84.
- 13. Bedel C, Coskun G, Turkoglu S. Avascular necrosis of lunate bone: Kienbock disease. J Surg Med 2018;2:387-8.
- 14. Ferlic RJ, Lee DH, Lopez-Ben RR. Pediatric Kienböck's disease: case report and review of the literature. Clin Orthop Relat Res 2003;(408):237-44.
- 15. Mizuta T, Benson WM, Foster BK, Paterson DC, Morris LL. Statistical analysis of the incidence of physeal injuries. J Pediatr Orthop 1987;7:518-23.
- 16. Faouzi HM. Scaphoid fracture associated with distal radius fracture in children: a case report. Chin J Traumatol 2009; 12:187-8.
- 17. Adler JB, Shaftan GW. Fractures of the capitate. J Bone Joint Surg Am 1962;44:1537-47.
- 18. Young TB. Isolated fracture of the capitate in a 10-year-old boy. Injury 1986;17:133-4.
- 19. Gibbon WW, Jackson A. An isolated capitate fracture in a 9-year-old boy. Br J Radiol 1989;62:487-8.
- 20. Wulff RN, Schmidt TL. Carpal fractures in children. J Pediatr

- Orthop 1998;18:462-5.
- 21. Sawant M, Miller J. Scaphocapitate syndrome in an adolescent. J Hand Surg Am 2000;25:1096-9.
- 22. Kuniyoshi K, Toh S, Nishikawa S, Kudo S, Ogawa T, Pegoli L. Long-term follow-up of a malunited, isolated fracture of the capitate in a 6-year-old boy. J Pediatr Orthop B 2005;14: 46-50.
- 23. Horras N, Barthlen W, Wildbrett P. A rare case of an isolated triquetrum body fracture in a 14-year-old boy. Afr J Paediatr Surg 2012;9:157-8.
- 24. Cooney AD, Stuart PR. Symptomatic nonunion of an isolated capitate fracture in an adolescent. J Hand Surg Eur Vol 2013; 38:565-7.
- 25. Hurni Y, Fusetti C, de Rosa V. Fracture dislocation of the pisiform bone in children: a case report and review of the literature. J Pediatr Orthop B 2015;24:556-60.
- 26. Covelli J, Schallert EK, Kan JH, Pederson WC. Hamate-pisiform coalition complicated by fracture in a pediatric patient. Radiol Case Rep 2018;13:1163-5.
- 27. Rodriguez-Alejandro OE, Olivella G, Torres-Lugo NJ, Echegaray GJ, Ramirez N, Foy-Parrilla CA. Non-union in a hook of hamate fracture of a skeletally immature baseball player. Trauma Case Rep 2021;35:100523.
- 28. Southcott R, Rosman MA. Non-union of carpal scaphoid fractures in children. J Bone Joint Surg Br 1977;59:20-3.
- 29. Bhatnagar G, Crone D, Ahmed H. Paediatric multiple carpal fractures: a case report. Inj Extra 2008;39:247-9.
- 30. Clarke JV, Ramjug SD, Barnes SJ. Established scaphoid nonunion progressing to spontaneous union in a child. Inj Extra 2006;37:170-1.
- 31. Kamano M, Fukushima K, Honda Y. Multiple carpal bone fractures in an eleven-year-old. J Orthop Trauma 1998;12:
- 32. Foley K, Patel S. Fractures of the scaphoid, capitate and triquetrum in a child: a case report. J Orthop Surg (Hong Kong) 2012;20:103-4.
- 33. DeCoster TA, Faherty S, Morris AL. Case report: pediatric carpal fracture dislocation. J Orthop Trauma 1994;8:76-8.
- 34. Wyrick JD, Youse BD, Kiefhaber TR. Scapholunate ligament repair and capsulodesis for the treatment of static scapholunate dissociation. J Hand Surg Br 1998;23:776-80.