# **Original Article**

Clin Shoulder Elbow 2022;25(3):173-181 https://doi.org/10.5397/cise.2022.01046



elSSN 2288-8721

# Significant radiologic factors related to clinical outcomes after arthroscopic rotator cuff retear repair

Min-Su Joo, Jeong-Woo Kim

Department of Orthopedic Surgery, Wonkwang University Hospital, Iksan, Korea

**Background:** Healing of the tendon itself is not always related to successful clinical outcomes after rotator cuff repair. It was hypothesized that certain radiologic factors affecting clinical outcomes could exist in case of the retear after arthroscopic rotator cuff repair (ARCR) and the radiologic factors could help predict clinical process. The purpose of this study was to identify the radiologic factors associated with clinical outcomes of the retear after ARCR.

**Methods:** Between January 2012 and December 2019, among patients with sufficient footprint coverage for ARCR, 96 patients with Sugaya classification 4 or higher retear on follow-up magnetic resonance imaging were included. The association between clinical outcomes such as American Shoulder and Elbow Surgeons (ASES) score, Constant score and range of motion and radiologic variables such as initial tear dimension, retear dimension, variance of tear dimension, critical shoulder angle, acromial index, and acromiohumeral distance was analyzed.

**Results:** Preoperatively, the ASES and Constant scores were  $59.81\pm17.02$  and  $64.30\pm15.27$ , respectively. And at the last follow-up, they improved to  $81.56\pm16.29$  and  $78.62\pm14.16$ , respectively (p<0.01 and p<0.01). In multiple linear regression analysis, the variance of the medio-lateral dimension of tear had statistically significant association with the ASES and Constant scores (p<0.01 and p=0.01).

**Conclusions:** In patients with the retear after ARCR, the variance in the mediolateral dimension of tear had significantly negative association with the clinical outcomes. This could be considered to be reference as relative criteria and needed more sample and mechanical study.

Keywords: Information system; Radiology; Rotator cuff; Tears; Retears

## **INTRODUCTION**

Arthroscopic rotator cuff repair is widely performed, and many studies have reported good clinical results after this procedure [1,2]. However, the rate of retear ranges from 11% to 57% [3-5]. Even though the need for revision surgery due to failure of healing of the rotator cuff has been reported [6,7], healing of the tendon alone is not always related to a successful clinical outcome [5,8]. However, there have been reports of pain relief and return

of function even when the healing of the tendons is lacking without revision surgery [1,9,10]. Therefore, understanding the clinical outcomes in patients with rotator cuff retears to identify associated factors is important. The rate and causes of good and poor clinical outcomes after rotator cuff retears are not well established.

Based on the hypothesis that specific radiologic variables could affect clinical outcomes after rotator cuff repairs, we tested and analyzed these radiologic factors for associations with rotator cuff retear clinical outcomes. The radiologic variables tested in-

Received: May 31, 2022 Revised: August 9, 2022 Accepted: August 9, 2022

Correspondence to: Jeong-Woo Kim

Department of Orthopedic Surgery, Wonkwang University Hospital, 895 Muwang-ro, Iksan 54538, Korea Tel: +82-63-859-1360, Fax: +82-63-852-9329, E-mail: serina@wonkwang.ac.kr, ORCID: https://orcid.org/0000-0002-1283-0058

Financial support: None. Conflict of interest: None.

Copyright© 2022 Korean Shoulder and Elbow Society.

This is an Open Access article distributed under the terms of the Creative Commons Attribution Non-Commercial License (http://creativecommons.org/licenses/by-nc/4.0/) which permits unrestricted non-commercial use, distribution, and reproduction in any medium, provided the original work is properly cited.

cluded initial tear dimension [11,12], critical shoulder angle (CSA) [13], acromiohumeral distance [13] and acromial index (AI) [14]. These were reported as predisposing factors for rotator cuff retear in a previous study and included retear dimension and variance of initial tear and retear dimension. The purpose of this retrospective study was to identify whether the radiologic factors tested are associated with clinical outcomes. The statistically significant radiologic factors could provide a treatment option reference for the patients experiencing retear after arthroscopic rotator cuff repair.

### **METHODS**

This retrospective study was approved by the Institutional Review Board of Wonkwang University Hospital (IRB No. WKUHIRB-2021-04-007). Informed consent was confirmed by the IRB as unnecessary papers.

#### **Study Sample**

Between January 2012 and December 2019, a total of 1,171 arthroscopic rotator cuff repairs were performed by a single surgeon. Patient records were reviewed to obtain demographic data, pre- and postoperative clinical scores, range of motion (ROM) values, and radiographic and operative data from the blinded orthopedic surgeon (MSJ). Clinical scores, ROM values, and radiographic data were routinely obtained at the 3-, 6-, 12-, and 24-month follow-up after surgery. When a decision that revision surgery was necessary due to retear of the rotator cuff was made, the data immediately prior to the revision was used as last follow-up data.

The inclusion criteria for this study were (1) patients who underwent arthroscopic repair of rotator cuff tears with sufficient footprint coverage to reduce bias related to the influence of footprint coverage, (2) patients for whom pre- and operative magnetic resonance imaging (MRI) evaluation was possible and consented to, (3) patients with a tear  $\geq$  Sugaya classification 4 as observed on postoperative MRI, (4) patients for whom the double-row transosseous equivalent surgical technique (modified suture bridge technique) was used.

Patients in whom footprint coverage could not be achieved due to massive tears, had arthritic changes (glenohumeral osteoarthritis and rotator cuff arthropathy), or had partial thickness tears <Sugaya classification 4 as observed on follow-up MRI were excluded. Those who underwent concomitant subscapularis repair were also excluded. This study included 96 patients who met the inclusion criteria, and the detailed process for patient enrollment is summarized (Fig. 1). The necessity of revision surgery was determined by considering demands and activity level among the patients with poor clinical scores (American Shoulder and Elbow Surgeons [ASES] <70 or Constant score <60) [15,16] for more than 6 months after surgery. In these revision cases, the data before revision surgery were applied. There were no cases of revision due to stiffness and other causes such as infection.

#### Demographics

Demographic variables included sex, age, dominant arm involvement, history of ipsilateral shoulder trauma, presence of inflammatory arthritis (rheumatic arthritis, systemic lupus erythematosus, or ankylosing spondylitis), concurrent diabetes mellitus diagnosis, and positive smoking status. This information is routinely documented at the time of hospitalization.

#### **Clinical Evaluation**

Pre- and postoperative ASES scores and Constant scores with an examination of the active ROM, including forward elevation, abduction, external rotation and internal rotation behind the back, were evaluated by the outpatient physiotherapist specializing in orthopedics. For internal rotation, the most proximal point at which the tip of the thumb touched the spinous process was scored based on contiguously numbered groups: T1–12, 1–12; L1–5, 13–17; buttock 18; and greater tubercle of the proximal femur 19 [17].

#### **Radiologic Evaluation**

Pre- and postoperative standard radiographs of the shoulder (anteroposterior [AP], true AP, scapular Y, and axillary views) were evaluated. Two orthopedic physicians (MSJ and KLK) inde-

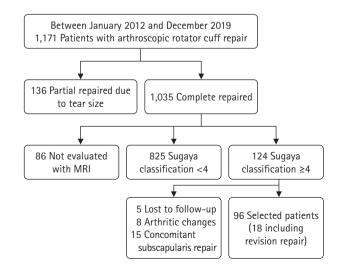

Fig. 1. Study flowchart. MRI: magnetic resonance imaging.

pendently reviewed the preoperative radiographs to assess the CSA, AI, and acromiohumeral interval (Fig. 2). The CSA was measured as defined by Moor et al. [18], using a line connecting the superior and inferior bone margins of the glenoid and an intersecting line drawn from the inferior bone margin of the glenoid to the most lateral border of the acromion. The AI was measured as the value obtained by dividing the distance from the glenoid plane to the lateral border of the acromion by the distance from the glenoid plane to the lateral aspect of the humeral head. The acromiohumeral interval was measured as the shortest distance from the inferior surface of the acromion to the superior aspect of the humerus in the true AP view [19]. When a subacromial spur was present, the shortest distance between the spur and humeral head was measured.

Pre- and postoperative MRIs were performed. Khazzam et al. [20] reported that intact repaired rotator cuffs or full-thickness retears can be identified with moderate reliability using MRI after rotator cuff repair, and Iannotti et al. [21] reported that retears primarily occurred between 6 and 26 weeks after arthroscopic rotator cuff repair. Accordingly, postoperative MRI was routinely evaluated with the consent of the patient to identify the condition of the repaired cuff independently of clinical symptoms. MRI was performed at least 6 months (mean,  $8.64 \pm 2.72$  months) postoperatively.

A 3-T imaging unit (Achieva; Philips Healthcare, Best, the Netherlands) equipped with a dedicated shoulder coil (4-channel SENSE shoulder coil, Philips Healthcare) was used to obtain the MR images. The sequences and parameters of the MRI were: axial turbo spin-echo T2-weighted (field of view [FOV],  $140 \times 140$  mm; repetition time/echo time [TR/TE], 3,800/80; matrix, 256 × 255; section thickness, 2.0 mm; and intersection gap, 0.2 mm), oblique coronal turbo spin-echo T2-weighted (FOV,  $140 \times 140$  mm; TR/TE, 3,500–4,000/80; matrix, 350 × 248; section thickness, 2.0 mm; and intersection gap, 0.5 mm), oblique coronal fat-saturated T2-weighted (FOV,  $140 \times 140$  mm; TR/TE, 3,500–4,000/80; filp angle, 90°; matrix, 256 × 255; section thickness, 2.0 mm; and intersection gap, 0.5 mm), and oblique sagittal turbo spin-echo T2-weighted (FOV,  $140 \times 140$  mm; TR/TE, 5,400–6,000/80; matrix, 232 × 230; section thickness, 2.0 mm; and intersection gap, 0.5 mm).

Tendon integrity was classified based on postoperative MRI findings proposed by Sugaya et al. [22]: type I, a repaired rotator cuff with sufficient thickness and homogeneous low intensity on each image; type II, sufficient thickness associated with a partial high-intensity area; type III, insufficient thickness without discontinuity; type IV, presence of a minor discontinuity in more than one image, suggesting a small tear; and type V, presence of a major discontinuity on each image, suggesting a medium or large tear. Thus, types I, II, and III represent healing of rotator cuffs, while types IV and V represent retears.

The maximum mediolateral lengths and AP widths of pre- and postoperative tears were measured using the protocol of Davidson et al. (Fig. 3) [23], and variance of tear dimension was calculated by subtracting the preoperative dimension from the postoperative dimension for mediolateral lengths and AP widths, respectively. Two orthopedic physicians (MSJ and KLK) inde-

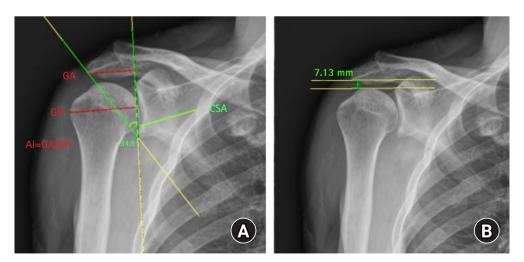

**Fig. 2.** Measurement of critical shoulder angle (CSA), acromial index (AI), and acromiohumeral interval (AHI) on anteroposterior shoulder radiographs. (A) CSA is formed by a line connecting the inferior with the superior border of the glenoid fossa and another line connecting the inferior border of the glenoid with the most inferolateral point of the acromion. AI is the distance from the glenoid plane to the lateral border of the acromion (GA) divided by the distance from the glenoid plane to the most lateral aspect of the humeral head (GH). (B) AHI is measured as the shortest distance from the inferior surface of the acromion to the superior aspect of the humerus.

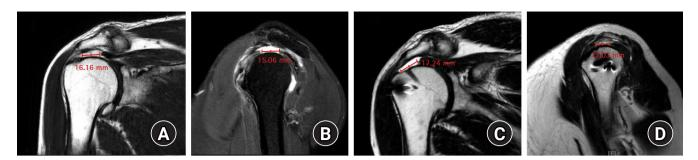

**Fig. 3.** Measuring pre- and postoperative tears using the magnetic resonance imaging (MRI) protocol of Davidson et al. [23]. (A) Preoperative maximal mediolateral length on T2-weighted coronal oblique MRI view. (B) Preoperative anterior to posterior widths on T2-weighted sagittal oblique MRI view. (C) Postoperative maximal mediolateral length on T2-weighted coronal oblique MRI view. (D) Postoperative anterior to posterior widths on T2-weighted sagittal oblique MRI view.

pendently reviewed the radiographs and magnetic resonance images to assess the measurement variables. The intraclass correlation coefficient was used to assess interobserver reliabilities for agreement regarding measured values. Correlation was determined to be poor if the coefficient was <0.4, marginal if  $\geq$  0.4 and  $\leq$  0.75, and good if >0.75 [24].

#### **Statistical Analysis**

All continuous variables were tested for normality using the Kolmogorov-Smirnov test. Measurements were expressed as mean ± standard deviation with 95% confidence intervals for continuous variables that complied with normal assumptions. The independent t-test or Mann-Whitney U-test were used for categorical variables such as sex, diagnosis of concurrent diabetes mellitus, positive smoking status, involvement of the dominant arm, and involvement of ipsilateral shoulder trauma to identify correlations with the clinical outcomes (ASES score and Constant score). Pearson correlation analysis was used for age, which is a continuous variable.

In univariate analysis of radiologic results, a simple linear regression analysis was used for continuous variables, and significant variables with p < 0.05 in the univariate analysis were included in the multivariate analysis. In the multivariate analysis, multiple linear regression analysis was performed in a stepwise manner using variables that showed statistical significance in the univariate analysis. This allowed for the identification of important factors associated with clinical functional scores. Statistical significance was set at p < 0.05. Statistical analysis was performed using IBM SPSS ver. 26.0 (IBM Corp., Armonk, NY, USA).

## **RESULTS**

#### **Demographic Data and Clinical Outcomes**

The mean follow-up period was 26.91 ± 8.15 months. As indicat-

ed in the flow chart (Fig. 1), five cases were lost to follow-up, eight cases of arthritic changes including rotator cuff arthropathy and 15 cases of concomitant subscapularis repair were excluded among 124 patients diagnosed with rotator cuff retear. Clinical and radiologic data from 18 patients who had revision repair surgery were analyzed before revision surgery. Postoperative MRI was performed at an average of  $8.64 \pm 2.72$  months. At the last follow-up, the ASES and Constant scores were  $81.56 \pm 16.29$  and  $78.62 \pm 14.16$ , respectively; the ROM was  $152.13^{\circ} \pm 28.81^{\circ}$ ,  $57.59^{\circ} \pm 18.83^{\circ}$ , and  $12.41 \pm 5.72$  points in forward elevation, external rotation, and internal rotation, respectively. The p-values for preoperative and postoperative statistical significance are indicated in Table 1. There was no significant correlation between the clinical scores (ASES and Constant scores) and demographic variables (Table 2).

#### **Radiologic Results**

In the univariable analysis, the ASES at the last follow-up was significantly associated with the CSA, retear length (the mediolateral dimension of the retear), variance in the tear width, and variance in the tear length. The Constant score was significantly correlated with the CSA, variance in the tear width, and variance in the tear length (Table 3). Stepwise multiple linear regression analysis was used to identify variables with significant associations with ASES score and Constant score in univariable analyses. Both ASES and Constant scores were significantly associated with the variance in the tear length (Table 4).

The multiple regression analysis model for the ASES score was appropriate, F=11.153 (p<0.001) and adjusted  $R^2$ =0.476, indicating 47.6% explanatory power. The variance in the retear length was B=-0.729 (p=0.002), indicating a 7.29 decrease per 1 mm increase in the tear length variance. Similarly, the multiple regression analysis model for Constant score was appropriate, F=12.685 (p<0.001), and adjusted  $R^2$ =0.503, indicating 50.3% explanatory

| Table 1. Clinical outcomes preoperative and at | last follow-up |  |
|--|----------------|--|
|  |                |  |

. . . . .

| Variable                          | Preoperative       | Last follow-up     | p-value |
|-----------------------------------|--------------------|--------------------|---------|
| ASES score                        | $59.81 \pm 17.02$  | $81.56 \pm 16.29$  | < 0.001 |
| Constant score                    | $64.30 \pm 15.27$  | $78.62 \pm 14.16$  | < 0.001 |
| Active forward elevation (°)      | $144.21 \pm 35.19$ | $152.13 \pm 28.81$ | 0.067   |
| Active external rotation (°)      | $52.01 \pm 18.83$  | $57.59 \pm 18.83$  | 0.076   |
| Active internal rotation (point*) | $12.72 \pm 3.29$   | $12.41 \pm 5.72$   | 0.063   |

Values are presented as mean ± standard deviation.

ASES: American Shoulder and Elbow Surgeons.

. . . . . .

\*Point was based on contiguously numbered groups: T1-12 to 1-12, L1-5 to 13-17, buttock-18, and greater tubercle of the proximal femur-19.

| ariable                              | Value $(n = 96)$ | p-value of clinical outcomes at last follow-up |                |  |
|--------------------------------------|------------------|--|----------------|--|
| variable                             | value $(n = 96)$ | ASES score                                     | Constant score |  |
| Age at surgery (yr)                  | $67.9 \pm 7.11$  | 0.846  | 0.909          |  |
| Male:female                          | 51:45            | 0.496  | 0.754          |  |
| Dominant-side surgery                | 68 (70.83)       | 0.547  | 0.765          |  |
| Diabetes mellitus                    | 14 (14.58)       | 0.514  | 0.961          |  |
| Smoking                              | 18 (18.75)       | 0.185  | 0.140          |  |
| Body mass index (kg/m <sup>2</sup> ) | $25.26 \pm 3.59$ | 0.324  | 0.130          |  |
| Inflammatory arthritis               | 7 (7.29)         | *  | *              |  |
| Ipsilateral shoulder trauma history  | 2 (2.08)         | *  | *              |  |
| Follow-up (mo)                       | $26.91 \pm 8.15$ | -  | -              |  |
| Follow-up MRI (mo)                   | $8.64 \pm 2.72$  | -  | -              |  |

Values are presented as mean ± standard deviation or number (%).

ASES: American Shoulder and Elbow Surgeons, MRI: magnetic resonance imaging.

\*There were weak validity because comparable sample size was too small.

| Table 3. Univariable analy | sis of radiologic findings associate | ed with clinical outcomes after rotator cuff retear |
|----------------------------|--------------------------------------|---|
|                            |                                      |   |

| adiologic finding   | Value            | p-value of clinical outcomes at last follow-up |                |  |
|---|------------------|--|----------------|--|
| Radiologic finding  | value            | ASES score                                     | Constant score |  |
| AHI (mm)  | $9.59 \pm 1.57$  | 0.80   | 0.75           |  |
| CSA (°)   | $38.51 \pm 3.03$ | 0.02*  | 0.01*          |  |
| AI  | $0.71 \pm 0.07$  | 0.75   | 0.76           |  |
| Initial tear width (mm)                                     | $15.11 \pm 6.26$ | 0.70   | 0.48           |  |
| Initial tear length (mm)                                    | $19.61 \pm 7.57$ | 0.33   | 0.13           |  |
| Retear width (mm)   | $11.64 \pm 6.16$ | 0.06   | 0.10           |  |
| Retear length (mm)  | $14.56 \pm 8.75$ | 0.01*  | 0.19           |  |
| Variance in tear width <sup><math>\dagger</math></sup> (mm) | $-3.47 \pm 6.35$ | < 0.01*  | 0.01*          |  |
| Variance in tear length <sup>‡</sup> (mm)                   | $-5.04 \pm 7.91$ | < 0.01*  | < 0.01*        |  |

Values are presented as mean ± standard deviation.

ASES: American Shoulder and Elbow Surgeons, AHI: acromiohumeral interval, CSA: critical shoulder angle, AI: acromial index. \*Statistically significant; <sup>†</sup>Tear width: anterior to posterior dimension of tear; <sup>‡</sup>Tear length: mediolateral dimension on tear.

power. The variance in the tear length was B = -0.671 (p = 0.01), indicating that the Constant score decreased by 6.71 per 1 mm increase in the variance in the tear length (Table 5). The intraclass correlation coefficient indexes of interobserver reliability were 0.91, 0.88 and 0.79 for AHI, CSA and AI, respectively, and were 0.81 and 0.77 for variance in tear width and length.

## DISCUSSION

The results of the present study suggest that the enlarged mediolateral tear size (length) of the rotator cuff have significant negative association with the clinical outcomes of the retear after arthroscopic rotator cuff repair. The explanatory power of the variance of mediolateral tear length associating with ASES and constant score was 47.6% and 50.3%, respectively, which corresponded to a moderate level of more than 40%. Since the explanatory power is not at a high level, these results may be best used as a reference for meeting relative criteria.

As intrinsic anatomical factors, the CSA and AI have been reported to be significant factors in rotator cuff tear. In many studies, larger CSA and AI were reported to be associated with full-thickness tears of the rotator cuff [25]; however, the association with clinical outcomes after surgical rotator cuff repair is not consistent with the general consensus. Kirsch et al. [26] studied the association between the CSA and functional score 24 months after arthroscopic rotator cuff repair and reported that the CSA was not a significant predictor of clinical outcomes. However, Garcia et al. [13] reported that a large CSA was associated with

 
 Table 4. Multivariable linear regression analysis of radiologic findings associated with clinical outcomes after rotator cuff retear

| Clinical outcome | Radiologic finding      | p-value |
|------------------|-------------------------|---------|
| ASES score       | CSA                     | 0.06    |
|                  | Retear length           | 0.76    |
|                  | Variance in tear width  | 0.52    |
|                  | Variance in tear length | < 0.01* |
| Constant score   | CSA                     | 0.07    |
|                  | Variance in tear width  | 0.50    |
|                  | Variance in tear length | 0.01*   |

Multivariable linear regression analysis of radiologic findings associated with clinical outcomes after rotator cuff retear.

ASES: American Shoulder and Elbow Surgeons, CSA: critical shoulder angle.

\*Statistically significant.

worse postoperative functional outcomes. In addition, Ames et al. [27] reported that a larger AI after rotator cuff repair resulted in a lower satisfaction score, while Lee et al. [28] reported that an increase in the CSA or AI did not negatively affect functional outcomes.

In this study CSA and AI may have been factors affecting retear after rotator cuff repair; however, the analysis revealed no significant associations with clinical outcomes in patients with rotator cuff retear. The high CSA induces overload by increasing the cranially-directed shear force of the supraspinatus, and this mechanical overload of the tendon leads to a degenerative tear in the rotator cuff [29]. We assume that these mechanical effects influenced clinical outcomes; however, more detailed biomechanical study is needed to identify the degree of CSA influence.

Lee et al. [30] reported that the initial size of the rotator cuff tear may be a risk factor for a retear after repair. Gladstone et al. [31] and Wu et al. [32] identified initial tear size as an independent predictor of rotator cuff retear. Especially, in the study by Gladstone et al. [31], the initial tear size was reported to be the only independent predictor of rotator cuff retear in a multivariate analysis. In the present study, the sizes of the initial tear and retear, in both the mediolateral length and AP width, were not significantly associated with the clinical score. However, the variance in the mediolateral length, rather than in the AP width, had significant associations with the ASES and Constant scores.

In a study with a 5-year follow-up after rotator cuff repair, Gulotta et al. [33] found that for every 1 cm increase in initial tear size in the sagittal plane (anterior to posterior) on ultrasonography, the risk of defect increased 1.72 times. However, this group

 Table 5. Results of multivariable linear regression analysis (ASES and Constant scores)

| ′ariable —              | Unstandardize | d coefficient | Standardized coefficient | — t (p)         | TOL   | VIF   |
|-------------------------|---------------|---------------|--------------------------|-----------------|-------|-------|
|                         | В             | SE            | β                        |                 | IOL   |       |
| ASES score              |               |               |                          |                 |       |       |
| (Constant)              | 122.708       | 22.789        |                          |                 |       |       |
| Variance of tear length | -0.729        | 0.222         | -0.354                   | -3.280 (0.002*) | 0.874 | 1.145 |
| F (p)                   |               |               | 11.153 (p<0.001*)        |                 |       |       |
| Adjusted R <sup>2</sup> |               |               | 0.476                    |                 |       |       |
| Durbin-Watson           |               |               | 2.254                    |                 |       |       |
| Constant score          |               |               |                          |                 |       |       |
| (Constant)              | 114.047       | 19.676        |                          | 5.916           |       |       |
| Variance of tear length | -0.671        | 0.190         | -0.375                   | -3.529 (0.01*)  | 0.874 | 1.145 |
| F (p)                   |               |               | 12.685 (p<0.001*)        |                 |       |       |
| Adjusted R <sup>2</sup> |               |               | 0.503                    |                 |       |       |
| Durbin-Watson           |               |               | 2.287                    |                 |       |       |

ASES: American Shoulder and Elbow Surgeons, B: Unstandardized Coefficients, SE: Standard error,  $\beta$ : Standardized Coefficients, t (p): p-value for the t-test, TOL: tolerance, VIF: variance inflation factor, F (p): p-value for the F-test. \*Statistically significant. also reported that the risk of defects was not associated with clinical outcomes. These results are consistent with those of the present study. In this study, we evaluated pre- and postoperative magnetic resonance images, which are more precise than ultrasonography, to determine not only the size of the initial tears and retears but also the variance in size of initial tears and retears. Similar to the study mentioned above, the clinical outcome was found to be related more with the variance in the mediolateral length than that in the AP width. Thus, the clinical outcomes after rotator cuff retear may be worse in conditions that aggravate the medial retraction of the defect in the rotator cuff. Based on this, we have extrapolated that the medial and lateral sides must be carefully aligned without excessive tension during the repair of the rotator cuff. Dierckman et al. [34] evaluated the in-vivo tension applied to the rotator cuff tendon positioned at the medial versus lateral footprint during arthroscopic rotator cuff surgery and demonstrated a significant, 5.4-fold increase in tension when the tendon edge was reduced to the lateral as opposed to the medial footprint. Therefore, in cases in which coverage of the lateral footprint is barely possible, a reduction in the medial footprint with an appropriate tension would be better for prevention of medial retraction postoperatively.

Kim et al. [35] measured the dimensions of rotator cuff tears (AP and mediolateral) and the remaining tendinous portion of the rotator cuff in patients with rotator cuff tears and analyzed the relationship between tear dimensions and the remaining tendinous portion of the rotator cuff. These researchers showed that the remaining length of the tendinous portion became shorter as the mediolateral dimension of the rotator cuff tear increased but was not affected by the AP dimension of the tear. In the present study, as the length of the mediolateral tear increased, the remaining tendinous length of the rotator cuff decreased. This may have affected the clinical outcomes; however, these findings should be verified by specific mechanical study and additional studies with larger sample sizes.

There were several limitations to the current study. This study had the inherent weaknesses of a retrospective study. As the influence of concomitant procedures (acromioclavicular joint resection, biceps tenotomy, and biceps tenodesis) were not evaluated, those could have introduced bias. In seven patients with inflammatory arthritis as an underlying disease, there were no direct arthritis findings in the shoulder joint. However, the inflammatory arthritis could affect clinical outcomes indirectly. This study evaluated only patients with rotator cuff repair using the suture bridge technique and had low correlation when other repair techniques were applied. Rehabilitation can also create a bias because the start time of passive and active ROM exercises was personalized according to the degree of patient pain and the condition of the repaired rotator cuff assessed by ultrasound during follow-up. There is a possibility that the result of this study could not be applied universally due to the substantial number of exclusion criteria to reduce bias. Also, since explanatory power of variance in mediolateral tear length associating with ASES and Constant score was only moderate, this result should be used for reference only.

However, despite the retrospective nature of the study, the reduction of bias makes the findings significant. Linear regression analysis was used to reduce selection bias that may occur from dividing groups, and the same variables were demonstrated to have statistically significant results with the two clinical functional scores (ASES and Constant scores). This increased the relevance of the results. In patients with a retear after arthroscopic rotator cuff repair, radiologic evaluation demonstrated that the variance in the mediolateral tear length has significantly negative association with the clinical outcomes. Further prospective and mechanical studies are necessary to identify more specific factors that correlate with clinical outcomes after rotator cuff retear.

## ORCID

| Min-Su Joo    | https://orcid.org/0000-0002-5761-5116 |
|---------------|---------------------------------------|
| Jeong-Woo Kim | https://orcid.org/0000-0002-1283-0058 |

## REFERENCES

- Galatz LM, Ball CM, Teefey SA, Middleton WD, Yamaguchi K. The outcome and repair integrity of completely arthroscopically repaired large and massive rotator cuff tears. J Bone Joint Surg Am 2004;86:219-24.
- 2. Gazielly DF, Gleyze P, Montagnon C. Functional and anatomical results after rotator cuff repair. Clin Orthop Relat Res 1994;(304):43-53.
- **3.** Huijsmans PE, Pritchard MP, Berghs BM, van Rooyen KS, Wallace AL, de Beer JF. Arthroscopic rotator cuff repair with double-row fixation. J Bone Joint Surg Am 2007;89:1248-57.
- Tashjian RZ, Hollins AM, Kim HM, et al. Factors affecting healing rates after arthroscopic double-row rotator cuff repair. Am J Sports Med 2010;38:2435-42.
- Zumstein MA, Jost B, Hempel J, Hodler J, Gerber C. The clinical and structural long-term results of open repair of massive tears of the rotator cuff. J Bone Joint Surg Am 2008;90:2423-31.
- 6. Anderson K, Boothby M, Aschenbrener D, van Holsbeeck M. Outcome and structural integrity after arthroscopic rotator cuff repair using 2 rows of fixation: minimum 2-year follow-up. Am

J Sports Med 2006;34:1899-905.

- 7. Keener JD, Wei AS, Kim HM, et al. Revision arthroscopic rotator cuff repair: repair integrity and clinical outcome. J Bone Joint Surg Am 2010;92:590-8.
- Dodson CC, Kitay A, Verma NN, et al. The long-term outcome of recurrent defects after rotator cuff repair. Am J Sports Med 2010;38:35-9.
- **9.** Kim KC, Shin HD, Lee WY. Repair integrity and functional outcomes after arthroscopic suture-bridge rotator cuff repair. J Bone Joint Surg Am 2012;94:e48.
- Oh JH, Kim SH, Ji HM, Jo KH, Bin SW, Gong HS. Prognostic factors affecting anatomic outcome of rotator cuff repair and correlation with functional outcome. Arthroscopy 2009;25:30-9.
- Liem D, Lichtenberg S, Magosch P, Habermeyer P. Magnetic resonance imaging of arthroscopic supraspinatus tendon repair. J Bone Joint Surg Am 2007;89:1770-6.
- 12. Shin YK, Ryu KN, Park JS, Jin W, Park SY, Yoon YC. Predictive factors of retear in patients with repaired rotator cuff tear on shoulder MRI. AJR Am J Roentgenol 2018;210:134-41.
- Garcia GH, Liu JN, Degen RM, et al. Higher critical shoulder angle increases the risk of retear after rotator cuff repair. J Shoulder Elbow Surg 2017;26:241-5.
- 14. Li H, Chen Y, Chen J, Hua Y, Chen S. Large critical shoulder angle has higher risk of tendon retear after arthroscopic rotator cuff repair. Am J Sports Med 2018;46:1892-900.
- Cho CH, Song KS, Min BW, Jung GH, Lee YK, Sin HK. Anterolateral approach for mini-open rotator cuff repair. Int Orthop 2012;36:95-100.
- 16. Ziegler P, Kühle L, Stöckle U, et al. Evaluation of the Constant score: which is the method to assess the objective strength. BMC Musculoskelet Disord 2019;20:403.
- Oh JH, Kim SH, Shin SH, et al. Outcome of rotator cuff repair in large-to-massive tear with pseudoparalysis: a comparative study with propensity score matching. Am J Sports Med 2011; 39:1413-20.
- 18. Moor BK, Bouaicha S, Rothenfluh DA, Sukthankar A, Gerber C. Is there an association between the individual anatomy of the scapula and the development of rotator cuff tears or osteoarthritis of the glenohumeral joint?: a radiological study of the critical shoulder angle. Bone Joint J 2013;95:935-41.
- **19.** Petersson CJ, Redlund-Johnell I. The subacromial space in normal shoulder radiographs. Acta Orthop Scand 1984;55:57-8.
- **20.** Khazzam M, Kuhn JE, Mulligan E, et al. Magnetic resonance imaging identification of rotator cuff retears after repair: interobserver and intraobserver agreement. Am J Sports Med 2012;40:1722-7.

- 21. Iannotti JP, Deutsch A, Green A, et al. Time to failure after rotator cuff repair: a prospective imaging study. J Bone Joint Surg Am 2013;95:965-71.
- 22. Sugaya H, Maeda K, Matsuki K, Moriishi J. Functional and structural outcome after arthroscopic full-thickness rotator cuff repair: single-row versus dual-row fixation. Arthroscopy 2005;21:1307-16.
- 23. Davidson JF, Burkhart SS, Richards DP, Campbell SE. Use of preoperative magnetic resonance imaging to predict rotator cuff tear pattern and method of repair. Arthroscopy 2005; 21:1428.
- 24. Cheung S, Dillon E, Tham SC, et al. The presence of fatty infiltration in the infraspinatus: its relation with the condition of the supraspinatus tendon. Arthroscopy 2011;27:463-70.
- 25. Kim JR, Ryu KJ, Hong IT, Kim BK, Kim JH. Can a high acromion index predict rotator cuff tears. Int Orthop 2012;36:1019-24.
- 26. Kirsch JM, Nathani A, Robbins CB, Gagnier JJ, Bedi A, Miller BS. Is there an association between the "critical shoulder angle" and clinical outcome after rotator cuff repair. Orthop J Sports Med 2017;5:2325967117702126.
- 27. Ames JB, Horan MP, Van der Meijden OA, Leake MJ, Millett PJ. Association between acromial index and outcomes following arthroscopic repair of full-thickness rotator cuff tears. J Bone Joint Surg Am 2012;94:1862-9.
- 28. Lee M, Chen JY, Liow MH, Chong HC, Chang P, Lie D. Critical shoulder angle and acromial index do not influence 24-month functional outcome after arthroscopic rotator cuff repair. Am J Sports Med 2017;45:2989-94.
- **29.** Gerber C, Snedeker JG, Baumgartner D, Viehöfer AF. Supraspinatus tendon load during abduction is dependent on the size of the critical shoulder angle: a biomechanical analysis. J Orthop Res 2014;32:952-7.
- **30.** Lee YS, Jeong JY, Park CD, Kang SG, Yoo JC. Evaluation of the risk factors for a rotator cuff retear after repair surgery. Am J Sports Med 2017;45:1755-61.
- 31. Gladstone JN, Bishop JY, Lo IK, Flatow EL. Fatty infiltration and atrophy of the rotator cuff do not improve after rotator cuff repair and correlate with poor functional outcome. Am J Sports Med 2007;35:719-28.
- **32.** Wu XL, Briggs L, Murrell GA. Intraoperative determinants of rotator cuff repair integrity: an analysis of 500 consecutive repairs. Am J Sports Med 2012;40:2771-6.
- 33. Gulotta LV, Nho SJ, Dodson CC, et al. Prospective evaluation of arthroscopic rotator cuff repairs at 5 years: part II--prognostic factors for clinical and radiographic outcomes. J Shoulder Elbow Surg 2011;20:941-6.
- 34. Dierckman BD, Wang DW, Bahk MS, Burns JP, Getelman MH.

In vivo measurement of rotator cuff tear tension: medial versus lateral footprint position. Am J Orthop (Belle Mead NJ) 2016; 45:E83-90.

**35.** Kim KC, Shin HD, Kim BK, Cha SM, Park JY. Changes in tendon length with increasing rotator cuff tear size. Knee Surg Sports Traumatol Arthrosc 2012;20:1022-6.