J Genet Med 2022;19(1):32-37 https://doi.org/10.5734/JGM.2022.19.1.32 ISSN 1226-1769 (Print) 2383-8442 (Online)



From diagnosis to treatment of mucopolysaccharidosis type VI: A case report with a novel variant, c.1157C>T (p.Ser386Phe), in *ARSB* gene

Sukdong Yoo[®], Jun Lee[®], Minji Kim[®], Ju Young Yoon[®], and Chong Kun Cheon^{*®} Division of Medical Genetics and Metabolism, Department of Pediatrics, Pusan National University Children's Hospital, Yangsan, Korea

Mucopolysaccharidosis type VI (MPS VI) is an autosomal recessive lysosomal disorder caused by the deficiency of arylsulfatase B due to mutations in the *ARSB* gene. Here, we report the case of a Korean female with a novel variant of MPS VI. A Korean female aged 5 years and 8 months, who is the only child of a healthy non-consanguineous Korean couple, presented at our hospital for severe short stature. She had a medical history of umbilical hernia and recurrent otitis media. Her symptoms included snoring and mouth breathing. Subtle dysmorphic features, including mild coarse face, joint contracture, hepatomegaly, and limited range of joint motion, were identified. Radiography revealed deformities, suggesting skeletal dysplasia. Growth hormone (GH) provocation tests revealed complete GH deficiency. Targeted exome sequencing revealed compound heterozygous mutations in the *ARSB* genes c.512G>A (p.Gly171Asp; a pathogenic variant inherited from her father) and c.1157C>T (p.Ser386Phe; a novel variant inherited from her mother in familial genetic testing). Quantitative tests revealed increased urine glycosaminoglycan (GAG) levels and decreased enzyme activity of arylsulfatase B. While on enzyme replacement therapy and GH therapy, her height increased drastically; her coarse face, joint contracture, snoring, and obstructive sleep apnea improved; urine GAG decreased; and left ventricular mass index was remarkably decreased. We report a novel variant—c.1157C>T (p.Ser386Phe)—of the *ARSB* gene in a patient with MPS VI; these findings will expand our knowledge of its clinical spectrum and molecular mechanisms.

Key words: Growth disorders, Lysosomal storage diseases, Mucopolysaccharidosis VI, N-acetylgalactosamine-4-sulfatase.

Introduction

Mucopolysaccharidosis type VI (MPS VI), also known as Maroteaux–Lamy syndrome (OMIM #253200), is a rare lysosomal storage disorder caused by deficient activity of *N*-acetylgalactosamine-4-sulfatase or arylsulfatase B [1]. Mutations in the *ARSB* gene, located on chromosome 5q13-14, cause reduced or absent enzymatic activity, leading to progressive accumulation of glycosaminoglycans, mainly dermatan sulfate and chondroitin 4-sulfate, in multiple organs and tissues [1]. MPS VI is progressive, multisystemic disorder characterized by coarse facial features, dysostosis multiplex, short stature, cardiovascular and respiratory impairment, ocular abnormalities, and dermal thickening [1]. Rate of disease progression is widely varied from the rapidly progressing phenotype with the early onset usually before the age of 2 years to the slowly progressing phenotype with a slower clinical course and fewer systemic involvements [1]. In 2011, the estimated incidence of MPS VI ranged from 0.36

Received: 23 November 2021, Revised: 7 April 2022, Accepted: 11 April 2022, Published: 30 June 2022

^{*}Corresponding author: Chong Kun Cheon, M.D., Ph.D. 🔟 https://orcid.org/0000-0002-8609-5826

Department of Pediatrics, Pusan National University Children's Hospital, 20 Geumo-ro Mulgeum-eup, Yangsan 50612, Korea.

Tel: +82-55-360-3158, Fax: +82-55-360-2181, E-mail: chongkun@pusan.ac.kr

Conflict of interest: The authors declare that they do not have any conflicts of interest.

This is an open-access article distributed under the terms of the Creative Commons Attribution Non-Commercial License (http://creativecommons.org/licenses/by-nc/4.0/) which permits unrestricted non-commercial use, distribution, and reproduction in any medium, provided the original work is properly cited.

 $[\]ensuremath{\textcircled{C}}$ Copyright 2022 by the Korean Society of Medical Genetics and Genomics

to 1.30 per 100,000 live births [2]. In Korea, a unique case report of three patients with MPS VI has been documented [3].

In this study, we report a case of MPS VI with a novel variant in a Korean patient.

Case

A Korean female aged 5 years and 8 months, who is the only child of a healthy, non-consanguineous Korean couple, visited our hospital because of her severe short stature (-2.66 of height z-score). Her developmental milestones and intelligence level were normal. She had a medical history of umbilical hernia and recurrent otitis media. Her parents complained about her snoring, mouth breathing, and intermittent sleep apnea. Subtle dysmorphic features, such as mild coarse face, joint contracture, hepatomegaly (one finger breadths), and limited range of joint motion, were observed. Radiographic images showed deformities, which was suggestive of skeletal dysplasia include the following: metaphyseal fraying and widening of multiple bones; short, broad, irregular shaped metacarpal and metatarsal bones; genu valgum; deformed configurations in distal radius and ulna; poorly developed acetabulum and femoral head deformity; and malformation of thoracolumbar vertebral body (Fig. 1A-F). Growth hormone (GH) provocation tests revealed a complete GH deficiency. Initially, targeted exome sequencing (TES) was performed because skeletal abnormalities, such as MPS, were

suspected, and the result revealed a compound heterozygous mutation of the ARSB gene, c.512G>A (p.Gly171Asp), which was a pathogenic variant reported previously [3] inherited from the father, and c.1157C>T (p.Ser386Phe), which was a novel variant inherited from the mother. The c.1157C>T variant was predicted to be damaging and disease-causing by Polyphen-2 (score 0.989) (http://genetics.bwh.harvard.edu/pph2) and mutationTaster (score 0.999) (http://www.mutationtaster. org). Urine glycosaminoglycan (GAG) was elevated at 55.8 mg/ mmol Cr (reference range: <8.0 mg/mmol Cr), as revealed by the guantitative test. Liquid chromatography with tandem mass spectrometry (LC-MS/MS) assay for MPS through a dried blood spot revealed decreased arylsulfatase B activity (0.06 μ M/h; reference, $>3.45 \mu$ M/h). The functional independence measure showed a decreased score of 105/126, and minimal to maximal assistance was required when she tried to dress and bath. Hand movements, such as opening a cap or bag, were particularly challenging. Range of motion of the upper extremities was mildly limited in the shoulders, elbows, forearms, wrists, and fingers. Echocardiography revealed trivial mitral regurgitation and increased left ventricular mass index (LVMI). Volume of the liver and spleen was not increased in abdominal computed tomography (CT). Brain CT revealed diffuse cortical bone thickening, abnormal J-shaped sella turcica, and craniocervical junction narrowing, which was compatible with dysostosis multiplex (Fig. 1G). Ophthalmologic examination revealed corneal opacities.

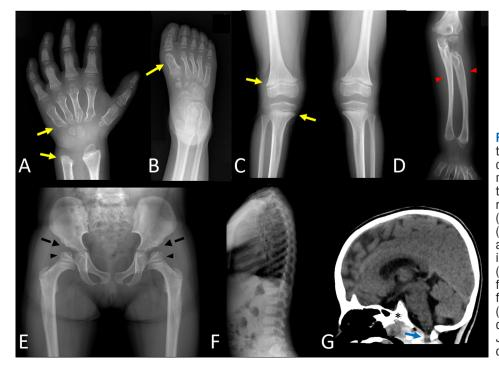

Fig. 1. Radiologic images of patient. Metaphyseal fraying and widening of metacarpal and metatarsal bones, distal ulnar metaphysis, distal femur, and proximal tibia (yellow arrow). (A, B) Short, broad, irregular metacarpal and metatarsal bones. (C) Genu valgum was noted in both knees. (D) deformed configurations in distal radius and ulna (red arrowhead). (E) Hip dysplasia including poorly developed acetabulum (dashed arrow) and deformity of both femoral head (black arrowhead). (F) Malformation of thoracolumbar vertebral body. (G) Brain computed tomography showed diffuse cortical bone thickening, abnormal J-shaped sella turcica (*), and narrowing of craniocervical junction (blue arrow).

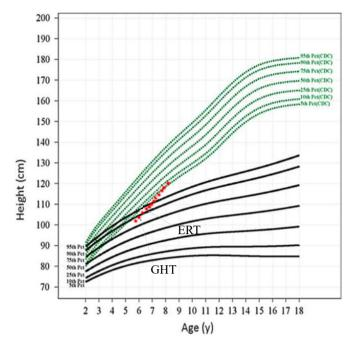

Fig. 2. Height progression of patient. Growth charts for the rapid progressing mucopolysaccharidosis (MPS) VI was used. The black and green lines are growth curves for the slowly progressing MPS VI population and Centers for Disease Control and Prevention reference curves for normal population, respectively. Red dots show our patient's growth curve. ERT, enzyme replacement therapy; GHT, growth hormone therapy. Adapted from the article of Quartel A et al. (JIMD Rep 2015;18:1-11) [15].

Polysomnography showed severe obstructive sleep apnea, and tonsillar adenoidectomy was recommended by an otolaryngologist. GH therapy began first at the age of 6 years, and enzyme replacement therapy (ERT) with 1 mg/kg/week of galsulfase was commenced at the age of 6 years and 8 months. While on ERT and GH therapy for 1 year, her height z-score increased drastically from -2.41 to -1.93 (Fig. 2); her coarse face, joint contracture, snoring, and obstructive sleep apnea improved; urine GAG decreased; and LVMI decreased remarkably (Table 1) [4-6]. At the age of 7 years and 9 months, she complained of intermittent episodes of tingling sensation in her hand, and a nerve conduction study revealed lesions in both median nerves, suggesting carpal tunnel syndrome. She underwent a carpal tunnel release operation at the age of 7 years and 10 months. Although genu valgum is under follow-up, surgery was not required yet. She continued to receive ERT and GH therapy.

Discussion

This case report discusses the fourth MPS VI patient in Korea, wherein a novel variant was identified in the patient. The disorder is transmitted in an autosomal recessive manner and

Table 1. Comparison of	clinical	findings	before	and	after	enzyme re-
placement therapy (ERT)						

Variable	Before ERT	1 year after ERT
Age (yr)	6.6	7.6
Height z-score	-2.41	-1.93
Weight z-score	-0.66	-1.13
Body mass index z-score	0.88	-0.16
Urine GAG (mg/mmolCr)	55.8	15.4
Joint contracture	Yes	Improved
6-minute walking test (m)	450	524
Pulmonary function test (%)		
FVC	111	98
FEV1	101	87
FEV1/FVC	78	79
FEF25-75	57	56
Heart		
Valvular heart disease	Trivial MR No AR	Trivial MR and mild Thickening of posterior leaflet of mitral valve, trivial AR
LVM (g) ^a	62.1 (36.9-72.1)	42 (36.9-72.1)
LVMI (g/height ^{2.7}) ^a	52.4 (23.2-43.5)	29.1 (23.2-43.5)
Volume of $\operatorname{organ}^{\flat}$		
Liver (mL) ^c	477 (507.2-686.4)	624 (568.3-734.2)
Spleen (mL) ^c	83 (100-168)	93 (96-174)

Values are presented as number only or number (reference range). ^aReference range (10th-95th percentile) of LVM and LVMI was cited from article of Khoury et al. [4].

^bThe volume of liver and spleen was measured by computed tomography scan.

^cReference ranges of volume of liver and spleen were cited from articles of Yang et al. [5] and Prassopoulos and Cavouras [6].

GAĞ, glycosaminoglycan; FVC, forced vital capacity; FEV1, forced expiratory volume in one second; FEF25-75, forced expiratory flow at 25-75% of the pulmonary volume; MR, mitral regurgitation; AR, aortic regurgitation; LVM, left ventricular mass; LVMI, LVM index.

is caused by mutations in the *ARSB* gene, which is located on chromosome 5q13-14, contains 8 exons, and spans approximately 206 kb [7]. Since the *ARSB* gene was first identified, 197 different mutations have been described in patients with MPS VI (the Human Gene Mutation Database Professional, QIAGEN, Redwood City, CA, USA) 2021.2 [http://www.hgmd.org]), which include 147 missense/nonsense mutations, 24 small deletion mutations, 11 splicing mutations, 7 gross deletion mutations, 6 small insertion mutations, and 2 small indel mutations. Although phenotype-genotype correlations are yet to be elucidated in MPS VI [7], a previous study showed that clinical severity ranged from slow to rapid progression associated with mutations [1]. In addition, a few mutations are known to be related to specific features such as osteoarticular phenotype in Y210C mutation and cardiac phenotype in R152W mutation [1]. In the present

	Our case	P1 ^a	P2 ^a	P3 ^a
Sex	Female	Male	Female	Female
Chief complaint at initial presentation	Short stature	Corneal opacity	Coarse face, joint stiffness, kyphosis, growth retardation	Short stature, coarse face, corneal opacity, multiple joint stiffness
Age at diagnosis (yr)	6.5	4	2	24
Age at start of ERT (yr)	6.7	6	15.8	27
Enzyme activity	0.06 (RR>3.4 uM/hr)	0.1 (RR: 12-39 pmol/ min mg protein)	8.1 (RR: 1.5-21 pmol/ min mg protein)	28 (RR: 115-226 nmol/ hr mg protein)
Mutation	c.512G>A (p.Gly171Asp) c.1157C>T (p.Ser386Phe)	c.200T>G (p.lle67Ser) c.982G>A (p.Gly328Arg)	c.571C>T (p.Arg191*) c.1054G>A (p.Asp352Asn)	c.512G>A (p.Gly171Asp) (homozygous)
Urine GAG level at start of ERT	55.8 (RR<8) (mg/mmol Cr)	375.9 (RR<175) (CPC unit/g Cr)	92.2 (RR<85) (CPC unit/g Cr)	83.7 (RR<85) (CPC unit/g Cr)
6-12 Minutes of walking	6 min	12 min	12 min	
Baseline (m)	450	436	425	ND
Follow-up (m)	524	741	725	ND
Limitation of ROM	+	+	+	+
Orthopedic surgery	+	+	-	-
Ophthalmology surgery	-	-	+	-
Clinical phenotype				
Coarse face	+	+	+	+
Short stature	+	+	+	+
Corneal opacity	+	+	+	+
Edematous optic disc	-	-	-	+
Hearing impairment	-	-	+	+
Valvular heart disease	MR, AR	AS, AR, MS, MR, TR	AR, MS, MR, TR, PR	AS, MR
Restrictive lung disease	-	+	+	+
Hepatomegaly	+	-	-	+
Dysostosis multiplex	+	+	+	+
Kyphoscoliosis	-	+	+	+
Joint contracture	+	Elbow, hip, knee	Hip, knee	Elbow, wrist, knee
Genu valgum	+	-	-	-
Carpal tunnel syndrome	+	+	+	+
Spinal cord compression	-	+	+	+
Treatment	ERT	ERT	BMT, ERT	ERT

Table 2. Genotype and clinical manifestations of mucopolysaccharidosis VI in Korea

^aP1, P2, and P3 were referred from the article of Wichajarn K et al. (J Korean Soc Inherit Metab Dis 2016;16:24-33) [3]. +, presented in case; –, not presented in case. ERT, enzyme replacement therapy; RR, reference range; GAG, glycosaminoglycan; ND, not done; ROM, range of motion; MR, mitral regurgitation; AR, aortic regurgitation; AS, aortic stenosis; MS, mitral stenosis; TR, tricuspid regurgitation; PR, pulmonaryr regurgitation; BMT, bone marrow transplantation.

study, a novel variant-c.1157C>T (p.Ser386Phe)-was identified using TES.

This variant was neither found in ExAC nor 1000G databases. The p.Ser386 residue is completely conserved across multiple species and is close to the glycosylation site (location 366). Another variant, c.512G>A (p.Gly171Asp), identified in the patient, was previously reported in the case of P3 (Table 2) with homozygote allele carriers who presented with short stature, coarse face, corneal opacity, and stiffness in multiple joints.

Despite the effectiveness of ERT in MPS VI patients, unmet needs still exist. Horovitz et al. [8] reported that early initiation of ERT may not fully prevent poor outcomes, including hearing loss, corneal clouding, skeletal, cardiologic, and nervous symptoms. In the present study, clinical symptoms including coarse face, joint contracture, snoring, and obstructive sleep apnea were improved after ERT; and urine GAG was decreased. In addition, one year of ERT did not prevent the progression of carpal tunnel syndrome and genu valgum in the patient.

In our patient, LVMI was remarkably decreased, but heart valve regurgitation did not improve despite ERT, which was similar to the cases of P1, P2, and P3 (Table 2). In a retrospective study of cardiac involvement of MPS VI in 44 patients aged from 0 to 42 years (mean 6.7 years) [9], the prevalence of LV hypertrophy was reported 53.3% in male and 27.3% in female. In the same study, LV remodeling was improved in three out of eight and LV hypertrophy was up of 5.9 years on ERT.

Interestingly, our patient was diagnosed with GH deficiency and MPS VI. To date, only one patient with MPS VI and GH deficiency has been reported [10]. Whether GAG accumulation in the brain interferes with GH releasing hormone secretion from the hypothalamus is not known [10]. In general, the short stature in MPS VI patients is due to abnormal GAG deposition, resulting in impaired cellular function in skeletal development. Growth plates are particularly sensitive to the accumulation of partially degraded GAGs such as dermatan sulfate and chondroitin sulfate, which subsequently leads to short bones and growth plate disorganization [11]. Regarding the effectiveness of ERT on height in patients with MPS VI, several studies have shown partially positive results. Horovitz et al. [8] reported an average height gain of 3.1 ± 1.2 cm/yr after early ERT. Decker et al. [12] reported that in a study of 56 MPS VI patients (age, 5-29 years), the mean height increased by 2.9 cm and 4.3 cm after 48 and 96 weeks of ERT, respectively. However, the long-term effect of GH treatments on growth is unknown, and only limited cases of GH therapy in MPS VI have been reported to date [13,14]. Cattoni et al. [13] reported an average increase in height velocity z-score of $+4.23\pm2.9$ and $+4.55\pm0.96$ after 6 and 12 months of GH treatment, respectively. Polgreen and Miller [14] reported that growth velocity increased from 2.3 cm/yr to 5.9 cm/yr after 1 year of GH treatment. In the present study, she gained a height of 7.5 cm/yr with combined ERT and GH therapy, a height velocity faster than that of healthy children (Fig. 2) [15]. In this regard, the efficacy of the combination of ERT and GH therapy needs to be investigated in well-organized studies.

We describe a Korean patient with an MPS VI diagnosis and a novel missense mutation, c.1157C>T (p.Ser386Phe), in the *ARSB* gene. This finding will provide more information for genetic counseling and expand our understanding of the clinical spectrum and development of MPS VI.

Acknowledgements

This study was supported by a 2022 research grant from Pusan National University Yangsan Hospital, Korea.

Authors' Contributions

Conception and design: SY and CKC. Acquisition of data: SY, JL, MK, and JYY. Analysis and interpretation of data: SY, JL, MK, and JYY. Drafting the article: SY and CKC. Critical revision of the article: SY, CKC, and JYY. Final approval of the version to be published: all authors.

References

- Harmatz P, Shediac R. Mucopolysaccharidosis VI: pathophysiology, diagnosis and treatment. Front Biosci (Landmark Ed) 2017;22:385-406.
- Muenzer J. Overview of the mucopolysaccharidoses. Rheumatology (Oxford) 2011;50 Suppl 5:v4-12.
- Wichajarn K, Kim J, Yang A, Sohn YB, Lee BH, Yoo HW, et al. Clinical features, molecular analysis, and outcome of ERT in Korean patients with mucopolysaccharidosis type VI. J Korean Soc Inherit Metab Dis 2016;16:24–33.
- Khoury PR, Mitsnefes M, Daniels SR, Kimball TR. Age-specific reference intervals for indexed left ventricular mass in children. J Am Soc Echocardiogr 2009;22:709-14.
- Yang X, Wang H, Dong B, Hu B, Hao X, Chen X, et al. Standard liver volume-predicting formulae derived from normal liver volume in children under 18 years of age. Front Pediatr 2021;9:629645.
- Prassopoulos P, Cavouras D. CT assessment of normal splenic size in children. Acta Radiol 1994;35:152-4.
- Tomanin R, Karageorgos L, Zanetti A, Al-Sayed M, Bailey M, Miller N, et al. Mucopolysaccharidosis type VI (MPS VI) and molecular analysis: review and classification of published variants in the ARSB gene. Hum Mutat 2018;39:1788-802.
- Horovitz DDG, Leão EKEA, Ribeiro EM, Martins AM, Barth AL, Neri JICF, et al. Long-term impact of early initiation of enzyme replacement therapy in 34 MPS VI patients: a resurvey study. Mol Genet Metab 2021;133:94-9.
- Kampmann C, Lampe C, Whybra-Trümpler C, Wiethoff CM, Mengel E, Arash L, et al. Mucopolysaccharidosis VI: cardiac involvement and the impact of enzyme replacement therapy. J Inherit Metab Dis 2014;37:269-76.
- 10. Büyükgebiz B, Eroğlu Y, Kovanlikaya I, Sen A, Büyükgebiz A. Marote-

aux-Lamy syndrome associated with growth hormone deficiency. J Pediatr Endocrinol Metab 1995;8:305-7.

- Alliston T. Chondroitin sulfate and growth factor signaling in the skeleton: possible links to MPS VI. J Pediatr Rehabil Med 2010;3:129-38.
- Decker C, Yu ZF, Giugliani R, Schwartz IV, Guffon N, Teles EL, et al. Enzyme replacement therapy for mucopolysaccharidosis VI: growth and pubertal development in patients treated with recombinant human N-acetylgalactosamine 4-sulfatase. J Pediatr Rehabil Med 2010;3:89-100.
- Cattoni A, Motta S, Masera N, Gasperini S, Rovelli A, Parini R. The use of recombinant human growth hormone in patients with mucopolysaccharidoses and growth hormone deficiency: a case series. Ital J Pediatr 2019;45:93.
- 14. Polgreen LE, Miller BS. Growth patterns and the use of growth hormone in the mucopolysaccharidoses. J Pediatr Rehabil Med 2010;3:25-38.
- Quartel A, Hendriksz CJ, Parini R, Graham S, Lin P, Harmatz P. Growth charts for individuals with mucopolysaccharidosis VI (Maroteaux-Lamy syndrome). JIMD Rep 2015;18:1-11.