



CT Findings of Granulomatous *Pneumocystis jiroveci* Pneumonia in a Patient with Multiple Myeloma

다발성 골수종 환자에서 발생한 육아종성 폐포자충 폐렴의 컴퓨터단층촬영 소견

So Ra Shin, MD¹ , Tae Sung Kim, MD^{1*} , Joung-ho Han, MD²

Departments of ¹Radiology and Center for Imaging Science and ²Pathology, Samsung Medical Center, Sungkyunkwan University School of Medicine, Seoul, Korea

Although the typical CT findings of *Pneumocystis jiroveci* pneumonia (PJP) include diffuse or multifocal areas of ground-glass opacities in both lungs, it can also rarely manifest as multiple pulmonary nodules. We report a rare case of atypical PJP in an immunocompromised patient with multiple myeloma, presenting as widespread ground-glass opacities and multiple necrotic subpleural nodules in both lungs on CT, which proved to be granulomatous PJP on percutaneous transthoracic needle biopsy.

Index terms Pneumonia; Pneumocystis; Multiple Myeloma

INTRODUCTION

Pneumocystis jiroveci pneumonia (PJP), formerly known as *Pneumocystis carinii* pneumonia, is an important opportunistic infection in the immunocompromised hosts. It has been a well-known cause of pulmonary infection in human immunodeficiency virus (HIV)/acquired immune deficiency syndrome (AIDS) patients (1). Non-HIV immunocompromised hosts at risk for PJP include some patients with immunodeficiency such as hematological malignancies and solid tumors, solid organ and bone marrow transplant recipients, and patients with collagen-vascular diseases (1).

The characteristic CT finding of AIDS-related PJP is known to be extensive ground-glass opacity in both lungs (2), which can show a central distribution with relative peripheral sparing, a mosaic pattern or a diffuse distribution with some predilection for the upper lobes (2, 3). In patients without HIV infection, the extent of ground-glass opacity is often greater (4). However, there have also been reports of atypical PJP which

Received March 10, 2021

Revised April 16, 2021

Accepted April 17, 2021

*Corresponding author

Tae Sung Kim, MD

Department of Radiology,

Samsung Medical Center,

Sungkyunkwan University

School of Medicine,

81 Irwon-ro, Gangnam-gu,

Seoul 06351, Korea.

Tel 82-2-3410-2518

Fax 82-2-3410-2559

E-mail tskim.kim@samsung.com

This is an Open Access article distributed under the terms of the Creative Commons Attribution Non-Commercial License (<https://creativecommons.org/licenses/by-nc/4.0>) which permits unrestricted non-commercial use, distribution, and reproduction in any medium, provided the original work is properly cited.

ORCID iDs

So Ra Shin

<https://>

orcid.org/0000-0002-5752-8178

Tae Sung Kim

<https://>

orcid.org/0000-0001-7512-0283

Joung-ho Han

<https://>

orcid.org/0000-0003-4424-7008

manifested as multiple pulmonary nodules, which is termed as granulomatous PJP (5). To date, little has been reported on granulomatous PJP associated with multiple myeloma (4).

Herein, we report a case of granulomatous PJP in an immunocompromised patient with multiple myeloma, manifesting as multiple subpleural necrotic nodules in addition to widespread ground-glass opacities in both lungs at CT.

CASE REPORT

This study was approved by the Institutional Review Board of our institution and the requirement for informed consent was waived (IRB No. SMC 2021-03-149).

A 73-year-old male came to our hospital due to worsening dyspnea and pleuritic chest pain for 1 month. He had received chemotherapy (vincristine, melphalan, lenalidomide, pomalidomide) and steroid therapy over 10 months for multiple myeloma until 2 weeks before. An initial chest X-ray reported ill-defined opacities in both lungs. A non-contrast high-resolution CT revealed a mosaic pattern of multifocal ground-glass opacities in both upper and mid lungs (Fig. 1A). In addition to it, there were also noted multiple subpleural nodules (size 1–3 cm in diameter) in both lower lungs (Fig. 1B, C). These nodular lesions had an irregularly marginated but well-defined border. At this time, the initial clinical suspicion was an atypical pneumonia. Laboratory testing revealed leukocytopenia. The patient received a 10 day-course of antibiotics (imipenem/cilastatin and levofloxacin), which did not result in any significant clinical improvement. Follow-up contrast-enhanced chest CT taken in 10 days after the initial CT scan showed disappearance of multifocal ground-glass opacities (Fig. 1D) but persistent existence of multiple subpleural nodules without any change in size and extent. These nodules showed homogenous low attenuation showing an average of 40 Hounsfield unit (HU) on post-contrast CT with 20 HU net contrast enhancement (Fig. 1E). There was no significantly enlarged mediastinal lymphadenopathy. Percutaneous CT-guided transthoracic needle biopsy was done and the core biopsy specimen showed well-formed necrotic granulomas containing *Pneumocystis jiroveci* micro-organisms (Fig. 1F). No other organisms were found. The patient was initiated on trimethoprim/sulfamethoxazole (TMP-SMX) therapy for 3 weeks. After 10 days since the patient started on TMP-SMX therapy, follow-up chest radiographs showed gradual decrease in extent of nodules in both lungs with improvement of symptoms. The last follow-up chest radiograph obtained 16 days later showed near-complete disappearance of nodules, and he was uneventfully discharged in stable condition.

DISCUSSION

Pneumocystis jiroveci, a type of fungus specific to humans and an opportunistic pathogen of ubiquitous distribution and low pathogenicity, can result in pneumonia in immunocompromised individuals. Although *Pneumocystis jiroveci* has been an eminent entity of pulmonary infection in HIV/AIDS patients, it can also present in other immunocompromised hosts under cytotoxic and immunosuppressive therapies for hematologic malignancies, solid tumors, and transplant recipients (1). Incidence of PJP infection in these non-HIV immunocompromised hosts was shown to be on the rise.

Typically, PJP presents as an interstitial pneumonia with foamy intra-alveolar exudates, showing diffuse areas of ground-glass opacities in both lungs at CT (2). Atypically, however, PJP can also manifest as multiple discrete granulomatous nodules in the lung. This unusual

Fig. 1. A 73-year-old immunocompromised male patient with multiple myeloma with granulomatous *Pneumocystis jirovecii* pneumonia.

A. Initial axial chest CT image on admission shows widespread ground-glass opacities in both lungs.

B, C. Axial CT images of the mid (**B**) and lower thorax (**C**) show multiple subpleural nodules (arrowheads) in both lower lungs in addition to areas of ground-glass opacities.

D, E. Follow-up axial contrast-enhanced CT images obtained 10 days after the initial CT scan show disappearance of previously noted ground glass opacities in both lungs (**D**) but persistent subpleural nodules (arrowheads) with low attenuation (**E**).

F. Histopathologic image of the core specimen (1st) obtained from percutaneous CT-guided transthoracic needle biopsy demonstrates necrotic granulomas containing multiple colonies of micro-organisms (arrowheads) (Periodic acid-Schiff stain, $\times 40$). On hematoxylin and eosin staining (2nd), multiple round or ovoid cysts with central dot-like structures are seen (arrowheads) ($\times 400$). On Gomori methenamine silver staining (3rd), multiple round or crescent-shaped yeast-form micro-organisms are seen (arrowheads) ($\times 400$), which were confirmed to be *Pneumocystis jirovecii* on immunohistochemistry (4th) ($\times 40$).



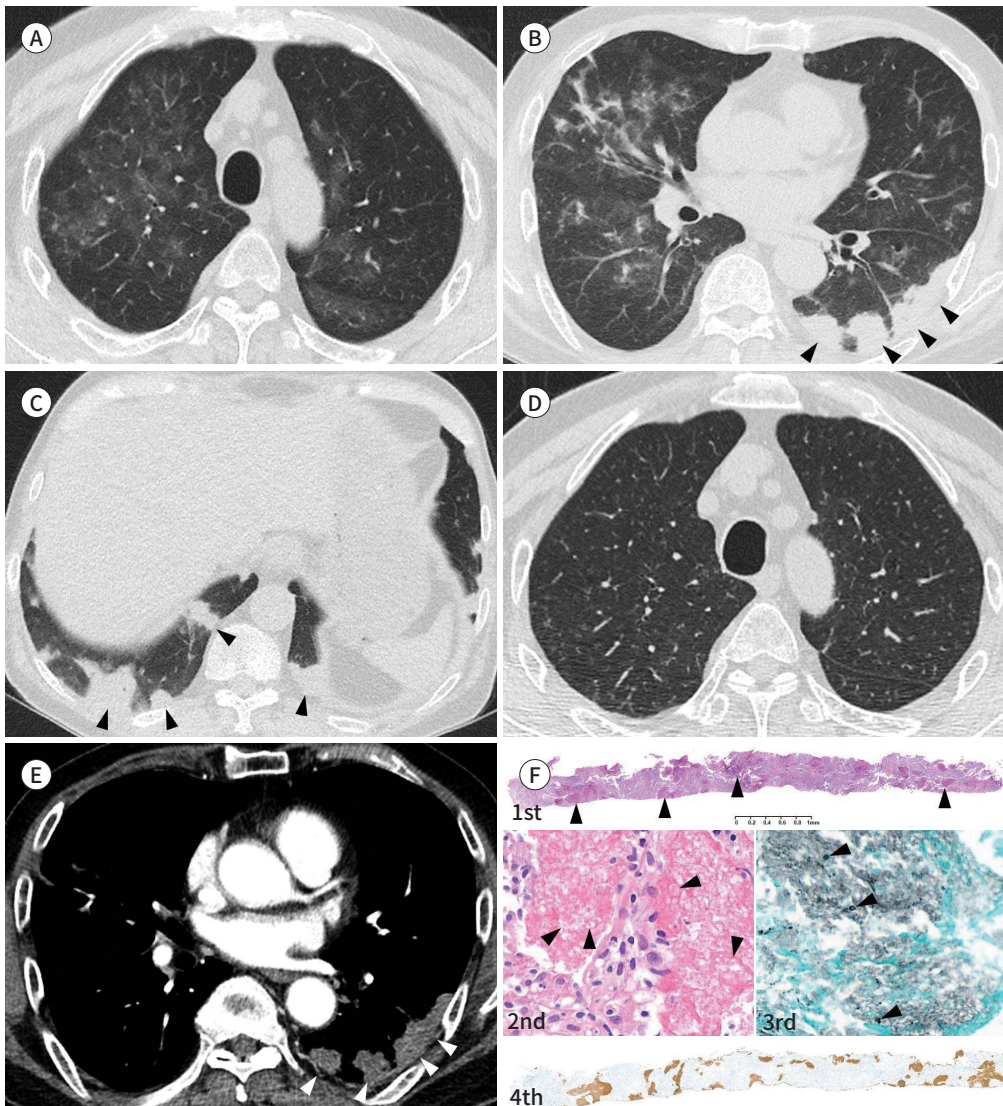

entity of granulomatous PJP has been previously reported to occur in up to 5% of PJP patients, mostly HIV positive individuals (5).

The host's defense against *Pneumocystis jiroveci* is known to be seriously dependent on CD4+ helper T cells, as seen in that the incidence of PJP in HIV/AIDS patients is high when the level of circulating CD4 cells falls below 200/ μ L (6). Granulomatous PJP is an emerging concept, and the mechanism of granuloma formation for PJP remains unclear yet (7). However, it has been reported that a defect in B lymphocytes can also induce high susceptibility to *Pneumocystis jiroveci* and subsequent development of granulomatous PJP. B cells may be essential for the clearance of *Pneumocystis jiroveci*, and therefore, a deficiency of B cells following immunosuppressive therapy potentially results in attenuated immunoprotection against *Pneumocystis jiroveci* and subsequently induces a granulomatous reaction by macrophages that substitute for the clearance of pathogens (6).

Clinical symptoms of patients with granulomatous PJP are reported to be dyspnea, cough, and fever, which are similar to those of typical PJP infection. Rarely, patients can present with pleuritic chest pain from involvement of the pleura or chest wall like our case (8).

Well-known CT findings of typical PJP are diffuse ground-glass opacities and consolidation with or without cyst formation (2). The atypical granulomatous form of PJP manifests as pulmonary nodules, which have been reported to be usually multiple in number and well-defined in margin, ranging from a few millimeters to 5 cm in diameter (2, 5, 9, 10). The granulomatous nodules showed upper lobe predominance but randomly distributed from the hilar, parenchymal to subpleural location, showing necrotic low attenuation. Rarely, the necrotic nodules can show cavitation. Unlike a strong predilection of granulomas for an upper lung zone location in the previous literature, subpleural nodules in our case were seen only in mid and lower lungs. However, other CT findings including the size, morphology and attenuation of the nodules were quite similar to those of the previous reports. Additional atypical features of PJP infection have been described, consisting of lobar consolidation, bronchiolitis, bronchiolitis obliterans, regional lymphadenopathy and pleural effusions (2), which were not noted in our case. As for disappearance of ground-glass opacity in both lungs at follow-up CT, it was not clear whether it really represented acute PJP infection or the ground-glass opacity of PJP infection was treated with antibiotics.

For differential diagnosis of pulmonary nodules seen at CT, such granulomatous manifestation of PJP in immune-compromised hosts is rare and so under-recognized that it can be easily misinterpreted as various diseases including subacute/chronic bacterial and other fungal infections, pulmonary metastasis, and lymphoproliferative disorders.

The definitive histological diagnosis of a granulomatous PJP requires the identification of *Pneumocystis* organisms within granulomas along with the absence of other pathogens such as bacteria or other fungi (7, 9). *Pneumocystis* organisms appear as thin-walled, spherical non-budding cysts on Gomori methenamine silver stained sections (7). Bronchoalveolar lavage and transbronchial biopsy are sufficient for the diagnosis of typical PJP, in which the organisms are found in abundance within the alveolar spaces. However, these traditional diagnostic procedures tend to fail to detect *Pneumocystis* organisms in granulomatous PJP in which organisms are encapsulated within the granulomas. Therefore, the final diagnosis is usually made on percutaneous transthoracic needle biopsy or open lung biopsy of the pulmo-

nary nodules (7). Biopsy specimens typically reveal *Pneumocystis* organisms within necrotizing hyalinized granulomas.

In treatment for granulomatous PJP, TMP-SMX therapy is usually used like in typical PJP. However, a more prolonged course of therapy and higher treatment failures are often reported when compared to typical PJP (9).

In conclusion, we report a rare case of granulomatous PJP in an immunosuppressed patient with multiple myeloma, in which multiple low-attenuating subpleural nodules were seen along with diffuse areas of ground-glass opacities in both lungs at CT. Since this atypical manifestation of granulomatous PJP infection is increasingly encountered in immunocompromised hosts, awareness of such atypical CT findings can lead to early consideration of this unique disease entity, prompting optimal treatment and a better clinical outcome in immunocompromised patients with concomitant pneumonia.

Author Contributions

Conceptualization, K.T.S.; data curation, all authors; formal analysis, all authors; investigation, all authors; methodology, K.T.S., H.J.; project administration, K.T.S.; resources, all authors; supervision, K.T.S.; validation, K.T.S., H.J.; visualization, all authors; writing—original draft, S.S.R.; and writing—review & editing, K.T.S., H.J.

Conflicts of Interest

The authors have no potential conflicts of interest to disclose.

Funding

None

REFERENCES

1. Catherinot E, Lanternier F, Bougnoux ME, Lecuit M, Couderc LJ, Lortholary O. *Pneumocystis jirovecii* pneumonia. *Infect Dis Clin North Am* 2010;24:107-138
2. Kanne JP, Yandow DR, Meyer CA. *Pneumocystis jirovecii* pneumonia: high-resolution CT findings in patients with and without HIV infection. *AJR Am J Roentgenol* 2012;198:W555-W561
3. Fujii T, Nakamura T, Iwamoto A. *Pneumocystis pneumonia* in patients with HIV infection: clinical manifestations, laboratory findings, and radiological features. *J Infect Chemother* 2007;13:1-7
4. Hardak E, Brook O, Yigla M. Radiological features of *Pneumocystis jirovecii* pneumonia in immunocompromised patients with and without AIDS. *Lung* 2010;188:159-163
5. Travis WD, Pittaluga S, Lipschik GY, Ognibene FP, Suffredini AF, Masur H, et al. Atypical pathologic manifestations of *Pneumocystis carinii* pneumonia in the acquired immune deficiency syndrome. Review of 123 lung biopsies from 76 patients with emphasis on cysts, vascular invasion, vasculitis, and granulomas. *Am J Surg Pathol* 1990;14:615-625
6. Lund FE, Hollifield M, Schuer K, Lines JL, Randall TD, Garvy BA. B cells are required for generation of protective effector and memory CD4 cells in response to *Pneumocystis lung* infection. *J Immunol* 2006;176:6147-6154
7. Hartel PH, Shilo K, Klassen-Fischer M, Neafie RC, Ozbudak IH, Galvin JR, et al. Granulomatous reaction to *pneumocystis jirovecii*: clinicopathologic review of 20 cases. *Am J Surg Pathol* 2010;34:730-734
8. Lauffer L, Kini JA, Costello P, Godleski J. Granulomatous *Pneumocystis carinii* pneumonia in a non-AIDS patient: an atypical presentation. *J Thorac Imaging* 2004;19:196-199
9. Ullmer E, Mayr M, Binet I, Ebnöther-Staub C, Dalquen P, Solèr M, et al. Granulomatous *Pneumocystis carinii* pneumonia in Wegener's granulomatosis. *Eur Respir J* 2000;15:213-216
10. Kim HS, Shin KE, Lee JH. Single nodular opacity of granulomatous *pneystis jirovecii* pneumonia in an asymptomatic lymphoma patient. *Korean J Radiol* 2015;16:440-443

다발성 골수종 환자에서 발생한 육아종성 폐포자충 폐렴의 컴퓨터단층촬영 소견

신소라¹ · 김태성^{1*} · 한정호²

폐포자충 폐렴의 전형적인 전산화단층촬영 소견은 양측 폐에 미만성 혹은 다발성의 간유리 음영으로 잘 알려져 있지만, 드물게 다발성 폐 결절 형태로 나타날 수도 있다. 본 저자들은 다발성 골수종 치료로 인해 면역력이 저하된 환자의 양측 폐에 생긴 광범위한 간유리음영 및 이와 동반된 다발성 괴사성 늑막하 결절들이 경피적 폐생검을 통해 육아종성 폐포자충 폐렴으로 확진된 증례를 보고한다.

성균관대학교 의과대학 삼성서울병원 ¹영상의학과, ²병리과