



Management of endometriosis-related infertility: Considerations and treatment options

Dayong Lee¹, Seul Ki Kim^{1,2}, Jung Ryeol Lee^{1,2}, Byung Chul Jee^{1,2}

¹Department of Obstetrics and Gynecology, Seoul National University Bundang Hospital, Seongnam; ²Department of Obstetrics and Gynecology, Seoul National University College of Medicine, Seoul, Korea

Endometriosis is a common inflammatory disease in women of reproductive age and is one of the major causes of infertility. Endometriosis causes a sustained reduction of ovarian reserve through both physical mechanisms and inflammatory reactions, which result in the production of reactive oxygen species and tissue fibrosis. The severity of endometriosis is related to ovarian reserve. With regard to infertility treatment, medical therapy as a neoadjuvant or adjuvant to surgical therapy has no definite beneficial effect. Surgical treatment of endometriosis can lead to ovarian injury during the resection of endometriotic tissue, which leads to the deterioration of ovarian reserve. To overcome this disadvantage, a multistep technique has been proposed to minimize the reduction of ovarian reserve. When considering surgical treatment of endometriosis in patients experiencing infertility, it should be kept in mind that ovarian reserve can be reduced both due to endometriosis itself and by the process of removing endometriosis. In cases of mild- to moderate-stage endometriosis, intrauterine insemination with ovarian stimulation after surgical treatment may increase the likelihood of pregnancy. In cases of severe endometriosis, the characteristics of the patient should be considered in a multidisciplinary manner to determine the prioritization of treatment modalities, including surgical treatment and assisted reproduction methods such as *in vitro* fertilization. The risk of cancer, complications after pregnancy, and infection during oocyte retrieval should also be considered when making treatment decisions.

Keywords: Endometriosis; Infertility; Ovarian reserve

Introduction

Endometriosis is a chronic inflammatory disease that leads to pain and infertility and occurs primarily in women of reproductive age. For this reason, it is crucial to consider patients' fertility when treating endometriosis. Previous studies have suggested that roughly 25%–50% of infertile women have endometriosis, and about 30%–50% of women with endometriosis are infertile [1,2].

Endometriosis is known to contribute to subfertility via pelvic adhesions, distorted pelvic anatomy, and bilateral tubal blockage. In re-

cent studies, immunological, endocrine, biochemical, and genetic derangements, as well as the associated poor quality of the oocyte, embryo, and endometrial environment, have been reported to play a role in the impacts of endometriosis on infertility [3-5].

This review aims to explore the effects of endometriosis on infertility with regard to ovarian reserve, as well as to review in detail the clinical management options for infertile women with different stages of endometriosis.

Effects of endometriosis on ovarian function and its impact on fertility

1. Effects of endometriosis on the adjacent ovarian tissue

Previous studies have reported that endometriosis damages the ovarian tissue, adversely affecting ovarian function. Endometriosis may disturb physiological reproductive mechanisms, potentially interrupting spontaneous ovulation [6,7]. Endometriosis and associat-

Received: April 8, 2019 · Revised: July 10, 2019 · Accepted: September 5, 2019
Corresponding author: **Seul Ki Kim**

Department of Obstetrics and Gynecology, Seoul National University Bundang Hospital, 82 Gumi-ro 173beon-gil, Bundang-gu, Seongnam 13620, Korea
Tel: +82-31-787-7264 Fax: +82-31-787-4054 E-mail: drksk80@gmail.com

This is an Open Access article distributed under the terms of the Creative Commons Attribution Non-Commercial License (<https://creativecommons.org/licenses/by-nc/4.0/>) which permits unrestricted non-commercial use, distribution, and reproduction in any medium, provided the original work is properly cited.

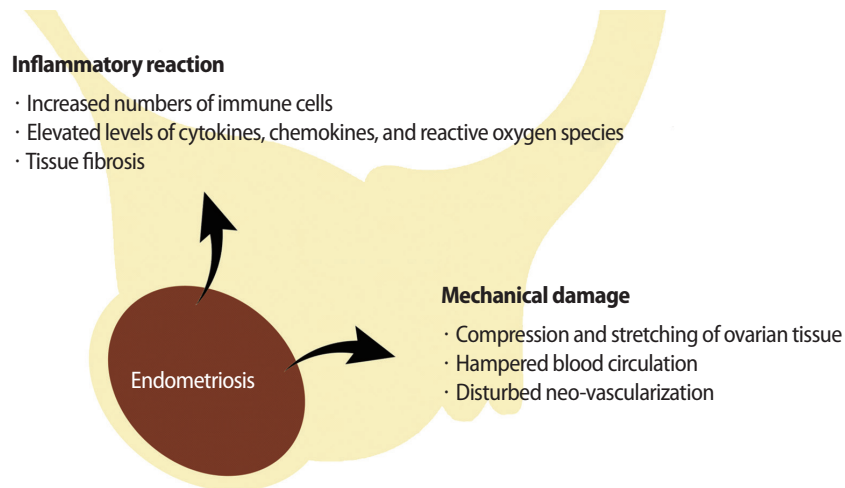

Figure 1. Mechanisms of ovarian tissue damage induced by endometriosis.

ed structural tissue alterations in the ovarian cortex may be a cause of reduced ovarian reserve. Several mechanisms have been suggested to damage ovarian tissue (Figure 1).

The presence of an expanding ovarian cyst may mechanically damage the ovarian tissue, including the follicle; alternatively, it may hamper blood circulation or disturb the vascularization of the tissue through compression of the surrounding ovarian cortex [8]. It has been postulated that the inflammatory reactions typically associated with endometriosis may play a role in damaging ovarian tissue and follicles. Since primordial follicles lack their own vascular network, stromal cells around these follicles are important mediators of nutrient supply and molecular signaling [9-11]. Therefore, the presence of healthy cortex-specific stroma is essential for the development of early follicles. Endometriotic cyst fluid includes high concentrations of toxic substances, such as reactive oxygen species (ROS), inflammatory molecules, proteolytic enzymes, and free iron [12,13]. Previous studies have described the detrimental effects of endometriosis on the adjacent ovarian follicles via altered expression of cytokines, decreased testosterone levels, decreased anti-Müllerian hormone (AMH) levels, and altered expression of lipids and proteins [14-17]. A study by Kim et al. [18] using an animal model reported that endometriotic fluid adversely affected the growth of follicles and the quality of embryos.

Matsuzaki and Schubert [19] reported that the ovarian cortex around endometriomas showed higher levels of oxidative stress than the cortex surrounding other benign ovarian cysts. Endometriomas contain extraordinarily high concentrations of iron compared to serum levels and the follicular fluid of other ovarian cysts. A high concentration of the free or catalytic form of iron in endometriomas mediates the production of ROS via the Fenton reaction [12,20]. Zhang et al. [21] reported that stress from ROS induced oocyte apoptosis

and necrosis in early ovarian follicles. Moreover, ROS, along with transforming growth factor beta, is a potent inducer of tissue fibrosis, which also causes follicle loss. Chronic fibrosis causes a progressive decline in ovarian follicle reserve and oocyte quality.

2. Effects of endometriosis on ovarian reserve

As described above, endometriosis damages ovarian tissue through various mechanisms, thereby disrupting the development of ovarian follicles. Consequently, clinical studies have reported the detrimental impact of endometriosis on ovarian reserve. To assess ovarian reserve, the antral follicle count (AFC) has traditionally been used as a clinical indicator. In recent years, assessment of AMH levels has been widely used due to its advantages, including the fact that it can be performed at any time during the menstrual cycle and is unaffected by the use of hormonal medications [22]. To analyze the association between ovarian reserve and the severity of endometriosis, the most commonly used indicator of severity is the American Society for Reproductive Medicine (ASRM) scoring system, which categorizes the disease into four stages; minimal (stage I), mild (II), moderate (III), and severe (IV) [23]. Infertile women are significantly more likely to have moderate to severe endometriosis than previously fertile women [24].

Almog et al. [25] observed a significantly lower AFC in ovaries with unoperated endometriomas than in the contralateral healthy ovaries, and these differences were not observed for other types of benign ovarian cysts. Kim et al. [26] compared an age- and body mass index-matched group of women who underwent surgical resection of ovarian endometriomas with those who had surgically resected mature cystic teratomas of the ovaries. They found that serum AMH levels before surgery were significantly lower in women with severe endometriosis (ASRM IV) than in those with mature cystic teratomas. Shebl et al. [27] adopted the ASRM classification to assess AMH levels

according to the severity of endometriosis. The study group was divided into two groups for subgroup analysis: a minimal to mild endometriosis group (ASRM stage I or II) and a moderate to severe endometriosis group (ASRM stage III or IV). In women with minimal to mild endometriosis, serum AMH levels were not significantly different from those in the healthy control group, whereas women with moderate to severe endometriosis showed statistically significantly lower AMH levels. Taken together, the results of previous studies indicate that ovarian endometriosis reduces ovarian reserve, especially in severe cases.

Kasapoglu et al. [28] evaluated whether the endometriosis-associated decline in ovarian reserve is progressive in the absence of treatment and greater in magnitude than the natural decrease over time. They found that endometriosis was associated with a faster decline in serum AMH levels, which are a marker of ovarian reserve, than the decline observed in healthy controls. Previous studies have suggested that women with ovarian endometriomas not only have reduced ovarian reserve, but also have a steeper of ovarian reserve decline over time. Reflecting these results, women with a history of endometriosis or endometriosis-related infertility are likely to experience menopause earlier than those without such a history [29,30].

3. Effects of endometriosis on fertility

In addition to the reduction of ovarian reserve, distortion or obliteration of the functional adnexal structure may act as a physical barrier that contributes to the induction of subfertility. Moreover, it is thought that endometrial progesterone resistance, increased cell proliferation, and decreased cell apoptosis, which are caused by dysregulation of the biomarkers involved in endometrial receptivity, ultimately contribute to subfertility [31,32].

A causal relationship between endometriosis and infertility has been established through the application of evidence-based principles [33]. A large cohort study of women under 35 years of age showed that women with endometriosis were twice as likely to ex-

perience infertility than women without endometriosis [34]. The monthly fecundity rate of women with endometriosis has been reported to be 2%–10%, which is lower than the rate of 15%–20% reported for healthy women, and the greater the severity of the disease, the lower the fecundity [24,35]. With no intervention, about 50% of women with mild endometriosis can conceive; of those with moderate endometriosis, only 25% can conceive, and only a few with severe disease can conceive [36]. As such, the severity of endometriosis is related to the probability of pregnancy.

Medical treatment options in infertile patients with endometriosis

Both medical and surgical treatment options for endometriosis exist. The potential benefits and disadvantages of medical and surgical treatment are summarized in Table 1. Medical treatment options include oral contraceptives, progestins, aromatase inhibitors, and gonadotropin-releasing hormone (GnRH) agonists. These medical treatments are based primarily on methods that inhibit ovarian function. As a result, medications administered for this purpose usually provoke contraception or subfertility, and these medical treatments therefore are not helpful for treating endometriosis-associated infertility with the goal of improving pregnancy outcomes, including live births [37]. Medical therapy as a neoadjuvant or adjuvant to surgical therapy has not been reported to be effective for infertility treatment [38,39].

Surgical treatment options in infertile patients with endometriosis

Surgical interventions can be performed through laparoscopy, laparotomy, or robotic surgery. Due to its associated advantages, including a shorter recovery time and lower costs, the laparoscopic approach is currently the most widely accepted method for the diagnosis and resection of endometriotic lesions [40]. To alleviate the delete-

Table 1. Advantages and disadvantages of medical treatment and surgical treatment

	Medical treatment	Surgical treatment
Potential advantage	<ul style="list-style-type: none"> · Avoidance of surgical complications · Avoidance of profound ovarian reserve decrease after surgery · No delay in infertility treatment (compared to waiting for recovery after surgery) 	<ul style="list-style-type: none"> · Symptom alleviation · Histological confirmation · Reduced risk of cyst complications (rupture, torsion)
Potential disadvantage	<ul style="list-style-type: none"> · Persistent symptoms · Accelerated progression of the disease · Cyst complications · Difficulty of ovarian access during oocyte retrieval procedure · Follicular fluid contamination during oocyte retrieval procedure · Recurrent pelvic inflammatory disease · No histological diagnosis (cancer risk) 	<ul style="list-style-type: none"> · Surgical complications · Profound decline of ovarian reserve · Postoperative adhesions · Possible delay of infertility treatment

rious environment caused by endometriosis, some believe that it may be beneficial to perform surgical treatment even at an early stage of cyst development [41]. However, routine surgical treatment is generally not recommended.

1. Effects of ovarian surgery on ovarian reserve

Surgical treatment of endometriosis is associated with the possibility of ovarian injury. This has been a major concern regarding surgery as a treatment modality, and various attempts have been made to minimize the associated damage to ovarian tissue [42,43]. The stripping technique for endometrioma excision may cause surgical injury to normal ovarian tissue [44,45]. Removal of excessive ovarian tissue along with the walls of ovarian cysts may cause follicle loss [46]. Muzii et al. [47] compared surgically resected endometriotic cysts with other types of ovarian cysts (dermoids and serous or mucinous cysts) to evaluate this phenomenon. In 54% of cases of endometrioma resection, the ovarian tissue was removed—a higher frequency than observed for other types of ovarian cysts (6%). In terms of pathogenesis, the endometrioma cyst wall is a pseudo-capsule; therefore, healthy ovarian tissues are also inadvertently removed during the stripping process of the endometrioma in laparoscopic surgery.

Electrical coagulation of the remaining parenchyma of the ovary after excision of the cyst wall may cause thermal damage, resulting in a decrease in AMH levels immediately after surgery [48]. Further damage to the ovarian tissue can affect vascular structures, compromising circulation [49]. The factors that affect the decrease of ovarian function by 1 week postoperatively are inflammation, edema, vascular injury, and ischemia [50,51]. The long-term progressive decline observed thereafter can be attributed to impaired vascularization [52-54].

In a prospective study of patients undergoing laparoscopic unilateral cystectomy, Lee et al. [55] found that serum AMH levels significantly decreased immediately after surgery and remained low for up to 3 months. Two systematic reviews published in 2012 reported the impact of surgical excision of endometrioma on ovarian reserve. Raffi et al. [56] analyzed eight prospective studies and documented that postoperative serum AMH levels significantly decreased (38%) following surgery. In patients undergoing unilateral endometrioma cystectomy, serum AMH levels decreased by 30%, while a 44% reduction was observed after bilateral endometrioma surgery. Uncu et al. [57] prospectively compared AMH levels after bilateral cystectomy and unilateral cystectomy and found that AMH levels were significantly lower in the former group at 6 months postoperatively. Eleven studies were reviewed by Somigliana et al. [58], of which nine reported a significant decline in serum AMH levels following surgery. In that study, the presence of bilateral endometriomas, preoperative serum AMH levels, and the presence of healthy ovarian tissue adja-

cent to the wall were determined to be significant factors related to decreased AMH levels.

2. Effects of ovarian surgery on fertility

When evaluating the effect of fulguration of endometriotic implants in patients with mild endometriosis, operative laparoscopy was found to be superior to simple diagnostic laparoscopy with regard to the spontaneous pregnancy rate [59]. In the treatment of minimal and mild endometriosis (ASRM I and II), the use of laparoscopic surgery (excision or ablation of the endometriotic lesions) may improve the spontaneous pregnancy rate and live birth rate compared to expectant management [60,61].

In comparisons of methods of laparoscopic management of ovarian endometriomas larger than 3–4 cm, excisional surgery was shown to yield more favorable outcomes than drainage and ablation with regard to subsequent spontaneous pregnancy in subfertile women [62,63]. In cases of moderate to severe (ASRM III or IV) endometriosis, surgery can be useful to treat pelvic adhesions that may hamper reproductive mechanisms. However, there is a lack of randomized controlled trials on postoperative pregnancy outcomes in these patients, so a robust consensus has not yet been established. In infertile women with endometriosis, the cumulative probability of pregnancy at 3 years after surgery was 47% (women who underwent *in vitro* fertilization [IVF] cycles were excluded from this analysis), and there was no significant difference in the pregnancy rate according to ASRM stage [64]. This pregnancy rate was much higher than the crude pregnancy rates of 33% (moderate endometriosis) and 0% (severe endometriosis) after expectant management [36,65]. Considering these results, in infertile women with moderate to severe endometriosis, clinicians can consider surgery as an alternative to expectant management. In such cases, clinicians should consider the possibility of reduced ovarian function after surgical treatment, and patients should be made aware of this possibility.

3. Conservative surgical management to minimize ovarian damage

Thermal insult caused by electrical cauterization is the main mechanism by which cauterization damages the ovarian tissue and vascular structure, inducing long-term ischemic impairment. The use of bipolar cauterization for hemostasis after endometrioma resection from the ovarian bed appears to damage ovarian reserve more than the use of sutures or hemostatic sealants [66,67]. Therefore, surgeons should strive to minimize thermal damage caused by bipolar cauterization. When performing surgery, the concave area should be clearly exposed, and blind coagulation should be avoided. When performing coagulation near the area of the hilus, where there are many blood vessels, caution is necessary.

As shown in previous studies, ovarian tissue is unintentionally removed in many cases of endometriotic cyst resection [47]. For this reason, when performing a laparoscopic surgical intervention, tissue-sparing procedures should be implemented to protect the follicular reserve of the ovarian cortex. In line with this objective, Donnez et al. [44] proposed a method to remove the part of the cyst farther from the hilus using the conventional cystectomy technique and to remove the remaining 10%–20% of the endometrioma wall from the hilus using a CO₂ laser. However, this combined technique did not have a beneficial effect on ovarian reserve as evaluated by ovarian volume and AFC.

Beretta et al. [68] compared cystectomy with concurrent drainage and coagulation of endometriomas, and their study revealed that cystectomy resulted in longer-lasting pain relief and a lower recurrence rate of dysmenorrhea, deep dyspareunia, and non-menstrual pelvic pain. Var et al. [69] conducted a prospective randomized trial of women with bilateral endometriomas to compare excision and coagulation. Six months after surgery, decreases in AFC and ovarian volume were found for both coagulation and cystectomy; however, the decrease was statistically significantly greater for cystectomy than for coagulation. As such, these results are contradictory regarding which method is superior.

Two-step or three-step surgical techniques have been suggested to minimize the harmful effects of the conventional stripping technique. In such techniques, drainage of the cystic fluid, irrigation, and biopsy are performed as part of the first procedure. For the next 3 months, a GnRH agonist is provided to suppress the endometriotic lesion. This procedure generally decreases the cyst diameter to about 50% of its previous size. Three months after first-look surgery, the second-look laparoscopic procedure was performed, and the inner wall of the cyst was vaporized with a CO₂ laser [70]. This two-step (or three-step if we consider GnRH-agonist treatment to be an individual step) procedure has been performed by several surgeons, and Tsolakidis et al. [71] compared the impact of cystectomy versus the three-step procedure on ovarian reserve in endometrioma patients via a prospective randomized trial. After 6 months, the serum AMH levels were significantly reduced in the cystectomy group, but not in the three-step procedure group. The AFC was significantly higher following the three-step procedure, but did not significantly change after cystectomy.

When considering minimally invasive surgery for endometrioma, the recurrence rate after surgical treatment should be kept in mind. Abbott et al. [72] reported that the probability of second-line surgery was 36% at about 2 to 5 years post-laparoscopic excisional surgery. In a retrospective analysis of recurrent endometriomas after unilateral ovarian surgery, it has been reported that a higher recurrence rate was associated with higher ovarian reserve [73]. This multi-step pro-

cedure seems to avoid removal of normal ovarian tissue and reduce thermal damage by the use of laser vaporization, resulting in better preservation of the ovarian follicle pool. However, it is unclear whether these factors increase the recurrence rate of endometriosis. Considering the heterogeneity and the limitations of the few available existing studies, additional well-designed trials are needed to address this complicated issue.

Outcomes of assisted reproductive techniques in infertile patients with endometriosis

1. Intrauterine insemination

Intrauterine insemination (IUI) is a relatively simple procedure compared to IVF, and a number of studies have been reported of couples with minimal to mild endometriosis and normal semen quality. In patients with surgically diagnosed and treated ASRM I or II endometriosis, controlled ovarian stimulation (with clomiphene citrate or gonadotropins) and IUI may be a reasonable treatment alternative to IUI alone, IVF, or further surgical therapy [2,74,75]. Infertile patients with minimal to mild endometriosis displayed a lower pregnancy rate after controlled ovarian stimulation and IUI than women diagnosed with unexplained infertility [76]. After surgical treatment, the clinical pregnancy rate per cycle and the cumulative live birth rate were similar between the endometriosis and unexplained infertility groups [77].

In treating infertile women with endometrioma, compared to ablative surgery, excisional surgery resulted in increased ovarian follicular response to gonadotropin stimulation. However, there is not enough evidence to support excisional surgery over ablative surgery with respect to the possibility of pregnancy after controlled ovarian stimulation and IUI [62]. IUI is not typically attempted in women with moderate to severe endometriosis due to concerns for pelvic adhesion and decreased tubal function. In these cases, IVF should be considered.

2. In vitro fertilization

As noted above, ovarian endometriosis appears to reduce ovarian reserve, and thus, the ovarian response to gonadotropin stimulation may be decreased in cases of endometriosis. Somigliana et al. [78] reported that women with unilateral ovarian endometriomas showed reduced ovarian responsiveness when controlled ovarian hyperstimulation was performed as part of the IVF cycle. Ovarian responsiveness was significantly associated with the size and number of endometriomas. However, other findings contradict this result. A retrospective analysis of IVF treatment cycles showed that the number of antral follicles and total number of oocytes retrieved in women with unilateral endometriomas were not significantly different from those without endometriomas or endometriosis. There was also no associ-

ation between the size or number of endometriomas and the number of oocytes retrieved [25,79].

A recent meta-analysis conducted by Hamdan et al. [80] reported that women with endometriomas undergoing IVF without surgical management had similar clinical pregnancy rates and live birth rates to those without the disease, although the mean number of oocytes retrieved was lower and the cycle cancellation rate was significantly higher in women with endometriomas.

Moderate to severe endometriosis appears to have adverse effects on the outcomes of IVF; however, there is no clear conclusion as to whether to perform surgery on these patients prior to IVF due to the lack of randomized controlled trials, the inconsistent results of previous studies, and the large variability in methodology between studies [80]. Some authors have demonstrated that surgical excision of endometrioma had no detrimental impact on ovarian response in IVF cycles [81,82]. However, Benaglia et al. [83] reported contradictory results regarding controlled ovarian stimulation for IVF in 93 women who underwent unilateral endometrioma resection. Among them, 12 had no follicular growth in the ovary of the operated side, whereas follicular growth was observed in the contralateral ovary.

According to Hong et al. [84], there was no difference in the IVF outcomes between women with diminished ovarian reserve after endometrioma surgery and those with diminished ovarian reserve without previous ovarian surgery. A systematic review comparing artificial reproductive technology (ART) outcomes between women who had endometriomas with no surgical treatment and those who underwent endometrioma excision prior to IVF revealed similar clinical

pregnancy rates, live birth rates, and mean numbers of retrieved oocytes [80].

When treating infertile women with endometriosis, there is no evidence that cystectomy of cysts larger than 3 cm prior to treatment with ART improves pregnancy rates [38,62,85,86]. The effectiveness of surgical excision of deep-infiltrating endometriosis before undergoing ART is not conclusive [87,88].

Vercellini et al. [89] performed a systematic review of IVF results following second-line conservative surgery for recurrent ovarian endometriomas after primary conservative surgery. The probability of pregnancy after repeat surgery for recurrent endometriosis seems to be lower than that after primary surgery. In a recent study by Park et al. [90], the numbers of oocytes retrieved after IVF, mature oocytes, and high-grade embryos were significantly lower in the second-line surgery group. These results suggest that second-line conservative surgery appears to significantly reduce ovarian reserve. Accordingly, even if endometriosis recurs, second-line conservative surgery should be carefully considered when treating women with the desire to conceive.

In conclusion, surgical treatment and subsequent IUI with ovarian stimulation should be considered in women with minimal to mild endometriosis with infertility. However, in women with moderate to severe endometriosis, surgical treatment can reduce ovarian reserve and adversely affect subsequent IVF outcomes. According to the recent European Society of Human Reproduction and Embryology guidelines, surgical excision is not routinely recommended before considering ART [38]. Clinicians are advised to assess ovarian reserve

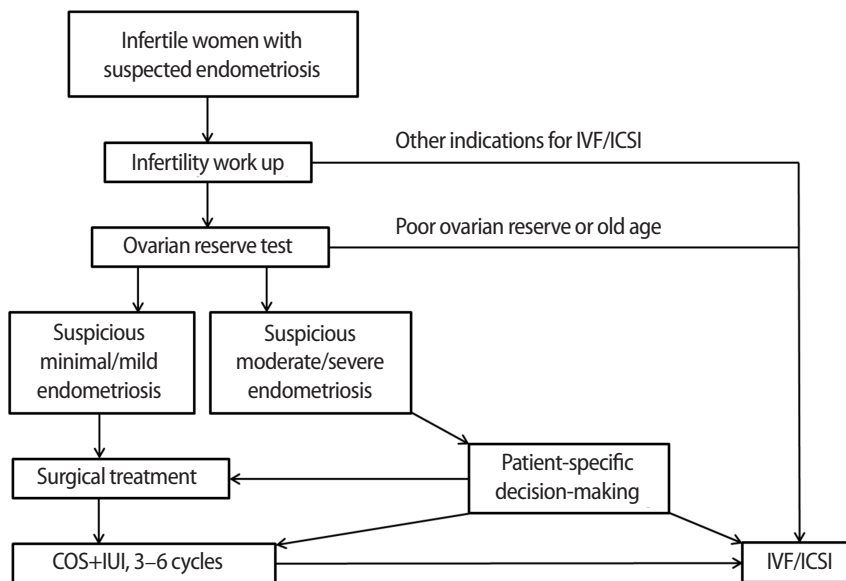

Figure 2. Algorithm for decision of treatment method. IVF, *in vitro* fertilization; ICSI, intracytoplasmic sperm injection; COS, controlled ovarian stimulation; IUI, intrauterine insemination.

prior to deciding whether to surgically remove endometriotic lesions. It is recommended to measure the AMH level at least 3 months post-operatively to decide on an optimal treatment plan. Individualized care provided with this in mind to women with endometriomas prior to IVF may help optimize their pregnancy outcomes. Based on the findings so far, the algorithm for the treatment of infertile women with endometriosis is summarized in Figure 2. The criteria for specific values of ovarian reserve markers used in decision-making regarding surgical treatment have not yet been established, and further research should be conducted.

Other issues to consider when treating infertile women with endometriosis

1. Risk of ovarian cancer

According to a large population-based contemporary study, the 5-year risk of cancer was not increased among women of reproductive age who previously underwent ART treatment. However, many retrospective and prospective studies have documented an association between ovarian endometrioma and ovarian cancer of clear cell and endometrioid histology [91]. Therefore, even if the probability is low, the clinician should treat patients with due consideration of the possibility that an endometrioma may be cancer or may progress to cancer.

2. Risk of complications during pregnancy

Previous studies have suggested that endometriosis can negatively affect the physiological development of pregnancy and may cause pregnancy-related complications. Delayed implantation can result in placenta previa or placental insufficiency, which can lead to intra-uterine growth restriction, pre-eclampsia, and obstetric hemorrhages. Endometriosis-associated implantation beyond the normal implantation window can also cause spontaneous abortion and recurrent pregnancy loss. Premature decidual senescence can lead to preterm birth [92]. Although the results of epidemiological studies are contradictory, some evidence is suggestive of an association between endometriosis and miscarriage, placenta previa, preterm delivery, and small-for-gestational-age babies. There is currently no evidence that prophylactic surgery prevents the negative effects of endometriosis on pregnancy outcomes.

3. Risk of disease progression during IVF cycles

Endometriosis is an estrogen-dependent disease, and there may be concerns about whether controlled ovarian stimulation for ART affects the recurrence or disease progression of endometriosis. Patients treated with ART displayed a cumulative recurrence rate similar to that of the control group, and gonadotropin treatment did not seem to affect the natural history of endometriotic lesions [93]. Likewise, it

has been found that temporary exposure to very high estrogen levels during controlled ovarian stimulation for IVF is not a risk factor for endometriosis recurrence [94].

As a consequence of the successes of ART, pregnancy in mothers with existing endometriosis has emerged as a subject of interest. Ueda et al. [95] reported that in such cases, the size of the cyst decreased in 52% of patients, was unchanged in 28%, and increased in 20%. The endometriotic lesions demonstrated decidualization, abscess, and rupture. In other studies, most lesions did not diminish or change in size; thus, endometriosis can be conservatively observed during pregnancy [96].

4. Risk of contamination or infection during IVF cycles

Endometriomas contain several factors thought to be toxic for oocytes, including metalloproteinases, cytokines, free iron, and ROS [12]. However, direct evidence regarding the detrimental effects of incidental follicular fluid contamination is scant and contradictory. Small-scale studies suggest that such contamination may reduce the fertilization rate or the pregnancy rate [97,98], thus rendering it necessary to avoid inadvertent puncture of the endometrioma and to wash the oocyte immediately if contamination is confirmed.

An iatrogenic injury after oocyte retrieval or inadvertent puncture during oocyte retrieval may cause infection in cases of ovarian endometrioma. Until recently, only 14 cases of infection after oocyte retrieval have been reported in nine studies, although it is possible that this complication is underdiagnosed [99]. However, it is of clinical importance that the endometriotic fluid itself can act as a culture medium for pathogens, and because antibiotics do not spread effectively into endometriomas, they may progress to become severely infected. Prophylactic antibiotics do not completely prevent such infections, but if puncture of the endometrioma is suspected, it is necessary to reduce the probability of infection by using of antibiotics.

Conclusion

The management of endometriosis-related infertility remains challenging and is a subject of debate. Endometriosis has been shown to induce infertility through a variety of mechanisms, and the reduction of ovarian reserve is one of the factors most directly involved in decreased fertility. Endometriosis itself contributes to the reduction of ovarian reserve, and surgical treatment of endometriosis can also damage ovarian reserve. Therefore, when considering surgical treatment, it is important to make decisions with due consideration of the severity of each case of endometriosis and the unique characteristics of each patient, and it is also important to share opinions with patients in this process. Medical treatment alone for endometriosis has little effect on infertility treatment, and the effects of therapy adju-

vant or neoadjuvant to surgical treatment are unclear.

Insufficient evidence is available to confirm that surgery is a reasonable option for the treatment of infertility associated with endometriosis. Medical or hormonal therapy should be used as an adjunct to ART because such therapies themselves have little effect on infertility. IUI is the first-line method of choice after surgical treatment of minimal to mild endometriosis because of its ease of administration. In patients with severe endometriosis, IVF can be considered as a treatment option. Physicians should accurately diagnose patients' conditions and provide personalized treatment plans, while taking into account the advantages and disadvantages of each treatment option.

Conflict of interest

No potential conflict of interest relevant to this article was reported.

ORCID

Dayong Lee <https://orcid.org/0000-0003-4340-8180>
 Seul Ki Kim <https://orcid.org/0000-0002-1647-6711>
 Jung Ryeol Lee <https://orcid.org/0000-0003-3743-2934>
 Byung Chul Jee <https://orcid.org/0000-0003-2289-6090>

Author contributions

Conceptualization: SKK. Writing - original draft: DL. Writing - review & editing: SKK, JRL, BCJ.

References

1. Missmer SA, Hankinson SE, Spiegelman D, Barbieri RL, Marshall LM, Hunter DJ. Incidence of laparoscopically confirmed endometriosis by demographic, anthropometric, and lifestyle factors. *Am J Epidemiol* 2004;160:784-96.
2. Practice Committee of the American Society for Reproductive Medicine. Endometriosis and infertility: a committee opinion. *Fertil Steril* 2012;98:591-8.
3. Miller JE, Ahn SH, Monsanto SP, Khalaj K, Koti M, Tayade C. Implications of immune dysfunction on endometriosis associated infertility. *Oncotarget* 2017;8:7138-47.
4. Ahn SH, Monsanto SP, Miller C, Singh SS, Thomas R, Tayade C. Pathophysiology and immune dysfunction in endometriosis. *Biomed Res Int* 2015;2015:795976.
5. Pellicer A, Oliveira N, Ruiz A, Remohi J, Simon C. Exploring the mechanism(s) of endometriosis-related infertility: an analysis of embryo development and implantation in assisted reproduction. *Hum Reprod* 1995;10 Suppl 2:91-7.
6. Benaglia L, Somigliana E, Vercellini P, Abbiati A, Ragni G, Fedele L. Endometriotic ovarian cysts negatively affect the rate of spontaneous ovulation. *Hum Reprod* 2009;24:2183-6.
7. Horikawa T, Nakagawa K, Ohgi S, Kojima R, Nakashima A, Ito M, et al. The frequency of ovulation from the affected ovary decreases following laparoscopic cystectomy in infertile women with unilateral endometrioma during a natural cycle. *J Assist Reprod Genet* 2008;25:239-44.
8. The effect of surgery for endometriomas on fertility: scientific impact paper no. 55. *BJOG* 2018;125:e19-28.
9. Oktem O, Urman B. Understanding follicle growth in vivo. *Hum Reprod* 2010;25:2944-54.
10. Skinner MK. Regulation of primordial follicle assembly and development. *Hum Reprod Update* 2005;11:461-71.
11. Motta PM, Nottola SA, Familiari G, Makabe S, Stallone T, Macchiarrelli G. Morphodynamics of the follicular-luteal complex during early ovarian development and reproductive life. *Int Rev Cytol* 2003;223:177-288.
12. Sanchez AM, Viganò P, Somigliana E, Panina-Bordignon P, Vercellini P, Candiani M. The distinguishing cellular and molecular features of the endometriotic ovarian cyst: from pathophysiology to the potential endometrioma-mediated damage to the ovary. *Hum Reprod Update* 2014;20:217-30.
13. Yamaguchi K, Mandai M, Toyokuni S, Hamanishi J, Higuchi T, Takakura K, et al. Contents of endometriotic cysts, especially the high concentration of free iron, are a possible cause of carcinogenesis in the cysts through the iron-induced persistent oxidative stress. *Clin Cancer Res* 2008;14:32-40.
14. Fasciani A, D'Ambrogio G, Bocci G, Luisi S, Artini PG, Genazzani AR. Vascular endothelial growth factor and interleukin-8 in ovarian cystic pathology. *Fertil Steril* 2001;75:1218-21.
15. Boss EA, Massuger LF, Thomas CM, Geurts-Moespot A, van Schaik JH, Boonstra H, et al. Clinical value of components of the plasminogen activation system in ovarian cyst fluid. *Anticancer Res* 2002;22(1A):275-82.
16. Darai E, Detchev R, Hugol D, Quang NT. Serum and cyst fluid levels of interleukin (IL)-6, IL-8 and tumour necrosis factor-alpha in women with endometriomas and benign and malignant cystic ovarian tumours. *Hum Reprod* 2003;18:1681-5.
17. Velasco I, Acien P, Campos A, Acien MI, Ruiz-Macia E. Interleukin-6 and other soluble factors in peritoneal fluid and endometriomas and their relation to pain and aromatase expression. *J Reprod Immunol* 2010;84:199-205.
18. Kim SK, Jee BC, Kim SH. Effects of supplementation of human endometriotic fluids on in vitro mouse preantral follicle culture. *Reprod Sci* 2018;25:683-9.

19. Matsuzaki S, Schubert B. Oxidative stress status in normal ovarian cortex surrounding ovarian endometriosis. *Fertil Steril* 2010; 93:2431-2.
20. Fenton HJ. LXXIII: oxidation of tartaric acid in presence of iron. *J Chem Soc Trans* 1894;65:899-910.
21. Zhang X, Li XH, Ma X, Wang ZH, Lu S, Guo YL. Redox-induced apoptosis of human oocytes in resting follicles in vitro. *J Soc Gynecol Investig* 2006;13:451-8.
22. Seifer DB, Maclaughlin DT. Mullerian Inhibiting Substance is an ovarian growth factor of emerging clinical significance. *Fertil Steril* 2007;88:539-46.
23. Revised American Society for Reproductive Medicine classification of endometriosis: 1996. *Fertil Steril* 1997;67:817-21.
24. D'Hooghe TM, Debrock S, Hill JA, Meuleman C. Endometriosis and subfertility: is the relationship resolved? *Semin Reprod Med* 2003;21:243-54.
25. Almog B, Shehata F, Sheizaf B, Tan SL, Tulandi T. Effects of ovarian endometrioma on the number of oocytes retrieved for in vitro fertilization. *Fertil Steril* 2011;95:525-7.
26. Kim JY, Jee BC, Suh CS, Kim SH. Preoperative serum anti-Mullerian hormone level in women with ovarian endometrioma and mature cystic teratoma. *Yonsei Med J* 2013;54:921-6.
27. Shebl O, Ebner T, Sommergruber M, Sir A, Tews G. Anti muellerian hormone serum levels in women with endometriosis: a case-control study. *Gynecol Endocrinol* 2009;25:713-6.
28. Kasapoglu I, Ata B, Uyaniklar O, Seyhan A, Orhan A, Yildiz Oguz S, et al. Endometrioma-related reduction in ovarian reserve (ER-ROR): a prospective longitudinal study. *Fertil Steril* 2018;110: 122-7.
29. Pokoradi AJ, Iversen L, Hannaford PC. Factors associated with age of onset and type of menopause in a cohort of UK women. *Am J Obstet Gynecol* 2011;205:34:e1-13.
30. Yasui T, Hayashi K, Mizunuma H, Kubota T, Aso T, Matsumura Y, et al. Association of endometriosis-related infertility with age at menopause. *Maturitas* 2011;69:279-83.
31. Giudice LC, Evers JL, Healy DL. *Endometriosis: science and practice*. London: Blackwell Pub; 2012.
32. Tanbo T, Fedorcsak P. Endometriosis-associated infertility: aspects of pathophysiological mechanisms and treatment options. *Acta Obstet Gynecol Scand* 2017;96:659-67.
33. Tomassetti C, D'Hooghe T. Endometriosis and infertility: insights into the causal link and management strategies. *Best Pract Res Clin Obstet Gynaecol* 2018;51:25-33.
34. Prescott J, Farland LV, Tobias DK, Gaskins AJ, Spiegelman D, Charvarro JE, et al. A prospective cohort study of endometriosis and subsequent risk of infertility. *Hum Reprod* 2016;31:1475-82.
35. Collins JA, Burrows EA, Wilan AR. The prognosis for live birth among untreated infertile couples. *Fertil Steril* 1995;64:22-8.
36. Olive DL, Stohs GF, Metzger DA, Franklin RR. Expectant management and hydrotubations in the treatment of endometriosis-associated infertility. *Fertil Steril* 1985;44:35-41.
37. Hughes E, Brown J, Collins JJ, Farquhar C, Fedorkow DM, Vandekerckhove P. Ovulation suppression for endometriosis. *Cochrane Database Syst Rev* 2007;(3):CD000155.
38. Dunselman GA, Vermeulen N, Becker C, Calhaz-Jorge C, D'Hooghe T, De Bie B, et al. ESHRE guideline: management of women with endometriosis. *Hum Reprod* 2014;29:400-12.
39. Yap C, Furness S, Farquhar C. Pre and post operative medical therapy for endometriosis surgery. *Cochrane Database Syst Rev* 2004;(3):CD003678.
40. Ahmad G, O'Flynn H, Duffy JM, Phillips K, Watson A. Laparoscopic entry techniques. *Cochrane Database Syst Rev* 2012;(2):CD006583.
41. Kitajima M, Defrere S, Dolmans MM, Colette S, Squifflet J, Van Langendonck A, et al. Endometriomas as a possible cause of reduced ovarian reserve in women with endometriosis. *Fertil Steril* 2011;96:685-91.
42. Donnez J, Nisolle M, Gillet N, Smets M, Bassil S, Casanas-Roux F. Large ovarian endometriomas. *Hum Reprod* 1996;11:641-6.
43. Brosens IA, Van Ballaer P, Puttemans P, Deprest J. Reconstruction of the ovary containing large endometriomas by an extraovarian endosurgical technique. *Fertil Steril* 1996;66:517-21.
44. Donnez J, Lousse JC, Jadoul P, Donnez O, Squifflet J. Laparoscopic management of endometriomas using a combined technique of excisional (cystectomy) and ablative surgery. *Fertil Steril* 2010;94:28-32.
45. Exacoustos C, Zupi E, Amadio A, Szabolcs B, De Vivo B, Marconi D, et al. Laparoscopic removal of endometriomas: sonographic evaluation of residual functioning ovarian tissue. *Am J Obstet Gynecol* 2004;191:68-72.
46. Muzii L, Bellati F, Bianchi A, Palaia I, Mancini N, Zullo MA, et al. Laparoscopic stripping of endometriomas: a randomized trial on different surgical techniques. Part II: pathological results. *Hum Reprod* 2005;20:1987-92.
47. Muzii L, Bianchi A, Croce C, Mancini N, Panici PB. Laparoscopic excision of ovarian cysts: is the stripping technique a tissue-sparing procedure? *Fertil Steril* 2002;77:609-14.
48. Chang HJ, Han SH, Lee JR, Jee BC, Lee BI, Suh CS, et al. Impact of laparoscopic cystectomy on ovarian reserve: serial changes of serum anti-Mullerian hormone levels. *Fertil Steril* 2010;94:343-9.
49. Garcia-Velasco JA, Somigliana E. Management of endometriomas in women requiring IVF: to touch or not to touch. *Hum Reprod* 2009;24:496-501.
50. Li CZ, Liu B, Wen ZQ, Sun Q. The impact of electrocoagulation on ovarian reserve after laparoscopic excision of ovarian cysts: a

- prospective clinical study of 191 patients. *Fertil Steril* 2009;92:1428-35.
51. Hachisuga T, Kawarabayashi T. Histopathological analysis of laparoscopically treated ovarian endometriotic cysts with special reference to loss of follicles. *Hum Reprod* 2002;17:432-5.
 52. Celik HG, Dogan E, Okyay E, Ulukus C, Saatli B, Uysal S, et al. Effect of laparoscopic excision of endometriomas on ovarian reserve: serial changes in the serum antimullerian hormone levels. *Fertil Steril* 2012;97:1472-8.
 53. Alborzi S, Keramati P, Younesi M, Samsami A, Dadras N. The impact of laparoscopic cystectomy on ovarian reserve in patients with unilateral and bilateral endometriomas. *Fertil Steril* 2014;101:427-34.
 54. Goodman LR, Goldberg JM, Flyckt RL, Gupta M, Harwalker J, Falcone T. Effect of surgery on ovarian reserve in women with endometriomas, endometriosis and controls. *Am J Obstet Gynecol* 2016;215:589.
 55. Lee DY, Young Kim N, Jae Kim M, Yoon BK, Choi D. Effects of laparoscopic surgery on serum anti-Mullerian hormone levels in reproductive-aged women with endometrioma. *Gynecol Endocrinol* 2011;27:733-6.
 56. Raffi F, Metwally M, Amer S. The impact of excision of ovarian endometrioma on ovarian reserve: a systematic review and meta-analysis. *J Clin Endocrinol Metab* 2012;97:3146-54.
 57. Uncu G, Kasapoglu I, Ozerkan K, Seyhan A, Oral Yilmaztepe A, Ata B. Prospective assessment of the impact of endometriomas and their removal on ovarian reserve and determinants of the rate of decline in ovarian reserve. *Hum Reprod* 2013;28:2140-5.
 58. Somigliana E, Berlanda N, Benaglia L, Viganò P, Vercellini P, Fedele L. Surgical excision of endometriomas and ovarian reserve: a systematic review on serum antimullerian hormone level modifications. *Fertil Steril* 2012;98:1531-8.
 59. Nowroozi K, Chase JS, Check JH, Wu CH. The importance of laparoscopic coagulation of mild endometriosis in infertile women. *Int J Fertil* 1987;32:442-4.
 60. Jacobson TZ, Barlow DH, Koninckx PR, Olive D, Farquhar C. Laparoscopic surgery for subfertility associated with endometriosis. *Cochrane Database Syst Rev* 2002;(4):CD001398.
 61. Duffy JM, Arambage K, Correa FJ, Olive D, Farquhar C, Garry R, et al. Laparoscopic surgery for endometriosis. *Cochrane Database Syst Rev* 2014;(4):CD011031.
 62. Hart RJ, Hickey M, Maouris P, Buckett W. Excisional surgery versus ablative surgery for ovarian endometriomata. *Cochrane Database Syst Rev* 2008;(2):CD004992.
 63. Chapron C, Vercellini P, Barakat H, Vieira M, Dubuisson JB. Management of ovarian endometriomas. *Hum Reprod Update* 2002;8:591-7.
 64. Vercellini P, Fedele L, Aimi G, De Giorgi O, Consonni D, Crosignani PG. Reproductive performance, pain recurrence and disease relapse after conservative surgical treatment for endometriosis: the predictive value of the current classification system. *Hum Reprod* 2006;21:2679-85.
 65. Nezhat C, Crowgey S, Nezhat F. Videolaseroscopy for the treatment of endometriosis associated with infertility. *Fertil Steril* 1989;51:237-40.
 66. Ata B, Turkgeldi E, Seyhan A, Urman B. Effect of hemostatic method on ovarian reserve following laparoscopic endometrioma excision: comparison of suture, hemostatic sealant, and bipolar desiccation: a systematic review and meta-analysis. *J Minim Invasive Gynecol* 2015;22:363-72.
 67. Seyhan A, Ata B, Uncu G. The impact of endometriosis and its treatment on ovarian reserve. *Semin Reprod Med* 2015;33:422-8.
 68. Beretta P, Franchi M, Ghezzi F, Busacca M, Zupi E, Bolis P. Randomized clinical trial of two laparoscopic treatments of endometriomas: cystectomy versus drainage and coagulation. *Fertil Steril* 1998;70:1176-80.
 69. Var T, Batioglu S, Tonguc E, Kahyaoglu I. The effect of laparoscopic ovarian cystectomy versus coagulation in bilateral endometriomas on ovarian reserve as determined by antral follicle count and ovarian volume: a prospective randomized study. *Fertil Steril* 2011;95:2247-50.
 70. Jadoul P, Kitajima M, Donnez O, Squifflet J, Donnez J. Surgical treatment of ovarian endometriomas: state of the art? *Fertil Steril* 2012;98:556-63.
 71. Tsolakidis D, Pados G, Vavilis D, Athanatos D, Tsalikis T, Giannakou A, et al. The impact on ovarian reserve after laparoscopic ovarian cystectomy versus three-stage management in patients with endometriomas: a prospective randomized study. *Fertil Steril* 2010;94:71-7.
 72. Abbott JA, Hawe J, Clayton RD, Garry R. The effects and effectiveness of laparoscopic excision of endometriosis: a prospective study with 2-5 year follow-up. *Hum Reprod* 2003;18:1922-7.
 73. Somigliana E, Benaglia L, Vercellini P, Paffoni A, Ragni G, Fedele L. Recurrent endometrioma and ovarian reserve: biological connection or surgical paradox? *Am J Obstet Gynecol* 2011;204:529.
 74. Tummon IS, Asher LJ, Martin JS, Tulandi T. Randomized controlled trial of superovulation and insemination for infertility associated with minimal or mild endometriosis. *Fertil Steril* 1997;68:8-12.
 75. Nulsen JC, Walsh S, Dumez S, Metzger DA. A randomized and longitudinal study of human menopausal gonadotropin with intrauterine insemination in the treatment of infertility. *Obstet Gynecol* 1993;82:780-6.

76. Jeon YE, Jung JA, Kim HY, Seo SK, Cho S, Choi YS, et al. Predictive factors for pregnancy during the first four intrauterine insemination cycles using gonadotropin. *Gynecol Endocrinol* 2013;29:834-8.
77. Werbrouck E, Spiessens C, Meuleman C, D'Hooghe T. No difference in cycle pregnancy rate and in cumulative live-birth rate between women with surgically treated minimal to mild endometriosis and women with unexplained infertility after controlled ovarian hyperstimulation and intrauterine insemination. *Fertil Steril* 2006;86:566-71.
78. Somigliana E, Infantino M, Benedetti F, Arnoldi M, Calanna G, Ragni G. The presence of ovarian endometriomas is associated with a reduced responsiveness to gonadotropins. *Fertil Steril* 2006;86:192-6.
79. Esinler I, Bozdogan G, Arikan I, Demir B, Yarali H. Endometrioma \leq 3 cm in diameter per se does not affect ovarian reserve in intracytoplasmic sperm injection cycles. *Gynecol Obstet Invest* 2012;74:261-4.
80. Hamdan M, Dunselman G, Li TC, Cheong Y. The impact of endometrioma on IVF/ICSI outcomes: a systematic review and meta-analysis. *Hum Reprod Update* 2015;21:809-25.
81. Marconi G, Vilela M, Quintana R, Sueldo C. Laparoscopic ovarian cystectomy of endometriomas does not affect the ovarian response to gonadotropin stimulation. *Fertil Steril* 2002;78:876-8.
82. Canis M, Pouly JL, Tamburro S, Mage G, Wattiez A, Bruhat MA. Ovarian response during IVF-embryo transfer cycles after laparoscopic ovarian cystectomy for endometriotic cysts of $>$ 3 cm in diameter. *Hum Reprod* 2001;16:2583-6.
83. Benaglia L, Somigliana E, Santi G, Scarduelli C, Ragni G, Fedele L. IVF and endometriosis-related symptom progression: insights from a prospective study. *Hum Reprod* 2011;26:2368-72.
84. Hong SB, Lee NR, Kim SK, Kim H, Jee BC, Suh CS, et al. In vitro fertilization outcomes in women with surgery induced diminished ovarian reserve after endometrioma operation: comparison with diminished ovarian reserve without ovarian surgery. *Obstet Gynecol Sci* 2017;60:63-68.
85. Donnez J, Wyns C, Nisolle M. Does ovarian surgery for endometriomas impair the ovarian response to gonadotropin? *Fertil Steril* 2001;76:662-5.
86. Benschop L, Farquhar C, van der Poel N, Heineman MJ. Interventions for women with endometrioma prior to assisted reproductive technology. *Cochrane Database Syst Rev* 2010;(11):CD008571.
87. Bianchi PH, Pereira RM, Zanatta A, Alegretti JR, Motta EL, Serafini PC. Extensive excision of deep infiltrative endometriosis before in vitro fertilization significantly improves pregnancy rates. *J Minim Invasive Gynecol* 2009;16:174-80.
88. Papaleo E, Ottolina J, Vigano P, Brigante C, Marsiglio E, De Michele F, et al. Deep pelvic endometriosis negatively affects ovarian reserve and the number of oocytes retrieved for in vitro fertilization. *Acta Obstet Gynecol Scand* 2011;90:878-84.
89. Vercellini P, Somigliana E, Vigano P, De Matteis S, Barbara G, Fedele L. The effect of second-line surgery on reproductive performance of women with recurrent endometriosis: a systematic review. *Acta Obstet Gynecol Scand* 2009;88:1074-82.
90. Park H, Kim CH, Kim EY, Moon JW, Kim SH, Chae HD, et al. Effect of second-line surgery on in vitro fertilization outcome in infertile women with ovarian endometrioma recurrence after primary conservative surgery for moderate to severe endometriosis. *Obstet Gynecol Sci* 2015;58:481-6.
91. Kobayashi H, Sumimoto K, Moniwa N, Imai M, Takakura K, Kurokaki T, et al. Risk of developing ovarian cancer among women with ovarian endometrioma: a cohort study in Shizuoka, Japan. *Int J Gynecol Cancer* 2007;17:37-43.
92. Leone Roberti Maggiore U, Ferrero S, Mangili G, Bergamini A, Inversetti A, Giorgione V, et al. A systematic review on endometriosis during pregnancy: diagnosis, misdiagnosis, complications and outcomes. *Hum Reprod Update* 2016;22:70-103.
93. Coccia ME, Rizzello F, Gianfranco S. Does controlled ovarian hyperstimulation in women with a history of endometriosis influence recurrence rate? *J Womens Health (Larchmt)* 2010;19:2063-9.
94. D'Hooghe TM, Denys B, Spiessens C, Meuleman C, Debrock S. Is the endometriosis recurrence rate increased after ovarian hyperstimulation? *Fertil Steril* 2006;86:283-90.
95. Ueda Y, Enomoto T, Miyatake T, Fujita M, Yamamoto R, Kanagawa T, et al. A retrospective analysis of ovarian endometriosis during pregnancy. *Fertil Steril* 2010;94:78-84.
96. Benaglia L, Somigliana E, Calzolari L, Busnelli A, Cardellicchio L, Ragni G, et al. The vanishing endometrioma: the intriguing impact of pregnancy on small endometriotic ovarian cysts. *Gynecol Endocrinol* 2013;29:863-6.
97. Suwajanakorn S, Pruksananonda K, Sereepapong W, Ahnonkitpanit V, Chompurat D, Boonkasemsanti W, et al. Effects of contaminated endometriotic contents on quality of oocytes. *J Med Assoc Thai* 2001;84 Suppl 1:S371-6.
98. Benaglia L, Cardellicchio L, Guarneri C, Paffoni A, Restelli L, Somigliana E, et al. IVF outcome in women with accidental contamination of follicular fluid with endometrioma content. *Eur J Obstet Gynecol Reprod Biol* 2014;181:130-4.
99. Somigliana E, Benaglia L, Paffoni A, Busnelli A, Vigano P, Vercellini P. Risks of conservative management in women with ovarian endometriomas undergoing IVF. *Hum Reprod Update* 2015;21:486-99.