Review Article

(Check for updates

Short Bowel Syndrome as the Leading Cause of Intestinal Failure in Early Life: Some Insights into the Management

Olivier Goulet 💿, Elie Abi Nader 💿, Bénédicte Pigneur 💿, and Cécile Lambe 💿

Department of Pediatric Gastroenterology-Hepatology-Nutrition, National Reference Center for Rare Digestive Diseases, Pediatric Intestinal Failure Rehabilitation Center, Hôpital Necker-Enfants Malades, University Sorbonne-Paris-Cité Paris Descartes Medical School, Paris, France

ABSTRACT

Intestinal failure (IF) is the critical reduction of the gut mass or its function below the minimum needed to absorb nutrients and fluids required for adequate growth in children. Severe IF requires parenteral nutrition (PN). Pediatric IF is most commonly due to congenital or neonatal intestinal diseases or malformations divided into 3 groups: 1) reduced intestinal length and consequently reduced absorptive surface, such as in short bowel syndrome (SBS) or extensive aganglionosis; 2) abnormal development of the intestinal mucosa such as congenital diseases of enterocyte development; 3) extensive motility dysfunction such as chronic intestinal pseudo-obstruction syndromes. The leading cause of IF in childhood is the SBS. In clinical practice the degree of IF may be indirectly measured by the level of PN required for normal or catch up growth. Other indicators such as serum citrulline have not proven to be highly reliable prognostic factors in children.

The last decades have allowed the development of highly sophisticated nutrient solutions consisting of optimal combinations of macronutrients and micronutrients as well as guidelines, promoting PN as a safe and efficient feeding technique. However, IF that requires long-term PN may be associated with various complications including infections, growth failure, metabolic disorders, and bone disease. IF Associated Liver Disease may be a limiting factor. However, changes in the global management of IF pediatric patients, especially since the setup of intestinal rehabilitation centres did change the prognosis thus limiting "nutritional failure" which is considered as a major indication for intestinal transplantation (ITx) or combined liver-ITx.

Keywords: Intestinal failure; Parenteral nutrition; Short bowel syndrome; Serum citrulline; Intestinal failure associated liver disease; Intestinal rehabilitation centres; GLP-2 analogs; Home parenteral nutrition; Autologous bowel reconstruction; Intestinal transplantation

INTRODUCTION

Intestinal failure (IF) can be defined as a critical reduction of the gut mass or its function below the minimum needed to absorb nutrients and fluids required for adequate growth

Received: Mar 26, 2019 Accepted: May 11, 2019

Correspondence to

Olivier Goulet

Department of Pediatric Gastroenterology-Hepatology-Nutrition, National Reference Center for Rare Digestive Diseases, Pediatric Intestinal Failure Rehabilitation Center, Hôpital Necker-Enfants Malades, University Sorbonne-Paris-Cité Paris Descartes Medical School, 149 Rue de Sèvres, 75015 Paris, France. E-mail: olivier.goulet@aphp.fr

Copyright © 2019 by The Korean Society of Pediatric Gastroenterology, Hepatology and Nutrition

This is an open-access article distributed under the terms of the Creative Commons Attribution Non-Commercial License (https:// creativecommons.org/licenses/by-nc/4.0/) which permits unrestricted non-commercial use, distribution, and reproduction in any medium, provided the original work is properly cited.

ORCID iDs

Olivier Goulet https://orcid.org/0000-0002-9222-9421 Elie Abi Nader https://orcid.org/0000-0002-8422-1200 Bénédicte Pigneur https://orcid.org/0000-0002-5324-9964 Cécile Lambe https://orcid.org/0000-0002-0265-8725

Conflict of Interest

The authors have no financial conflicts of interest.

in children [1]. Severe IF, results in the need for parenteral nutrition (PN). The short bowel syndrome (SBS) is the leading cause of IF. IF may be reversible or irreversible, depending on a number of factors such as the underlying cause of SBS, the length of the remaining intestine or the treatment used to develop or restore intestinal capacity. Severe and even irreversible IF in children is very challenging. SBS being rare, there is not enough data to provide the scientific foundation needed to form treatment guidelines or for the creation of gold-standards for the care of such very specific patients. However, guidelines for PN may provide basic knowledge for the management of those complex patients [2,3]. Due to technical refinements and steady advances in the development of highly sophisticated nutrient solutions consisting of optimal combinations of macronutrients and micronutrients, PN plays an important role in patient management [2,3]. PN has become a safe and efficient feeding technique.

In clinical practice intestinal sufficiency, or insufficiency, may be indirectly measured by the level of PN required for normal or catch up growth [4]. Other indicators such as residual bowel length measured at last surgery and serum citrulline, though helpful, have not proven to be highly reliable prognostic factors in children with SBS [5-7]. PN dependency index, is the ratio of non-protein-energy intake provided by PN for achieving normal or catch up body weight gain and resting energy expenditure calculated by using the Schofield formula [4,8].

SBS-IF that requires long-term PN may be associated with various complications PN or IF related, including catheter-related blood infections (CRSBIs), small intestinal bacterial overgrowth (SIBO), growth failure, metabolic disorders, and bone disease [9]. Cholestatic liver disease (CLD) was rapidly identified as one of the limitations in the of long-term management of SBS-IF while CLD related factors are mostly related to IF rather PN supporting the wording "IF Associated Liver Disease" (IFALD) [10-13]. Severe liver disease may lead to the so-called "nutritional failure" which is considered as a major indication for intestinal transplantation (ITx) or combined liver-ITx [9].

DEFINITION AND ETIOLOGY OF THE SBS

SBS is, usually following extensive surgical resection leaving the small bowel (SB) length below a critical value for adequate nutritional supply. Severely reduced mucosal surface results in malabsorption with subsequent diarrhea, water-electrolytes imbalance, and malnutrition [1,9]. Exact measurement of the remnant intestine remains difficult even with the help of radiographic assessment [14]. At birth, term-neonates have a SB length of approximately 250 cm and their intestines lengthen substantially during the first year of life [15]. Preterm infants have a greater potential for bowel growth since their intestines lengthen substantially during the last trimester of gestation [16].

The cut-off length for SBS is related to a number of factors. In general, SBS occurs after a massive resection leaving less than 40 cm of viable SB. A residual bowel length of only 15–40 cm has been associated with bowel adaptation, intestinal autonomy and PN weaning, but, most of the time with few information regarding the long-term growth [17-25]. Numerous factors determine SBS prognosis: the underlying diagnosis, the type of segments preserved, the presence of the ileo-caecal valve (ICV) and the colon, a long-term stoma vs. a primary anastomosis, the number of surgical procedures, as well as the age of the patient at the time of surgery [17-25]. Classification of SBS in 3 type is helpful for the understanding of

different outcomes (Fig. 1). Other factors are relevant to the development of SBS such as the functionality of the residual bowel, especially the motility disorders [26].

In children the conditions most commonly leading to extensive SB resections are necrotizing enterocolitis (NEC), midgut volvulus, gastroschisis, intestinal atresia, and extensive aganglionosis, the last one leading to SBS without functioning colon (SBS type 1) (Table 1 and Fig. 1).

Total/Near Total intestinal aganglionosis (TIA/NTIA) is the most uncommon and lifethreatening form of Hirschsprung disease (HD). Most of the time the neonate is left with less than 50 cm normally innervated small intestine or even shorter length below the ligament of Treitz. It may be considered as a SBS type 1 [27].

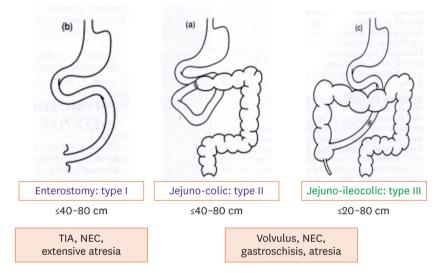

Fig. 1. Anatomy of short bowel causing intestinal failure in childhood. Classification of short bowel syndrome according to anatomy of the remnant intestine and different causes of intestinal resection. TIA: total intestinal aganglionosis, NEC: necrotizing enterocolitis.

Table 1. Causes of intestinal failure Short bowel syndrome Prenatal disease Intestinal atresia Apple peel syndrome achici

Gastroschisis
Post-natal disease
Necrotizing enterocolitis
Mid gut volvulus
Vascular thrombosis
Tumor
Traumatism
Congenital enteropathy
Microvillous inclusion disease/microvillous atrophy
Intestinal epithelial dysplasia/tufting enteropathy
Syndromic diarrhea/trico-hepato-enteric syndrome
Neuromuscular intestinal disease
Chronic intestinal pseudoobstruction syndrome
Neuropathy
Myopathy
Mesenchymopathy
Long segment Hirschsprung disease/total or subtotal aganglionosis

MANAGEMENT OF SBS-IF

Bowel adaptation after small intestinal resection is a physiological process resulting in bowel lengthening, both in length and diameter, and villous hyperplasia (**Fig. 2**) [28]. The management of SBS patients aims at promoting this physiological process by using as much as possible the gastrointestinal (GI) tract especially by oral feeding (OF) which is more physiological rather than enteral tube feeding (ETF) [28]. PN itself aims in promoting normal somatic growth during the time bridge for achieving full intestinal autonomy. PN should not be stopped until adequate intake and growth can be achieved with only OF and/or ETF.

The optimal strategy for enteral feeding, OF vs. ETF and bolus vs. continuous, remains debated [28]. OF allows the maintenance of sucking and swallowing functions along with the psychological interest and enjoyment associated with eating, thus helping to prevent eating disorders (ED). It is important to point that OF promotes the release of epidermal growth factor (EGF) from salivary glands and increases GI secretion of trophic factors [29]. Sialoadenectomy in animals significantly attenuates ileal villus height, total protein and DNA content after SB resection that is reversed by the administration of both systemic and oral EGF [30]. Moreover, the stimulation of hormones released by the GI tract promotes adaptation whereas alternating fasting and feeding periods along with cyclical PN avoid permanent secretion of insulin and excessive fat synthesis and deposition (steatosis and fat body mass).

Enteral, preferentially OF, must be started as soon as possible after surgery. Breast feeding should be encouraged. Human milk (HM) contains a number of factors supporting the developing neonate's intestinal microbiota and immune system including HM oligosaccharides, live bacteria, nucleotides, immunoglobulin A, EGF and leucocytes [31-34]. Polymeric diets containing whole protein, lactose, and long chain triglycerides, are not usually used while extensively hydrolyzed formula (EHF) are preferred. The latter have the advantages of containing short peptides, better absorbed than free amino acids, as well as medium-chain triglycerides (MCT) [28]. Amino acid-based formulas (AABF) are generally used in the treatment of food allergies or in case of milk protein hydrolyzate intolerance [35]. True food allergies have been rarely documented in children with SBS [36]. Andorsky

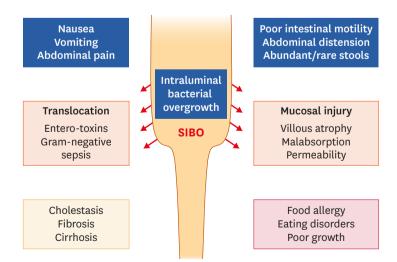

Fig. 2. Consequences of SIBO. Consequences of overfeeding a dilated and poorly motile intestine leading to intestinal stasis, SIBO, mucosal injury, bacterial translocation, portal inflammation, cholestasis and fibrosis. SIBO: small intestinal bacterial overgrowth, ETF: enteral tube feeding.

et al. [20] reported less intestinal allergy by using AABF, without clearly defining the criteria for the diagnosis of allergy. Two retrospective studies reported that the use of an AABF was associated with earlier weaning off PN and also a reduced rate of allergies [37,38]. However, the very small sample sizes and the lack of control groups in these studies do not support the recommendation of using AABF in SBS patients. Moreover, commercially available AABF contain lower levels of MCT than EHF. In our practice EHF are widely used by OF [28].

Feeds should be increased gradually as tolerated. Tolerance is evaluated by measuring stool number and volume and by the observation of vomiting, irritability and abdominal as well as intestinal distension. Many factors can affect stool volume in SBS, including the length of the residual intestinal segment and the type of segment (the more proximal the resection the larger the fluid and sodium losses), the mucosal and endoluminal variables (residual enzymatic activity and absorptive capacity, bacterial overgrowth). Forced continuous ETF may worsen fluid, minerals and nutrients malabsorption and may result in severe perianal skin lesions. Bile salts malabsorption may be suspected in children without ICV and/or colon, presenting with high stool volume and perianal injury that can be improved by using cholestyramine. Fluid losses in these patients are often accompanied by sodium and zinc losses with subsequent risks of severe depletion; supplements should therefore be provided.

Finally, the use of a MCT rich diet (protein hydrolysate) by OF, as we experienced for the last decades, seems a good option

The colon in SBS-IF

1. The trophic role of the colon

When preserved, the colon, by hosting the largest part of intestinal microbiota plays a predominant role in the physiological adaptation of the intestine after large small intestinal resection. Colon is capable of reducing loss of energy and producing trophic factors [39]. In animal models, supplementation of an elemental diet with pectin, which is fermented to short chain fatty acids (SCFAs) in the colon, improved adaptation of the small intestine and colon in SBS [40]. The supplementation of PN with SCFAs or their intra-caecal infusion reduced mucosal atrophy and intestinal immune dysfunction following massive SB resection [41].

In addition to their local effects, systemic SCFAs, in animal studies, can affect the motility of both the stomach and the ileum through neuroendocrine mechanisms, probably through the expression of enteroglucagon family peptides and peptide YY [42]. Furthermore, both systemic and enteral SCFAs exert a trophic effect on the jejunum by increasing mucosal mass, DNA and villus height [43]. Since SCFAs are the preferred energy source for colonocytes, in patients with SBS the colon becomes an important organ for calories salvage. Unabsorbed carbohydrates are metabolized by the intestinal microbiota to SCFAs [39]. In turn, SCFAs may be considered as trophic factors directly by developing colon mucosa trophicity [44] or by promoting the release of glucagon-like peptide 2 (GLP-2) [42].

Restauration of intestinal continuity, such as anastomosis of the small intestine with the colon, should be done whenever possible as soon as possible. With improved colonic water and electrolyte absorption, PN can then be discontinued or at least decreased. In addition, anastomosis enables colonic fermentation of unabsorbed carbohydrates from the small intestine to occur, being an important source of energy assimilation. In spite of small intestine malabsorption in patients with SBS, both hyperphagia and adaptation of the remaining colon improve patient outcomes. A study evaluated morphology, proliferation status

and transporters' expression level in the epithelium of the remaining colon of SBS adult patients compared to controls [45]. It seems that in hyperphagic SBS patients with severe malabsorption, adaptive colonic changes include an increased absorptive surface with an unchanged proliferative/apoptotic ratio and well-preserved absorption Na⁺/H⁺ exchangers (NHE) 2, NHE3, and PepT1 transporters messenger RNA levels [45]. As mentioned before, the preservation of the colon and its associated microbiota is essential for energy salvage, in reducing the need for PN and in improving the outcome of SBS patients. Bacteriological analysis based on culture-dependent methods has found that the microbiota of SBS patients is mainly composed of Lactobacilli, but neither qualitative nor quantitative information is available regarding the other main bacterial groups [46]. Few data have been reported in pediatric SBS but have mostly shown low intestinal dysbiosis and reduced microbiota diversity [47,48].

2. Colonic hypermetabolism and D-lactic acidosis (D-LA)

Clinical manifestations such as abdominal distension, bloating and nausea—due to colonic microbiological hypermetabolism, may impair daily life and should be monitored. They are the consequences of the intestinal malabsorption leading to huge load of undigested carbohydrates reaching the colon. This condition may be worsened by hyperphagia or aggressive tube-feeding. One rare complication of colonic hypermetabolism, which is clearly different from SIBO, is D-LA.

D-LA, also referred to as D-lactate encephalopathy, is a rare neurologic syndrome that occurs in individuals with SBS or following jejuno-ileal bypass surgery [49,50]. Fortunately, this complication is very rare. Symptoms typically present after the ingestion of high-carbohydrate feedings. Neurologic symptoms include altered mental status, slurred speech and ataxia, with patients often appearing drunk. Onset of neurologic symptoms is accompanied by metabolic acidosis and elevation of D-lactate plasma concentration. L-lactate concentration, which is reflected by serum lactate concentration is normal. Thiamine deficiency should be excluded [51]. D-lactate fecal concentration may be assessed routinely [44].

Lactobacilli and other bacteria, including *Clostridium perfringens* and *Streptococcus bovis*, when present ferment unabsorbed carbohydrate to D-lactic acid, which cannot be metabolized by D-lactate dehydrogenase. These organisms may proliferate in an acidic environment that may be promoted by the metabolism of unabsorbed carbohydrates to SCFAs. Diagnosis of D-LA is suspected from clinical symptoms and may be confirmed by assessing D-lactic acid in the stools [44]. The mechanism for the neurological symptoms is unknown. They have been attributed to D-lactate, but it is unclear if this is the cause or whether other factors are responsible [44]. Treatments described in case reports have included nothing or only limited reduction of enteral intake with avoidance of "refined" carbohydrates [52] (with spontaneous resolution), oral metronidazole, neomycin, vancomycin (for 10–14 days), . Probiotics, prebiotics and synbiotics have been used but without clear efficacy [53,54].

Finally, one should consider the intestinal microbiota as a major factor for achieving intestinal adaptation and should be always respected and not be destroyed by unnecessary and/or inappropriate use of oral antibiotics worsening the so called SBS related intestinal dysbiosis [47,48].

Specific complications of the SBS-IF

1. SIBO

SIBO, characterized by the presence of excessive bacteria in the small intestine, is typically described as a malabsorptive syndrome occurring in the context of gut stasis syndromes. It

is generally accepted that continuous tube feeding (CTF) offers the advantages of optimal digestion and absorption rate [31]. However, continuous infusion changes the intestinal motility pattern by missing fasting period [55]. Significant dysmotility—impairing intestinal bacterial clearance—leads to SIBO with subsequent gram-negative sepsis. SIBO and cholestasis are common especially in patients without ICV and those having abnormal motility (e.g., intestinal atresia, gastroschisis, and NEC). Aggressive continuous ETF is often attempted for mimicking "hyperphagia" with the aim of weaning the child off PN, that is thought to be the cause of liver injury. These patients present with dilated loops of bowel containing residual non-absorbed nutrients. This strategy results in increasing SIBO that can cause mucosal inflammation and increased permeability leading to sensitization and allergy as well as bacterial translocation, sepsis and cholestasis [9] (**Fig. 2**). In addition, aggressive ETF may also result in such an overloaded gut syndrome with abdominal discomfort, intestinal distension and loss of self-regulation of intake leading to ED.

Diagnosis of SIBO remains challenging. There is hope in the application of modern molecular techniques to the study of the small intestinal microbiome, together with some innovative sampling techniques, such as real-time intestinal gas sampling, may soon allow the clinician to truly define the spectrum of SIBO [56].

Treatment of SIBO is very controversial including large spectrum antibiotics and, prebiotics or probiotics [57-60]. Repeated administration of large spectrum antibiotics may improve SIBO but lead the risk of selection of highly resistant bacteria without treating the underlying cause of SIBO. Resuming aggressive ETF and performing non –transplant surgery in reducing small intestine diameter may restore intestinal motility and decrease SIBO (see below).

2. Causes and mechanisms of IFALD in SBS-IF

Many peoples continue to talk about PN-related liver disease suggesting that PN is the cause of liver disease [10]. CLD has been shown to be more frequent in the SBS patients than in any other IF conditions [61]. Out of 175 neonates with abdominal pathology requiring surgery, the patients with SBS (n=40) suffered significantly more morbidity than the group without SBS in all categories of investigation (surgical complications, septic events, and cytokine release syndrome (CRS), PN weaning delay, liver disease, and duration of hospitalization). The case fatality rate was 37.5% in patients with SBS versus 13.3% in patients without SBS (p=0.001). Most of the deaths were caused by liver failure or sepsis and occurred within 1 year from the date of surgery. More recently, the US IF consortium reported a large cohort involving 272 infants [62]. Overall, they have a gestational age of 34 weeks and birth weight of 2.1 kg (range, 1.2–2.7 kg) and were followed up for 25.7 months (range, 11.2–40.9 months). Residual SB length in 144 patients was 41 cm (range, 25.0–65.5 cm). Diagnoses were NEC (26%), gastroschisis (16%), atresia (10%), volvulus (9%), combinations of these diagnoses (17%), aganglionosis (4%), and other single or multiple diagnoses (18%). Prescribed medications included oral antibiotics (76%), H2 blockers (69%), and proton pump inhibitors (57%). Enteral feeding approaches varied among centers; 19% of the cohort received HM. The cohort experienced 8.9 new catheter-related blood stream infections (CRBSIs) per 1,000 catheter days. The cumulative incidences for enteral autonomy, death, and ITx were 47%, 27%, and 26%, respectively. Enteral autonomy continued into the fifth year after study entry. Interestingly, Finnish pediatric surgeons reported a significant correlation between small bowel diameter ratio and the grade of cholestasis in children with short bowel syndrome (r=0.534, p=0.001), providing evidence of a direct relationship between CLD and the underlying intestinal disease [63].

Nowadays IF and SIBO should be considered as the main causes of CLD. The most appropriate wording should be IFALD [9,10,13]. It is probably the most important complication affecting children with SBS-IF on long-term PN. The prevalence of the disorder is unknown because there is no established definition of liver disease in this setting and it is unclear as to whether IFALD should be diagnosed on the basis of clinical, biological or histological criteria. Indeed, there are insufficient data on the degree and type of liver involvement in patients on long-term PN.

The main factors contributing to liver injury in these patients are recurrent CRBSIs, prematurity and low birth weight, lack of enteral feeding, disruption of entero-hepatic biliary acid cycle (proximal stoma and ileal resection), intestinal stasis and SIBO (obstruction, dysmotility, lack of ICV, over-tube feeding, etc). **Table 2** reports the IF and PN related factors causing liver injury.

It should be stressed that the most important factors leading to IFALD are those related to individual patient characteristics and, importantly, the episodes of CRBSIs or SIBO [64,65]. Factors that link infection to cholestasis are either cytokines (mainly tumor necrosis factor alpha (TNF α), interleukin (IL)-1 β , IL-6) or microbial toll-like receptor (TLR) 2 or TLR4 agonists [66]. Liver targets primarily include hepatocytes, but also extend to Küpfer cells, cholangiocytes, endothelial cells, and stellate cells. There are no direct studies of bile flow in humans given endotoxin, but there is sufficient indirect evidence to link endotoxin and endotoxin-induced cytokines, to cholestasis. During severe sepsis, including septic shock, hyperbilirubinemia is usually a central clinical finding, often out of proportion to typically mild elevations in serum transaminase. Interestingly, TNF α administered in humans has shown significant hyperbilirubinemia, further supporting a link between cytokines and cholestasis [67]. An important role in this process is played by liver inflammation caused by

Table 2. Factors causing liver disease
Patient and intestinal failure related factors
Prematurity and low birth weight
Lack of enteral feeding (total PN)
Dysruption of entero-hepatic biliary acid cycle (proximal stoma, ileal resection)
Intestinal stasis and bacterial overgrowth (obstruction, dysmotility, lack of ileo-caecal valve, over-tube
feeding)
PN related factors
Duration of PN
Recurrent catheter related sepsis
Unadapted protein energy delivery
Excessive or unadapted amino acid intake
Continuous versus cyclic infusion
Excessive glucose intake
Unappropriate use of lipid emulsion
Phytosterols
Lipoperoxidation
Excess of omega-6 FAs
Essential FA deficiency
Potential toxic components of PN
Iron
Aluminium
Chromium
Manganese
Deficiencies
Taurine
Chlorine

PN: parenteral nutrition, FA: fatty acid.

extra-hepatic infections in which microbial products brought to the liver through the blood stream, either directly or through production of cytokines, lead to alterations of bile flow. The inflammation associated with these changes may cause rapid fibrosis and eventually biliary cirrhosis with end-stage liver disease [68-72].

IFALD develops frequently at very early ages, especially in premature infants in whom liver immaturity, frequent sepsis and NEC facilitate liver inflammation and severe damages. At this young age, PN is most often administered continuously over 24 hours and CRBSI is common. High risk situations for developing liver disease are summarized in **Table 3**. The combination of those factors makes the onset of CLD likely.

3. IFALD and intravenous lipid emulsions (ILE)

Frequently cited observational studies suggested a link between ILE and liver disease [73,74]. Clayton compared the level of phytosterols in plasma of healthy subjects, patients with mild hepatic dysfunction and those with severe dysfunction who received soybean oil emulsionrich in sterols, and found a link between liver damage and phytosterols plasma levels [75]. Phytosterols contained in soybean oil have been found to be associated with liver disease progression and their exclusion from ILE may also be beneficial in children on PN [76]. Regarding the presence of tocopherol in lipid emulsions, one should emphasize that there are different preparations of tocopherol: α -tocopherol is the form with far greater antioxidant activity [77]. Polyunsaturated fatty acids (PUFAs), such as the n-3 and n-6 fatty acids (FAs), are particularly susceptible to peroxidation and oxidative damage. Oxidation of PUFAs results in the formation of oxygen free radicals, which can bind to DNA and proteins and result in cell damage and death. α -Tocopherol can scavenge free radicals from peroxidized lipids to prevent propagation of oxidative lipid damage. While soybean oil emulsions contain a high amount of γ -tocopherol (which has 25% of the antioxidant power as compared to α -tocopherol), lipids based on fish oil are rich of the most powerful antioxidant vitamin E, α -tocopherol [77]. To ensure a proper antioxidant power in lipid preparations it is advisable to add 0.5 mg of α-tocopherol per gram of PUFAs. Improvement of cholestasis depends on maintaining an appropriate protein/energy ratio in PN and on achieving cyclic rather than continuous PN infusion [78].

IFALD is a multifactorial disease in which the use of soybean oil-based ILE in PN may represent the major culprit. Several factors should be taken into consideration when choosing an ILE for parenteral use: the content in essential FAs, the ratio of ω -6/ ω -3, the PUFAs content, the amount of MCTs, the quantity of α -tocopherol and phytosterols.

The probable detrimental effect (pro-inflammatory) of ω -6 FAs on liver function is provided by studies that showed fat emulsions based on pure fish oil (containing ω -3 FAs) being successful as rescue therapy in pediatric patients with SBS affected by severe liver disease.

Table 3. High risk situations for developing liver disease

The combination of the following factors makes cholestatic liver disease likely
Premature and young infants
Necrotizing enterocolitis or gastroschisis±atresia
Protracted bowel rest/intestinal stasis
Small intestinal bacterial overgrowth/gram negative sepsis
Recurrent catheter related sepsis
Unadapted and/or continuous parenteral nutrition
Aggressive tube feeding

The infusion of exclusively ω -3 FAs ultimately changed the management of these patients since it allowed the reduction of intake of pro-inflammatory ω -6 and phytosterols while increasing the amounts of α -tocopherol, a powerful antioxidant agent [13,77,78].

The evidence gathered on the beneficial effects of fish-oil in these patients has led to its use in clinical practice. However, 2 different approaches have been developed in North America as compared to Europe. In North America, following the paper by Gura et al. [79] or Cowles et al. [80], a pure fish oil-based lipid emulsion (Omegaven[®]) has been promoted as the unique emulsion to be available on the US market. In Europe, as in many other countries, it has become early possible to use a composite lipid emulsion containing a mixture of soybean oil (30%), coconut oil (30%), olive oil (25%) and fish oil (15%) (SMOF-lipid[®]). Both ILEs contain 200 mg/L of α -tocopherol.

Some concerns have been raised on providing fish oil as the sole source of lipids over a long period of time. Pure fish oil provides less essential ω -6 FAs than that currently recommended in infants and young children [2,3]. Furthermore, Omegaven[®] (pure fish oil) can only be given at lower infusion rates compared to SMOF-lipid[®]). Omegaven[®] as unique source of ILE, may not be able to provide enough calories to sustain growth. Thus, the combination of several types of oil by mixing soybean oil (rich in ω -6 FAs), coconut oil (rich in MCTs), olive oil (rich in monounsaturated FAs) and fish oil (rich in ω -3 FAs) appears to promote better growth while limiting hepatic toxicity [81]. Randomized, double-blind, controlled trials in preterm babies stratified by body weight has analyzed a set of parameters (clinical data, laboratory data, FAs in plasma and red blood cells, plasma levels of α -tocopherol and-phospholipids) after infusion of PN with SMOF-lipid[®] or soybean oil-based emulsion [82-84]. The SMOF-lipid[®] emulsion increased the content of eicosapentaenoic acid (EPA) and docosahexaenoic acids and reduced the ω -6/ ω -3 ratio, improving also liver function tests).

In a study evaluating the long-term effects of the lipid mixture SMOF-lipid[®] vs. a soybean oil-based preparation in pediatric patients on home PN (HPN), no differences between biochemical and nutritional outcomes were recorded, but there was a clear association between the use of SMOF-lipid[®] and a significant decrease of bilirubin levels, that conversely increased in the soybean oil-based group [85].

Muhammed reported rapid and marked reductions in serum bilirubin in 17 children with cholestatic jaundice after switching from a soybean oil-based ILE to a multicomponent ILE containing a mixture of 30% soybean oil, 30% MCTs, 25% olive oil, and 15% fish oil (SMOF-lipid[®]). At 6 months, serum bilirubin declined by 99 μ mol/L in children who were switched to SMOF and increased by 79 μ mol/L in a historical cohort of children who received a soybean oil-based ILE (*p*=0.02) [86]

Finally, recent studies have emphasized the "superiority" of pure fish-oil derived lipid emulsions as a major advance for the management of patients on long-term PN. Randomized controlled trials have demonstrated the beneficial effect of SMOF-lipid[®] vs. soy-based lipid emulsion, no studies have compared SMOF-lipid[®] to Omegaven[®] in these patients. Preparations with pure fish oil have been shown to be effective in reversing cholestasis [79-81]. However, their long-term use as the sole source of lipids is debated [87,88]. Assessments of the plasma FAs profile in children on short term PN receiving 1 g/kg/day of pure fish oil-based LE, have shown a normal triene/tetraene ratio (Holman ratio) [87,88]. Authors suggest that the definition of FA essentiality should be revised since pure fish oil LE contain amounts of both arachidonic acid and EPA sufficient to cover the needs [87,88]. Those data need to be confirmed by assessing red blood cell FA profile in pediatric patients receiving long-term (>6 months) pure fish oil as the unique source of LE.

The last ESPGHAN/ESPEN guidelines make the following recommendations [89]: as part of measures to reverse IFALD in pediatric patients, a discontinuation of soy-based ILE, a reduction of other ILE dosage and/or the use of composite ILE with FO, should be considered along with the treatment and management of other risk factors (LoE 2b, RG B, strong recommendation for)

R 4.19 The use of pure FO ILE is not recommended for general use in pediatric patients but may be used for short-term rescue treatment in patients with progression to severe IFALD, based on case reports. (LoE 3e4, GPP, conditional recommendation for, strong consensus).

4. Peri-anastomotic ulcerations (PAU)

PAU is a rare but severe complication after intestinal resection and anastomosis. It is described mostly in children [90,91]. The main symptom is bleeding, leading to iron-deficiency anemia, which is life threatening. A survey reported a series of patients with PAU after intestinal resection in infancy, focusing on predictive factors, medical and surgical treatment options, and long-term outcomes [90]. Eleven patients (7 boys) with PAU after an intestinal resection and anastomosis in infancy were reported. The diagnosis of PAU was often delayed for several years. No predictive factor (including the primary disease, the length of the remnant bowel, and the loss of the ileocaecal valve) could be identified. Numerous treatment options, including antibiotics, probiotics (Saccharomyces boulardii) and anti-inflammatory drugs, proved to be ineffective to induce prolonged remission. Even after surgical resection, relapses were observed in 5/7 children. The mechanism leading to PAU remains unknown but it is likely that intestinal microbiota dysbiosis might play an important role. Another recent series reported 14 cases revealed by severe anemia, diarrhea, abdominal pain and growth failure in average 11.5 years after surgery [91]. Ulcerations were most often multiple (n=11), located on the upper part of ileocolonic anastomoses (n=12) and difficult to treat. No granulomas were seen but lymphoid follicules were frequent. In addition, either anti-Saccharomyces cerevisae antibody or anti-neutrophil cytoplasmatic antibody were positive in 4/9 tested patients and 8/11 genotyped patients exhibited a NOD2 mutation (p<0.001 when compared to French healthy controls). Contrary to previous reports with limited follow-up, no medical or surgical treatment could prevent recurrences. Because relapses may occur several years after discontinuation of PN, long-term follow-up is needed. Frequent relapses causing chronic iron-deficiency anemia might benefit in the future from fecal transplantation.

Non-transplant strategies for enhancing intestinal capacity

1. Autologous bowel reconstruction

Surgical approaches aimed at maximising GI digestive and absorptive function are crucial to the management of SBS. These include stoma closure and restoration of bowel continuity together with resection of strictures and closure of fistula. There are situations where surgical interventions aimed at reducing stasis in very dilated bowel, possibly decreasing SIBO (with its negative effects on digestion, absorption, and the liver) in the process and increasing contact time between luminal nutrients and mucosa might improve overall absorption. Indeed, these procedures aim not only to enhance the intestinal length and reduce the diameter of the distended intestinal loop with subsequent reduction of SIBO. The most common procedures are longitudinal intestinal lengthening and tapering (LILT) developed

by Bianchi [92] in Manchester, UK and serial transverse enteroplasty (STEP) developed by Kim et al. [93] and mostly used in North America (**Fig. 3A and B**).

The precise indications and the potential benefits of these procedures remain a matter of debate [94,95]. Classical conditions and indications for bowel-lengthening surgery include the presence of a large intestinal diameter (>3–4 cm) for at least 20 cm of SB and a minimum total bowel length of 40 cm.

LILT involves longitudinal splitting of the SB remnant along its mesenteric and anti-mesenteric border, ending up with 2 tubes of bowel of identical length each with their own blood supply which are then joined together [92]. The advantages of the LILT procedure (**Fig. 3A**) include the conservation of the normal orientation of the muscular fibers allowing more physiological peristaltic contraction, and the possibility to further perform a STEP procedure on the operated segments. The disadvantages are the risk of vascular complications during surgery making LILT more technically demanding as compared to the STEP procedure [92-95]. Moreover, results after STEP and re-STEP procedure are not as performant as expected [96-99].

The STEP procedure involves the use of a surgical stapler applied sequentially from alternating and opposite directions to the dilated loop, in a transverse, partially overlapping fashion creating a zigzag—like channel of approximately 2 to 2.5 cm in diameter (**Fig. 3B**). This operation has the great advantage of being simple and reproducible [93]; unlike LILT, no anastomosis is needed, and the mesenteric blood supply is not put at risk. If the bowel re-dilates, a further STEP procedure can be undertaken. Unfortunately, there are no surgical techniques that can reliably increase SB surface area, and by so doing rapidly achieve more than the background process of gut adaptation.

Plasma citrulline is a marker of SB enterocyte mass [5-7]. A 5-year follow-up cohort study after STEP confirms the efficiency of this procedure. Interestingly, both D-xylose - a marker of carbohydrate absorption and mucosal integrity - and plasma citrulline - a marker of SB enterocyte mass - increased significantly postoperatively [100]. This suggests that STEP procedure by reducing SIBO, restores small intestinal mucosa integrity and improves villous size within the first weeks following the procedure. However recent data showed no adaptive mucosal hyperplasia or muscular alterations occurred between first and repeat STEP [101]. This suggest that persistent inflammation and lacking mucosal growth may contribute to continuing bowel dysfunction in SBS children, who require repeat STEP procedure, especially after removal of the ileocecal valve. The overloaded gut syndrome may be defined as the

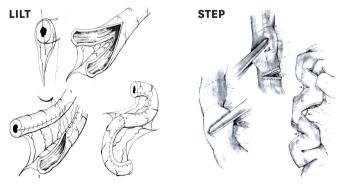

Fig. 3. Autologous bowel surgery for short bowel syndrome. The LILT procedure and the STEP procedure. LILT: longitudinal tapering and lengthening, STEP: serial transverse enteroplasty.

association of dilated intestinal loops, abdominal discomfort, SIBO, cholestasis and failure to thrive in a SBS patient who is partially or totally enterally fed. Surgical bowel-tapering with or without lengthening should be considered in such setting whatever the patient is PNdependent or not.

The management of TIA/NTIA is challenging. Extended myectomy-myotomy has been proposed as a therapeutic alternative for TIA/NTIA. We have a successful experience in around 15 patients nowadays. However, it does not allow to achieve intestinal autonomy [102], and the role of autologous intestinal reconstructive surgery (AIRS) is controversial [103]. A recent cross-sectional study concludes that AIRS may be performed in carefully selected patients [103]. It may be an effective way to enhance residual bowel absorptive function and to reduce PN requirements. AIRS and ITx are complementary surgical tools in the complex management of TIA/NTIA.

2. Hormonal therapy and other adaptive treatments

Hormonal therapy is promising in the management of infants with SBS. The role of recombinant human growth hormone (rhGH) alone or in combination with glutamine has been investigated. Inconsistent results have been reported in adults receiving rhGH, with reported side effects [104]. A few studies of rhGH alone or in combination with glutamine have been carried out in PN dependent children with SBS [105-107]. Despite some decrease in PN requirements during treatment these trials showed little benefit on body composition and mucosal absorption in the long-term [105-107].

GLP-2 is produced by the L-cells of the terminal ileum in response to luminal nutrients and has a trophic effect on the intestine, promoting absorption and adaptation [108]. GLP-2 has been shown to increase the surface area of the gut mucosa, up-regulate nutrient absorption, improve gut-barrier function, increase intestinal blood flow and decrease bone resorption [108]. Patients with low levels of GLP-2 following the resection of the terminal ileum and/or the ICV improved intestinal absorption and nutritional status after treatment with GLP-2 [109]. A 12-week, open-label study, enrolled SBS PN dependent patients aged 1-17 years [110]. It has been concluded that teduglutide (GLP-2 analogue) was well tolerated at 0.025 or 0.05 mg/kg/ day and was associated with trends toward reductions in PN requirements and advancements in enteral feeding. However, study limitations included its short-term, open-label design, small sample size and heterogeneity of both patients and management because of the multicenter study. Monocenter trials are required for addressing recommendations and extend the use of GLP-2 analog (e.g., Teduglutide Revestive®) at a dose of 0.05 mg/kg/day. Results of a more recent 24-week open-label multicenter study should be available. We are currently performing a monocenter open-label study including 25 SBS children aged >3 years receiving a daily dose 0.05 mg/kg for one year. According to the price of the treatment, more data are needed for establishing a consensus for "selecting" the best candidates for whom, permanent intestinal autonomy may be achieved while continuing GLP-2 analog administration.

Oral insulin has been shown to be beneficial in animal models and might be assessed very soon in infants and children [111]. Other relevant treatments associated with a trophic effect on the bowel mucosa such as SCFA may be beneficial in children with SBS [112]. Finally, there is also interest in the use of other trophic factors such as EGF and insulin-like growth factor-1 in children with IF and SBS [113].

Outcome of SBS and long-term growth

Mortality decreased during the last decade especially following the implementation of the so called "intestinal rehabilitation centers" (IRC) [114-119]. Multidisciplinary management, improved prevention of SIBO and sepsis by performing autologous bowel reconstruction [92-100], by preventing CRBSIs with taurolidine or ethanol lock procedures [120,121], by using the last generation of lipid emulsions [13]. As a matter of fact, the rate of ITx decreased in the mean-time [122].

Children with SBS-IF often develop oral aversions (OA) and ED. A long time ago, it was pointed by Moreno Villares et al. [123] that enteral feedings delivered by either gastrostomy or a nasogastric tube, often used in infants to provide adequate caloric and nutrient intake, may induce ED. It is important to consider the critical period involved with OF during the first months, or even the first days of life. According to the complexity of feeding children with SBS, if we are not aware of a rapid introduction of OFs they may develop poor feeding skills. Children in transition for tube to OF may display oral-motor, sensory and developmental feeding problems. There is limited research and information on which to base interventions that will preserve and develop oral motor and feeding skills. A recent review pointed physical, developmental, and social aspects of eating and mealtimes. Interdisciplinary teams are needed to effectively address these complex OF problems [124-126]. Accurate identification the underlying issues will allow healthcare providers to develop interventions to improve feeding outcomes for children with SBS. Future research should focus on evaluating the effectiveness of interventions that address each of the underlying issues. In clinical practice, the role of nurses for supporting the development and the psycho-motor coordination in diseased neonates, should be emphasized in order to prevent ED. Later in life, it is very challenging to develop healthy eating behavior in children with long lasting ED and OA who remain dependent on tube feeding. It may require very challenging tube weaning methods. A recent paper reported messy play therapy (MPT) using sensory activities to provide another meaningful avenue for learning in children by creating a fun way to experience new textures [127]. Better quality of life (QoL) and mealtimes with family were reported at median followup of 39 (24-56) months. Further studies are needed to evaluate the effectiveness of MPT and other approachs in a larger scale of patients.

Some studies have been reported, involving the long-term growth and nutrition status of children with neonatal SBS after weaning off PN [22,128-130]. Improved care of patients with SBS significantly achieved more optimal weight gain for age compared with decade 1980 [128]. However, the final genetic target size is not always achieved while some deficiencies may be evidenced [129,130]. Indeed, children with SBS are still at risk for different nutrient malabsorption even after weaning off PN for a long time. They may develop such an "overloaded gut syndrome" with failure to thrive requiring, for some, PN to be restarted. Therefore, they need long-term, regular monitoring and intensive nutritional care to prevent various nutrient deficiencies. On the other hand, long-term follow-up is mandatory, not only for growth monitoring but for assessment of micro-nutrients deficiency (e.g., zinc status in case of high stool output, liposoluble vitamins and vitamin B12 in case of ileal resection) and search for biliary lithiasis if the gallbladder was not removed.

In patients with TIA/NTIA, appropriate management strategies are not well established for this type 1 SBS. Surgery is performed as a simple jejunostomy below the ligament of Treitz with or without or short-segment longitudinal myomectomy [102,103,131]. Nutritional management includes cyclic PN (home-PN) associated with OF for reducing the risk of liver

disease and promoting oral skills [8,124-126]. Continuous attention is needed in the daily long-term management of these unstable infants and children with a permanent risk of dehydration and subsequent complications such as hypercalcemia, renal failure. Growth may be achieved as in other forms of SBS if PN is adapted especially according to the high waterelectrolytes losses.

Long-term management of SBS-IF

1. HPN

Long-term PN administration is best achieved at home. HPN, first used in the early 1980s, allows for full nutritional support of children and adults with temporary or permanent IF at home [8,132-139]. Survival of children receiving prolonged PN depends mainly on the underlying diagnosis and has increased dramatically during the last three decades; Nevertheless, complications such as CRBSIs, IFALD and loss of venous access can seriously challenge the clinical stability of patients with IF [9,140].

The expertise required to prescribe PN both at home and in the hospital usually comes from a dedicated hospital-based nutritional team who has a thorough knowledge of energy expenditure, nutrients and trace-elements requirements by age, appropriate central catheter handling, and awareness of the risk and complications of long-term PN. HPN must be tailored to the single patient and its family, always maintaining the goal of counteracting the deleterious aspects of IF. Official guidelines and position statements on central catheter handling and PN prescription have been published [141].

One of the largest cohort ever reported from a single center involves 251 children referred to the Paris-Necker IRC and discharged on HPN between January 1st, 2000 and December 31st, 2013 [8]. In this survey, 217 children (86%) had a primary digestive diseases (PDD). The mean age at HPN onset was 0.7 ± 0.3 year with a mean duration of 1.9 ± 0.4 years. The major indication for HPN was SBS (59%) secondary to midgut volvulus (16.7%), NEC (12.3%), gastroschisis (12%), extensive HD (10%) and intestinal atresia (6.4%). Other PDD were congenital enteropathies (10%), CIPOS (9.1%), and inflammatory bowel diseases (5.1%). At the end of the study period, 56% of children were weaned off HPN, 8% had ITx and 9.6% of children died - most of them had immune deficiency. The major complications of HPN were CRBSI (1.7 per 1,000 days of catheter) and IFALD, 51 children, (20% of the cohort). Children with congenital enteropathies had the highest rates of IFALD (44% of the sub-group). Children on HPN in this cohort have a shorter HPN duration to weaning, lower death rate and longer interval to catheter replacement than other studies. One of the most important advances for long-term PN dependent patients has been the onset of antiseptic catheter locking [120,121].

The European data on the long-term management of IF on HPN need to be compared with other continent, especially North America. Several papers from the US, report "IRC" including early management of IF, especially SBS in both neonatalogy and surgical wards, with the aim of the earliest PN weaning [142-145]. Some patients get severe complications and become candidates for ITx. Some others fail to be weaned off PN and are discharged on home-PN when suitable. The organization and follow-up of HPN is supposed to be shared between pediatric gastroenterology-nutrition teams and home care-giver companies according to the local facilities. Unfortunately, there is almost no report in the literature about the prevalence and results of pediatric HPN programs making a comparison with North-America management almost impossible. One of the reasons is linked to the organization and the management of IF. In France, patients suffering from IF, especially those with SBS, are managed by specialized medico-surgical departments, including pediatric surgeons and pediatric gastroenterologists-nutritionists or neonatalogy units. The decision of discharging the child on HPN and the follow-up are fully dependent on pediatric gastroenterology and nutrition teams. The French network is organized regionally. Patients are referred to the closest of the 7 reference centers for HPN.

2. IRC and multidisciplinary team

Paediatric IF is a multifaceted condition requiring the competent contributions of several medical and allied health professionals both for inpatient and outpatient care. Therefore, the formation of a multidisciplinary team is vital to achieve optimal results [114-119,142-145].

The IF team should ideally include staff specialised in surgery, gastroenterology and nutrition, a paediatric dietician and nurses experienced in central venous catheters handling and PN infusion. Special consideration should be given to the link between the hospital and the home care teams. Fostering coordination of surgical, medical, and nutritional management is vital to provide high quality, integrated care of patients with IF, thus improving remarkably the survival of these patients. The 3 most important issues in the management of children with IF include: 1) a good and early link between primary care givers and IF programs; 2) the presence in the program of both intestinal rehabilitation and ITx expertise; and 3) The participation in the network of the organisations providing HPN solutions. Collaborative strategies must be developed in order to reduce mortality and morbidity in patients with IF, especially for those who are referred for permanent IF or ITx.

ITx for SBS-IF

Although a large percentage of children with SBS-IF can survive with long-term PN, a proportion of patients eventually develop life-threatening complications such as severe septic episodes, fluid and electrolytes imbalance, loss of venous access for PN and end stage liver disease [9,140]. In these patients nutrition has failed both in the enteral and the parenteral routes. These patients are considered to have "nutritional failure" and should be referred for ITx as early as possible [9,140].

Unfortunately, relatively few advances have been achieved in the field of ITx and multivisceral transplantation in the last 10 years with no significant improvement in the long-term patient and graft survival [146]. According to the intestinal transplant registry, approximately 2,500 ITx have been carried out so far in 79 worldwide transplant centers, of whom half are alive. Among 1351 transplanted children the 5- and 10-year graft survival rate is reported as approximately 50% and 30% respectively; the 5- and 10-year patient survival rate is similar, approximately 50% and 30% respectively. In patients with a functioning graft approximately 60% have a normal function whereas 40% require partial PN or intravenous fluids [146] while QoL may improve [147]. These sobering figures mandate the adoption of all relevant strategies to avoid ITx until new protocols are available to achieve a better outcome.

There is probably a different threshold for ITx on both sides of the Atlantic Ocean. The European approach is more inclined to support long-term HPN, which is cost-effective and provides a better QoL, rather than to refer a child for ITx. Support for this view comes from Pironi et al. [148] who have performed a 3-year prospective study including both adults and children on long-term PN for IF. They compared 'non-candidates' for ITx (no indications nor contraindications), with 'candidates' who had an indication according to the USA Medicare

and Medicaid Services definitions, and a high risk of death or morbidity according to the American Society of Transplantation position paper [149,150]. The results showed that only patients with nutritional failure due to IFALD or major catheter complications had an increased risk of death on HPN, thus supporting its use as the primary treatment for IF [150]. Therefore, it was suggested that ITx should be used only as a life-saving procedure [9,151]. Although experienced transplantation centers have suggested that the role of ITx should be expanded to a pre-emptive/rehabilitative procedure applicable to all patients with irreversible IF, the recent findings have shown that HPN is the treatment of choice for IF in adults as well as in children. An early referral is essential to prevent or optimize the long-term management of IFALD. Central venous-catheter-related major complications might be indications for a pre-emptive ITx in selected patients. As a matter of fact, "nutritional failure" should be regarded mostly or even only as a clear indication to ITx [9].

Isolated liver transplantation (LTx) has been performed for IFALD in SBS-IF patients. Taha et al. [152] reported a group of children with SBS and IFALD who have the potential for adaptation in the residual bowel underwent isolated LTx. The prognosis remains poor after this procedure, 8 survivors out of 14 [152]. This procedure should be avoided by preventing IFALD. If performed, it should be exercised with extreme caution. These children need careful assessment before isolated LTx and close follow-up with an experienced multidisciplinary team to monitor nutritional outcomes and may need consideration for transplant or non-transplant surgery in the long-term.

In patients with TIA, ITx is undertaken according to the occurrence of complications (waterelectrolytes disorders, CRC, and IFALD) and/or the wish of parents for another QoL. In 12 patients with TIA, it was reported an outcome rate of 62.5% in the LITx group and 75% in the ITx group, both with half colon grafting [153]. All the surviving patients were weaned off PN, after a median of 57 days. Pull through of the colon allograft was carried out in all patients. Fecal continence is normal in all but one of the surviving children. When long-term graft tolerance is achieved, growth is normal and QoL improved [154].

CONCLUSION

IF requires specialized and individualized medical therapy that includes surgery, medical equipment, nutritional products, and standard nursing care. Intestinal rehabilitation programs provide such complex care with the goal of achieving enteral autonomy and OF with or without ITx. The treatment of permanent IF has made remarkable strides in the past decades. The establishment of multi-disciplinary intestinal rehabilitation programs at leading centers has improved the survival of children with IF while the morbidity associated with both IF and PN has significantly decreased. These programs almost all include neonatalogists, pediatric surgeons, pediatric gastroenterologists, specialized nurses, and dietitians; many also include a variety of other medical and allied medical specialists, providing integrated interdisciplinary care.

Recent advances in the knowledge of factors implicated with PN and IF complications and improvements in the medical and surgical management of SBS result in better outcomes for these patients. Isolated LTx for SBS-IF patients who have the potential of bowel adaptation should be no longer required. It is interesting to note that the most recent International

ITx registry report at the XV SB Transplant Symposium, New York, June 2017 showed early evidence of a world-wide trend of reduction in the number of pediatric ITx. This might be explained by at least the following factors:

- Provision of guidelines and training [2,3,141,155]
- Development of IRC with increasing IF expertise [114-119,142-145]
- Enlarged use of non-transplant surgery [92-103]
- Better prevention of IFALD, with fish oil-based lipid emulsions playing a role [156]
- Improved prevention of CRBSIs by using taurolidine or ethanol locks [120,121]
- Onset of hormonal treatment in SBS-IF by using GLP-2 analogs [108,110]

The combined and coordinated talents and skills of multiple types of health care practitioners have the potential to ameliorate the impact of IF and improve health outcomes and QoL.

Major efforts are needed to improve the outcome of ITx that will likely remain part of the armamentarium required to prolong the survival of children with life-threatening complications of IF. Nevertheless, the European experience has led to support a more conservative approach more inclined to HPN, limiting referrals for ITx only to children with nutritional failure [9,140,151,157].

REFERENCES

- Goulet O, Ruemmele F. Causes and management of intestinal failure in children. Gastroenterology 2006;130:S16-28.
 PUBMED | CROSSREF
- Koletzko B, Goulet O, Hunt J, Krohn K, Shamir R, et al.; Parenteral Nutrition Guidelines Working Group

 Guidelines on paediatric parenteral nutrition of the European Society of Paediatric Gastroenterology, Hepatology and Nutrition (ESPGHAN) and the European Society for Clinical Nutrition and Metabolism (ESPEN), supported by the European Society of Paediatric Research (ESPR). J Pediatr Gastroenterol Nutr 2005;41 Suppl 2:S1-87.
 - PUBMED | CROSSREF
- Mihatsch W, Shamir R, van Goudoever JB, Fewtrell M, Lapillonne A, Lohner S, et al. ESPGHAN/ESPEN/ ESPR/CSPEN guidelines on pediatric parenteral nutrition: guideline development process for the updated guidelines. Clin Nutr 2018;37:2306-8.
 PUBMED L CROSSREF
- 4. Abi Nader E, Lambe C, Talbotec C, Dong L, Pigneur B, Goulet O. A new concept to achieve optimal weight gain in malnourished infants on total parenteral nutrition. JPEN J Parenter Enteral Nutr 2018;42:78-86. PUBMED
- Crenn P, Coudray-Lucas C, Thuillier F, Cynober L, Messing B. Postabsorptive plasma citrulline concentration is a marker of absorptive enterocyte mass and intestinal failure in humans. Gastroenterology 2000;119:1496-505.
 PUBMED | CROSSREF
- Bailly-Botuha C, Colomb V, Thioulouse E, Berthe MC, Garcette K, Dubern B, et al. Plasma citrulline concentration reflects enterocyte mass in children with short bowel syndrome. Pediatr Res 2009;65:559-63.
 PUBMED | CROSSREF
- Fragkos KC, Forbes A. Citrulline as a marker of intestinal function and absorption in clinical settings: a systematic review and meta-analysis. Eur J Gastroenterol 2018;6:181-91.
 CROSSREF
- Abi Nader E, Lambe C, Talbotec C, Pigneur B, Lacaille F, Garnier-Lengliné H, et al. Outcome of home parenteral nutrition in 251 children over a 14-y period: report of a single center. Am J Clin Nutr 2016;103:1327-36.
 PUBMED | CROSSREF
- D'Antiga L, Goulet O. Intestinal failure in children: the European view. J Pediatr Gastroenterol Nutr 2013;56:118-26.
 PUBMED | CROSSREF

- Goulet O, Joly F, Corriol O, Colomb-Jung V. Some new insights in intestinal failure-associated liver disease. Curr Opin Organ Transplant 2009;14:256-61.
 PUBMED | CROSSREF
- Kaufman SS, Pehlivanova M, Fennelly EM, Rekhtman YM, Gondolesi GE, Little CA, et al. Predicting liver failure in parenteral nutrition-dependent short bowel syndrome of infancy. J Pediatr 2010;156:580-585.e1.
 PUBMED | CROSSREF
- Pichler J, Horn V, Macdonald S, Hill S. Intestinal failure-associated liver disease in hospitalised children. Arch Dis Child 2012;97:211-4.
 PUBMED L CROSSREF
- Goulet O, Lambe C. Intravenous lipid emulsions in pediatric patients with intestinal failure. Curr Opin Organ Transplant 2017;22:142-8.
 PUBMED | CROSSREF
- Velazco CS, Fullerton BS, Brazzo JA 3rd, Hong CR, Jaksic T, Barnewolt CE. Radiographic measurement of intestinal length among children with short bowel syndrome: retrospective determination remains problematic. J Pediatr Surg 2017;52:1921-4.
 PUBMED | CROSSREF
- 15. Weaver LT, Austin S, Cole TJ. Small intestinal length: a factor essential for gut adaptation. Gut 1991;32:1321-3.

PUBMED | CROSSREF

- Struijs MC, Diamond IR, de Silva N, Wales PW. Establishing norms for intestinal length in children. J Pediatr Surg 2009;44:933-8.
 PUBMED | CROSSREF
- Ricour C, Duhamel JF, Arnaud-Battandier F, Collard Y, Revillon Y, Nihoul-Fekete C. Enteral and parenteral nutrition in the short bowel syndrome in children. World J Surg 1985;9:310-5.
 PUBMED | CROSSREF
- Goulet OJ, Revillon Y, Jan D, De Potter S, Maurage C, Lortat-Jacob S, et al. Neonatal short bowel syndrome. J Pediatr 1991;119:18-23.
 PUBMED | CROSSREF
- Iacono G, Carroccio A, Montalto G, Cavataio F, Lo Cascio M, Notarbatolo A. Extreme short bowel syndrome: a case for reviewing the guidelines for predicting survival. J Pediatr Gastroenterol Nutr 1993;16:216-9.
 PUBMED I CROSSREF
- Andorsky DJ, Lund DP, Lillehei CW, Jaksic T, Dicanzio J, Richardson DS, et al. Nutritional and other postoperative management of neonates with short bowel syndrome correlates with clinical outcomes. J Pediatr 2001;139:27-33.
 PUBMED | CROSSREF
- Quirós-Tejeira RE, Ament ME, Reyen L, Herzog F, Merjanian M, Olivares-Serrano N, et al. Long-term parenteral nutritional support and intestinal adaptation in children with short bowel syndrome: a 25-year experience. J Pediatr 2004;145:157-63.
 PUBMED | CROSSREF
- Goulet O, Baglin-Gobet S, Talbotec C, Fourcade L, Colomb V, Sauvat F, et al. Outcome and long-term growth after extensive small bowel resection in the neonatal period: a survey of 87 children. Eur J Pediatr Surg 2005;15:95-101.
 PUBMED | CROSSREF
- Sala D, Chomto S, Hill S. Long-term outcomes of short bowel syndrome requiring long-term/home intravenous nutrition compared in children with gastroschisis and those with volvulus. Transplant Proc 2010;42:5-8.
 PUBMED | CROSSREF
- 24. Nusinovich Y, Revenis M, Torres C. Long-term outcomes for infants with intestinal atresia studied at Children's National Medical Center. J Pediatr Gastroenterol Nutr 2013;57:324-9.
- Belza C, Fitzgerald K, de Silva N, Avitzur Y, Steinberg K, Courtney-Martin G, et al. Predicting intestinal adaptation in pediatric intestinal failure: a retrospective cohort study. Ann Surg 2019;269:988-93.
 PUBMED | CROSSREF
- Khen-Dunlop N, Sarnacki S, Victor A, Grosos C, Menard S, Soret R, et al. Prenatal intestinal obstruction affects the myenteric plexus and causes functional bowel impairment in fetal rat experimental model of intestinal atresia. PLoS One 2013;8:e62292.
 PUBMED | CROSSREF
- Urla C, Lieber J, Obermayr F, Busch A, Schweizer R, Warmann SW, et al. Surgical treatment of children with total colonic aganglionosis: functional and metabolic long-term outcome. BMC Surg 2018;18:58.
 PUBMED | CROSSREF

- Goulet O, Olieman J, Ksiazyk J, Spolidoro J, Tibboe D, Köhler H, et al. Neonatal short bowel syndrome as a model of intestinal failure: physiological background for enteral feeding. Clin Nutr 2013;32:162-71.
 PUBMED | CROSSREF
- Parvadia JK, Keswani SG, Vaikunth S, Maldonado AR, Marwan A, Stehr W, et al. Role of VEGF in small bowel adaptation after resection: the adaptive response is angiogenesis dependent. Am J Physiol Gastrointest Liver Physiol 2007;293:G591-8.
- Helmrath MA, Shin CE, Fox JW, Erwin CR, Warner BW. Adaptation after small bowel resection is attenuated by sialoadenectomy: the role for endogenous epidermal growth factor. Surgery 1998;124:848-54.
 PUBMED | CROSSREF
- Olieman JF, Penning C, Ijsselstijn H, Escher JC, Joosten KF, Hulst JM, et al. Enteral nutrition in children with short-bowel syndrome: current evidence and recommendations for the clinician. J Am Diet Assoc 2010;110:420-6.
 PUBMED | CROSSREF
- Cabrera-Rubio R, Collado MC, Laitinen K, Salminen S, Isolauri E, Mira A. The human milk microbiome changes over lactation and is shaped by maternal weight and mode of delivery. Am J Clin Nutr 2012;96:544-51.
 PUBMED | CROSSREF
- Capriati T, Nobili V, Stronati L, Cucchiara S, Laureti F, Liguori A, et al. Enteral nutrition in pediatric intestinal failure: does initial feeding impact on intestinal adaptation? Expert Rev Gastroenterol Hepatol 2017;11:741-8.

PUBMED | CROSSREF

- Mezoff EA, Hawkins JA, Ollberding NJ, Karns R, Morrow AL, Helmrath MA. The human milk oligosaccharide 2'-fucosyllactose augments the adaptive response to extensive intestinal. Am J Physiol Gastrointest Liver Physiol 2016;310:G427-38.
 PUBMED I CROSSREF
- 35. de Boissieu D, Dupont C. Allergy to extensively hydrolyzed cow's milk proteins in infants: safety and duration of amino acid-based formula. J Pediatr 2002;141:271-3.
 PURMED L CROSSREF
- 36. Diamanti A, Fiocchi AG, Capriati T, Panetta F, Pucci N, Bellucci F, et al. Cow's milk allergy and neonatal short bowel syndrome: comorbidity or true association? Eur J Clin Nutr 2015;69:102-6.
 PUBMED | CROSSREF
- Bines J, Francis D, Hill D. Reducing parenteral requirement in children with short bowel syndrome: impact of an amino acid-based complete infant formula. J Pediatr Gastroenterol Nutr 1998;26:123-8.
 PUBMED | CROSSREF
- De Greef E, Mahler T, Janssen A, Cuypers H, Veereman-Wauters G. The influence of neocate in paediatric short bowel syndrome on PN weaning. J Nutr Metab 2010;2010:297575.
 PUBMED | CROSSREF
- Norsa L, Lambe C, Abi Abboud S, Barbot-Trystram L, Ferrari A, Talbotec C, et al.. The colon as an energy salvage organ for children with short bowel syndrome. Am J Clin Nutr 2019;109:1112-8.
 PUBMED | CROSSREF
- Tappenden KA, Thomson AB, Wild GE, McBurney MI. Short-chain fatty acid-supplemented total parenteral nutrition enhances functional adaptation to intestinal resection in rats. Gastroenterology 1997;112:792-802.
 PUBMED | CROSSREF
- Bartholome AL, Albin DM, Baker DH, Holst JJ, Tappenden KA. Supplementation of total parenteral nutrition with butyrate acutely increases structural aspects of intestinal adaptation after an 80% jejunoileal resection in neonatal piglets. JPEN J Parenter Enteral Nutr 2004;28:210-22.
 PUBMED | CROSSREF
- Reigstad CS, Salmonson CE, Rainey JF 3rd, Szurszewski JH, Linden DR, Sonnenburg JL, et al. Gut microbes promote colonic serotonin production through an effect of short-chain fatty acids on enterochromaffin cells. FASEB J 2015;29:1395-403.
 PUBMED | CROSSREF
- Koruda MJ, Rolandelli RH, Settle RG, Zimmaro DM, Rombeau JL. Effect of parenteral nutrition supplemented with short-chain fatty acids on adaptation to massive small bowel resection. Gastroenterology 1988;95:715-20.
 PUBMED | CROSSREF
- Mayeur C, Gratadoux JJ, Bridonneau C, Chegdani F, Larroque B, Kapel N, et al. Faecal D/L lactate ratio is a metabolic signature of microbiota imbalance in patients with short bowel syndrome. PLoS One 2013;8:e54335.
 PUBMED | CROSSREF

https://pghn.org

- 45. Joly F, Mayeur C, Messing B, Lavergne-Slove A, Cazals-Hatem D, Noordine ML, et al. Morphological adaptation with preserved proliferation/transporter content in the colon of patients with short bowel syndrome. Am J Physiol Gastrointest Liver Physiol 2009;297:G116-23. PUBMED | CROSSREF
- Kaneko T, Bando Y, Kurihara H, Satomi K, Nonoyama K, Matsuura N. Fecal microflora in a patient with short-bowel syndrome and identification of dominant lactobacilli. J Clin Microbiol 1997;35:3181-5.
 PUBMED
- Engstrand Lilja H, Wefer H, Nyström N, Finkel Y, Engstrand L. Intestinal dysbiosis in children with short bowel syndrome is associated with impaired outcome. Microbiome 2015;3:18.
 PUBMED | CROSSREF
- Davidovics ZH, Carter BA, Luna RA, Hollister EB, Shulman RJ, Versalovic J. The fecal microbiome in pediatric patients with short bowel syndrome. JPEN J Parenter Enteral Nutr 2016;40:1106-13.
 PUBMED
- Kadakia SC. D-lactic acidosis in a patient with jejunoileal bypass. J Clin Gastroenterol 1995;20:154-6.
 PUBMED | CROSSREF
- 50. Petersen C. D-lactic acidosis. Nutr Clin Pract 2005;20:634-45. PUBMED | CROSSREF
- Hudson M, Pocknee R, Mowat NA. D-lactic acidosis in short bowel syndrome--an examination of possible mechanisms. Q J Med 1990;74:157-63.
- Uchida H, Yamamoto H, Kisaki Y, Fujino J, Ishimaru Y, Ikeda H. D-lactic acidosis in short-bowel syndrome managed with antibiotics and probiotics. J Pediatr Surg 2004;39:634-6.
 PUBMED | CROSSREF
- Takahashi K, Terashima H, Kohno K, Ohkohchi N. A stand-alone synbiotic treatment for the prevention of D-lactic acidosis in short bowel syndrome. Int Surg 2013;98:110-3.
 PUBMED | CROSSREF
- 54. Coronado BE, Opal SM, Yoburn DC. Antibiotic-induced D-lactic acidosis. Ann Intern Med 1995;122:839-42. PUBMED | CROSSREF
- 55. Husebye E. The patterns of small bowel motility: physiology and implications in organic disease and functional disorders. Neurogastroenterol Motil 1999;11:141-61.
 PUBMED | CROSSREF
- 56. Cole CR, Frem JC, Schmotzer B, Gewirtz AT, Meddings JB, Gold BD, et al. The rate of bloodstream infection is high in infants with short bowel syndrome: relationship with small bowel bacterial overgrowth, enteral feeding, and inflammatory and immune responses. J Pediatr 2010;156:941-947.e1. PUBMED | CROSSREF
- 57. Gutierrez IM, Kang KH, Calvert CE, Johnson VM, Zurakowski D, Kamin D, et al. Risk factors for small bowel bacterial overgrowth and diagnostic yield of duodenal aspirates in children with intestinal failure: a retrospective review. J Pediatr Surg 2012;47:1150-4.
- Quigley EMM. The spectrum of small intestinal bacterial overgrowth (SIBO). Curr Gastroenterol Rep 2019;21:3.
 PUBMED | CROSSREF
- Triantafyllou K, Sioulas AD, Giamarellos-Bourboulis EJ. Rifaximin: the revolutionary antibiotic approach for irritable bowel syndrome. Mini Rev Med Chem 2015;16:186-92.
 PUBMED | CROSSREF
- 60. Rosania R, Giorgio F, Principi M, Amoruso A, Monno R, Di Leo A, et al. Effect of probiotic or prebiotic supplementation on antibiotic therapy in the small intestinal bacterial overgrowth: a comparative evaluation. Curr Clin Pharmacol 2013;8:169-72.
 PUBMED | CROSSREF
- Wales PW, de Silva N, Kim JH, Lecce L, Sandhu A, Moore AM. Neonatal short bowel syndrome: a cohort study. J Pediatr Surg 2005;40:755-62.
 PUBMED | CROSSREF
- Squires RH, Duggan C, Teitelbaum DH, Wales PW, Balint J, Venick R, et al. Natural history of pediatric intestinal failure: initial report from the pediatric intestinal failure consortium. J Pediatr 2012;161:723-728.e2.
 PUBMED | CROSSREF
- Hukkinen M, Mutanen A, Pakarinen MP. Small bowel dilation in children with short bowel syndrome is associated with mucosal damage, bowel-derived bloodstream infections, and hepatic injury. Surgery 2017;162:670-9.
 PUBMED | CROSSREF

- 64. Willis TC, Carter BA, Rogers SP, Hawthorne KM, Hicks PD, Abrams SA. High rates of mortality and morbidity occur in infants with parenteral nutrition-associated cholestasis. JPEN J Parenter Enteral Nutr 2010;34:32-7.
 PUBMED | CROSSREF
- Hukkinen M, Kivisaari R, Merras-Salmio L, Koivusalo A, Pakarinen MP Small bowel dilatation predicts prolonged parenteral nutrition and decreased survival in pediatric short bowel syndrome. Ann Surg 2017;266:369-75.
 PUBMED | CROSSREF
- 66. Moseley RH. Sepsis and cholestasis. Clin Liver Dis 2004;8:83-94. PUBMED | CROSSREF
- Jones A, Selby PJ, Viner C, Hobbs S, Gore ME, McElwain TJ. Tumour necrosis factor, cholestatic jaundice, and chronic liver disease. Gut 1990;31:938-9.
 PUBMED | CROSSREF
- Geier A, Fickert P, Trauner M. Mechanisms of disease: mechanisms and clinical implications of cholestasis in sepsis. Nat Clin Pract Gastroenterol Hepatol 2006;3:574-85.
 PUBMED | CROSSREF
- Hermans D, Talbotec C, Lacaille F, Goulet O, Ricour C, Colomb V. Early central catheter infections may contribute to hepatic fibrosis in children receiving long-term parenteral nutrition. J Pediatr Gastroenterol Nutr 2007;44:459-63.
 PUBMED | CROSSREF
- Wagner M, Zollner G, Trauner M. New molecular insights into the mechanisms of cholestasis. J Hepatol 2009;51:565-80.
 PUBMED | CROSSREF
- El Kasmi KC, Anderson AL, Devereaux MW, Fillon SA, Harris JK, Lovell MA, et al. Toll-like receptor 4-dependent Kupffer cell activation and liver injury in a novel mouse model of parenteral nutrition and intestinal injury. Hepatology 2012;55:1518-28.
 PUBMED | CROSSREF
- McKenna S, Gossling M, Bugarini A, Hill E, Anderson AL, Rancourt RC, et al. Endotoxemia induces IκBβ/ NF-κB-dependent endothelin-1 expression in hepatic macrophages. J Immunol 2015;195:3866-79.
 PUBMED | CROSSREF
- 73. Colomb V, Jobert-Giraud A, Lacaille F, Goulet O, Fournet JC, Ricour C. Role of lipid emulsions in cholestasis associated with long-term parenteral nutrition in children. JPEN J Parenter Enteral Nutr 2000;24:345-50.
 PUBMED | CROSSREF
- 74. Cavicchi M, Beau P, Crenn P, Degott C, Messing B. Prevalence of liver disease and contributing factors in patients receiving home parenteral nutrition for permanent intestinal failure. Ann Intern Med 2000;132:525-32.
 PUBMED | CROSSREF
- Clayton PT, Whitfield P, Iyer K. The role of phytosterols in the pathogenesis of liver complications of pediatric parenteral nutrition. Nutrition 1998;14:158-64.
- 76. Forchielli ML, Bersani G, Tala S, Grossi G, Puggioli C, Masi M. The spectrum of plant and animal sterols in different oil-derived intravenous emulsions. Lipids 2010;45:63-71.
 PUBMED | CROSSREF
- Wanten G, Beunk J, Naber A, Swinkels D. Tocopherol isoforms in parenteral lipid emulsions and neutrophil activation. Clin Nutr 2002;21:417-22.
 PUBMED | CROSSREF
- Linseisen J, Hoffmann J, Lienhard S, Jauch KW, Wolfram G. Antioxidant status of surgical patients receiving TPN with an omega-3-fatty acid-containing lipid emulsion supplemented with alphatocopherol. Clin Nutr 2000;19:177-84.
 PUBMED | CROSSREF
- 79. Gura KM, Duggan CP, Collier SB, Jennings RW, Folkman J, Bistrian BR, et al. Reversal of parenteral nutrition-associated liver disease in two infants with short bowel syndrome using parenteral fish oil: implications for future management. Pediatrics 2006;118:e197-201. PUBMED | CROSSREF
- Cowles RA, Ventura KA, Martinez M, Lobritto SJ, Harren PA, Brodlie S, et al. Reversal of intestinal failureassociated liver disease in infants and children on parenteral nutrition: experience with 93 patients at a referral center for intestinal rehabilitation. J Pediatr Surg 2010;45:84-7.
 PUBMED | CROSSREF

- Nandivada P, Fell GL, Gura KM, Puder M. Lipid emulsions in the treatment and prevention of parenteral nutrition-associated liver disease in infants and children. Am J Clin Nutr 2016;103:629S-634S.
 PUBMED | CROSSREF
- Rayyan M, Devlieger H, Jochum F, Allegaert K. Short-term use of parenteral nutrition with a lipid emulsion containing a mixture of soybean oil, olive oil, medium-chain triglycerides, and fish oil: a randomized double-blind study in preterm infants. JPEN J Parenter Enteral Nutr 2012;36:81S-94S.
 PUBMED | CROSSREF
- 83. Tomsits E, Pataki M, Tölgyesi A, Fekete G, Rischak K, Szollár L, et al. Safety and efficacy of a lipid emulsion containing a mixture of soybean oil, medium-chain triglycerides, olive oil, and fish oil: a randomised, double-blind clinical trial in premature infants requiring parenteral nutrition. J Pediatr Gastroenterol Nutr 2010;51:514-21. PUBMED | CROSSREF
- Deshpande G, Simmer K, Deshmukh M, Mori TA, Croft KD, Kristensen J. Fish oil (SMOFlipid) and olive oil lipid (Clinoleic) in very preterm neonates. J Pediatr Gastroenterol Nutr 2014;58:177-82.
 PUBMED | CROSSREF
- Goulet O, Antébi H, Wolf C, Talbotec C, Alcindor LG, Corriol O, et al. A new intravenous fat emulsion containing soybean oil, medium-chain triglycerides, olive oil, and fish oil: a single-center, double-blind randomized study on efficacy and safety in pediatric patients receiving home parenteral nutrition. JPEN J Parenter Enteral Nutr 2010;34:485-95.
- Muhammed R, Bremner R, Protheroe S, Johnson T, Holden C, Murphy MS. Resolution of parenteral nutrition-associated jaundice on changing from a soybean oil emulsion to a complex mixed-lipid emulsion. J Pediatr Gastroenterol Nutr 2012;54:797-802.
 PUBMED | CROSSREF
- Anez-Bustillos L, Dao DT, Fell GL, Baker MA, Gura KM, Bistrian BR, et al. Redefining essential fatty acids in the era of novel intravenous lipid emulsions. Clin Nutr 2018;37:784-9.
 PUBMED | CROSSREF
- Baker MA, Mitchell PD, O'Loughlin AA, Potemkin AK, Anez-Bustillos L, Dao DT, et al. Characterization of fatty acid profiles in infants with intestinal failure-associated liver disease. JPEN J Parenter Enteral Nutr 2018;42:71-7.
- Lapillonne A, Fidler Mis N, Goulet O, van den Akker CHP, Wu J, Koletzko B, et al. ESPGHAN/ESPEN/ ESPR/CSPEN guidelines on pediatric parenteral nutrition: lipids. Clin Nutr 2018;37:2324-36.
 PUBMED | CROSSREF
- Charbit-Henrion F, Chardot C, Ruemmele F, Talbotec C, Morali A, Goulet O, et al. Anastomotic ulcerations after intestinal resection in infancy. J Pediatr Gastroenterol Nutr 2014;59:531-6.
 PUBMED | CROSSREF
- Frémond ML, Viala J, Tréton X, Roy M, Berrebi D, Gottrand F, et al. Digestive perianastomotic ulcerations and Crohn's disease. J Crohns Colitis 2014;8:1624-31.
- Bianchi A. Intestinal loop lengthening--a technique for increasing small intestinal length. J Pediatr Surg 1980;15:145-51.
 PUBMED | CROSSREF
- Kim HB, Lee PW, Garza J, Duggan C, Fauza D, Jaksic T. Serial transverse enteroplasty for short bowel syndrome: a case report. J Pediatr Surg 2003;38:881-5.
 PUBMED | CROSSREF
- Sudan D, Thompson J, Botha J, Grant W, Antonson D, Raynor S, et al. Comparison of intestinal lengthening procedures for patients with short bowel syndrome. Ann Surg 2007;246:593-601.
 PUBMED | CROSSREF
- 95. Bianchi A, Morabito A. The dilated bowel: a liability and an asset. Semin Pediatr Surg 2009;18:249-57. PUBMED | CROSSREF
- 96. Modi BP, Javid PJ, Jaksic T, Piper H, Langer M, Duggan C, et al. First report of the international serial transverse enteroplasty data registry: indications, efficacy, and complications. J Am Coll Surg 2007;204:365-71.
 PUBMED | CROSSREF
- 97. Thompson J, Sudan D. Intestinal lengthening for short bowel syndrome. Adv Surg 2008;42:49-61. PUBMED | CROSSREF
- Ramos-Gonzalez G, Kim HB. Autologous intestinal reconstruction surgery. Semin Pediatr Surg 2018;27:261-6.
 PUBMED | CROSSREF

- 99. Barrett M, Demehri FR, Ives GC, Schaedig K, Arnold MA, Teitelbaum DH. Taking a STEP back: assessing the outcomes of multiple STEP procedures. J Pediatr Surg 2017;52:69-73. PUBMED L CROSSREF
- 100. Oliveira C, de Silva N, Wales PW. Five-year outcomes after serial transverse enteroplasty in children with short bowel syndrome. J Pediatr Surg 2012;47:931-7.
 PUBMED | CROSSREF
- 101. Mutanen A, Barrett M, Feng Y, Lohi J, Rabah R, Teitelbaum DH, et al. Short bowel mucosal morphology, proliferation and inflammation at first and repeat STEP procedures. J Pediatr Surg 2019;54:511-6.
 PUBMED | CROSSREF
- 102. Ziegler MM, Royal RE, Brandt J, Drasnin J, Martin LW. Extended myectomy-myotomy. A therapeutic alternative for total intestinal aganglionosis. Ann Surg 1993;218:504-9.
 PUBMED | CROSSREF
- 103. Fusaro F, Morini F, Mutanen A, De Angelis P, Tambucci R, Capriati T, et al. Autologous intestinal reconstructive surgery in the management of total intestinal aganglionosis. J Pediatr Gastroenterol Nutr 2019;68:635-41.
 PUBMED | CROSSREF
- 104. Matarese LE, Abu-Elmagd K. Somatropin for the treatment of short bowel syndrome in adults. Expert Opin Pharmacother 2005;6:1741-50.
 PUBMED | CROSSREF
- 105. Goulet O, Dabbas-Tyan M, Talbotec C, Kapel N, Rosilio M, Souberbielle JC, et al. Effect of recombinant human growth hormone on intestinal absorption and body composition in children with short bowel syndrome. JPEN J Parenter Enteral Nutr 2010;34:513-20.
 PUBMED | CROSSREF
- 106. Peretti N, Loras-Duclaux I, Kassai B, Restier-Miron L, Guimber D, Gottrand F, et al. Growth hormone to improve short bowel syndrome intestinal autonomy: a pediatric randomized open-label clinical trial. JPEN J Parenter Enteral Nutr 2011;35:723-31.
 PURMED L CROSSREE
- 107. Wales PW, Nasr A, de Silva N, Yamada J. Human growth hormone and glutamine for patients with short bowel syndrome. Cochrane Database Syst Rev 2010:CD006321.
 PURMED
- 108. Jeppesen PB. Gut hormones in the treatment of short-bowel syndrome and intestinal failure. Curr Opin Endocrinol Diabetes Obes 2015;22:14-20.
 PUBMED | CROSSREF
- 109. Wilhelm SM, Lipari M, Kulik JK, Kale-Pradhan PB. Teduglutide for the treatment of short bowel syndrome. Ann Pharmacother 2014;48:1209-13.
 PUBMED | CROSSREF
- 110. Carter BA, Cohran VC, Cole CR, Corkins MR, Dimmitt RA, Duggan C, et al. Outcomes from a 12-week, open-label, multicenter clinical trial of teduglutide in pediatric short bowel syndrome. J Pediatr 2017;181:102-111.e5.
 PUBMED | CROSSREF
- 111. Ben Lulu S, Coran AG, Shehadeh N, Shamir R, Mogilner JG, Sukhotnik I. Oral insulin stimulates intestinal epithelial cell turnover following massive small bowel resection in a rat and a cell culture model. Pediatr Surg Int 2012;28:179-87.
 PUBMED | CROSSREF
- 112. Hamer HM, Jonkers DM, Bast A, Vanhoutvin SA, Fischer MA, Kodde A, et al. Butyrate modulates oxidative stress in the colonic mucosa of healthy humans. Clin Nutr 2009;28:88-93.
 PUBMED | CROSSREF
- 113. McMellen ME, Wakeman D, Longshore SW, McDuffie LA, Warner BW. Growth factors: possible roles for clinical management of the short bowel syndrome. Semin Pediatr Surg 2010;19:35-43.
 PUBMED | CROSSREF
- 114. Spencer AU, Neaga A, West B, Safran J, Brown P, Btaiche I, et al. Pediatric short bowel syndrome: redefining predictors of success. Ann Surg 2005;242:403-9.
 PUBMED
- 115. Nucci A, Burns RC, Armah T, Lowery K, Yaworski JA, Strohm S, et al. Interdisciplinary management of pediatric intestinal failure: a 10-year review of rehabilitation and transplantation. J Gastrointest Surg 2008;12:429-35.
 PUBMED | CROSSREF
- 116. Sigalet D, Boctor D, Robertson M, Lam V, Brindle M, Sarkhosh K, et al. Improved outcomes in paediatric intestinal failure with aggressive prevention of liver disease. Eur J Pediatr Surg 2009;19:348-53. PUBMED | CROSSREF

 Fullerton BS, Hong CR, Jaksic T. Long-term outcomes of pediatric intestinal failure. Semin Pediatr Surg 2017;26:328-35.

PUBMED | CROSSREF

- 118. Merritt RJ, Cohran V, Raphael BP, Sentongo T, Volpert D, Warner BW, et al. Intestinal rehabilitation programs in the management of pediatric intestinal failure and short bowel syndrome. J Pediatr Gastroenterol Nutr 2017;65:588-96.
 PUBMED | CROSSREF
- 119. Totonelli G, Tambucci R, Boscarelli A, Hermans D, Dall'Oglio L, Diamanti A, et al. Pediatric intestinal rehabilitation and transplantation registry: initial report from a European Collaborative Registry. Eur J Pediatr Surg 2018;28:75-80.
 PUBMED | CROSSREF
- 120. Lambe C, Poisson C, Talbotec C, Goulet O. Strategies to reduce catheter-related bloodstream infections in pediatric patients receiving home parenteral nutrition: the efficacy of taurolidine-citrate prophylacticlocking. JPEN J Parenter Enteral Nutr 2018;42:1017-25.
 PUBMED | CROSSREF
- 121. Kawano T, Kaji T, Onishi S, Yamada K, Yamada W, Nakame K, et al. Efficacy of ethanol locks to reduce the incidence of catheter-related bloodstream infections for home parenteral nutrition pediatric patients: comparison of therapeutic treatment with prophylactic treatment. Pediatr Surg Int 2016;32:863-7.
 PUBMED | CROSSREF
- 122. Smith JM, Weaver T, Skeans MA, Horslen SP, Harper AM, Snyder JJ, et al. OPTN/SRTR 2016 annual data report: intestine. Am J Transplant 2018;18 Suppl 1:254-90.
 PUBMED | CROSSREF
- 123. Moreno Villares J, Galiano Segovia MJ, Marín Ferrer M. Changes in feeding behavior of patients who had received enteral nutrition during the 1st year of life. Nutr Hosp 1998;13:90-4.
 PURMED
- 124. Krom H, de Winter JP, Kindermann A. Development, prevention, and treatment of feeding tube dependency. Eur J Pediatr 2017;176:683-8.
 PUBMED | CROSSREF
- 125. Wilken M, Cremer V, Berry J, Bartmann P. Rapid home-based weaning of small children with feeding tube dependency: positive effects on feeding behaviour without deceleration of growth. Arch Dis Child 2013;98:856-61.
 PUBMED | CROSSREF
- 126. Hopkins J, Cermak SA, Merritt RJ. Oral feeding difficulties in children with short bowel syndrome: a narrative review. Nutr Clin Pract 2017:884533617707493.
- 127. Chiatto F, Coletta R, Aversano A, Warburton T, Forsythe L, Morabito A. Messy play therapy in the treatment of food aversion in a patient with intestinal failure: our experience. JPEN J Parenter Enteral Nutr 2019;43:412-8.
 PUBMED
- 128. Leonberg BL, Chuang E, Eicher P, Tershakovec AM, Leonard L, Stallings VA. Long-term growth and development in children after home parental nutrition. J Pediatr 1998;132:461-6.
 PUBMED | CROSSREF
- 129. Olieman JF, Tibboel D, Penning C. Growth and nutritional aspects of infantile short bowel syndrome for the past 2 decades. J Pediatr Surg 2008;43:2061-9.
 PUBMED | CROSSREF
- 130. Wu J, Tang Q, Feng Y, Huang J, Tao Y, Wang Y, et al. Nutrition assessment in children with short bowel syndrome weaned off parenteral nutrition: a long-term follow-up study. J Pediatr Surg 2007;42:1372-6. PUBMED | CROSSREF
- Kimura O, Ono S, Furukawa T, Higuchi K, Deguchi E, Iwai N. Management strategies for infants with total intestinal aganglionosis. J Pediatr Surg 2009;44:1564-7.
 PUBMED I CROSSREF
- Colomb V, Dabbas-Tyan M, Taupin P, Talbotec C, Révillon Y, Jan D, et al. Long-term outcome of children receiving home parenteral nutrition: a 20-year single-center experience in 302 patients. J Pediatr Gastroenterol Nutr 2007;44:347-53.
 PUBMED | CROSSREF
- 133. Gandullia P, Lugani F, Costabello L, Arrigo S, Calvi A, Castellano E, et al. Long-term home parenteral nutrition in children with chronic intestinal failure: a 15-year experience at a single Italian centre. Dig Liver Dis 2011;43:28-33.
 PUBMED | CROSSREF

- 134. Pironi L, Joly F, Forbes A, Colomb V, Lyszkowska M, Baxter J, et al. Long-term follow-up of patients on home parenteral nutrition in Europe: implications for intestinal transplantation. Gut 2011;60:17-25. PUBMED | CROSSREF
- 135. Wiskin AE, Cole C, Owens DR, Morgan M, Burge DM, Beattie RM. Ten-year experience of home parenteral nutrition in a single centre. Acta Paediatr 2012;101:524-7.
 PUBMED | CROSSREF
- 136. Lezo A, Capriati T, Spagnuolo MI, Lacitignola L, Goreva I, Di Leo G, et al. Paediatric home artificial nutrition in Italy: report from 2016 survey on behalf of artificial nutrition network of Italian Society for Gastroenterology, Hepatology and Nutrition (SIGENP). Nutrients 2018;10:E1311.
 PUBMED | CROSSREF
- Barclay AR, Henderson P, Gowen H, Puntis J; BIFS collaborators. The continued rise of paediatric home parenteral nutrition use: implications for service and the improvement of longitudinal data collection. Clin Nutr 2015;34:1128-32.
- Petit LM, Girard D, Ganousse-Mazeron S, Talbotec C, Pigneur B, Elie C, et al. Weaning off prognosis factors of home parenteral nutrition for children with primary digestive disease. J Pediatr Gastroenterol Nutr 2016;62:462-8.
 PUBMED
- 139. Diamanti A, Conforti A, Panetta F, Torre G, Candusso M, Bagolan P, et al. Long-term outcome of home parenteral nutrition in patients with ultra-short bowel syndrome. J Pediatr Gastroenterol Nutr 2014;58:438-42.
 PUBMED | CROSSREF
- 140. Ganousse-Mazeron S, Lacaille F, Colomb-Jung V, Talbotec C, Ruemmele F, Sauvat F, et al. Assessment and outcome of children with intestinal failure referred for intestinal transplantation. Clin Nutr 2015;34:428-35. PUBMED | CROSSREF
- 141. Hill S, Ksiazyk J, Prell C, Tabbers M, Braegger C, Bronsky J, et al. ESPGHAN/ESPEN/ESPR/CSPEN guidelines on pediatric parenteral nutrition: home parenteral nutrition. Clin Nutr 2018;37:2401-8. PUBMED | CROSSREF
- 142. Sudan D, DiBaise J, Torres C, Thompson J, Raynor S, Gilroy R, et al. A multidisciplinary approach to the treatment of intestinal failure. J Gastrointest Surg 2005;9:165-76.
- 143. Torres C, Sudan D, Vanderhoof J, Grant W, Botha J, Raynor S, et al. Role of an intestinal rehabilitation program in the treatment of advanced intestinal failure. J Pediatr Gastroenterol Nutr 2007;45:204-12. PUBMED | CROSSREF
- 144. Beath S, Pironi L, Gabe S, Horslen S, Sudan D, Mazeriegos G, et al. Collaborative strategies to reduce mortality and morbidity in patients with chronic intestinal failure including those who are referred for small bowel transplantation. Transplantation 2008;85:1378-84.
 PUBMED | CROSSREF
- 145. Javid PJ, Malone FR, Reyes J, Healey PJ, Horslen SP. The experience of a regional pediatric intestinal failure program: successful outcomes from intestinal rehabilitation. Am J Surg 2010;199:676-9. PUBMED | CROSSREF
- 146. Grant D, Abu-Elmagd K, Mazariegos G, Vianna R, Langnas A, Mangus R, et al. Intestinal transplant registry report: global activity and trends. Am J Transplant 2015;15:210-9.
 PUBMED | CROSSREF
- 147. Norsa L, Gupte G, Ramos Boluda E, Joly F, Corcos O, Pirenne J, et al. Life of patients 10 years after a successful pediatric intestinal transplantation in Europe. Am J Transplant 2018;18:1489-93.
 PUBMED | CROSSREF
- 148. Pironi L, Forbes A, Joly F, Colomb V, Lyszkowska M, Van Gossum A, et al. Survival of patients identified as candidates for intestinal transplantation: a 3-year prospective follow-up. Gastroenterology 2008;135:61-71. PUBMED | CROSSREF
- 149. Pironi L, Hébuterne X, Van Gossum A, Messing B, Lyszkowska M, Colomb V, et al. Candidates for intestinal transplantation: a multicenter survey in Europe. Am J Gastroenterol 2006;101:1633-43. PUBMED | CROSSREF
- 150. Pironi L, Goulet O, Buchman A, Messing B, Gabe S, Candusso M, et al. Outcome on home parenteral nutrition for benign intestinal failure: a review of the literature and benchmarking with the European prospective survey of ESPEN. Clin Nutr 2012;31:831-45.
 PUBMED I CROSSREF
- 151. Norsa L, Artru S, Lambe C, Talbotec C, Pigneur B, Ruemmele F, et al. Long term outcomes of intestinal rehabilitation in children with neonatal very short bowel syndrome: parenteral nutrition or intestinal transplantation. Clin Nutr 2019;38:926-33.

- 152. Taha AM, Sharif K, Johnson T, Clarke S, Murphy MS, Gupte GL. Long-term outcomes of isolated liver transplantation for short bowel syndrome and intestinal failure-associated liver disease. J Pediatr Gastroenterol Nutr 2012;54:547-51.
 PUBMED | CROSSREF
- 153. Sauvat F, Grimaldi C, Lacaille F, Ruemmele F, Dupic L, Bourdaud N, et al. Intestinal transplantation for total intestinal aganglionosis: a series of 12 consecutive children. J Pediatr Surg 2008;43:1833-8.
 PUBMED | CROSSREF
- 154. Lacaille F, Irtan S, Dupic L, Talbotec C, Lesage F, Colomb V, et al. Twenty-eight years of intestinal transplantation in Paris: experience of the oldest European center. Transpl Int 2017;30:178-86.
 PUBMED | CROSSREF
- 155. Marschall J, Mermel LA, Fakih M, Hadaway L, Kallen A, O'Grady NP, et al. Strategies to prevent central line-associated bloodstream infections in acute care hospitals: 2014 update. Infect Control Hosp Epidemiol 2014;35:753-71.
 PUBMED | CROSSREF
- 156. Goulet OJ. Intestinal failure-associated liver disease and the use of fish oil-based lipid emulsions. World Rev Nutr Diet 2015;112:90-114.

PUBMED | CROSSREF

 157. Abu-Elmagd K. The concept of gut rehabilitation and the future of visceral transplantation. Nat Rev Gastroenterol Hepatol 2015;12:108-20.
 PUBMED | CROSSREF