

Is treatment with platelet-rich fibrin better than zinc oxide eugenol in cases of established dry socket for controlling pain, reducing inflammation, and improving wound healing?

Sam Paul¹, Rupshikha Choudhury², Nandini Kumari³, Sanjay Rastogi⁴,*,

Ashish Sharma⁴, Vikas Singh⁵, Shyamalendu Laskar⁴, Tushar Dubey⁴

¹Department of Orthodontics and Dentofacial Orthopaedics, Educare Institute of Dental Sciences, Malappuram, ²Department of Oral and Maxillofacial Surgery, Regional Dental College, Guwahati, ³Faculty of Dental Sciences, Trauma Centre, Banaras Hindu University, Varanasi, ⁴Department of Oral and Maxillofacial Surgery, Kothiwal Dental College and Research Centre (KDCRC), Moradabad, ⁵Department of Public Health Dentistry, Teerthanker Mahaveer Dental College and Research Centre (TMDCRC), Moradabad, India

Abstract (J Korean Assoc Oral Maxillofac Surg 2019;45:76-82)

Objectives: To appraise the effectiveness of platelet-rich fibrin (PRF) in the management of established dry socket in terms of pain, inflammation, and wound healing.

Materials and Methods: Two hundred patients with established alveolar osteitis were studied to determine the efficacy of PRF and zinc oxide eugenol (ZOE) for pain control, inflammation reduction, and wound healing. Patients were randomly allocated to Group A (PRF) or Group B (ZOE). Patients were examined on the 1st, 3rd, 7th, and 14th postoperative day and evaluated for pain using visual analogue scale scores, inflammation with a gingival index score, and wound healing through a determination of the number of bony walls exposed.

Results: Group A showed better results in terms of pain remission, control of inflammation, and wound healing compared to Group B. Results between groups were statistically significant (*P*<0.05).

Conclusion: PRF is a better alternative than ZOE for the effective management of alveolar osteitis.

Key words: Dry socket, Pain, Platelet-rich fibrin, Wound healing

[paper submitted 2018. 2. 20 / revised 2018. 4. 16, / accepted 2018. 4. 21]

I. Introduction

Alveolar osteitis, also known as dry socket, is a condition that causes severe pain and impedes the normal healing process of extraction sockets. This condition usually begins 1 to 3 days after tooth extraction and is responsible for a

Sanjay Rastogi

*Current affiliation: Department of Oral and Maxillofacial Surgery, Mithila Minority Dental College and Hospital (MMDCH), House No. Z-23, Ashiyana Phase 2, Moradabad 244001, India TEL: +91-8279947254 FAX: +91-8439783274 E-mail: docos79@gmail.com ORCID: https://orcid.org/0000-0001-8573-3075 sufferer's frequent visits to a dental hospital¹. Although first described by Crawford² in 1896, reports on dry socket can also be found in more contemporary literature^{3,4}. This condition was defined by Blum⁵ as the presence of "postoperative pain in and around the site, which increases in severity at any time between 1 and 3 days after the extraction, accompanied by a partially or totally disintegrated blood clot within the alveolar socket, with or without halitosis." The incidence rate of alveolar osteitis after dental extractions ranges between 1% and $30\%^4$, and is commonly associated with mandibular third molar extraction. The condition more commonly affects females and those over 30 years of age⁶⁻⁸. Signs and symptoms of dry socket include severe, throbbing pain associated with an extraction socket that is devoid of a blood clot and/ or contains bone exposed to the oral cavity^{9,10} as well as foul taste in the mouth, halitosis, and edematous gingiva with local lymphadenopathy^{1,5}.

Dry socket is of great concern to dentists worldwide. Vari-

Department of Oral and Maxillofacial Surgery, Kothiwal Dental College and Research Centre (KDCRC), Moradabad, India

[©] This is an open-access article distributed under the terms of the Creative Commons Attribution Non-Commercial License (http://creativecommons.org/ licenses/by-nc/4.0/), which permits unrestricted non-commercial use, distribution, and reproduction in any medium, provided the original work is properly cited.

Copyright © 2019 The Korean Association of Oral and Maxillofacial Surgeons. All rights reserved.

ous etiologies have been described in the contemporary literature^{7,11-14} regarding management and prevention of this condition^{4,15-17}.

Choukroun et al.¹⁸ first developed platelet-rich fibrin (PRF), a second-generation platelet concentrate, in 2006. PRF is a fibrin matrix in which platelet cytokines, growth factors, and cells are entrapped and discharged over time and act as resorbable membrane. Unlike platelet-rich plasma (PRP), it does not require anticoagulant or bovine thrombin¹⁸⁻²². Although recent literature described the experimental use of PRP and platelet-rich growth factors in tooth extraction sockets, specific information regarding the role of PRF in the healing of the extraction socket is limited²³.

This study was undertaken to assess the potency of PRF in the management of alveolar osteitis and to compare results with those from a traditional zinc oxide eugenol (ZOE) dressing. To do so, we compared PRF (Group A) and ZOE (Group B) in terms of improving pain control, inflammation, and wound healing in cases of established dry socket. The investigators put forward a null hypothesis that no significant difference exists between groups.

II. Materials and Methods

The examiners conducted a randomized, controlled clinical trial that was approved by the Institutional Ethics and Review Board of Kothiwal Dental College and Research Centre (No. KDCRC/IERB/11/2016/35), and which followed benchmarks established by the Declaration of Helsinki. Subjects with no systemic problems, who satisfied the incorporating guidelines, were included in the study. The study population included subjects that sought assessment and management of dry socket from August 2014 to December 2017.

A total of two hundred patients representing both sexes ranging in age from 18 to 40 years were included in the

Table 1. Preoperative evaluation criteria

	Pain	Degree of inflammation	Exposed bone
Method	VAS	Clinical assessment	No. of socket walls exposed
Score	1-10	1: mild 2: moderate 3: severe	 1: one wall 2: two walls 3: three walls 4: four walls

(VAS: visual analogue scale)

Sam Paul et al: Is treatment with platelet-rich fibrin better than zinc oxide eugenol in cases of established dry socket for controlling pain, reducing inflammation, and improving wound healing? J Korean Assoc Oral Maxillofac Surg 2019 study. These patients reported to the Department of Oral and Maxillofacial Surgery on the 3rd to 5th day after extraction of both maxillary and mandibular molars, and complained of severe throbbing pain that was not relieved with medication, halitosis, and had a socket devoid of clot. Exclusion criteria included females who were either pregnant or lactating and anyone with a treatment history of dry socket in the form of antibiotics, anti-inflammatory therapy, or intra-socket medications. Patients that did not provide informed consent and individuals with systemic illnesses or weakened immunity were also excluded.

A diagnostic work-up was performed for all patients, which included both a clinical examination and a radiographic presentation. Standard lab investigations were conducted for all 200 participants who provided consent for the procedure. Patient randomization occurred on the subject level using the slot method and was performed irrespective of age and sex. G*power software was used to calculate sample size, a 5% level of precision, 95% confidence level and 80% power of the study. A digitally produced random number was arranged by a specialist with no clinical contribution to the trial. All subjects were numbered from 1 to 200, assigned an order number (using the random number list) and treated during scheduled appointments on the following visit. All participants were randomly allocated to Group A (100 patients for PRF) or Group B (100 patients for ZOE).

To reduce study bias, a single oral surgeon performed all procedures under local anesthesia using standard aseptic provisions and protocols. All patients in the study were routinely orally administered Tab. diclofenac 50 mg and Tab. paracetamol 325 mg as rescue medication.

1. Primary outcome variables

Different parameters were utilized to evaluate the examination subjects.(Tables 1, 2)

Table 2	P. F	Posto	oerative	evaluation	criteria
---------	-------------	-------	----------	------------	----------

	Pain	No. of packs	Criteria for healing
Method	VAS	Clinical assessment	Clinical assessment
Score	1-10	Actual no. of patient visits	4: four walls 3: three walls 2: two walls 1: one wall 0: zero walls

(VAS: visual analogue scale)

Sam Paul et al: Is treatment with platelet-rich fibrin better than zinc oxide eugenol in cases of established dry socket for controlling pain, reducing inflammation, and improving wound healing? J Korean Assoc Oral Maxillofac Surg 2019

- Pain: Pain was estimated using a 10 point visual analogue scale (VAS). Baseline pain measurements were recorded prior to the procedure and subsequently on the 1st, 3rd, 7th, and 14th day after the procedure.
- 2) Degree of inflammation: Inflammation was determined clinically by the presence or absence of bleeding on probing of the gingival tissue surrounding the dry socket at the baseline level and on the 1st, 3rd, 7th, and 14th postoperative day using a gingival severity index.
- 3) Granulation tissue formation: Granulation tissue is a specialized tissue that is a hallmark of wound healing. Its formation is obvious clinically by the covering of the denuded bony socket wall by delicate granulation tissue. Tissue quality and texture were assessed by the presence and absence of bleeding on the 1st, 3rd, 7th, and 14th postoperative day.

The PRF was prepared as per the convention of Choukroun et al.¹⁸.

Extraction sockets of all patients from Groups A and B were irrigated with a mixture of isotonic saline and povidone iodine solution to remove blood clots and debris. Patients in Group A had PRF grafted over dry sockets and patients in Group B had dry sockets packed with ZOE. Postoperative instructions were provided and patients were recalled for a follow-up examination on the 1st, 3rd, 7th and 14th day post-surgery.

2. Statistical analysis

To determine if significant differences in pain control, inflammation, and wound healing existed between groups, a null hypothesis was established which states that there is no significant difference exists among both the groups (i.e., $\mu 1$ is equal to $\mu 2$). Similarly, an alternate hypothesis was proposed which states that there is a significant differences exists between both the groups i.e. PRF is better than ZOE.

To test the null hypothesis, data was analyzed using IBM SPSS Statistics (ver. 21.0; IBM Corp., Armonk, NY, USA). Clinical parameters and outcomes were assessed by two researchers in a blind study. A Shapiro–Wilk test was conducted to check all variables for normality because the number of bony walls exposed and the scores of the visual analog scale (assessment of pain) are taken as normal data; therefore parametric tests including repeated measures ANOVA and independent t-test were performed. Non-parametric tests (i.e., Friedman's test and Mann–Whitney U test) were used to assess degree of inflammation. Statistical significance was established at P < 0.05.

III. Results

Although this study was performed using a sample size of two hundred patients (100 per group), five participants from each group dropped out; therefore, final results were compiled for 190 patients (i.e., 95 from each group).(Fig. 1)

Group A was comprised of 38.9% (n=37) male and 61.1%

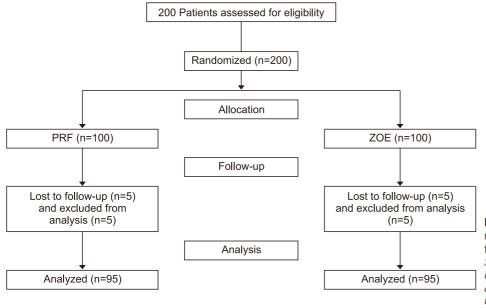

Fig. 1. Flow diagram for patient recruitment and selection. (PRF: platelet-rich fibrin, ZOE: zinc oxide eugenol) *Sam Paul et al: Is treatment with platelet-rich fibrin better than zinc oxide eugenol in cases of established dry socket for controlling pain, reducing inflammation, and improving wound healing? J Korean Assoc Oral Maxillofac Surg 2019* (n=58) female patients, whereas Group B was comprised of 42.1% (n=40) male and 57.9% (n=55) female patients. Incidence of dry socket was more common in females. Patient ages ranged from 18 to 40 years (mean, 32 years). Incidence of dry socket was significantly more common in the mandible compared to the maxilla in both groups (P=0.003).

Groups A and B had mean pain values of 4.57 and 6.15, respectively, on the 1st postoperative day. However, mean pain values on the 3rd, 7th, and 14th postoperative days were significantly different between groups (P<0.001). The mean pain scores for Group A were 2.38, 0, and 0 whereas the mean pain scores for Group B were 3.85, 1.70, and 1.20 on the 3rd, 7th, and 14th postoperative days, respectively. While patients from both groups measured severe pain on a VAS on postoperative day 1, there were significant differences in mean pain scores between groups for all postoperative examinations, with Group A showing faster and better pain remission.(Table 3, Fig. 2)

No patients in Group A required rescue medication for pain during the follow-up period; however, all patients in Group B needed rescue medication for pain control. These results were statistically significant (P<0.05).(Table 4)

An assessment of inflammation was performed on the 1st, 3rd, 7th, and 14th postoperative day. The mean value of inflammation on postoperative day 1 was 96.9 for Group A and 104.1 for Group B.

Mean values of inflammation on the 3rd, 7th, and 14th postoperative day were significantly different between groups (P<0.001). Mean scores for Group A were 91.5, 82.5, and 35.6 and mean scores for Group B were 109.5, 118.5, and 68.7 for the 3rd, 7th, and 14th postoperative day.(Table 3, Fig. 3)

Table 3. Primary outcome variables

Destangentive day	Pain		Inflammation		Exposed bone				
Postoperative day -	Group A	Group B	P-value	Group A	Group B	P-value	Group A	Group B	P-value
1st	4.57	6.15	< 0.001*	96.9	104.1	0.450	2.62	3.02	< 0.001*
3rd	2.38	3.85	< 0.001*	91.5	109.5	< 0.001*	1.60	1.97	< 0.001*
7th	0	1.70	< 0.001*	82.5	118.5	< 0.001*	0.60	0.83	< 0.001*
14th	0	1.20	< 0.001*	35.6	68.7	< 0.001*	0.20	0.55	< 0.001*

(Group A: platelet-rich fibrin, Group B: zinc oxide eugenol)

*P<0.05.

Values are presented as mean.

Sam Paul et al: Is treatment with platelet-rich fibrin better than zinc oxide eugenol in cases of established dry socket for controlling pain, reducing inflammation, and improving wound healing? J Korean Assoc Oral Maxillofac Surg 2019

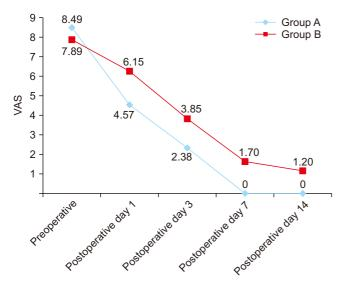

Fig. 2. Visual analogue scale (VAS) for pain at 1st, 3rd, 7th, and 14th day. Values are presented as mean. (Group A: platelet-rich fibrin, Group B: zinc oxide eugenol)

Sam Paul et al: Is treatment with platelet-rich fibrin better than zinc oxide eugenol in cases of established dry socket for controlling pain, reducing inflammation, and improving wound healing? J Korean Assoc Oral Maxillofac Surg 2019

Table 4. Secondary outcome variables

Variable	V	alue
Age (yr)	1	8-40
Sex	Male	Female
Group A	38.9	61.1
Group B	42.1	57.9
P-value	0.008*	< 0.001*
Site	Maxilla	Mandible
Group A	24.2	75.7
Group B	22.1	77.8
P-value	0.003*	0.003*
Rescue medications	Medication	Non-medication
Group A	0	95
Group B	95	0
P-value	< 0.001*	< 0.001*

(Group A: platelet-rich fibrin, Group B: zinc oxide eugenol) *P<0.05.

Values are presented as %.

Sam Paul et al: Is treatment with platelet-rich fibrin better than zinc oxide eugenol in cases of established dry socket for controlling pain, reducing inflammation, and improving wound healing? J Korean Assoc Oral Maxillofac Surg 2019

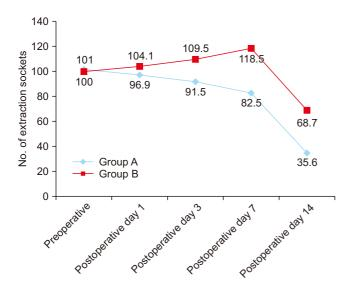

Fig. 3. Presence or absence of inflammation on 1st, 3rd, 7th, and 14th day. Values are presented as mean. (Group A: platelet-rich fibrin, Group B: zinc oxide eugenol)

Sam Paul et al: Is treatment with platelet-rich fibrin better than zinc oxide eugenol in cases of established dry socket for controlling pain, reducing inflammation, and improving wound healing? J Korean Assoc Oral Maxillofac Surg 2019

Stripped bony socket walls, noticeable before the placement of PRF in the extraction sockets and at the 1st postoperative day, were replaced by healthy granulation tissue. The mean number of exposed walls in patients from Groups A and B on postoperative day 1 was 2.62 and 3.02, respectively. On the 3rd, 7th, and 14th postoperative day, means were 1.60, 0.60, and 0.20 for Group A and 1.97, 0.83, and 0.55 for Group B. These results suggest that by the end of two weeks, no bony walls were exposed in any extraction sites in group A, opposed to patients in group B (P<0.05).(Table 3, Fig. 4)

IV. Discussion

The principal motivation behind this study was to compare the impacts of PRF to a more traditional method of treatment (ZOE dressing) in established dry socket cases in terms of pain remission, inflammation control, and granulation tissue formation. Results from this study confirmed the alternate hypothesis that there was a significant difference between Groups A and B, with the PRF group showing significantly better pain control, inflammation, and wound healing (P<0.05). Based on these results, the use of PRF in the treatment of established dry socket cases is warranted as it decreases the number of patient visits to the dental office, which is more convenient and economical.

This study was conducted in order to establish a treatment option for alveolar osteitis. The cause of dry socket is be-

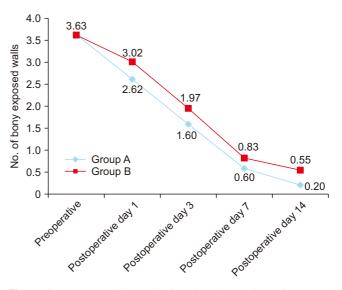

Fig. 4. Assessment of bone healing through number of exposed walls on 1st, 3rd, 7th, and 14th day. Values are presented as mean. (Group A: platelet-rich fibrin, Group B: zinc oxide eugenol) *Sam Paul et al: Is treatment with platelet-rich fibrin better than zinc oxide eugenol in cases of established dry socket for controlling pain, reducing inflammation, and improving wound healing? J Korean Assoc Oral Maxillofac Surg 2019*

lieved to be multifactorial, and satisfactory explanations of its causes were provided by Birn⁶ and Nitzan¹³. The contributions of *Actinomyces viscosus* and *Treponema denticola* to dry socket have been reported in previous studies^{11,13}, leading to the extended use of antibiotic mouthwashes, intra-socket medicaments and various pharmacological agents^{4,15}, mostly in vain.

This study showed that females are more prone to dry socket compared to men, perhaps due to use of oral contraceptives, menstruation, and in accordance with other studies by Xu et al.¹⁴ and Eshghpour et al.²⁴.

We found that dry socket is more common in the mandible than in the maxilla and may be due to a more difficult and traumatic mandibular extraction that leads to bone marrow inflammation and discharge of direct tissue activators⁸.

Results from our study revealed a gradual remission in pain in terms of VAS scores among patients from both groups over time. This reduction in pain intensity was greater in patients treated with PRF compared with those treated with ZOE, and can be attributed to immune regulation by PRF and a subsequent decrease in inflammation. It implies that the fibrin matrix aids in angiogenesis and reduces the inflammation process by encasing the exposed nerve endings in the socket and results in a notable decrease in pain²¹. Eshghpour et al.²⁴ reported a marked reduction in inflammation associated with the use of PRF and hypothesized that PRF has immune regulatory action and can invigorate defense mechanisms to arrest infections²³.

Similarly, in our study there was a progressive reduction in inflammation in patients treated with PRF compared to those treated with ZOE. Previous studies have shown that packing the extraction socket with ZOE could lead to delayed socket healing and risk of infection due to localized irritation²⁵. Our study showed that patients treated with PRF exhibited better socket healing than those treated with ZOE in terms of granulation tissue formation around the empty socket walls on the 14th postoperative day. PRF may have the innate property of delivering growth factors in a controlled manner, which invokes a mitogenic response essential for bone repair during normal wound healing¹⁸.

A main strength of this study was the large sample size combined with adequate patient follow-up. Although management of alveolar osteitis with PRF was an invasive and tedious procedure, it provided good pain control, was more economical with less patient visits, and resulted in better wound healing. However, multi-centric trials are required prior to its inclusion in the armamentarium of oral surgeons and dentists.

V. Conclusion

The event of dry socket in a regular oral surgical procedure or dental practice is inevitable. The risk factors related with it should be examined prior to the procedure. Albeit different strategies for anticipation of dry socket have been utilized, the administration of set-up is a constrained and troublesome case. With PRF picking up grounds as an intense wound healer, the present study concentrated on dealing with the troublesome pain and delayed wound healing related with dry socket with this autologous material. Critical decline in pain level was noted by the utilization of PRF, and better wound healing was advocated.

ORCID

Sam Paul, *https://orcid.org/0000-0002-0055-6952* Rupshikha Choudhury, *https://orcid.org/0000-0002-9956-0133*

Nandini Kumari, *https://orcid.org/0000-0002-6950-9724* Sanjay Rastogi, https://orcid.org/0000-0001-8573-3075 Ashish Sharma, *https://orcid.org/0000-0001-6636-4219* Vikas Singh, *https://orcid.org/0000-0001-7540-2344*

Shyamalendu Laskar, https://orcid.org/0000-0001-6915-5172 Tushar Dubey, https://orcid.org/0000-0002-6159-395X

Authors' Contributions

S.P. participated in data collection. S.R. participated in the study, data collection, study design, and wrote the manuscript. R.C., N.K., A.S., and V.S. participated in the study design and performed the statistical analysis. S.L. and T.D. participated in the study design and coordination and helped to draft the manuscript. All authors read and approved the final manuscript.

Ethics Approval and Consent to Participate

Research involving human participants and/or animals: All procedures performed in studies involving human participants were in accordance with the ethical standards of the Institutional and/or National Research Committee and with the 1964 Declaration of Helsinki and its later amendments or comparable ethical standards. The examiners conducted a randomized, controlled clinical trial that was approved by the Institutional Ethics and Review Board of Kothiwal Dental College and Research Centre (No. KDCRC/ IERB/11/2016/35).

Informed consent: Informed consent was obtained from all individual participants included in the study.

Conflict of Interest

No potential conflict of interest relevant to this article was reported.

References

- Bowe DC, Rogers S, Stassen LF. The management of dry socket/ alveolar osteitis. J Ir Dent Assoc 2011;57:305-10.
- 2. Crawford JY. Dry socket. Dent Cosms 1896;38:929-31.
- Metin M, Tek M, Sener I. Comparison of two chlorhexidine rinse protocols on the incidence of alveolar osteitis following the surgical removal of impacted third molars. J Contemp Dent Pract 2006;7:79-86.
- Bloomer CR. Alveolar osteitis prevention by immediate placement of medicated packing. Oral Surg Oral Med Oral Pathol Oral Radiol Endod 2000;90:282-4.
- Blum IR. Contemporary views on dry socket (alveolar osteitis): a clinical appraisal of standardization, aetiopathogenesis and management: a critical review. Int J Oral Maxillofac Surg 2002;31:309-17.
- Birn H. Etiology and pathogenesis of fibrinolytic alveolitis ("dry socket"). Int J Oral Surg 1973;2:211-63.
- Tarakji B, Saleh LA, Umair A, Azzeghaiby SN, Hanouneh S. Systemic review of dry socket: aetiology, treatment, and prevention. J

Clin Diagn Res 2015;9:ZE10-3.

- Fernandes GJ, Hatton MN. Prevention of alveolar osteitis. A case report and review of literature. N Y State Dent J 2016;82:21-5.
- Kolokythas A, Olech E, Miloro M. Alveolar osteitis: a comprehensive review of concepts and controversies. Int J Dent 2010;2010:249073.
- Fridrich KL, Olson RA. Alveolar osteitis following surgical removal of mandibular third molars. Anesth Prog 1990;37:32-41.
- 11. Wates E, Ria B. The prevention and management of dry socket: do antibiotics have a role to play? Prim Dent J 2015;4:42-3.
- Hedström L, Sjögren P. Effect estimates and methodological quality of randomized controlled trials about prevention of alveolar osteitis following tooth extraction: a systematic review. Oral Surg Oral Med Oral Pathol Oral Radiol Endod 2007;103:8-15.
- Nitzan DW. On the genesis of "dry socket". J Oral Maxillofac Surg 1983;41:706-10.
- Xu JL, Sun L, Liu C, Sun ZH, Min X, Xia R. Effect of oral contraceptive use on the incidence of dry socket in females following impacted mandibular third molar extraction: a meta-analysis. Int J Oral Maxillofac Surg 2015;44:1160-5.
- Jesudasan JS, Wahab PU, Sekhar MR. Effectiveness of 0.2% chlorhexidine gel and a eugenol-based paste on postoperative alveolar osteitis in patients having third molars extracted: a randomised controlled clinical trial. Br J Oral Maxillofac Surg 2015;53:826-30.
- Khiyavi RK, Barghi VG, Yazdani J, Ghavimi MA, Khiyavi SG, Ebrahimi H. Effect of Biotene mouth wash on prevention of alveolar osteitis after extraction of permanent mandibular first molar teeth. Elixir Hum Physiol 2012;47:8672-4.
- Ross R, Glomset J, Kariya B, Harker L. A platelet-dependent serum factor that stimulates the proliferation of arterial smooth muscle cells in vitro. Proc Natl Acad Sci U S A 1974;71:1207-10.
- 18. Choukroun J, Diss A, Simonpieri A, Girard MO, Schoeffler C,

Dohan SL, et al. Platelet-rich fibrin (PRF): a second-generation platelet concentrate. Part V: histologic evaluations of PRF effects on bone allograft maturation in sinus lift. Oral Surg Oral Med Oral Pathol Oral Radiol Endod 2006;101:299-303.

- Haraji A, Lassemi E, Motamedi MH, Alavi M, Adibnejad S. Effect of plasma rich in growth factors on alveolar osteitis. Natl J Maxillofac Surg 2012;3:38-41.
- Pal US, Singh BP, Verma V. Comparative evaluation of zinc oxide eugenol versus gelatin sponge soaked in plasma rich in growth factor in the treatment of dry socket: an initial study. Contemp Clin Dent 2013;4:37-41.
- Dohan DM, Choukroun J, Diss A, Dohan SL, Dohan AJ, Mouhyi J, et al. Platelet-rich fibrin (PRF): a second-generation platelet concentrate. Part I: technological concepts and evolution. Oral Surg Oral Med Oral Pathol Oral Radiol Endod 2006;101:e37-44.
- Dohan DM, Choukroun J, Diss A, Dohan SL, Dohan AJ, Mouhyi J, et al. Platelet-rich fibrin (PRF): a second-generation platelet concentrate. Part II: platelet-related biologic features. Oral Surg Oral Med Oral Pathol Oral Radiol Endod 2006;101:e45-50.
- Dohan DM, Choukroun J, Diss A, Dohan SL, Dohan AJ, Mouhyi J, et al. Platelet-rich fibrin (PRF): a second-generation platelet concentrate. Part III: leucocyte activation: a new feature for platelet concentrates? Oral Surg Oral Med Oral Pathol Oral Radiol Endod 2006;101:e51-5.
- Eshghpour M, Rezaei NM, Nejat A. Effect of menstrual cycle on frequency of alveolar osteitis in women undergoing surgical removal of mandibular third molar: a single-blind randomized clinical trial. J Oral Maxillofac Surg 2013;71:1484-9.
- Ogundipe OK, Ugboko VI, Owotade FJ. Can autologous plateletrich plasma gel enhance healing after surgical extraction of mandibular third molars? J Oral Maxillofac Surg 2011;69:2305-10.