



Received: May 13, 2019  
Revised: August 12, 2019  
Accepted: August 22, 2019

\*Yong Eun Chung and Jun Yong Park contributed equally to this work.

### Correspondence to:

Mi-suk Park, M.D., Ph.D.  
Department of Radiology, Yonsei University College of Medicine, 50-1 Yonsei-ro, Seodaemun-gu, Seoul 03722, Korea.

Tel. +82-2-2228-7400

Fax. +82-2-2227-8337

E-mail: radpms@yuhs.ac

Jinsil Seong, M.D., Ph.D.  
Department of Radiation Oncology, Yonsei Cancer Center, Yonsei University College of Medicine, 50-1 Yonsei-ro, Seodaemun-gu, Seoul 03722, Korea.

Tel. +82-2-2228-8111

Fax. +82-2-2227-7823

E-mail: jsseong@yuhs.ac

This is an Open Access article distributed under the terms of the Creative Commons Attribution Non-Commercial License (<http://creativecommons.org/licenses/by-nc/4.0/>) which permits unrestricted non-commercial use, distribution, and reproduction in any medium, provided the original work is properly cited.

Copyright © 2019 Korean Society of Magnetic Resonance in Medicine (KSMRM)

# Noninvasive Biomarker for Predicting Treatment Response to Concurrent Chemoradiotherapy in Patients with Hepatocellular Carcinoma

Yong Eun Chung<sup>1\*</sup>, Jun Yong Park<sup>2\*</sup>, Jin-Young Choi<sup>1</sup>, Myeong-Jin Kim<sup>1</sup>, Mi-suk Park<sup>1#</sup>, Jinsil Seong<sup>3#</sup>

<sup>1</sup>Department of Radiology, Yonsei University College of Medicine, Seoul, Korea

<sup>2</sup>Department of Internal Medicine, Yonsei University College of Medicine, Seoul, Korea

<sup>3</sup>Department of Radiation Oncology, Yonsei University College of Medicine, Seoul, Korea

**Purpose:** To investigate noninvasive biomarkers for predicting treatment response in patients with locally advanced HCC who underwent concurrent chemoradiotherapy (CCRTx).

**Materials and Methods:** Thirty patients (55.5 ± 10.2 years old, M:F = 24:6) who underwent CCRTx due to advanced HCC were enrolled. Contrast-enhanced US (CEUS) and dynamic contrast-enhanced (DCE) magnetic resonance imaging (MRI) were obtained before and immediately after CCRTx. The third CEUS was obtained at one month after CCRTx was completed. Response was assessed at three months after CCRTx based on RECIST 1.1. Quantitative imaging biomarkers measured with CEUS and MRI were compared between groups. A cutoff value was calculated with ROC analysis. Overall survival (OS) was compared by the Breslow method.

**Results:** Twenty-five patients were categorized into the non-progression group and five patients were categorized into the progression group. Peak enhancement of the first CEUS before CCRTx (PE1) was significantly lower in the non-progression group (median, 18.6%; IQR, 20.9%) than that in the progression group (median, 59.1%; IQR, 13.5%; P = 0.002). There was no significant difference in other quantitative biomarkers between the two groups. On ROC analysis, with a cutoff value of 42.6% in PE1, the non-progression group was diagnosed with a sensitivity of 90.9% and a specificity of 100%. OS was also significantly longer in patients with PE1 < 42.6% (P = 0.014).

**Conclusion:** Early treatment response and OS could be predicted by PE on CEUS before CCRTx in patients with HCC.

**Keywords:** Hepatocellular carcinoma; Ultrasonography; Perfusion imaging; Magnetic resonance imaging, Chemoradiotherapy, Biomarkers

## INTRODUCTION

Hepatocellular carcinoma (HCC) is the most common primary malignant tumor of the liver. Although surgical resection and liver transplantation are potentially curative, only a small number of patients are candidates for surgery at the time of diagnosis due to

advanced stage of HCC, poor liver function, or organ donor shortage (1, 2). In non-operable HCC cases, several non-surgical treatment methods exist for HCC, including local ablation, transarterial chemoembolization or chemoinfusion, antiangiogenic drugs, and intra-arterial radiotherapy (1). Concurrent chemoradiotherapy (CCRTx) has recently been reported as an alternative option for treating locally advanced HCC that can increase patient survival (3-5). CCRTx can also be used to downstage HCC or to bridge therapy until liver transplantation (6, 7).

In an era in which various treatment options are available for HCC, early prediction of treatment response can allow treatment options to be chosen or changed to fit each individual patient. Tumor microenvironments might change in response to treatment. Dynamic contrast-enhanced (DCE) imaging studies can detect these microenvironmental changes by quantitative measurement of tissue perfusion (8). According to previous studies, tumor response and survival of HCC patients treated with sorafenib and metronomic tegafur/uracil (9), sunitinib (10), transarterial chemoembolization (11), and conventional radiotherapy (12) can be predicted with DCE MRI. In CCRTx, treatment outcome depends on oxygen status of the tumor tissue and intra-tumoral vascular status including blood supply and vessel leakage that are closely related to perfusion parameters. Hence, DCE imaging studies can potentially predict treatment response in patients who undergo CCRTx.

Recently, attempts have been made to use contrast-enhanced US (CEUS) to evaluate treatment response instead of DCE MRI which is less accessible to patients due to high cost, longer scanning time, and the necessity of gadolinium contrast media administration. CEUS is more accessible with less effect on renal function than DCE MRI. Several experimental and clinical studies have evaluated the feasibility of ultrasound contrast media to predict treatment response (13-15). However, most of these past studies were focused on the treatment effect of antiangiogenic drugs using qualitative or semiquantitative methods to evaluate disappearance of arterial enhancing portion or proportion changes of non-enhancing area to total cross-sectional area after treatment (14, 16, 17). To the best of our knowledge, the use of quantitative methods to evaluate the feasibility of CEUS and DCE MRI in patients who undergo CCRTx has not been reported yet. Therefore, the purpose of this study was to investigate the feasibility of DCE MRI and CEUS as noninvasive biomarkers for the prediction of treatment response in patients with locally advanced HCC.

## MATERIALS AND METHODS

### Patients

This prospective study was approved by the institutional review board of Yonsei University College of Medicine. Informed consent was acquired from all patients. All data were handled in accordance with HIPAA compliance. Between June 2011 and March 2013, 34 patients who were first diagnosed with locally advanced HCC and for whom CCRTx was planned were consecutively enrolled in this study. Exclusion criteria were: 1) patients who had received any other prior treatment including surgery, transarterial chemoembolization, transarterial chemoinfusion, systemic chemotherapy, intra-arterial chemotherapy, antiangiogenic therapy, and local ablation such as radiofrequency ablation and cryotherapy, 2) patients with evidence of distant metastasis, 3) patients under 20 years of age, 4) patients with hypersensitivity to MRI or US contrast agents, 4) patients who were pregnant, lactating or of childbearing potential, and 5) patients with impaired renal function (eGFR < 30) or on dialysis.

### Study Protocol

The study protocol is summarized in Figure 1. After initial screening, a chemoport was inserted via the femoral artery and an infusion catheter was placed in the common hepatic artery. CCRTx was administered for five weeks (Fig. 1). Radiotherapy with a total dose of 45 Gy was done with 25 fractions of 1.8 Gy. During radiotherapy, a concurrent continuous infusion of 5-fluorouracil (5-FU) at a dose of 500 mg/m<sup>2</sup>/day was administered through the chemoport. After CCRTx, patients received hepatic arterial infusion chemotherapy with 5-FU (500 mg/m<sup>2</sup>/day for 5 hours) for



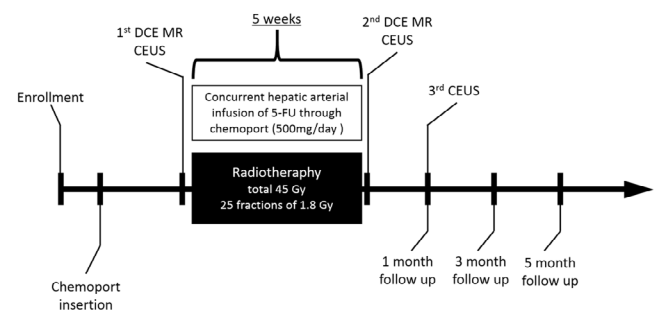

**Fig. 1.** Study protocol. DEC MRI and CEUS were performed before (MRI<sub>1</sub> and CEUS<sub>1</sub>) and immediately after CCRTx (MRI<sub>2</sub> and CEUS<sub>2</sub>). CEUS was also performed one month after CCRTx (CEUS<sub>3</sub>).

three consecutive days and cisplatin (60 mg/m<sup>2</sup>/day) on day 2 of their monthly cycles for 3–12 cycles depending on tumor response (18, 19). DCE MRI and CEUS were performed before CCRTx was initiated (MRI<sub>1</sub> and CEUS<sub>1</sub>) and immediately after CCRTx was completed (MRI<sub>2</sub> and CEUS<sub>2</sub>). DCE MRI and CEUS were performed on the same day. In addition, CEUS was performed one month after CCRTx was completed (CEUS<sub>3</sub>). Afterwards, CT was usually performed every 2–3 months to evaluate tumor response. Additional imaging examinations including CT, MRI, US, and PET were performed depending on patient status. Time intervals between MRI<sub>1</sub>/CEUS<sub>1</sub> and MRI<sub>2</sub>/CEUS<sub>2</sub> and between MRI<sub>2</sub>/CEUS<sub>2</sub> and CEUS<sub>3</sub> were 32.6 ± 5.1 days and 31.8 ± 4.6 days, respectively.

### MRI and CEUS Protocol

All MRI examinations were performed in a 3T system (Magnetom Trio, Siemens, Erlangen, Germany) with 6-channel body coils. First, a survey scan (HASTE; repetition time [TR]/echo time [TE], 500/95 msec; matrix, 256 × 205; slice thickness, 8 mm; slice spacing, 9.6 mm; flip angle, 2°; scanning time, 19 sec) and fat-saturated axial T2WI (turbo spin echo [TSE]; TR/TE, 2000/81 msec; matrix, 320 × 205; slice thickness, 4 mm; slice spacing, 5 mm, flip angle, 140°; scanning time; with navigation) were acquired for localization. In addition to DCE MRI, diffusion-weighted imaging (DWI) was acquired. DWI (echo planar imaging with spectral presaturation attenuated by inversion recovery; TR/TE, 6100/69 msec; matrix, 192 × 108; slice thickness, 5 mm; slice spacing, 6 mm, flip angle, 90°; with free breathing) was acquired with three b values (50, 400, 800 s/mm<sup>2</sup>). Apparent diffusion coefficient (ADC) map was automatically generated on the console using mono-exponential model. In terms of DCE MRI, dual flip angle T1WI (3D VIBE; TR/TE, 4.91/1.71 msec; matrix, 192 × 138; slice thickness, 3.6 mm; flip angle, 2° and 14.6°) was first acquired to estimate T1 map. DCE MRI (TWIST; TR/TE, 4.51/1.76 msec; matrix, 192 × 138; slice thickness, 3.6 mm; flip angle, 12°) was acquired after a bolus injection of gadodiamide (Omniscan; GE Healthcare, Oslo, Norway) at a dose of 0.1 mmol/kg (0.2 mL/kg) with an injection rate of 5 mL/sec followed by a 30 mL saline flush. Twenty slices (range, 10 cm) with an acquisition time of 0.295 sec/slice were acquired while centered on the center of the tumor in one cycle (total scanning time of one cycle, 5.9 sec). A total of 75 image sets were acquired during approximately 7–8 min.

CEUS was performed by one experienced radiologist using an ACUSON S2000 (Siemens AG, Erlangen, Germany) with a

4C1 curved transducer at contrast-specific mode (Cadence Contrast Pulse Sequence, CPS technology). Before CEUS, conventional US was performed to locate the tumor. The location of the transducer was fixed to visualize the tumor as large as possible. Contrast media (Sonovue, Bracco, Milan, Italy) was administered via the arm vein at a dose of 2.4 mL. During CEUS, patients were instructed to take shallow breaths. The mechanical index was set to 0.07. Real-time CEUS was stored as a 90-sec video clip taken after the contrast medium was injected for quantitative analysis.

### Image Analysis

MR images were sent to a picture archiving and communication system (PACS, Centricity RA1000, GE Healthcare, Milwaukee, WI, USA). ADC values were measured on PACS. Three circular regions of interest (ROIs) were drawn within the tumor as large as possible on the ADC map and average ADC values were calculated. Quantitative DCE parameters were calculated and measured with dedicated software (Tissue 4D, Siemens, Erlangen, Germany) based on the modified Tofts model in a post-processing workstation (Leonardo, Siemens, Erlangen, Germany). At first, motion correction was performed by a non-rigid body algorithm followed by registration of the T1 map to the dynamic images. A DCE map was then generated (19). At least three ROIs were drawn around the tumor margin at different slices of the DCE map. Mean values of volume transfer constant from blood plasma to extracellular extravascular space ( $K^{trans}$ , min<sup>-1</sup>), rate constant from blood plasma to extracellular extravascular space ( $K_{ep}$ , min<sup>-1</sup>), and extravascular extracellular volume fraction ( $V_e = K^{trans}/K_{ep}$ , %) were measured (Fig. 2a). CEUS was analyzed using dedicated software (contrast dynamics software, Siemens) installed on an ACUSON S2000. Quantitative CEUS parameters including peak enhancement (PE, %), time to peak enhancement (TTP, seconds), and mean transit time (MTT, seconds) were calculated by gamma variate processing (Fig. 2b). PE was defined as the maximum amplitude of the curve. It was calculated as the percentage of peak enhancement contrast signal to full-scale contrast signal. If the contrast image within the ROI was full white, PE was 100%. TTP was defined as the time interval between contrast media administration and peak enhancement in the ROI. MTT was defined as the average time required to reach half of the gamma-variate curve area (20). After loading and reviewing CEUS clips, circular ROIs were drawn within the tumor as large as possible. Measurements were



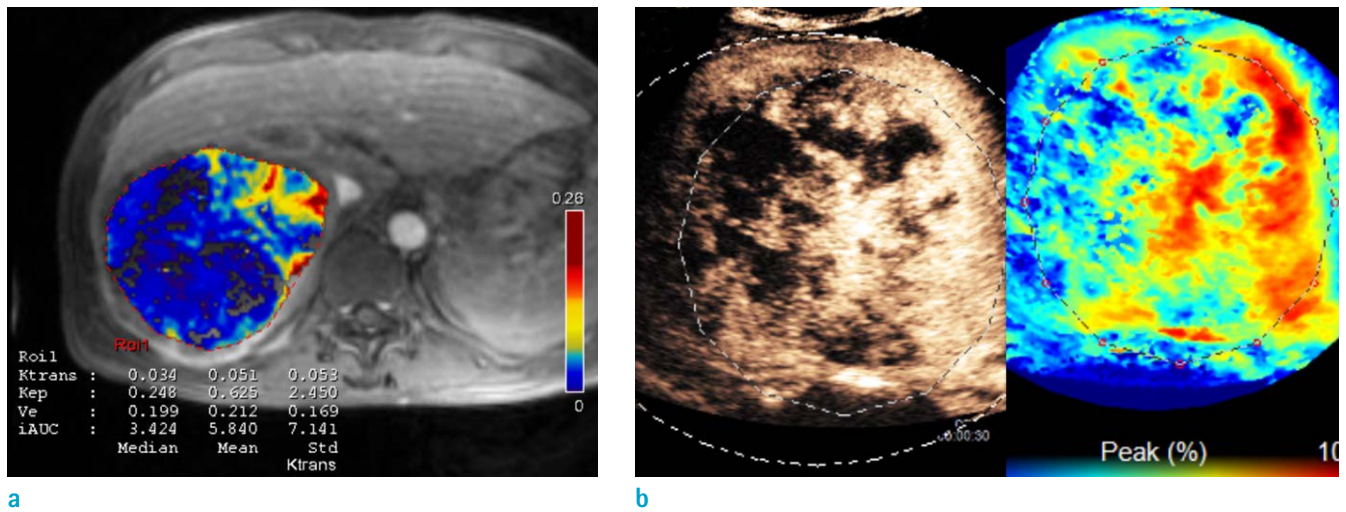

**Fig. 2.** Quantitative analysis of DCE MRI (a) and CEUS (b). (a) ROI was drawn with a dedicated program (Tissue 4D) as large as possible on the axial MR image to include the largest proportion of the tumor in DCE MRI.  $K^{trans}$ ,  $K_{ep}$  and  $V_e$  values were calculated within the ROI. (b) In CEUS, the ROI was drawn as large as possible on the slice most similar to the MR image using dedicated software and PE, TTP and MTT were calculated.

taken at least three times. Average values of quantitative parameters were calculated.

### Clinical Data Acquisition and Tumor Assessment

Clinical data including age, sex, Eastern Cooperative Oncology Group (ECOG) performance status score, etiology of chronic liver disease, tumor size, presence or absence of vessel invasion, TNM stage, Child-Pugh class, alpha-fetoprotein (AFP) level, level of protein induced by vitamin K absence/antagonist-II (PIVKA II), and retention rate of indocyanine green 15 min after administration (ICG R15) were collected from medical records. Tumors were assessed with a 3-month follow-up CT after CCRTx was completed based on Response Evaluation Criteria in Solid Tumors 1.1 (RECIST 1.1). Based on follow-up imaging taken three months after CCRTx, patients who showed partial response or stable disease were categorized into a non-progression group while patients who showed disease progression were categorized into a progression group. Progression-free survival (PFS) was defined as the interval between the date of patient enrollment and that of tumor progression. Overall survival (OS) was defined as the interval from the date of patient enrollment to death. PFS and OS were both calculated from the date of enrollment to December 31, 2016.

### Statistical Analysis

Mann-Whitney U test was used for continuous variables

whereas Chi-square test or Fisher's exact test was used for categorical variables to compare non-progression and progression groups. Repeated measures ANOVA or Mann-Whitney U test was used to compare differences in parameters according to acquired time. Youden index (sensitivity + specificity - 1) was calculated and optimal cutoff points of variables were determined to maximize the Youden index. Sensitivity and specificity for differential diagnosis were calculated using optimal cutoff values for non-progression and progression groups. Patients were divided into the two groups using these cutoff values. PFS and OS were compared for each group using the Kaplan-Meier method with the Breslow technique. A P value of less than 0.05 was considered statistically significant.

## RESULTS

Among 34 patients, four patients were excluded (death before CCRTx completion [ $n = 1$ ], administration of only palliative RTx [ $n = 2$ ], and administration of transarterial chemoembolization during chemoport insertion [ $n = 1$ ]). Finally, 30 patients were enrolled in this study. The mean age of these enrolled 30 patients was 55 years old (range, 28-71 years) and the sex ratio was 24:6 (M:F) (Table 1). Among these 30 patients, 25 patients were categorized into the non-progression group (partial response,  $n = 17$ ; stable disease,  $n = 8$ ) and the remaining five patients were

categorized into the progression group. Demographics of all patients and those of the non-progression and progression groups are summarized in Table 1. There were no significant differences in age, sex, ECOG performance score, etiology of chronic liver disease, tumor size, presence of vessel invasion, TNM stage, Child-Pugh class, AFP level, or PIVKA II level between non-progression and non-progression groups (Table 1). PFS was longer in the non-progression group (mean,

716.2 days; standard error [SE], 134.6 days) than that in the progression group (mean, 84.8 days; SE, 17.2 days) ( $P < 0.001$ ). OS was also significantly longer in the non-progression group (mean, 987.9 days; SE, 147.2 days) than that in the progression group (mean, 181.4 day; SE, 27.2 days,  $P < 0.001$ ).

Quantitative parameters measured by MRI and CEUS are summarized in Table 2. PE1 was significantly ( $P =$

**Table 1. Patient Demographics**

	All patients	Non-progression group (n = 25)	Progression group (n = 5)	P value
Age, median years (range)	55 (28-71)	57 (28-71)	49 (45-57)	0.122
Gender (%)				
Male	24 (80)	20 (80)	4 (80)	> 0.999
Female	6 (20)	5 (20)	1 (20)	
ECOG PS (%)				
0	15 (50)	14 (56)	1 (20)	0.33
1-2	15 (50)	11 (44)	4 (80)	
Etiology				
HBC	25 (83.3)	21 (84)	4 (80)	0.604
HCV	3 (10)	2 (8)	1 (20)	
NBNC	2 (6.7)	2 (8)	0 (0)	
Size (cm), median (range)	93.6 (38.3-148.4)	57.8 (38.3-148.4)	105.1 (83.4-119.3)	0.784
Vessel invasion (%)				
No	12 (40)	10 (40)	2 (40)	> 0.999
Yes	18 (60)	15 (60)	3 (60)	
TNM stage (%)				
1	1 (3.3)	1 (4)	0	0.966
2	11 (36.7)	9 (36)	2 (40)	
3	7 (23.3)	6 (24)	1 (20)	
4	11 (36.7)	9 (36)	2 (40)	
Child-Pugh class (%)				
A	27 (90)	22 (88)	5 (100)	> 0.999
B	3 (10)	3 (12)	0	
AFP (%)				
< 200 ng/ml	14 (46.7)	13 (52)	1 (20)	0.336
≥ 200 ng/ml	16 (53.3)	12 (48)	4 (80)	
PIVKA-II (%)				
< 2000 mAU/ml	17 (56.7)	15 (60)	2 (40)	0.41
≥ 2000 mAU/ml	13 (43.3)	10 (40)	3 (60)	
ICG R15	10.1 (1.8-39.1)	12.2 (1.8-32.2)	10.1 (2.6-39.1)	0.418

AFP = alpha-fetoprotein; ECOG PS = Eastern Cooperative Oncology Group Performance Status; HBC = hepatitis B carrier; HCV = hepatitis C carrier; ICG R15 = indocyanine green retention test; NBNC = non-B, non-C; PIVKA-II = protein induced by vitamin K absence/antagonist-II

0.002) lower in the non-progression group than that in the progression group (Fig. 3). There were no significant differences in other quantitative parameters between the two groups. On ROC analysis, with a cutoff value of 42.6%, the sensitivity and specificity for discriminating the non-progression group from the progression group was 90.9% and 100%, respectively. When patients were divided into two subgroups based on the cutoff value, patients with PE  $\leq$  42.6% showed better PFS ( $P = 0.020$ ) and OS ( $P = 0.032$ ) than patients with PE  $>$  42.6% (Fig. 4).

In a subgroup analysis of the non-progression group, ADC values ( $P < 0.001$ ) and Ve ( $P = 0.025$ ) were significantly increased in MRI<sub>2</sub> compared to those in MRI<sub>1</sub> (Fig. 5). For CEUS parameters, there were no significant differences in PE ( $P = 0.055$ ), TTP ( $P = 0.460$ ), or MTT ( $P = 0.809$ ) among

the three CEUS examinations, although all three values continuously decreased in follow-up CEUS examinations. A subgroup analysis was not performed for the progression group because of its small number of patients.

## DISCUSSION

Our results showed that treatment response could be predicted by PE on CEUS before CCRTx in patients who underwent CCRTx due to locally advanced HCC. Patients with lower PE before treatment showed better response to CCRTx compared to patients with higher PE. All DCE MRI parameters could not predict treatment response before CCRTx. On serial follow-up in the non-progression group,



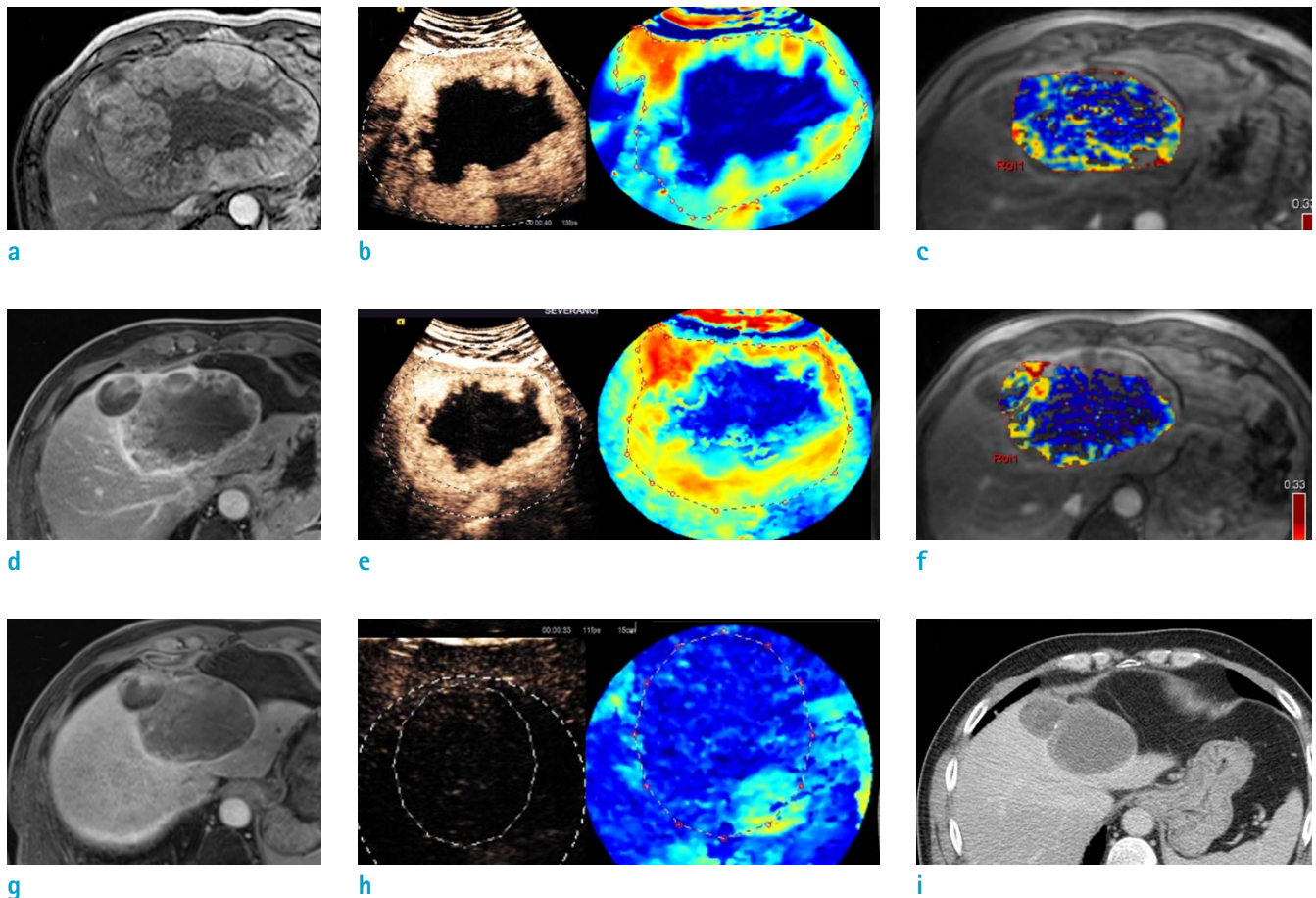

**Fig. 3.** A 48-year-old male with locally advanced HCC. Huge hypervascular HCC with central necrosis was noted mainly in the left hepatic lobe in pretreatment (a-c), immediate (d-f) and 3 months after the end of CCRTx (g, h). PE was 40.8% in pretreatment CEUS, 47.8% immediately after CCRTx, and 10.2% at one month after CCRTx. (i) Three months after CCRTx was completed, both size and vascularity of the tumor decreased. The patient underwent left extended hemihepatectomy. On pathologic examination, there was 95% tumor necrosis. The patient was followed until the end of this study (December 31, 2016) without tumor recurrence (OS = 1943 days).



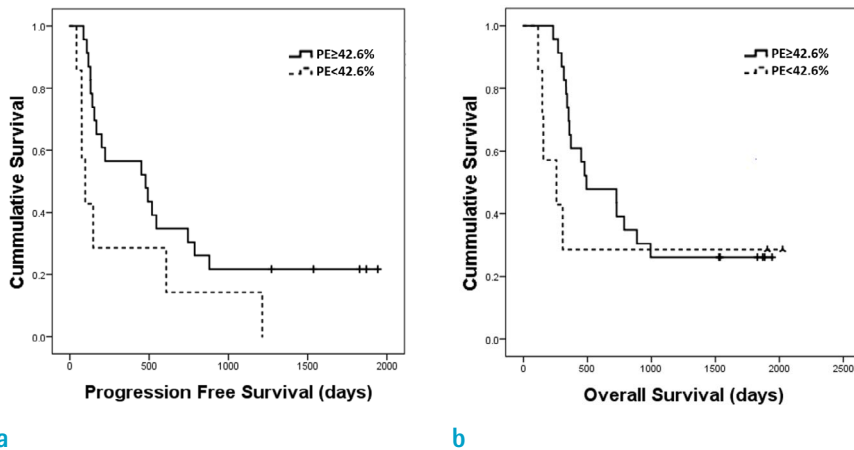

**Fig. 4.** Progression-free survival (a) and overall survival (b). Patients with PE  $< 42.6\%$  showed better progression-free survival ( $P = 0.020$ ) and overall survival ( $P = 0.032$ ) than patients with PE  $\geq 42.6\%$ .



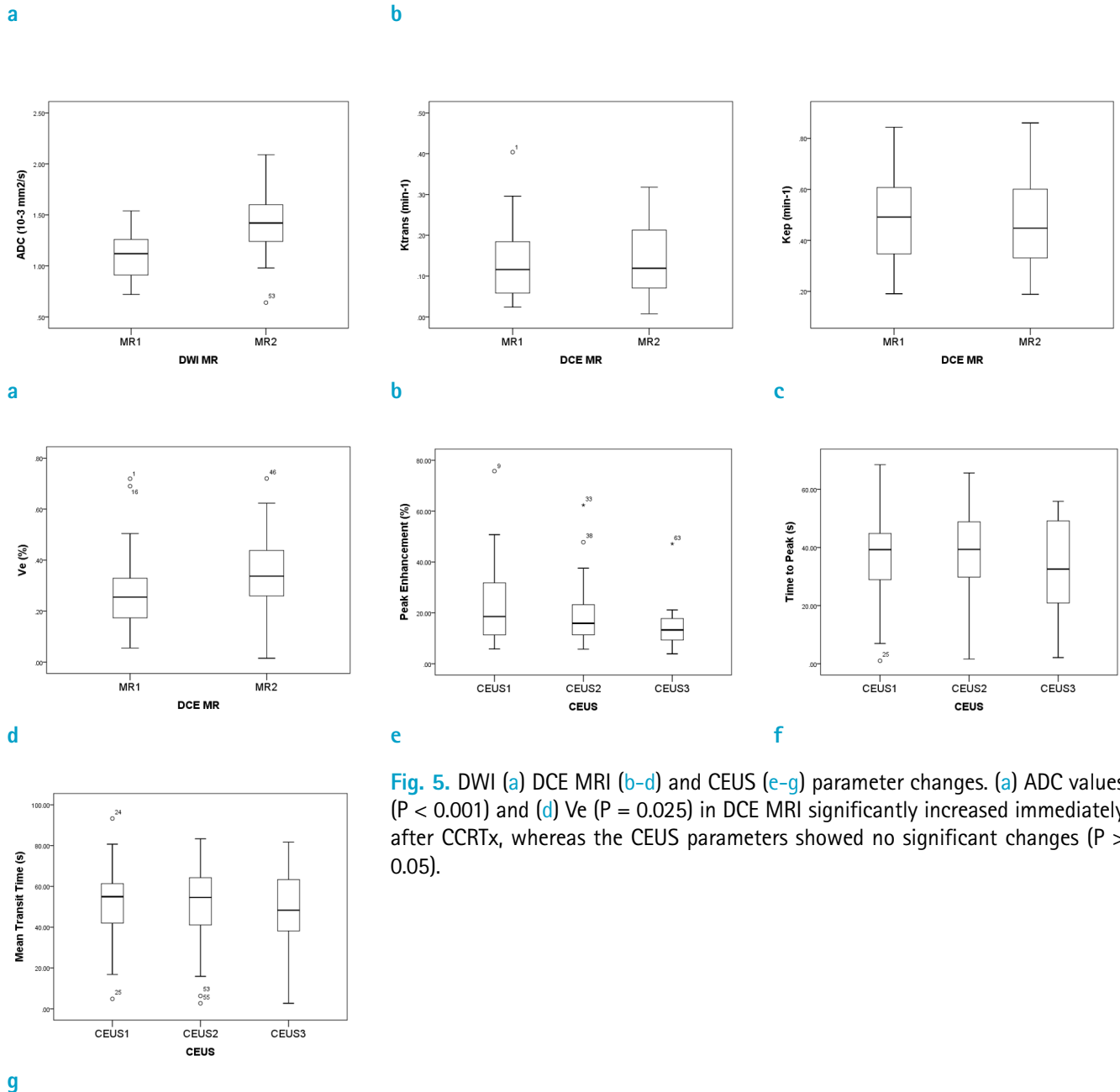

**Fig. 5.** DWI (a) DCE MRI (b-d) and CEUS (e-g) parameter changes. (a) ADC values ( $P < 0.001$ ) and (d) Ve ( $P = 0.025$ ) in DCE MRI significantly increased immediately after CCRTx, whereas the CEUS parameters showed no significant changes ( $P > 0.05$ ).

Table 2. MRI and CEUS Parameters in Non-progression and Progression Groups

	Pre CCRTx (MRI <sub>1</sub> /CEUS <sub>1</sub> )		Immediate after CCRTx (MRI <sub>2</sub> /CEUS <sub>2</sub> )		1 month after CCRTx (CEUS <sub>3</sub> )	
	Non-progression group	Progression group	Non-progression group	Progression group	Non-progression group	Progression group
ADC (10 <sup>-6</sup> mm <sup>2</sup> /sec)	1124.5 (898.2-1276.4)	860.7 (792.8-1014.9)	1416.3 (1202.3-1611.8)	1285.4 (1051.4-1363.4)		0.136
K <sup>trans</sup> (min <sup>-1</sup> )	0.120 (0.072-0.204)	0.103 (0.055-0.206)	0.140 (0.079-0.234)	0.083 (0.016-0.256)		0.416
K <sup>ep</sup> (min <sup>-1</sup> )	0.603 (0.393-0.822)	0.585 (0.480-0.623)	0.490 (0.386-0.724)	0.587 (0.412-0.967)		0.706
Ve (%)	0.297 (0.209-0.378)	0.227 (0.188-0.401)	0.366 (0.261-0.461)	0.310 (0.083-0.461)		0.416
PE (%)	18.6 (11.1-32.0)	59.1 (50.1-63.6)	15.9 (11.2-24.3)	48.1 (19.1-68.3)	13.3 (9.3-18.3)	29.2 (11.6-47.1)
TTP (sec)	39.3 (28.8-45.3)	44.5 (34.1-48.0)	39.3 (27.4-48.8)	39.2 (28.1-42.5)	32.6 (18.4-49.2)	44.4 (37.2-49.0)
MTT (sec)	55.0 (41.8-64.8)	63.0 (61.1-64.8)	54.5 (39.4-64.3)	64.1 (42.8-76.8)	48.3 (37.6-63.8)	57.2 (51.8-61.3)
						0.496

ADC = apparent diffusion coefficient; CCRTx = concurrent chemoradiotherapy; CEUS = contrast enhanced ultrasound; Kep = rate constant from blood plasma to extracellular extravascular space; K<sup>trans</sup> = volume transfer constant from blood plasma to extracellular extravascular space; MRI = magnetic resonance imaging; MTT = mean transit time; PE = peak enhancement; TTP = time to peak enhancement; Ve = extravascular extracellular volume fraction

ADC values and Ve significantly increased after CCRTx compared to pretreatment values, whereas there were no significant changes in CEUS parameters among the three consecutive CEUS examinations.

Radiation therapy can induce cell death either by direct or indirect DNA damage or by vascular damage, resulting in changes in intratumoral microenvironment (21). A lower PE might indicate that a lower number of blood vessels within the HCC will be effectively damaged by the same radiation dose compared to HCC with high PE, resulting in worse clinical outcomes for HCC with low PE. We might also assume that hypoxia can decrease response to radiation therapy as anoxic cells are more resistant to radiation than others during radiation therapy (22, 23). However, very low oxygen concentrations (about 10 Torr) are enough for oxygen to act as an adequate radiation sensitizer during RTx (22). Blood flow was maintained during CCRTx and one month after CCRTx in this study, although it did show continuous decrease. Hence, tumor oxygen levels might have been maintained above 10 Torr, the minimum required for oxygen to work as a radiation sensitizer even in HCC with lower PE.

According to a previous study, blood flow to tumors is increased immediately after radiation therapy on contrast-enhanced Doppler US (24). In our study, all CEUS parameters decreased immediately after treatment and at one month after treatment with or without statistical significance. This discrepancy might be because of differences in radiotherapy methods and CEUS techniques. The previous study performed proton radiotherapy with semi-quantitative CEUS analysis using a 1st generation US contrast agent whereas our study performed CCRTx with quantitative analysis using a 2nd generation US contrast agent and contrast-specific mode.

Previous studies have determined whether DCE MRI can be used to evaluate treatment response in various tumors including HCC and reported contradictory results depending on the treatment method chosen and DEC MRI parameters evaluated (25-27). Some studies reported that pretreatment DCE parameters in HCC patients who underwent radiation therapy did not significantly differ between non-progression and progression groups (19, 28) whereas an increased slope and peak observed within two weeks after radiotherapy was associated with better local response. These results were comparable with our study results in that initial DCE MRI parameters were not significantly different between non-progression and progression groups while Ve significantly increased after CCRTx compared to pretreatment DCE



MRI.  $V_e$  is defined as the extracellular extravascular space fraction ( $= K^{trans}/K_{ep}$ ) (23). After radiotherapy,  $K^{trans}$  (the volume transfer constant from blood plasma to extracellular extravascular space) might increase due to loss of vessel integrity and  $K_{ep}$  (the rate constant from extravascular extracellular space to blood plasma) might decrease due to increased extravascular extracellular space by cell death, which might result in an increase in  $V_e$  after treatment.

A higher ADC suggests lower cellularity or the presence of necrosis (19). In a study by Kim et al. (19), higher pretreatment ADC values were associated with better PFS in patients with CCRTx. These results were comparable with our study results as we found that ADC values were higher in the non-progression group than those in the progression group, although the difference between the two was not statistically significant. Furthermore, ADC values significantly increased immediately after CCRTx in the non-progression group possibly due to decreased cellularity within the HCC after treatment.

This study has several limitations. First, the number of total patients and the proportion of patients in the progression group were relatively small. Second, only a 2-dimensional evaluation of tumors was done, although three consecutive slides of MRI which included the largest tumor size were evaluated in efforts to overcome this limitation. Third, the relationship between pathology change and DCE MRI/CEUS parameters could not be determined because most patients had locally advanced HCC. They did not undergo surgery after treatment. Fourth, the number of enrolled patients was relatively small. Further studies with larger study populations are warranted in the future to investigate biomarkers that can monitor treatment response during CCRTx.

In conclusion, early treatment response and OS could be predicted by PE on CEUS before CCRTx in patients with locally advanced HCC. In addition, ADC values and  $V_e$  significantly increased after CCRTx compared to pretreatment values in the non-progression group.

### Acknowledgments

This research was supported by a research grant from Bracco Diagnostics, Inc.

### REFERENCES

1. Johnson PJ. Non-surgical treatment of hepatocellular carcinoma. *HPB (Oxford)* 2005;7:50-55

2. Bruix J, Reig M, Sherman M. Evidence-based diagnosis, staging, and treatment of patients with hepatocellular carcinoma. *Gastroenterology* 2016;150:835-853

3. Lee HS, Choi GH, Choi JS, et al. Surgical resection after down-staging of locally advanced hepatocellular carcinoma by localized concurrent chemoradiotherapy. *Ann Surg Oncol* 2014;21:3646-3653

4. Choi Y, Kim JW, Cha H, Han KH, Seong J. Overall response of both intrahepatic tumor and portal vein tumor thrombosis is a good prognostic factor for hepatocellular carcinoma patients receiving concurrent chemoradiotherapy. *J Radiat Res* 2014;55:113-120

5. Cho IR, Lee HW, Song KJ, et al. Conditional survival estimate in patients with Barcelona Clinic Liver Cancer stage B/C hepatocellular carcinoma treated with hepatic arterial infusion chemotherapy with/without concurrent radiotherapy. *Oncotarget* 2017;8:79914-79926

6. Chong JU, Choi GH, Han DH, et al. Downstaging with localized concurrent chemoradiotherapy can identify optimal surgical candidates in hepatocellular carcinoma with portal vein tumor thrombus. *Ann Surg Oncol* 2018;25:3308-3315

7. Han DH, Joo DJ, Kim MS, et al. Living donor liver transplantation for advanced hepatocellular carcinoma with portal vein tumor thrombosis after concurrent chemoradiation therapy. *Yonsei Med J* 2016;57:1276-1281

8. Jiang T, Zhu AX, Sahani DV. Established and novel imaging biomarkers for assessing response to therapy in hepatocellular carcinoma. *J Hepatol* 2013;58:169-177

9. Hsu CY, Shen YC, Yu CW, et al. Dynamic contrast-enhanced magnetic resonance imaging biomarkers predict survival and response in hepatocellular carcinoma patients treated with sorafenib and metronomic tegafur/uracil. *J Hepatol* 2011;55:858-865

10. Zhu AX, Sahani DV, Duda DG, et al. Efficacy, safety, and potential biomarkers of sunitinib monotherapy in advanced hepatocellular carcinoma: a phase II study. *J Clin Oncol* 2009;27:3027-3035

11. Wang D, Gaba RC, Jin B, et al. Perfusion reduction at transcatheter intraarterial perfusion MR imaging: a promising intraprocedural biomarker to predict transplant-free survival during chemoembolization of hepatocellular carcinoma. *Radiology* 2014;272:587-597

12. Liang PC, Ch'ang HJ, Hsu C, Chen LT, Shih TT, Liu TW. Perfusion parameters of dynamic contrast-enhanced magnetic resonance imaging predict outcomes of hepatocellular carcinoma receiving radiotherapy with or without thalidomide. *Hepatol Int* 2015;9:258-268

13. Zhou JH, Cao LH, Zheng W, Liu M, Han F, Li AH. Contrast-enhanced gray-scale ultrasound for quantitative evaluation

- of tumor response to chemotherapy: preliminary results with a mouse hepatoma model. *AJR Am J Roentgenol* 2011;196:W13-17
14. Zhou J, Zheng W, Cao L, Liu M, Han F, Li A. Antiangiogenic tumor treatment: noninvasive monitoring with contrast pulse sequence imaging for contrast-enhanced grayscale ultrasound. *Acad Radiol* 2010;17:646-651
  15. Merz M, Komljenovic D, Semmler W, Bauerle T. Quantitative contrast-enhanced ultrasound for imaging antiangiogenic treatment response in experimental osteolytic breast cancer bone metastases. *Invest Radiol* 2012;47:422-429
  16. Chung YE, Kim KW. Contrast-enhanced ultrasonography: advance and current status in abdominal imaging. *Ultrasonography* 2015;34:3-18
  17. Minami Y, Kudo M. Imaging modalities for assessment of treatment response to nonsurgical hepatocellular carcinoma therapy: contrast-enhanced US, CT, and MRI. *Liver Cancer* 2015;4:106-114
  18. Han KH, Seong J, Kim JK, Ahn SH, Lee DY, Chon CY. Pilot clinical trial of localized concurrent chemoradiation therapy for locally advanced hepatocellular carcinoma with portal vein thrombosis. *Cancer* 2008;113:995-1003
  19. Kim KA, Park MS, Ji HJ, et al. Diffusion and perfusion MRI prediction of progression-free survival in patients with hepatocellular carcinoma treated with concurrent chemoradiotherapy. *J Magn Reson Imaging* 2014;39:286-292
  20. Korpisalo P, Hytonen JP, Laitinen JT, et al. Ultrasound imaging with bolus delivered contrast agent for the detection of angiogenesis and blood flow irregularities. *Am J Physiol Heart Circ Physiol* 2014;307:H1226-1232
  21. Park HJ, Griffin RJ, Hui S, Levitt SH, Song CW. Radiation-induced vascular damage in tumors: implications of vascular damage in ablative hypofractionated radiotherapy (SBRT and SRS). *Radiat Res* 2012;177:311-327
  22. Rockwell S, Dobrucki IT, Kim EY, Marrison ST, Vu VT. Hypoxia and radiation therapy: past history, ongoing research, and future promise. *Curr Mol Med* 2009;9:442-458
  23. Zahra MA, Hollingsworth KG, Sala E, Lomas DJ, Tan LT. Dynamic contrast-enhanced MRI as a predictor of tumour response to radiotherapy. *Lancet Oncol* 2007;8:63-74
  24. Niizawa G, Ikegami T, Matsuzaki Y, et al. Monitoring of hepatocellular carcinoma, following proton radiotherapy, with contrast-enhanced color Doppler ultrasonography. *J Gastroenterol* 2005;40:283-290
  25. Thng CH, Koh TS, Collins D, Koh DM. Perfusion imaging in liver MRI. *Magn Reson Imaging Clin N Am* 2014;22:417-432
  26. Chen BB, Hsu CY, Yu CW, et al. Dynamic contrast-enhanced MR imaging of advanced hepatocellular carcinoma: comparison with the liver parenchyma and correlation with the survival of patients receiving systemic therapy. *Radiology* 2016;281:454-464
  27. Hsu C, Yang TS, Huo TI, et al. Vandetanib in patients with inoperable hepatocellular carcinoma: a phase II, randomized, double-blind, placebo-controlled study. *J Hepatol* 2012;56:1097-1103
  28. Liang PC, Ch'ang HJ, Hsu C, Tseng SS, Shih TT, Wu Liu T. Dynamic MRI signals in the second week of radiotherapy relate to treatment outcomes of hepatocellular carcinoma: a preliminary result. *Liver Int* 2007;27:516-528