



# Patterns of ischemic injury on brain images in neonatal group B Streptococcal meningitis

Seo Yeol Choi, MD<sup>1</sup>, Jong-Wan Kim, PhD<sup>2</sup>, Ji Won Ko, MD<sup>1</sup>, Young Seok Lee, MD, PhD<sup>3</sup>, Young Pyo Chang, MD, PhD<sup>1</sup> <sup>1</sup>Department of Pediatrics, Dankook University College of Medicine, Cheonan, <sup>2</sup>Institute of Tissue Regeneration Engineering (ITREN), Dankook University, Cheonan, <sup>3</sup>Department of Radiology, Dankook University College of Medicine, Cheonan, Korea

**Purpose:** This study investigated patterns of ischemic injury observed in brain images from patients with neonatal group B Streptococcal (GBS) meningitis.

Methods: Clinical findings and brain images from eight term or near-term newborn infants with GBS meningitis were reviewed.

**Results:** GBS meningitis was confirmed in all 8 infants via cerebrospinal fluid (CSF) analysis, and patients tested positive for GBS in both blood and CSF cultures. Six infants (75.0%) showed early onset manifestation of the disease (<7 days); the remaining 2 (25.0%) showed late onset manifestation. In 6 infants (75%), cranial ultrasonography showed focal or diffuse echogenicity, suggesting hypoxic-ischemic injury in the basal ganglia, cerebral hemispheres, and periventricular or subcortical white matter; these findings are compatible with meningitis. Findings from magnetic resonance imaging (MRI) were compatible with bacterial meningitis, showing prominent leptomeningeal enhancement, a widening echogenic interhemisphere, and ventricular wall thickening in all infants. Restrictive ischemic lesions observed through diffusion-weighted imaging were evident in all eight infants. Patterns of ischemic injury as detected through MRI were subdivided into 3 groups: 3 infants (37.5%) predominantly showed multiple punctuate lesions in the basal ganglia, 2 infants (25.0%) showed focal or diffuse cerebral infarcts, and 3 infants (37.5%) predominantly showed focal subcortical or periventricular white matter lesions. Four infants (50%) showed significant developmental delay or cerebral palsy.

**Conclusion:** Certain patterns of ischemic injury are commonly recognized in brain images from patients with neonatal GBS meningitis, and this ischemic complication may modify disease processes and contribute to poor neurologic outcomes.

Key words: Neonate, Streptococcus agalactiae, Meningitis, Brain ischemia, Magnetic resonance imaging

# Introduction

Neonatal bacterial meningitis is a serious and potentially life-threatening central nervous system (CNS) infection. It is associated with a variety of neurologic complications including seizure, hydrocephalus, arachnoiditis, subdural empyema, and encephalopathy.<sup>1)</sup> Neonatal bacterial meningitis occurs usually with concomitant bacteremia, and group B *Streptococcus* (GBS) infection is responsible for 40%–50% of cases.<sup>2,3)</sup> GBS meningitis can manifest early (before 1 week of age) by vertical transmission, late (1 week to 3 months of age), or very late (after 3 months of age) by interpersonal or nosocomial horizontal transmission.<sup>4,5)</sup> In South Korean studies of GBS meningitis, most cases showed late onset manifestation,<sup>6,7)</sup> with one report of a nosocomial GBS infection outbreak.<sup>8)</sup>

Meningeal inflammation in neonatal bacterial meningitis extends to the brain parenchyma, causing various complications that include cerebritis, cerebral edema, and Corresponding author: Young Pyo Chang, MD, PhD Department of Pediatrics, Dankook University Medical College, 119 Dandae-ro, Dongnam-gu, Cheonan 31116, Korea Tel: +82-41-550-3937 Fax: +82-41-556-0524 E-mail: ychang@dankook.ac.kr https://orcid.org/0000-0002-5262-6561

Received: 8 September, 2017 Revised: 1 November, 2017 Accepted: 9 November, 2017

Copyright © 2018 by The Korean Pediatric Society

This is an open-access article distributed under the terms of the Creative Commons Attribution Non-Commercial License (http://creativecommons.org/ licenses/by-nc/4.0/) which permits unrestricted noncommercial use, distribution, and reproduction in any medium, provided the original work is properly cited. impaired cerebrospinal fluid (CSF) circulation, which results in hydrocephalus.<sup>9,10</sup> Also, prothrombotic process in the cerebral vasculature due to regional infection and inflammation can result in arterial and/or venous infarction.<sup>11-13</sup> In a large series of 166 children with perinatal and childhood meningitis, ischemic injury in the brain was identified in 10% of patients.<sup>12</sup> Suggested mechanisms for cerebral ischemic injury in bacterial meningitis include direct invasion of infection/inflammation with prothrombic process resulting in arterial and/or venous infarction, hematological disturbances causing hypercoagulable states, cardiovascular disorders causing distant embolisms, and systemic hypotension.<sup>13</sup> However, the precise mechanism for cerebral ischemic injury in neonatal bacterial meningitis, particularly in GBS infection, is still unclear.

Several recent brain imaging studies reported specific patterns of cerebrovascular injury in neonatal meningitis including arterial stroke and venous thrombosis.<sup>5,13,14)</sup> These findings indicate that ischemic injury associated with neonatal meningitis could modify the disease process and contribute to severe neurologic outcomes.<sup>11,12,15,16</sup> In this case series study, we report the specific patterns of ischemic injury identified on the brain images by cranial ultrasonography (US) and brain magnetic resonance imaging (MRI) in cases of neonatal GBS meningitis and the relationship of these patterns with neurodevelopmental outcomes.

### Material and methods

#### 1. Subjects

Eight term or near-term newborn infants with GBS meningitis were identified from the database of Dankook University Hospital for the 3 years from 2013 to 2015. The 8 infants fulfilled the following criteria, based on the previous studies<sup>5,17]</sup>: (1) gestational age (GA)>35 weeks, (2) <28 days of age at presentation of meningitis, (3) bacterial meningitis identified by clinical findings of CNS infection and confirmed by laboratory findings, usually defined as CSF white blood cell (WBC) count >50/mm<sup>3</sup>, and (4) GBS-positive CSF or blood culture. All eight infants with GBS meningitis underwent cranial US and brain MRI including diffusion weighted imaging (DWI) during admission.

#### 2. Brain imaging

Cranial US was performed by the bedside in the neonatal intensive care unit using a IU-22 US equipped with a 5–12 MHz linear array (Philips Medical Systems, Bothell, WA, USA). Brain MRI was performed using a 1.5 Tesla medical system (GE, Milwaukee, WI. USA). Brain MRI examination included axial T1-weighted image and T2-weighted image, fluid attenuated inversion recovery, DWI, and apparent diffusion coefficient. All images of cranial US and brain MRI were retrospectively reviewed and analyzed by a pediatric radiologist and a neonatologist. Lesions clearly suspected as arterial

stroke or focal cerebral infarct were usually observed.

Infants were sedated with oral chloral hydrate (30–50 mg/kg) under the supervision of an attending physician during the MRI examination. Oxygen saturation was monitored during examination. Earnuffs were used to minimize noise exposure.

#### 3. Clinical findings and laboratory findings

Perinatal and neonatal clinical characteristics of infants and laboratory findings including CSF analysis were retrospectively reviewed.

#### 4. Neurodevelopmental outcomes

Neurodevelopmental outcomes were observed between 1 and 2 years of age, based on physical examination and/or Bayley II neurodevelopmental examination. Cerebral palsy was considered as neurologic disorder characterized by muscular impairment caused by nonprogressive brain damage, and significant developmental delay was defined as MDI (mental developmental index) or PDI (psychomotor developmental index) <70 in the Bayley II examination.

#### Results

#### 1. Clinical characteristics

Mean age of the eight infants at initial presentation was 7.1±5.9 days (range, 1-17 days). Five infants were male (62.5%). Six infants (75.0%) were in early onset (<7 days) and 2 (25.0%) were in late onset (>6 days). Seven infants were born at term with their GA>36 weeks and one was a late preterm with a GA of 35 weeks+4 days. The mean birth weight was 3,185.0±360.4 g (range, 2,820-3,860 g). One birth (12.5%) was by cesarean section. All eight infants were outborn. All infants had severe CSF pleocytosis, elevated CSF protein, and low CSF glucose level. Mean WBC count, protein and glucose levels of CSF were 6,768.5±7,179.2/mm<sup>3</sup> (range, 468-21,960/mm<sup>3</sup>), 457.9±286.6 mg/dL (range, 138.3-800.0 mg/dL), and 11.6±12.9 mg/dL (range, 0-39 mg/dL), respectively. GBS was detected in both CSF and blood cultures in all eight infants (Table 1). Maternal screening and antibiotic prophylaxis for GBS during pregnancy were not done in all cases. Other perinatal histories were non-specific and significant perinatal and maternal risk factors for GBS infection, such as premature rupture of membrane >18 hours, fetal distress, and low Apgar score <7 at 5 minutes, were not found. Initial clinical presentations were nonspecific and included fever, lethargy, irritability, respiratory distress, and poor feeding, etc.

#### 2. Complications associated with GBS meningitis

Five infants (62.5%) displayed clinical seizures and were treated with antiepileptic medication, 3 (37.5%) had pneumonia, and 1 (12.5%) was treated with inhaled nitric oxide for persistent pul-

#### Table 1. Clinical and laboratory findings

Case No.	Sex	Age of onset (day)	GA (wk)	BW (g)	Type of - delivery	CSF cell count			Initial ampirical	Antibiotico ofter	Ago of MDI
						WBC (/mm <sup>3</sup> )	Protein (mg/dL)	Glucose (mg/dL)	Initial empirical antibiotics	Antibiotics after culture result	Age at MRI (day)
1	М	5	35+4	3,000	Vaginal	2,280	558	1	AMP+CTX	PEN+CTX	14
2	Μ	4	41 <sup>+2</sup>	3,100	Vaginal	12,120	162.8	39	AMP+GEN	PEN+CTX	9
3	F	15	40+0	2,860	Vaginal	5,760	346	7	AMP+CTX	PEN	28
4	Μ	1	39 <sup>+6</sup>	3,560	Vaginal	468	138.3	16	AMP+CTX	PEN+CTX	15
5	Μ	17	40+0	3,860	CS	720	700	0	VAN+CTX	PEN+CTX	34
6	F	8	39+4	3,020	Vaginal	5,800	784.8	1	AMP+CTX	PEN+CTX	17
7	Μ	1	38+2	2,820	Vaginal	21,960	800	13	AMP+CTX	PEN+CTX	12
8	F	6	38+1	3,260	Vaginal	5,040	173.9	16	AMP+CTX	PEN+CTX	11

GA, gestational age; BW, birth weight; CS, cesarean section; CSF, cerebral spinal fluid; WBC, white blood cell; AMP, ampicillin; CTX, cefotaxime; GEN, gentamicin; VAN, vancomycin; PEN, penicillin-G; MRI, magnetic resonance imaging.

# Table 2. Complications associated with group B Streptococcal meningitis (n=8)

(11-0)	
Complication	No. (%)
Seizure	5 (62.5)
Pneumonia	3 (37.5)
Persistent pulmonary hypertension of newborn	1 (12.5)
Support with mechanical ventilation	4 (50.0)
Use of inotropics due to hemodynamic instability	2 (25.0)
CRRT with ARF and MODS	1 (12.5)

CRRT, continuous renal replacement therapy; ARF, acute renal failure; MODS, multiple organ dysfunction syndrome.

monary hypertension of newborn. Four (50.0%) required respiratory support with mechanical ventilation, 2 (25.0%) were treated with inotropic drugs due to hemodynamic instability, and 1 (12.5%) was treated with continuous renal replacement therapy due to acute renal failure and multiple organ dysfunction syndrome (Table 2). All infants were treated with a combination of appropriate antibiotics (Table 1). Mean duration of antibiotics was 40.6±15.6 days (range, 23–66 days).

#### 3. Brain imaging

Mean age at Initial examination of cranial US was 8.6±7.1 days (range, 1–21 days). Initial US in 5 infants (62.5%) showed findings compatible with meningitis, which included leptomeningeal thickening, increased ventricular wall thickening, widening echogenic interhemispheric space, and fluid collection in subdural or subarachnoid space. In 6 infants (75%), cranial US showed focal or diffuse increased echogenicity that was suggestive of hypoxicischemic injury with findings compatible with meningitis. Particularly, increased echogenicity in the basal ganglia was shown on cranial US in 2 infants (cases 1 and 7), and diffuse parenchymal echogenicity in 4 infants (cases 1, 3, 4, and 6) (Figs. 1, 2; Table 3).

Mean age at initial examination of brain MRI was 17.5±8.8 days (range, 9–34 days) (Table 1). The initial findings of brain MRI

usually showed the prominent leptomeningeal enhancement and ventricular wall thickening compatible with bacterial meningitis. Also, restrictive lesions suggesting ischemic injury on the DWI were observed in all 8 infants. Patterns of ischemic injury on the brain MRI were subdivided into 3 groups: predominant multiple punctuate lesions in the basal ganglia in 3 cases (37.5%) (cases 1, 3, and 7), focal or diffuse cerebral infarcts in 2 cases (25.0%) (cases 4 and 5), and predominant focal subcortical or periventricular white matter lesions in 3 cases (37.5%) (cases 2, 6, and 8) (Figs. 1, 2; Table 3).

#### 4. Neurodevelopmental outcomes

Four infants (50%) showed significant developmental delay or cerebral palsy between 1 and 2 years of age (Table 3). Neurodevelopmental outcomes according to patterns of ischemic injury on the brain MRI were investigated: basal ganglia lesions in 1 of 4 infants (case 7), predominant subcortical or periventricular white matter lesion in 2 of 4 infants (cases 2 and 6), and diffuse bilateral cerebral infarcts in 1 of 4 infants (case 5). No infant displayed seizure or recurrence of stroke since discharge.

#### Discussion

In this small case-series study, patterns of cerebral ischemic injury were identified on the brain images of neonatal GBS meningitis. This ischemic injury could greatly affect or aggravate brain damage caused by inflammation in bacterial meningitis. It is presumed that this may be closely related to poor neurological outcomes.

Neonatal bacterial meningitis often occurs concomitantly with the onset of bacteremia, especially those caused by GBS or Gramnegative pathogens like *Escherichia coli*.<sup>1,18,19</sup> GBS is associated with various neurologic complications including cerebritis and ventriculitis by the spread of inflammation to adjacent brain parenchyma.<sup>6,10</sup> In addition, cerebral ischemic injury is commonly

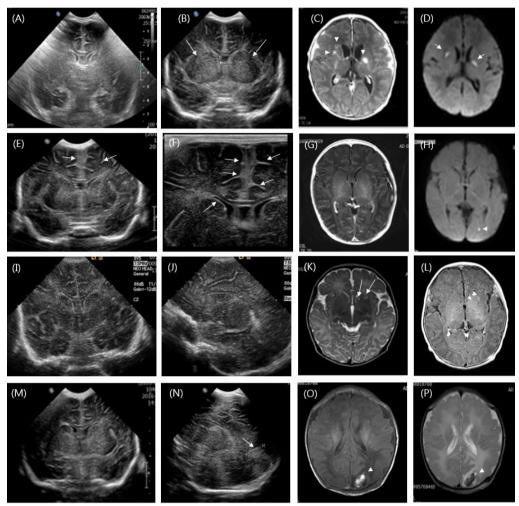

Fig. 1. (A-D) Initial coronal ultrasonography of a 6-day-old boy shows diffuse increased echogenicity of the cerebral hemispheres. Ultrasonography conducted 3 days later in the same boy shows increased echogenicity in the both basal ganglia (long arrows). Magnetic resonance imaging (MRI) shows enhanced leptomeningeal thickening and linear enhancement along the ventricular wall with multiple enhanced lesions in both basal ganglia and focal rounded lesions in the head of the right caudate nucleus on an axial T1-weighted image (arrowheads); further, MRI shows multiple restricted lesions in the caudate nucleus and thalamus via diffusion-weighted imaging (DWI) (short arrows). (E-H) Cranial ultrasonography of a 4-day-old boy shows echogenic widening of the anterior interhemispheric fissure with leptomeningeal thickening and ventricular ependymal echogenicity (long arrows). MRI findings demonstrate prominent leptomeningeal enhancement on an axial T1-weighted image and a tiny restrictive lesion in the left occipital region on a DWI (arrowhead). (I-L) Cranial ultrasonography of a 16-day-old girl shows obliteration of ventricles with diffuse increased parenchymal echogenicity. MRI shows multiple lesions with high signal intensities in the head of the right caudate nucleus on a T2-weighted image (long arrows); one of these lesions is enhanced on a T1-weighted image (arrowhead). (M-P) Cranial ultrasonography of a 1-day-old boy shows diffuse increased parenchymal echogenicity, as seen with hypoxic ischemic encephalopathy, and ultrasonography from 3 days later shows a newly developed rounded echogenic lesion in the left occipital lobe (long arrow). MRI shows a subcortical heterogenous signal intensity mass lesion in the left occipital lobe on T1- and T2-weighted images without significant enhancement, suggesting hemorrhagic infarct (arrowheads).

associated with neonatal bacterial meningitis and may affect later neurodevelopmental outcomes.<sup>11,12,15,16</sup> In 2 small case-series studies, patterns of cerebral ischemic injury were commonly observed on the brain MRI in infants with GBS meningitis,<sup>5,17</sup> similar to the results of this study.

Local inflammation of the meninges in cases of meningoence-

phalitis can extend to the adjacent blood vessels, resulting in arteriritis,<sup>13,20)</sup> and the regional inflammation may promote platelet aggregation, regional thrombosis, and subsequent arterial occlusion, resulting in stroke.<sup>5,11,12,21)</sup> However, the precise mechanism for cerebral ischemic injury in neonatal bacterial meningitis is not well understood.

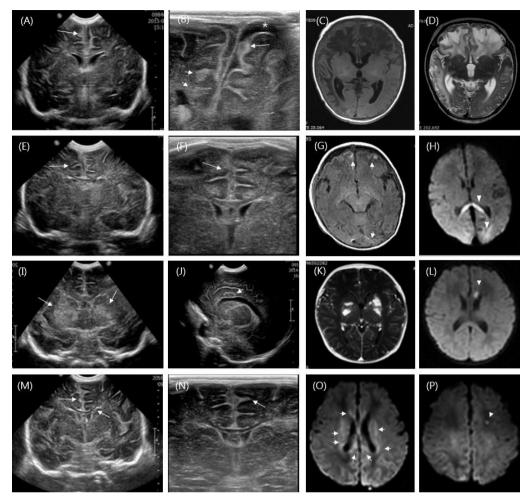

Fig. 2. (A–D) Cranial ultrasonography in a 20-day-old boy shows prominent frontal leptomeningeal thickening and a widening interhemispheric fissure. Subarachnoid spaces with dirty echogenic materials (long arrow) on linear high frequency ultrasound are shown with subdural fluid collection (\*). Focal echogenic lesions are also shown in the right periventricular white matter and frontal subcortical area (short arrows). Magnetic resonance imaging (MRI) shows diffuse patchy bilateral encephalomalacia in both fronto-temporo-parietal lobes. (E-H) Coronal ultrasonography in an 8-day-old girl shows diffuse parenchymal echogenicity with obliterated ventricles. Leptomeningeal thickening and a widening interhemispheric fissure are shown using linear high frequency ultrasonography (long arrows). MRI shows multiple focal high signal lesions in the frontal and occipital subcortical areas on a T1-weighted image (short arrows). High signal intensity lesions are evident via diffusion-weighted imaging (DWI) in the splenium of the corpus callosum and in both occipital subcortical areas (arrowheads). (I-L) Coronal ultrasonography in a 1-day-old boy shows increased echogenicity in both basal ganglia (long arrows) and oval-shaped lesions in the left cingulate gyrus (short arrow). MRI demonstrates multiple enhanced high signal T1-weighted echogenic lesions in both basal ganglia; further, MRI shows a focal restricted lesion in the genu of the corpus callosum via DWI (arrowhead). (M-P) Cranial sonography in a 6-day-old girl shows echogenic widening of the anterior interhemispheric fissure with leptomeningeal enhancement and ventricular ependymal echogenicity (long arrows). Areas of high signal intensity in the corpus callosum and periventricular area (short arrows) and focal restrictive lesions in the left frontal horn of the lateral ventricle are also shown via DWI (arrowhead).

Brain imaging is important in evaluating acute brain injury and predicting prognosis in neonatal bacterial meningitis.<sup>11,14,22</sup> Cranial US is a noninvasive and inexpensive bedside tool, and examinations can be repeated as often as necessary. It is an important tool for initial evaluation of suspected acute brain injury in infants with CNS infection. Possible ultrasonographic findings of bacterial meningitis in neonates are wide echogenic sulci, enhanced leptomeningeal

thickening, ventricular wall thickening with ventriculomegaly, hydrocephalus, and change in brain parenchymal echogenicity.<sup>9,23)</sup> Such abnormal findings were observed in 61%–73% of cases in previous studies in acute phase of bacterial meningitis.<sup>24–28)</sup> In addition, increased diffuse or local brain parenchymal echogenicity is commonly found on the cranial US in bacterial meningitis.<sup>23)</sup> These lesions on the cranial US are thought to result from the pene-

Case No.	Ultrasonography	MRI	DD or CP
1	Diffuse increased echogenicity of the cerebral hemispheres. Bilateral increased echogenicity in both BG Leptomeningeal thickening and ventricular ependymal, increased echogenicity in interhemispheric fissure	Enhanced leptomeningeal thickenings and linear enhancement along the ventricular wall Enhanced multiple lesions in both BG and multiple restricted lesions in the caudate nucleus and thalamus on DWI	Normal
2	Widening of anterior interhemispheric fissure Leptomeningeal thickening and ventricular ependymal echogenicity Diffuse echogenic fluid collection in subdural space of both cerebral convexity	Prominent leptomeningeal enhancement A tiny restrictive lesion in the left occipital region on DWI	DD
3	Diffuse increased parenchymal echogenicity with obliteration of ventricles	Multiple high signal intensities in the head of the right caudate nucleus Leptomeningeal enhancement	Normal
4	Diffuse increased parenchymal echogenicity	Hemorrhagic infarct in the left occipital lobe	DD, CP
5	Prominent leptomeningeal thickening and ventricular ependymal echogenicity Widening interhemispheric fissure with dense dirty subarachnoidal echogenic materials and subdural fluid collection. Focal echogenic lesions on the periventricular white matter and frontal subcortical area	Diffuse bilateral patch encephalomalacia on both fronto-temporo- parietal lobe.	DD, CP
6	Diffuse parenchymal echogenicity with obliterated ventricles and sulci Leptomeningeal thickening and widening of interhemispheric fissure due to fluid collection	Multiple focal high signal lesions in frontal and occipital areas High signal intensity lesion on DWI in the splenium of corpus callosum and both occipital subcortical areas	Normal
7	Increased echogenicity in both BG	Multiple enhanced high signal T1-weighted echogenic lesions in both BG Focal restricted lesion in the genu of the corpus callosum on DWI.	DD
8	Echogenic widening of anterior interhemispheric fissure Leptomeningeal enhancement and ventricular ependymal enhancement	High signal intensities in the corpus callosum and periventricular area, and focal restrictive lesion in the left frontal horn of lateral ventricle on DWI.	Normal

#### Table 3. Brain imaging findings and neurodevelopmental outcomes in group B Streptococcal meningitis

BG, basal ganglia; MRI, magnetic resonance imaging; DWI, diffusion weighted images; DD, developmental delay; CP, cerebral palsy.

tration of organisms from blood vessels into the surrounding brain parenchyma subsequently inducing inflammation, and may be also associated with hypoxia-ischemia.<sup>23,29)</sup> The results of this study, similar to the results of previous studies, suggest that increased parenchymal echogenicity on cranial US might be associated with hypoxic-ischemic injury, which has been more clearly demonstrated by brain MRI.<sup>5,17)</sup> Presently, focal or diffuse increased echogenicity suggesting hypoxia-ischemia were observed in 6 of the infants using cranial US, along with evidence of meningitis, such as leptomeningeal thickening, increased ventricular wall thickening, wide echogenic interhemispheric space, and fluid collection in the subdural or subarachnoid space. However, cranial US is not an appropriate tool to detect cortical or subcortical lesions, and lesions in the posterior fossa, and is not the best imaging technique to detect subtle white matter lesions.<sup>22,30</sup>

On the other hand, brain MRI is a more appropriate tool to detect the pattern of brain structural injury. The initial findings of the brain MRI in this study were usually compatible with those in bacterial meningitis, such as prominent leptomeningeal enhancement and ventricular wall thickening. In addition, in all 8 infants, the patterns of ischemic injury were detected on the brain MRI including DWI. Patterns of ischemic injury on the brain MRI were subdivided into 3 groups: predominant multiple punctuate lesions in the basal ganglia in 3 infants (37.5%), focal or diffuse cerebral infarcts in 2 infants (25.0%), and predominant focal subcortical or periventricular white matter lesions in 3 infants (37.5%). However, we could not identify the association between specific patterns of ischemic injury on the brain MRI and neurodevelopmental outcomes, since the number of infants enrolled was too small and the duration of follow-up for neurodevelopment was short.

Usually, it is presumed that major cerebral arteries entering through the subarachnoid space are involved in the deep injury pattern in basal ganglia, and consequently gray matter and white matter are thought to be damaged.<sup>4,21)</sup> As mentioned before, the suggested mechanism of ischemic injury accompanying the inflammation in bacterial meningitis is that regional inflammation may promote platelet aggregation, regional thrombosis, and subsequent arterial occlusion.<sup>5,11,12,21)</sup> The precise mechanism remains unclear. A previous study suggested that subarachnoid inflammation directly invades the major vessels of the circle of Willis and the smaller perforating lenticulostriate and thalamostriate arteries, and affects both pial arteries and the veins.<sup>4)</sup> Further studies including detailed angiographic imaging are necessary.

Among the infants enrolled in this study, 6 (75%) were early onset (before 1 week of age) and all 8 had invasive GBS disease. However, in South Korean studies of GBS meningitis, most cases showed late onset manifestation, especially after 3rd week of age.<sup>6,7)</sup> This difference may suggest the possibility of recent changes in the prevalence and epidemiology of invasive GBS infection in Korea. The previous studies for prevalence of maternal GBS colonization in Korea have reported that the colonization rate of GBS is very low compared to other countries (1.96%–8% vs. 20%–30%).<sup>31-33</sup> Therefore, the results of this study may suggest that the rate of GBS colonization has been likely to increase in Korea, and this tendency may be reflected in the results of this study. Further study for GBS prevalence in pregnancy is needed and routine maternal screening for GBS infection with antibiotic prophylaxis is also necessary in South Korea.

All infants in this study had proven GBS infection in both CSF and blood culture, but no infant underwent serotype identification. Therefore, we could not identify the correlation associated with serotype difference. Other limitations of this study are the retrospective observational nature of the study on the basis of the brain images and the small number of subjects. However, despite the above limitations, the results of this study clearly demonstrate that ischemic injury is commonly associated with GBS meningitis in neonates, and specific injury patterns could be identified on the brain images of GBS meningitis. So, we can suggest that management for neonatal GBS meningitis in acute phase should be considered to include anticoagulants in addition to rapid appropriate antibiotics to prevent further brain damage by ischemia and for better neurodevelopmental outcomes.

In conclusion, we suggest that cerebral ischemic injury is a common complication of neonatal GBS meningitis, which is identified on the brain images. This ischemic complication may modify the disease process and contribute to later poor neurologic outcomes. In neonatal bacterial meningitis, brain image studies including angiography have to be performed during the acute phase and the appropriate management including anticoagulant should be considered if there is evidence of arterial ischemic stroke or venous thrombosis.

# **Conflicts of interest**

No potential conflict of interest relevant to this article was reported.

# References

- Chu SM, Hsu JF, Lee CW, Lien R, Huang HR, Chiang MC, et al. Neurological complications after neonatal bacteremia: the clinical characteristics, risk factors, and outcomes. PLoS One 2014;9:e105294.
- 2. Heath PT, Nik Yusoff NK, Baker CJ. Neonatal meningitis. Arch Dis Child Fetal Neonatal Ed 2003;88:F173-8.
- 3. Ku LC, Boggess KA, Cohen-Wolkowiez M. Bacterial meningitis in

infants. Clin Perinatol 2015;42:29-45

- Berardi A, Rossi C, Lugli L, Creti R, Bacchi Reggiani ML, Lanari M, et al. Group B streptococcus late-onset disease: 2003-2010. Pediatrics 2013;131:e361-8.
- 5. Hernández MI, Sandoval CC, Tapia JL, Mesa T, Escobar R, Huete I, et al. Stroke patterns in neonatal group B streptococcal meningitis. Pediatr Neurol 2011;44:282-8.
- Cheong J, Byun SY, Kim MJ. Group B streptococcal meningitis in neonate: 2001-2011. Korean J Perinatol 2013;24:142-7.
- 7. Lee SY, You SJ, Kim DS, Ko TS. Clinical study of group B beta-Hemolytic streptococcal meningitis. J Korean Pediatr Soc 2003;46: 1224-9.
- Kim HJ, Kim SY, Seo WH, Choi BM, Yoo Y, Lee KH, et al. Outbreak of late-onset group B streptococcal infections in healthy newborn infants after discharge from a maternity hospital: a case report. J Korean Med Sci 2006;21:347-50.
- 9. Yikilmaz A, Taylor GA. Sonographic findings in bacterial meningitis in neonates and young infants. Pediatr Radiol 2008;38:129-37.
- Briand C, Levy C, Baumie F, Joao L, Béchet S, Carbonnelle E, et al. Outcomes of bacterial meningitis in children. Med Mal Infect 2016; 46:177-87.
- Bodilsen J, Dalager-Pedersen M, Schønheyder HC, Nielsen H. Stroke in community-acquired bacterial meningitis: a Danish populationbased study. Int J Infect Dis 2014;20:18-22.
- Chang CJ, Chang WN, Huang LT, Chang YC, Huang SC, Hung PL, et al. Cerebral infarction in perinatal and childhood bacterial meningitis. QJM 2003;96:755-62.
- Takeoka M, Takahashi T. Infectious and inflammatory disorders of the circulatory system and stroke in childhood. Curr Opin Neurol 2002; 15:159-64.
- 14. Chatue Kamga HB. Neuroimaging complication of neonatal meningitis in full-term and near-term newborns: a retrospective study of one center. Glob Pediatr Health 2016;3:2333794X16681673.
- Katchanov J, Heuschmann PU, Endres M, Weber JR. Cerebral infarction in bacterial meningitis: predictive factors and outcome. J Neurol 2010;257:716-20.
- Snyder RD, Stovring J, Cushing AH, Davis LE, Hardy TL. Cerebral infarction in childhood bacterial meningitis. J Neurol Neurosurg Psychiatry 1981;44:581-5.
- Tibussek D, Sinclair A, Yau I, Teatero S, Fittipaldi N, Richardson SE, et al. Late-onset group B streptococcal meningitis has cerebrovascular complications. J Pediatr 2015;166:1187-92.
- May M, Daley AJ, Donath S, Isaacs D; Australasian Study group for neonatal infections. Early onset neonatal meningitis in Australia and New Zealand, 1992-2002. Arch Dis Child Fetal Neonatal Ed 2005; 90:F324-7.
- Synnott MB, Morse DL, Hall SM. Neonatal meningitis in England and Wales: a review of routine national data. Arch Dis Child 1994;71:F75-80.
- Mineyko A, Kirton A. Mechanisms of pediatric cerebral arteriopathy: an inflammatory debate. Pediatr Neurol 2013;48:14–23.
- Amayo EO, Kayima JK, Joshi MD. Platelet functions in patients with meningococcal meningitis at the Kenyatta National Hospital, Nairobi. East Afr Med J 2002;79:405-7
- 22. Rademaker KJ, Uiterwaal CS, Beek FJ, van Haastert IC, Lieftink AF, Groenendaal F, et al. Neonatal cranial ultrasound versus MRI and neurodevelopmental outcome at school age in children born preterm. Arch Dis Child Fetal Neonatal Ed 2005;90:F489-93.
- Gupta N, Grover H, Bansal I, Hooda K, Sapire JM, Anand R, et al. Neonatal cranial sonography: ultrasound findings in neonatal meningitis-a pictorial review. Quant Imaging Med Surg 2017;7:123-31.
- 24. Han BK, Babcock DS, McAdams L. Bacterial meningitis in infants:

sonographic findings. Radiology 1985;154:645-50.

- Mahajan R, Lodha A, Anand R, Patwari AK, Anand VK, Garg DP. Cranial sonography in bacterial meningitis. Indian Pediatr 1995;32: 989-93.
- Raju VS, Rao MN, Rao VS. Cranial sonography in pyogenic meningitis in neonates and infants. J Trop Pediatr 1995;41:68–73.
- Soni JP, Gupta BD, Soni M, Gupta M, Dabi DR, Nemal KR. Cranial ultrasonic assessment of infants with acute bacterial meningitis. Indian Pediatr 1994;31:1337-43.
- Arrumugham R, Katariya S, Singhi P, Singhi S, Suri S, Walia BN. Sonography in pyogenic meningitis. Indian Pediatr 1994;31:1329-36.
- 29. Abels L, Lequin M, Govaert P. Sonographic templates of newborn perforator stroke. Pediatr Radiol 2006;36:663-9.
- 30. Roelants-van Rijn AM, Groenendaal F, Beek FJ, Eken P, van Haastert

IC, de Vries LS. Parenchymal brain injury in the preterm infant: comparison of cranial ultrasound, MRI and neurodevelopmental outcome. Neuropediatrics 2001;32:80-9.

- Lee BK, Song YR, Kim MY, Yang JH, Shin JH, Seo YS, et al. Epidemiology of group B streptococcus in Korean pregnant women. Epidemiol Infect 2010;138:292-8.
- Choi KU, Koh SK, Lee JY, Park JH, Hwang SO, Lee BI, et al. Clinical significance of group B streptococcal infection in pregnant women. Korean J Obstet Gynecol 2002;45:811-5.
- 33. Madhi SA, Dangor Z, Heath PT, Schrag S, Izu A, Sobanjo-Ter Meulen A, et al. Considerations for a phase-III trial to evaluate a group B Streptococcus polysaccharide-protein conjugate vaccine in pregnant women for the prevention of early- and late-onset invasive disease in young-infants. Vaccine 2013;31 Suppl 4:D52-7.