Clinical Article

J Korean Neurosurg Soc 60 (4) : 433-440, 2017 https://doi.org/10.3340/jkns.2015.0909.006

Preservation of Motion at the Surgical Level after Minimally Invasive Posterior Cervical Foraminotomy

Young-Seok Lee, M.D.,¹ Young-Baeg Kim, M.D., Ph.D.,² Seung-Won Park, M.D., Ph.D.,² Dong-Ho Kang, M.D., Ph.D.¹

Department of Neurological Surgery,¹ Gyeongsang National University School of Medicine, Jinju, Korea Department of Neurosurgery,² Chung-Ang University College of Medicine, Seoul, Korea

Objective : Although minimally invasive posterior cervical foraminotomy (MI-PCF) is an established approach for motion preservation, the outcomes are variable among patients. The objective of this study was to identify significant factors that influence motion preservation after MI-PCF.

Methods : Forty-eight patients who had undergone MI-PCF between 2004 and 2012 on a total of 70 levels were studied. Cervical parameters measured using plain radiography included C2–7 plumb line, C2–7 Cobb angle, T1 slope, thoracic outlet angle, neck tilt, and disc height before and 24 months after surgery. The ratios of the remaining facet joints after MI-PCF were calculated postoperatively using computed tomography. Changes in the distance between interspinous processes (DISP) and the segmental angle (SA) before and after surgery were also measured. We determined successful motion preservation with changes in DISP of ≤ 3 mm and in SA of $\leq 2^{\circ}$.

Results : The differences in preoperative and postoperative DISP and SA after MI-PCF were 0.03 ± 3.95 mm and $0.34\pm4.46^{\circ}$, respectively, fulfilling the criteria for successful motion preservation. However, the appropriate level of motion preservation is achieved in cases in which changes in preoperative and postoperative DISP and SA motions are 55.7 and 57.1%, respectively. Based on preoperative and postoperative divided into three groups, and the characteristics of each group were compared. Among these, the only statistically significant factor in motion preservation was preoperative disc height (Pearson's correlation coefficient=0.658, p<0.001). The optimal disc height for motion preservation in regard to DISP ranges from 4.18 to 7.08 mm.

Conclusion : MI-PCF is a widely accepted approach for motion preservation, although desirable radiographic outcomes were only achieved in approximately half of the patients who had undergone the procedure. Since disc height appears to be a significant factor in motion preservation, surgeons should consider disc height before performing MI-PCF.

Key Words : Minimally invasive posterior cervical foraminotomy · Motion change · Motion preservation · Disc height.

• Received : September 9, 2015 • Revised : December 16, 2015 • Accepted : December 16, 2015

• Address for reprints : Young-Baeg Kim, M.D., Ph.D.

Department of Neurosurgery, Chung-Ang University College of Medicine, 102 Heukseok-ro, Dongjak-gu, Seoul 06973, Korea Tel : +82-2-6299-1607, Fax : +82-2-6299-2069, E-mail : ybkim1218@gmail.com

This is an Open Access article distributed under the terms of the Creative Commons Attribution Non-Commercial License (http://creativecommons.org/licenses/by-nc/4.0) which permits unrestricted non-commercial use, distribution, and reproduction in any medium, provided the original work is properly cited.

INTRODUCTION

Cervical radiculopathy symptoms are common in cervical spine disease. Anterior cervical discectomy and fusion (ACDF) is commonly regarded as the gold standard for surgical treatment⁷⁾. However, as a motion-preserving technique, posterior cervical foraminotomy (PCF) has also been widely used as an alternative to ACDF¹⁸⁾. With advances in surgical instrumentation, tubular retractor-assisted minimally invasive posterior cervical foraminotomy (MI-PCF) in particular is advantageous for reducing blood loss, postoperative neck pain, and postoperative length of stay, compared to previous open techniques that were commonly used^{1,5,9}.

Studies comparing mean preoperative and postoperative results have shown that the greatest advantage of PCF is in postoperative motion preservation^{8,9)}. However, Jagannathan et al.⁸⁾ reported that postoperative instability at the surgical level was observed in 4.9% of patients who had undergone PCF, and 25% of these subsequently underwent further cervical fusion. Therefore, this study aimed to investigate postoperative motion preservation after PCF, and to identify correlations with clinical outcomes and the factors that most influence motion preservation.

MATERIALS AND METHODS

Study subjects

This was a retrospective analytical study of a cohort of patients who had cervical radiculopathy and had undergone single- or two-level MI-PCF from 2004 to 2012. The patients had cervical radicular pain or weakness due to degenerative disease at C3 to T1, were diagnosed with foraminal stenosis or soft disc herniation, and had undergone surgery. Patients who had undergone surgery for trauma or tumors, or who had previously undergone other cervical operations, including anterior approach surgery, were excluded from this study. A total of 62 patients were selected. Of these, 48 with a minimum 2-year

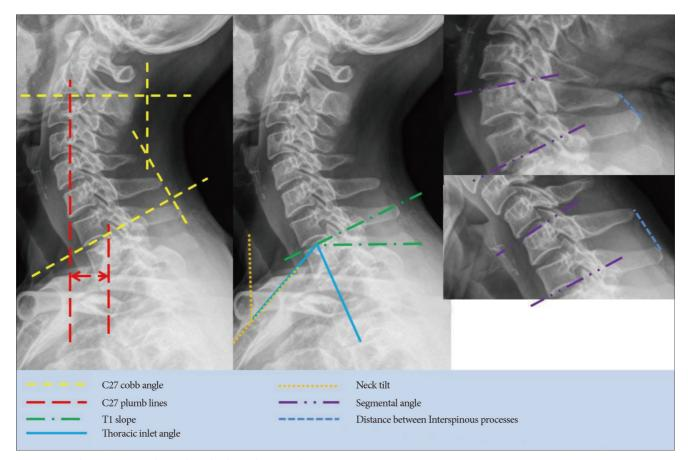

Fig. 1. Cervical parameters used to evaluate kyphotic change and motion preservation.

follow-up were finally selected in order to evaluate motion outcomes. The mean follow-up duration was 43.19 ± 17.19 months.

Surgical technique

Following general anesthesia, patients were placed in the prone position with 3-point Mayfield fixation. C-arm fluoroscopy was utilized to confirm the surgical level. Using a minimally invasive system (METRx; Medtronics, Memphis, TN, USA), a tubular retractor was positioned on the surgical area with the lamina facet junction at its center. The lateral lamina

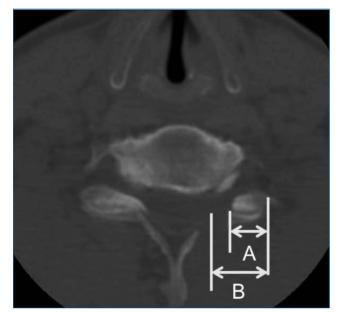

Fig. 2. Postoperative computed tomography shows the remnant of facet joint (A/B).

and medial facet joint were carefully drilled to the cortical bone using a cutting burr, and foraminotomy was performed

Table 1. Patient characteristics

	Patient characteristics (n=48)
Age	55.13±9.47
Sex (M/F)	35/13
Total levels	70
Diagnosis	
Foraminal stenosis	25
Soft disc herniation	23
OP level	
C4–5	6
C5-6	25
C6-7	31
C7–T1	8
Right/left	23/25
VAS	
Preoperative	7.64±0.68
Postoperative	1.91±1.12
Modified Odom criteria	
Excellent	32 (66.7%)
Good	12 (25.0%)
Fair	4 (8.3%)
Poor	0 (0.0%)
Reoperation	1 (2.1%)
Follow up duration (mo)	43.19±17.19

M : male, F : female, OP : operative, VAS : visual analog scale, mo : month

Table 2. Radiologic cervical parameters of patients who had undergone minimally invasive posterior cervical foraminotomy

Cervical parameter	Preoperative	Postoperative	<i>p</i> -value
Disc height (mm)	5.64±1.26	5.50±1.20	0.066
T1 slope (°)	20.93±5.99	21.45±7.31	0.594
Thoracic inlet angle (°)	71.83±10.79	70.82±8.46	0.479
Neck tilt (°)	50.80±10.41	49.37±7.81	0.282
C2–7 plumb line (mm)	20.68±10.17	21.84±11.34	0.511
C2–7 cobb angle (°)	7.87±10.88	7.74±10.82	0.921
Segmental angle (°)	7.75±5.44	8.09±5.80	0.524
Distance between interspinous processes (mm)	5.58±3.62	5.61±4.81	0.958
Remnant of facet joint (%)		65.04±0.12	
Pre-post segmental angle (°)		0.34±4.46	
Pre-post interspinous process (mm)		0.03±3.95	

Pre : preoperative, Post : postoperative

J Korean Neurosurg Soc 60 | July 2017

Table 3. Demographic and preoperative and postoperative data for each group according to motion change in patients who had undergone minimally invasive posterior cervical foraminotomy

	Group A (n=16)	Group B (n=40)	Group C (n=14)	<i>p</i> -value
Age	61.18±5.86	52.42±9.95	56.11±8.52	0.029
Sex (M : F)	10:6	26:9	12 : 1	0.181
OP level				0.914
C4-5	1	4	1	
С5-6	5	16	4	
C6-7	8	15	8	
C7–T1	2	5	1	
Right : left	7:3	12 : 16	3:6	0.528
VAS				
Pre	7.40±0.70	7.81±0.63	7.44±0.73	
Post	2.20±1.55	1.85±0.99	1.78±0.97	
Modified Odom criteria				0.995
Excellent	7	19	6	
Good	3	7	2	
Fair	1	2	1	
Poor	0	0	0	
Disc height (mm)*				
Pre	4.59±0.90	5.60±1.05	6.97±0.93	<0.001
Post	4.57±0.85	5.60±10.5	6.29±1.30	<0.000
T1 slope (°)				
Pre	17.70±4.55	21.54±5.76	22.14±7.29	0.102
Post	18.46±8.26	22.07±7.44	23.01±5.05	0.527
Thoracic inlet angle (°)				
Pre	73.92±11.90	70.66±10.65	73.08±9.28	0.591
Post	70.49±8.58	69.82±8.84	74.72±6.56	0.332
Neck tilt (°)				
Pre	56.22±12.30	49.12±8.20	50.93±12.52	0.283
Post	52.02±7.20	47.75±7.80	51.71±8.05	0.318
C2–7 plump line (mm)				
Pre	18.60±2.69	22.65.2±10.72	18.93±2.56	0.15
Post	15.75±9.44	23.12±11.87	24.96±9.90	0.097
C2–7 Cobb angle (°)				
Pre	8.23±8.33	8.23±11.38	8.27±13.22	1
Post	5.90±9.27	8.07±11.30	8.87±11.98	0.856
Remnant of facet joint (%)	0.62±0.11	0.68±0.13	0.61±0.12	0.131
Segmental angle (°)				
Pre	8.48±4.66	9.66±5.87	7.19±5.27	0.805
Post	6.12±5.27	7.85±5.93	11.02±5.03	0.061
Interspinous process (mm)				
Pre*	6.67±3.55	5.60±3.76	4.30±3.06	0.205
Post	1.83±2.96	5.55±4.58	10.07±3.20	< 0.001

*Statistically significant difference. M : male, F : female, OP : operative, Pre : preoperative, Post : postoperative, VAS : visual analog scale

using a curette to minimize bleeding. To prevent postoperative instability, no more than 50% of the facet joint was removed. Disc fragments are commonly found at the axillary nerve root, and any fragments between the medial dura and the root were carefully removed using a hook.

Radiological evaluation

To evaluate kyphotic change, we measured C2–7 plumb line, C2–7 Cobb angle, T1 slope, thoracic outlet angle, and neck tilt; to evaluate motion preservation, we measured disc height, distance between interspinous processes (DISP) and segmental angle (SA) changes; all measurements were made before and 24 months after surgery (Fig. 1). The ratios of the remaining facet joints after MI-PCF were calculated using computed tomography (Fig. 2).

C2–7 Cobb angle, C2–7 plumb line, T1 slope, thoracic inlet angle, neck tilt, and disc height were measured using plain radiography in the neutral position. C2-7 Cobb angle was defined as the angle between the lower edge of the vertebral body of C2 and the upper edge of the vertebral body of C7. C2-7 plumb line was defined as the distance between two lines dropped vertically from the center of C2 and from the posterior superior aspect of $C7^{17}$. T1 slope was defined as the angle between the horizontal plane and a line parallel to the superior T1 endplate. The thoracic inlet angle was defined as the angle between a line originating from the center of and perpendicular to the T1 endplate and a line from the center of the T1 endplate to the upper end of the sternum. Neck tilt was defined as an angle between 2 lines originating from the upper end of the sternum, one of which is vertical and the other connecting the center of the T1 endplate¹¹⁾.

Disc height was determined by measuring the distance between the midpoints of the upper and lower edges of the vertebral body of the surgical level on a neutral lateral radiograph. SA was determined by measuring the Cobb angle from the upper endplate of the upper vertebral body to the lower endplate of the lower vertebral body. DISP was defined as the distance between the adjacent spinous processes at the surgical level on flexion/extension radiographs.

Preservation of motion referred to a postoperative difference of less than 3 mm DISP and 2° SA in flexion/extension plain radiographs. A difference of more than 3 mm DISP and 2° SA was defined as instability⁸.

A preoperative and postoperative DISP gap decrease of more than 3 mm was classified into group A, a gap less than 3 mm was classified into group B, and a gap increase of more than 3 mm was classified into group C.

The images were saved in Digital Imaging and Communications in Medicine (DICOM) format on the picture archiving and communication system. The C-spine images were enlarged by 100% before assessment. The radiographic measurements and evaluations were initially performed by one surgeon, and independently reviewed and confirmed by two other surgeons.

Clinical evaluation

For clinical outcome, preoperative and the latest postoperative visual analog scale (VAS) scores were compared, and the last postoperative clinical outcome was evaluated using the modified Odom criteria.

Statistical analysis

For the three groups, analysis of variance, the Kruskal-Wallis H test, and the chi-square test were used for comparison of patient characteristics, and the degree of change in preopera-

	Best pre-post distance between interspinous processes		Best pre-post segmental angle	
	Coefficient of correlation	<i>p</i> -value	Coefficient of correlation	<i>p</i> -value
Disc height*	0.658	<0.001	0.258	0.017
T1 slope	0.185	0.207	0.136	0.356
Neck tilt	-0.202	0.168	-0.071	0.634
Thoracic inlet angle	-0.021	0.886	-0.013	0.933
C2–7 plumb line	0.237	0.106	0.19	0.196
C2–7 Cobb angle	-0.044	0.765	-0.073	0.624

Table 4. Correlation between pre-postoperative motion change and preoperative cervical parameters

*Statistically significant difference. Pre : preoperative, Post : postoperative

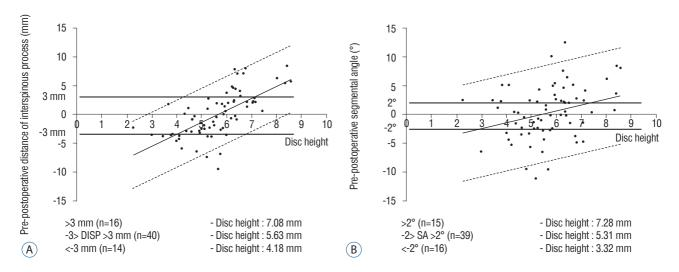

Fig. 3. Correlation between pre-postoperative motion change and disc heights. Correlation coefficient (r) is 0.658 for pre-postoperative distance between interspinous processes (A) (p<0.001) and 0.258 for pre-postoperative segmental angle (B) (p=0.017).

tive and postoperative radiological outcomes was compared using the paired t-test. The Pearson correlation coefficient test was used to analyze the relationship between cervical parameters and pre/postoperative motion change (SA and DISP). pvalues of <0.05 were considered statistically significant. Statistical analyses were performed using SPSS software version 18.0 (SPSS Inc., Chicago, IL, USA).

RESULTS

Patient characteristics and clinical outcomes are summarized in Table 1. The mean age of the patients was 55.13 ± 9.47 , and there were 25 male and 13 female patients; 52.1% had foraminal stenosis and 47.9% had soft disc herniation. Surgery was mostly performed on C5–6 and C6–7, with a similar ratio of left to right sides. The VAS score decreased from 7.64 before surgery to 1.91 after surgery, showing more than a "good" clinical improvement at 91.7% in the modified Odom criteria.

Preoperative and last postoperative cervical parameters were compared (Table 2). Disc height, T1 slope, thoracic inlet angle, neck tilt, C2–7 plumb line, and C2–7 Cobb angle did not reveal a statistically significant difference. Therefore, preoperative cervical parameters were well maintained postoperatively. The last SA changed by $0.34\pm4.46^\circ$, from $7.75\pm5.44^\circ$ before surgery to $8.09\pm5.80^\circ$, and DISP changed by 0.03 ± 3.95 mm, from 5.58 ± 3.62 mm to 5.61 ± 4.81 mm, also indicating no statistical significance. The proportion of the facet joint remaining after MI-PCF was 65.04 \pm 0.12%, and there were no cases in which more than 50% of the facet joint was removed.

Based on preoperative and postoperative DISP, patients were divided into groups A, B, and C, and the characteristics of each group were compared (Table 3). Statistically significant differences between the three groups were found only for preoperative and postoperative disc height. Moreover, in a comparison between preoperative and postoperative SA and DISP changes using the Pearson correlation coefficient, only disc height showed a statistically significant correlation. Values for preoperative and postoperative DISP change and disc height were r=0.658 and *p*<0.001, and for SA change and disc height were r=0.258 and *p*=0.017 (Table 4). The optimal disc height for motion preservation was 5.63 mm (4.18–7.08 mm) based on DISP, and 5.31 mm (3.32–7.28 mm) based on SA (Fig. 3).

DISCUSSION

PCF was first introduced for cervical radiculopathy by Scoville in 1966, and has been used with ACDF¹⁸⁾. Along with PCF, MI-PCF has gradually evolved since 2000, and now shows results similar to those of open PCF^{9,16,19)}. Short- and long-term postoperative outcomes for pain, complications, and quality of life for PCF are similar to ACDF^{7,12,20)}. In addition, PCF possesses the advantages of motion preservation, potential avoidance of adjacent segment disease, and reduction in morbidity associated with a ventral approach and pseudarthrosis. PCF costs 52.7% less than ACDF¹⁴⁾. In the present study, MI-PCF showed superior clinical outcomes at 91.7%, and overall motion was well preserved without changes in postoperative cervical parameters, including disc height, T1 slope, thoracic inlet angle, neck tilt, C2–7 plumb line, and C2–7 Cobb angle. This indicates that MI-PCF adequately preserves motion.

However, Jagannathan et al.⁸⁾ reported that dynamic images showed postoperative instability in 8 of 161 patients (4.9%), one of whom required cervical fusion. Moreover, the reoperation rate after PCF was reported as 5.3–9.9%^{3,12,19)}. The present study showed a 2.1% reoperation rate. However, only 57.1% showed ideal motion preservation postoperatively. Moreover, when changes in segmental motion were measured using preoperative and postoperative SA and DISP, cervical parameters and clinical outcomes did not show any differences; only a statistically significant difference in disc height was observed. This indicates that a small size of disc height tends to decrease postoperative motion, while a large size of disc height tends to increase motion.

This study confirmed that a disc height of 5.63 mm would show optimal motion preservation after MI-PCF. Disc heights of more than 7.08 mm or less than 4.18 mm show different postoperative segmental motion and may be the reason why the adjacent segment is affected. This process mimics age-related degenerative change, which is believed to be caused by disc height and segmental motion decreases¹⁹⁾. However, both motion decreases and increases were observed postoperatively, and there was a statistically significant correlation between disc height and segment motion. From a biomechanical perspective, PCF preserves normal segmental motion compared to ACDF, and is therefore predicted to reduce the onset of adjacent segment disease^{4,13,15)}. However, the mean rate of reoperation for clinical adjacent segment disease in ACDF was reported as 0.8% per year¹⁰, and 0.9% per year following MI-PCF¹⁹, indicating no difference in the onset of clinical adjacent segment disease. In other words, although adjacent segment disease could be due to age-related disc degeneration, segment motion preservation after PCF was seen in only 51.7% of cases, which may influence the onset of clinical adjacent segment disease.

Postoperative kyphosis is a radiographic complication that commonly occurs after a posterior cervical approach. Patients with postoperative kyphosis also show a lower quality of life after surgery⁸⁾. Patient age, postoperative diagnosis, aggressiveness of posterior resection, and previous posterior surgery are known to be risk factors for post-laminectomy kyphosis; in particular, the extent of facetectomy resection is a well-known risk factor^{2,21)}. In the present study, we attempted to maintain the extent of facetectomy resection at less than 50%, and the proportion of the facet joint remaining was 65.04±0.12%. With single- or two-level MI-PCF, overall segmental angle and C2–7 Cobb angle did not show a correlation with postoperative kyphosis; according to motion changes, no group exhibited differences in postoperative kyphosis rates.

During the minimum 5-year follow up after cervical laminoplasty, range of motion loss at 18 months postoperatively reportedly decreased to 38.5% in a time-dependent manner, but remained constant after 18 months⁶⁾. Unlike cervical laminoplasty, PCF did not show loss in range of motion. Well-preserved posterior tension bands may contribute to reduced changes in motion. Thus, cervical parameters in addition to disc height are well preserved, with no differences in clinical outcomes.

The major limitation of this study is the absence of a control group. This is also a retrospective study. In addition, although cervical motion was measured in dynamic views, the extent of the influence of pain on motion and multidirectional movement such as rotation were not considered. Moreover, a small number of subjects was included in the study, so the data showed a large standard deviation. Therefore, prospective studies involving larger numbers of patients and longer followups are necessary to accurately measure motion after PCF.

CONCLUSION

MI-PCF is a useful surgical method for cervical radiculopathy, with favorable preservation of cervical parameters, superior clinical outcomes, and low reoperation rates. However, only 55.7% of patients showed proper motion preservation after MI-PCF. Those with a preoperative disc height of 4.18–7.08 mm showed optimal motion preservation; thus, preoperative disc height measurement can predict preservation of motion after MI-PCF.

References

- Adamson TE : Microendoscopic posterior cervical laminoforaminotomy for unilateral radiculopathy: results of a new technique in 100 cases. J Neurosurg 95(1 Suppl): 51-57, 2001
- Albert TJ, Vacarro A : Postlaminectomy kyphosis. Spine (Phila Pa 1976) 23 : 2738-2745, 1998
- Bydon M, Mathios D, Macki M, de la Garza-Ramos R, Sciubba DM, Witham TF, et al. : Long-term patient outcomes after posterior cervical foraminotomy: an analysis of 151 cases. J Neurosurg Spine 21 : 727-731, 2014
- Eck JC, Humphreys SC, Lim TH, Jeong ST, Kim JG, Hodges SD, et al. : Biomechanical study on the effect of cervical spine fusion on adjacentlevel intradiscal pressure and segmental motion. Spine (Phila Pa 1976) 27 : 2431-2434, 2002
- Fessler RG, Khoo LT : Minimally invasive cervical microendoscopic foraminotomy: an initial clinical experience. Neurosurgery 51(5 Suppl) : S37-S45, 2002
- Hyun SJ, Riew KD, Rhim SC : Range of motion loss after cervical laminoplasty: a prospective study with minimum 5-year follow-up data. Spine J 13 : 384-390, 2013
- Jacobs W, Willems PC, Kruyt M, van Limbeek J, Anderson PG, Pavlov P, et al. : Systematic review of anterior interbody fusion techniques for single- and double-level cervical degenerative disc disease. Spine (Phila Pa 1976) 36 : E950-E960, 2011
- Jagannathan J, Sherman JH, Szabo T, Shaffrey CI, Jane JA : The posterior cervical foraminotomy in the treatment of cervical disc/osteophyte disease: a single-surgeon experience with a minimum of 5 years' clinical and radiographic follow-up. J Neurosurg Spine 10 : 347-356, 2009
- Kim KT, Kim YB : Comparison between open procedure and tubular retractor assisted procedure for cervical radiculopathy: results of a randomized controlled study. J Korean Med Sci 24: 649-653, 2009
- Lawrence BD, Hilibrand AS, Brodt ED, Dettori JR, Brodke DS : Predicting the risk of adjacent segment pathology in the cervical spine: a systematic review. Spine (Phila Pa 1976) 37(22 Suppl): S52-S64, 2012

- Lee SH, Kim KT, Seo EM, Suk KS, Kwack YH, Son ES : The influence of thoracic inlet alignment on the craniocervical sagittal balance in asymptomatic adults. J Spinal Disord Tech 25 : E41-E47, 2012
- Lubelski D, Healy AT, Silverstein MP, Abdullah KG, Thompson NR, Riew KD, et al. : Reoperation rates after anterior cervical discectomy and fusion versus posterior cervical foraminotomy: a propensity-matched analysis. Spine J 15: 1277-1283, 2015
- Maiman DJ, Kumaresan S, Yoganandan N, Pintar FA : Biomechanical effect of anterior cervical spine fusion on adjacent segments. Biomed Mater Eng 9 : 27-38, 1999
- Mansfield HE, Canar WJ, Gerard CS, O'Toole JE : Single-level anterior cervical discectomy and fusion versus minimally invasive posterior cervical foraminotomy for patients with cervical radiculopathy: a cost analysis. Neurosurg Focus 37 : E9, 2014
- Matsumoto M, Okada E, Ichihara D, Watanabe K, Chiba K, Toyama Y, et al. : Anterior cervical decompression and fusion accelerates adjacent segment degeneration: comparison with asymptomatic volunteers in a ten-year magnetic resonance imaging follow-up study. Spine (Phila Pa 1976) 35 : 36-43, 2010
- McAnany SJ, Kim JS, Overley SC, Baird EO, Anderson PA, Qureshi SA : A meta-analysis of cervical foraminotomy: open versus minimally-invasive techniques. Spine J 15: 849-856, 2015
- Scheer JK, Tang JA, Smith JS, Acosta FL Jr, Protopsaltis TS, Blondel B, et al. : Cervical spine alignment, sagittal deformity, and clinical implications: a review. J Neurosurg Spine 19: 141-159, 2013
- Scoville WB : Types of cervical disk lesions and their surgical approaches. JAMA 196 : 479-481, 1966
- Skovrlj B, Gologorsky Y, Haque R, Fessler RG, Qureshi SA : Complications, outcomes, and need for fusion after minimally invasive posterior cervical foraminotomy and microdiscectomy. Spine J 14 : 2405-2411, 2014
- Wang TY, Lubelski D, Abdullah KG, Steinmetz MP, Benzel EC, Mroz TE : Rates of anterior cervical discectomy and fusion after initial posterior cervical foraminotomy. Spine J 15 : 971-976, 2015
- Zdeblick TA, Zou D, Warden KE, McCabe R, Kunz D, Vanderby R : Cervical stability after foraminotomy. A biomechanical in vitro analysis. J Bone Joint Surg Am 74: 22-27, 1992