# 분자유전학적으로 진단된 가부키 증후군 1례

가톨릭대학교 의과대학 소아과학교실

박수진 • 안문배 • 장우리 • 조원경 • 채효진 • 김명신 • 서병규

# A Case of Kabuki Syndrome Confirmed by Genetic Analysis: A Novel Frameshift Mutation in the *KMT2D* Gene

Su Jin Park<sup>1</sup>, Moon Bae Ahn<sup>2</sup>, Woori Jang<sup>3</sup>, Won Kyung Cho<sup>1</sup> Hyo Jin Chae<sup>3</sup>, Myung Shin Kim<sup>3</sup>, Byung Kyu Suh<sup>2</sup>

Department of Pediatrics<sup>1</sup>, College of Medicine, St. Vincent's Hospital, The Catholic University of Korea, Republic of Korea Department of Pediatrics, College of Medicine<sup>2</sup>, The Catholic University of Korea, Seoul, Republic of Korea Department of Laboratory Medicine<sup>3</sup>, College of Medicine, The Catholic University of Korea, Seoul, Republic of Korea

Kabuki syndrome is a rare congenital disorder that causes multiple birth defects and mental retardation. Mutation of the lysine methyltransferase 2D (KMT2D) gene is the primary cause of Kabuki syndrome. We report a 4-year-old Korean girl diagnosed with Kabuki syndrome based on distinctive facial features (eversion of the lower lateral eyelid, arched eyebrows, depressed nasal tip, prominent ears), skeletal anomalies, short stature, and molecular analysis, which revealed a novel frameshift mutation in the KMT2D gene. A 4-year-old patient had a past history of congenital cardiac malformations (coarctation of the aorta, ventricular septal defect, atrial septal defect, patent ductus arteriosus), subclinical hypothyroidism and dysmorphic features at birth including webbed neck, short fingers, high arched palate, micrognathia and horseshoe kidney. She showed unique facial features such as a long palpebral fissure, long eyelashes, arched eyebrows with sparseness of the lateral third, broad nasal root, anteverted ears, and small mouth. Her facial features suggested Kabuki syndrome, and genetic analysis discovered a novel heterozygous frameshift mutation (c.4379dup, p.Leu1461Thrfs\*30) in exon 15 of the KMT2D gene. The diagnosis of our 4-year-old patient was made through thorough physical examination and history taking, and genetic testing. It is challenging to diagnose patients with Kabuki syndrome at birth, since the characteristic facial features are expressed gradually during growth. Clinical suspicion aroused by regular follow-ups may lead to earlier diagnosis and interventions.

Key words: Kabuki syndrome, KMT2D mutation

#### Introduction

Kabuki syndrome is a rare genetic disorder

책임저자 조원경, 수원시 팔달구 중부대로 93 가톨릭대학교 의과대학 소아청소년과 Tel: 031)249-8312, Fax: 031)249-8453 E-mail : wendy626@catholic.ac.kr characterized by multiple congenital anomalies, variable degree of mental retardation, short stature, skeletal and visceral abnormalities (deformed spinal column with or without sagittal cleft vertebrae and brachydactyly), and distinct facial features that resemble the make-up of actors in Kabuki, the traditional Japanese theater<sup>1)</sup>. The

characteristic facial features of Kabuki syndrome include long palpebral fissures and eversion of the lower lateral eyelid, arched eyebrows with the lateral one-third dispersed or sparse, a depressed nasal tip, and prominent ears<sup>2)</sup>. It was first introduced by a Japanese geneticist in 1981, with an incidence of 1/32,000 in Japan<sup>3)</sup>. Although Kabuki syndrome is reportedly rare in Korea, considering the many reports of other populations, the frequency of Kabuki syndrome in the Korean population presumably approximates that of the Japanese population<sup>4)</sup>. Two genes have shown to be mutated in patients with Kabuki syndrome: KMT2D at 12q13.12 and KDM6A at Xp11.3. Kabuki syndrome is most often caused by a mutation in the  $KMT2D^{5,6)}$ , a gene that encodes a histone methyltransferase, a protein important in the epigenetic control of active chromatin states<sup>7)</sup>. Subsequent mutation screenings in Kabuki syndrome cohorts found a KMT2D nutation in 55.8% to 80% of patients<sup>8)</sup>. Heterozygous deletions in a second gene, KDM6A, are another cause of Kabuki syndrome<sup>9)</sup>.

Here, we report a 4-year-old female patient with a complex phenotype diagnosed with Kabuki syndrome by molecular testing, which revealed a novel frameshift mutation in *KMT2D*, at chromosome 12q13.

#### Case report

Our patient was born at a gestational age of 35 weeks and 6 days by cesarean section. The patient was of normal height (45 cm, 25–50<sup>th</sup> percentile) and weight (2.39 kg, 25–50<sup>th</sup> percentile) at birth. Cesarean section was chosen due to prenatally known congenital heart disease (coarctation of the aorta, ventricular septal defect (VSD), atrial septal defect (ASD), large patent ductus arteriosus (PDA) in the fetus. The patient was the second

child of a 38-year-old mother, and there was no family history of any congenital anomalies. She underwent coarctation repair surgery, patch closure of VSD, and primary closure of ASD at the 23<sup>rd</sup> day after birth. She was discharged from the hospital after 2 months of post-operative care. During 2 months of hospitalization, she was diagnosed with subclinical hypothyroidism (TSH level 17.75 IU/mL, free T4 1.09 µg/dL at 8<sup>th</sup> day of birth) and started taking synthyroxine medication. She had experienced two hypoglycemic episodes, glucose level 47 mg/dL, 30 mg/dL in each episodes (at 5<sup>th</sup>, 7<sup>th</sup> day of birth). Insulin level was not checked at that time, but transient hyperinsulinism due to perinatal stress was suspected as the possible cause of hypoglycemia. The physical examination at birth showed webbed neck, short fingers, high arched palate, and microgenia. Abdominal computed tomography (CT) for further evaluation of congenital malformations revealed the horseshoe kidney. During follow-up, we conducted regular thyroid function tests and she continued taking 16.5 mcg of synthyroxine medication. Chromosomal studies for rule out of Turner syndrome, fluorescent in-situ hybridization study for 22q11.2 microdeletion syndrome was performed, and the results were negative at that time.

By the time the patient was 4 years old, she showed unique facial features: long palpebral fissures, long eyelashes, arched eyebrows with sparseness of the lateral third, broad nasal root, anteverted ears, and a small mouth. Moreover, she had brachydactyly and fetal finger pads. Growth assessment revealed short stature (90 cm, Height-SDS=-2.61) and compared to previous growth assessments suggested postnatal growth delay. Evaluation of her motor development revealed that she was able to control her neck when she was 6 months old, sit without support when she was 17 months old, and walk with support when she was 3 years old. She spoke her first words at the age of two and first two-word sentences at the age of four. She knew a limited number of words and could construct limited sentences.

Considering the patient's known multiple organ abnormalities and facial features, skeletal features, postnatal short stature, we conducted a genetic analysis of the *KMT2D* gene first. Written informed consent for genetic testing was obtained. Genomic DNA was isolated from peripheral blood leukocytes by the QIAamp DNA Mini Kit (Qiagen, Hamburg, Germany). PCR was carried out using gene-specific primers for the *KMT2D* gene. A novel heterozygous frameshift mutation (c.4379dup, p.Leu1461Thrfs\*30) in exon 15 of the *KMT2D* gene was identified (Fig. 1).

Following her diagnosis in our hospital, she has not been subjected to any further tests, has not exhibited any new manifestations of pathology and has not been administered any other treatments beyond speech therapy, occupational therapy, and activities daily living training. At a follow-up in November 2017, following 14 months of speech training, the patient was not fluent in speech, but showed slight improvement in speech fluency. Although current treatments available for Kabuki syndrome are only supportive and psychological therapies<sup>10)</sup>, early diagnosis of the syndrome is important for optimal management. Frequent monitoring of height, weight, and head circumference, developmental milestones, vision and hearing is recommended for individuals with Kabuki syndrome.

# Discussion

Kabuki syndrome is a multisystem genetic disorder with characteristic facial features, skeletal anomalies, mental retardation, and postnatal growth delay<sup>2,3,11)</sup>. The most distinctive feature of Kabuki syndrome is facial dysmorphism, including long palpebral fissures with eversion of the lower eyelid, long, dense eyelashes and arched eyebrows, prominent ears, depressed nose, a thin upper and full lower lip, and corners of the mouth that slant downwards.

Kabuki syndrome patients are typically born with normal body measures, but feeding difficulties caused by poor sucking and swallowing lead to failure to thrive and postnatal short stature (58 %)<sup>7,8,12)</sup>. Varying degrees of intellectual disability are also common (90%) in patients with Kabuki

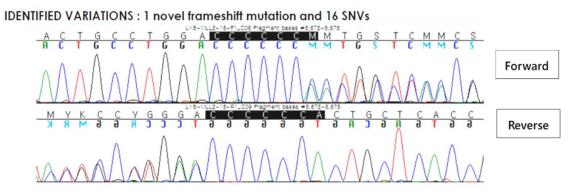

Fig. 1. A novel heterozygous frameshift mutation detected in exon 15 of the *KMT2D* gene (c.4379dup, p.Leu1461 Thrfs\*30).

syndrome<sup>7,12)</sup>. Congenital heart defects are common with the most frequent malformations being atrial septal defects, ventricular septal defects, and aortic coarctation. Endocrinologic complications of Kabuki syndrome include growth hormone deficiency, premature thelarche<sup>3,13)</sup>. Rare endocrinologic findings in Kabuki syndrome include hypothyroidism, hyperinsulinism hypoglycemia, diabetes insipidus, primary ovary dysfunction, and abnormal pituitary findings on magnetic resonance images<sup>1,14)</sup>. Urinary tract anomalies such as hydronephrosis and renal position abnormalities are found in approximately 30-40% of patients<sup>7,8)</sup>. Skeletal abnormalities include rib and vertebral malformations, scoliosis, brachydactyly, and/or clinodactyly of the fifth digit. Presence of persistent fetal finger pads is a distinct skin and soft tissue abnormality of Kabuki syndrome patients<sup>15)</sup>.

Mutation of KMT2D, the gene that encodes a Trithorax-group histone methyltransferase, a protein important in the epigenetic control of active chromatin states, is the primary cause of Kabuki syndrome<sup>5,6,16)</sup>. Mutations in *KMT2D* are present in 55-80% of Kabuki syndrome patients subjected to genetic testing<sup>10)</sup>. Numerous different KMT2D mutations have been identified in diagnosed Kabuki syndrome patients, and most of these mutations result in a truncated protein product. In 2015, Cheon et al. had described 12 Korean patients with suspected Kabuki syndrome in whom direct Sanger sequencing or exome sequencing was performed, and 11 out of 12 patients expressed KMT2D mutations, and 1 patient expressed KDM6A mutation. The 11 KMT2D mutations included five small insertions or deletions causing frameshifts, four nonsense mutations, and two missense mutations. The mutations identified were relatively evenly distributed across exons 14 to 46 of the KMT2D gene<sup>4)</sup>. In the present study, a novel heterozygous frameshift mutation (c.4379dup, p.Leu1461Thrfs\*30) in exon 15 of the *KMT2D* gene was identified. *KMT2D* is a histone methyltransferase that plays an important role in regulating gene transcription. *KMT2D* methylates histone H3 lysine 4, whose methylations serve as a gene activation mark<sup>17)</sup>.

Since the characteristic facial features of Kabuki syndrome are expressed gradually during the growth period, it is quite challenging to diagnose the syndrome at birth or during infancy. Dentici et al. suggested that although the facial dysmorphism is less prominent in infancy, some facial characteristics, such as large prominent ears and elongated palpebral fissures and particularly those associated with hypotonia, feeding difficulties and malformations, may prompt clinical suspicion of Kabuki syndrome during the first year of life<sup>18)</sup>.

An early diagnosis of Kabuki syndrome is necessary for systemic evaluation and early therapeutic intervention to address possible growth delays, intellectual disability, conductive hearing loss, and endocrinologic dysfunction. The diagnosis of our 4-year-old patient was made by thorough physical examination and history taking, and eventually revealed a novel frameshift mutation in the KMT2D gene. Thus, it is important to consider Kabuki syndrome for patients with facial dysmorphisms and multisystem congenital malformations. Mutation analysis of KMT2D may be a useful method for early diagnosis and counseling of Kabuki syndrome. The molecular mechanisms underlying the Kabuki syndrome phenotype development is not clearly demonstrated. More functionally-oriented studies are needed and furthermore, other genes associated with Kabuki syndrome need to be discovered.

 Su Jin Park, et al.: A Case of Kabuki Syndrome Confirmed by Genetic Analysis: A Novel Frameshift Mutation in the *KMT2D* Gene –

## 요 약

가부키 증후군(Kabuki syndrome)은 특징적인 얼 굴(아치형의 넓은 눈썹, 낮은 코끝, 큰 귓바퀴, 아래 외 측 안검 외전), 골격계 이상, 출생 후 성장 지연, 그리 고 경도의 정신 지체를 특징으로 나타내는 선천성 이 상 질환이다. 또한, 선천성 심장기형, 비뇨생식기 기형, 구개구순열을 포함한 위장관 기형, 안검 하수 등의 증 상이 동반되기도 한다. 감염과 면역질환, 경련, 내분비 문제, 청력 손실이 나타날 수 있다.

가부키 증후군의 대부분은 12번 염색체의 장완에 위치한 *KMT2D* 유전자의 돌연변이에 의해 발병된다. *KMT2D* 유전자의 돌연변이로 생성된 비정상적인 *KMT2D* 단백질로 인해 신체의 여러 장기와 조직의 특정 유전자의 활성이 정상적으로 이뤄지지 못하여, 결과적으로 가부키 증후군의 특징적인 외형과 기능장 애가 나타난다.

출생시 선천성 심장 기형, 갑상선 기능 저하 및 일 과성 저혈당 과거력이 있던 환아가 만 4세경 성장 지 연, 아치형 눈썹, 낮은 코끝, 아래 외측 안검 외전, 큰 귓바퀴 등의 얼굴 생김새를 보여 시행한 분자유전학적 검사에서 *KMT2D*의 exon 15에서 새로운 frameshift mutation이 발견되어 증례를 보고하는 바이다.

가부키 증후군은 성장 지연 뿐 아니라, 발달 장애 및 행동 장애, 사춘기 여아의 경우 조기 가슴 발육을 포함 한 내분비적 문제, 사시, 안검하수 등의 안과적 문제, 만성 중이염, 청력 손실, 감염, 경련 등 다양한 증상을 나타낼 수 있기 때문에 조기에 질환을 진단하고, 임상 증상에 따라 적절한 중재를 할 수 있도록, 정기적으로 신장, 몸무게, 머리둘레, 발달상태, 청각과 시각상태를 확인하는 것이 중요하다. 따라서 여러 장기의 선천 기 형을 보이는 환아의 경우, 임상의는 출생 당시에는 두 드러지지 않을 수 있는 특징적인 얼굴 생김새, 성장 지 연, 정신 지체 등의 이상에 대해 유의하여야 한다. 분자 유전학적 검사는 임상적으로 가부키 증후군이 의심되 는 환아를 조기에 진단할 수 유용한 방법이며, 앞으로 도 가부키 증후군과 연관된 유전자 변이에 대한 연구가 더욱 필요할 것으로 사료된다.

## References

- Niikawa N, Matsuura N, Fukushima Y, Ohsawa T, Kajii T. Kabuki make-up syndrome: a syndrome of mental retardation, unusual facies, large and protruding ears, and postnatal growth deficiency. J Pediatr 1981;99(4):565–9.
- 2) Kuroki Y SY, Chyo H, Hata A, Matsui I. A new malformation syndrome of long palpebralfissures, large ears, depressed nasal tip, and skeletal anomalies associated with postnatal dwarfism and mental retardation. The Journal of Pediatrics 1981;99(4):570–3.
- Niikawa N, Kuroki Y, Kajii T, Matsuura N, Ishikiriyama S, Tonoki H, et al. Kabuki make-up (Niikawa-Kuroki) syndrome: a study of 62 patients. Am J Med Genet 1988;31(3):565–89.
- Cheon CK, Ko JM. Kabuki syndrome: clinical and molecular characteristics. Korean J Pediatr 2015;58 (9):317-24.
- 5) Cheon CK, Sohn YB, Ko JM, Lee YJ, Song JS, Moon JW, et al. Identification of KMT2D and KDM6A mutations by exome sequencing in Korean patients with Kabuki syndrome. J Hum Genet 2014;59(6): 321–5.
- 6) Ng SB, Bigham AW, Buckingham KJ, Hannibal MC, McMillin MJ, Gildersleeve HI, et al. Exome sequencing identifies MLL2 mutations as a cause of Kabuki syndrome. Nat Genet 2010;42(9):790-3.
- 7) Hannibal MC, Buckingham KJ, Ng SB, Ming JE, Beck AE, McMillin MJ, et al. Spectrum of MLL2 (ALR) mutations in 110 cases of Kabuki syndrome. Am J Med Genet A 2011;155A(7):1511–6.
- Li Y, Bogershausen N, Alanay Y, Simsek Kiper PO, Plume N, Keupp K, et al. A mutation screen in patients with Kabuki syndrome. Hum Genet 2011;130(6): 715–24.
- Lederer D, Grisart B, Digilio MC, Benoit V, Crespin M, Ghariani SC, et al. Deletion of KDM6A, a histone demethylase interacting with MLL2, in three patients with Kabuki syndrome. Am J Hum Genet 2012;90(1): 119–24.
- Adam MP, Hudgins L, Hannibal M. Kabuki Syndrome. In: Adam MP, Ardinger HH, Pagon RA, Wallace SE, Bean LJH, Mefford HC, et al., editors. Gene-Reviews((R)). Seattle (WA) 1993.
- Adam MP, Hudgins L. Kabuki syndrome: a review. Clin Genet 2005;67(3):209–19.
- 12) Paulussen AD, Stegmann AP, Blok MJ, Tserpelis D, Posma-Velter C, Detisch Y, et al. MLL2 mutation spectrum in 45 patients with Kabuki syndrome. Hum Mutat 2011;32(2):E2018–25.

- 13) Banka S, Veeramachaneni R, Reardon W, Howard E, Bunstone S, Ragge N, et al. How genetically heterogeneous is Kabuki syndrome?: MLL2 testing in 116 patients, review and analyses of mutation and phenotypic spectrum. Eur J Hum Genet 2012;20(4):381–8.
- 14) White SM, Thompson EM, Kidd A, Savarirayan R, Turner A, Amor D, et al. Growth, behavior, and clinical findings in 27 patients with Kabuki (Niikawa– Kuroki) syndrome. Am J Med Genet A 2004;127A (2):118–27.
- Bogershausen N, Wollnik B. Unmasking Kabuki syndrome. Clin Genet 2013;83(3):201–11.

- FitzGerald KT, Diaz MO. MLL2: A new mammalian member of the trx/MLL family of genes. Genomics 1999;59(2):187–92.
- 17) Guo C, Chen LH, Huang Y, Chang CC, Wang P, Pirozzi CJ, et al. KMT2D maintains neoplastic cell proliferation and global histone H3 lysine 4 monomethylation. Oncotarget 2013;4(11):2144–53.
- 18) Dentici ML, Di Pede A, Lepri FR, Gnazzo M, Lombardi MH, Auriti C, et al. Kabuki syndrome: clinical and molecular diagnosis in the first year of life. Arch Dis Child 2015;100(2):158–64.