

RESEARCH

Open Access



Bisphosphonate-related osteonecrosis of the jaw in metastatic breast cancer patients: a review of 25 cases

Hong-Joon Kim, Tae-Jun Park and Kang-Min Ahn*

Abstract

Background: Intravenous bisphosphonates have been used in metastatic breast cancer patients to reduce pathologic bone fracture and bone pain. However, necrosis of the jaw has been reported in those who received intravenous bisphosphonates. Bisphosphonate-related osteonecrosis of the jaw (BRONJ) is caused by dental extraction, dental implant surgery, and denture wearing; however, it occurs spontaneously. The purpose of this study was to report BRONJ in metastatic breast cancer patients.

Methods: Consecutive 25 female patients were referred from the Department of Oncology from 2008 to 2014 for jaw bone discomfort. Staging of breast cancer, history of bisphosphonate infusion, etiology of BRONJ, and treatment results were reviewed. Average age of the patients was 55.4 years old (38–74). Twelve maxillae and 16 mandibles were involved. Conservative treatments such as irrigation, antibiotic medication, analgesics, and oral gargle were applied for all patients for the initial treatment. Patients who had sequestrum underwent debridement and primary closure.

Results: The etiologies of BRONJ were dental extraction (19 cases), dental implant (2 cases), and endodontic treatment (1 case). However, three patients did not have any risk factors to cause BRONJ. Three patients died of progression of metastasis during follow-up periods. Surgical debridement was performed in 21 patients with success in 18 patients. Three patients showed recurred bone exposure and infection after operation.

Conclusions: Prevention of the BRONJ is critical in metastatic breast cancer patients. Conservative treatment to reduce pain, discomfort, and infection is recommended for the initial therapy. However, if there is a sequestrum, surgical debridement and primary closure is the key to treat the BRONJ.

Keywords: Bisphosphonate, Breast cancer, Bisphosphonate-related osteonecrosis of the jaw (BRONJ), Extraction, Dental implant

Background

Currently, breast cancer is an increasing cause of cancer-induced deaths in the world [1]. Multimodality treatment strategies have been proposed for eradicating breast cancer, but still, many patients with breast cancer are in multiple threats to their lives [2]. The bone is the most vulnerable site for breast cancer metastasis. Bone micro-environment has a significant role in harboring disseminated tumor cells and a source of late relapse [3].

Therefore, agents that affect bone metabolism might provide meaningful reductions in the risk of metastasis as well as prevent the development of bone lesions [4]. Malignancy and cancer treatment-induced bone loss can make bone mineral reserves decrease, and patients would face risks of skeletal-related events (SREs) such as pathologic fracture and spinal cord compression [3].

Breast cancer cells usually metastasize to the bone by secreting factors that enable tumor cells to be gathered inside of the bone tissues. Tumor cells produce cytokines that induce osteoclast formation and bone resorption such as interleukin-8 and parathyroid hormone-related protein [2]. Osteoclast would increase both osteolysis and the

* Correspondence: ahnkangmin@hanmail.net
Department of Oral and Maxillofacial Surgery, College of Medicine, University of Ulsan, Seoul Asan Medical Center, 88 Olympic-ro 43-gil, Songpa-gu, Seoul 138-736, South Korea

release of tumor-promoting growth factors from the bone matrix. Using antiresorptive agents to cease osteolysis should make the bone microenvironment difficult for cancer stem cell survival and growth [2].

In patients with bone metastases or multiple myeloma, bisphosphonates are part of the standard treatments [2, 5]. Bisphosphonates are analogs of inorganic pyrophosphates, commonly used for the management of metastatic bone disease such as breast cancer, prostate cancer, and multiple myeloma. Bisphosphonates are capable of localizing metastatic lesions and inhibiting osteoclastic function [6–8]. Because bisphosphonates bind strongly to exposed bone mineral around resorbing osteoclasts, high levels of bisphosphonate in the resorption lacunae would remain even after several years. Within the bone, bisphosphonates are not metabolized and these high concentrations will be held for long periods of time [6]. Although whole mechanism of this bisphosphonate-related osteoclast inhibition has not been completely explained, it has been considered that these compounds affect bone turnover at various levels [9]. On a cellular level, the bisphosphonates target the osteoclasts and may inhibit their function as follows: hindering the osteoclast recruitment; reducing the osteoclast life span [10, 11]. At a molecular level, it has been supposed that bisphosphonates regulate osteoclastic function by interacting with a cell surface receptor or an intracellular enzyme [12]. About 300,000–500,000 cancer patients were prescribed intravenous (IV) bisphosphonates in 2004 [13].

The metastatic breast cancer patients who need for bisphosphonate therapy should be relieved from the bone pain and hypercalcemia and improve quality of life [6]. Bisphosphonate therapy has shown dramatic effect on reducing the risk of SREs by reducing this risk by nearly one third, and because of this reason, intravenous bisphosphonates are commonly used in the oncology practice [14, 15]. Zolendronate, the most potent bisphosphonate, is the second-generation bisphosphonate and approved for patients with metastatic breast cancer, multiple myeloma, hypercalcemia of malignancy, or Paget's disease of bone and for patients with documented bone metastases from any solid tumor (i.e., prostate cancer, lung cancer) [6]. In comparison with other bisphosphonates, zolendronate is crucially more effective in reducing the risks of SREs and controlling hypercalcemia of malignancy [16].

Bisphosphonate-related osteonecrosis of the jaw (BRONJ), first reported by Marx in 2003, is a rare but emerging complication associated with long-term use of bisphosphonates, especially pamidronate and zoledronate [17]. The common symptoms of BRONJ are teeth mobility, swelling, bone dehiscence, chronic bone necrosis, and osteolytic radiographic features. The American Association of Oral and Maxillofacial Surgeons (AAOMS)

proposed a staging system to suggest guidelines for prognosis and treatment of BRONJ (Table 1) [18]. There are several reports regarding breast cancer with jaw bone necrosis [3, 19–21]; however, no case review has been reported in our country. In the present study, we tried to evaluate the BRONJ in breast cancer patients who were treated with intravenous BPs that whether conservative or surgical management worked on each stage.

Methods

A total of 25 female BRONJ patients who suffered from breast cancer with bone metastasis from January 2008 to November 2014 were included in this study. All patients had received zoledronate (Zometa®, Novartis, USA) for treating metastatic bone lesions. Average age was 55.4 years old (38–74). Twelve maxillae and 16 mandibles were involved. The diagnosis of BRONJ in these patients was based on the guidelines provided by the AAOMS position paper (Table 1) [18]. Staging of the breast cancer, duration of bisphosphonate usage, etiology of BRONJ, and treatment results were reviewed retrospectively. Conservative treatment with irrigation, antibiotic medication, analgesics, and oral gargle was applied for all patients for the initial treatment. Patients who had a sequestrum underwent debridement and primary closure. Because of the retrospective study with de-identification of the patient's data, institutional review board of our institution exempted ethical review of this study.

Results

Staging and treatment of breast cancer

Staging of the breast cancer at initial visit, past treatment history about surgery, chemotherapy and radiation,

Table 1 Staging of bisphosphonate-related osteonecrosis of the jaw

Stages	Description
At risk	No apparent necrotic bone in patients who have been treated with either oral or intravenous bisphosphonates.
Stage 0	There is no clinical evidence of necrotic bone, but there are nonspecific clinical findings and symptoms such as swelling of the soft tissue and fistula formation.
Stage 1	There is exposed and necrotic bone or fistulas that probes to the bone in asymptomatic patients but there is no evidence of infection.
Stage 2	There is exposed and necrotic bone or fistulas that probes to the bone associated with infection as evidenced by pain and erythema in the region of exposed bone with or without purulent drainage.
Stage 3	There is exposed and necrotic bone or a fistula that probes to the bone with pain, infection, and one or more of the following: exposed and necrotic bone extending beyond the region of alveolar bone resulting in (1) pathologic fracture, (2) extraoral fistula, (3) oral-antral/oral-nasal communication, or (4) osteolysis extending to the inferior border of the mandible or sinus floor.

and survival of breast cancer patients are summarized (Table 2). The staging of breast cancer patients was based on the guidelines provided by American Joint Committee on Cancer (AJCC) staging manual (7th edition) [22]. Survival period means the months from operation date or the day that biopsy proved malignant breast cancer when operation did not perform to the latest follow-up. According to AJCC cancer staging manual, two (8 %) were stage 1, eleven (44 %) were stage 2, three (12 %) were stage 3, and nine patients (36 %) were stage 4. Nine patients underwent chemotherapy without surgery. The mean follow-up period was 16.0 months (2–65 months) and mean survival period of patients was 96.2 (10–240). Three patients died of progression of metastasis during follow-up periods.

Clinical features and medical history

Initial symptoms were pain in sixteen patients (64 %), swelling in seven (28 %), pus discharge in eight (32 %), tooth mobility in two (8 %), unhealed operation site in

three (12 %), intraoral fistula in one (4 %), while multiple symptoms were observed in individuals (Table 3). Mandible was involved in 16 patients and maxilla in 12 patients. Three patients were affected both mandible and maxilla. The etiologies for BRONJ were mainly tooth extraction in nineteen patients (76 %), dental implant in two (8 %), endodontic treatment in one (4 %), and spontaneously occurred in three patients (12 %). Based on the BRONJ classifications of AAOMS position paper, one patient (4 %) was stage 3, sixteen (64 %) were stage 2, one (4 %) was stage 1, and six (24 %) were stage 0. All of the patients had received intravenous bisphosphonate therapy with 4 mg of zoledronate every month. Mean number of Zometa® injection was 32.7 (3–114) times. In the aspect of comorbidity, 3 of 25 patients were affected by diabetes mellitus and 4 were affected by hypertension.

Treatment and outcome for BRONJ

All 25 patients were treated conservatively with antibiotics, chlorohexidine gargle, and analgesics at the time

Table 2 Staging, treatment, and survival of metastatic breast cancer patients

Case number	Age	Sex	Stage	Operation (Y/N)	Chemotherapy (Y/N)	Survival (Y/N)	Survival period (months)
1	45	F	IIA	Y	Y	Y	118
2	53	F	IV	N	Y	Y	36
3	58	F	IC	Y	N	Y	105
4	55	F	IIB	Y	Y	Y	76
5	70	F	IIA	Y	Y	Y	240
6	59	F	IIB	Y	Y	Y	39
7	67	F	IV	N	Y	Y	104
8	50	F	IIA	Y	N	Y	139
9	61	F	IV	N	Y	N	42
10	51	F	IIIA	Y	Y	Y	149
11	55	F	IV	N	Y	Y	44
12	52	F	IV	N	Y	Y	64
13	67	F	IIIA	Y	Y	Y	93
14	38	F	IIIC	Y	Y	N	132
15	65	F	IIB	Y	Y	Y	175
16	49	F	IV	N	Y	N	19
17	49	F	IIB	Y	Y	Y	124
18	48	F	IIA	Y	Y	Y	135
19	70	F	IIA	Y	Y	Y	150
20	42	F	IV	N	Y	Y	10
21	49	F	IIA	Y	Y	Y	94
22	48	F	IIA	Y	Y	Y	124
23	55	F	IV	N	Y	Y	23
24	54	F	IV	N	Y	Y	86
25	74	F	IA	Y	Y	Y	85

F female, survival period means the months from operation date or the day that biopsy proved malignant breast cancer when operation did not perform to the last follow-up

Table 3 Clinical features and bisphosphonate history of patients

Case number	Age	Sex	Chief complaint	Location	Trigger event	Stage	BP therapy	Dose	Injection times	Comorbid disease
1	45	F	Itching sensation	Maxilla	Extraction	1	Zolendronate	4 mg/monthly	44	-
2	53	F	Pain, swelling	Maxilla	Extraction	2	Zolendronate	4 mg/monthly	41	Hypertension
3	58	F	Pain, Swelling	Mandible	Endo	2	Zolendronate	4 mg/monthly	3	-
4	55	F	Swelling, unhealing extraction socket	Mandible	Extraction	0	Zolendronate	4 mg/monthly	7	-
5	70	F	Pain, swelling, pus discharge	Mandible	Implant	2	Zolendronate	4 mg/monthly	18	Diabetes mellitus, hypertension
6	59	F	Pain, pus discharge	Maxilla	Extraction	2	Zolendronate	4 mg/monthly	20	Hypertension
7	67	F	Pain, pus discharge	Maxilla	Extraction	0	Zolendronate	4 mg/monthly	24	Hypertension
8	50	F	Pus discharge, unhealing implantation site	Mandible	Implant	0	Zolendronate	4 mg/monthly	114	-
9	61	F	Pain, swelling, pathologic fracture	Mandible	Extraction	3	Zolendronate	4 mg/monthly	7	Diabetes mellitus
10	51	F	Pain	Maxilla	Extraction	2	Zolendronate	4 mg/monthly	49	Diabetes mellitus
11	55	F	Pain	Mandible	Extraction	2	Zolendronate	4 mg/monthly	14	-
12	52	F	Tooth mobility	Mandible	Extraction	0	Zolendronate	4 mg/monthly	67	-
13	67	F	Pain, tooth mobility	Bilateral mandible	Extraction	2	Zolendronate	4 mg/monthly	20	-
14	38	F	Pus discharge	Maxilla	Extraction	2	Zolendronate	4 mg/monthly	21	-
15	65	F	Pus discharge	Maxilla	Extraction	2	Zolendronate	4 mg/monthly	23	-
16	49	F	Pus discharge	Mandible	Extraction	0	Zolendronate	4 mg/monthly	13	Hypothyroidism
17	49	F	Pain	Mandible	Extraction	2	Zolendronate	4 mg/monthly	58	-
18	48	F	Pain, swelling	Maxilla and mandible	Extraction	2	Zolendronate	4 mg/monthly	47	-
19	70	F	Pain, unhealing extraction socket	Bilateral maxilla and mandible	Extraction	2	Zolendronate	4 mg/monthly	52	-
20	42	F	Pus discharge	Maxilla and mandible	Extraction	2	Zolendronate	4 mg/monthly	40	-
21	49	F	Pain	Maxilla	Spontaneous	0	Zolendronate	4 mg/monthly	9	-
22	48	F	Pain, pus discharge	Mandible	Extraction	2	Zolendronate	4 mg/monthly	43	-
23	55	F	Pain	Mandible	Spontaneous	2	Zolendronate	4 mg/monthly	10	-
24	54	F	Pain	Maxilla	Extraction	2	Zolendronate	4 mg/monthly	48	-
25	74	F	Swelling, intraoral fistula	Mandible	Spontaneous	2	Zolendronate	4 mg/monthly	25	-

F female

of initial visit. Surgical treatment was performed in 21 patients (Table 4). Most of the patients required sequestrectomy and saucerization. Two patients underwent simple curettage and one underwent dental implant fixture removal. Four patients (16 %) were managed by conservative treatment solely. When BRONJ was diagnosed, patient had been recommended to stop administration of zolendronate except one who suffered from bone metastasis on mandible (No. 12 patient). Systemic condition and intraoral and extraoral characteristics were assessed in collaboration with medical oncologists. A surgical approach was considered after 3 months of

bisphosphonate discontinuation in patients with chronic symptoms. In this study, surgical treatment was performed in 21 patients (84 %) with success in 18 patients. Three patients showed repeated bone exposure and infection after initial operation. Healing of the oral mucosa was observed in 19 patients (76 %) with no other signs.

Case review

In September 2014, number 2 patient was referred from the Department of Oncology for maxillary bone pain and gingival swelling after extraction of the right maxillary premolar. Her stage of breast cancer was IV, and

Table 4 Treatment and outcome of patients

Case number	Age	Sex	Surgical treatment	Follow-up (M)	BP discontinuation	Outcome
1	45	F	Sequestrectomy	19	Yes	Healed mucosa
2	53	F	Sequestrectomy	5	Yes	Healed mucosa
3	58	F	Sequestrectomy	12	Yes	Another bony exposure (Mx), death
4	55	F	Conservative management	12	Yes	Healed mucosa
5	70	F	Sequestrectomy	65	Yes	Healed mucosa
6	59	F	Conservative management	2	Yes	No more follow-up with unhealed state
7	67	F	Curettage	12	Yes	Healed mucosa
8	50	F	Implant removal	17	Yes	Bony exposure
9	61	F	Segmental mandibulectomy	36	Yes	Death
10	51	F	Sequestrectomy	18	Yes	Healed mucosa
11	55	F	Sequestrectomy	25	Yes	Healed mucosa
12	52	F	Conservative management	19	No	Mandible metastasis, skin fistula
13	67	F	Sequestrectomy	11	Yes	Healed mucosa
14	38	F	Sequestrectomy	6	Yes	Healed mucosa, death
15	65	F	Sequestrectomy	9	Yes	Healed mucosa
16	49	F	Curettage	2	Yes	No more follow-up with healed state
17	49	F	Sequestrectomy	35	Yes	Healed mucosa and skin
18	48	F	Sequestrectomy	6	Yes	Bony exposure
19	70	F	Sequestrectomy	21	Yes	Healed mucosa
20	42	F	Sequestrectomy	10	Yes	Healed mucosa
21	49	F	Conservative management	10	Yes	Healed mucosa
22	48	F	Sequestrectomy	4	Yes	Healed mucosa
23	55	F	Sequestrectomy	13	Yes	Healed mucosa
24	54	F	Sequestrectomy	17	Yes	Healed mucosa
25	74	F	Sequestrectomy	14	Yes	Healed mucosa

F female, BP bisphosphonate, M month, Mx maxilla

she had received chemotherapy for palliative treatment. She had received intravenous bisphosphonate for more than 3 years and had hypertension for comorbidity. Necrotic bone was observed on the buccal side of right upper premolars. After a month of conservative therapy, she underwent sequestrectomy and primary closure with buccal fat graft. Inflamed mucosa and necrotic sequestrum had been treated and all of the clinical symptoms were improved (Fig. 1a–d).

Number 12 patient was referred from the Department of Oncology complaining of tooth mobility during chemotherapy. Her stage of breast cancer was also IV, and she did not undergo operation because of multiple bone metastases. She had received chemotherapy for palliative treatment. She had received intravenous bisphosphonates for more than 5 years. According to the bone scan image, hot uptake was found in the anterior mandible which resembled bone metastasis. For differential diagnosis, biopsy was performed before operation resulting in osteomyelitis with bacterial contamination. During conservative treatment, she reported skin fistula

and necrotic bone exposure in oral cavity. Due to fast progression of the metastasis, no surgical exploration was performed (Fig. 2a–d).

Number 22 patient was referred from the Department of Oncology for mandible bone pain and pus discharge on the left lower molar area where extraction had been performed in previous dental clinic. Her stage of breast cancer was IIA, and she underwent operation. She had been treated with intravenous bisphosphonate for more than 3 years after realizing bone metastasis. Sequestrum was observed on panoramic view. For surgical debridement, bisphosphonate was discontinued for 2 months before operation. After surgery, progression of BRONJ ceased without pain and swelling. Two months post-operation, cortical margin around operation site was distinct in panoramic view (Fig. 3a–d).

Discussion

It has been reported that the incidence of BRONJ with intravenous bisphosphonates is more frequent than that with oral bisphosphonates [23]. The incidence of BRONJ

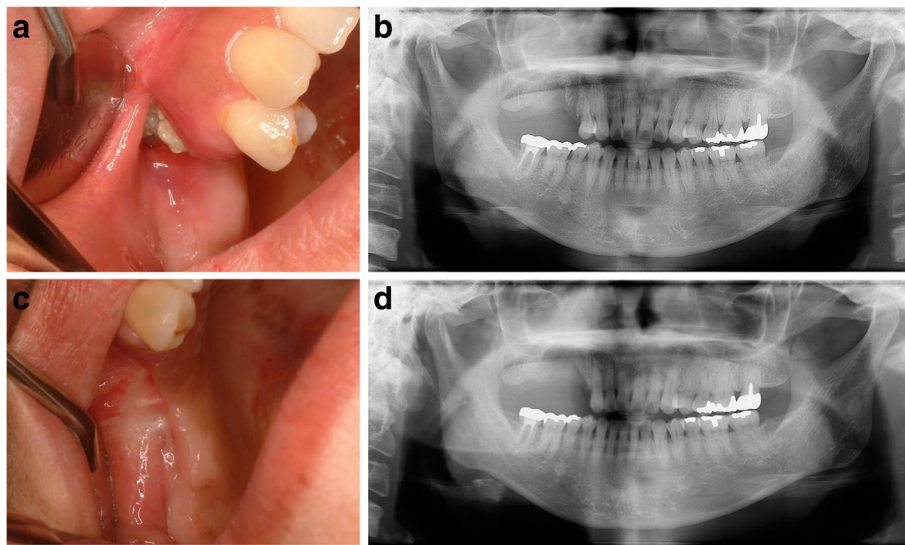

Fig. 1 Clinical, panoramic examinations of patient (No. 2 patient). **a** Exposed maxillary bone in the buccal side of second premolar. **b** Initial panoramic view showing bone destruction in the right maxillary premolar area with unhealed extraction socket. **c** Intraoral photograph showing healed mucosa 4 months postoperation. **d** Panoramic view showing bone defect in right maxillary premolar area 4 months postoperation

with intravenous bisphosphonates has been reported 0.8–1.2 % on average, increasing up to 21 % after injection of bisphosphonate for 3 years or more [5, 24, 25]. Bisphosphonates bind to bone hydroxyapatite for almost 10 years, and because of this reason, discontinuation of bisphosphonate administration before dental treatment is still disputable [26]. Cancer patients who have high risks for bone pain, hypercalcemia, or pathological fracture could effectively benefit from intravenous bisphosphonates. However, BRONJ could happen during treatment

[3, 19–21]. When BRONJ is suspicious, it is highly recommended to stop using them. In this study, 24 patients stopped taking bisphosphonates after consulting with an oncologist. However, it could not be discontinued in one patient who had suffered from multiple bone metastases with hypercalcemia.

The relatively high percentage of the maxilla (12 of 25 patients) involvement of BRONJ in this study is uncommon because the maxilla is provided with rich vascular supply. This finding is distinguished from other studies

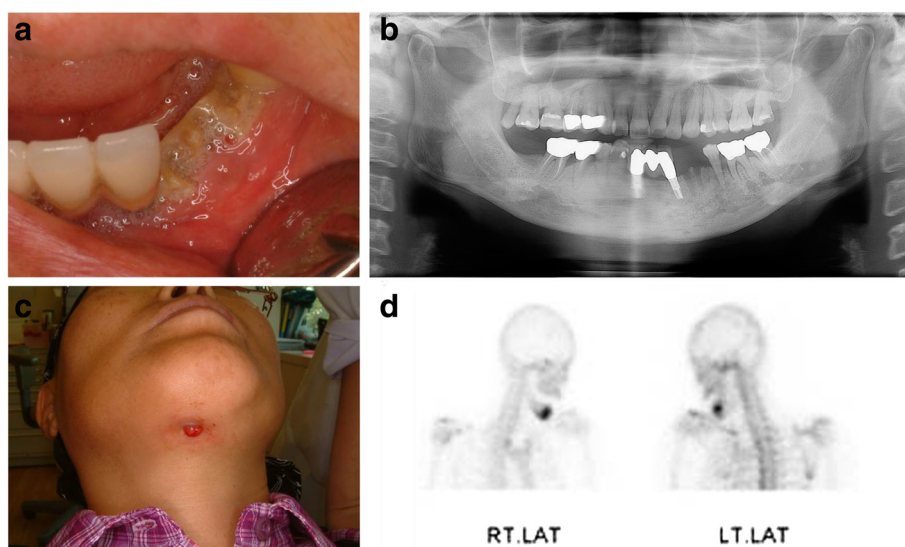

Fig. 2 Clinical, panoramic, and bone scan examinations of patient (No. 12 patient). **a** Clinical photograph of exposed mandible. **b** Panoramic image during conservative treatment. **c** Extraoral fistula formation with pus discharge in the right submental area. **d** Bone scan image showing hot uptake in the anterior mandible

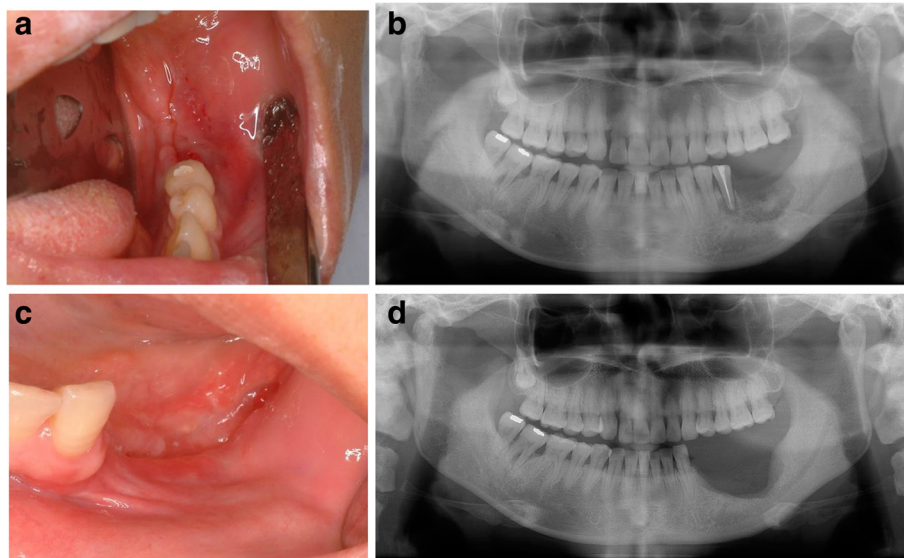

Fig. 3 Clinical, panoramic examinations of patient (No. 22 patient). **a** Intraoral photograph showing inflamed mucosa with swelling. **b** Panoramic view showing sequestrum in the left posterior mandible. **c** Intraoral photograph showing healed mucosa 2 months postoperation. **d** Panoramic view showing cortical bone healing and resection of sequestrum 2 months postoperation

which reported dominant involvement of the mandible [27–30]. It may be related to the mechanism by which bisphosphonates would not only inhibit the angiogenesis but also affect in other way [18]. One of the most frequent initiations of BRONJ is a dental extraction. In our case series, dental extraction was more frequent in the maxilla than the mandible.

The potent inhibition of osteoclast proceeds to reduce bone resorption and interrupt normal bone turnover remodeling, resulting in reduction of some mechanical properties in skeletal health [31]. As bone resorption occurs, cytokines and growth factors would be released into the surrounding matrixes that are significant for regulating new bone development. The inhibition of new bone formation would lead to degrade bone quality during growth and fracture healing [6]. Systemic conditions of patients involving diabetes mellitus or coagulopathy have also been reported as a risk factor for BRONJ [18, 32]. In the present study, three of the patients had diabetes mellitus.

Bisphosphonate therapy should be delayed until all necessary dental treatments have been performed, except life-threatening hypercalcemia [18]. In this report, dental extraction was the most common etiology for BRONJ initiation. Other surgical procedures such as dental implant surgery and preprosthetic surgical treatment could be the causes of BRONJ [33]. During bisphosphonate therapy, patients should manage their oral hygiene. Invasive dental procedures should be avoided during bisphosphonate therapy, if that is possible. Bacterial infection was

observed in all the present cases, therefore, antibiotic treatment should be ensured on BRONJ patients [23].

Recent studies have reported that surgical debridement might have benefited in eradicating necrotic bone in comparison with conservative treatment [27, 34–36]. If invasive dental procedure is determined, a systemic perioperative antibiotic treatment is recommended. Surgical debridement should be done for those patients who complained symptoms. Obtaining a surgical margin with viable bleeding the bone is significant in surgery, and primary closure for wound healing should be served by using mucosal flaps for bone coverage [3]. It is recommended that bisphosphonate administration should be withheld for 6–8 weeks before and after dental procedures [3, 18]. After complete wound healing is achieved, bisphosphonate therapy could be reinitiated because the risk of SREs would still exist and increase during the course of disease [37]. Despite the several efforts for setting guidelines, the optimum treatment for BRONJ remains unclarified. It is necessary to accumulate further clinical data to make the standard for effective treatment in BRONJ patients.

Conclusions

Prevention of the BRONJ is critical in metastatic breast cancer patients. Dental extraction is the main etiology for BRONJ. Conservative treatment to reduce pain, discomfort, and infection is recommended for the initial therapy. However, if there is a sequestrum which is separated from the basal bone of the jaw,

surgical debridement and primary closure is the key to treat the BRONJ.

Competing interests

The authors declare that they have no competing interests.

Authors' contributions

KMA was the operator and revised the manuscript. HJK organized the data and wrote the manuscript and TJP helped in the data collection. All authors read and approved the final manuscript.

Received: 1 November 2015 Accepted: 21 January 2016

Published online: 01 February 2016

References

- Ito H, Matsuo K (2016) Molecular epidemiology, and possible real-world applications in breast cancer. *Breast Cancer* 23:33–8
- Bundred N (2012) Antiresorptive therapies in oncology and their effects on cancer progression. *Cancer Treat Rev* 38:776–86
- Piccioli A (2015) Bisphosphonate-related osteonecrosis of the jaw in patients with breast cancer. *Eur J Orthop Surg Traumatol* 25:29–37
- Gnant M, Dubsy P, Hadji P (2012) Bisphosphonates: prevention of bone metastases in breast cancer. *Recent Results Cancer Res* 192:65–91
- Ahn KM (2014) Chapter 8. Bisphosphonate related osteonecrosis of the jaw in multiple myeloma. Multiple myeloma: risk factors, diagnosis and treatments. Nova Science publishers, Inc., New York
- Ruggiero SL, Mehrotra B, Rosenberg TJ, Engroff SL (2004) Osteonecrosis of the jaws associated with the use of bisphosphonates: a review of 63 cases. *J Oral Maxillofac Surg* 62:527–34
- Gnant M, Minieritsch B, Luschin-Ebengreuth G, Kainberger F, Kassmann H, Pischinger-Solkner JC et al (2008) Adjuvant endocrine therapy plus zoledronic acid in premenopausal women with early-stage breast cancer: 5-year follow-up of the ABCSG-12 bone-mineral density substudy. *Lancet Oncol* 9:840–9
- Hillner BE, Ingle JN, Chlebowski RT, Gralow J, Yee GC, Janjan NA et al (2003) American Society of Clinical Oncology 2003 update on the role of bisphosphonates and bone health issues in women with breast cancer. *J Clin Oncol* 21:4042–57
- Rodan GA, Fleisch HA (1996) Bisphosphonates: mechanisms of action. *J Clin Invest* 97:2692–6
- Hughes DE, MacDonald BR, Russell RG, Gowen M (1989) Inhibition of osteoclast-like cell formation by bisphosphonates in long-term cultures of human bone marrow. *J Clin Invest* 83:1930–5
- Hughes DE, Wright KR, Uy HL, Sasaki A, Yoneda T, Roodman GD et al (1995) Bisphosphonates promote apoptosis in murine osteoclasts in vitro and in vivo. *J Bone Miner Res* 10:1478–87
- Sahni M, Guenther HL, Fleisch H, Collin P, Martin TJ (1993) Bisphosphonates act on rat bone resorption through the mediation of osteoblasts. *J Clin Invest* 91:2004–11
- Shannon J, Shannon J, Modelevsky S, Grippo AA (2011) Bisphosphonates and osteonecrosis of the jaw. *J Am Geriatr Soc* 59:2350–5
- Body JJ (2003) Effectiveness and cost of bisphosphonate therapy in tumor bone disease. *Cancer* 97:859–65
- Berenson JR (2005) Recommendations for zoledronic acid treatment of patients with bone metastases. *Oncologist* 10:52–62
- Coleman RE (2000) Optimising treatment of bone metastases by Aredia(TM) and Zometa(TM). *Breast Cancer* 7:361–9
- Marx RE (2003) Pamidronate (Aredia) and zoledronate (Zometa) induced avascular necrosis of the jaws: a growing epidemic. *J Oral Maxillofac Surg* 61:1115–7
- Ruggiero SL, Dodson TB, Fantasia J, Goodday R, Aghaloo T, Mehrotra B et al (2014) American Association of Oral and Maxillofacial Surgeons position paper on medication-related osteonecrosis of the jaw—2014 update. *J Oral Maxillofac Surg* 72:1938–56
- Kourie HR, Antoun J, El Rassy E, Rassy M, Sader-Ghorra C, Kattan J (2015) Osteonecrosis of the jaw during biyearly treatment with zoledronic acid for aromatase inhibitor associated bone loss in early breast cancer: a literature review. *J Bone Oncol* 4:77–9
- Matsuo A, Hamada H, Takahashi H, Okamoto A, Kaise H, Chikazu D (2015) Evaluation of dental implants as a risk factor for the development of bisphosphonate-related osteonecrosis of the jaw in breast cancer patients. *Odontology*. [Epub ahead of print]
- Pilanci KN, Alco G, Ordu C, Sarsenov D, Celebi F, Erdogan Z et al (2015) Is administration of trastuzumab an independent risk factor for developing osteonecrosis of the jaw among metastatic breast cancer patients under zoledronic acid treatment? *Medicine (Baltimore)* 94:e671
- Edge SB BD, Compton CC, Fritz AG, Greene FL, Trotti A (2010) American Joint Committee on Cancer, editors. *AJCC cancer staging manual*, 7th edn. Springer, New York, NY
- Nomura T, Shibahara T, Uchiyama T, Yamamoto N, Shibui T, Yakushiji T et al (2013) Bisphosphonate-related osteonecrosis of jaw (BRONJ) in Japanese population: a case series of 13 patients at our clinic. *Bull Tokyo Dent Coll* 54:117–25
- Hoff AO, Toth BB, Altundag K, Johnson MM, Warneke CL, Hu M et al (2008) Frequency and risk factors associated with osteonecrosis of the jaw in cancer patients treated with intravenous bisphosphonates. *J Bone Miner Res* 23:826–36
- Woo SB, Hellstein JW, Kalmar JR (2006) Narrative [corrected] review: bisphosphonates and osteonecrosis of the jaws. *Ann Intern Med* 144:753–61
- Drake MT, Cremers SC (2010) Bisphosphonate therapeutics in bone disease: the hard and soft data on osteoclast inhibition. *Mol Interv* 10:141–52
- Holzinger D, Seemann R, Klug C, Ewers R, Milles G, Baumann A et al (2013) Long-term success of surgery in bisphosphonate-related osteonecrosis of the jaws (BRONJs). *Oral Oncol* 49:66–70
- Eid A, Atlas J (2014) The role of bisphosphonates in medical oncology and their association with jaw bone necrosis. *Oral Maxillofac Surg Clin North Am* 26:231–7
- Jacobsen C, Zemann W, Obwegeser JA, Gratz KW, Metzler P (2014) The phosphorous necrosis of the jaws and what can we learn from the past: a comparison of “phossy” and “bisphossy” jaw. *Oral Maxillofac Surg* 18:31–7
- Rayman S, Almas K, Dincer E (2009) Bisphosphonate-related jaw necrosis: a team approach management and prevention. *Int J Dent Hyg* 7:90–5
- Mashiba T, Hirano T, Turner CH, Forwood MR, Johnston CC, Burr DB (2000) Suppressed bone turnover by bisphosphonates increases microdamage accumulation and reduces some biomechanical properties in dog rib. *J Bone Miner Res* 15:613–20
- Jang HW, Kim JW, Cha IH (2015) Development of animal model for bisphosphonates-related osteonecrosis of the jaw (BRONJ). *Maxillofac Plast Reconstr Surg* 37:18
- Tam Y, Kar K, Nowzari H, Cha HS, Ahn KM (2014) Osteonecrosis of the jaw after implant surgery in patients treated with bisphosphonates—a presentation of six consecutive cases. *Clin Implant Dent Relat Res* 16:751–61
- Graziani F, Vescovi P, Campisi G, Favia G, Gabriele M, Gaeta GM et al (2012) Resective surgical approach shows a high performance in the management of advanced cases of bisphosphonate-related osteonecrosis of the jaws: a retrospective survey of 347 cases. *J Oral Maxillofac Surg* 70:2501–7
- Jang-Ha Lee M-KK, Kim S-G, Park Y-W, Park S-W, Park Y-J (2013) Surgical management of bisphosphonate related osteonecrosis of the jaw using pedicled buccal fat pad flap. *J Korean Assoc Maxillofac Plast Reconstr Surg* 35:174–7
- Ho Kyung Lee MHS, Pang KM, Song SI, Lee JK (2013) Comparative study on surgical and conservative management of bisphosphonate-related osteonecrosis of the jaw (BRONJ) in disease stage 2. *J Korean Assoc Maxillofac Plast Reconstr Surg* 35:302–9
- Saad F, Lipton A, Cook R, Chen YM, Smith M, Coleman R (2007) Pathologic fractures correlate with reduced survival in patients with malignant bone disease. *Cancer* 110:1860–7