Predictive Factors of Ectopic Eruption of the Maxillary First Permanent Molar

Jimin Sun, Okhyung Nam, Misun Kim, Hyoseol Lee, Sungchul Choi

Department of Pediatric Dentistry, School of Dentistry, Kyung-Hee University

Abstract

In order to provide a diagnostic basis for predicting the possibility of the self-correction of ectopic first permanent molars, differences among normal eruption, reversible and irreversible ectopic eruption of maxillary first permanent molars were retrospectively analyzed. The angles of the long axes and the occlusal lines between the maxillary first permanent molar and the adjacent tooth were measured by panoramic radiographs.

The occlusal relationship of second primary molars was also investigated. There is a statistically significant difference between the ectopic eruption group and normal group (p < 0.05), but not between the reversible and irreversible ectopic eruption groups (p > 0.05). The angles between the second primary molar and the first permanent molar, the second primary molar and the second permanent molar in ectopic groups showed a smaller degree than those of the control group. Mesial step was found more frequently in the ectopic eruption group than the normal group.

In conclusion, the angulation of the first permanent molar and tooth germ of the maxillary second permanent molar showed close relation with ectopic eruption of the maxillary first permanent molar and ectopic first permanent molar is likely to occur in class **II** patients with maxillary deficiency.

Key words: First permanent molar, Irreversible ectopic eruption, Reversible ectopic eruption

I. Introduction

Ectopic eruption of the maxillary first permanent molar (FPM) usually presents as an interruption of the eruption path due to the mesial tooth eruption against its normal path¹⁾. The ectopic FPM usually contacts the distal prominence of the crown of the adjacent primary second molar and may cause atypical resorption and result in premature loss of the adjacent primary molar²⁾. The prevalence of ectopic maxillary FPM varies from 2% to 6%, and is predominant in males³⁾. And the frequency is higher in children with cleft lip and palate than in

normal children⁴⁾.

Ectopic eruption of the maxillary FPM has a multifactorial etiology⁵⁾. The following possible etiologic factors were suggested by Pulver⁶⁾: larger than normal maxillary primary and permanent molars, larger affected FPMs and primary second molars, smaller maxillae, posterior position of the maxillae in relation to the cranial base, abnormal angulation of eruption of the maxillary FPM, and delayed calcification of some affected FPMs. Bjerklin and Kurol⁷⁾ showed that mesial angulation and large mesiodistal width of the FPM were the two most significant factors.

Corresponding author: Sungchul Choi

Department of Pediatric Dentistry, School of Dentistry, Kyung-Hee University, 26, Kyungheedae-ro, Dongdaemun-gu, Seoul, 02447, Republic of Korea Tel: +82-2-958-9371 / Fax: +82-2-965-7247 / E-mail: pedochoi@khu.ac.kr

Received November 17, 2015 / Revised November 26, 2015 / Accepted November 26, 2015

Ectopic maxillary FPM is classified into two types: reversible and irreversible⁵⁾. In the reversible type, the FPM spontaneously corrects its abnormal eruption path and erupts in a normal position. In the irreversible type, it remains in the impacted position until treatment is provided or premature exfoliation of the adjacent primary molar occurs¹⁾. This can lead to several complications, such as mesial tipping or rotation of the permanent molar, unfavorable occlusion, and inadequate space for the succeeding second premolar^{8–10)}.

The severity of complications can differ between the two types of ectopic FPM. There have been many studies to analyze the cause of ectopic eruption, but a few attempts to establish the diagnostic tool for predicting self-correction of ectopic FPMs^{4-7,11)}. In this study, the differences between reversible and irreversible ectopic eruption were investigated to provide a diagnostic basis for predicting the possibility of self-correction of ectopic first permanent molars.

I. Materials and Methods

1. Sample collection

The study proposal was reviewed and approved by the

Ethics Committee of Kyung Hee Dental Hospital, Kyung Hee University (KHD-IRB-1506-2).

Children aged 5-9 years who attended the Department of Pediatric Dentistry, Kyung Hee University Dental Hospital, Seoul, Korea, between 2010 and 2014 were retrospectively analyzed. Based on the presence of locking between the FPM and the cervix of the primary second molar on panoramic radiographs, the patients were classified into the following two groups: normal eruption and ectopic eruption. Ectopic eruption was divided into reversible and irreversible types by evaluating consecutive panoramic radiographs (Fig. 1).

2. Radiographic analysis

To evaluate the differences among the three groups (normal eruption, reversible ectopic eruption, and irreversible ectopic eruption), the angles of the long axes and the occlusal lines were measured using PiView STAR DICOM viewer software (version 5.0.6.1; IN-FINITT Healthcare Co., Ltd., Seoul, Korea). Each measurement was performed by two operators to minimize the error, and the mean value was used.

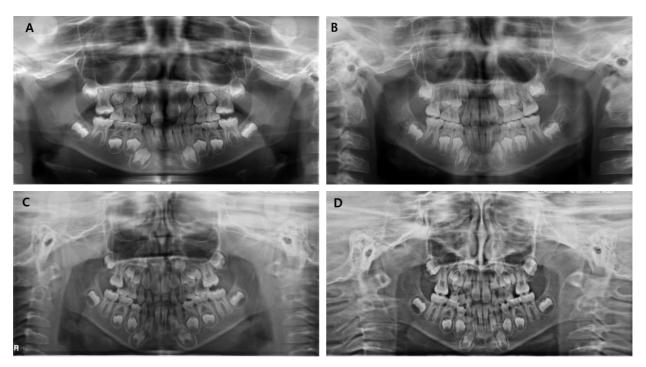

Fig. 1. Panoramic radiographs of reversible and irreversible ectopic eruption. Initial (A) and follow-up (B) panoramic radiograph classified as reversible ectopic eruption. Initial (C) and follow-up (D) panoramic radiograph classified as irreversible ectopic eruption.

1) Angles between the long axes of molars

The angles between the long axes of the maxillary primary second molar and the FPM, the maxillary primary second molar and the tooth germ of the maxillary second permanent molar, and the FPM and the tooth germ of the maxillary second permanent molar were measured. The long axis was set up with the line extending occlu-

so-cervically parallel at the center of the tooth. In the case of second primary molar with the distal resorption, the center of the tooth was measured by presumed distal outline. The angle was defined as (+) when it showed distal angulation compared to the reference molar, and (-) when their relations were opposite (Fig. 2).

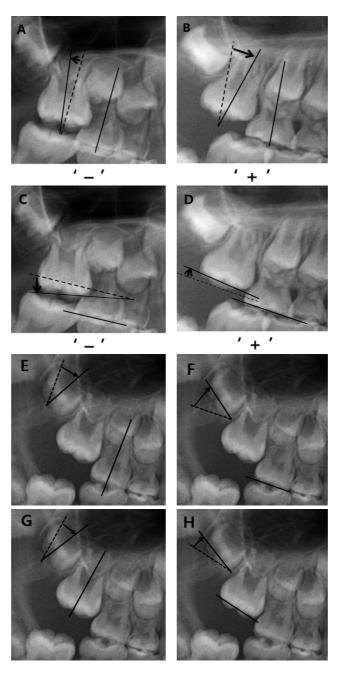

Fig. 2. Measurement methods of the angles on panoramic radiograph. A, B: Measurement method of the positive and negative value of angle between the long axes. C, D: Measurement method of the positive and negative value of angle between occlusal lines. E, F: Measurement method of the angle between second primary molar and the tooth germ of maxillary second permanent molar. G, H: Measurement method of the angle between FPM and the tooth germ of maxillary second permanent molar.

2) Angles between the occlusal lines of molars

The angles between the occlusal lines of the maxillary primary second molar and the maxillary FPM, the maxillary primary second molar and the tooth germ of the maxillary second permanent molar, and the maxillary FPM and the tooth germ of the maxillary second permanent molar were measured. The angle was defined as (+) when the distal part of the occlusal line of the molar was positioned higher than an imaginary line parallel to the occlusal line of the reference molar, and (-) when the opposite relationship was evident (Fig. 2).

3. Occlusal relationship in the primary dentition

The occlusal relationship in the primary dentition was evaluated using the relationship between the terminal plane of the maxillary and mandibular primary second molars. It was classified into the mesial step, distal step, and flush terminal plane.

4. Statistical analysis

The differences of angles among groups were analyzed by one-way ANOVA with 5% significance level. Paired t-tests were conducted to compare each group. SPSS version 15.0 (SPSS Inc., Chicago, IL, USA) was used for all statistical analyses.

II. Results

The study population included 127 children (74 male and 53 girls). The normal eruption group consisted of 80 children (47 boys and 33 girls) and the ectopic eruption group included 47 children (27 boys and 20 girls). Forty-seven children presented with 59 ectopic eruptions of the maxillary FPMs; of these, 28 cases were reversible type and 31 were irreversible type.

Ectopic FPM occurred more frequently in boys than in girls. (Boy: girl ratio, 1.35:1) Ectopic FPM occurred unilaterally in 57.4% and bilaterally in 42.6%. Of unilateral ectopic FPMs, 59.3% (n = 16) were on the right side and 40.7% (n = 11) were on the left.

A paired t-test was performed to determine the error of the values measured by two operators. All measurements were compared respectively and no significant differences were found (p > 0.05).

The angles between the long axes of molars are shown in Figure 3. The ectopic eruption group showed a (-) angle between the primary second molar and the FPM. And ectopic eruption group showed smaller angles than the normal eruption group, with the exception of the angle between the long axes of the FPM and the tooth germ of the maxillary second permanent molar. These differences were statistically significant between the ectopic eruption and normal eruption groups (p < 0.001),

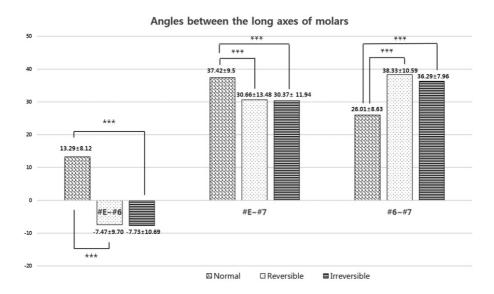

Fig. 3. Angles between the long axes of molars. Values are mean \pm standard deviation. #E: the second primary molar, #6: the maxillary first permanent molar, #7: the tooth germ of the second permanent molar. Paired t-test analysis (***: p < 0.001, **: p < 0.001, *: p < 0.05)

but not between the reversible and irreversible ectopic eruption groups (p > 0.05).

Figure 4 shows the angles between the occlusal lines in the molars. The ectopic eruption group showed a (-) angle between the primary second molar and the FPM. Ectopic eruption group showed smaller angles than the normal eruption group, with the exception of the angle between the long axes of the FPM and the tooth germ of the maxillary second permanent molar. These differences were statistically significant (p < 0.05) between the ectopic eruption and normal eruption groups but not between the reversible and irreversible ectopic eruption groups (p > 0.05).

Data on the occlusal relationships of the primary dentition are given in Table 1. In the normal eruption group, the primary relationship was mesial step (56%), followed by flush terminal plane (40%) and distal step (4%). In the reversible ectopic eruption group, the primary relationship was mesial step (79%), followed by flush terminal plane (21%). And the irreversible ectopic eruption group showed the same trend: mesial step (77%), flush terminal plane (23%). Interestingly, there is no ectopic eruption in distal step.

W. Discussion

The distinction between reversible- and irreversibletype ectopic eruption of the FPM is important in terms of early diagnosis and treatment of ectopic eruption of the maxillary FPM¹³⁾. Although the cone beam computed tomography (CBCT) provides high resolution, accurate, real size images without superimposition. It would be clinically useful to develop a method to predict the possibility of self-correction of ectopic eruption using radiographs. Because CBCT is expensive, not widely available and high-dose radiation would expose to the young patient compared to conventional techniques 14). Therefore, in this study, panoramic radiographs was used for the evaluation, which are commonly used in dental examinations. It would be clinically useful to develop a way to predict the possibility of self-correction of ectopic eruption using panoramic radiographs, which are commonly used in dental examinations.

In this study, panoramic radiographs were used for evaluation. The points from which measurements should be taken are easily determined using panoramic radiographs. However, there is the possibility of errors in

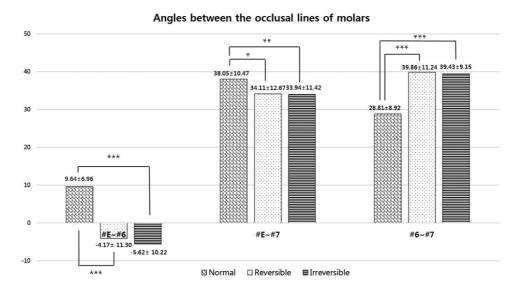

Fig. 4. Angles between the occlusal lines of molars. Values are mean \pm standard deviation. #E: the second primary molar, #6: the maxillary first permanent molar, #7: the tooth germ of second permanent molar. Paired t-test analysis (***: p < 0.001, **: p < 0.01, *: p < 0.05)

measurements because distortion may occur during image construction from such radiographs¹⁵⁻¹⁸⁾. Samawi and Burke¹⁷⁾ reported that the molar teeth expressed the smallest amount of distortion in both arches in panoramic radiographs. Although the method for measuring the angle on the panoramic radiograph has the possibility of errors, this is the most common and easy way which the clinician routinely gets.

Ectopic eruption was classified as reversible or irreversible ectopic eruption by a series of radiograph. In the case of irreversible ectopic eruption, most were treated after diagnosis¹⁹⁾. However, when it was difficult to maintain second primary molar due to the pain or mobility, the treatment of space gaining after exfoliation or comprehensive orthodontic treatment was planned.

In accordance with previous reports, male predominance in ectopic FPM was confirmed in our results^{20,21)}. Reversible ectopic eruption made up 47% of the total number of cases, in contrast to a previous report that 59% of ectopic FPMs are spontaneously corrected¹⁾.

Bjerklin and Kurol⁷⁾ studied possible etiologic factors and suggested that increase in mesial angle and mesiodistal width of FPM were significant factors of irreversible ectopic eruption of the FPM. Based on this study, the angle of long axis and occlusal line of maxillary FPM and adjacent teeth was measured using panoramic radiograph.

The angles of the long axes and occlusal lines between the primary second molar and FPM differed significantly between the normal and ectopic eruption groups, suggesting that the mesial angulation of the maxillary FPM is more pronounced in those with reversible and irreversible ectopic eruption. Impacted FPM appeared to be hardly self-corrected as the angles between the long axes and between occlusal lines decreased. However, there were no significant differences between the reversible-and irreversible-type ectopic eruption groups.

Regarding the primary second molar and the tooth germ of the maxillary second permanent molar, the measured values differed significantly between the control and ectopic eruption groups, suggesting that the mesial angulation of the tooth germ of the maxillary second permanent molar may be related to reversible and irreversible ectopic eruption of the FPM. However, there were no significant differences between the reversible-and irreversible-type ectopic eruption groups. The measurement method has a limitation in terms of constructing the long axis and occlusal line of the tooth germ of

second permanent molar, because the second permanent molar is in a tooth-germ state when the FPM erupts.

The angles of the long axes and occlusal lines between the FPM and the tooth germ of the second permanent molar can be calculated using the angle between the primary second molar and FPM, and that between the primary second molar and the tooth germ of the second permanent molar. However, the measurements show a different value compared to the calculated values. This is thought to be due to errors in measurement. Normal eruption group showed smaller angles than the ectopic eruption group and these differences were statistically significant, suggesting that the degree of mesial angulation of the molar is more severe in the FPM than the tooth germ of second permanent molar.

Regarding the occlusal relationship in the primary dentition, mesial step was more frequently observed in the ectopic eruption group compared to the normal eruption group. To diagnose malocclusion in the primary dentition, the relationship between the terminal planes of the primary second molars is used. In addition, the terminal plane is commonly used to predict future occlusion in the permanent dentition^{22,23)}. The likelihood of developing a class I molar relationship in the permanent dentition is greatest when there is a mild mesial step during the primary dentition stage. In contrast, if there is an exaggerated mesial step, a class III permanent molar relationship is likely to develop. The presence of a distal step is highly predictive of the development of a class II permanent molar relationship²³⁾. Thus, the ectopic eruption group had a higher likelihood of a future class III permanent molar relationship, which is consistent with the findings of Salbach²⁴⁾.

V. Conclusion

Within the limitations of the study, the angulation of the FPM and the tooth germ of the maxillary second permanent molar were found to affect ectopic eruption of the maxillary FPM. The ectopic FPM appeared to be hardly self-corrected as the FPM and the tooth germ of second permanent molar were more mesially angulated. However, there were no significant differences between reversible—and irreversible—type ectopic eruptions. The high frequency of mesial step in the ectopic eruption group indicates that ectopic FPM is likely to occur in class III patients with maxillary deficiency.

References

- 1. Kurol J, Bjerklin K: Ectopic eruption of maxillary first permanent molars: a review. *ASDC J Dent Child*, 53:209-214, 1986.
- 2. Yuen S, Chan J, Tay F: Ectopic eruption of the maxillary permanent first molar: the effect of increased mesial angulation on arch length. *J Am Dent Assoc*, 111:447-451, 1985.
- 3. Young DH: Ectopic eruption of the first permanent molar. *J Dent Child*, 24:153–162, 1957.
- Barberia-Leache E, Suarez-Clua MC, Saavedra-Ontiveros D: Ectopic eruption of the maxillary first permanent molar: Characteristics and occurrence in growing children. *Angle Orthod*, 75:610-615, 2005.
- 5. Chintakanon K, Boonpinon P: Ectopic eruption of the first permanent molars: prevalence and etiologic factors. *Angle Orthod*, 68:153–160, 1998.
- 6. Pulver F: The etiology and prevalence of ectopic eruption of the maxillary first permanent molar. *ASDC J Dent Child*, 35:138-146, 1968.
- Bjerklin K, Kurol J: Ectopic eruption of the maxillary first permanent molar: etiologic factors. Am J Orthod, 84:147-155, 1983.
- 8. Cossman MH: Ectopic eruption: first molar impaction in the mixed dentition. *Dent Dig*, 76:349-353, 1970.
- Kurol J, Bjerklin K: Resorption of maxillary second primary molars caused by ectopic eruption of the maxillary first permanent molar: a longitudinal and histological study. ASDC J Dent Child, 49:273–279, 1982.
- Cheyne VD, Wessels KE: Impaction of permanent first molar with resorption and space loss in region of deciduous second molar. J Am Dent Assoc, 35: 774-787, 1947.
- Bjerklin K: Ectopic eruption of the maxillary first permanent molar. An epidemiological, familial, etiological and longitudinal clinical study. Swed Dent J Suppl, 100:1-66, 1994.
- 12. Campbell OA: Ectopic eruption of the first permanent molar. *J N J Dent Assoc*, 62:62–65, 1991.

- 13. Toutountzakis N, Katsaris N: Ectopic eruption of the maxillary first permanent molar. *Orthod Epitheorese*, 2:117-128, 1990.
- 14. Sheikhi M, Dakhil-Alian M, Bahreinian Z: Accuracy and reliability of linear measurements using tangential projection and cone beam computed tomography. *Dent Res J*, 12:271-277, 2015.
- 15. Philipp RG, Hurst RV: The cant of the occlusal plane and distortion in the panoramic radiograph. *Angle Orthod*, 48:317–323, 1978.
- Tronje G, Welander U, McDavid WD, Morris CR: Image distortion in rotational panoramic radiography. III. Inclined objects. *Acta Radiol Diagn*, 22: 585-592, 1981.
- 17. Samawi SS, Burke PH: Angular distortion in the orthopantomogram. *Br J Orthod*, 11:100-107, 1984.
- Stramotas S, Geenty JP, Petocz P, Darendeliler MA
 Accuracy of linear and angular measurements on panoramic radiographs taken at various positions in vitro. Eur J Orthod, 24:43–52, 2002.
- Oh MH, Lee SE, Park JH, et al.: Treatment of bilateral ectopic eruption of the first permanent molars. J Korean Acad Pediatr Dent, 40:48-52, 2013.
- Bjerklin K, Kurol J: Prevalence of ectopic eruption of the maxillary first permanent molar. Swed Dent J, 5:29-34, 1981.
- 21. Kurol J, Bjerklin K: Ectopic eruption of maxillary first permanent molars: familial tendencies. *ASDC J Dent Child*, 49:35–38, 1982.
- 22. Baume LJ: Physiological tooth migration and its significance for the development of occlusion; The biogenesis of accessional dentition. *J Dent Res*, 29:331–337, 1950.
- 23. Dean JA, Avery DR, Mcdonald RE: Dentistry for the child and adolescent, 9th ed., Mosby, 518–520, 2011.
- 24. Salbach A, Schremmer B, Grabowski R, Stahl de Castrillon F: Correlation between the frequency of eruption disorders for first permanent molars and the occurrence of malocclusion in early mixed dentition. *J Orofac Orthop*, 73:298–306, 2012.

국문초록

상악 제1대구치 이소 맹출의 예측 인자

선지민 · 남옥형 · 김미선 · 이효설 · 최성철

경희대학교 치의학전문대학원 소아치과학교실

본 연구는 이소맹출한 상악 제1대구치의 자율적 수정 가능성을 예측할 수 있는 진단적 기초를 제공하기 위하여 정상군과 가역성과 비가역성 이소맹출의 차이점을 비교 평가하고자 후향적으로 분석하였다. 상악 제1대구치와 인접치아 간의 장축과 교합평면간의 각도를 파노라마상에서 측정하였고, 제2유구치의 교합관계도 조사하였다. 이소맹출군과 정상군은 통계학적으로 유의한 차이를 보였지만(p < 0.05), 가역성과 비가역성 이소맹출군 간에는 통계학적으로 유의한 차이는 없었다(p > 0.05). 제2유구치와 제1대구치 그리고 제2대구치 치배 간의 각도는 정상군에 비해 이소맹출 군에서 작은 값을 보였으며, 근심 계단형이 이소맹출군에서 더 높은 빈도로 관찰되었다.

본 연구의 결과를 토대로 상악 제1대구치의 이소맹출은 상악 제1대구치와 제2대구치 치배의 각도와 관련이 있으며, 이소 맹출한 상악 제1대구치는 상악 저성장의 3급 부정교합 환자에서 보다 빈번하게 나타나는 경향이 있는 것을 알 수 있었다.

주요어: 상악 제1대구치, 가역성 이소맹출, 비가역성 이소맹출