

Pediatric Issue

Genetic Syndromes Associated with Craniosynostosis

Jung Min Ko, M.D., Ph.D.

Department of Pediatrics, Seoul National University College of Medicine, Seoul, Korea

Craniosynostosis is defined as the premature fusion of one or more of the cranial sutures. It leads not only to secondary distortion of skull shape but to various complications including neurologic, ophthalmic and respiratory dysfunction. Craniosynostosis is very heterogeneous in terms of its causes, presentation, and management. Both environmental factors and genetic factors are associated with development of craniosynostosis. Nonsyndromic craniosynostosis accounts for more than 70% of all cases. Syndromic craniosynostosis with a certain genetic cause is more likely to involve multiple sutures or bilateral coronal sutures. *FGFR2*, *FGFR3*, *FGFR1*, *TWIST1* and *EFNB1* genes are major causative genes of genetic syndromes associated with craniosynostosis. Although most of syndromic craniosynostosis show autosomal dominant inheritance, approximately half of patients are *de novo* cases. Apert syndrome, Pfeiffer syndrome, Crouzon syndrome, and Antley-Bixler syndrome are related to mutations in *FGFR* family (especially in *FGFR2*), and mutations in *FGFRs* can be overlapped between different syndromes. Saethre-Chotzen syndrome, Muenke syndrome, and craniofrontonasal syndrome are representative disorders showing isolated coronal suture involvement. Compared to the other types of craniosynostosis, single gene mutations can be more frequently detected, in one-third of coronal synostosis patients. Molecular diagnosis can be helpful to provide adequate genetic counseling and guidance for patients with syndromic craniosynostosis.

Key Words : Craniosynostosis · Apert syndrome · Pfeiffer syndrome · Crouzon syndrome · Antley-Bixler syndrome · Saethre-Chotzen syndrome.

INTRODUCTION

Craniosynostosis describes partial or complete premature fusion of cranial sutures. Ocular hypertelorism, proptosis, beaking of the nose and midface hypoplasia are the common facial features of the craniosynostosis. The prevalence of craniosynostosis is estimated to be 1 in 2100 to 2500 live births¹¹. The sagittal suture (40–55%) is the most commonly affected, followed by the coronal (20–25%), metopic (5–15%), and lambdoid (<5%) sutures¹³. The syndromic craniosynostosis is the hereditary form of craniosynostosis, which is associated with extracranial phenotypes such as limb, cardiac, central nervous system and tracheal malformations. Syndromic craniosynostosis comprises 15–30% of the total, and specific single gene mutations or chromosome abnormalities could be identified in at least 20% of all cases^{11,13}. Mutations of several genes including *FGFR1*, *FGFR2*, *FGFR3*, *TWIST1*, and *EFNB1* genes have been frequently reported to be associated with syndromic craniosynostosis (Table 1). Among identified genetic causes, mutations of the *FGFR2* gene are critically involved in various syndromic craniosynostosis showing multiple suture involvement. However, *FGFR2* mutations show variable clinical expressivity, and patients with the

same *FGFR2* mutation can exhibit diverse clinical manifestations¹². Therefore, *FGFR2*-related craniosynostosis syndromes are usually named according to the accompanying extra-cranial manifestations. Particularly in isolated coronal synostosis, single gene mutations can be detected in one-third of patients^{13,28}. This higher detection rate of mutations may indicate a stronger genetic background for coronal synostosis than other forms of craniosynostosis. Here, common genetic syndromes associated with craniosynostosis are introduced with a brief review of their respective genetic backgrounds.

GENETIC SYNDROMES WITH CRANIOSYNOSTOSIS INVOLVING MULTIPLE SUTURES

Among the various causative genes for craniosynostosis syndromes, *FGFR2*, *FGFR3*, and *FGFR1* comprise the *FGFR* family related to craniosynostosis and *FGFR2* is the main gene of the family¹. *FGFRs* play a central role in the growth and differentiation of mesenchymal and neuroectodermal cells by binding to FGF and initiation of signal transduction¹⁸. Also, *FGFRs* regulate cranial suture fusion on a macroscopic level. Animal studies suggest that defective FGF signal transduction due to mutations on

• Received : December 28, 2015 • Revised : March 17, 2016 • Accepted : March 21, 2016

• Address for reprints : Jung Min Ko, M.D., Ph.D.

Department of Pediatrics, Seoul National University College of Medicine, 101 Daehak-ro, Jongno-gu, Seoul 03080, Korea
Tel : +82-2-2072-3570, Fax : +82-2-743-3455, E-mail : jmk@snu.ac.kr

• This is an Open Access article distributed under the terms of the Creative Commons Attribution Non-Commercial License (<http://creativecommons.org/licenses/by-nc/3.0>) which permits unrestricted non-commercial use, distribution, and reproduction in any medium, provided the original work is properly cited.

Table 1. Common genetic syndromes associated with craniosynostosis

Genetic syndrome	Gene	Chromosome	Inheritance	Involved sutures	Hand/foot anomalies
Apert syndrome	<i>FGFR2</i>	10q26	Autosomal-dominant	Multiple	Syndactyly of hands and feet
Pfeiffer syndrome	<i>FGFR2</i> <i>FGFR1</i>	10q26 8p11.2–11.1	Autosomal-dominant	Multiple	Broad and medially deviated thumbs and big toes, brachydactyly
Crouzon syndrome	<i>FGFR2</i> <i>FGFR3</i>	10q26 4p16.3	Autosomal-dominant	Multiple	Normal hands and feet, normal intelligence
Antley-Bixler syndrome	<i>FGFR2</i> <i>POR</i>	10q26	<i>FGFR2</i> ; autosomal-dominant <i>POR</i> ; autosomal-recessive	Multiple	Radio-humeral or radio-ulnar synostosis, congenital adrenal hyperplasia (<i>POR</i>)
Saethre-Chotzen syndrome	<i>TWIST1</i>	7p21	Autosomal-dominant	Coronal	Ptois, syndactyly, hearing loss
Muenke syndrome	<i>FGFR3</i> (p.Pro250Arg)	4p16.3	Autosomal-dominant	Coronal	Normal hands and feet
Craniofrontonasal syndrome	<i>EFNB1</i>	Xq12	X-linked dominant	Coronal	Bifid nasal tip, cleft lip and/or palate, syndactyly, grooved nails



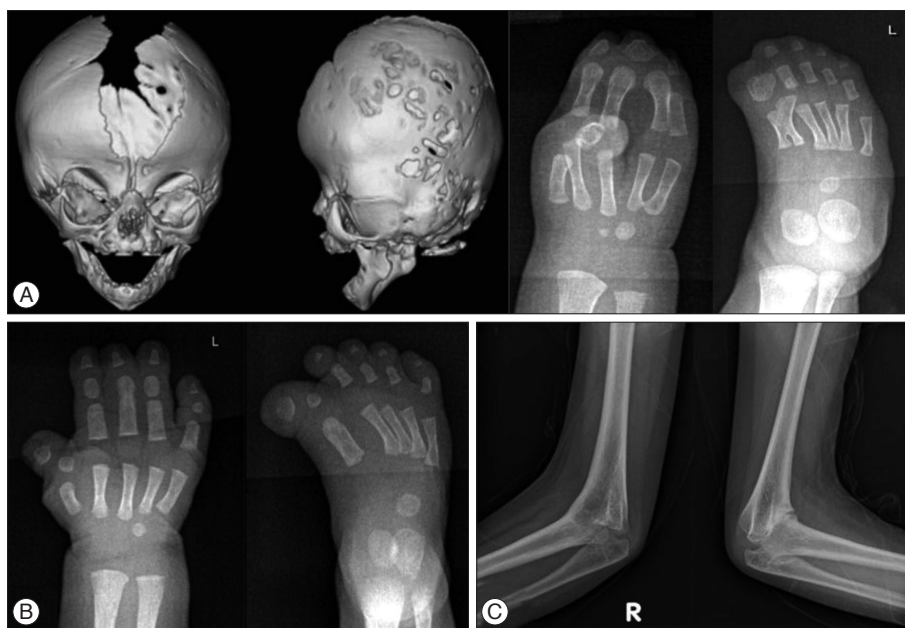

Fig. 1. A : Pre-operative 3D CT images show brachycephaly with premature fusion of bilateral coronal and lambdoid sutures, and skeletal radiographs show complex syndactyly of the hands and feet in Apert syndrome. B : Skeletal radiographs of the hands and feet show cutaneous syndactyly, broad radially-deviated thumbs, and broad big toes in Pfeiffer syndrome. C : Bilateral radio-humeral synostosis of the elbows joints was noted in Antley-Bixler syndrome.

FGFRs leads to growth arrest of the cranium and the midface²⁰. Mutations in *FGFRs* have been linked to various clinical craniosynostosis syndromes including Apert (OMIM#101200), Pfeiffer (OMIM#101600), Crouzon (OMIM#123500), Antley-Bixler (OMIM#207410, 201750), Muenke (OMIM#602849), Beare-Stevenson (OMIM#123790), and Jackson-Weiss (OMIM#123150) syndromes. These *FGFR*-related craniosynostosis syndromes are autosomal-dominantly inherited, and share several craniofacial features including premature closure of multiple cranial sutures. On the other hand, a wide phenotypic range has been shown even in patients with identical *FGFR2* mutations¹⁷. Therefore, differential diagnosis is usually based on presence or absence of distinct limb and dermatological features¹⁸.

Apert syndrome

Apert syndrome (AS) is characterized by craniofacial malfor-

mations including bicoronal synostosis and severe symmetrical syndactyly of fingers and toes (Fig. 1A). Syndactyly is a characteristic feature of AS that permits distinction from the other *FGFR2*-related syndromes, and shows a complex fusion leading to ‘miten hand’ deformity in both hands and feet. It occurs in 6–15 out of 1000000 live births³. This syndrome is caused by a genetic mutation in the *FGFR2* gene, and approximately 98% of all patients have specific missense mutations of *FGFR2* located in the linker between the IgII and IgIII domains, either p.Ser252Trp (66%) or p.Pro253Arg (32%)²⁴. Facial manifestations include a flat forehead and retracted midface, proptosis, hypertelorism, and low-set ears. Narrow pharynx and retracted midface frequently result in airway compromise. The other associated anomalies are skeletal malformations, poor joint mobility, eye and ear problems, cleft palate, and orthodontic and other dental problems. Learning disability requiring special education is also

commonly accompanied (40–70%)¹. Most of patients with AS arise from *de novo* mutations, which are mainly originated from sperms of their father⁹.

Pfeiffer syndrome

Distinctive and characteristic features of Pfeiffer syndrome (PS) are broad, radially deviated thumbs and/or big toes along with craniosynostosis. Partial syndactyly on hands and feet can be accompanied in some patients (Fig. 1B). This syndrome affects about 1 in 100000 live births²⁶. Other manifestations including hydrocephalus, proptosis, ankylosed elbows, visceral anomalies, and delayed neuropsychological development may be found. The craniofacial severity is variable among PS patients, and PS can be classified into three clinical subtypes based on the severity of clinical phenotypes. Type 1 has the 'classic' phenotypes with brachycephaly, midface hypoplasia, finger and toe abnormalities, and normal intelligence with generally good outcome. Type 2 and 3 show more severe phenotypes including cloverleaf skull (only shown in Type 3), severe proptosis, elbow ankylosis or synostosis, developmental delay with neurological complications^{11,26}. Mutations in both *FGFR2* and *FGFR1* cause PS, and *FGFR2* mutations found in PS overlap those in Crouzon syndrome. Differentiation between PS and Crouzon syndrome rely on the presence or absence of hands and feet anomalies^{23,26}.

Crouzon syndrome

Crouzon syndrome (CS) is the representative craniofacial dysostosis syndrome, showing a prevalence of 16 in 1000000 live births²². Craniofacial characteristics of CS are a tall and flat forehead, proptosis, and midface hypoplasia. However, the severity of facial deformity is milder than that of AS, and cleft palate is rarely associated with CS. In opposition to AS or PS, CS has normal intelligence, hands and feet¹⁴. Most (94%) of CS is caused by mutations in *FGFR2*¹¹, although a specific mutation in *FGFR3* (p.Ala391Glu) has been identified in patients with CS and acanthosis nigricans on the skin¹⁸. Advanced paternal age linked to *de novo* development of CS in the offspring has also been demonstrated⁸.

Antley-Bixler syndrome

Antley-Bixler syndrome (ABS) is a rare form of syndromic craniosynostosis with additional systemic synostosis, including radio-humeral or radio-ulnar synostosis (Fig. 1C). ABS also shows mid-facial hypoplasia, which leads to airway narrowing in most patients. Some patients have congenital heart diseases and renal anomalies. To date, two genes (*FGFR2* and *POR*) have been identified to cause ABS¹⁵. Patients with *FGFR2* shows severe skeletal manifestations and associated complications without endocrinological or genital abnormalities. However, patients with *POR* mutations present skeletal manifestations and congenital adrenal hyperplasia with ambiguous genitalia²⁹. In contrast to the inheritance pattern of *FGFR2* mutation (autosomal-dominant), *POR* mutations are inherited in an autosomal recessive fashion.

The *POR* gene encodes P450 oxidoreductase (POR), which transfers electrons to microsomal enzymes, including three other steroidogenic enzymes. Therefore, POR-deficient patients show not only impaired sexual development and steroidogenesis but also skeletal malformations, the mechanism of which is presumed to involve the role of cholesterol biosynthesis in bone formation⁷.

GENETIC SYNDROMES ASSOCIATED ISOLATED CORONAL SYNOSTOSIS

The coronal synostosis, the second most common form of craniosynostosis, accounts for 20–25% of all patients with craniosynostosis. Single gene mutations can be more frequently detected in one-third of patients with coronal synostosis (bicoronal, 37.5%; unicoronal, 17.5%) than other types of isolated suture synostosis^{13,28}. Among causative genes, the *TWIST1*, *FGFR3*, and *EFNB1* genes are known to be associated with coronal synostosis, particularly in syndromic patients¹³.

Saethre-Chotzen syndrome

Saethre-Chotzen syndrome (SCS), also known as acrocephalosyndactyly type III, usually involves unilateral or bilateral coronal synostosis and mild limb deformities (Fig. 2A). It is autosomal-dominantly inherited and is induced by loss-of-function mutations of *TWIST1*, detected in 60–80% of SCS patients². *TWIST1* encodes for a transcription factor that is responsible for mesenchymal cell development of cranium. *TWIST1* also has been thought to be interacted with *FGFR2* during fetal developmental⁶. The estimated prevalence of SCS is 1 in 25000–50000 live births¹⁹. The clinical phenotypes of SCS vary profoundly, ranging from isolated unicoronal craniosynostosis to the most extreme manifestation of multiple suture involvement. Other clinical features of this syndrome include ptosis, low-set ears, hearing loss, hypertelorism, broad great toes, clinodactyly, and partial syndactyly. Most patients have normal intelligence²¹.

Muenke syndrome

Muenke syndrome (MS) is also characterized by unilateral or bilateral coronal synostosis with autosomal dominant inheritance. The other features shown in MS are proptosis, down-slanting palpebral fissures, hearing loss, developmental delay, and specific bone anomalies of the hands and feet²⁴. Significant phenotypic overlap has been detected between SCS and MS, as coronal suture involvement is the major clinical finding. A single mutation of p.Pro250Arg in *FGFR3* is the defining molecular characteristic of Muenke syndrome⁵. However, the mutation, p.Pro250Arg in *FGFR3*, is also known to be the single largest etiology and it can be found in nonsyndromic cases besides MS⁴. The birth prevalence harboring this mutation is approximately 1 in 10000 live births, accounting for 8–10% of patients with coronal synostosis¹⁶. Considering that MS shows variable expressivity in craniosynostosis and is known as a relatively common diag-

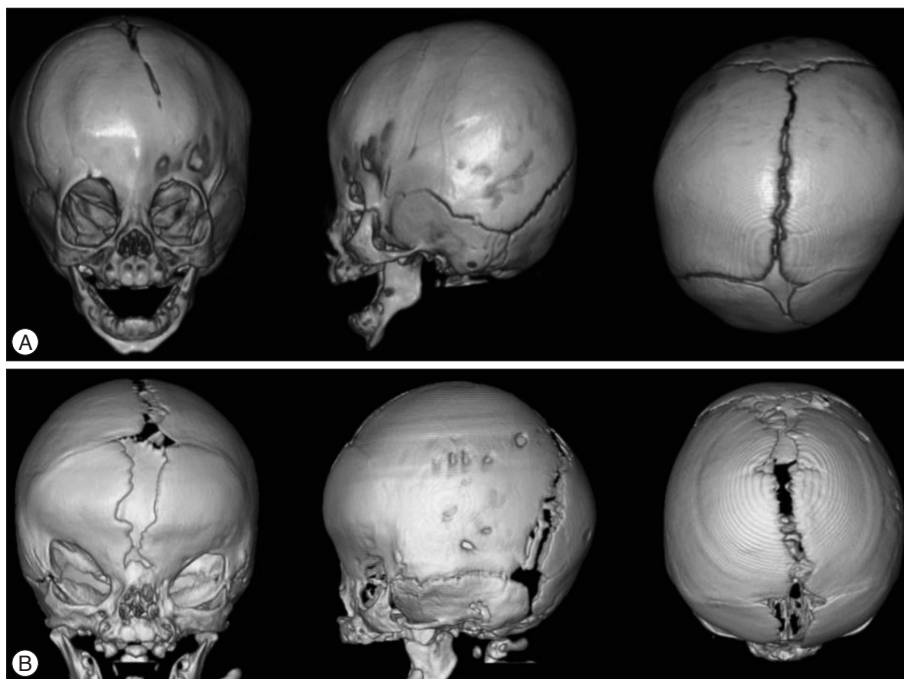

Fig. 2. A : Pre-operative 3D CT images show asymmetric skull shape with unilateral (left) coronal synostosis in Saethre-Chotzen syndrome. B : Brachycephaly due to bilateral coronal synostosis, lateral displacement of orbits, and central defects between frontal bones are noted on the 3D CT images in craniofrontonasal syndrome.

nosis in patients with craniosynostosis syndromes, testing for p.Pro250Arg in *FGFR3* can be recommended as the first-line genetic study to perform in nonsyndromic craniosynostosis patients¹¹.

Craniofrontonasal syndrome

Craniofrontonasal syndrome (CFNS) is a rare form of syndromic craniosynostosis affecting bilateral coronal sutures. Unique facial dysmorphism on the midline structures including hypertelorism, frontal bossing, grooved or bifid nasal tip, cleft lip and/or palate, high arched palate can be the important clues to clinical diagnosis of CFNS (Fig. 2B)¹. Clavicle pseudoarthrosis, syndactyly, clinodactyly, broad thumbs with grooved nails, wiry hair, and dental anomalies are also frequently accompanied. Most patients have normal intelligence¹⁰. The causative gene *EFNB1* on chromosome Xq12, encodes for a membrane-anchored ligand which can bind to an ephrin tyrosine-kinase receptor. This receptor is responsible for the regulation of embryonic tissue-border formation, and is important for skeletal and craniofacial development⁴. CFNS shows a paradoxical X-linked inherited pattern. Contrary to most X-linked disorders, females are more severely affected in CFNS, whereas males are asymptomatic or show milder facial phenotypes²⁷. This phenomenon is associated with the process of random X-inactivation in females. X-inactivation in females is a process by which one of the two copies of the X chromosome present is inactivated to balance genetic material of the X chromosome with males. The choice of which X chromosome will be inactivated is random. So, mosaic pattern of cells in females may interfere with normal cell-cell interactions and result in the severe clinical phenotypes shown in females²⁵.

CONCLUSION

Great progress in the detection and analysis of craniosynostosis-causative genes has been made in recent years, but craniosynostosis remains a heterogeneous and challenging disorder. Even though specific genetic alterations including single gene mutations or chromosome abnormalities could be identified only in approximately 20% of patients with craniosynostosis, molecular diagnoses can prove helpful in providing adequate genetic counseling to their family members and anticipating associated complications in later life, for these mutation-identified patients.

• Acknowledgements

This study was supported by a grant of the Korean Health Technology R&D Project, Ministry of Health & Welfare, Republic of Korea (A120030).

References

1. Arnaud E, Renier D, Marchac D : Prognosis for mental function in scaphocephaly. *J Neurosurg* 83 : 476-479, 1995
2. Cai J, Goodman BK, Patel AS, Mulliken JB, Van Maldergem L, Hoganson GE, et al. : Increased risk for developmental delay in Saethre-Chotzen syndrome is associated with TWIST deletions : an improved strategy for TWIST mutation screening. *Hum Genet* 114 : 68-76, 2003
3. Cohen MM Jr, Kreiborg S, Lammer EJ, Cordero JF, Mastroiacovo P, Erickson JD, et al. : Birth prevalence study of the Apert syndrome. *Am J Med Genet* 42 : 655-659, 1992
4. Compagni A, Logan M, Klein R, Adams RH : Control of skeletal patterning by ephrinB1-EphB interactions. *Dev Cell* 5 : 217-230, 2003
5. Doherty ES, Lacbawan F, Hadley DW, Brewer C, Zalewski C, Kim HJ, et al. : Muenke syndrome (FGFR3-related craniosynostosis) : expansion of the phenotype and review of the literature. *Am J Med Genet A* 143A : 3204-3215, 2007

6. El Ghouzzi V, Lajeunie E, Le Merrer M, Cormier-Daire V, Renier D, Munnich A, et al. : Mutations within or upstream of the basic helix-loop-helix domain of the TWIST gene are specific to Saethre-Chotzen syndrome. *Eur J Hum Genet* 7 : 27-33, 1999
7. Flück CE, Miller WL : P450 oxidoreductase deficiency : a new form of congenital adrenal hyperplasia. *Curr Opin Pediatr* 18 : 435-441, 2006
8. Glaser RL, Jiang W, Boyadjiev SA, Tran AK, Zachary AA, Van Maldergem L, et al. : Paternal origin of FGFR2 mutations in sporadic cases of Crouzon syndrome and Pfeiffer syndrome. *Am J Hum Genet* 66 : 768-777, 2000
9. Goriely A, McVean GA, van Pelt AM, O'Rourke AW, Wall SA, de Rooij DG, et al. : Gain-of-function amino acid substitutions drive positive selection of FGFR2 mutations in human spermatogonia. *Proc Natl Acad Sci U S A* 102 : 6051-6056, 2005
10. Grutzner E, Gorlin RJ : Craniofrontonasal dysplasia : phenotypic expression in females and males and genetic considerations. *Oral Surg Oral Med Oral Pathol* 65 : 436-444, 1988
11. Johnson D, Wilkie AO : Craniosynostosis. *Eur J Hum Genet* 19 : 369-376, 2011
12. Kan SH, Elanko N, Johnson D, Cornejo-Roldan L, Cook J, Reich EW, et al. : Genomic screening of fibroblast growth-factor receptor 2 reveals a wide spectrum of mutations in patients with syndromic craniosynostosis. *Am J Hum Genet* 70 : 472-486, 2002
13. Kimonis V, Gold JA, Hoffman TL, Panchal J, Boyadjiev SA : Genetics of craniosynostosis. *Semin Pediatr Neurol* 14 : 150-161, 2007
14. Kreiborg S, Cohen MM Jr : Is craniofacial morphology in Apert and Crouzon syndromes the same? *Acta Odontol Scand* 56 : 339-341, 1998
15. Miller WL : P450 oxidoreductase deficiency : a new disorder of steroidogenesis with multiple clinical manifestations. *Trends Endocrinol Metab* 15 : 311-315, 2004
16. Moloney DM, Wall SA, Ashworth GJ, Oldridge M, Glass IA, Francomano CA, et al. : Prevalence of Pro250Arg mutation of fibroblast growth factor receptor 3 in coronal craniosynostosis. *Lancet* 349 : 1059-1062, 1997
17. Mulliken JB, Steinberger D, Kunze S, Müller U : Molecular diagnosis of bilateral coronal synostosis. *Plast Reconstr Surg* 104 : 1603-1615, 1999
18. Passos-Bueno MR, Serti Eacute AE, Jehee FS, Fanganiello R, Yeh E : Genetics of craniosynostosis : genes, syndromes, mutations and genotype-phenotype correlations. *Front Oral Biol* 12 : 107-143, 2008
19. Paznekas WA, Cunningham ML, Howard TD, Korf BR, Lipson MH, Grix AW, et al. : Genetic heterogeneity of Saethre-Chotzen syndrome, due to TWIST and FGFR mutations. *Am J Hum Genet* 62 : 1370-1380, 1998
20. Purushothaman R, Cox TC, Maga AM, Cunningham ML : Facial suture synostosis of newborn Fgfr1(P250R/+) and Fgfr2(S252W/+) mouse models of Pfeiffer and Apert syndromes. *Birth Defects Res A Clin Mol Teratol* 91 : 603-609, 2011
21. Reardon W, Winter RM : Saethre-Chotzen syndrome. *J Med Genet* 31 : 393-396, 1994
22. Reardon W, Winter RM, Rutland P, Pulleyn LJ, Jones BM, Malcolm S : Mutations in the fibroblast growth factor receptor 2 gene cause Crouzon syndrome. *Nat Genet* 8 : 98-103, 1994
23. Schell U, Hehr A, Feldman GJ, Robin NH, Zackai EH, de Die-Smulders C, et al. : Mutations in FGFR1 and FGFR2 cause familial and sporadic Pfeiffer syndrome. *Hum Mol Genet* 4 : 323-328, 1995
24. Slaney SF, Oldridge M, Hurst JA, Morriss-Kay GM, Hall CM, Poole MD, et al. : Differential effects of FGFR2 mutations on syndactyly and cleft palate in Apert syndrome. *Am J Hum Genet* 58 : 923-932, 1996
25. Twigg SR, Babbs C, van den Elzen ME, Goriely A, Taylor S, McGowan SJ, et al. : Cellular interference in craniofrontonasal syndrome : males mosaic for mutations in the X-linked EFNB1 gene are more severely affected than true hemizygotes. *Hum Mol Genet* 22 : 1654-1662, 2013
26. Vogels A, Fryns JP : Pfeiffer syndrome. *Orphanet J Rare Dis* 1 : 19, 2006
27. Wieacker P, Wieland I : Clinical and genetic aspects of craniofrontonasal syndrome : towards resolving a genetic paradox. *Mol Genet Metab* 86 : 110-116, 2005
28. Wilkie AO, Byren JC, Hurst JA, Jayamohan J, Johnson D, Knight SJ, et al. : Prevalence and complications of single-gene and chromosomal disorders in craniosynostosis. *Pediatrics* 126 : e391-e400, 2010
29. Williamson L, Arlt W, Shackleton C, Kelley RI, Braddock SR : Linking Antley-Bixler syndrome and congenital adrenal hyperplasia : a novel case of P450 oxidoreductase deficiency. *Am J Med Genet A* 140A : 1797-1803, 2006