

Case report

Korean J Pediatr 2016;59(Suppl 1):S152-156

<https://doi.org/10.3345/kjp.2016.59.11.S152>

pISSN 1738-1061 • eISSN 2092-7258



Click for updates



Megalencephaly-capillary malformation-polymicrogyria syndrome: the first case report in Korea

Yeon-Chul Choi, MD, Mi-Sun Yum, MD, Min-Jee Kim, MD, Yun-Jung Lee, MD, Tae-Sung Ko, MD

Department of Pediatrics, Asan Medical Center Children's Hospital, University of Ulsan College of Medicine, Ulsan, Korea

Megalencephaly-capillary malformation-polymicrogyria syndrome (MCAP), previously known as macrocephaly-cutis marmorata telangiectatica congenita and macrocephaly-capillary malformation syndrome, is a rare multiple-malformation syndrome that is characterized by progressive megalencephaly, capillary malformations of the midline face and body, or distal limb anomalies such as syndactyly. Herein, we report a female infant case that satisfies the recently proposed criteria of MCAP and describe the distinctive neuroradiological and morphological features. We have also reviewed recently published reports and the diagnostic criteria proposed by various authors in order to facilitate the clinical diagnosis of these children in pediatric neurology clinics.

Key words: Hypertrophy, Megalencephaly cutis marmorata telangiectatica congenital, Macrocephaly-capillary malformation, Vascular skin disease, Polymicrogyria

Corresponding author: Tae-Sung Ko, MD
Department of Pediatrics, Asan Medical Center Children's Hospital, University of Ulsan College of Medicine, 88 Olympic-ro 43-Gil, Songpa-Gu, Seoul 05505, Korea
Tel: +82-2-3010-3386
Fax: +82-2-473-3725
E-mail: tsko@amc.seoul.kr

Received: 3 September, 2015

Revised: 7 October, 2015

Accepted: 28 October, 2015

Introduction

Megalencephaly-capillary malformation-polymicrogyria syndrome (MCAP) is a rare genetic disorder characterized by macrocephaly, capillary malformation, and developmental delay. In 1997, MCAP was first described as macrocephaly-cutis marmorata telangiectatica congenita (M-CMTC) by Clayton-Smith et al.¹⁾ and Moore et al.²⁾. Then in 2007, Toriello and Mulliken³⁾ and Conway et al.⁴⁾ renamed M-CMTC as macrocephaly-capillary malformation syndrome (MCM).

Many diagnostic criteria have been proposed by several authors^{5,6)}. Recently, Mirzaa et al.⁷⁾ suggested the use of the term MCAP rather than MCM to reflect the large brain size, rather than simply the head circumference and to emphasize the frequency and importance of perisylvian polymicrogyria. Recent diagnostic advances in genetic techniques began to reveal the causative genes associated with the PI3K-AKT pathway in these patients⁸⁻¹⁰⁾. In our study we report the first reported Korean patient who satisfies the new criteria proposed by Mirzaa et al.⁷⁾ We also reviewed the previous clinical criteria and recent genetic advances regarding this syndrome.

Case report

A 1 year and 7-month-old female had been born to a Korean couple at 39 weeks of gestational age via cesarean section and had a birth weight of 3,540 g. Her perinatal course was uneventful. She visited our outpatient clinic due to developmental delay and an

Copyright © 2016 by The Korean Pediatric Society

This is an open-access article distributed under the terms of the Creative Commons Attribution Non-Commercial License (<http://creativecommons.org/licenses/by-nc/4.0/>) which permits unrestricted non-commercial use, distribution, and reproduction in any medium, provided the original work is properly cited.

abnormal gait. There was no family history of neurologic disease or developmental delay, and her older male sibling also showed normal development.

On physical examination, she was found to be macrocephalic with 51.2 cm of head circumference (97th percentile), 12 kg of body weight (80th percentile), and 80.8 cm of height (30th percentile). She had an open anterior fontanelle and right-side dominant facial asymmetry (Fig. 1A) as well as mild truncal asymmetry with right-sided hypertrophy. There was neither syndactyly nor polydactyly. Multiple telangiectasia on the skin were found on her nose and upper extremities and hypopigmented, linear skin lesions were found on all of her extremities (Fig. 1B). However, there were no focal neurologic abnormalities, and her gait was relatively stable. She had hyperextensible joints (hip abduction up to 180 degrees) and showed slightly decreased muscle tone (Fig.

1C).

She showed language developmental delay (language score, developmental quotient [DQ]=57.9) on the Korean Infant and Child Developmental Test. Her ophthalmologic examination was normal. Even though no clinical seizure was reported, electroencephalography indicated frequent, sharp wave discharges from the left or right frontal areas and a few episodes of diffuse spike and slow wave bursts (Fig. 2). Cerebral magnetic resonance imaging showed Chiari malformation with foraminal stenosis and upper cervical cord compression (Fig. 3A), polymicrogyria in the left frontoparietal lobe (Fig. 3B), and developmental venous anomaly with prominent venous structures in both cerebral convexities (Fig. 3C).

Based on the clinical and neuroradiological findings, we diagnosed MCAP (Table 1) and provided rehabilitation therapy for

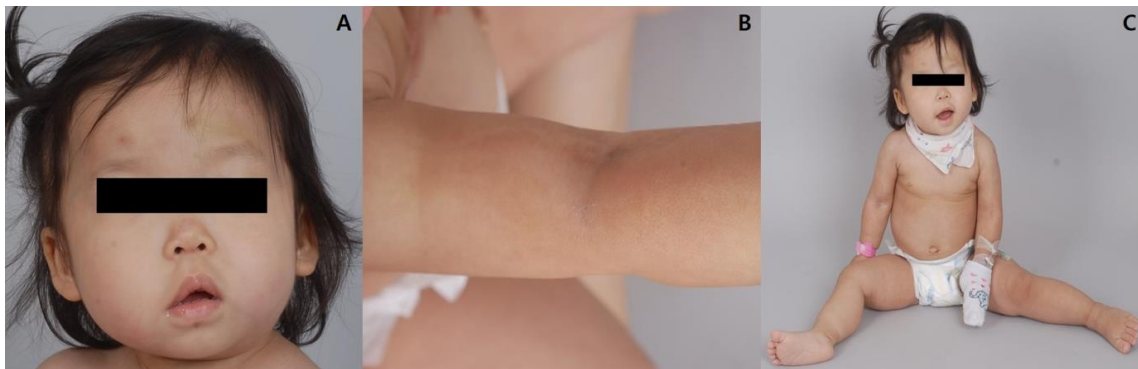

Fig. 1. Physical features of the patient. (A) Right-sided facial hypertrophy with multiple brownish patches on the face. (B) Multiple hypopigmented linear lesions on an upper extremity. (C) Hyperextensible hip joint.

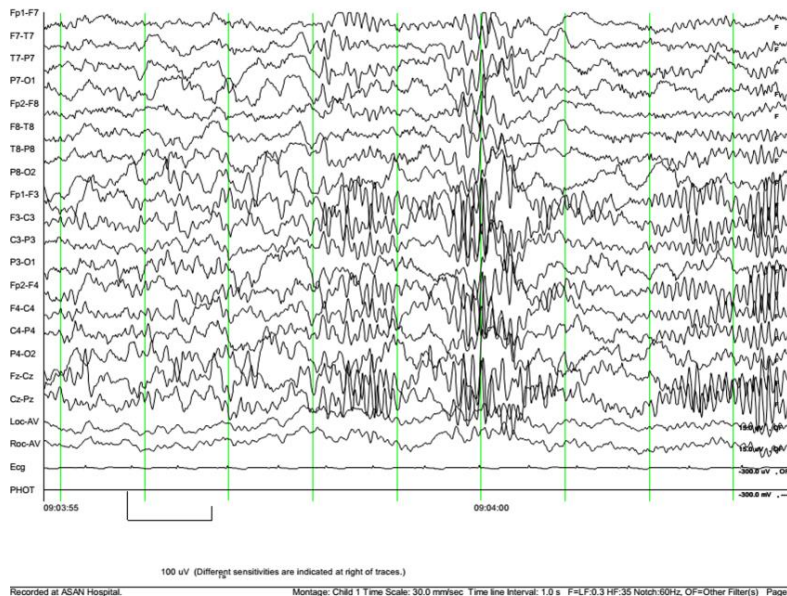

Fig. 2. Electroencephalography showed frequent sharp wave or spike discharges from the left or right frontal areas, sometimes associated with exaggerated sleep spindles.

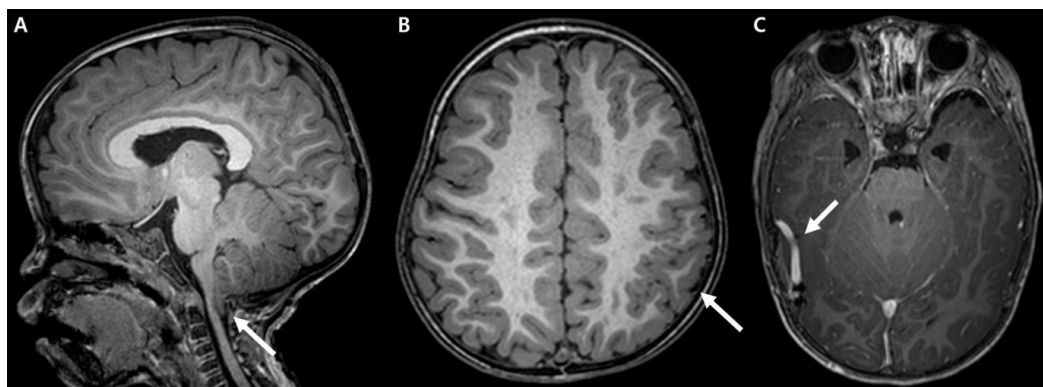

Fig. 3. Cerebral magnetic resonance imaging findings for the patient. (A) Chiari I malformation with upper cervical cord compression (arrow). (B) Polymicrogyria (arrow) in the left frontoparietal lobe. (C) Prominent venous structures (arrow) on both cerebral convexities.

Table 1. Diagnostic criteria for MCM and MCAP

Source	Criteria
Wright et al. ⁶⁾ (2009)	Major criteria (requires two) Macrocephaly* Capillary malformation*
	Minor criteria (requires two) Asymmetry* or overgrowth Developmental delay* Midline facial capillary malformation* Neonatal hypotonia* Syndactyly or polydactyly Frontal bossing* Joint hypermobility, hyperelastic skin* Hydrocephalus
Martinez-Glez et al. ⁵⁾ (2010)	Major criteria (requires three) Macrocephaly* Capillary malformation* Overgrowth/asymmetry* Neuroimaging alteration: ventriculomegaly, cavum septum pellucidum or cavum vergae, cerebellar tonsillar herniation* cerebral and/or cerebellar asymmetry
	Minor criteria (requires two) Developmental delay* Midline facial capillary malformation* Neonatal hypotonia* Syndactyly or polydactyly Frontal bossing* Connective tissue abnormality: hypermobility or hyperelastic skin* Hydrocephalus

Table 1. Diagnostic criteria for MCM and MCAP (continued)

Source	Criteria
Mirzaa et al. ⁷⁾ (2012)	Core features (one plus either two or three) (1) Early overgrowth (brain>somatic tissues) Progressive megalencephaly* (2) Developmental vascular disorders (abnormal vasculogenesis) Capillary malformation (midline face and body) * (3) Distal limb anomalies Syndactyly (2-3, 3-4, 2-3-4; toe or finger) (4) Cortical brain malformations Polymicrogyria* (5) Connective tissue dysplasia Skin hyperelasticity, Joint hypermobility* Thick doughy subcutaneous tissue
	Supportive features Selective brain overgrowth Ventriculomegaly/hydrocephalus Cerebellar tonsillar ectopia* Abnormally thick (mega-) corpus callosum Somatic and cranial growth dysplasia Congenital somatic overgrowth Somatic or cranial asymmetry*

MCM, macrocephaly-capillary malformation syndrome; MCAP, megalencephaly-capillary malformation-polymicrogyria syndrome.

*Features present in our patient.

greater than the 97th percentile. Despite active language and occupational therapy, she showed mild global developmental delay with moderate language developmental delay (language score DQ=53).

her developmental delay. Regarding Chiari malformation, we planned to wait and see regarding consultation with a pediatric neurosurgeon. On recent follow-up at the age of 5 years and 8 months, her head circumference measured 57 cm which is still

Discussion

MCAP is characterized by a spectrum of anomalies including primary megalencephaly, prenatal overgrowth, brain and body asymmetry, cutaneous vascular malformations, digital anomalies, connective tissue dysplasia involving the skin, subcutaneous tissue and joints, and cortical brain malformations such as polymicrogyria⁷. It is a rare genetic disorder and only 130 cases have been reported since it was first introduced as M-CMTC by Clayton-Smith et al.¹ and Moore et al.² in 1997. They proposed that M-CMTC is a distinct disorder exhibiting cutis marmorata, nevus flammeus, cavernous hemangiomas, an asymmetric growth pattern, central nervous system malformations, and neurologic abnormalities.

Since then many cases of M-CMTC have been reported, and the associated anomalies, such as cortical dysplasia, Chiari malformation, and ventriculomegaly were proposed¹¹⁻¹³. A longitudinal analysis performed in 2007 reported that ventriculomegaly, cavum septum pellucidum or cavum vergae, cerebellar tonsillar herniation, cerebral and/or cerebellar asymmetry, thickened corpus callosum, cortical dysplasia, and polymicrogyria are the main neuroimaging findings of M-CMTC⁴. During the same year, M-CMTC was renamed MCM as the skin lesions were neither cutis marmorata nor CMTC, but a type of capillary malformation which never improves or ulcerates and is sometimes associated with hypertrophic changes³.

The diagnostic criteria for this syndrome have been proposed by many clinical groups, and Table 1 shows the commonly used diagnostic criteria⁵⁻⁷. In their proposal of the diagnostic criteria, Mirzaa et al.⁷ suggested renaming MCM as MCAP. This new term reflects the very large brain size, and which replaces the former term that simply indicated a large head size and also highlights the importance of the polymicrogyria frequently found on neuroimaging⁷.

Riviere et al.⁹ recently reported that the *de novo* germline or postzygotic mutations in the *AKT3*, *PIK3R2*, *PIK3CA* genes are related to MCAP, and thus suggesting the critical role of PI3K/AKT signaling in vascular, limb, and brain development. They also reported that the familial cases of MCAP suggest the autosomal recessive inheritance or germline mosaicism in parents⁹. *De novo* *CCND2* (encoding cyclin D2) mutations⁸ and germline activating *AKT3* mutations¹⁰ are also found in patients with MCAP, and which confirms the PI3K-AKT-related mechanisms in the development of megalencephaly syndrome.

PI3Ks and AKT kinases are important signaling molecules within the PI3K-AKT pathway. They regulate cell growth, proliferation, survival, migration, metabolism, angiogenesis, apoptosis, tumorigenesis, and, in particular, has an important role in brain development, synaptic plasticity, and neurodevelopment^{8-10,14}. As AKT kinase which is essential for cell growth, glucose homeo-

stasis, and the number and size of brain cells is associated with MCAP, characteristics of MCAP might not be limited to morphological features, but may also have endocrinological manifestations such as glucose instability, and a previously published report supports this relationship patients with MCAP caused by a germline *AKT3* mutation¹⁰. This new understanding of the signaling pathway in neurodevelopment and overgrowth syndromes will guide the accurate genetic diagnosis and help with the development of ultimately beneficial and successful treatment strategies.

Even though we could not confirm the gene mutation in our patient, we introduced the first case of MCAP in Korea with typical clinical and radiological features and recent diagnostic criteria in other literature studies were also reviewed. Based on the current diagnostic criteria, careful examination and evaluation should be done when encountering patients with suspected MCAP. This careful clinical delineation can then further reveal the heterogenous and common genetic basis of this disease.

Conflict of interest

No potential conflict of interest relevant to this article was reported.

References

1. Clayton-Smith J, Kerr B, Brunner H, Tranebjaerg L, Magee A, Hennekam RC, et al. Macrocephaly with cutis marmorata, haemangioma and syndactyly: a distinctive overgrowth syndrome. *Clin Dysmorphol* 1997;6:291-302.
2. Moore CA, Toriello HV, Abuelo DN, Bull MJ, Curry CJ, Hall BD, et al. Macrocephaly-cutis marmorata telangiectatica congenita: a distinct disorder with developmental delay and connective tissue abnormalities. *Am J Med Genet* 1997;70:67-73.
3. Toriello HV, Mulliken JB. Accurately renaming macrocephaly-cutis marmorata telangiectatica congenita (M-CMTC) as macrocephaly-capillary malformation (M-CM). *Am J Med Genet A* 2007;143A:3009.
4. Conway RL, Pressman BD, Dobyns WB, Danielpour M, Lee J, Sanchez-Lara PA, et al. Neuroimaging findings in macrocephaly-capillary malformation: a longitudinal study of 17 patients. *Am J Med Genet A* 2007;143A:2981-3008.
5. Martinez-Glez V, Romanelli V, Mori MA, Gracia R, Segovia M, Gonzalez-Meneses A, et al. Macrocephaly-capillary malformation: analysis of 13 patients and review of the diagnostic criteria. *Am J Med Genet A* 2010;152A:3101-6.
6. Wright DR, Frieden IJ, Orlow SJ, Shin HT, Chamlin S, Schaffer JV, et al. The misnomer "macrocephaly-cutis marmorata telangiectatica congenita syndrome": report of 12 new cases and support for revising the name to macrocephaly-capillary malformations. *Arch Dermatol* 2009;145:287-93.
7. Mirzaa GM, Conway RL, Gripp KW, Lerman-Sagie T, Siegel DH, deVries LS, et al. Megalencephaly-capillary malformation (MCAP)

- and megalencephaly-polydactyly-polymicrogyria-hydrocephalus (MPPH) syndromes: two closely related disorders of brain overgrowth and abnormal brain and body morphogenesis. *Am J Med Genet A* 2012;158A:269-91.
8. Mirzaa GM, Parry DA, Fry AE, Giamanco KA, Schwartztruber J, Vanstone M, et al. De novo CCND2 mutations leading to stabilization of cyclin D2 cause megalencephaly-polymicrogyria-polydactyly-hydrocephalus syndrome. *Nat Genet* 2014;46:510-5.
 9. Riviere JB, Mirzaa GM, O'Roak BJ, Beddaoui M, Alcantara D, Conway RL, et al. De novo germline and postzygotic mutations in AKT3, PIK3R2 and PIK3CA cause a spectrum of related megalencephaly syndromes. *Nat Genet* 2012;44:934-40.
 10. Nellist M, Schot R, Hoogeveen-Westerveld M, Neuteboom RF, van der Louw EJ, Lequin MH, et al. Germline activating AKT3 mutation associated with megalencephaly, polymicrogyria, epilepsy and hypoglycemia. *Mol Genet Metab* 2015;114:467-73.
 11. Garavelli L, Leask K, Zanacca C, Pedori S, Albertini G, Della Giustina E, et al. MRI and neurological findings in macrocephaly-cutis marmorata telangiectatica congenita syndrome: report of ten cases and review of the literature. *Genet Couns* 2005;16:117-28.
 12. Giuliano F, David A, Edery P, Sigaudy S, Bonneau D, Cormier-Daire V, et al. Macrocephaly-cutis marmorata telangiectatica congenita: seven cases including two with unusual cerebral manifestations. *Am J Med Genet A* 2004;126A:99-103.
 13. Lapunzina P, Gairi A, Delicado A, Mori MA, Torres ML, Goma A, et al. Macrocephaly-cutis marmorata telangiectatica congenita: report of six new patients and a review. *Am J Med Genet A* 2004;130A:45-51.
 14. Mirzaa GM, Riviere JB, Dobyns WB. Megalencephaly syndromes and activating mutations in the PI3K-AKT pathway: MPPH and MCAP. *Am J Med Genet C Semin Med Genet* 2013;163C:122-30.