



Diffuse alveolar hemorrhage and recombinant factor VIIa treatment in pediatric patients

Jeong A Park, MD, PhD

Department of Pediatrics, Inje University Haeundae-Paik Hospital, Inje University College of Medicine, Busan, Korea

Diffuse alveolar hemorrhage (DAH) is a life-threatening pulmonary complication in patients with hematologic malignancies or autoimmune disorders. The current treatment options, which include corticosteroids, transfusions, extracorporeal membrane oxygenation (ECMO), and immunosuppressants, have been limited and largely unsuccessful. Recombinant activated factor VII (rFVIIa) has been successfully administered, either systemically or bronchoscopically, to adults for the treatment of DAH, but there are few data on its use in pediatric patients. The current literature in the PubMed database was reviewed to evaluate the efficacy and risk of rFVIIa treatment for DAH in pediatric patients. This review discusses the diagnosis and treatment of DAH, as well as a new treatment paradigm that includes rFVIIa. Additionally, the risks and benefits of off-label use of rFVIIa in pediatric patients are discussed.

Corresponding author: Jeong A Park, MD, PhD
Department of Pediatrics, Inje University Haeundae-Paik Hospital, Inje University College of Medicine, 875 Haeun-daero, Haeundae-gu, Busan 48108, Korea
Tel: +82-51-797-2000
Fax: +82-51-797-2114
E-mail: jeonga95@paik.ac.kr

Received: 5 May, 2015
Revised: 12 June, 2015
Accepted: 7 July, 2015

Key words: Child, Diffuse alveolar hemorrhage, Recombinant factor VIIa, Vasculitis Thrombosis

Introduction

Diffuse alveolar hemorrhage (DAH) is a clinical syndrome that is characterized by alveolar bleeding, which ranges from mild bleeding that requires chronic transfusions to catastrophic bleeding with hemoptysis, pulmonary infiltrates (typically diffuse and bilateral), and hypoxic respiratory failure^{1,2)}. The etiology of DAH is diverse and includes pulmonary capillaritis, drugs, toxins, allogeneic hematopoietic stem cell transplantation (HCT), coagulopathies, and blast lung injury. It is a life-threatening condition that is associated with a high mortality rate. However, the treatment of DAH is empirical and ranges from supportive treatment to high-dose corticosteroids, immunosuppressants, and plasmapheresis. Furthermore, the overall mortality remains high.

Recombinant factor VIIa (rFVIIa) was developed for the management of bleeding in hemophilic patients with inhibitors or in FVII-deficient patients. Despite the narrow indications, the off-label use of rFVIIa has increased among nonhemophilic patients in order to prevent or treat uncontrolled bleeding in adults, children, and neonates (including preterm neonates)^{3,4)}. Recombinant FVIIa has also been reported to have a significant hemostatic effect in patients with DAH⁵⁻⁸⁾. However, many reports on the use of rFVIIa for DAH were based on adult patients, and few have evaluated rFVIIa use in pediatric patients. This review discusses the diagnosis and etiologies of DAH, the treatment options, and a new treatment paradigm that includes the off-label use of rFVIIa in pediatric patients.

Copyright © 2016 by The Korean Pediatric Society

This is an open-access article distributed under the terms of the Creative Commons Attribution Non-Commercial License (<http://creativecommons.org/licenses/by-nc/4.0/>) which permits unrestricted non-commercial use, distribution, and reproduction in any medium, provided the original work is properly cited.

Diagnosis of DAH

DAHs is characterized by hypoxia, progressive dyspnea, cough, infiltrates on a chest x-ray (CXR), progressively more blood in successive aliquots of bronchoalveolar lavage (BAL) fluid, and the absence of evidence for infectious etiologies in the BAL fluid cultures or other diagnostic studies. Robbins et al.⁹⁾ first described DAH in 1989. The disease is characterized by damage to the alveolar-capillary basement membrane, which allows red blood cells to enter the alveolar spaces. In adults, DAH is typically a syndrome of pulmonary capillaritis, which is observed with autoimmune diseases or after HCT, and pulmonary hemorrhage after HCT has a high mortality rate^{10,11)}. However, DAH may also occur as a consequence of diffuse alveolar damage in patients with acute respiratory distress syndrome/acute lung injury (ARDS/ALI), and can occur in any age group secondary to various underlying diseases and conditions¹²⁻¹⁷⁾. The differential diagnosis is broad, and the etiologies of DAH can be broadly divided according to immune- and non-immune-mediated causes (Table 1)¹⁸⁾. A careful history and physical examination can often help to establish the risk factors and most likely etiology of the alveolar hemorrhage. Flexible bronchoscopy is recommended as soon as possible. The diagnosis is established when sequential BAL fluids are progressively more hemorrhagic. Samples should also be sent for routine bacterial, fungal, viral, and *Pneumocystis jiroveci* studies to rule out infection. The role of open or transbronchial lung biopsies has not been established, but in any child presenting with DAH of unclear cause (particularly after cardiovascular causes have been ruled out), a lung biopsy is strongly recommended to determine the underlying etiology^{12,19,20)}. Imaging studies including CXR and high-resolution chest computed tomography scans can provide additional information to support a diagnosis of DAH. However, radiological findings are frequently nonspecific and subject to change throughout the course of the disease. Typical patterns indicative of DAH include focal or diffuse areas of ground glass opacities or consolidations consequent to alveolar filling (Fig. 1). Laboratory studies usually include a complete blood count with differential; coagulation studies; serum blood urea nitrogen and creatinine analysis; antineutrophil cytoplasmic antibody (ANCA) testing (cytoplasmic [c-ANCA] and perinuclear [p-ANCA]); antigen-specific enzyme-linked immunosorbent assay (proteinase 3 or myeloperoxidase-ANCA); analyses of antiglomerular basement membrane antibodies, antinuclear antibodies, rheumatoid factor, and antiphospholipid antibodies; urinalysis with urine sediment assessment; and a urine drug screen (Table 2)²⁾.

Table 1. The etiologies of diffuse alveolar hemorrhage and the treatment options

Clinical presentation	Treatment
Immune mediated	
ANCA-associated vasculitis	
Granulomatosis with polyangitis	Immunosuppressants
Microscopic polyangitis	Corticosteroids
Eosinophilic granulomatosis with polyangitis	Methotrexate
Systemic lupus erythematosus	Cyclophosphamide
Rheumatoid arthritis	Rituximab
Inflammatory myopathies	Azathioprine
Antiphospholipid antibody syndrome	
Henoch-Schönlein purpura	IgG
IgA nephropathy	
Cryoglobulinemia	Removal of autoantibodies
Behçet disease	Plasmapheresis
Hypocomplementemic urticarial vasculitis (anti-C1q vasculitis)	
Lung transplant rejection	
Drug-induced vasculitis	
Medications: warfarin, aspirin, amiodarone, phenytoin	Withdrawal of offending medications
Anti-GBM antibody syndrome (Goodpasture's syndrome)	
Idiopathic pulmonary capillaritis	
Nonimmune mediated	
Cardiovascular disease	
Mitral stenosis	Procoagulation
Arteriovenous malformation	Fresh frozen plasma
Pulmonary SOS	Tranexamic acid
Pulmonary lymphangiomyomatosis	Platelet transfusion
Pulmonary hypertension	Cryoprecipitates
Pulmonary capillary hemangiomatosis	Vitamin K supplementation
Left ventricular dysfunction	
Noncardiovascular disease	
Infection	
<i>Pseudomonas aeruginosa</i>	Broad-spectrum antibiotics
<i>Aspergillus</i> spp.	Antifungal agents
CMV and herpes pneumonitis	Antiviral therapy
Diffuse alveolar damage	
Radiation	
Cytotoxic drugs	
Acute respiratory distress syndrome	
Hematopoietic stem cell transplantation	
Idiopathic pulmonary hemosiderosis	
Acute idiopathic pulmonary hemorrhage of infancy	
Heiner syndrome (cow's milk hypersensitivity)	
Coagulopathy	

ANCA, antineutrophil cytoplasmic antibodies; C1q, complement 1q; CMV, cytomegalovirus; GBM, glomerular basement membrane.

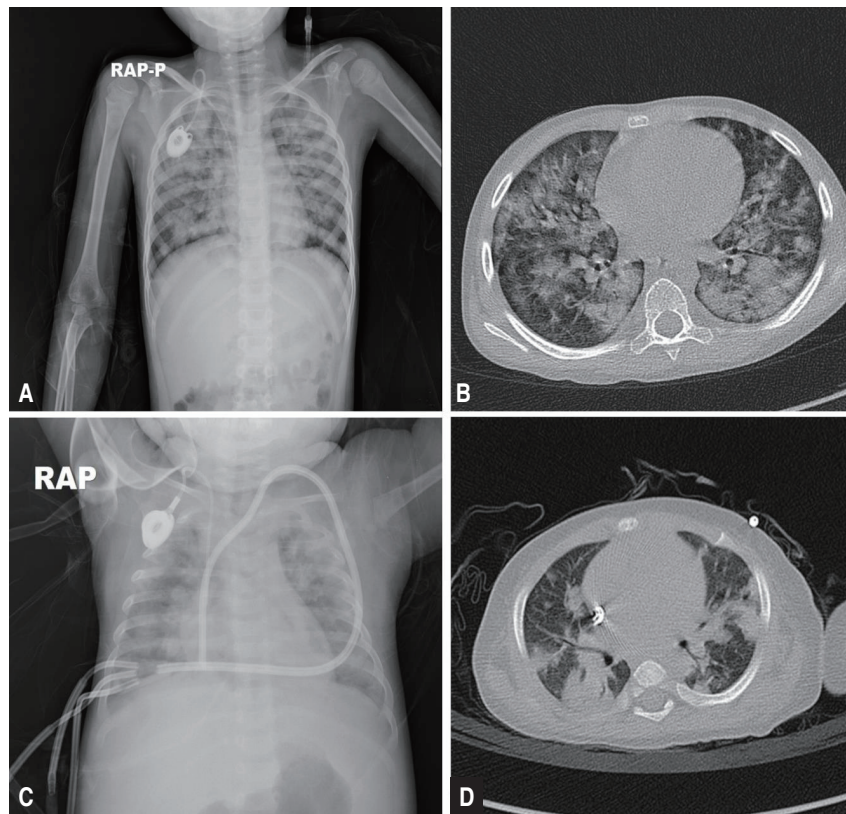

Fig. 1. Chest radiographs (A, C) and high-resolution computed tomography scans (B, D) showing bilateral patch infiltrates and diffuse ground glass opacities in both lung fields.

Treatment of DAH

DAH is a general alveolar response associated with many underlying diseases and conditions. This response can be categorized into 3 subtypes; acute macroscopic bleeding, chronic microscopic alveolar bleeding, and blast lung injury⁸⁾. DAH, particularly acute macroscopic hemorrhage, has a very high mortality rate; therefore, prompt and aggressive acute management of DAH is critical for survival. It is important to treat the alveolar hemorrhage separately from the underlying diseases, which are treated with plasmapheresis, corticosteroids, immunosuppressants, and antivirals or antibiotics for example (Table 1)⁸⁾. Acute management of DAH involves supportive care including ventilator support, which ranges from oxygen supplementation to mechanical ventilation with high positive end-expiratory pressure (PEEP). PEEP during mechanical ventilation may produce a tamponade effect to limit capillary bleeding. The coagulation cascade should be evaluated, and any coagulation abnormalities should be corrected. Commonly accepted targets are platelet counts more than 50,000/ μ L and a prothrombin time-international normalized ratio less than 1.5. Depending on the causes of the coagulation, platelet transfusions, vitamin K supplements, cryoprecipitates, and fresh frozen plasma can be administered for correction.

To control the inflammatory activity, prompt administration of high-dose corticosteroids has been recommended along with treatment for the underlying cause of the hemorrhage. Corticosteroids have been accepted as a mainstay of treatment in most cases, including DAH after HCT, and are aimed at reducing possible acute inflammatory responses to hemorrhage induced by lung alveolar epithelial swelling, thrombotic microangiopathy, and inflammatory cells and cytokines^{12,20,21)}. Treatment with high-dose corticosteroids is typically initiated with intravenous methylprednisolone at a dose of 500 mg to 2 g/day or 30 mg/kg/day for the first 3 to 5 days, followed by gradual tapering^{5,10,20,22)}. However, these treatments are insufficient to stop acute macroscopic pulmonary bleeding and can be fatal if the etiology is infectious or if the patient is in an immunocompromised state. Despite the widespread use of high-dose corticosteroids for DAH, the overall mortality has remained high; thus, additional treatments for hemostasis are urgently needed.

Traditionally, other treatment modalities for hemostasis have included the use of antifibrinolytics, specifically lysine analogues tranexamic acid (TXA) and epsilon aminocaproic acid (EACA). Although the evidence available for the use of these antifibrinolytics in patients with hematological disorders is limited, they have been used to control perioperative bleeding, mainly in

Table 2. Evaluation of diffuse alveolar hemorrhage

Nonspecific findings	Etiologies
Laboratory	
Leukocytosis	Any cause
Thrombocytopenia	Cytotoxic drugs
	Antiphospholipid syndrome
	SLE
Increased ESR	Any cause
Urine RBC casts	Any systemic vasculitis
	SLE, mixed connective tissue disease
	Anti-GBM disease
Prolonged PT/aPTT/PT INR	SLE
	Coagulation disorders, DIC, sepsis
	Drugs
Radiological	
Patch diffuse alveolar infiltrates	Any cause
Air bronchogram	Any cause
PFT	
Obstructive pattern	Acute period
Restrictive pattern	Chronic period
Specific findings	
Laboratory	
ANA	Connective tissue disease
RF	Connective tissue disease
	ANCA-associated granulomatous vasculitis
c-ANCA	Granulomatosis with polyangiitis (Wegener's granulomatosis)
	Microscopic polyangiitis
p-ANCA	Microscopic polyangiitis
Anti-MPO	ANCA-associated granulomatous vasculitis
	Eosinophilic granulomatosis with polyangiitis (Churg-Straus syndrome)
Anti-GBM antibody	Goodpasture syndrome (anti-GBM disease)
Radiological	
Kerley B lines	Pulmonary SOS, MS
Nodules, cavities	Wegener granulomatosis
	Rheumatoid arthritis

SLE, systemic lupus erythematosus; ESR, erythrocyte sedimentation rate; RBC, red blood cell; anti-GBM, anti-glomerular basement membrane; PT, prothrombin time; aPTT, activated partial thromboplastin time; INR, international normalized ratio; DIC, disseminated intravascular coagulation; PFT, pulmonary function test; ANA, anti-nuclear antibody; RF, rheumatoid factor; c-ANCA, cytoplasmic anti-neutrophil cytoplasmic antibodies; p-ANCA, perinuclear anti-neutrophil cytoplasmic antibodies; anti-MPO, anti-myeloperoxidase; SOS, sinusoidal obstruction syndrome; MS, mitral stenosis.

cardiac surgery^{23,24}. In addition to intravenous delivery of TXA, both aerosolized and intrapulmonary administrations have been used to treat DAH and have yielded positive results²⁵. However, a study of TXA in patients with acute promyelocytic leukemia did not reveal any difference in mortality due to bleeding between

the patients who received TXA and those who did not²⁶. In addition, some studies have reported an increased risk of postoperative seizures in patients who received TXA, which has since been withdrawn from the market²⁷. An alternative treatment, EACA, which was used in addition to corticosteroids in patients with posttransplant DAH, was reported to result in a lower 100-day mortality rate than treatment with corticosteroids alone²⁸. However, this drug is not available in Korea, and a recent study that included more patients reported that adjuvant treatment with EACA did not yield a difference in the outcomes of patients with DAH after HCT. The overall mortality on day 100 was still high, at 85%²⁹.

In contrast, rFVIIa has generated significant interest and controversy as a potential 'broad-spectrum hemostatic agent' to enhance hemostasis in patients with life-threatening bleeding. Numerous case reports and clinical studies have reported the effectiveness of rFVIIa in various conditions including thrombocytopenia, functional platelet defects, hemorrhagic complications after HCT (e.g., DAH and hemorrhagic cystitis), gunshot wounds, and coagulopathy of liver failure³⁰⁻³⁷. Whereas there is overwhelming evidence that rFVIIa has hemostatic effects in nonhemophilic patients, information on the efficacy and side effects of rFVIIa in nonhemophilic settings is largely anecdotal. Furthermore, many questions remain regarding the appropriate settings and guidelines for use; risks of thrombotic complications; and appropriate monitoring, dosing, and integration with transfusion therapy. A recent Cochrane review regarding the off-label use of rFVIIa concluded that therapeutic use of rFVIIa did not significantly decrease mortality compared with placebo (odds ratio [OR], 0.91; 95% confidence interval [CI], 0.78–1.06), nor did it significantly increase the incidence of thromboembolic events (OR, 1.18; 95% CI, 0.94–1.48). However, there was a trend towards control of the bleeding, and a lower number of transfusions favoring rFVIIa (OR, 0.95; 95% CI, 0.88–1.03; and OR, 0.94; 95% CI, 0.89–1.00), whereas there was a significant increase in arterial thromboembolic events (OR, 1.45; 95% CI, 1.02–2.05)³⁸. Because this meta-analysis included a wide range of disorders (from HCT to trauma to hemorrhagic stroke), a significant effect on the outcome in one clinical setting might have been diminished by a lack of benefit in another. There are many anecdotal reports on the successful use of rFVIIa in patients with DAH following various diseases and injuries including pneumonia, HCT, metastatic cancer, idiopathic pulmonary hemosiderosis, and immune-associated vasculitis; therefore, the use of rFVIIa for the treatment of DAH deserves consideration.

rFVIIa treatment for DAH

There are an increasing number of studies in the literature

Table 3. Published data on recombinant factor VIIa treatment for diffuse alveolar hemorrhage in children

Publication year	Patients (sex/age)	Primary diagnosis	Previous history before DAH	Route	Total dose of rFVIIa (g/kg)	rFVIIa effect	Complication	Rebleeding	Survival	Reference
2001	F/8 yr	AML	Post-HCT, HC	IV	3,150	PR	No	Yes	No	61
2002	M/preterm	VLBW, RDS, PDA, IVH	PDA ligation	IV	400	CR	No	No	Yes	62
2002	M/preterm	VLBW, RDS, PDA	Sepsis, DIC, PIE	IV	180	CR	No	No	Yes	63
	F/preterm	VLBW, RDS, PDA	Sepsis, DIC	IV	600	CR	No	No	Yes	
2003	F/2 mo	Down syndrome, CHD	Cardiac surgery	IV	400	CR	No	No	Yes	64
2006	M/preterm	LBW, RDS	Sepsis, DIC	IV	540	PR	No	No	Yes	4
2006	F/2 days	MMA	DIC, HD for hyperammonemia	IV	180	CR	No	No	Yes	39
	M/2 days	No	Pseudomonal sepsis	IV	90	CR	No	No	No	
2006	NA/0 day	MAS	Ventilator care	IV	170	CR	No	No	Yes	65
	NA/13 days	HLHS	Postsurgical resuscitation	IV	523	CR	No	No	Yes	
	NA/2 days	HLHS	Postsurgical resuscitation	IV	444	CR	No	No	Yes	
2009	12 Patients	NA	NA	IV	90 (range, 20.3–353)	4 CR, 5 PR, 3 NR	1 LV thrombus	-	NA	57
2011	M/14 yr	DSS	Sepsis	IV	70	CR	No	No	Yes	40
	M/13 yr	AML	TLS, ARF, acute pancreatitis	IV	90	PR	No	-	No	
	F/9 yr	Thalassemia, major	Post-HCT, ARDS	IV	90	CR	No	-	Yes	
	F/13 yr	ALL	Febrile neutropenia, sepsis	IV	70	NR	No	-	No	
	M/10 yr	AML	None	IV	75	NR	No	-	No	
	F/6 yr	IPH	Pneumothorax and septic shock	IV	60	PR	No	-	No	
2010	M/17 yr	AML	Pancytopenia, sepsis	IP	50	CR	No	No	Yes	60
2014	M/2 yr	AML	Post-HCT, hepatic SOS, GVHD	IP	50	CR	ETT thrombus	Yes	No	59
2015	F/11 yr	MDS	Post-HCT, HC, TMA	IP	60	CR	No	No	No	13
	M/15 yr	AML	DIC, cytarabine syndrome	IP	45	CR	No	No	Yes	
	M/6 yr	T-LL	Chickenpox infection, hepatic SOS	IP	43	CR	No	No	Yes	
	M/14 yr	AML	DIC	IP	52	CR	No	No	Yes	
	F/11 yr	IPH	None	IP	57	CR	No	No	Yes	
	F/10 mo	HLH	Post-HCT, CMV infection, hepatic SOS	IP	63	CR	No	No	No	

rFVIIa, recombinant factor VIIa; DAH, diffuse alveolar hemorrhage; AML, acute myeloid leukemia; HCT, hematopoietic stem cell transplantation; HC, hemorrhagic cystitis; IV, intravenously; PR, partial response; VLBW, very low birth weight; RDS, respiratory distress syndrome; PDA, patent ductus arteriosus; IVH, intraventricular hemorrhage; CR, complete response; DIC, disseminated intravascular coagulation; PIE, pulmonary interstitial emphysema; CHD, complex heart disease; LBW, low birth weight; MMA, methylmalonic aciduria; HD, hemodialysis; MAS, meconium aspiration syndrome; HLHS, hypoplastic left heart syndrome; NA, not available; NR, no response; LV, left ventricle; DSS, dengue shock syndrome; TLS, tumor lysis syndrome; ARF, acute renal failure; ARDS, acute respiratory distress syndrome; ALL, acute lymphoblastic leukemia; IPH, idiopathic pulmonary hemosiderosis; IP, intrapulmonary; SOS, sinusoidal obstruction syndrome; GVHD, graft-versus-host disease; ETT, endotracheal tube; MDS, myelodysplastic syndrome; TMA, thrombotic microangiopathy; T-LL, T-cell lymphoblastic lymphoma; HLH, hemophagocytic lymphohistiocytosis; CMV, cytomegalovirus; No, no underlying disease.

supporting the use of rFVIIa to stop acute pulmonary hemorrhage. Due to the lack of a randomized controlled study, rFVIIa has been used in patients with severe pulmonary hemorrhage as a final effort to stop the bleeding. Recently, several studies have reported the successful use of rFVIIa for life-threatening DAH in adults, as well as in children and infants^{6,13,39–42}. In refractory cases of immune- and non-immune-mediated DAH, including cases due to pulmonary vasculitis, connective tissue diseases, post-HCT, or infections, rFVIIa has been successfully administered both systemically (intravenously) and bronchoscopically. Al-

though the optimal dose and dosing intervals remain to be determined, systemic administration usually involves the intravenous administration of 35–200 µg/kg as either a single dose or repeated doses every 2–4 hours^{5,7,40,43}. Intrapulmonary therapy typically involves bronchoscopy, with a total dose of 50–90 µg/kg of rFVIIa diluted in normal saline and administered as either a single dose or, if bleeding continues, as repeated doses over 24 hours^{8,13,44,45}.

Recombinant FVIIa promotes hemostasis via both a tissue factor (TF)-dependent pathway at the sites of endothelial injury

and a TF-independent pathway, directly activating factors IX and X on the surface of activated platelets in the absence of TF and at higher doses. Factor X subsequently converts prothrombin to thrombin, which in turn converts fibrinogen to fibrin. The alveolar TF concentration remains high in inflammatory pulmonary conditions including DAH, ARDS, and pneumonia, as well as after local lipopolysaccharide challenge in the alveoli^{6,46-48}. The alveolar TF-rFVIIa complex activates coagulation factors IX and X, which in turn initiate a cascade of reactions, leading to thrombin burst and fibrin formation at the site of injury⁶. Given the separation between the alveolar and systemic compartments of the lung, rFVIIa requires a high systemic concentration to affect specific receptors in the alveolar compartment, similar to most biologics. This effect necessitates higher and repeated doses of rFVIIa, which may be associated with a higher risk of thromboembolic complications^{8,49,50}. Recently, Pathak et al.⁴² reported that bleeding resolved in 22 of 23 DAH patients after systemically administered rFVIIa treatment, without adverse thrombotic events. However, the mean dose of rFVIIa required to control the bleeding was 5±3 mg, and the authors emphasized that an adequate antithrombin III level should be maintained during rFVIIa treatment to avoid the generation of thrombosis, an adverse effect⁷.

Meanwhile, successful outcomes have been reported for patients with DAH after treatment with intrapulmonary rFVIIa at a relatively low dose (50 µg/kg)^{6,13,41}. Local administration of rFVIIa into the airways can ensure that it reaches the alveolar receptor (TF), and it may not have systemic adverse effects because the alveolocapillary membrane does not allow the transmembranous passage of rFVIIa. Pulmonary-administered rFVIIa combines with TF and can lead to balanced hemostasis, with a small dose of rFVIIa resulting in both durable hemostasis and a significant improvement in oxygen transport capacity. Moreover, the TF pathway inhibitor, an inhibitor of the local activation of factor X that is produced by alveolar macrophages, is highly expressed in the airspace in inflammatory conditions secondary to ALL. This characteristic may contribute to balanced hemostasis without the theoretical risk of intra-alveolar thrombotic complications when treating DAH with intrapulmonary rFVIIa^{8,51,52}. Accordingly, the treatment with rFVIIa has a potentially high benefit-to-risk ratio in DAH when administered via the local intrapulmonary route.

rFVIIa treatment in pediatric patients

The off-label use of rFVIIa in pediatric patients has also increased despite the absence of adequate studies addressing safety and efficacy. According to a multicenter cohort study by Witmer et al.⁵³, 83% of rFVIIa use was off-label, and the off-label use of rFVIIa increased 10 folds between 2000 and 2007. The Haemo-

stasis Registry reported the results of off-label use of rFVIIa in 388 pediatric patients⁵⁴. The median age was 12 months, and the median dosages (single and total doses) were 114 µg/kg and 1.2 mg, respectively. A reduction in the number of transfusions after the use of rFVIIa ($P<0.01$) was observed, and the subjective response rate was 82%. In both studies, thromboembolic complications were reported in 5.4% to 10.9% of patients, which were similar to the published rates for adults^{49,55,56}. The results demonstrated that rFVIIa was an effective and safe hemostatic agent in severely ill children experiencing life-threatening hemorrhages and that rFVIIa, when administered along with standard treatment modalities, reduced blood product requirements in children^{3,53,54,57}. However, the benefits of rFVIIa therapy in neonates and infants less than one year of age remain unclear. Young et al.⁵⁷ reported that neonates had a lower response rate (47%) and a higher rate of thrombosis (17.6%) than older age groups (greater than one month of age). The SevenBleed registry (a Web-based registry of rFVIIa use in nonhemophilic children) of 42 infants less than 1 year of age also revealed no significant reduction in the requirements for blood products after rFVIIa treatment and indicated that there was no significant increase in thromboembolism (2.4%)³. There is evidence that rFVIIa has a shorter half-life and more rapid clearance in children compared to adults; therefore, higher and more frequent doses of rFVIIa are often required to control significant bleeding in children, especially in neonates and infants less than 1 year of age^{3,54,57}. Considering the relatively poor response to rFVIIa and that the levels of natural inhibitors of coagulation (proteins C and S and antithrombin-III) are reduced, the risk of thromboembolism can increase in neonates and infants, and the risk-to-benefit ratio can be higher. Thus, caution has been recommended when considering treatment of patients in this age group with rFVIIa.

Perinatal asphyxia, very low birth weight, mechanical ventilation, respiratory distress syndrome, exogenous surfactant therapy, sepsis, hypothermia, patent ductus arteriosus, and coagulopathies can also be causes of pulmonary hemorrhage in children including neonates^{4,58}. There are few reports regarding the treatment of pediatric patients with rFVIIa for pulmonary hemorrhage (Table 3). The data for 37 patients have been published, and the outcome demonstrated a complete response (bleeding completely ceased) in 62% and a partial response (bleeding improved but did not cease) in 24% of the patients. No response to rFVIIa treatment was observed for 13.5% of the patients. Two thromboembolic complications were reported (5.4%)^{57,59}. Twenty-nine patients received intravenous rFVIIa, with a median total dose of 175 µg/kg (range, 60–3,150 µg/kg), and satisfactory hemostasis was achieved through multiple doses of rFVIIa in most cases. Complete hemostasis was reported in 14 cases (48%), a partial response in 10 cases (35%), and no response in 5 cases (17%). Although these data were not the representative of the effect of

rFVIIa for DAH in pediatric patients, intravenous rFVIIa appeared to be less effective for the treatment of pulmonary hemorrhage compared to other life-threatening hemorrhages in children, and this finding was consistent with those of previous studies^{40,57}. It is possible that because of pharmacokinetic characteristics, higher and multiple doses of rFVIIa may be necessary to reach an adequate systemic concentration to affect TFs in the alveolar compartment of the lung and to achieve stable hemostasis in children; however, the potential risk for thromboembolic complications also increases concomitantly.

Following the report of Heslet et al.⁶, several case series have been reported the use of intrapulmonary rFVIIa for the treatment of DAH in pediatric patients. Eight patients were treated with intrapulmonary rFVIIa, and complete hemostasis was observed in all cases with a median dose of 50 µg/kg. Most patients showed a significant improvement in oxygenation capacity (PaO₂/FiO₂ ratio) on the days following rFVIIa treatment^{13,60}, although one child experienced a thrombotic obstruction in the endotracheal tube (ETT)⁵⁹. There was no evidence of intra-alveolar thrombotic deposition (hyaline membrane formation) after rFVIIa administration among the eight pediatric patients. The data also suggested that pulmonary hemostasis could be more easily induced from the alveolar side than from the endothelial side, and that the intrapulmonary administration of rFVIIa could be more effective for the treatment of DAH in both children and adults.

Collectively, the data have suggested that intrapulmonary administration of rFVIIa was effective in controlling DAH in pediatric patients who have a lower systemic risk of complications; however, the risk of critical airway or ETT obstruction in young patients should be carefully considered.

Conclusions

DAH should be suspected in any patient who presents with alveolar infiltrates on CXR, hypoxemia, anemia, and hemoptysis. It is a clinical syndrome that can be a manifestation of multiple different etiologies, and identification of the underlying etiology is important for determining the treatment options. In cases of life-threatening DAH, rFVIIa therapy along with the appropriate treatment for the underlying disease may contribute to patient survival. Although most of existing data are based on case series and reports; thus, the results could have been affected by selection bias, the available data have demonstrated the safety and efficacy of rFVIIa therapy in uncontrolled nonhemophilic bleedings in pediatric patients. The limiting factors in its use include the high cost (\$1,000 per gram) and the substantial risk for thromboembolic complications. In this regard, the intrapulmonary administration of a low dose of rFVIIa may be an effective and reasonable treatment option for DAH in children as well

as in adults. However, without the appropriate treatment of the primary causes of DAH, rFVIIa therapy would only function as a temporary solution. Additional data from prospective registries or randomized trials when feasible are necessary to further our knowledge regarding the use of rFVIIa in pediatric patients with DAH.

Conflict of interest

No potential conflict of interest relevant to this article was reported.

References

1. Collard HR, Schwarz MI. Diffuse alveolar hemorrhage. *Clin Chest Med* 2004;25:583-92.
2. Lara AR, Schwarz MI. Diffuse alveolar hemorrhage. *Chest* 2010; 137:1164-71.
3. Blatny J, Mathew P, Monagle P, Ovesna P, Fiamoli V. Safety and efficacy of recombinant activated factor VII in nonhemophilia children with severe or life-threatening bleeding: a report from the SevenBleed registry. *Blood Coagul Fibrinolysis* 2014;25:326-32.
4. Cetin H, Yalaz M, Akisu M, Karapinar DY, Kavakli K, Kultursay N. The use of recombinant activated factor VII in the treatment of massive pulmonary hemorrhage in a preterm infant. *Blood Coagul Fibrinolysis* 2006;17:213-6.
5. Pastores SM, Papadopoulos E, Voigt L, Halpern NA. Diffuse alveolar hemorrhage after allogeneic hematopoietic stem-cell transplantation: treatment with recombinant factor VIIa. *Chest* 2003; 124:2400-3.
6. Heslet L, Nielsen JD, Levi M, Sengelov H, Johansson PI. Successful pulmonary administration of activated recombinant factor VII in diffuse alveolar hemorrhage. *Crit Care* 2006;10:R177.
7. Henke D, Falk RJ, Gabriel DA. Successful treatment of diffuse alveolar hemorrhage with activated factor VII. *Ann Intern Med* 2004;140:493-4.
8. Heslet L, Nielsen JD, Nepper-Christensen S. Local pulmonary administration of factor VIIa (rFVIIa) in diffuse alveolar hemorrhage (DAH) - a review of a new treatment paradigm. *Biologics* 2012;6: 37-46.
9. Robbins RA, Linder J, Stahl MG, Thompson AB 3rd, Haire W, Kessinger A, et al. Diffuse alveolar hemorrhage in autologous bone marrow transplant recipients. *Am J Med* 1989;87:511-8.
10. Majhail NS, Parks K, Defor TE, Weisdorf DJ. Diffuse alveolar hemorrhage and infection-associated alveolar hemorrhage following hematopoietic stem cell transplantation: related and high-risk clinical syndromes. *Biol Blood Marrow Transplant* 2006;12:1038-46.
11. Afessa B, Tefferi A, Litzow MR, Krowka MJ, Wylam ME, Peters SG. Diffuse alveolar hemorrhage in hematopoietic stem cell transplant recipients. *Am J Respir Crit Care Med* 2002;166:641-5.
12. Newsome BR, Morales JE. Diffuse alveolar hemorrhage. *South Med J* 2011;104:269-74.
13. Park JA, Kim BJ. Intrapulmonary recombinant factor VIIa for diffuse alveolar hemorrhage in children. *Pediatrics* 2015;135:e216-20.

14. Lee DS, Lee YI, Ahn JB, Kim MJ, Kim JH, Kim NH, et al. Massive pulmonary hemorrhage in enterovirus 71-infected hand, foot, and mouth disease. *Korean J Pediatr* 2015;58:112-5.
15. Lee JY, Chon GR, Park JH, Kang BJ, Shim TS, Jo KW. Massive hemoptysis due to pulmonary vein stenosis following catheter ablation for atrial fibrillation. *Respir Care* 2015;60:e52-5.
16. Fouret PJ, Touboul JL, Mayaud CM, Akoun GM, Roland J. Pulmonary Kaposi's sarcoma in patients with acquired immune deficiency syndrome: a clinicopathological study. *Thorax* 1987;42:262-8.
17. Kim JS, Kim MJ, Bae EY, Jeong DC. Pulmonary hemorrhage in pediatric lupus anticoagulant hypoprothrombinemia syndrome. *Korean J Pediatr* 2014;57:202-5.
18. Krause ML, Cartin-Ceba R, Specks U, Peikert T. Update on diffuse alveolar hemorrhage and pulmonary vasculitis. *Immunol Allergy Clin North Am* 2012;32:587-600.
19. Travis WD, Colby TV, Lombard C, Carpenter HA. A clinicopathologic study of 34 cases of diffuse pulmonary hemorrhage with lung biopsy confirmation. *Am J Surg Pathol* 1990;14:1112-25.
20. Susarla SC, Fan LL. Diffuse alveolar hemorrhage syndromes in children. *Curr Opin Pediatr* 2007;19:314-20.
21. Heggen J, West C, Olson E, Olson T, Teague G, Fortenberry J, et al. Diffuse alveolar hemorrhage in pediatric hematopoietic cell transplant patients. *Pediatrics* 2002;109:965-71.
22. Raptis A, Mavroudis D, Suffredini A, Molldrem J, Rhee FV, Childs R, et al. High-dose corticosteroid therapy for diffuse alveolar hemorrhage in allogeneic bone marrow stem cell transplant recipients. *Bone Marrow Transplant* 1999;24:879-83.
23. Sindet-Pedersen S, Ramström G, Bernvil S, Blombäck M. Hemostatic effect of tranexamic acid mouthwash in anticoagulant-treated patients undergoing oral surgery. *N Engl J Med* 1989;320:840-3.
24. Taghaddomi RJ, Mirzaee A, Attar AS, Shirdel A. Tranexamic acid reduces blood loss in off-pump coronary artery bypass surgery. *J Cardiothorac Vasc Anesth* 2009;23:312-5.
25. Solomonov A, Fruchter O, Zuckerman T, Brenner B, Yigla M. Pulmonary hemorrhage: a novel mode of therapy. *Respir Med* 2009;103:1196-200.
26. Sanz MA, Montesinos P. Open issues on bleeding and thrombosis in acute promyelocytic leukemia. *Thromb Res* 2010;125 Suppl 2: S51-4.
27. Sander M, Spies CD, Martiny V, Rosenthal C, Wernecke KD, von Heymann C. Mortality associated with administration of high-dose tranexamic acid and aprotinin in primary open-heart procedures: a retrospective analysis. *Crit Care* 2010;14:R148.
28. Wanko SO, Broadwater G, Folz RJ, Chao NJ. Diffuse alveolar hemorrhage: retrospective review of clinical outcome in allogeneic transplant recipients treated with aminocaproic acid. *Biol Blood Marrow Transplant* 2006;12:949-53.
29. Rathi NK, Tanner AR, Dinh A, Dong W, Feng L, Ensor J, et al. Low-, medium- and high-dose steroids with or without aminocaproic acid in adult hematopoietic SCT patients with diffuse alveolar hemorrhage. *Bone Marrow Transplant* 2015;50:420-6.
30. Kristensen J, Killander A, Hippe E, Helleberg C, Ellegard J, Holm M, et al. Clinical experience with recombinant factor VIIa in patients with thrombocytopenia. *Haemostasis* 1996;26 Suppl 1:159-64.
31. Al Hammadi AM, Sallah S. Efficacy and safety of recombinant factor VIIa in the treatment of bleeding episodes in patients with aplastic anemia. *J Thromb Haemost* 2007;5:435-6.
32. Farah RA, Hamod D, Melick N, Giansily-Blaizot M, Sallah S. Successful prophylaxis against intracranial hemorrhage using weekly administration of activated recombinant factor VII in a newborn with severe factor VII deficiency. *J Thromb Haemost* 2007;5:433-4.
33. Tengborn L, Petruson B. A patient with Glanzmann thrombasthenia and epistaxis successfully treated with recombinant factor VIIa. *Thromb Haemost* 1996;75:981-2.
34. Kenet G, Walden R, Eldad A, Martinowitz U. Treatment of traumatic bleeding with recombinant factor VIIa. *Lancet* 1999;354:1879.
35. Pihusch M, Bacigalupo A, Szer J, von Depka Prondzinski M, Gaspar-Blaudschun B, Hyvedel L, et al. Recombinant activated factor VII in treatment of bleeding complications following hematopoietic stem cell transplantation. *J Thromb Haemost* 2005;3:1935-44.
36. Yadav SP, Sachdeva A, Bhat S, Katewa S. Successful control of massive gastrointestinal bleeding following umbilical cord blood transplantation (UCBT) by use of recombinant activated factor VII (rFVIIa) and octreotide infusion. *Pediatr Hematol Oncol* 2010;27:24-30.
37. Harkensee C, Vasdev N, Gennery AR, Willetts IE, Taylor C. Prevention and management of BK-virus associated haemorrhagic cystitis in children following haematopoietic stem cell transplantation: a systematic review and evidence-based guidance for clinical management. *Br J Haematol* 2008;142:717-31.
38. Simpson E, Lin Y, Stanworth S, Birchall J, Doree C, Hyde C. Recombinant factor VIIa for the prevention and treatment of bleeding in patients without haemophilia. *Cochrane Database Syst Rev* 2012;3:CD005011.
39. Brady KM, Easley RB, Tobias JD. Recombinant activated factor VII (rFVIIa) treatment in infants with hemorrhage. *Paediatr Anaesth* 2006;16:1042-6.
40. Bhat S, Yadav SP, Anjan M, Dinand V, Sachdeva A. Recombinant activated factor VII usage in life threatening hemorrhage: a pediatric experience. *Indian J Pediatr* 2011;78:961-8.
41. Esper RC, Estrada IE, de la Torre Leon T, Gutiérrez AO, Lopez JA. Treatment of diffuse alveolar hemorrhage secondary to lupus erythematosus with recombinant activated factor VII administered with a jet nebulizer. *J Intensive Care* 2014;2:47.
42. Pathak V, Kuhn J, Gabriel D, Barrow J, Jennette JC, Henke DC. Use of activated factor VII in patients with diffuse alveolar hemorrhage: a 10 years institutional experience. *Lung* 2015;193: 375-9.
43. Elinoff JM, Bagci U, Moriyama B, Dreiling JL, Foster B, Gormley NJ, et al. Recombinant human factor VIIa for alveolar hemorrhage following allogeneic stem cell transplantation. *Biol Blood Marrow Transplant* 2014;20:969-78.
44. Dabar G, Harmouche C, Jammal M. Efficacy of recombinant activated factor VII in diffuse alveolar haemorrhage. *Rev Mal Respir* 2011;28:106-11.
45. Estella A, Jareno A, Perez-Bello Fontaina L. Intrapulmonary administration of recombinant activated factor VII in diffuse alveolar haemorrhage: a report of two case stories. *Cases J* 2008;1:150.
46. Schultz MJ, Haitsma JJ, Zhang H, Slutsky AS. Pulmonary coagulopathy as a new target in therapeutic studies of acute lung injury or pneumonia: a review. *Crit Care Med* 2006;34:871-7.
47. Schultz MJ, Millo J, Levi M, Hack CE, Weverling GJ, Garrard CS, et al. Local activation of coagulation and inhibition of fibrinolysis in the lung during ventilator associated pneumonia. *Thorax* 2004;59:130-5.
48. Levi M, Schultz MJ, Rijneveld AW, van der Poll T. Bronchoalveolar coagulation and fibrinolysis in endotoxemia and pneumonia. *Crit Care Med* 2003;31(4 Suppl):S238-42.
49. Levi M, Levy JH, Andersen HF, Truloff D. Safety of recombinant activated factor VII in randomized clinical trials. *N Engl J Med*

- 2010;363:1791-800.
50. Stanworth SJ, Birchall J, Doree CJ, Hyde C. Recombinant factor VIIa for the prevention and treatment of bleeding in patients without haemophilia. *Cochrane Database Syst Rev* 2007;(2): CD005011.
 51. Ellery PE, Adams MJ. Tissue factor pathway inhibitor: then and now. *Semin Thromb Hemost* 2014;40:881-6.
 52. Wood JP, Ellery PE, Maroney SA, Mast AE. Biology of tissue factor pathway inhibitor. *Blood* 2014;123:2934-43.
 53. Witmer CM, Huang YS, Lynch K, Raffini LJ, Shah SS. Off-label recombinant factor VIIa use and thrombosis in children: a multi-center cohort study. *J Pediatr* 2011;158:820-5.e1.
 54. McQuilten ZK, Barnes C, Zatta A, Phillips LE; Haemostasis Registry Steering Committee. Off-label use of recombinant factor VIIa in pediatric patients. *Pediatrics* 2012;129:e1533-40.
 55. MacLaren R, Weber LA, Brake H, Gardner MA, Tanzi M. A multi-center assessment of recombinant factor VIIa off-label usage: clinical experiences and associated outcomes. *Transfusion* 2005;45:1434-42.
 56. O'Connell KA, Wood JJ, Wise RP, Lozier JN, Braun MM. Thromboembolic adverse events after use of recombinant human coagulation factor VIIa. *JAMA* 2006;295:293-8.
 57. Young G, Wicklund B, Neff P, Johnson C, Nugent DJ. Off-label use of rFVIIa in children with excessive bleeding: a consecutive study of 153 off-label uses in 139 children. *Pediatr Blood Cancer* 2009;53:179-83.
 58. Fekete M, Nemeth A. Neonatal pulmonary haemorrhage, birth-weight, gestational age and intrauterine growth. *Acta Paediatr Hung* 1985;26:65-73.
 59. Larcombe PJ, Kapur N, Fraser CJ, Coulthard MG, Schlapbach LJ. Intrabronchial administration of activated recombinant factor VII in a young child with diffuse alveolar hemorrhage. *Pediatr Blood Cancer* 2014;61:570-1.
 60. Colin AA, Shafieian M, Andreansky M. Bronchoscopic instillation of activated recombinant factor VII to treat diffuse alveolar hemorrhage in a child. *Pediatr Pulmonol* 2010;45:411.
 61. Blatt J, Gold SH, Wiley JM, Monahan PE, Cooper HC, Harvey D. Off-label use of recombinant factor VIIa in patients following bone marrow transplantation. *Bone Marrow Transplant* 2001;28:405-7.
 62. Veldman A, Fischer D, Voigt B, Beyer PA, Schlosser R, Allendorf A, et al. Life-threatening hemorrhage in neonates: management with recombinant activated factor VII. *Intensive Care Med* 2002;28:1635-7.
 63. Olomu N, Kulkarni R, Manco-Johnson M. Treatment of severe pulmonary hemorrhage with activated recombinant factor VII (rFVIIa) in very low birth weight infants. *J Perinatol* 2002;22:672-4.
 64. Leibovitch L, Kenet G, Mazor K, Matok I, Vardi A, Barzilay Z, et al. Recombinant activated factor VII for life-threatening pulmonary hemorrhage after pediatric cardiac surgery. *Pediatr Crit Care Med* 2003;4:444-6.
 65. Grizelj R, Vukovic J, Filipovic-Grcic B, Saric D, Luetic T. Successful use of recombinant activated FVII and aminocaproic acid in four neonates with life-threatening hemorrhage. *Blood Coagul Fibrinolysis* 2006;17:413-5.