

Case Report

Subarachnoid Hemorrhage Presenting with Seizure due to Cerebrospinal Fluid Leakage after Spinal Surgery

Gokhan Bozkurt, M.D., Ph.D., Mesut Emre Yaman, M.D.

Institute of Neurological Sciences and Psychiatry, Department of Neurosurgery, Hacettepe University School of Medicine, Ankara, Turkey

Cerebrospinal fluid leakage may commonly occur during spinal surgeries and it may cause dural tears. These tears may result in hemorrhage in the entire compartments of the brain. Most common site of such hemorrhages are the veins in the cerebellar region. We report a case of hemorrhage, mimicking aneurysmal subarachnoid hemorrhage due to a cerebrospinal fluid leakage following lumbar spinal surgery and discuss the possible mechanisms of action.

Key Words : Cerebrospinal fluid leakage · Intracranial hemorrhage · Spinal surgery · Subarachnoid hemorrhage.

INTRODUCTION

Cerebrospinal fluid (CSF) leakage may commonly occur during spinal surgeries and it may cause dural tears^{12,15,16,19}. These tears may result in hemorrhage in the entire compartments of the brain.

There are many risks related to this complication. One of the most gruelling complication is remote hemorrhages which can develop in any compartments of the brain^{4,9,10,19,20}. Most of the reported hemorrhages are from the veins located in the cerebellar region^{1-6,8-10,12,14}. Moreover, pneumocephalus and/or pneumorrhachis in the upper segments of the spine can rarely occur after CSF leakage.

We report a case of hemorrhage mimicking aneurysmal subarachnoid hemorrhage and concurrent pneumocephalus due to CSF leakage following lumbar spinal surgery. The possible mechanisms of action for this unusual complication is also discussed.

CASE REPORT

A 70 year-old woman with the history of controlled hypertension was admitted with the complaints of neurologic claudication and low back pain. Neurological examination was uneventful. Imaging studies revealed degenerative spondylolisthesis

and spinal stenosis at L3-4 (Fig. 1A). The patients underwent decompressive laminectomy and an excessive CSF leakage was occurred after an accidental dural tear during posterior instrumentation (Fig. 1B, C). The tear was sutured primarily and a suction drain was inserted prior to the closure of the skin. The patient awoke in good neurological status however approximately 100 cc of hemorrhagic fluid was drained in the first 12 postoperative hours. Consecutively, the patient deteriorated and had focal seizures. Computed tomography of the brain showed sylvian-periinsular subarachnoid hemorrhage and pneumocephalus in the right cerebral hemisphere (Fig. 2A, B). Cerebral angiography was performed in order to exclude an underlying aneurysmal pathology, which did not reveal any vascular abnormality (Fig. 2C).

The patient was treated conservatively. Computed tomography angiography was repeated 4 weeks after the operation which demonstrated normal vascular findings. The patient was discharged in a good condition with full mobility and no neurologic deficit has been detected through the 4 year follow-up.

DISCUSSION

Cerebellum is the most commonly site of remote hemorrhage during supratentorial, infratentorial and spinal surgery^{4,9,10,12,15,19,20}. Although the exact pathophysiology of these hemorrhages is

• Received : January 27, 2014 • Revised : October 1, 2014 • Accepted : October 15, 2014

• Address for reprints : Gokhan Bozkurt, M.D., Ph.D.

Institute of Neurological Sciences and Psychiatry, Department of Neurosurgery, Hacettepe University School of Medicine, 1235. cadde, 1282. sokak, 11/29 Ovecler, Ankara 06460, Turkey

Tel : +90-5303174478, Fax : +90-3122536622, E-mail : gbozkurtmd@yahoo.com

• This is an Open Access article distributed under the terms of the Creative Commons Attribution Non-Commercial License (<http://creativecommons.org/licenses/by-nc/3.0>) which permits unrestricted non-commercial use, distribution, and reproduction in any medium, provided the original work is properly cited.

Fig. 1. A : Preoperative T2-weighted magnetic resonance imaging revealed Wiltze type 3 spondylolisthesis and spinal stenosis at L3–4. B and C : Lomber CT after surgery shows posterior en-strumentation at L3–4 with pedicle screws (B) and pneumorrhachis due to dural tear (C).

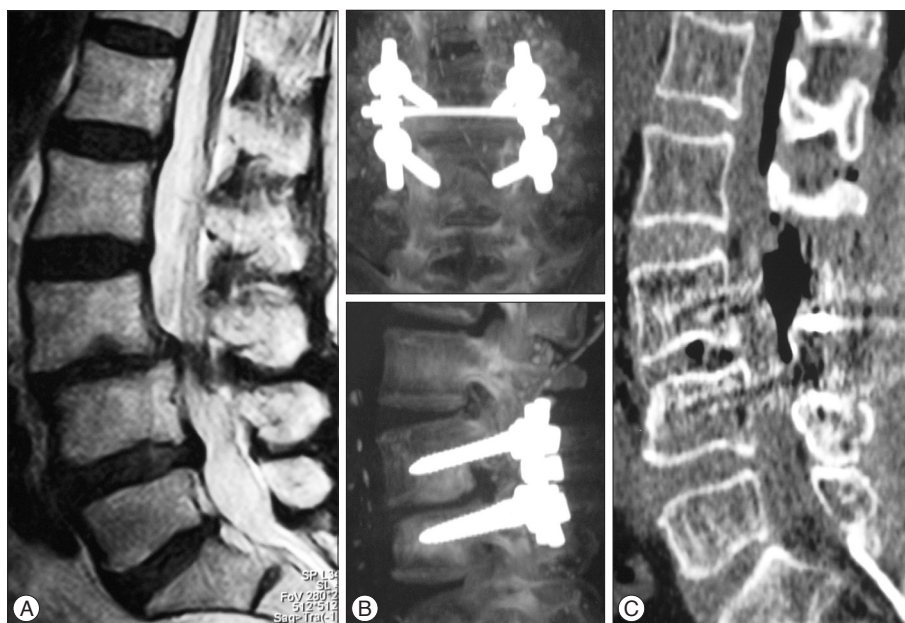

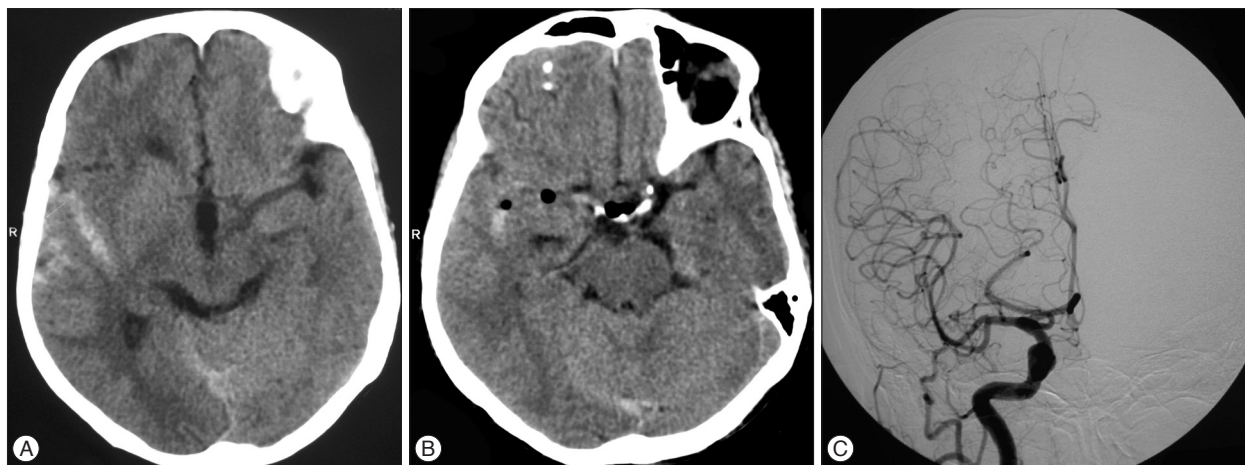

Fig. 2. Right sided sylvian-periinsular subarachnoid hemorrhage (A and B) and pneumocephalus (B) in postoperative computed tomography of the brain. Right Carotid angiography demonstrates no vascular abnormality (C).

unknown, recent reports suggest that it is from the venous origin⁹). Several suggestions to explain the mechanism such as excessive loss of CSF due to intraoperative aspiration or drainage with infratentorial venous stretching and rupture secondary to downward cerebellar herniation, impaired venous drainage in case of intraoperative head rotation with obstruction of one jugular vein, increased transmural venous pressure dependent on loss of CSF volume, coagulation abnormalities, episodes of arterial hypertension and neoplastic angiomas have been reported^{1,4,5,9,17,19,20}.

Supratentorial hemorrhage after spinal surgery is a very rare entity. Nonetheless, only a few cases of supratentorial and infratentorial intraparenchymal hemorrhage secondary to intracranial hypotension following spinal surgery has been reported in the English literature^{2,5,14,19,20}. In these cases, headache and signs of cerebellar dysfunction were the prominent symptoms^{14,19,20},

whereas only one case presented with seizure²). Although previously reported intraparenchymal hemorrhages were in different sizes, shapes and locations, none of them were located in the right periinsular-sylvian cistern and mimicked aneurysmal subarachnoid hemorrhage. This “pseudo-subarachnoid hemorrhage” phenomenon has been reported in anoxic-ischemic encephalopathy with brain swelling, venous sinus thrombosis, subdural hematoma and intracranial hypotension¹³). Engorgement of the superficial veins secondary to elevated intracranial pressure and severe brain edema manifesting as hypoattenuated parenchyma is the mechanism blamed for pseudo-subarachnoid hemorrhage^{7,13}). Brain sagging in conditions that causes intracranial hypotension narrows the subarachnoid spaces, displaces CSF, compresses the basal cistern and sylvian fissure and consequently results in brain edema. These neurological changes can be observed as hyperdensity of the anterior and middle

cerebral arteries as well as obliteration of the basal cisterns on computed tomography¹³. CSF leakage during surgery may trigger the abovementioned mechanism, which may explain the pathophysiological process in our case.

On the other hand there are other reported mechanisms to explain remote intraparenchymal hemorrhage¹⁹. One of the most widely accepted hypothesis is the rupture of blood vessels due to intracranial hypotension and consequent increase in transluminal venous pressure⁹. Another possible mechanism is downward sagging of the cerebellum that causes stretching and occlusion of bridging cerebellar veins with subsequent hemorrhagic venous infarction⁶. The previously reported cases^{2,14,19,20} suggested that, movement of the brain due to intracranial hypotension from massive CSF loss can cause acute occlusion of multiple infra- and supratentorial bridging veins. This would explain the presence of multiple foci of intraparenchymal hemorrhages seen in the entire brain tissue. It is reported that, alleviation in CSF pressure causes augmentation in the carotid flow velocity, especially in patients with normal pressure hydrocephalus¹⁸. In addition to the pathophysiology of pseudo-subarachnoid hemorrhage, these suggestions could also help to explain the mechanism of action. Otherwise, it is accepted that older people constitute the majority of patients who undergo spinal surgery and are much more vulnerable to the occurrence of intracranial hemorrhage after CSF leakage in association with a history of underlying chronic hypertension and age-related brain atrophy¹¹.

In the light of the relevant literature, we believe that the pattern of this confusing subarachnoid hemorrhage seems to be originating from both venous and arterial vasculature of the brain. Although our patient complained of headache, neurological deterioration of mental status and seizures, which can also be symptoms of hemorrhage in an aneurysmal origin, cerebral angiography and control computed tomography showed no vascular pathology.

CONCLUSION

Increase of carotid blood flow velocity as a result of CSF leakage and brain edema related alterations in CSF pressure can cause pseudo-subarachnoid hemorrhage. Mimicking an aneurysmal subarachnoid hemorrhage, in clinical symptoms and radiologic findings makes this case interesting and extraordinary. This rare complication must be considered in conditions with unexplained neurological deterioration, after CSF leakage during spinal surgery, in older patients especially with chronic hypertension and brain atrophy.

References

1. Andrews RT, Koci TM : Cerebellar herniation and infarction as a complication of an occult postoperative lumbar dural defect. *AJNR Am J Neu-*

roradiol 16 : 1312-1315, 1995

2. Bowers CA, Taussky P, Duhon BS, Schmidt MH : Multiple supra- and infratentorial intraparenchymal hemorrhages presenting with seizure after massive sacral cerebrospinal fluid drainage. *Spine (Phila Pa 1976)* 36 : E288-E291, 2011

3. Brockmann MA, Nowak G, Reusche E, Russlies M, Petersen D : Zebra sign : cerebellar bleeding pattern characteristic of cerebrospinal fluid loss. Case report. *J Neurosurg* 102 : 1159-1162, 2005

4. Cevik B, Kirbas I, Cakir B, Akin K, Teksam M : Remote cerebellar hemorrhage after lumbar spinal surgery. *Eur J Radiol* 70 : 7-9, 2009

5. Chadduck WM : Cerebellar hemorrhage complicating cervical laminectomy. *Neurosurgery* 9 : 185-189, 1981

6. Farag E, Abdou A, Riad I, Borsellino SR, Schubert A : Cerebellar hemorrhage caused by cerebrospinal fluid leak after spine surgery. *Anesth Analg* 100 : 545-546, 2005

7. Ferrante E, Regna-Gladin C, Arpino I, Rubino F, Porrinis L, Ferrante MM, et al. : Pseudo-subarachnoid hemorrhage : a potential imaging pitfall associated with spontaneous intracranial hypotension. *Clin Neurol Neurosurg* 115 : 2324-2328, 2013

8. Figueiredo EG, de Amorim RL, Teixeira MJ : Remote cerebellar hemorrhage (zebra sign) in vascular neurosurgery : pathophysiological insights. *Neurol Med Chir (Tokyo)* 49 : 229-233; discussion 233-234, 2009

9. Friedman JA, Ecker RD, Piepgras DG, Duke DA : Cerebellar hemorrhage after spinal surgery : report of two cases and literature review. *Neurosurgery* 50 : 1361-1363; discussion 1363-1364, 2002

10. Friedman JA, Piepgras DG, Duke DA, McClelland RL, Bechtel PS, Maher CO, et al. : Remote cerebellar hemorrhage after supratentorial surgery. *Neurosurgery* 49 : 1327-1340, 2001

11. Huh J : Burr hole drainage : could be another treatment option for cerebrospinal fluid leakage after unidentified dural tear during spinal surgery? *J Korean Neurosurg Soc* 53 : 59-61, 2013

12. Karaeminogullari O, Atalay B, Sahin O, Ozalay M, Demirors H, Tuncay C, et al. : Remote cerebellar hemorrhage after a spinal surgery complicated by dural tear : case report and literature review. *Neurosurgery* 57 (1 Suppl) : E215; discussion E215, 2005

13. Koh E, Huang SH, Lai YJ, Hong CT : Spontaneous intracranial hypotension presenting as pseudo-subarachnoid hemorrhage on CT scan. *J Clin Neurosci* 18 : 1264-1265, 2011

14. Morandi X, Riffaud L, Carsin-Nicol B, Guegan Y : Intracerebral hemorrhage complicating cervical "hourglass" schwannoma removal. Case report. *J Neurosurg* 94 (1 Suppl) : 150-153, 2001

15. Morofuji Y, Tsunoda K, Takeshita T, Hayashi K, Kitagawa N, Suyama K, et al. : Remote cerebellar hemorrhage following thoracic spinal surgery. *Neurol Med Chir (Tokyo)* 49 : 117-119, 2009

16. Ogilvie JW : Complications in spondylolisthesis surgery. *Spine (Phila Pa 1976)* 30 (6 Suppl) : S97-S101, 2005

17. Satake K, Matsuyama Y, Iwata H, Sato K, Kawakami N : Cerebellar haemorrhage complicating resection of a cervical intramedullary tumour. *Spinal Cord* 38 : 504, 2000

18. Schoonderwaldt HC, Colon E, Hommes OR, Schijns WA : Changes in carotid flow velocity induced by lowering cerebrospinal fluid pressure in normal pressure hydrocephalus. *J Neurol* 218 : 17-22, 1978

19. Thomas G, Jayaram H, Cudlip S, Powell M : Supratentorial and infratentorial intraparenchymal hemorrhage secondary to intracranial CSF hypotension following spinal surgery. *Spine (Phila Pa 1976)* 27 : E410-E412, 2002

20. Yoo JC, Choi JJ, Lee DW, Lee S : Remote cerebellar hemorrhage after intradural disc surgery. *J Korean Neurosurg Soc* 53 : 118-120, 2013