



Identification and Prevalence of *Globocephalus samoensis* (Nematoda: Ancylostomatidae) among Wild Boars (*Sus scrofa coreanus*) from Southwestern Regions of Korea

Kyu-Sung Ahn¹, Ah-Jin Ahn¹, Tae-Hoon Kim¹, Guk-Hyun Suh², Kyoung-Woong Joo³, Sung-Shik Shin^{1,*}

¹Department of Parasitology and Department of Theriogenology, College of Veterinary Medicine, Chonnam National University, Gwangju 61186, Korea; ²Department of Internal Medicine, College of Veterinary Medicine, Chonnam National University, Gwangju 61186, Korea; ³Department of Clinical Pathology, Gwangju Health University, Gwangju 62287, Korea

Abstract: This study describes the first record of *Globocephalus samoensis* (Nematoda: Ancylostomatidae) recovered in wild boars from southwestern regions of Korea. Gastrointestinal tracts of 111 Korean wild boars (*Sus scrofa coreanus*) hunted from mountains in Suncheon-si, Gwangyang-si, and Boseong-gun between 2009 and 2012 were examined for their visceral helminths. *G. samoensis*, as identified by morphological characteristics of the head and tail, were recovered from the small intestine of 51 (45.9%) wild boars. Worms were found from 7 of 28 wild boars (25.0%) from Suncheon-si, 40 of 79 (50.6%) from Gwangyang-si, and all 4 (100%) from Boseong-gun. The length of adult females was 7.2 ± 0.5 mm, and the thickest part of the body measured the average 0.47 ± 0.03 mm, while those of males were 6.52 ± 0.19 and 0.37 ± 0.02 mm, respectively. The buccal cavity was equipped with a pair of large and bicuspid subventral lancets near the base of the capsule. The average length of spicules of males was 0.45 ± 0.02 mm. By the present study, *G. samoensis* is recorded for the first time in southwestern regions of Korea. Additionally, morphological characteristics and identification keys provided in the present study will be helpful in the faunistic and taxonomic studies for strongylid nematodes in both domestic and wild pigs. The infection of *G. samoensis* apparently did not elicit pathologic lesions, as revealed by macroscopic observation during the autopsy of all wild boars in this study.

Key words: *Globocephalus samoensis*, nematode, prevalence, wild boar, Korea

INTRODUCTION

The Korean wild boar, *Sus scrofa coreanus*, is widely found throughout the Korean Peninsula, and its population has gradually increased for the past 50 years due to the increase in forest areas in Korea. The increased population of wild boars can be an important source for domestic swine diseases such as foot-and-mouth disease, porcine reproductive and respiratory syndrome, brucellosis, salmonellosis, and mycoplasmosis. Furthermore, the animal can play an important role as the reservoir host for parasitic diseases of domestic pigs and humans such as trichinellosis, ascariasis [1,2], and toxoplasmosis [3,4]. However, parasites of wild boars, except for *Trichinella spiralis* [5,6], *Metastrongylus elongatus* [7], and *Bourgelatia diducta* [8],

have never been reported in the Republic of Korea.

Nematode parasites in the genus *Globocephalus* Molin, 1861 are commonly infected among domestic pigs and wild boars in Europe, Africa, America, and Southeast Asia [9]. It is a member of the subfamily Ancylostomatinae, family Ancylostomatidae, and order Strongylida [10]. The parasite is speculated to infect the host either by the ingestion or by the skin penetration of the infective 3rd stage larvae, but is relatively unknown [11]. Little is known about the pathogenesis and clinical symptoms caused by this parasite, but heavy infections are likely to cause anemia [9]. Although previous studies indicated that the infection of this worm is common among domestic pigs and wild boars in China [12] and Japan [13], it has not been reported in either domestic pigs or wild boars in Korea.

In the present study, we examined the small intestines of 111 Korean wild boars from southwestern regions of Korea over a 4-year period, and found that *G. samoensis* was highly prevalent. We provided the identification key, morphological features, and measurements of various parts of the adult worm by both light and scanning electron microscopies.

•Received 3 March 2015, revised 7 July 2015, accepted 29 July 2015.

*Corresponding author (sungshik@jnu.ac.kr)

© 2015, Korean Society for Parasitology and Tropical Medicine

This is an Open Access article distributed under the terms of the Creative Commons Attribution Non-Commercial License (<http://creativecommons.org/licenses/by-nc/3.0>) which permits unrestricted non-commercial use, distribution, and reproduction in any medium, provided the original work is properly cited.

MATERIALS AND METHODS

Animals

A total of 111 sets of gastrointestinal tract of wild boars (*Sus scrofa coreanus*) hunted from mountains of Suncheon-si (10 males and 18 females), Gwangyang-si (51 males and 28 females), and Boseong-gun (4 females), were donated by members of local hunting associations for 4 years (2009-2012). The gastrointestinal tract of each wild boar was removed from the body and brought to the laboratory to examine the presence of parasites. The small intestines were slit open lengthwise and the mucosa and contents were examined carefully in a separate container containing saline solution. In addition, any presence of lesions in the mucosa of gastrointestinal tracts was carefully investigated.

Light microscopy

Worms were preserved in 70% ethanol, and were mounted on a slide glass using polyvinyl alcohol mounting medium [8]. Measurements were made under a light microscope (Axioscop, Zeiss, Germany) on body parts of adult male and female worms. Species identification of the worm was based on the

description by Cameron [14], Maplestone [15], Chen [12], Ortlepp [16], and Kagei et al. [13].

Scanning electron microscopy

Worms were washed in PBS 3 times for 20 min each, fixed in 2.5% glutaraldehyde in 0.1 M phosphate buffer (pH 7.2) for 24 hr at 4°C and were post-fixed in 1% OsO₄ for 2 hr at 4°C. After serial dehydration steps in 30, 50, 70, 80, 90, and 100% ethanol for 20 min each, a critical-point drying in a Hitachi HCP-2 (Hitachi Ltd, Tokyo, Japan) and sputter-coating with gold-palladium in an Emitech K550 (Emitech Ltd, Ashford, Kent, England), digital photography of worms was taken using a Hitachi S-2400 scanning electron microscope (Hitachi Ltd, Tokyo, Japan).

Image drawing

Images of parasites were obtained using a digital camera attached to the light microscope (AxioScop, Zeiss, Oberkochen, Germany), and characteristic features of parasites were drawn using Adobe Illustrator CS6.

Table 1. Infection status of *Globocephalus samoensis* in wild boars from South Korea

Infection status	Locality and gender of wild boars											
	Suncheon-si			Gwangyang-si			Boseong-gun			Total		
	Male	Female	Total	Male	Female	Total	Male	Female	Total	Male	Female	Total
No. of animals	2	5	7	27	13	40	0	4	4	29	22	51
Infected	8	13	21	24	15	39	0	0	0	32	28	60
Uninfected	10	18	28	51	28	79	0	4	4	61	50	111
Total	20.0	27.8	25.0	52.9	46.4	50.6	0.0	100.0	100.0	47.5	44.0	45.9
Infection rate (%)												

Table 2. Number of *Globocephalus samoensis* adult worms collected from the small intestine of wild boars captured in South Korea

Area	Gender of wild boars	No. of infected boars	No. of adult worms			
			Female	Male	Total (average)	F/M ratio ^a
Suncheon-si	Male	2	72	52	124 (62.0)	1.4
	Female	5	108	55	163 (32.6)	2.0
	Total	7	180	107	287 (41.0)	1.7
Gwangyang-si	Male	27	611	337	948 (35.1)	1.8
	Female	13	474	244	718 (55.2)	1.9
	Total	40	1,085	581	1,666 (41.7)	1.9
Boseong-gun	Male	0	0	0	0 (0.0)	0.0
	Female	4	90	47	137 (34.3)	1.9
	Total	4	90	47	137 (34.3)	1.9
Total	Male	29	683	389	1,072 (37.0)	1.8
	Female	22	672	346	1,018 (46.3)	1.9
	Total	51	1,355	735	2,090 (41.0)	1.8

^aRatio of female to male.

RESULTS

Out of a total of 111 Korean wild boars captured in Southwestern South Korea, 51 (45.9%) were found to harbor *G. samoensis* in the small intestine, mainly in the duodenum. The worm was found in 7 of 28 wild boars (25.0%) from Suncheon-si, 40 of 79 (50.6%) from Gwangyang-si, and all 4 (100%) from Boseong-gun. No differences between the genders were recognized in the rate of infection (Table 1). A total of 2,090 worms (735 males and 1,355 females) were collected from the duodenum, jejunum, and ileum with an average number of 41.0 per animal with the infection rate being the

highest in animals from Gwangyang-si. The number of female worms was 1.8 times more than the number of male worms (Table 2). Although we carefully observed the duodenum, jejunum, and ileum, pathologic lesions of small intestinal mucosa were not found during the autopsy in the present study.

The average length of adult males (Fig. 1A) was 6.52 ± 0.19 mm with the thickest part of the body measuring 0.37 ± 0.02 mm, while those of females (Fig. 1B) were 7.2 ± 0.52 mm and 0.47 ± 0.03 mm, respectively. The average dimension of eggs (Fig. 1G) was $69.5 \times 38.1 \mu\text{m}$ (Table 3). The buccal capsule was subglobular without cutting plates or teeth at its margin, but was equipped with a pair of large bicuspid subventral lan-

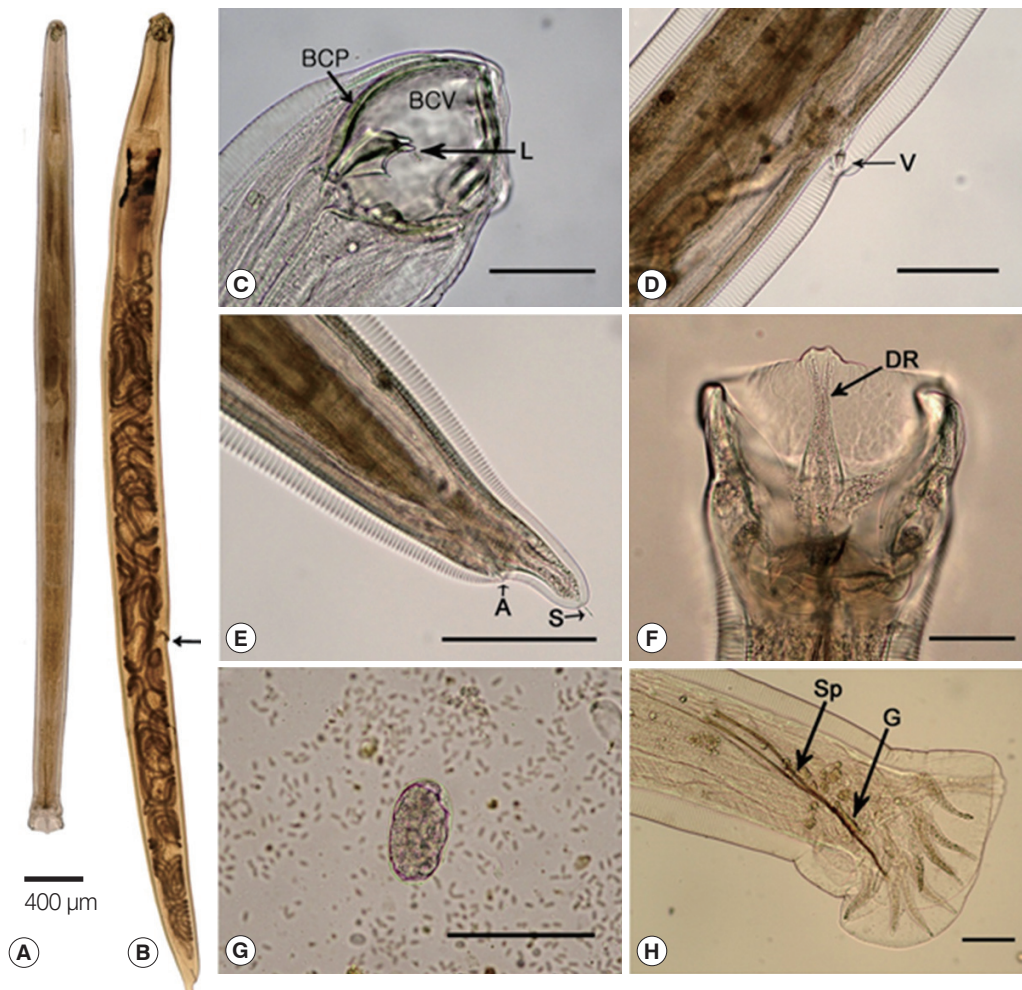

Fig. 1. Light micrographs of *Globocephalus samoensis* isolated from the small intestine of Korean wild boars (*Sus scrofa coreanus*) from South Korea. (A) Whole body view of an adult male. (B) Whole body view of an adult female. (C) Lateral view of the anterior end of a male, showing the buccal cavity (BCV), buccal capsule (BCP), and bicuspid lancets (L). (D) Lateral view of the middle body of female, showing the vulva (V). (E) Lateral view of the posterior end of a female, showing the anus (A) and spike (S). (F) Bursa of a male, showing the dorsal ray (DR). (G) An egg of *G. samoensis*. (H) Lateral view of the posterior end of a male, showing the 2 spicules (Sp) and gubernaculum (G). Bars = 100 μm , except for A and B.

Table 3. Body part measurements of adult *Globocephalus samoensis* isolated from wild boars of South Korea

Anatomical location	Categories	Measurement (μm)	
		Male	Female
General	No. of worms	10	10
	Body length	6,521.0 \pm 194.4 ^a (6,230.0-6,890.0) ^b	7,197.0 \pm 516.8 (6,570.0-8,000.0)
	Body width	373.0 \pm 15.3 (355.0-395.0)	474.0 \pm 26.3 (435.0-510.0)
Anterior extremity	Length of buccal capsule	145.5 \pm 10.7 (125.0-165.0)	154.5 \pm 13.2 (130.0-170.0)
	Width of buccal capsule	86.0 \pm 4.6 (80.0-95.0)	104.0 \pm 13.5 (90.0-130.0)
	Length of esophagus	705.0 \pm 35.4 (650.0-750.0)	772.0 \pm 19.5 (750.0-820.0)
	Distance between the cervical papillae and anterior end	571.0 \pm 24.2 (530.0-600.0)	599.5 \pm 36.4 (550.0-685.0)
	Distance of nerve ring from anterior end	558.0 \pm 22.0 (520.0-590.0)	586.0 \pm 31.3 (540.0-655.0)
	Posterior extremity	Female	
Distance of vulva from anus		-	2,407.0 \pm 260.6 (2,040.0-2,740.0)
Distance of anus from posterior end		-	94.0 \pm 11.0 (70.0-110.0)
Distance of vulva from anterior end		-	4,696.0 \pm 386.7 (4,150.0-5,160.0)
Distance of vulva from posterior end		-	2,501.0 \pm 266.9 (2,130.0-2,840.0)
Ratio of dividing body at vulva (An-Vu/Vu-Po)		-	1.9 \pm 0.2 (1.6-2.3)
Length of tail spike in female		-	15.0 \pm 6.0 (5.0-22.5)
Length of eggs (n=10)		-	69.5 \pm 2.6 (65.0-75.0)
Width of eggs (n=10)		-	38.1 \pm 1.5 (35.5-40.0)
Male			
Length of gubernaculum		63.0 \pm 5.9 (55.0-70.0)	-
Length of dorsal ray		118.0 \pm 11.8 (90.0-125.0)	-
Distance of bifurcated dorsal ray from posterior end		48.4 \pm 5.0 (54.5-42.5)	-
Length of externodorsal ray	122.0 \pm 10.3 (110.0-135.0)	-	
Length of spicules	448.0 \pm 17.4 (420.0-470.0)	-	

^aAverage \pm standard deviation.^bRange.

cets near the base of the capsule (Figs. 1C, 2B). The duct of dorsal esophageal gland in the dorsal gutter usually reached the top of the inner surface of the dorsal buccal capsule. There were 2 verruciform cervical papillae on the surface of the cervical region (Fig. 2A, C). The vulva of the female was located about two-thirds from the anterior extremity (Figs. 1D, 2D). The tail of the female ended in a bluntly rounded extremity which was surmounted by a fine hair-like projection (Figs. 1E, 2E). The average length of spicules of male was 0.45 \pm 0.02 mm long (Fig. 1H; Table 1) and had a slight spatulate enlargement at the end. The dorsal ray (Fig. 2F) of the male was bifurcated at the end. The dorsal ray (Fig. 2F) of the male was bifurcated at about two-thirds, each branch bifurcated at about half again, of which external digitate bifurcated at the terminal (Fig. 1F). Based on these morphological features, the worms were identified as *G. samoensis*.

DISCUSSION

This study revealed the evidence of the genus *Globocephalus* parasitizing the small intestine of wild boars in Korea for the first time, and documented the infection status of *G. samoensis*

among 111 Korean wild boars captured from the mountains of Suncheon-si, Gwangyang-si, and Boseong-gun in South Korea between January 2009 and November 2012. The infection of *G. samoensis* was confirmed in 51 boars (45.9%), and the average number of worms was 41.0 worms per animal. Despite the high prevalence among wild boars, the infection of nematode parasite has not been reported in domestic pigs from Korea. Although this is the first report in South Korea, the prevalence of the parasite in pigs from nearby countries has been previously reported. For instance, the prevalence of *G. samoensis* in wild boars or domestic pigs reported from China [12], India [15], and New Guinea [14] was 4.0%, 11.4%, and 48.5%, respectively. Furthermore, it was also reported in a wild boar which died by a traffic accident from Japan [13]. The infection of other species belonging to *Globocephalus* was reported from many countries [13-20]. While these reports suggest that the genus *Globocephalus* may be distributed all over the world, *G. samoensis* may be distributed mainly in Asia and Oceania.

Although we did not investigate the infection status of *Globocephalus* spp. in domestic pigs from Korea in this study, it appears to occur more frequently in wild boars than in domestic

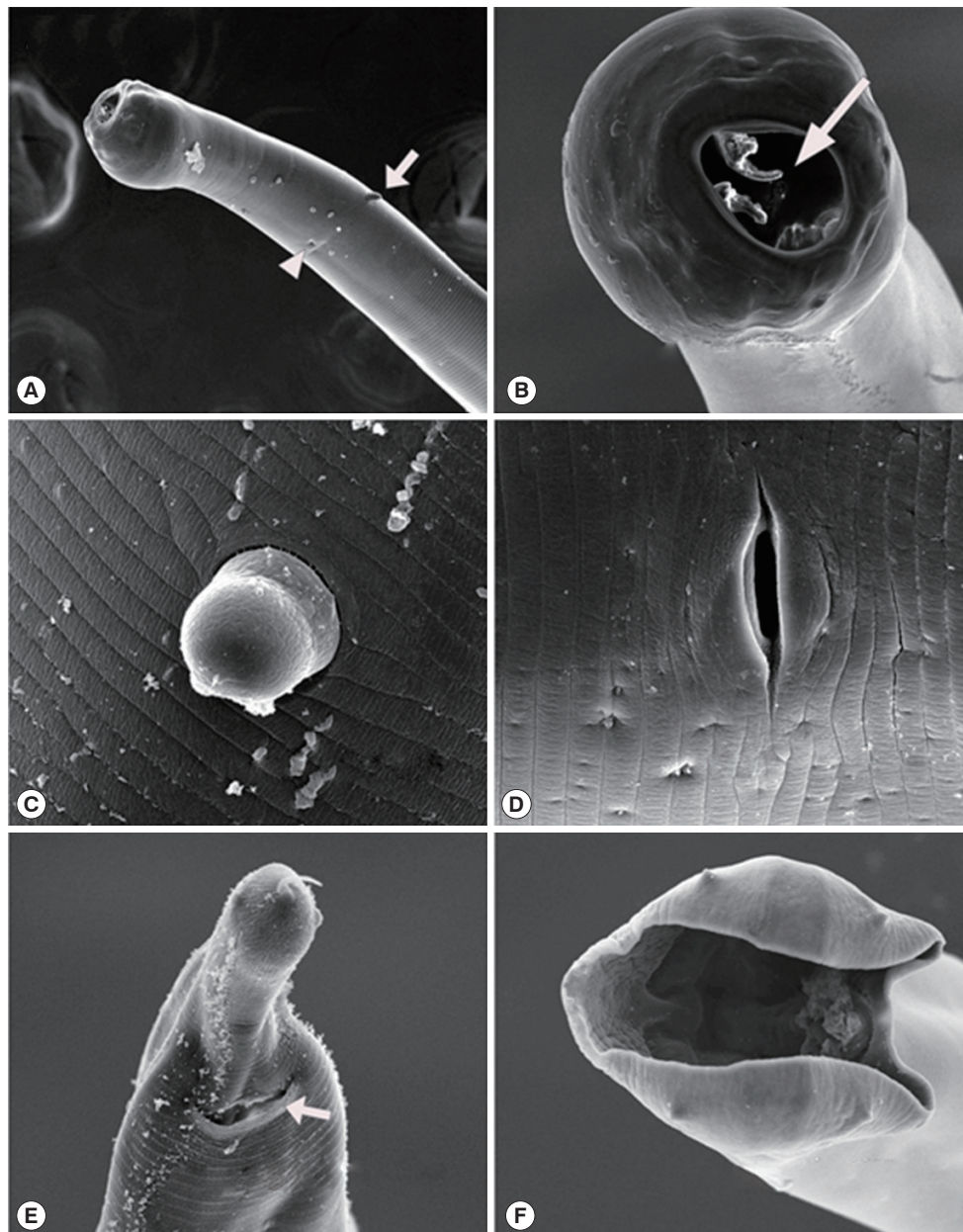

Fig. 2. Scanning electron micrographs of *Globocephalus samoensis* isolated from the small intestine of a Korean wild boar (*Sus scrofa coreanus*) from South Korea. (A) Anterior end of a female, illustrating 1 of the 2 cervical papillae (white arrow) and an excretory pore (white arrow head). (B) Enlarged enface view of the anterior end showing the 2 bicuspid lancets (white arrow). (C) Enlarged view of the cervical papillae. (D) Enlarged view of the vulva. (E) Posterior end of female, showing the anus (white arrow). (F) Enface posterior end of a male, showing the copulatory bursa.

pigs. For example, data of Gadomska [21] and Popiolek [22] showed that the level of infection with *Globocephalus urosubulatus* was higher in the wild population compared to that of farmed wild boars (100% vs 67% and 91.8% vs 79%, respectively). In addition, the prevalence of *Globocephalus* spp. in wild boars reported from Turkey [2], Iran [17], Corsica [23],

Portugal [20], and Germany [24] was between 22.0% and 91.1%. On the other hand, the prevalence of *Globocephalus* spp. in domestic pigs reported from China [25], New Zealand [26], India [27], Ghana [28], Spain, and France [19] was between 2.7% and 11.1%. The infective larvae of *Globocephalus* spp. resist cold and freezing conditions. The intensity and

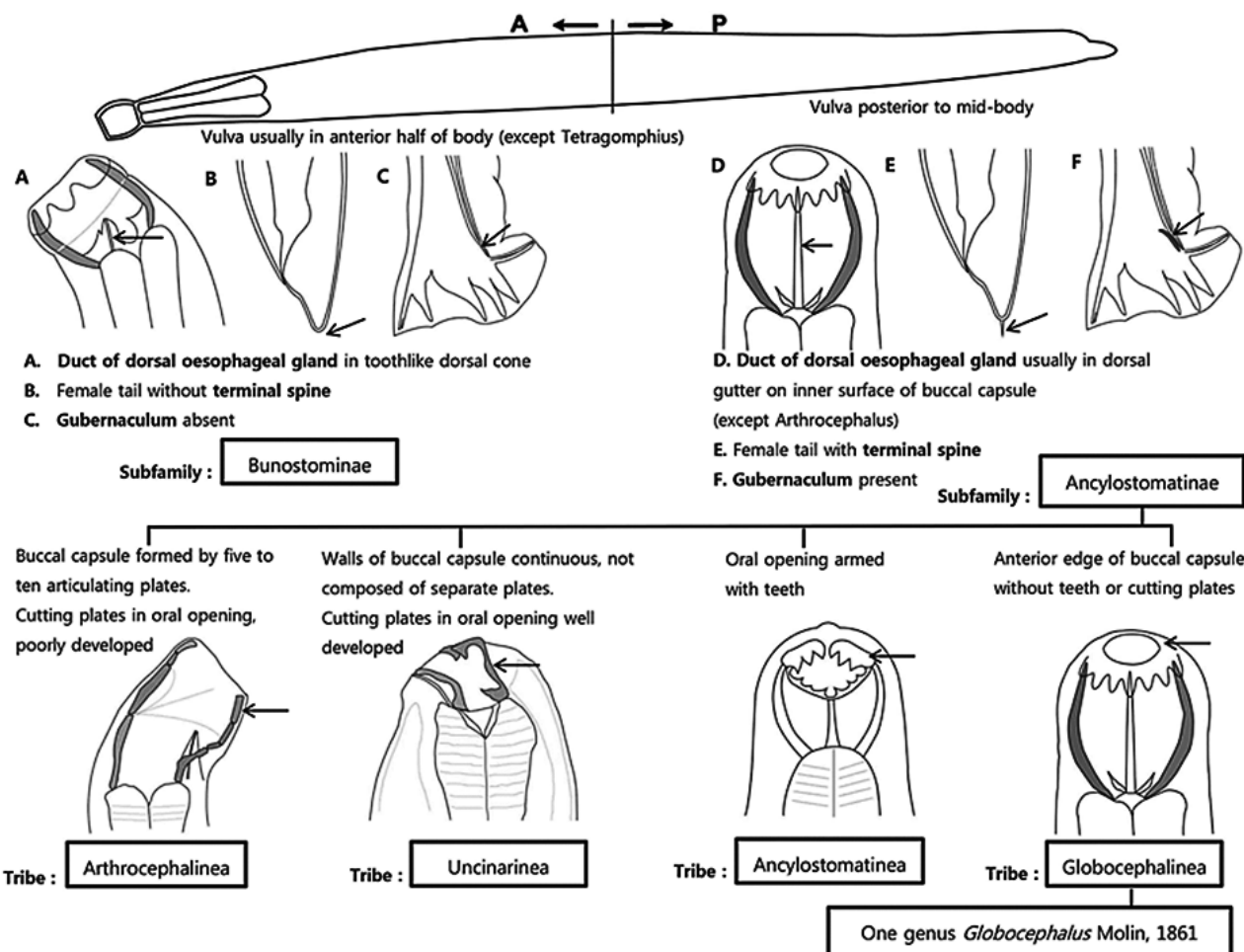

Fig. 3. Identification key to the closely related genera of the superfamily Ancylostomatoidea (redrawn after Anderson, 2009).

pathogenesis of infection with the parasite among pigs has not been reported.

Although literature indicates that a heavy infection of *Globocephalus* spp. is likely to cause anemia [9], pathologic changes in the mucosa was hardly recognized in boars examined in this study. As observed during the autopsy, the infection of *G. samoensis* did not give rise to pathologic lesions in pigs even at the largest infection density of 297 worms in 1 animal. Generally, humans, dogs, and cats infected with hookworms such as *Ancylostoma ceylanicum*, *Ancylostoma duodenale*, *Necator americanus*, *Ancylostoma tubaeforme*, *Ancylostoma braziliense*, and *Uncinaria stenocephala* exhibit various clinical signs and symptoms. The infection with *A. duodenale*, *N. americanus* and *A. ceylanicum* cause coryza, pharyngitis, laryngitis, depressed appetite indigestion, colicky cramping epigastric pains, a sickening ache, and sensation of obstruction in the thorax [29]. The infection with *A. caninum* causes an immediate stinging sensation followed

by dermatitis after cutaneous infection in dogs and cats. Furthermore, this infection can cause anorexia, nausea, abdominal pain, diarrhea, and anemia. Accidental infections in man with large numbers of larvae of *A. caninum* caused chest pains and detectable temporary pulmonary radiological changes [30]. Thus, it is possible that the infection of more than 300 worms may not be considered a high worm burden in pigs.

Although several studies for visceral helminths have been conducted in domestic pigs in Korea [31-33], parasites in the genus *Globocephalus* have not been reported in animals from Korea. Therefore, we provided the identification key regarding the morphological features of the subfamily Ancylostomatinae, genus *Globocephalus* (Fig. 3), and species *samoensis* (Fig. 4). The identification keys in this article were adapted from Anderson [10], Cameron [14], Maplestone [15], Chen [12], Ortlepp [16], and Kagei et al. [13].

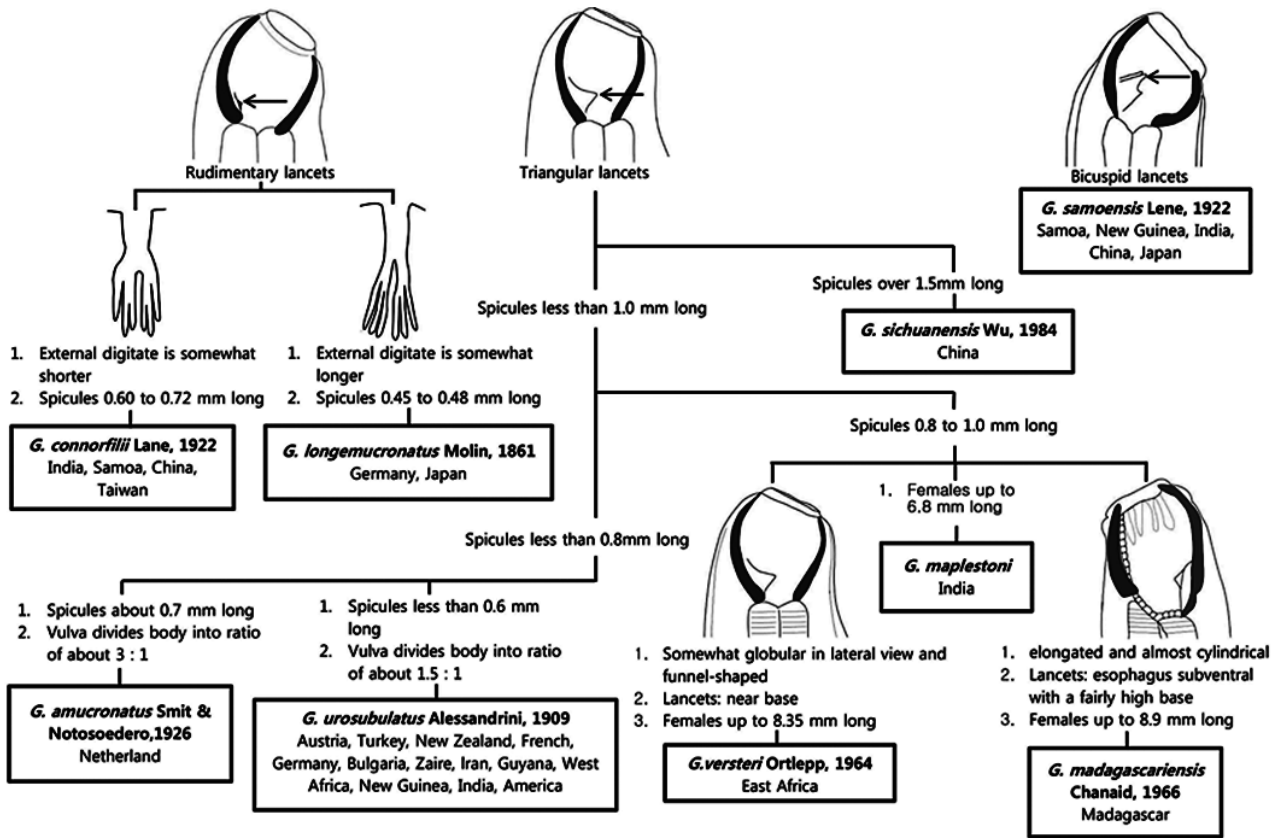

Fig. 4. Identification key to the closely related species of *Globocephalus* from pigs and geographical distribution.

CONFLICT OF INTEREST

We have no conflict of interest related to this work.

REFERENCES

- Antolová D, Reiterová K, Dubinský P. The role of wild boars (*Sus scrofa*) in circulation of trichinellosis, toxocarosis and ascariasis in the Slovak Republic. *Helminthologia* 2006; 43: 92-97.
- Senlik B, Cirak V, Girisgin O, Akyol C. Helminth infections of wild boars (*Sus scrofa*) in the Bursa province of Turkey. *J Helminthol* 2011; 85: 404.
- Bártová E, Sedláč K, Literák I. Prevalence of *Toxoplasma gondii* and *Neospora caninum* antibodies in wild boars in the Czech Republic. *Vet Parasitol* 2006; 142: 150-153.
- Antolová D, Reiterová K, Dubinsky P. Seroprevalence of *Toxoplasma gondii* in wild boars (*Sus scrofa*) in the Slovak Republic. *Ann Agr Environ Med* 2007; 14: 71.
- Kim GY, Choi MH, Kim JH, Kang YM, Jeon HJ, Jung YH, Lee MJ, Oh MD. An outbreak of trichinellosis with detection of *Trichinella* larvae in leftover wild boar meat. *J Korean Med Sci* 2011; 26: 1630-1633.
- Hur GY, Hwang BY, Lee JG, Lee MG, Gheong HJ, Cho SW, Joo KH. An outbreak of trichinellosis caused by ingestion of raw wild boar. *Korean J Med* 2004; 67: 917-922.
- Yoon BI, Kim HC, Kim JT. Lung worm (*Metastrongylus elongatus*) infection in wild boars (*Sus scrofa*) of the demilitarized zone, Korea. *J Wildl Dis* 2010; 46: 1052-1054.
- Ahn KS, Oh DS, Ahn AJ, Suh GH, Shin SS. First Record of *Bourgelatia diducta* (Nematoda: Chabertiidae) from wild boars in the Republic of Korea. *Korean J Parasitol* 2013; 51: 441-448.
- Soulsby EJJ. *Helminths, Arthropods and Protozoa of Domesticated Animals*. London, UK: Bailliere Tindall. 1982, pp. 210.
- Anderson R, Chabaud A, Willmott S. *Keys to the Nematode Parasites of Vertebrates: Archival Volume*. Oxon, UK: CABI. 2009, pp. 50-68.
- Anderson RC. *Nematode Parasites of Vertebrates: Their Development and Transmission*. 2nd ed. Oxon, UK: CABI. 2000, pp. 48-53.
- Chen H. Parasites in slaughter houses in Canton. Part 1. Helminths of Kwangtung hogs. *Lingnan Sci J* 1936; 15: 31-44.
- Kagei N, Uga S, Gondo M. On *Globocephalus samoensis* and *G. longemucronatus* of wild boar from Hyogo prefecture, Japan. *Jpn J Parasitol* 1984; 33: 211-214.
- Cameron T. On the nematode genus *Globocephalus* Molin, 1861.

- J Helminthol 1924; 2: 65-76.
15. Maplestone P. Nematode parasites of pigs in Bengal. Records Indian Museum 1930; 32: 77-105.
 16. Ortlepp R. Observations on helminths parasitic in warthogs and bushpigs. Onderstepoort J Vet 1964; 31: 11-38.
 17. Eslami A, Farsad-Hamdi S. Helminth parasites of wild boar, *Sus scrofa*, in Iran. J Wildl Dis 1992; 28: 316-318.
 18. Nanev V, Mutafova T, Todev I, Hrusanov D, Radev V. Morphological characteristics of Nematodes of the *Globocephalus* genus prevalent among wild boars from various regions of Bulgaria. Bulgarian J Vet Med 2007; 10: 103-111.
 19. Fernandez-de-Mera IG, Gortazar C, Vicente J, Höfle U, Fierro Y. Wild boar helminths: risks in animal translocations. Vet Parasitol 2003; 115: 335-341.
 20. Bruno de Sousa C, Madeira de Carvalho L, Fazendeiro I, Castro Rego F, Afonso-Roque M. Contribution for the knowledge of wild boar (*Sus scrofa* L.) helminthic fauna in Tapada Nacional de Mafra, an enclosed hunting area. Rev Ibérica Parasitol 2004; 64: 3-7.
 21. Gadomska K. The quantitative structure of the helminthocoenosis of wild boar (*Sus scrofa* L.) living in natural (Kampions National Park) and breeding conditions. Acta Parasitol Pol 1981; 28: 151-170.
 22. Popiołek M, Knecht D, Szczęsna-Staśkiewicz J, Czerwińska-Rożałow A. Helminths of the wild boar (*Sus scrofa* L.) in natural and breeding conditions. Bull Vet Inst Pulawy 2010; 54: 161-166.
 23. Foata J, Culioli J, Marchand B. Helminth fauna of wild boar in Corsica. Acta Parasitol 2005; 50: 168-170.
 24. Barutzki D, Schoierer R, Gothe R. Helminth infections in wild boars in enclosures in southern Germany: species spectrum and infection frequency. Tierarztl Prax 1990; 18: 529-534.
 25. Boes J, Willingham A, Fuhui S, Xuguang H, Eriksen L, Nansen P, Stewart T. Prevalence and distribution of pig helminths in the Dongting Lake Region (Hunan Province) of the People's Republic of China. J helminthol 2000; 74: 45-52.
 26. Ineson M. A comparison of the parasites of wild and domestic pigs in New Zealand. Trans Roy Soc New Zealand 1954; 82: 579-609.
 27. Yadav AK, Tandon V. Nematode parasite infections of domestic pigs in a sub-tropical and high-rainfall area of India. Vet Parasitol 1989; 31: 133-139.
 28. Permin A, Yelifari L, Bloch P, Steenhard N, Hansen N, Nansen P. Parasites in cross-bred pigs in the Upper East Region of Ghana. Vet Parasitol 1999; 87: 63-71.
 29. Miller TA. Hookworm infection in man. Adv Parasitol 1979; 17: 315-384.
 30. Prociw P, Croese J. Human enteric infection with *Ancylostoma caninum* hookworms reappraised in the light of a "new" zoonosis. Acta Trop 1996; 62: 23-44.
 31. Kim WG, Lee HS, Yang HC, Yoon YB. Survey of swine parasitic infection rate in Iri area. Korean J Vet Serv 1990; 13: 103-109.
 32. Jang DH, Nah JW, Kang DW. Preliminary survey of swine internal parasites at the sawdust fermentation floor system. Korean J Vet Res 1991; 31: 509-513.
 33. Park SJ, Thak TS, Cha WS. A survey of swine internal parasites at the cement-floored and sawdust fermentative pigsty. Korean J Vet Serv 1992; 15: 121-127.