

Clinical Article

Surgical Flow Alteration for the Treatment of Intracranial Aneurysms That Are Unclippable, Untrappable, and Uncoilable

Sung Ho Lee, M.D., Ph.D.,^{1,2} Jae Sung Ahn, M.D., Ph.D.,¹ Byung Duk Kwun, M.D., Ph.D.,¹ Wonhyoung Park, M.D.,¹ Jung Cheol Park, M.D.,¹ Sung Woo Roh, M.D., Ph.D.¹

Department of Neurosurgery,¹ Asan Medical Center, University of Ulsan College of Medicine, Seoul, Korea

Department of Neurosurgery,² College of Medicine, Kyung Hee University, Seoul, Korea

Objective : The treatment of complex intracranial aneurysms remains challenging. One approach is the application of surgical flow alteration to treat aneurysms that are neither clippable, trappable, or coilable. The efficacy and limitations of surgical flow alteration have not yet been established.

Methods : Cases of complex aneurysms treated with surgical flow alteration (proximal occlusion with or without bypass, distal occlusion with or without bypass and bypass only) were included in this retrospective study.

Results : Among a total of 16 cases, there were 7 giant aneurysms (≥ 25 mm diameter) and 9 large aneurysms (> 10 mm diameter); 15 of 16 aneurysms were unruptured. There were 8 aneurysms located in the anterior circulation, while the other 8 were in the posterior circulation. Aneurysms were treated with proximal occlusion in 10 cases and distal occlusion in 5 cases; in 1 case, the aneurysm occluded spontaneously after bypass without parent artery occlusion. All but 2 cases underwent prior or concurrent bypass surgery. Complete obliteration of the aneurysm at the latest imaging follow-up was shown in 12 of 16 cases (75.0%). Bypass patency was confirmed in 13 of 15 cases (86.7%). Surgery-related morbidity developed in 3 cases (18.8%, Glasgow outcome scale of 4) and all were perforator infarctions. There were no mortalities.

Conclusion : Surgical flow alteration resulted in a high rate of aneurysmal obliteration with acceptable morbidity. Although several limitations remained, it could represent an alternative method for treating complex aneurysms.

Key Words : Aneurysm · Revascularization · Clipping · Bypass · Surgery · Brain.

INTRODUCTION

Most cerebral aneurysms can be treated with one of two conventional methods : surgical clipping or endovascular coiling. The trapping of both proximal and distal parent arteries of an aneurysm with or without bypass is another reliable option when a conventional treatment is not feasible. Advances in revascularization using bypass techniques and endovascular intervention tools have made the treatment of more aneurysms possible. However, some complicated aneurysms remain impossible to treat using the methods mentioned above. These troublesome cases include the following features : large or giant aneurysms; dissecting, fusiform, or serpentine aneurysms; recurring aneurysms after coil embolization; perforators or branches that arise from the dome; and other situations that are prone to interruptions in

distal flow after treatment¹⁰. Flow alteration, also known as “flow diversion” or “flow reduction”, has been suggested as an alternative treatment option for these complicated aneurysms^{15,26,28}. The term “flow diversion” has recently been used to refer to the use of flow-diverting stents, and surgical flow alteration can be established by an occlusion at one side of the parent artery, i.e., proximal or distal to the aneurysm. If the mechanism of flow alteration is obscured, the reduction of flow or shear stress into the aneurysm sac with the maintenance of distal flow through collateral arteries or revascularization can be accomplished by bypass surgery. A reduction of intra-aneurysmal flow promotes intraluminal thrombosis and aneurysm occlusion¹⁵.

In the last two decades, “open” microsurgery has been used for more complex aneurysms because of advances in endovascular instruments and techniques. Only a few reports have exam-

• Received : July 31, 2015 • Revised : September 14, 2015 • Accepted : September 15, 2015

• Address for reprints : Jae Sung Ahn, M.D., Ph.D.

Department of Neurosurgery, Asan Medical Center, University of Ulsan College of Medicine, 88 Olympic-ro 43-gil, Songpa-gu, Seoul 05505, Korea
Tel : +82-2-3010-3550, Fax : +82-2-3010-3550, E-mail : jsahn@amc.seoul.kr

• This is an Open Access article distributed under the terms of the Creative Commons Attribution Non-Commercial License (<http://creativecommons.org/licenses/by-nc/3.0>) which permits unrestricted non-commercial use, distribution, and reproduction in any medium, provided the original work is properly cited.

ined such flow alteration techniques and the associated clinical results. We reviewed our experience with flow alteration for complicated aneurysms and discuss the effects, safety, limitations, and possible indications for such cases.

MATERIALS AND METHODS

Patients and surgical flow alteration

The institutional review board of our hospital approved this study. Between January 2008 and December 2013, 3220 cerebral aneurysms (579 ruptured and 2641 unruptured aneurysms) were treated at our hospital. Among these cases, cerebral aneurysms treated using flow alteration techniques were investigated in our current study. A flow alteration technique was defined as incomplete parent artery occlusion that still permitted blood flow into the aneurysm with or without bypass surgery. Aneurysms that underwent trapping, defined as complete proximal and distal flow occlusion, were excluded from this series. Aneurysms that developed at the extradural or cavernous internal carotid artery (ICA) were also excluded. We identified 16 cases of aneurysms (0.49%) that were treated by surgical flow alteration and retrospectively reviewed patient medical records and images.

The surgical methods for obliterating the aneurysm and for creating the bypass for revascularization in each case were investigated and analyzed. Occlusion methods were classified into three subgroups: proximal occlusion only, distal occlusion only, and no occlusion. In cases of partial (one of two) distal occlusions in addition to proximal occlusion [for example, occlusion at ICA and proximal anterior cerebral artery (ACA), but not at middle cerebral artery (MCA) for an ICA bifurcation aneurysm], patients were also classified into the “proximal occlusion only” subgroup because distal flow via the bypass still remained in those cases. The methods and results of each bypass were assessed. Representative cases of various flow alteration methods were each described in a separate session. Obliteration of the aneurysm and patency of the bypass were evaluated. Any surgery-related complications were also reported.

Preparation, treatment and follow-up

Angiography was performed prior to surgery in all cases. When bypass surgery was required, the external carotid artery was also included in the examination. Angiography for the radial artery in the non-dominant arm was evaluated in cases when bypass using a radial arterial interposition graft was expected. During angiography, the collateral circulation capacity was evaluated as necessary: balloon test occlusion (BTO) of the contralateral ICA was used for anticipated ICA occlusion. Otherwise, occlusion of the contralateral vertebral artery (VA) was used in preparation for VA occlusion. When balloon test occlusion was deemed tolerable, single-photon emission computed tomography (^{99m}Tc -HMPAO SPECT) was performed to verify the safety of occlusion. Intraoperative monitoring of the evoked potential was performed in all but one case of mechanical monitoring fail-

ure. The patency of the vessels, especially of the bypass grafts, was evaluated using microvascular Doppler flowmetry and indocyanine green videoangiography.

Computed tomography (CT) angiography and perfusion CT were performed immediately after surgery to evaluate acute-stage patency of the bypass, the state of the aneurysm, and immediate complications. Surgical outcomes were expressed using the Glasgow outcome scale (GOS) at the time of discharge and at follow-up. The follow-up schedule was planned individually based on clinical and aneurysmal status. The final imaging follow-up was evaluated using angiography, CT angiography, or magnetic resonance (MR) angiography.

RESULTS

Characteristics of patients and aneurysms

There were 13 women and 3 men with a mean age of 51.1 years (range, 26–65 years). Aneurysms were unruptured before treatment in 15 of 16 cases. The most common symptoms were non-focal, including mild headache and dizziness (8 patients, 50%). The second most common symptom was cranial nerve prob-

Table 1. Patients and aneurysm characteristics

	n	%
Total	16	100.0
Female sex	13	81.3
Presentation		
Subarachnoid hemorrhage	1	6.3
Headache/dizziness	8	50.0
Cranial nerve symptoms	2	12.5
Hydrocephalus	1	6.3
Vertigo and ataxia	1	6.3
Paresthesia	1	6.3
Incidental	2	12.5
Aneurysm type		
Saccular	9	56.3
Fusiform (including serpentine)	3	18.8
Dissecting	4	25.0
Size (maximal diameter)		
Giant (≥ 25 mm)	7	43.8
Large (≥ 10 mm)	9	56.3
Location		
ICA	3	18.8
MCA	4	25.0
ACA	1	6.3
BA top	3	18.8
BA trunk	1	6.3
PCA	1	6.3
SCA	1	6.3
VA (including PICA)	2	12.5

ICA : internal carotid artery, MCA : middle cerebral artery, ACA : anterior cerebral artery, BA : basilar artery, PCA : posterior cerebral artery, SCA : superior cerebellar artery, VA : vertebral artery, PICA : posterior inferior cerebellar artery

lems, including diplopia and blindness (2 patients, 12.5%). Additionally, two cases of regrowth of previously coil-embolized aneurysms were included. The other characteristics of each patient and aneurysm are summarized in Table 1.

Aneurysms were located in the anterior circulation arteries in eight cases, including three cases involving the ICA and four cases involving the MCA, including the anterior temporal artery (ATA) and one case in the distal ACA. The other eight aneurysms involving the posterior circulation arteries were located at the basilar artery (BA), posterior cerebral artery (PCA), superior cerebellar artery (SCA), and junction of the vertebral artery (VA) and posterior inferior cerebellar artery (PICA). Giant aneurysms (≥ 25 mm, maximum diameter) and large aneurysms (≥ 10 mm,

maximum diameter) developed in seven (43.8%) and nine (56.3%) patients, respectively. There were nine saccular aneurysms, three fusiform (including serpentine type) aneurysms, and four dissecting aneurysms.

Surgical flow alteration (Table 2, 3)

Proximal occlusion was performed in 10 cases, including all ICA aneurysms and basilar tip aneurysms. Proximal occlusions were performed with surgical clipping in nine cases, and with endovascular embolization in one case (case 2). Distal occlusion was performed in five cases. One case of basilar trunk aneurysm was occluded by endovascular embolization, while the others were occluded surgically. Occlusion was not performed in one

Table 2. Procedures and outcomes in the study series

No.	Sex	Age	Location, side	Type	Method	Bypass	Follow up (month)	Aneurysm outcome	Bypass patency	GOS at last visit
1	F	57	C6, RT	Saccular, giant	Proximal (C1) occlusion, surgical	ECA-RAG-M2	33	Obliterated	Patent	5
2*	F	54	C6, LT	Saccular, giant	Proximal (C1, C5) occlusion, endovascular	ECA-SVG-M2STA-RAG-M2	21	Obliterated	Occluded patent	4
3	M	54	ICA bif, LT	Saccular, large	Proximal (C7) occlusion ¹ , surgical	STA-RAG-M1	25	Obliterated	Patent	5
4	F	26	A2, LT	Fusiform, giant	Proximal (A1) occlusion, surgical	STA-DACA (DB)	12	Obliterated	Patent	5
5	F	47	M1, LT	Serpentine, giant	Distal (M1) occlusion, surgical	STA-M3	45	Obliterated but regrown later	Patent	5
6	F	56	ATA, RT	Saccular, large	Distal (ATA) occlusion, surgical	STA-M2	52	Obliterated	Patent	5
7	F	37	M2, RT	Saccular, large	Distal (M1) occlusion, surgical	STA-RAG-M2	32	Obliterated	Patent	4
8	F	43	M1, LT	Saccular, giant	Proximal (M1) occlusion, surgical	STA-M4 (DB)	12	Obliterated	Patent	5
9	M	60	BA trunk	Dissecting, giant	Distal (distal BAs) occlusion, endovascular	STA-RAG-SCA	10	Shrunk but still remaining	Patent	4 [‡]
10	F	61	BA, top	Saccular, giant	Proximal (distal BA) occlusion, surgical	None	6	No change	N/A	4
11	F	62	BA, top	Saccular, large	Proximal (distal BA) occlusion, surgical	None	24	No change	N/A	4 [‡]
12 [†]	F	65	BA, top	Saccular, large	Proximal (distal BA) occlusion, surgical	STA-SCA	12	Obliterated	Patent	5
13 [§]	F	40	P2, RT	Dissecting, large	Distal (P2) occlusion, surgical	STA-P3	7	Obliterated	Patent	5
14	F	60	SCA, LT	Fusiform, large	Proximal (SCA) occlusion, surgical	STA-RAG-SCA	12	Obliterated	Occluded	5
15	M	42	VA, LT	Dissecting, large	N/A	OA-PICA	9	Obliterated	Patent	5
16	F	54	VA RT	Dissecting, large	Proximal (VA) occlusion*, surgical	OA-PICA	14	Obliterated	Patent	5

*Case of previous coil embolization, [†]Including partial distal occlusion, [‡]Non-surgical morbidity, [§]Subarachnoid hemorrhage case. GOS : Glasgow outcome scale, f/u : follow up, F : female, M : male, ICA : internal carotid artery, C1 : cervical segment of the ICA, C5 : clinoid segment of ICA, C6 : ophthalmic segment of the ICA, C7 : communicating segment of the ICA, ECA : external carotid artery, RAG : radial artery interposition graft, SVG : saphenous vein interposition graft, STA : superficial temporal artery, MCA : middle cerebral artery, M1 : horizontal segment of the MCA, M2 : insular segment of the MCA, M3 : opercular segment of the MCA, M4 : cortical branches of the MCA, ATA : anterior temporal artery, ACA : anterior cerebral artery, A1 : precommunicating segment of the ACA, A2 : postcommunicating segment of the ACA : DACA : distal ACA, BA : basilar artery, PCA : posterior cerebral artery, P2 : ambient segment of the PCA, P3 : quadrigeminal segment of the PCA, SCA : superior cerebellar artery, VA : vertebral artery, OA : occipital artery, PICA : posterior inferior cerebellar artery, RT : right side, LT : left side, bif : bifurcation, DB : double barrel bypass

Table 3. Results of surgical flow alteration

	n	%
Occlusion methods	16 patients	100.0
Proximal occlusion	10	62.5
Distal occlusion	5	31.3
None (bypass only)	1	6.3
Bypass	15 cases	100.0
STA-ACA	1	6.7
ECA-RAG-MCA (high flow)	1	6.7
ECA-SVG-MCA (high flow)*	1	6.7
STA-MCA	3	20.0
STA-RAG-MCA*	3	20.0
STA-PCA	1	6.7
STA-SCA	1	6.7
STA-RAG-SCA	2	13.3
OA-PICA	2	13.3
Patency of bypass at last follow up	15 cases	100.0
Intact	13	86.7
Occluded	2	13.3
Aneurysm at last follow up	16 patients	100.0
Complete obliteration	12	75.0
Partial obliteration	2	12.5
No change	2	12.5

*2 rounds of bypass performed in a patient. STA : superficial temporal artery, ACA : anterior cerebral artery, ECA : external carotid artery, RAG : radial artery interposition graft, MCA : middle cerebral artery, SVG : saphenous vein interposition graft, PCA : posterior cerebral artery, SCA : superior cerebellar artery, OA : occipital artery, PICA : posterior inferior cerebellar artery, f/u : follow up

case of a VA dissecting aneurysm involving the PICA because the aneurysm spontaneously occluded following the occipital artery (OA)-PICA bypass.

Bypass surgery was performed in 14 patients. In case 2, two rounds of bypass surgery were required because of acute occlusion of the primary external carotid artery (ECA)-saphenous venous interposition graft (SVG)-insular segment of the MCA (M2) high-flow bypass, which was followed by revision with a superficial temporal artery (STA)-radial artery interposition graft (RAG)-M2 bypass. The STA (stump or its distal branches) was most commonly used as a donor. RAG was used in six cases : as a long graft for a high-flow bypass (case 1) and as a short graft between the STA-RAG-MCA (cases 2, 3, and 7) and STA-RAG-SCA (cases 9 and 14). Double-barrel bypasses were performed in the STA and the distal branches of the ACA (case 4) and the STA and the two cortical segment branches of MCA (M4) (case 8). Bypass surgery was not performed in two cases of basilar top aneurysms with both posterior communicating arteries (PCoAs) greater than 1 mm in diameter.

Case presentation

Case 4 : proximal occlusion with bypass (Fig. 1)

A 26-year-old woman presented with gradually aggravated headache. MRI and MR angiogram showed a giant thrombosed

aneurysm at the post-communicating segment of the ACA (A2) portion with mass effect. Angiography revealed a giant fusiform aneurysm of the left ACA, which was 6.5×1.8 cm in diameter, and developed from the proximal A2 and continued to the pericallosal artery. The frontopolar artery arose from the proximal aneurysm sac. The patient underwent left STA-distal ACA bypass via a bicoronal midline approach, and two small separate craniotomies were performed for Lt STA-distal ACA bypass. Both the frontal and parietal branches of the STA were successfully connected to two different distal ACA branches using 11-0 nylon in an end-to-side fashion. A proximal A2 immediately distal to the anterior communicating artery (ACoA) was then occluded by a clip via another craniotomy for the pterional approach.

Her postoperative clinical course was excellent without any neurologic deficits. Angiography on postoperative day (POD) 4 showed a minimal amount of retrograde filling of the aneurysm through the frontopolar artery via the frontal branch of the STA. Flow through the parietal branch of the STA was no longer visualized. A CT angiogram after 12 months did not show any remnant sac or intact patency of the bypass through the frontal branch of the STA.

Case 12 : proximal occlusion with bypass (Fig. 2)

Multiple aneurysms were found incidentally in a 65-year-old female. The lesions arose from the left pre-communicating segment of the ACA (A1), bifurcation of the left MCA, and the top of the BA. Although the former two aneurysms were clipped via a left pterional approach, direct clipping the BA aneurysm was not feasible because of its high location, broad neck, and the involvement of the left PCA and SCA. Therefore, coil embolization for BA aneurysm was performed in this patient. An MR angiogram obtained on the first day of embolization suggested the successful obliteration of the aneurysm; however, a follow-up MR angiogram obtained two months later showed coil compaction. The patient underwent flow alteration by proximal occlusion and revascularization of the distal flow. Because neither of her PCoAs were large enough, bypass surgery was required. In the setting of a lateral decubitus position for a subtemporal approach, the parietal branch of the left STA was harvested and connected ipsilateral to the SCA in an end-to-side fashion using Nylon 10-0. Proximal occlusion was performed by clipping the distal BA.

Her postoperative course was uneventful. Angiography at POD 3 showed minimal change in the remnant sac and intact patency of the bypass through the SCA to both the PCA and contralateral SCA. An MR angiogram taken four months after surgery suggested that the remnant sac of the aneurysm was no longer visible and that the patency of the bypass was intact.

Case 7 : distal occlusion with bypass (Fig. 3)

A 37-year-old female patient presented with temporary paresthesia on her right side. During evaluation for possible transient ischemic attack, an MRI showed a large aneurysm in the right

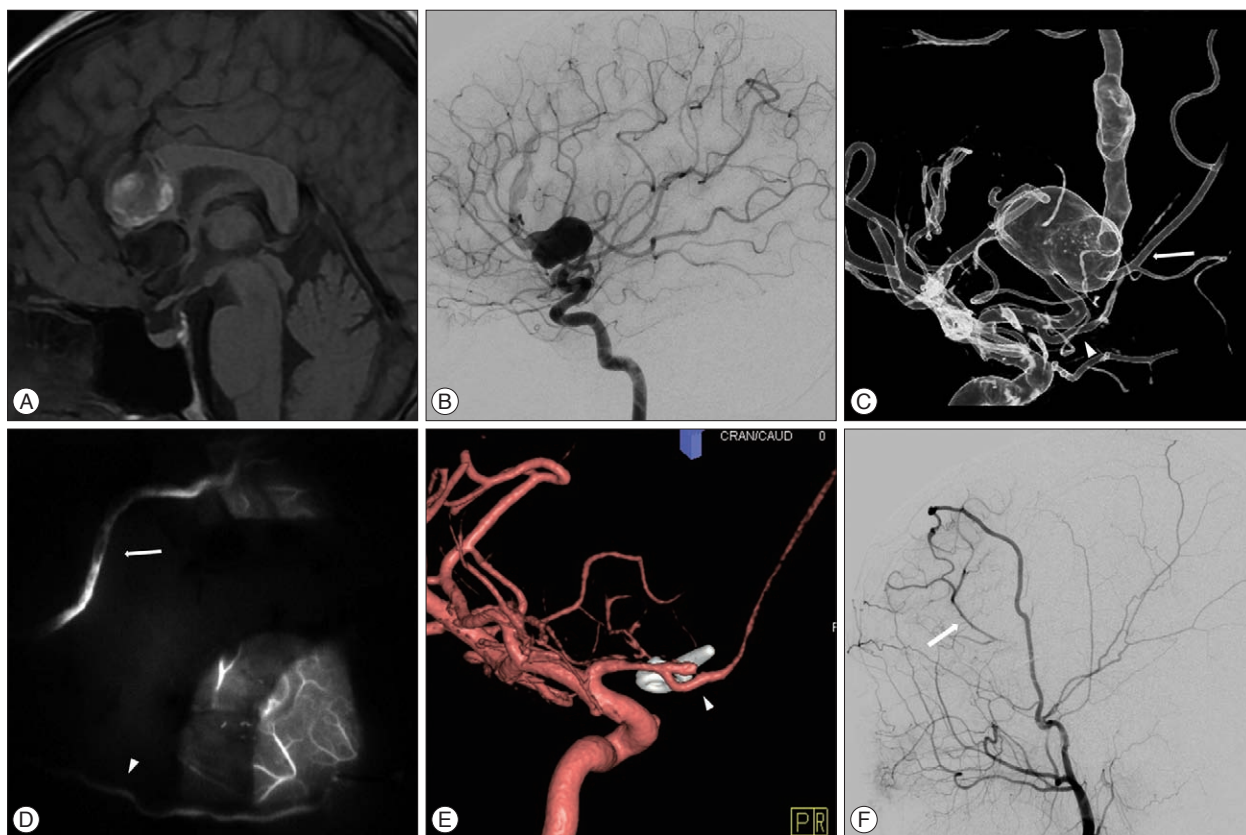

Fig. 1. Proximal occlusion with bypass (Case No. 4). A : An MR T1-weighted sagittal image suggestive of a giant fusiform aneurysm of the left anterior cerebral artery (ACA) with a thrombus compressing the genu of the corpus callosum. B : Lateral view of left internal carotid angiography showing a giant serpentine aneurysm that developed from a post-communicating segment of the ACA (A2) along its distal segments. C : 3D-reconstructed angiography revealing the frontopolar artery arising from the aneurysmal sac (arrow). Right A2 (arrowhead) is deviated to the opposite side because of the mass effect. D : Indocyanine green videoangiography that was performed to follow dual anastomosis showing patency from the frontal (arrow) and parietal (arrowhead) branches of the superficial temporal artery (STA) to the cortical branches of the distal ACA. E : 3D-angiography at postoperative day (POD) 4 showing proximal occlusion was performed by clipping the left A2 immediately distal to the anterior communicating artery and right A2 (arrowhead). F : The frontopolar artery (arrow) is filled in a retrograde fashion through the bypass in a left external cerebral artery angiography at POD 4. The aneurysmal sac is minimally stained via the frontopolar artery. Anastomosis of the parietal branch of the STA-distal ACA is not observed.

horizontal segment of the MCA (M1). Conventional angiography showed that the aneurysm was 20×11 mm in size with a broad neck and an elongated and lobulated configuration. Because the aneurysm was large in size, involved the M1, and perforated the originating sites, direct clipping or endovascular embolization was not feasible. We planned to trap and revascularize the distal flow via bypass. Her radial artery was harvested for an interposition graft, as previously described, because her STA branches were sufficiently large.³⁸⁾ The patient underwent surgical exploration via a pterional approach. The RAG was connected to the stump of the STA in an end-to-end fashion and the other end of the RAG was connected to the frontal M2 in an end-to-side fashion using 10-0 nylon. However, we found that a large medial lenticulostriate artery originated from the proximal portion of the aneurysm sac and made it impossible to perform a proximal occlusion. Only the distal M1 was occluded by clipping.

Mild hemiparesis of the left side was detected upon immediate postoperative neurological examination. However, CT angiography showed good visible patency of the MCA via the bypass. Two days later, her hemiparesis was suddenly aggravated. MR

diffusion revealed an acute lacunar infarction at the right basal ganglia and corona radiata. Her hemiparesis was still present, but improved with time (GOS 3 at discharge). Follow-up angiography 30 days after surgery showed that only the proximal part of the aneurysm could be visualized and that the bypass flow was patent. The remnant sac was not visible on CT angiography at the five-month or two-year follow-up after the surgery. Her hemiparesis was also greatly improved to a near-normal state (GOS 4 at 2 years) at the last follow-up.

Surgical outcomes

The mean imaging follow-up was 20.4 months (range, 6–52 months). Among a total of 16 patients, greater than 6 months of follow-up was possible for all but one case (due to patient preference), and was greater than 1 year for 12 cases (75%) and greater than 2 years for six cases (37.5%). Complete obliteration of the aneurysm at the final imaging follow-up was observed in 12 of 16 cases (75.0%). In case 5, the MCA serpentine aneurysm was almost completely obliterated after distal occlusion and bypass, and only a small residual proximal stump remained at 24 months,

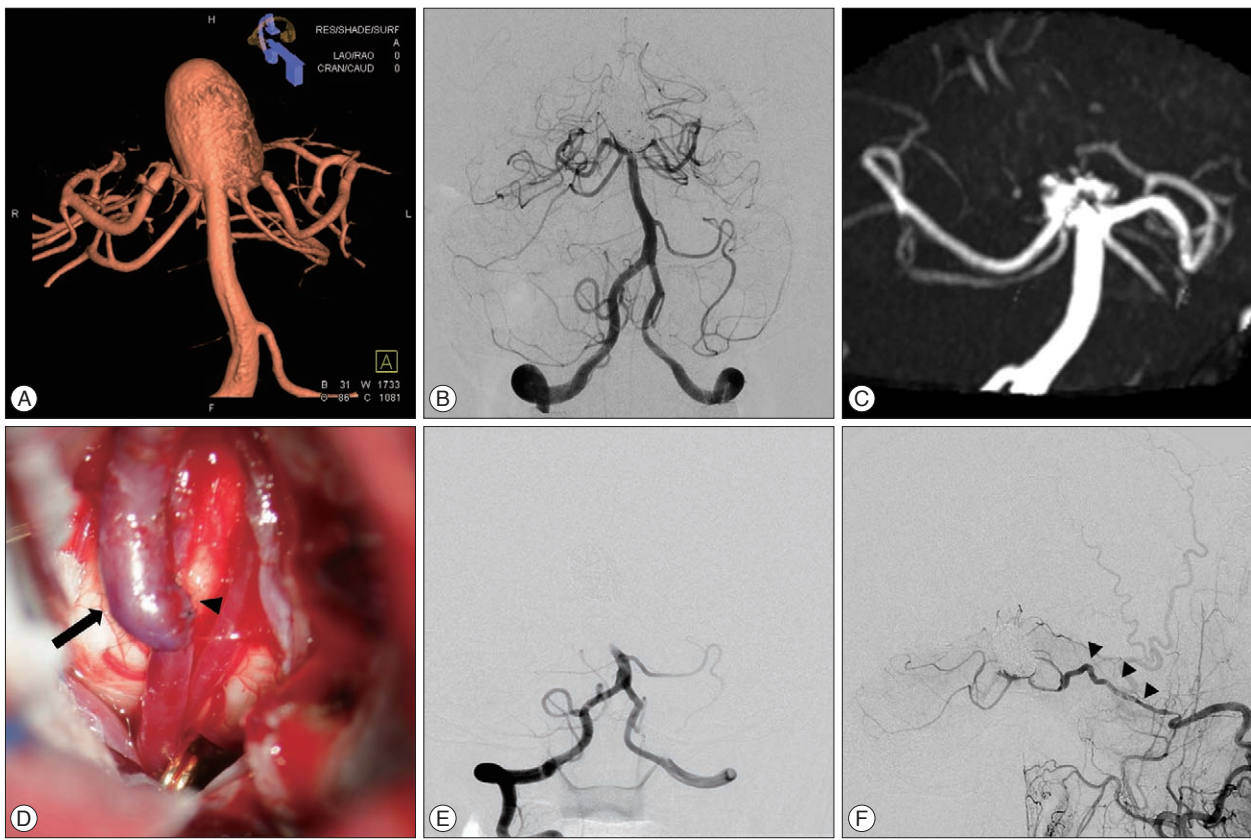

Fig. 2. Proximal occlusion with bypass (Case No. 12). A : 3D angiography showing a basilar artery (BA) aneurysm with a broad neck and involvement of the left posterior cerebral artery (PCA) and superior cerebellar artery (SCA). B : Angiography at the end of coil embolization suggesting the successful obliteration of the aneurysm. C : An MR angiogram obtained two months later revealing compaction of the coil and regrowth of the sac. D : An intraoperative photo showing end-to-side anastomosis of the parietal branch of the left superficial temporal artery (STA, arrow) and ipsilateral SCA (arrowhead), followed by proximal occlusion by clipping of the distal BA. E : An anterior-posterior view of the vertebral angiography at postoperative day 3 showing occlusion at the distal BA. F : External carotid angiography at postoperative day 3 showing near-total obliteration of the aneurysm and intact patency of both SCAs and both PCAs through the bypass (arrowhead) and the posterior communicating artery.

as previously reported⁴¹). However, regrowth was observed 36 months after occlusion and the patient underwent additional coil embolization. There were two cases with no changes of the aneurysmal sac until 3 or 24 months after proximal occlusion. Both cases involved a BA top aneurysm, which similarly involved both PCAs and SCAs in the sac. Bypass was not performed concurrently in these cases because both of the PCoAs were large.

The patency of the bypass remained intact in 13 of 15 cases (86.7%). There was a 'silent' occlusion of a SCA fusiform aneurysm in case 14. The patient underwent proximal SCA occlusion with STA-RAG-SCA bypass. The bypass flow disappeared with time, and CT angiography obtained 12 months postoperatively showed neither flow nor infarction. No neurological deficit developed in that case.

Morbidity

The mean GOS at discharge was 4.56 (range, 3–5), while the median GOS was 5, including the preoperative neurological deficits that had developed. Among 16 patients, surgery-related morbidity occurred in 3 cases (18.8%), including in case 7 as described above. In case 2, acute occlusion of the bypass occurred

at the SVG and immediate revision with a STA-RAG-M2 bypass was needed. There were no other neurological deficits immediately after two rounds of bypass surgery; however, motor aphasia occurred six days later after endovascular occlusion of the proximal ICA (ophthalmic segment). MR revealed an acute infarction of the left periventricular white matter. Other morbidities developed in case 10 of BA top aneurysm that involved both PCAs and both SCAs within its broad neck. The patient underwent proximal occlusion at the distal BA without bypass because of the large PCoAs at both sides. Evoked potential monitoring was attempted, but failed because of a mechanical error. Proximal occlusion was performed by direct clipping after confirming that there was no visible perforator. Despite these efforts, postoperative hemiparesis developed immediately due to pontine infarction. There was no surgical mortality in this series.

DISCUSSION

'Unclippable' complicated aneurysms

Although the term 'unclippable aneurysm' is difficult to define, it includes aneurysms that are very large or giant in size, fusiform

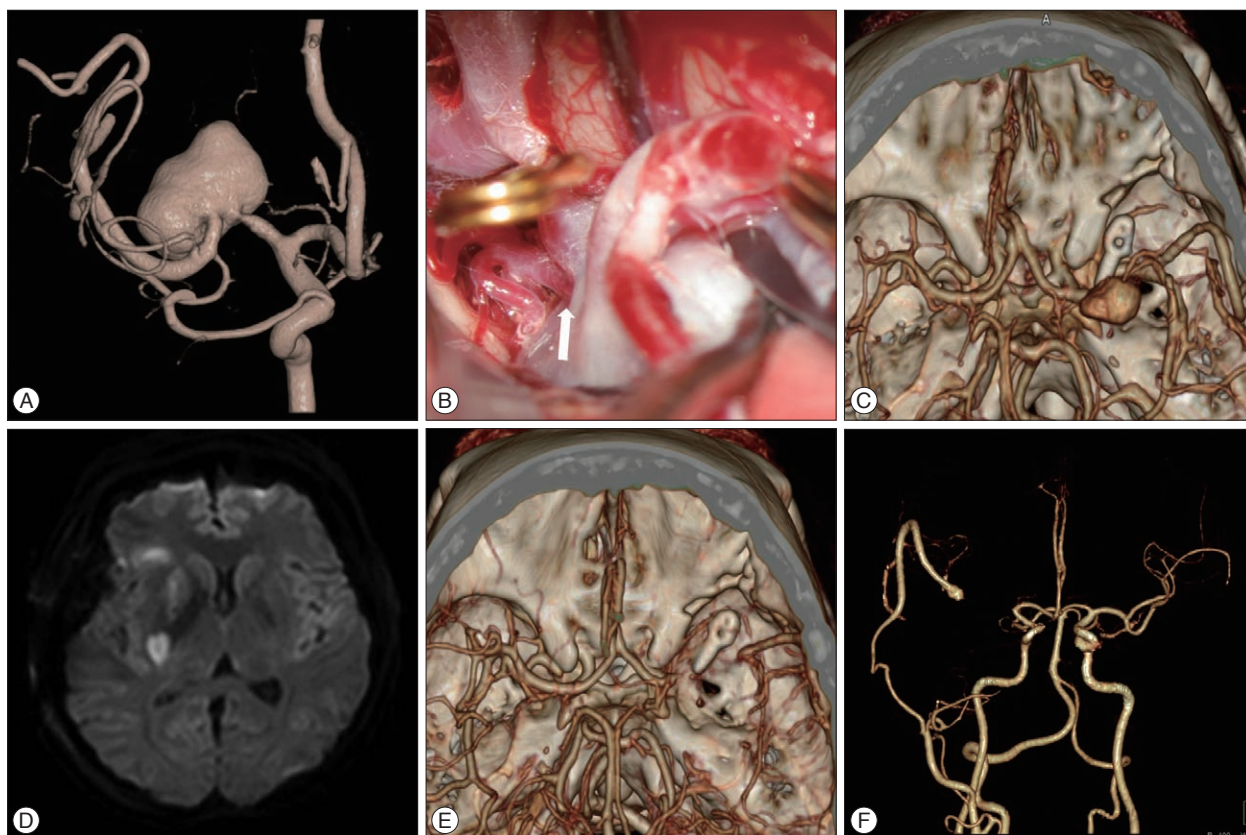

Fig. 3. Distal occlusion with bypass (Case No. 7). A : 3D-reconstructed angiography showing an aneurysm of the middle cerebral artery (MCA) 20×11 mm in size with a broad neck. B : In the operative view, a large medial lenticulostriate artery (arrow) developed from the medial side of the aneurysm. C : Brain CT angiography taken immediately postoperatively showing distal occlusion of the parent artery and a smaller, but still visible, aneurysmal sac. The distal MCA is filled in retrograde fashion via a superficial temporal artery-radial artery interposition graft-insular segment of the MCA bypass. D : MR diffusion performed on the second day after surgery suggesting acute lacunar infarction at the right basal ganglia and corona radiata. E : In a CT angiogram obtained on postoperative day 7, the aneurysmal sac is not visualized. F : In a CT angiogram taken 20 months after surgery, patent bypass flow and no recurrence of the aneurysm were observed.

or serpentine in shape, and those that give rise to branches. Several MCA or BA aneurysms can also be unclippable, especially when many branches or perforators are related. These unclippable aneurysms have a poor clinical prognosis because of the high recanalization risk despite several potential methods of treatment and treatment-related morbidity¹⁹. The natural course of these aneurysms is also known to be unfavorable. Giant aneurysms have been reported to have a high risk of rupture, thrombosis of perforators, and mass effect^{11,35}. Although there have been some reports of the spontaneous regression of large serpentine aneurysms^{17,32}, cases have also shown the opposite result, including abrupt neurological deterioration and death²⁵ or recanalization that became thrombosed²². Consequently, several studies have strongly recommended the most aggressive treatment possible for these complicated aneurysms^{23,36}.

The treatment of a complicated aneurysm should be individualized. However, the common goal of the treatment for a cerebral aneurysm is obliteration of the lesion with maintenance of distal cerebral blood flow. When the standard simple treatment option, clipping or endovascular embolization, is not feasible, several alternative methods have been introduced. Notably, re-

vascularization using a bypass technique has made additional treatment options possible³⁰. Trapping with bypass could be a treatment of choice for selected unclippable aneurysms because certain methods for obliterating a lesion can minimize the risk of ischemic stroke^{10,20}. Trapping of the parent artery can be accomplished with both surgical and endovascular techniques¹. Resection of the aneurysm and end-to-end anastomosis of the parent artery or other various *in situ* bypass methods have also been introduced^{3,6,24,30,31}. Reconstruction of an aneurysm using multiple clips is another option for very select cases, but is considered to be technically challenging and with limited indications²¹. Wrapping with muslin gauze or cotton is still widely used^{2,7,8}. Although some authors have introduced wrapping and reinforcing with the application of a clip, which is thought to improve its preventive effects, wrapping is generally not recommended as a primary treatment modality because of its uncertain preventive effects against rupture^{4,12}.

Surgical flow alteration

When several methods of obliteration are not feasible for the treatment of a complicated aneurysm, flow alteration can repre-

sent an alternative option. In many cases in this series, surgical flow alteration was the 'Plan B' secondary to direct clipping or trapping during surgical planning. Flow alterations were performed when direct clipping, endovascular embolization, or trapping was not possible. There were various reasons for performing flow alteration in this series. The most common situation was when distal branches or crucial perforators originated directly or immediately adjacent to an aneurysm. For example, distal occlusion alone was performed in case 5 because the ATA arose from an area immediately proximal to the aneurysm. The aneurysms included PCAs, BA, and/or SCAs in cases 10, 11, and 12. Another situation was when the mass of the large or giant aneurysms (cases 1, 2, 7, and 14) or another adjacent aneurysm (case 8) interfered with the identification of the neck of the aneurysm or the proximal or distal artery site. Additionally, adhesions of the aneurysmal sac and adjacent structures could make trapping impossible (case 3).

The goal of flow alteration is to achieve spontaneous thrombosis of an aneurysm by reducing wall shear stress in the aneurysmal sac. Flow alteration could be made by a one-sided (proximal or distal) occlusion of the parent artery with or without bypass. Among several different methods for flow alteration, proximal occlusion with bypass is relatively well-established. Kalani et al.¹⁸⁾ reported that occlusion of the proximal flow can diminish intraluminal pressure, which reduces the risk of rupture, whereas slow retrograde flow induces thrombosis within the aneurysmal sac. We also preferred proximal occlusion, which we performed in more than half of the cases in this study. In this case series, the complete obliteration of the aneurysm resulted from a proximal occlusion in eight of ten cases. Among two non-obliterated cases, both were BA bifurcation aneurysms that had undergone occlusion of the distal BA without bypass because of the large size of both PCoAs. We thought that continuous flow from the PCoAs to the PCAs, SCAs, and perforators might interrupt thrombus formation in the sacs. There have been a few reports suggesting that an aneurysm at a basilar bifurcation can become enlarged, despite proximal occlusion by clipping or embolization at a distal basilar artery, such that it therefore requires additional surgical interventions^{28,37)}. Both patients were followed with observation only because the aneurysm size remained stable on neuroimaging follow-up. However, the possibility of enlargement remains, so careful long-term follow-up is required.

Hunterian ligation, a classical flow diverting option for aneurysms, is an older method than the clipping technique¹¹⁾. This technique, a type of proximal occlusion, has been applied to treat giant or other complicated aneurysms of the ICA by cervical ICA ligation. Hunterian ligation diminishes flow into aneurysms of various locations and promotes thrombosis formation. However, Hunterian ligations without revascularization resulted in a high rate of complications, because approximately one-fifth of the population cannot tolerate abrupt occlusion of an ICA^{13,19)}. Drake et al.¹¹⁾ reported satisfactory treatment of giant aneurysms

using Hunterian ligation with bypass. They suggested that preoperative evaluations to determine whether bypass was required were crucial for obtaining good outcomes. In this present case series, all three cases of distal ICA large or giant aneurysms were successfully treated by occlusion of the cervical ICA and bypass. Among these, two patients who did not pass BTO underwent high-flow bypass, while the other patient (case 3) had passed BTO and SPECT and underwent low-flow (STA-MCA) bypass.

Surgical flow alteration with proximal occlusion could not be applied in some cases because the aneurysm size was too large, firm adhesions of the sac interfered with exposure of the proximal artery, critical perforators had arisen, or there was no space for clipping. Occlusion of the distal flow with bypass could represent an additional option in such situations. Horowitz et al.¹⁶⁾ reported a case of a giant serpentine aneurysm of the MCA that was successfully treated using a single clip immediately distal to the dilated artery with STA-MCA bypass. Nussbaum et al.²⁹⁾ reported three cases of dissecting aneurysm at the PICA to which wrapping or bypass could not be applied, so they were managed by remote distal outflow occlusion without bypass. The authors suggested that occlusion of the distal flow results in immediate elevation of the aneurysm intraluminal pressure, followed by a subsequent reduction in pressure. In this case series, there were five cases of distal occlusion, including three cases of MCA aneurysm, and one case each of BA trunk and SCA dissecting aneurysms. These did not rupture during distal occlusion or the follow-up period; however, one patient (case 5) had a proximal remnant sac that emerged during follow-up and underwent additional endovascular coil embolization at 36 months after surgery.

In this case series, case 15 underwent OA-PICA bypass prior to embolization of the dissecting aneurysm of the VA that had fortunately thrombosed. There are several reports of spontaneous aneurysmal thrombosis following bypass of the distal flow^{5,14,19,40)}. Authors of previous studies have suggested that partial thrombosis was facilitated by revascularization of the bypass. However, there is a risk in suggesting bypass alone as a standard treatment option. Because the mechanism is not yet established, the results remain uncertain, and the lesion is typically life-threatening.

Similarly, other techniques of flow alteration also have limitations. Isla et al.¹⁸⁾ reported the regrowth of an MCA serpentine aneurysm two years after its obliteration following a STA-MCA bypass and ICA ligation. In a series of MCA giant aneurysms by Kalani et al.¹⁹⁾, 18.8% of patients who underwent proximal or distal occlusion with bypass showed a remaining sac that required additional treatment. Those authors suggested that life-long follow-up is required for patients who undergo flow alteration. Cases of fatal rebleeding after occlusion of the basilar artery for the treatment of a giant aneurysm of the basilar apex have been reported^{34,39)}. The authors proposed a simulated hemodynamic model based on evidence that the proximal occlusion can result in jet flow through the PCoA into the sac, which promotes fatal aneurysmal rupture. Moreover, there have been reports that

bypass surgery for distal flow might promote the regrowth of an aneurysm¹⁹⁾ or even perioperative aneurysmal rupture³³⁾.

Bypass surgery

Indications for bypass in surgical flow alteration remain controversial. BTO is a useful method for helping physicians to understand whether a patient can tolerate occlusion without bypass. However, we did not routinely perform BTO because of its own risk of complications; moreover, passing BTO does not always indicate that a patient is infarction-free²⁷⁾. Our policy is to perform bypasses when possible, even when a small risk of ischemia is expected following occlusion. When the ischemic risk following occlusion is obscure, bypass surgery is decided by comparing its risk and expected effects. The type of bypass is determined by the demand of the vascular territory prone to be occluded and supplied from the collaterals. When an occlusion was limited to part of an MCA territory, a STA-MCA [opercular segment (M3) or M4] bypass was favored. When the entire MCA territory was occluded, STA-short interposition grafts, usually using a radial artery-MCA (proximal to M3) bypass, was primarily considered. However, the caliber of the STA was also a critical factor in selection. High-flow bypass was considered when the graft was needed to supply beyond the MCA territory or when collateral thorough the ACoA or PCoA was poor. When PCAs were of a fetal origin, a bypass that carried more flow than that described above was required. However, the final selection of the bypass type was critically influenced by the state of the recipient arteries. When a recipient artery was not large enough for the expected demand, a double-barrel bypass was the next choice.

Morbidity and limitations

Surgery-related morbidity in this series occurred in 3 of 16 cases (18.8%); all were infarction of the perforator territories, including two cases of lenticulostriate arteries and one case of pontine perforators. The delayed ischemia observed in case 2 suggested the risk of embolization to the perforators induced by intramural thrombosis. In all cases of surgical morbidity, the aneurysm size was very large or giant. Although the complication rate was improved compared to previous reports, treatment of a giant aneurysm remains challenging and risky^{9,10,20)}. In a previous report of flow alterations by Hoh et al.¹⁵⁾, procedure-related morbidity and mortality were 6.3% and 10.4%, respectively. The obliteration and morbidity rate of the present series was acceptable in comparison with other studies. However, there are several limitations to this study, including the limited number of cases, its retrospective study design, the diverse types and various locations of the aneurysms, and cases with a short follow-up period.

CONCLUSION

Flow alteration can be performed as an alternative treatment method for unclippable complex aneurysms. Complete obliteration

was obtained in 75.0% of our study cases after surgical flow alteration. Moderate surgery-related morbidity developed in 3 of 16 patients and there were no deaths in our current case series. Surgery-related complications included infarction of the perforator territories that developed in giant or very large ICA aneurysms, and broad and obscured necks of basilar top aneurysms. The treatment of complicated aneurysms should be individualized because the hemodynamics, state of the collateral circulation, and surgical locations are each unique. Understanding the nature of the cerebral circulation is also crucial for obtaining a successful result for recent flow alteration. For the successful treatment of an atypical or very large-sized aneurysm, meticulous preoperative preparation for various types of planning is crucial because "real" situations can only be identified after surgical exploration.

References

1. Aymard A, Hodes JE, Rüfenacht D, Merland JJ : Endovascular treatment of a giant fusiform aneurysm of the entire basilar artery. *AJNR Am J Neuroradiol* 13 : 1143-1146, 1992
2. Barrow DL, Spetzler RF : Cotton-clipping technique to repair intraoperative aneurysm neck tear : a technical note. *Neurosurgery* 68 (2 Suppl Operative) : 294-299; discussion 299, 2011
3. Bederson JB, Spetzler RF : Anastomosis of the anterior temporal artery to a secondary trunk of the middle cerebral artery for treatment of a giant M1 segment aneurysm. Case report. *J Neurosurg* 76 : 863-866, 1992
4. Bederson JB, Zabramski JM, Spetzler RF : Treatment of fusiform intracranial aneurysms by circumferential wrapping with clip reinforcement. Technical note. *J Neurosurg* 77 : 478-480, 1992
5. Benashvili GM, Alexander LF, Zubkov YN : Thrombosis of a giant aneurysm after extracranial-intracranial bypass. *Neurosurgery* 31 : 360-364, 1992
6. Ceylan S, Karakuş A, Duru S, Baykal S, Ilbay K : Reconstruction of the middle cerebral artery after excision of a giant fusiform aneurysm. *Neurosurg Rev* 21 : 189-193, 1998
7. Choudhari KA : Wrapping and coating of cerebral aneurysms : history, evolution and surgical management after a re-bleed. *Br J Neurosurg* 18 : 259-267, 2004
8. Deshmukh VR, Kakarla UK, Figueiredo EG, Zabramski JM, Spetzler RF : Long-term clinical and angiographic follow-up of unclippable wrapped intracranial aneurysms. *Neurosurgery* 58 : 434-442; discussion 434-442, 2006
9. Dolenc V : Direct microsurgical repair of intracavernous vascular lesions. *J Neurosurg* 58 : 824-831, 1983
10. Drake CG, Peerless SJ : Giant fusiform intracranial aneurysms : review of 120 patients treated surgically from 1965 to 1992. *J Neurosurg* 87 : 141-162, 1997
11. Drake CG, Peerless SJ, Ferguson GG : Hunterian proximal arterial occlusion for giant aneurysms of the carotid circulation. *J Neurosurg* 81 : 656-665, 1994
12. Fujitsu K, Ishiwata Y, Gondo G, Fujii S, Feng DD : Wrap-clipping with a Dacron mesh silastic sheet. Technical note. *J Neurosurg* 80 : 336-337, 1994
13. Gobin YP, Counord JL, Flaud P, Duffaux J : In vitro study of haemodynamics in a giant saccular aneurysm model : influence of flow dynamics in the parent vessel and effects of coil embolisation. *Neuroradiology* 36 : 530-536, 1994
14. Haque R, Kellner C, Solomon RA : Spontaneous thrombosis of a giant fusiform aneurysm following extracranial-intracranial bypass surgery. *J Neurosurg* 110 : 469-474, 2009

15. Hoh BL, Putman CM, Budzik RF, Carter BS, Ogilvy CS : Combined surgical and endovascular techniques of flow alteration to treat fusiform and complex wide-necked intracranial aneurysms that are unsuitable for clipping or coil embolization. *J Neurosurg* 95 : 24-35, 2001
16. Horowitz MB, Yonas H, Jungreis C, Hung TK : Management of a giant middle cerebral artery fusiform serpentine aneurysm with distal clip application and retrograde thrombolysis : case report and review of the literature. *Surg Neurol* 41 : 221-225, 1994
17. Iplikcioglu AC, Dinc C, Bek S, Bikmaz K : Spontaneous thrombolysis and resorption of a giant fusiform A2 aneurysm. Case illustration. *J Neurosurg* 105 : 788, 2006
18. Isla A, Alvarez F, Roda JM, Muñoz J, Morales C, Garcia Blazquez M : Serpentine aneurysm : regrowth after a superficial temporal artery-middle cerebral artery bypass and internal carotid artery ligation : case report. *Neurosurgery* 34 : 1072-1074, 1994
19. Kalani MY, Zabramski JM, Hu YC, Spetzler RF : Extracranial-intracranial bypass and vessel occlusion for the treatment of unclippable giant middle cerebral artery aneurysms. *Neurosurgery* 72 : 428-435; discussion 435-436, 2013
20. Lawton MT, Hamilton MG, Morcos JJ, Spetzler RF : Revascularization and aneurysm surgery : current techniques, indications, and outcome. *Neurosurgery* 38 : 83-92; discussion 92-94, 1996
21. Lawton MT, Spetzler RF : Surgical strategies for giant intracranial aneurysms. *Neurosurg Clin N Am* 9 : 725-742, 1998
22. Lee KC, Joo JY, Lee KS, Shin YS : Recanalization of completely thrombosed giant aneurysm : case report. *Surg Neurol* 51 : 94-98, 1999
23. Lee SJ, Ahn JS, Kwun BD, Kim CJ : Giant serpentine aneurysm of the middle cerebral artery. *J Korean Neurosurg Soc* 48 : 177-180, 2010
24. Lee SY, Sekhar LN : Treatment of aneurysms by excision or trapping with arterial reimplantation or interpositional grafting. Report of three cases. *J Neurosurg* 85 : 178-185, 1996
25. Mahadevan A, Tagore R, Siddappa NB, Santosh V, Yasha TC, Ranga U, et al. : Giant serpentine aneurysm of vertebrobasilar artery mimicking dolichoectasia--an unusual complication of pediatric AIDS. Report of a case with review of the literature. *Clin Neuropathol* 27 : 37-52, 2008
26. Mai JC, Tariq F, Kim LJ, Sekhar LN : Flow diversion radial artery bypass graft coupled with terminal basilar artery occlusion for the treatment of complex basilar apex aneurysms : operative nuances. *Neurosurgery* 72 (2 Suppl Operative) : ons116-ons126; discussion ons126, 2013
27. Mathis JM, Barr JD, Jungreis CA, Yonas H, Sekhar LN, Vincent D, et al. : Temporary balloon test occlusion of the internal carotid artery : experience in 500 cases. *AJNR Am J Neuroradiol* 16 : 749-754, 1995
28. Miyamoto S, Funaki T, Iihara K, Takahashi JC : Successful obliteration and shrinkage of giant partially thrombosed basilar artery aneurysms through a tailored flow reduction strategy with bypass surgery. *J Neurosurg* 114 : 1028-1036, 2011
29. Nussbaum ES, Madison MT, Goddard JK, Lassig JP, Janjua TM, Nussbaum LA : Remote distal outflow occlusion : a novel treatment option for complex dissecting aneurysms of the posterior inferior cerebellar artery. Report of 3 cases. *J Neurosurg* 111 : 78-83, 2009
30. Quiñones-Hinojosa A, Lawton MT : In situ bypass in the management of complex intracranial aneurysms : technique application in 13 patients. *Neurosurgery* 57 (1 Suppl) : 140-145; discussion 140-145, 2005
31. Sanai N, Zador Z, Lawton MT : Bypass surgery for complex brain aneurysms : an assessment of intracranial-intracranial bypass. *Neurosurgery* 65 : 670-683; discussion 683, 2009
32. Sari A, Kandemir S, Kuzeyli K, Dinc H : Giant serpentine aneurysm with acute spontaneous complete thrombolysis. *AJNR Am J Neuroradiol* 27 : 766-768, 2006
33. Scott RM, Liu HC, Yuan R, Adelman L : Rupture of a previously unruptured giant middle cerebral artery aneurysm after extracranial-intracranial bypass surgery. *Neurosurgery* 10 : 600-603, 1982
34. Shojima M, Morita A, Kimura T, Oshima M, Kin T, Saito N : Computational fluid dynamic simulation of a giant basilar tip aneurysm with eventual rupture after Hunterian ligation. *World Neurosurg* 82 : 535.e5-e9, 2014
35. Steinberg GK, Drake CG, Peerless SJ : Deliberate basilar or vertebral artery occlusion in the treatment of intracranial aneurysms. Immediate results and long-term outcome in 201 patients. *J Neurosurg* 79 : 161-173, 1993
36. Suzuki S, Takahashi T, Ohkuma H, Shimizu T, Fujita S : Management of giant serpentine aneurysms of the middle cerebral artery--review of literature and report of a case successfully treated by STA-MCA anastomosis only. *Acta Neurochir (Wien)* 117 : 23-29, 1992
37. Takahashi JC, Murao K, Iihara K, Nonaka Y, Taki J, Nagata I, et al. : Successful "blind-alley" formation with bypass surgery for a partially thrombosed giant basilar artery tip aneurysm refractory to upper basilar artery obliteration. Case report. *J Neurosurg* 106 : 484-487, 2007
38. Yang K, Ahn JS, Park JC, Kwun do H, Kwun BD, Kim CJ : The efficacy of bypass surgery using a short interposition graft for the treatment of intracranial complex aneurysm. *World Neurosurg* 83 : 197-202, 2015
39. Yasui T, Komiyama M, Iwai Y, Yamanaka K, Matsusaka Y, Morikawa T, et al. : Regrowth and fatal rerupture despite proximal occlusion after coil embolization of a ruptured large basilar bifurcation aneurysm--case report. *Neurol Med Chir (Tokyo)* 44 : 587-590, 2004
40. Yeh H, Tomsick TA : Obliteration of a giant carotid aneurysm after extracranial-to-intracranial bypass surgery : case report. *Surg Neurol* 48 : 473-476, 1997
41. Yoon WK, Jung YJ, Ahn JS, Kwun BD : Successful obliteration of unclippable large and giant middle cerebral artery aneurysms following extracranial-intracranial bypass and distal clip application. *J Korean Neurosurg Soc* 48 : 259-262, 2010