

급성신손상으로 인해 발생한 dabigatran 독성

동국대학교 의과대학 동국대학교 일산병원 내과학교실

문형호·이승은·오동준·조희범·권기환·김윤진·김경수·신성준

Dabigatran Toxicity Secondary to Acute Kidney Injury

Hyoung Ho Moon, M.D., Seung Eun Lee, M.D., Dong Jun Oh, M.D., Hee Bum Jo, M.D., Ki Hwan Kwon, M.D., Yoon Jin Kim, M.D., Kyung Soo Kim, M.D., Sung Joon Shin, M.D.

Department of Internal Medicine, Dongguk University Ilsan Hospital, Dongguk University College of Medicine, Go-yang, Korea

Dabigatran is the first oral direct thrombin inhibitor approved by the US Food and Drug Administration (FDA) for prevention of stroke and systemic embolism in patients with nonvalvular atrial fibrillation. Because dabigatran is excreted mainly by the kidneys, serum levels of dabigatran can be elevated to a supratherapeutic range in patients with renal failure, predisposing to emergent bleeding. We describe the case of a 66-year-old man taking dabigatran 150 mg twice daily for atrial fibrillation and cerebral infarction who presented with hematochezia and disseminated intravascular coagulation. Laboratory evaluation showed a hemoglobin level of 6.3 g/dL, platelets of 138,000/mm³, activated partial thromboplastin time (aPTT) of 10?s, and an international normalized ratio (INR) of 8.17. Colonoscopy showed a bleeding anal fissure. Hemostasis was provided by hemoclips and packed red blood cells and fresh frozen plasma were transfused. Since then, there was no further hematochezia, however, bleeding including oral mucosal bleeding, hematuria, and intravenous site bleeding persisted. At presentation, his serum creatinine was 4.96 mg/dL (baseline creatinine, 0.9 mg/dL). Dabigatran toxicity secondary to acute kidney injury was presumed. Because acute kidney injury of unknown cause was progressing after admission, he was treated with hemodialysis. Fresh frozen plasma transfusion was provided with hemodialysis. At 15 days from admission, there was no further bleeding, and laboratory values, including hemoglobin, partial thromboplastin time, and prothrombin time were normalized. He was discharged without bleeding. After 2 months, he undergoes dialysis three times per week and no recurrence of bleeding has been observed.

Key Words: Dabigatran, Acute kidney injury, Disseminated intravascular coagulation, Hemodialysis

Introduction

Warfarin remains the standard anticoagulant for

책임저자: 신 성 준

경기도 고양시 일산동구 동국로 27 동국대학교 일산병원 내과학교실 Tel: 031) 961-7145, Fax: 031) 961-7153

E-mail: shine@duih.org

투고일: 2014년 7월 3일 1차 심사일: 2014년 7월 4일

게재 승인일: 2014년 8월 7일

ischemic stroke prevention in patients with atrial fibrillation, deep vein thrombosis and pulmonary thromboembolism. Because the anticoagulant effects of warfarin vary from individual to individual, optimizing warfarin dosage in individual patients can be difficult¹⁾. Dabigatran is the first oral direct thrombin inhibitor approved by the US Food and Drug Administration (FDA) for the prevention of stroke and systemic embolism in patients with non-valvular atrial fibrillation²⁾. Because the anticoagulant effects of dabigatran are more predictable than those of warfarin,

dabigatran has begun to replace warfarin. Because dabigatran is excreted mainly via the kidneys, it may accumulate in patients with impaired renal function³⁾. Safety concerns have been raised because there is no effective therapy to reverse dabigatran-induced coagulopathy^{4,5)}. We describe a case of gastrointestinal bleeding and disseminated intravascular coagulation in a patient with supratherapeutic dabigatran concentrations secondary to acute kidney injury.

Case

A 66-year-old man presented to the emergency department with hematochezia. He had been taking dabigatran 150 mg twice daily for atrial fibrillation and cerebral infarction for a year. His past medical history included chronic liver disease, diabetes mellitus, hypertension, and cerebral infarction. Four weeks earlier, his serum creatinine was 0.9 mL/dL, with estimated glomerular filtration rate (eGFR) of 84.1 mL/min.

The patient had a heart rate of 37 beats per minute and blood pressure of 114/50 mmHg. Laboratory evaluation revealed a hemoglobin level of 6.3 g/dL, platelets of 138,000/mm³, activated partial thromboplastin time (aPTT) of 10 s, and an international normalized ratio (INR) of 8.17. A coagulation factor assay showed factor V of 41%, factor X of 48% and factor XI of 3%. A liver function test showed albumin of 1.9 g/dL, total bilirubin of 0.2 mg/dL, aspartate aminotransferase of 20 IU/L, and alanine aminotransferase of 22 IU/L.

Colonoscopy revealed anal fissure bleeding and hemostasis was provided by hemoclips. He was also treated with packed red blood cells and fresh frozen plasma (FFP). Since then, he suffered no further hematochezia. However, other bleeding, from the oral mucosa, urinary tract, and intravenous sites, persisted. Furthermore, laboratory values including hemoglobin, aPTT, and PT, did not recover. At the time of presentation, his blood urea nitrogen was 40.4 mg/dL and serum creatinine was 4.96 mg/dL, with an eGFR of 12.3 mL/min. The patient's bleeding and elevated aPTT and INR were believed to be attributable to dabigatran overdose resulting from

acute kidney injury.

Because an acute kidney injury of unknown cause was progressing after admission, on hospital day 7, hemodialysis was started. Daily hemodialysis was provided and FFP transfusion was continued. At 15 days from admission, no bleeding was observed. Laboratory values, including hemoglobin, aPTT, and INR had normalized, but the acute kidney injury had not resolved. The patient was discharged without bleeding. After 2 month, he dialyzes three times per week and no recurrence of bleeding has been observed.

Discussion

Oral anticoagulation is important for preventing stroke and other systemic thromboembolic diseases in patients with atrial fibrillation. Warfarin has been the 'classical' oral vitamin K antagonist for decades. Its narrow therapeutic index and multiple drug interactions are disadvantages of warfarin. Dabigatran is a novel oral direct thrombin inhibitor approved by the US FDA for stroke prophylaxis in non-valvular atrial fibrillation²⁾.

Dabigatran is absorbed across the gastrointestinal wall by p-glycoprotein and rapidly converted to the active form by esterase. Although the bioavailability of dabigatran is low (6~7%) compared with other factor Xa inhibitors, its plasma concentration reaches a peak level in 1,25~1,5 h, allowing a more rapid onset of action than vitamin K antagonists³⁾. One of the major benefits of dabigatran compared with warfarin is its more predictable pharmacokinetic profile. The absorption is constant and has less individual variability⁶. Thus, patients taking dabigatran do not require frequent drug level monitoring. Furthermore, dabigatran is not metabolized by cytochrome P450 enzymes, so has fewer drug interactions than warfarin³⁾. Because of its rapid onset, bridging with heparin is also not needed.

However, there are still some problems associated with using dabigatran. One major concern is the absence of a clear antidote to reverse its action. Although the bleeding rate associated with dabigatran is not higher than with oral vitamin K antagonist³⁾, once bleeding occurs, it can be life-threatening.

Thus, concerns about the safety of dabigatran have been raised. FFP and prothrombin complex concentrate (PCC) can provide factors for activating thrombin but their role is limited in the bleeding associated with dabigatran, a direct thrombin inhibitor. Otherwise, recombinant factor VIIa (rfVIIa) can be helpful because it promotes thrombin formation directly through the activation of factor X7, In several case reports, the effects of these agents for the reversal of other direct thrombin inhibitors have been conflicting¹⁾. Previous animal studies suggest that PCC may reverse effects of dabigatran, whereas no benefit was observed with rfVIIa8,9). These results do not correspond with a report that PCC did not normalize coagulation assays in healthy volunteers receiving dabigatran¹⁰⁾. It is difficult to interpret the results of these studies as they apply to the practice setting. The results of animal model studies may not correspond to human models, and markers used in studies may not correlate with clinical results.

The risk of bleeding associated with dabigatran increase in patients with renal impairment. More than 80% of absorbed dabigatran is excreted via the kidney so the dabigatran concentration is dependent on renal function. In patients with normal renal function, the half-life of dabigatran is 13 h, but this increases to 18 and 27 h in patients with moderate and severe renal failure, respectively³⁾. Thus, dabigatran is not recommended for patients with severe renal dysfunction, a creatinine clearance of $\langle 30 \text{ mL/min}$. In a most recent report, patients with major bleeding event under dabigatran were older, had a lower creatinine clearance, and took aspirin or non-steroidal anti-inflammatory agents¹¹⁾.

Hemodialysis can be effective in the treatment of dabigatran toxicity by enhancing dabigatran clearance, even in patients with normal kidney function. Two small prospective pharmacokinetic studies have been reported, evaluating the effects of hemodialysis in non-bleeding ESRD patients receiving a single¹²⁾ or three doses of dabigatran¹³⁾. The studies consistently reported that hemodialysis could remove dabigatran. The extraction ratio was 6168% and serum dabigatran concentration was reduced by up to 60% with 4 h of

high-flux hemodialysis¹³⁾. In previous case reports of patients with bleeding related with dabigatran who were treated with hemodialysis, serum level of dabigatran fell dramatically during hemodialysis. The half-life of dabigatran was shorter during hemodialysis than without it. Intermittent hemodialysis was more effective than continuous renal replacement therapy¹⁴⁾, likely because higher attainable blood and dialysate flow rates could be provided during intermittent hemodialysis. The large volume of distribution of dabigatran leads to a rebound effect following hemodialysis¹³⁾, but this may be corrected by prolonging the duration of intermittent dialysis, multiple intermittent dialysis, or continuous renal replacement therapy.

Weitz, et al.¹⁵⁾ proposed an algorithm for management of bleeding episodes in patients treated with dabigatran (Fig. 1). For moderate-to-severe bleeding, the serum creatinine level and creatinine clearance should be measured to estimate the half-life of dabigatran. The aPTT and/or Hemoclot (if available) should also be determined. Diuresis should be maintained and transfusion support is needed. With severe or life-threatening bleeding, FEIBA (Anti-Inhibitor Coagulant Complex), PCC, rfVIIa and hemodialysis should be considered. But these recommendations are based on limited nonclinical data only. Thus, it is difficult to apply this algorithm to clinical setting.

Moderate hepatic failure, Child Pugh Score B or less, has not been shown to significantly affect drug levels¹⁰. However, coagulation factors cannot be supplied sufficiently in patients with chronic liver disease, impairing hemostasis. Our patient received 3~4 unit of FFP every day. Although PT and aPTT did not recover after FFP transfusion, we consider that FFP transfusion had some benefit on coagulopathy with chronic liver disease,

Dabigatran has many advantages including its rapid onset, more predictable drug levels, and fewer drugdrug interactions than warfarin. However, supratherapeutic range drug levels resulting from renal dysfunction may lead to life-threatening bleeding and no effective antidote is available. Physicians should be aware of renal status in patients on dabigatran.

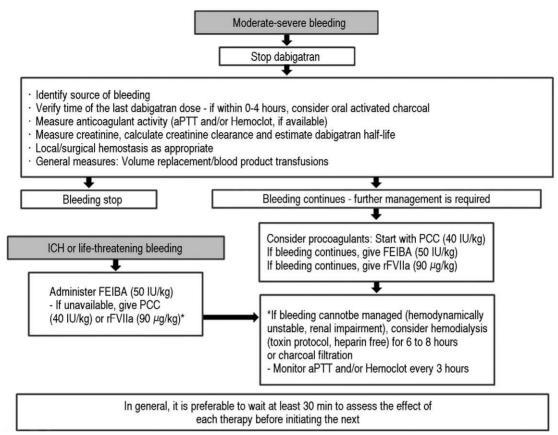

Fig. 1. Proposed algorithm for management of moderate-to-severe bleeding and life-threatening bleeding episodes in patients treated with dabigatran. * Recommendations are based on limited nonclinical data only. FEIBA indicates Factor Eight Inhibitor Bypassing Activity; PCC: prothrombin complex concentrates (nonactivated), rFVIIa: recombinant activated factor VII. Moderate-to-severe bleeding indicates a reduction in hemoglobin ≥ 2 gd/L, transfusion of ≥ 2 U of red cells, or symptomatic bleeding in critical area (ie, intraocular, intracranial, intraspinal, intramuscular with compartment syndrome, retroperitoneal, intraarticular, or pericardial bleeding). Life-threatening bleeding indicates symptomatic intracranial bleed, reduction in hemoglobin ≥ 5 gd/L, transfusion of ≥ 4 U of red cells, hypotension requiring inotropic agents, or bleeding requiring surgical intervention.

Although hemodialysis is effective in removing dabigatran, standard dialysis duration may not remove sufficient amounts of dabigatran. Further study is required to determine the best treatment protocol for dabigatran-related bleeding.

REFERENCES

- Fellows SE, Rosini JM, Curtis JA, Volz EG. Hemorrhagic gastritis with dabigatran in a patient with renal insufficiency. J Emerg Med 2013;44(2):e221-5.
- 2. Hughes B. First oral warfarin alternative approved in the US. Nature Reviews Drug Discovery 2010;9(12):903-6.
- van Ryn J, Stangier J, Haertter S, Liesenfeld K-H, Wienen W, Feuring M, et al. Dabigatran etexilate-a novel, reversible, oral direct thrombin inhibitor: interpretation of coagulation assays and reversal of anticoagulant activity.

- Thromb Haemost 2010;103(6):1116.
- Béné J, Saïd W, Rannou M, Deheul S, Coupe P, Gautier S. Rectal bleeding and hemostatic disorders induced by dabigatran etexilate in 2 elderly patients. Ann Pharmacother 2012;46(6):e14.
- Kernan L, Ito S, Shirazi F, Boesen K. Fatal gastrointestinal hemorrhage after a single dose of dabigatran. Clin Toxicol (Phila) 2012;50(7):571-3.
- Eikelboom JW, Wallentin L, Connolly SJ, Ezekowitz M, Healey JS, Oldgren J, et al. Risk of bleeding with 2 doses of dabigatran compared with warfarin in older and younger patients with atrial fibrillation an analysis of the randomized evaluation of long-term anticoagulant therapy (RE-LY) trial. Circulation 2011;123(21):2363-72.
- Lindahl T, Baghaei F, Fagerberg Blixter I, Gustafsson K, Stigendal L, Sten-Linder M, et al. Effects of the oral, direct thrombin inhibitor dabigatran on five common coagulation assays. Thromb Haemost 2011;105(2):371-8.

대한임상독성학회지 \ 제 12 권 제 2호 2014

- 8. Zhou W, Schwarting S, Illanes S, Liesz A, Middelhoff M, Zorn M, et al. Hemostatic therapy in experimental intracerebral hemorrhage associated with the direct thrombin inhibitor dabigatran. Stroke 2011;42(12):3594-9.
- Elg M, Carlsson S, Gustafsson D. Effect of activated prothrombin complex concentrate or recombinant factor VIIa on the bleeding time and thrombus formation during anticoagulation with a direct thrombin inhibitor. Thromb Res 2001;101(3):145-57.
- Eerenberg ES, Kamphuisen PW, Sijpkens MK, Meijers JC, Buller HR, Levi M. Reversal of rivaroxaban and dabigatran by prothrombin complex concentrate a randomized, placebo-controlled, crossover study in healthy subjects. Circulation 2011;124(14):1573-9.
- 11. Majeed A, Hwang HG, Connolly SJ, Eikelboom JW, Ezekowitz MD, Wallentin L, et al. Management and outcomes of major bleeding during treatment with dabigatran or warfarin. Circulation 2013;128(21):2325-32.
- 12. Stangier J, Rathgen K, Stähle H, Mazur D. Influence of

- renal impairment on the pharmacokinetics and pharmacodynamics of oral dabigatran etexilate. Clin Pharmacokinet 2010;49(4):259-68.
- Khadzhynov D, Wagner F, Formella S, Wiegert E, Moschetti V, Slowinski T, et al. Effective elimination of dabigatran by haemodialysis. A phase I single-centre study in patients with end-stage renal disease. Thromb Haemost 2013;109(4):596-605.
- Singh T, Maw TT, Henry BL, Pastor-Soler NM, Unruh ML, Hallows KR, et al. Extracorporeal therapy for dabigatran removal in the treatment of acute bleeding: a single center experience. Clin J Am Soc Nephrol 2013;8(9):1533-9.
- 15. Weitz JI, Quinlan DJ, Eikelboom JW. Periprocedural management and approach to bleeding in patients taking dabigatran. Circulation 2012;126(20):2428-32.
- 16. Stangier J. Clinical pharmacokinetics and pharmacodynamics of the oral direct thrombin inhibitor dabigatran etexilate. Clin Pharmacokinet 2008;47(5):285-95.