

## Clinical Article

# The Comparative Morphometric Study of the Posterior Cranial Fossa : What Is Effective Approaches to the Treatment of Chiari Malformation Type 1?

Hyung Sik Hwang, M.D.,<sup>1</sup> Jae Gon Moon, M.D.,<sup>2</sup> Chang Hyun Kim, M.D.,<sup>2</sup> Sae-Moon Oh, M.D.,<sup>3</sup> Joon-Ho Song, M.D.,<sup>4</sup> Je Hoon Jeong, M.D.<sup>5</sup>

*Department of Neurosurgery,<sup>1</sup> Dongtan Sacred Heart Hospital, College of Medicine, Hallym University, Hwaseong, Korea*

*Department of Neurosurgery,<sup>2</sup> Kangnam Sacred Heart Hospital, College of Medicine, Hallym University, Seoul, Korea*

*Department of Neurosurgery,<sup>3</sup> Kangdong Sacred Heart Hospital, College of Medicine, Hallym University, Seoul, Korea*

*Department of Neurosurgery,<sup>4</sup> Sacred Heart Hospital, College of Medicine, Hallym University, Anyang, Korea*

*Department of Neurosurgery,<sup>5</sup> Soonchunhyang University Bucheon Hospital, Bucheon, Korea*

**Objective :** The objective of this study was to investigate changes in the posterior cranial fossa in patients with symptomatic Chiari malformation type I (CMI) compared to a control group.

**Methods :** We retrospectively reviewed clinical and radiological data from 12 symptomatic patients with CMI and 24 healthy control subjects. The structures of the brain and skull base were investigated using magnetic resonance imaging.

**Results :** The length of the clivus had significantly decreased in the CMI group than in the control group ( $p=0.000$ ). The angle between the clivus and the McRae line ( $p<0.024$ ), as the angle between the supraocciput and the McRae line ( $p<0.021$ ), and the angle between the tentorium and a line connecting the internal occipital protuberance to the opisthion ( $p<0.009$ ) were significantly larger in the CMI group than in the control group. The mean vertical length of the cerebellar hemisphere ( $p<0.003$ ) and the mean length of the coronal and sagittal superoinferior aspects of the cerebellum ( $p<0.05$ ) were longer in the CMI group than in the control group, while the mean length of the axial anteroposterior aspect of the cerebellum ( $p<0.001$ ) was significantly shorter in the CMI group relative to control subjects.

**Conclusion :** We elucidate the transformation of the posterior cranial fossa into the narrow funnel shape. The sufficient cephalocaudal extension of the craniectomy of the posterior cranial fossa has more decompression effect than other type extension of the craniectomy in CMI patients.

**Key Words :** Type I Arnold-Chiari malformation · Posterior cranial fossa · Decompressive craniectomy · Embryology · Congenital abnormality.

## INTRODUCTION

Chiari malformation type I (CMI) is characterized by caudal displacement of the cerebellar tonsils through the foramen magnum and into the cervical canal<sup>28</sup>. Chronic tonsillar herniation develops in several etiopathogenic conditions such as global cranial construction associated with multiple craniosynostosis, achondroplasia, cranial settling, and cerebellar ptosis associated with hereditary disorders of the connective tissue<sup>23</sup>. Recent studies have shown that chronic cerebellar tonsillar herniation (CTH) occurring in CMI primarily results from a paraxial mesodermal defect that leads to underdevelopment of the

occipital bone and overcrowding of a normally developing hindbrain within a primary, small, and shallow posterior cranial fossa because of an anomaly in the embryological development of the occipital bone<sup>1,19,22,23,25,27,29</sup>. However, the exact pathogenesis of posterior cranial fossa associated with CMI has not yet been clarified.

The main treatment of CMI is to enlarge the foramen magnum and expand the dura by surgical approaches, such as a simple suboccipital craniectomy, craniectomy with C1, C2 laminectomy, duroplasty. However, the most appropriate surgical technique is controversial, because the pathophysiology of CMI is not well known<sup>26</sup>. Therefore, we studied the morphometry of

• Received : February 14, 2013 • Revised : June 26, 2013 • Accepted : November 11, 2013

• Address for reprints : Je Hoon Jeong, M.D.

Department of Neurosurgery, Soonchunhyang University Bucheon Hospital, 170 Jomaru-ro, Wonmi-gu, Bucheon 420-767, Korea  
Tel : +82-32-621-5379, Fax : +82-32-621-5016, E-mail : neuri71@gmail.com

• This is an Open Access article distributed under the terms of the Creative Commons Attribution Non-Commercial License (<http://creativecommons.org/licenses/by-nc/3.0>) which permits unrestricted non-commercial use, distribution, and reproduction in any medium, provided the original work is properly cited.



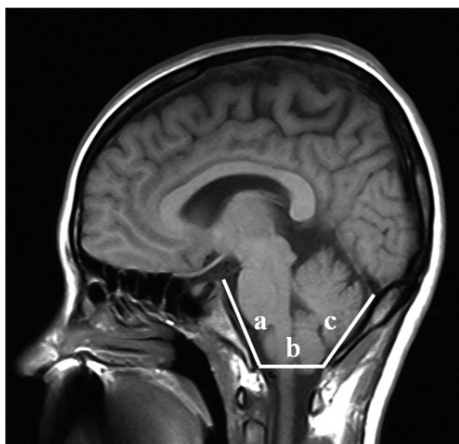

**Fig. 1.** Midsagittal T1-weighted MRI shows the posterior cranial fossa, the brainstem and cerebellum. a : length of clivus, b : the anteroposterior length of the foramen magnum from distance between the basion and opisthion on the McRae line, c : the length of the supraocciput between the internal occipital protuberance and the opisthion.



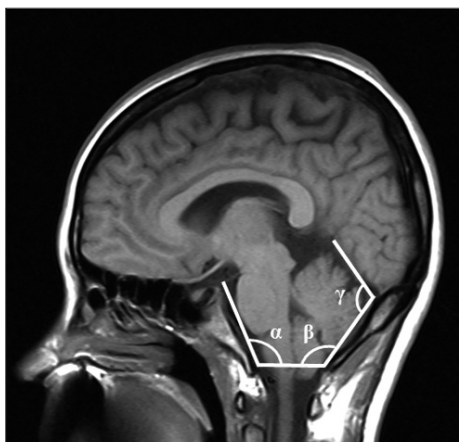

**Fig. 2.** Midsagittal T1-weighted MRI illustrates demonstrating the measurements of three structural angulations. α : angle of clivus, β : angle of the cerebellar tentorium, γ : angle of occipital protuberance.



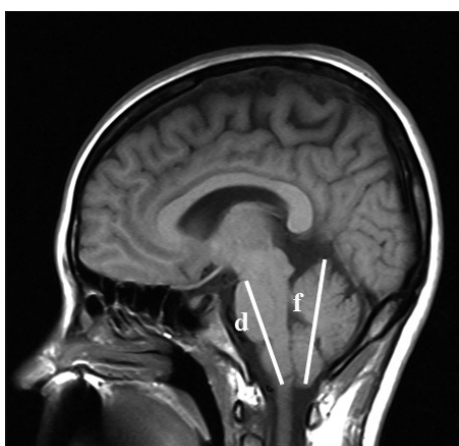

**Fig. 3.** Midsagittal T1-weighted MRI shows the neural structure of the posterior cranial fossa. d : the length of the hindbrain midbrain-pons junction and the medullocervical junction, f : the vertical length of the tentorium with cerebellum .

posterior cranial fossa in patients with symptomatic CMI and clarify what is the most effective, ideal surgical technique based on the morphological changes of CMI patients.

## MATERIAL AND METHODS

### Clinical evaluation

We retrospectively reviewed the clinical and radiological data for 12 symptomatic patients (4 males and 8 females) with CMI and 24 healthy control (10 males and 14 females) subjects. CMI was diagnosed on the basis of confirmation of a CTH of at least 5 mm below the foramen magnum by T1-weighted magnetic resonance imaging (MRI). All subjects of the healthy control group underwent brain MRI, and the MRI findings were normal for all of them.

### Radiological evaluation

The structures of the brain and skull base were investigated by MRI, using an open 1.5-T magnetic resonance (MR) unit (Magnetom Open Viva, Siemens AG, Erlangen, Germany). The following sequences were used for imaging the brain and the base of the skull : 1) a localizer sequence of 3 images, consisting of 1 axial, 1 coronal, and 1 sagittal image in the orthogonal plane [repetition time (TR)/echo time (TE)/flip angle, 40/10/40]; 2) axial T2-weighted MR image (TR/TE, 3000.00 ms/121.00 ms; matrix 256×256; field of view, 170 mm; section thickness, 6 mm); 3) coronal T1-weighted MR image (TR/TE, 400.00 ms/7.70 ms; matrix 256×192; field of view, 90 mm; section thickness, 6 mm); and 4) sagittal T1-weighted MR image (TR/TE, 400.00 ms/7.70 ms; matrix 256×192; field of view, 90 mm; section thickness, 5 mm), with study subjects in the supine position.

For comparative analysis of morphological differences, we estimated the length of the basiocciput, as determined from the distance of the basioccipital synchondrosis to the basion (a in Fig. 1), the length of the foramen magnum, as measured from the basion to the opisthion (b in Fig. 1), and the length of the supraocciput, as measured from the internal occipital protuberance to the opisthion (c in Fig. 1), on the midline sagittal T1-weighted MR image following to the methods described by Noudel et al.<sup>23)</sup> To estimate the steepness of clivus, we measured the angle between the clivus and the McRae line (α in Fig. 2), as well as the angle between the supraocciput and the McRae line (β in Fig. 2). The angle between the tentorium and a line connecting the internal occipital protuberance to the opisthion was measured to estimate the steepness of the cerebellar tentorium (γ in Fig. 2) using the same midline sagittal T1-weighted MR images.

The dimensions of the neural structures were calculated by measuring the length of the brainstem between the midbrain-pons junction and the medullocervical junction, as described by Dagtekin et al.<sup>5)</sup> (d in Fig. 3), and by measuring the vertical length of the cerebellar hemisphere (f in Fig. 3) from the highest to the lowest point. We measured the superoinferior, antero-



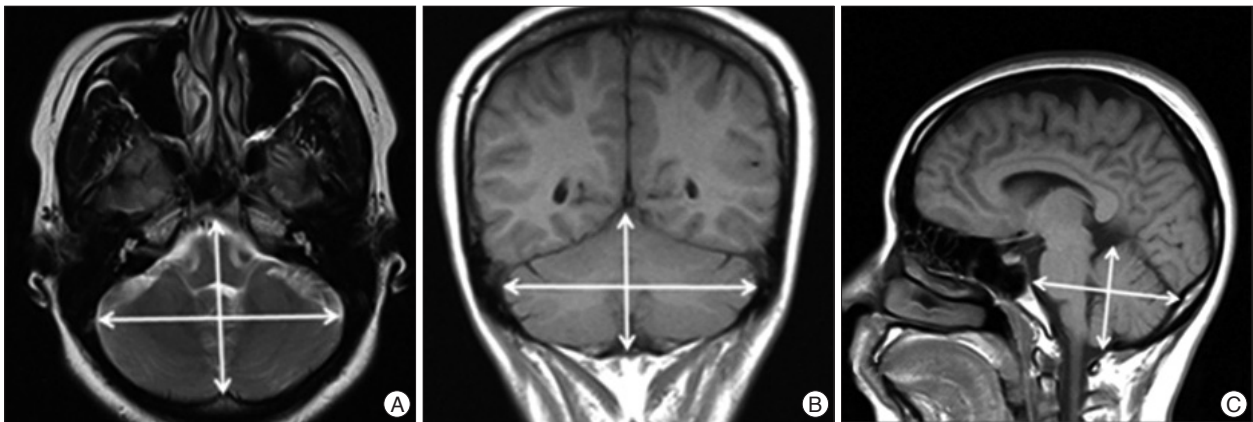

**Fig. 4.** Demonstration of linear measurements for the maximum diameters of posterior fossa on T2-weighted MRI. (A) Anteroposterior length and bi-cerebellar length of cerebellum on axial view, (B) supero-inferior length and bi-cerebellar diameter of cerebellum on coronal view, (C) supero-inferior length and anteroposterior length of cerebellum on sagittal view.

posterior, and right-to-left maximum distance of the posterior cranial fossa on axial, coronal, and sagittal midline T2-weighted MR images (Fig. 4).

### Statistical evaluation

Statistical analysis was performed using SPSS software for Windows (version 12, SPSS, Inc., Chicago, IL, USA). The values of all morphometric parameters were compared between the CMI group and the control group using the Mann-Whitney U-test. Statistical significance was assessed for  $p < 0.05$ .

## RESULTS

The mean age of patients with CMI was 40.9 years (range 5-68 years, median 28 years), and that of control subjects was 38.8 years (range 6-69 years, median 38.5 years). The main symptoms of patients included sensory changes (7 patients, 58.3%), posterior neck pain (6 patients, 50%), autonomic symptoms (5 patients, 41.7%), and motor weakness (4 patients, 33.3%) (Table 1). For management of patients with CMI, craniectomy with duroplasty (10 patients, 83.4%), craniectomy only (1 patient, 8.3%), or shunts (1 patient, 8.3%) were performed.

We found that the length of the clivus had significantly decreased in the CMI group (22.81 mm) compared to the control group (39.84 mm) ( $p = 0.000$ ). The mean anteroposterior length of foramen magnum in CMI group (24.78 mm) was shorter than that in the control group (29.54 mm) ( $p > 0.05$ ). The mean length of supraocciput in CMI group (34.29 mm) was shorter than that in the control group (40.18 mm) ( $p > 0.05$ ) (Table 2).

The mean angle of clivus was significant larger in the CMI group (125.42 degree) than that in the control group (117.42 degree) ( $p = 0.024$ ). The mean angle of occipital protuberance was significant larger in the CMI group (130.91 degree) than that in the control group (123.08 degree) ( $p = 0.021$ ). The mean tentorial angle was significant larger in the CMI group (116.83 degree) than that in the control group (103.78 degree) ( $p = 0.009$ ) (Table 3).

The mean length of brainstem in CMI group (52.99 mm) was

**Table 1.** Summary of CMI patients

Case	Sex	Age	Symptom			
			Pain	Sensory Sx	Autonomic Sx	Motor weakness
1	M	5	(-)	(-)	(+)	(-)
2	F	24	(+)	(+)	(-)	(-)
3	M	32	(+)	(-)	(-)	(-)
4	F	36	(+)	(-)	(-)	(+)
5	M	37	(+)	(+)	(-)	(-)
6	F	37	(+)	(-)	(-)	(-)
7	F	45	(-)	(-)	(+)	(-)
8	F	48	(-)	(+)	(+)	(+)
9	F	48	(+)	(+)	(+)	(+)
10	M	53	(+)	(+)	(-)	(+)
11	F	68	(-)	(+)	(+)	(-)

Sx : symptom, (+) : positive, (-) : negative, CMI : Chiari malformation type I

longer than that in the control group (51.18 mm) ( $p > 0.05$ ). The mean vertical length of cerebellar hemisphere in CMI group (58.50 mm) was longer than that in the control group (53.89 mm) ( $p = 0.003$ ) (Table 2).

The mean length of axial antero-posterior aspect in cerebellum was significant shorter in the CMI group (32.01 mm) than that in the control group (50.30 mm) ( $p = 0.001$ ). The mean length of coronal supero-inferior aspect in cerebellum was significant longer in the CMI group (58.02 mm) than that in the control group (52.30 mm) ( $p = 0.036$ ). The mean length of sagittal supero-inferior aspect in cerebellum was significant longer in the CMI group (61.51 mm) than that in the control group (53.89 mm) ( $p = 0.003$ ) (Table 4).

## DISCUSSION

CMI is a congenital disorder involving chronic caudal CTH into the cervical canal, and it is often associated with syringomyelia<sup>28</sup>. CMI is also known as adult-type Chiari malformation, chronic tonsillar herniation, or hindbrain herniation; CMI

usually presents after the second or third decade of life<sup>22</sup>. In 50-76% of patients, the malformation is associated with hydromyelic cavitation of the spinal cord and medulla oblongata<sup>6</sup>. In this study, most patients with CMI were in their third or fourth decade of life, and some patients had syrinx.

In many previous reports, CMI is often related to anomalies of the base of skull, such as basilar invagination, and is less frequently associated with brain abnormalities other than CTH<sup>22</sup>. CTH is encountered in various etiopathogenic conditions such as global cranial constriction associated with multiple craniosynostosis, acromegaly, achondroplasia, downward traction of the spinal cord associated with tethered cord syndrome, cranial settling and cerebellar ptosis associated with hereditary disorders of the connective tissue, elevated intracranial pressure from

the hydrocephalus and space-occupying lesions, intraspinal hypotension with CSF leakage, and lumboperitoneal shunting<sup>23</sup>. In our study, all patients presented CTH, however, they had normal brain structures without any other congenital malformations.

From an embryological perspective, the foramen magnum consists of cells of 2 different origins. One is the chondrocranium that constitutes the bones at the base of the cranium by endochondral ossification and the other constitutes the parachordal cartilage around the cranial end of the notochord. They fuse into the cartilaginous mass that is derived from the sclerotomal regions of the occipital somites. These cartilaginous masses grow extensively around the cranial end of the spinal cord and contribute to the base of the occipital bone. Finally, these masses

form the boundaries of the foramen magnum<sup>5</sup>. After birth, growth of the cranial base continues at the sphenoccipital synchondrosis until adolescence.

CMI is an accepted result of paraxial mesodermal defect of the parachordal plate or premature stenosis of the sphenoccipital synchondrosis<sup>23,27</sup>. We agree with this proposed theory, and the results of this study showed similarities to previously reported articles (Table 5). Furthermore, we propose that premature stenosis of the sphenoccipital synchondrosis causes premature closure of the sphenoccipital synchondrosis, similar to craniosynostosis of the calvaria. The shape of the posterior cranial fossa eventually changes into a narrow funnel shape, reflecting the slab-sided and narrow posterior cranial fossa, such as inverted oxycephaly of coronal suture craniosynostosis (Fig. 5). We analyzed many morphological parameters of the posterior skull base and elucidated the transformation into the narrow funnel shape of the posterior cranial fossa.

**Table 2.** Comparisons in the mean values of the posterior cranial fossa between CMI patients and control group

Parameter (Number of patients)	CMI (12)	Control (24)	p value
Length of clivus (mm)	22.81	39.84	0
Length of foramen magnum (mm)	24.78	29.54	0.001
Length of supraocciput (mm)	34.29	40.18	0.321
Length of hindbrain (mm)	52.99	51.18	0.169
Length of cerebellar hemisphere (mm)	58.50	53.89	0.003

**Table 3.** Comparisons in the mean values of of three structural angulations between CMI patients and control group

Parameter (number of patients)	CMI (12)	Control (24)	p value
α : Angle of Clivus (°)	125.42	117.42	0.024
β : Angle of Occipital protuberance (°)	130.91	123.08	0.021
γ : Angle of Tentorium (°)	116.83	103.78	0.009

**Table 4.** Comparisons in the mean values of the maxium diameters of posterior fossa between CMI patients and control group

Parameter (number of patients)	CMI (12)	Control (24)	p value
Axial cerebellar bi-cerebellar diameter (mm)	86.93	98.83	0.277
Axial cerebellar anteroposterior diameter (mm)	32.01	50.30	0.001
Sagittal cerebellar anteroposterior diameter (mm)	35.62	49.21	0.098
Sagittal cerebellar supero-inferior diameter (mm)	61.51	53.89	0.003
Coronal cerebellar bi-cerebellar diameter (mm)	103.29	100.36	0.264
Coronal cerebellar supero-inferior diameter (mm)	58.02	52.30	0.036

**Table 5.** Literature review of morphometric studies of the posterior cranial fossa<sup>23</sup>

Author & year	Radiographic studies	Clivus or basiocciput	SO	PCF area	PCF volume	Tentorial angle	Neural structure
Nishikawa et al., 1997	MRI	↓ (for CMI+BI)	↓	-	↓NS	↑	normal
Mihorat et al., 1999	MRI	↓	↓	-	↓	↑	normal
Karagöz et al., 2002	MRI	↓	-	↓	-	↑	-
Aydin et al., 2005	MRI	↓	↓NS	-	-	-	-
Sekula et al., 2005*	MRI	↓	↓NS	-	-	↑	normal
Noudel et al, 2009	MRI	↓	↓NS	-	-	↑NS	normal
Our study	MRI	↓	↓NS	↓NS	-	↑	normal

Black arrows (↓ or ↑) indicate decreasing or increasing changes in a parameter between patients with CMI and controls. \*Chiari malformation type 0. BI : basilar impression, NS : not significant, SO : supraocciput





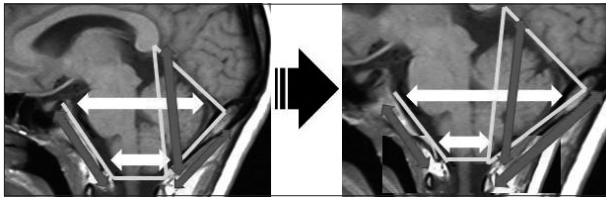

**Fig. 5.** Schematic illustration of the changes of the posterior cranial fossa in the Chiari malformation type I (CMI) patients.

For more than one-hundred years, various modalities have been employed to manage CMI decompression. Some authors suggested performing only a simple suboccipital craniectomy with C1 or C1, C2 laminectomy<sup>15,21</sup>. Others recommend enlargement of the dura of the posterior fossa in addition to the craniectomy<sup>2-4,7-14,16-18,20,21</sup>. Shindou et al.<sup>26</sup> performed foramen magnum decompression with extreme lateral rim resection, followed by dural enlargement was revealed to be the most effective treatment for CMI whether associated with syringomyelia or not. Bilateral resection of the tonsil has been advocated by some surgeons in order to achieve an optimal decompression of the cervico-occipital junction<sup>3,8,11,24,30</sup>. Our study revealed that posterior cranial fossa transformed to narrow funnel shape. The posterior cranial fossa has a sigmoid sinus as a bilateral limitation and there are no smaller change of the bilateral diameter of the posterior cranial fossa in CMI group. Moreover, anterior-posterior diameter of the foramen magnum showed smaller change in CMI group than control group. For the effective posterior cranial fossa decompression, the sufficient cephalocaudal extension of the craniectomy of the posterior cranial fossa in patients with symptomatic CMI is important.

## CONCLUSION

The parameters evaluated in this study suggest an underdeveloped occipital bone in patients with CMI compared with the normally developed hindbrain. We also elucidated the transformation of the posterior cranial fossa into the narrow funnel shape. The sufficient cephalocaudal extension of the craniectomy of the posterior cranial fossa has more decompression effect than other type extension of the craniectomy in CMI patients.

### • Acknowledgements

This work was supported by the Soonchunhyang University Research Fund and Hallym University Medical Center research fund.

### References

- Aydin S, Hanimoglu H, Tanriverdi T, Yentur E, Kaynar MY : Chiari type I malformations in adults : a morphometric analysis of the posterior cranial fossa. *Surg Neurol* 64 : 237-241; discussion 241, 2005
- Bindal AK, Dunsker SB, Tew JM Jr : Chiari I malformation: classification and management. *Neurosurgery* 37 : 1069-1074, 1995
- Blagodatsky MD, Larionov SN, Alexandrov YA, Velm AI : Surgical treatment of Chiari I malformation with or without syringomyelia. *Acta Neurochir (Wien)* 141 : 963-968, 1999
- Cristante L, Westphal M, Herrmann HD : Cranio-cervical decompression for Chiari I malformation. A retrospective evaluation of functional outcome with particular attention to the motor deficits. *Acta Neurochir (Wien)* 130 : 94-100, 1994
- Dagtekin A, Avci E, Kara E, Uzmannel D, Dagtekin O, Koseoglu A, et al. : Posterior cranial fossa morphometry in symptomatic adult Chiari I malformation patients: comparative clinical and anatomical study. *Clin Neurol Neurosurg* 113 : 399-403, 2011
- Dyste GN, Menezes AH, VanGilder JC : Symptomatic Chiari malformations. An analysis of presentation, management, and long-term outcome. *J Neurosurg* 71 : 159-168, 1989
- Ergun R, Akdemir G, Gezici AR, Tezel K, Beskonakli E, Ergungor F, et al. : Surgical management of syringomyelia-Chiari complex. *Eur Spine J* 9 : 553-557, 2000
- Fischer EG : Posterior fossa decompression for Chiari I deformity, including resection of the cerebellar tonsils. *Childs Nerv Syst* 11 : 625-629, 1995
- Fujii K, Natori Y, Nakagaki H, Fukui M : Management of syringomyelia associated with Chiari malformation : comparative study of syrinx size and symptoms by magnetic resonance imaging. *Surg Neurol* 36 : 281-285, 1991
- Gambardella G, Caruso G, Caffo M, Germanò A, La Rosa G, Tomasello F : Transverse microincisions of the outer layer of the dura mater combined with foramen magnum decompression as treatment for syringomyelia with Chiari I malformation. *Acta Neurochir (Wien)* 140 : 134-139, 1998
- Guyotat J, Bret P, Jouanneau E, Ricci AC, Lapras C : Syringomyelia associated with type I Chiari malformation. A 21-year retrospective study on 75 cases treated by foramen magnum decompression with a special emphasis on the value of tonsils resection. *Acta Neurochir (Wien)* 140 : 745-754, 1998
- Heiss JD, Patronas N, DeVroom HL, Shawker T, Ennis R, Kammerer W, et al. : Elucidating the pathophysiology of syringomyelia. *J Neurosurg* 91 : 553-562, 1999
- Hida K, Iwasaki Y, Koyanagi I, Sawamura Y, Abe H : Surgical indication and results of foramen magnum decompression versus syringosubarachnoid shunting for syringomyelia associated with Chiari I malformation. *Neurosurgery* 37 : 673-678; discussion 678-679, 1995
- Isu T, Sasaki H, Takamura H, Kobayashi N : Foramen magnum decompression with removal of the outer layer of the dura as treatment for syringomyelia occurring with Chiari I malformation. *Neurosurgery* 33 : 844-849; discussion 849-850, 1993
- James HE, Brant A : Treatment of the Chiari malformation with bone decompression without durotomy in children and young adults. *Childs Nerv Syst* 18 : 202-206, 2002
- Klekamp J, Batzdorf U, Samii M, Bothe HW : The surgical treatment of Chiari I malformation. *Acta Neurochir (Wien)* 138 : 788-801, 1996
- McGirt MJ, Nimjee SM, Floyd J, Bulsara KR, George TM : Correlation of cerebrospinal fluid flow dynamics and headache in Chiari I malformation. *Neurosurgery* 56 : 716-721; discussion 716-721, 2005
- McGirt MJ, Nimjee SM, Fuchs HE, George TM : Relationship of cine phase-contrast magnetic resonance imaging with outcome after decompression for Chiari I malformations. *Neurosurgery* 59 : 140-146; discussion 140-146, 2006
- Menezes AH : Craniocervical developmental anatomy and its implications. *Childs Nerv Syst* 24 : 1109-1122, 2008
- Milhorat TH, Bolognese PA : Tailored operative technique for Chiari type I malformation using intraoperative color Doppler ultrasonography. *Neurosurgery* 53 : 899-905; discussion 905-906, 2003
- Munshi I, Frim D, Stine-Reyes R, Weir BK, Hekmatpanah J, Brown F : Effects of posterior fossa decompression with and without duraplasty on Chiari malformation-associated hydromyelia. *Neurosurgery* 46 :

- 1384-1389; discussion 1389-1390, 2000
22. Nishikawa M, Sakamoto H, Hakuba A, Nakanishi N, Inoue Y : Pathogenesis of Chiari malformation: a morphometric study of the posterior cranial fossa. *J Neurosurg* 86 : 40-47, 1997
  23. Noudel R, Jovenin N, Eap C, Scherpereel B, Pierot L, Rousseaux P : Incidence of basioccipital hypoplasia in Chiari malformation type I : comparative morphometric study of the posterior cranial fossa. Clinical article. *J Neurosurg* 111 : 1046-1052, 2009
  24. Raftopoulos C, Sanchez A, Matos C, Balériaux D, Bank WO, Brotchi J : Hydrosyringomyelia-Chiari I complex. Prospective evaluation of a modified foramen magnum decompression procedure: preliminary results. *Surg Neurol* 39 : 163-169, 1993
  25. Sekula RF Jr, Jannetta PJ, Casey KF, Marchan EM, Sekula LK, McCrady CS : Dimensions of the posterior fossa in patients symptomatic for Chiari I malformation but without cerebellar tonsillar descent. *Cerebrospinal Fluid Res* 2 : 11, 2005
  26. Sindou M, Chávez-Machuca J, Hashish H : Cranio-cervical decompression for Chiari type I-malformation, adding extreme lateral foramen magnum opening and expansile duroplasty with arachnoid preservation. Technique and long-term functional results in 44 consecutive adult cases -- comparison with literature data. *Acta Neurochir (Wien)* 144 : 1005-1019, 2002
  27. Trigylidas T, Baronia B, Vassilyadi M, Ventureyra EC : Posterior fossa dimension and volume estimates in pediatric patients with Chiari I malformations. *Childs Nerv Syst* 24 : 329-336, 2008
  28. Tsara V, Serasli E, Kimiskidis V, Papagianopoulos S, Katsaridis V, Fylaktakis M, et al. : Acute respiratory failure and sleep-disordered breathing in Arnold-Chiari malformation. *Clin Neurol Neurosurg* 107 : 521-524, 2005
  29. Vega A, Quintana F, Berciano J : Basichondrocranium anomalies in adult Chiari type I malformation : a morphometric study. *J Neurol Sci* 99 : 137-145, 1990
  30. Williams B : Surgical treatment of syringobulbia. *Neurosurg Clin N Am* 4 : 553-571, 1993