

Endobronchial Metastases from Extrathoracic Malignancies: Recent 10 Years' Experience in a Single University Hospital

Jung-Hyun Kim, M.D., Daniel Min, M.D., Sang-Hee Song, M.D., Ji-Hyun Lee, M.D., Hye-Cheol Jeong, M.D., Eun-Kyung Kim, M.D.

Department of Internal Medicine, Bundang CHA Medical Center, CHA University College of Medicine, Seongnam, Korea

Background: Although the lung is a common site of metastasis, endobronchial metastases (EBM) from extrathoracic malignancies are rare. Previous studies were retrospective reviews of the cases from each single institute, and the last one was performed between 1992 and 2002. We evaluated the characteristics of patients with EBM who had been diagnosed in recent 10 years in our hospital.

Methods: We retrospectively reviewed 1,275 patients who had undergone diagnostic bronchoscopic procedures between 2001 and 2011. An EBM was defined as bronchoscopically notable lesion, which was histopathologically identical to the primary tumor.

Results: A total of 18 cases of EBM were identified. The mean age was 53 years, and 12 cases of the 18 patients were female. The most common primary malignancies were colorectal cancer and breast cancer (4 cases each), followed by cervix cancer (3 cases) and renal cell carcinoma (2 cases). Cough was the most common symptom. The most common radiologic finding was atelectasis, which was identified in 27.7% of the cases. The median interval from the diagnosis of primary malignancy to the diagnosis of EBM was 14 months (range, 0–112 months). The median survival time from the diagnosis of EBM was 10 months (range, 1–39 months).

Conclusion: EBM from extrathoracic malignancies were rare. Colorectal cancer and breast cancer were common as primary malignancies. Fiberoptic bronchoscopy should be performed in all patients, who are suspected of having EBM. If atypical clinical and pathological features are present, appropriate diagnostic studies should be undertaken.

Key Words: Bronchi; Neoplasm Metastasis; Neoplasms

Introduction

Although the lung is a common site for metastases from various extrapulmonary malignancies, endotracheal or endobronchial metastases (EBM) are rare. The frequency of EBM varies according to the definition (range, 2–28%)^{1,2}. Rosenblatt et al.¹ reported that the incidence of EBM was as high as 50% in their postmortem

examination of pulmonary metastatic disease. Braman and Whitcomb² reviewed the autopsies of patients who had died with solid tumors and reported that the incidence of EBM was as low as 2%. They counted only grossly notable endobronchial lesions. Various tumors have been associated with EBM. Treatment and management should be planned, according to the histology of the primary tumor, anatomic location, evidence of other metastasis, and the performance status of the patient. We have identified 13 studies in the literature that reviewed the prevalence and characteristics of EBM²⁻¹⁴. Because of low incidence of the EBM, as well as the different characteristics of each institute and the difference in time decades, the results vary from study to study. Since the last study¹⁴, which was performed between 1992 and 2002, there was no further study published in the literature. Therefore, we evaluated the

Address for correspondence: **Eun-Kyung Kim, M.D.**

Department of Internal Medicine, CHA Bundang Medical Center, CHA University College of Medicine, 59 Yatap-ro, Bundang-gu, Seongnam 463-712, Korea

Phone: 82-31-780-5205, Fax: 82-31-780-6143

E-mail: imekkim@cha.ac.kr

Received: Jan. 7, 2013

Revised: Feb. 22, 2013

Accepted: Mar. 18, 2013

© It is identical to the Creative Commons Attribution Non-Commercial License (<http://creativecommons.org/licenses/by-nc/3.0/>).

clinical, radiographic and bronchoscopic aspects of patients with EBM, who had been diagnosed in recent 10 years in our hospital. We reviewed the literature and compared our cases with the previously reported series.

Materials and Methods

Between Jan 1, 2001 and Dec 31, 2011, we retrospectively reviewed the patients who had undergone diagnostic procedures using fiberoptic bronchoscopy at Bundang CHA Medical Center (Seongnam, Korea). In the study period, a total of 1,271 biopsy procedures were performed using fiberoptic bronchoscopy. The procedures were diagnostic in 641 cases. Among them, 438 cases of malignancies were identified. An EBM was defined as bronchoscopically notable lesion, which was histopathologically identical to the primary tumor. Slides and reports of biopsy of the primary tumor and endobronchial biopsy material were compared to confirm the diagnosis of EBM. We investigated the estro-

gen/progesterone receptor status if the primary malignancy was breast cancer, and the human papillomavirus (HPV)-DNA pattern in case of uterine cervix cancer. If the histological differentiation of the endobronchial tissue is still unclear, we compared the immunohistochemical staining, HPV-DNA pattern for cervix cancer, or estrogen/progesterone receptor status for breast cancer. Data regarding the patients' clinical characteristics, symptoms, radiographic and bronchoscopic findings were evaluated.

Results

A total of eighteen patients were identified as having EBM from extrapulmonary malignancies. Among them, twelve patients were women (66.7%). The range of age was from 34 to 79 years with the median age of 53 years. The primary malignancies were 4 breast cancers, 4 colorectal cancers, 3 uterine cervix cancers, 2 renal cell carcinomas, 1 esophageal cancer, 1 cholangiocar-

Table 1. Patients characteristics

Patient No.	Sex	Age (yr)	Primary site	Stage*	Time interval (mo) [†]	Symptoms	Treatment	Survival (mo)
1	F	53	Breast	III	13	D, C, S	CT	3
2	F	45	Colon	II	23	N	OP	18
3	M	53	Renal	IV	0	H	OP	39
4	M	33	Rectum	IV	0	C	CT	Unknown
5	F	79	Cervix	II	29	D, C, S	NT	Unknown
6	M	58	Esophagus	I	32	C, S	NT	1
7	M	57	Renal	II	7	H	IT	37
8	F	59	Uterus endometrium	I	20	D	CT	20
9	F	63	Common bile duct	IV	0	C, S	NT	Unknown
10	F	44	Cervix	II	19	N	OP, CT	10
11	M	56	Skin (melanoma)	IV	0	C	NT	Unknown
12	F	65	Breast	I	112	C	CT	Unknown
13	F	79	Stomach	IV	0	D	NT	Unknown
14	M	59	Rectum	III	14	D	OP	3
15	F	43	Colon	IV	0	D	CT	6
16	F	34	Breast	II	34	C, S	CT	Unknown
17	F	42	Breast	III	39	C, S	CT	12
18	F	46	Cervix	II	15	C, P	RT	2

*TNM stage at initial diagnosis of primary malignancy. [†]Time interval from initial diagnosis to endobronchial metastasis. F: female; M: male; D: dyspnea; C: cough; S: sputum; N: no symptom; H: hemoptysis; P: pain; CT: chemotherapy; OP: operation; NT: no treatment; IT: immunotherapy; RT: radiotherapy.

Table 2. Radiologic findings

Chest X-ray findings	No. (%)	CT findings	No. (%)
Atelectasis	5 (27,8)	Mass or nodules	10 (55,6)
Diffuse infiltration	4 (22,2)	Increased peribronchial densities	8 (44,4)
Solitary nodule	3 (16,7)	Bronchial obstruction	5 (27,8)
Consolidation	2 (11,1)	Consolidation	4 (22,2)
Multiple nodules	2 (11,1)	Hilar lymphadenopathy	2 (11,1)
Pleural effusion	1 (5,6)	Pleural effusion	2 (11,1)
No abnormalities	2 (11,1)		

CT: computed tomography.

Table 3. Location of lesions

	Location	No. of cases
Right bronchus	Right main bronchus	0
	Right upper lobar bronchus	1
	Segmental bronchus	4
	Right middle lobar bronchus	2
	Segmental bronchus	1
	Right lower lobar bronchus	2
	Segmental bronchus	2
	Right main and right lower lobe segmental	1
	Total (%)	13 (72,2)
Left bronchus	Left main bronchus	1
	Left upper lobar bronchus	1
	Left lower lobar bronchus	0
	Segmental bronchus	3
	Total (%)	5 (27,8)

cinoma, 1 melanoma, 1 uterine endometrial cancer, and 1 advanced gastric cancer. Table 1 shows clinical characteristics of the patients.

Cough was the most frequent symptom (10 patients, 55.6%), followed by dyspnea (6 patients, 33.3%), purulent sputum (6 patients, 33.3%), and hemoptysis (2 patients, 11.1%).

The most frequent chest radiographic findings were obstructive atelectasis (5 cases) and diffuse infiltration (4 cases), followed by solitary nodule (3 cases), consolidation (2 cases), and multiple nodules (2 cases). In two cases, chest radiograph showed no abnormalities at all. The computed tomography scan of the chest was performed on all of the patients. It revealed lung mass or nodules (10 cases), increased peribronchial densities (8 cases), bronchial obstruction (5 cases), and con-

solidations (4 cases) (Table 2).

On bronchoscopic examination, all of the cases showed single lesion, except one case. The lesions were located in the segmental bronchus (10 cases), lobar bronchus (6 cases), and main bronchus (1 case). In one case, the lesions were found in multiple locations (right main bronchus and right lower lobe basal segmental bronchus) (Table 3).

The median time from the diagnosis of the primary malignancy to the diagnosis of EBM was 14,5 months (range, 0–112 months). Six patients were found to have EBM at the initial evaluation. The median time from the diagnosis of EBM to death or following loss was 3 months (range, 1–39 months). When we excluded the patients who were not followed after diagnosis, the median survival time was 10 months (range, 1–39 months)

Table 4. Survival times according to primary sites

Primary site	No. of patients	Median survival (mo, range)
Colorectal cancer	4	6 (3-18)
Breast cancer	4	7.5 (3-12)
Cervix cancer	3	6 (2-10)
Renal cell carcinoma	2	38 (37-39)
Esophageal cancer	1	1
Common bile duct cancer	1	Unknown
Skin cancer (melanoma)	1	Unknown
Uterine endometrial cancer	1	20
Advanced gastric cancer	1	Unknown
Total	18	10 (1-39)

(Table 4).

Discussion

Excluding sporadic case reports of EBM, we have identified 13 single-institute studies that systematically reviewed EBM from extrapulmonary malignancies²⁻¹⁴ (Table 5). Among them, we could not acquire patient data of the study performed in Taiwan¹⁰, although we had tried to contact the authors. When we put all the available data together, there were a total of 219 pa-

Table 5. Summary of previous studies

Author	Year	Nation	Study period	No. of patients	Time interval (mo)	Most common primary sites (No.)	Median survival (mo, range)
Braman and Whitcomb ²	1975	US	1968-1971	5	36 (median)	No dominant primary site	Unavailable
Fitzgerald ³	1977	US	1954-1972	17	58.5	Breast (6) Sarcoma (3)	10 (2-58)
Baumgartner and Mark ⁴	1980	US	1974-1979	8	60 (median)	Breast (4) Colorectal (2)	13 (8-150)
Shepherd ⁵	1982	UK	1969-1979	25	36 (median)	Colorectal (5) Cervix (5) Breast (5)	11 (2-120)
Bourke et al. ⁶	1989	UK	Unavailable	10	48 (median)	Breast (6) Kidney (2)	Unavailable
Lee et al. ⁷	1992	Korea	1985-1992	17	40.6 (mean)	Breast (4) Cervix (3) Thyroid (2)	8.5
Heitmiller et al. ⁸	1993	US	1971-1993	23	59.9 (mean)	Breast (12) Kidney (4) Colorectal (3)	12.5 (mean)
Salud et al. ⁹	1996	Spain	Mid 1980s to 1996	32	50.4 (median)	Breast (20) Colorectal (3) Melanoma (2)	7
Wang et al. ¹⁰	1999	Taiwan	Unavailable	40	Unavailable	Head and neck (16)	12 (6-18)
Katsimbri et al. ¹¹	2000	Greece	1990-2000	8	34 (9-106.5)	Kidney (3) Colorectal (2)	9 (1.5-42)
Kiryu et al. ¹²	2001	Japan	1990-2001	16	65.3 (mean)	Colorectal (6) Breast (3)	15.5 (mean)
Kim et al. ¹³	2002	Korea	1991-2001	27	43.8 (mean)	Colorectal (7) Uterus (4) Breast (3) Stomach (3)	10 (3-49)
Akoglu et al. ¹⁴	2005	Turkey	1992-2002	15	32.8 (mean)	Colorectal (3) Breast (3) Kidney (2)	18 (4-84)
Present study	2012	Korea	2001-2011	18	14 (0-112)	Colorectal (4) Breast (4) Cervix (3)	10 (1-39)

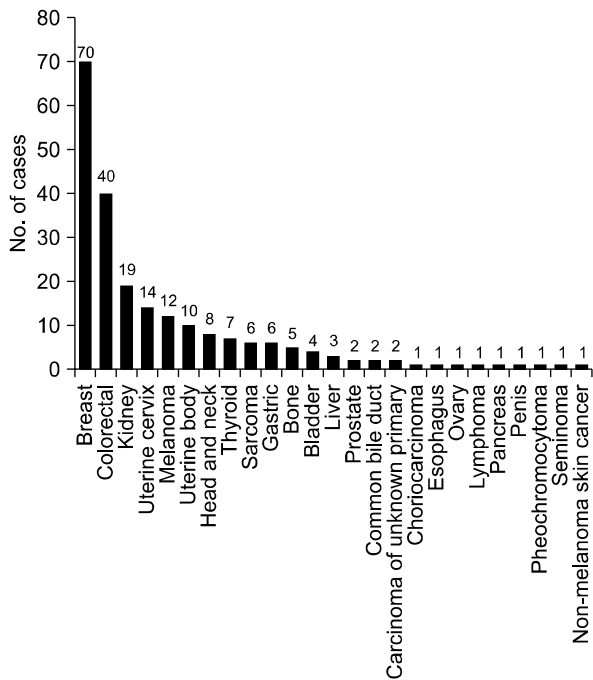

Figure 1. Primary malignancies from the results of previous studies including ours.

tients and the most common primary malignancy was breast cancer, followed by colorectal cancer and renal cell carcinoma (Figure 1). Because the cancer incidence is different over decades, we divided the studies into two time periods, according to the publication year; before and after 2000.

When we analyzed the studies published before 2000, the most common primary malignancy was breast cancer, followed by colorectal cancer, renal cell carcinoma, and uterine cervix cancer. There were six cases of thyroid cancer, while there was only one case of gastric cancer (Figure 2). However, in the studies published after 2000, the most common primary cancer was colorectal cancer, followed by breast cancer, renal cell carcinoma, and uterine body cancer. There were five cases of gastric cancer, while there was only one case of thyroid cancer (Figure 3).

The international trends of increasing incidence of colorectal cancer may explain the change in the proportion of colorectal cancer, between the two study periods^{15,16}. However, we should pay attention to the difference in the ethnic background of each study. Among

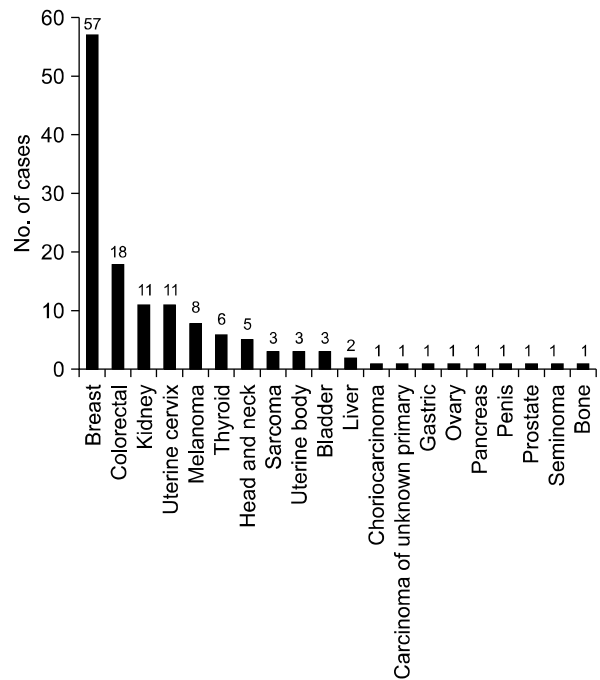

Figure 2. Primary malignancies from the results of previous studies that were published before 2000.

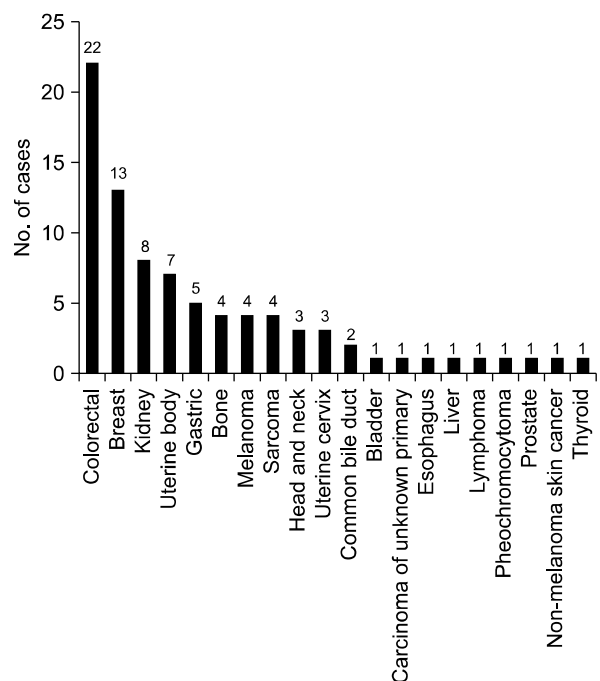

Figure 3. Primary malignancies from the results of previous studies that were published after 2000 including ours.

the eight studies published before 2000, except Taiwan study, four studies (53 patients, 39%) were performed in the United States, three studies (67 patients, 49%) were performed in Europe and one study (17 patients, 12%) was performed in East Asia. In contrast, among the five studies published after 2000, three studies (61 patients, 73%) were performed in East Asia, one study (15 patients, 18%) was performed in Turkey, and one study (8 patients, 9%) was performed in Greece. In the United States, the incidence of colorectal cancer is decreasing, while the international incidence of colorectal cancer is increasing¹⁵, and there is no study performed in the United States among the later studies. Therefore, these studies cannot be generalized to other parts of the world, which have different ethnic backgrounds. Also, the difference in the ethnic background can explain the increased proportion of gastric cancer, which is more prevalent in East Asia¹⁶, in the later studies.

The incidence of breast cancer is high in Western and Northern Europe, Australia, and North America; and low in Asia¹⁶. According to the Statistics Korea (http://www.kosis.kr/abroad/abroad_01List.jsp), the incidence of breast cancer in Korea is rising, however, the incidence of colorectal cancer is rising faster than that of breast cancer¹⁷. These trends can explain the change of proportion of breast cancer and colorectal cancer in the three Korean studies (including current one)^{7,13}. However, the data about the incidence of cancer in Korea can't explain why gastric cancer is not the most common primary malignancy in the Korean studies. Perhaps gastric cancer can be assumed to have lower potential of metastasis to the trachea or bronchus than colorectal cancer or breast cancer. Although there has been a substantial improvement in the understanding of tumor metastasis, it is still unclear why each cancer type has different metastatic potential and metastatic sites. The anatomical relationship of the lymph-vascular systems, tumor-induced angiogenesis or lymphangiogenesis, and different chemokines may explain the discrepancies between the cancer prevalence and endobronchial metastasis^{18,19}.

The mean time from the initial diagnosis of primary malignancy to the diagnosis of endobronchial metastasis

varies from 32.8 months¹⁴ to 65.3 months¹² in other studies. In this study, the median time interval of 14.5 months is relatively shorter than that of the previous reports. However, in six patients, the EBM were found at the time of the initial diagnosis of primary malignancies. When we exclude these six patients, the median time interval was 21.5 months, which is similar to the previous studies.

Among the six patients who were diagnosed primary malignancies and EBM at the same time, two patients were considered to have primary bronchogenic carcinoma at first. However, the result of immunohistochemical staining showed unusual patterns as a primary bronchogenic carcinoma, and further diagnostic work-up revealed extrapulmonary malignancies: renal cell carcinoma and cholangiocarcinoma. In most of the cases, we could make the diagnoses of EBM by comparing the histologic and immunostaining patterns. In one case, the diagnosis of EBM was made after surgical resection of the primary cancer and pulmonary metastasectomy. In three cases of breast cancers, estrogen/progesterone receptor status further helped the diagnoses. Two cases of EBM from uterine cervix cancer were further confirmed by HPV-DNA analysis.

Management of EBM should be based on the histology of the primary tumor, anatomic location of EBM, other metastatic sites, and the performance status of the patients. In our series, 8 patients were treated with chemotherapy agents. If there was no other metastatic lesion and the primary lesion was expected to be controllable, surgical resection was performed (in 4 patients). The median survival of the patients who underwent surgical resection was 14 months (range, 3–39 months). Among them, one patient (cervix cancer) died from disease progression 10 months after surgical resection. A patient with colon cancer died from pneumonia 3 months after surgical resection. Other two patients (colon cancer and renal cell carcinoma) showed fairly long-term survival of 18 and 39 months, respectively. However, we could not analyze the benefit of surgical resection because the patient number was too small. Interventional bronchoscopy, such as neodymium dop-

ed-yttrium aluminum garnet (Nd-Yag) laser debulking or intraluminal radiotherapy can be used for palliation of symptoms²⁰⁻²³. The median survival from the diagnosis of EBM was 10 months in our study, and this is also similar to the survival data of the previous studies (range, 7–18 months)^{9,14}. The reason why renal cell carcinoma showed relatively long term survival compared to the other cancers in our study is unclear. Generally, the survival is dependent to a great degree on biologic behavior of the particular tumor and its responsiveness to the treatments. EBM is generally a manifestation of far advanced disease state. Therefore, survival after the diagnosis of EBM is poor.

In about 72% of the cases, the lesions were found in the right bronchial tree in our study. Lee et al.⁷ reported 56% of EBM were found in the right bronchial tree. Heitmiller et al.⁸ also reported 54%, Salud et al.⁹ reported 56%, Kiryu et al.¹² reported 80%, Kim et al.¹³ reported 70%, and Akoglu et al.¹⁴ reported 56.5% of the lesions were found in the right bronchus. It is unclear why endobronchial metastasis is more frequently found in the right bronchial tree.

Cough was the most common symptom in our series (10 cases, 56%), followed by dyspnea (6 cases, 33%) and sputum (6 cases, 33%). Although there were some variations, cough and dyspnea were the most common symptoms in other studies^{8,9,12-14}. Radiologic findings of this study were also similar to the results of the previous studies.

In conclusion, EBM from extrathoracic malignancies were rare. Reviewing a total of 18 cases of EBM of extrathoracic malignancies, we found colorectal cancer and breast cancer were the most common primary malignancies, followed by uterine cervix cancer. The cases we have reported are similar to those found in the previous studies, regarding their symptoms, radiological findings, and clinical outcomes. Fiberoptic bronchoscopy should be performed in all patients with extrapulmonary tumor, who are suspected to have endobronchial metastasis to differentiate it from the primary lung cancer. If atypical clinical features are present or atypical cell type is discovered by bronchoscopy, appro-

priate diagnostic studies should be undertaken.

References

1. Rosenblatt MB, Lisa JR, Trinidad S. Pitfalls in the clinical histologic diagnosis of bronchogenic carcinoma. *Dis Chest* 1966;49:396-404.
2. Braman SS, Whitcomb ME. Endobronchial metastasis. *Arch Intern Med* 1975;135:543-7.
3. Fitzgerald RH Jr. Endobronchial metastases. *South Med J* 1977;70:440-1.
4. Baumgartner WA, Mark JB. Metastatic malignancies from distant sites to the tracheobronchial tree. *J Thorac Cardiovasc Surg* 1980;79:499-503.
5. Shepherd MP. Endobronchial metastatic disease. *Thorax* 1982;37:362-5.
6. Bourke SJ, Henderson AF, Stevenson RD, Banham SW. Endobronchial metastases simulating primary carcinoma of the lung. *Respir Med* 1989;83:151-2.
7. Lee HL, Kwak SM, Chang JH, Kim SK, Kim SK, Lee WY, et al. Endobronchial metastasis of extrapulmonary malignancies. *Korean J Intern Med* 1992;43:806-13.
8. Heitmiller RF, Marasco WJ, Hruban RH, Marsh BR. Endobronchial metastasis. *J Thorac Cardiovasc Surg* 1993;106:537-42.
9. Salud A, Porcel JM, Roviroso A, Bellmunt J. Endobronchial metastatic disease: analysis of 32 cases. *J Surg Oncol* 1996;62:249-52.
10. Wang YH, Wong SL, Lai YF, Lin AS, Chang HW. Endobronchial metastatic disease. *Changcheng Yi Xue Za Zhi* 1999;22:240-5.
11. Katsimbri PP, Bamias AT, Froudarakis ME, Peponis IA, Constantopoulos SH, Pavlidis NA. Endobronchial metastases secondary to solid tumors: report of eight cases and review of the literature. *Lung Cancer* 2000;28:163-70.
12. Kiryu T, Hoshi H, Matsui E, Iwata H, Kokubo M, Shimokawa K, et al. Endotracheal/endobronchial metastases: clinicopathologic study with special reference to developmental modes. *Chest* 2001;119:768-75.
13. Kim DH, Park MS, Chung JH, Cheong JH, Kim SK, Chang J, et al. Endobronchial metastasis of extrapulmonary malignancies. *Tuberc Respir Dis* 2002;53:285-93.
14. Akoglu S, Ucan ES, Celik G, Sener G, Sevinc C, Kilinc O, et al. Endobronchial metastases from extrathoracic malignancies. *Clin Exp Metastasis* 2005;22:587-91.
15. Center MM, Jemal A, Ward E. International trends in colorectal cancer incidence rates. *Cancer Epidemiol*

- Biomarkers Prev 2009;18:1688-94.
16. Jemal A, Bray F, Center MM, Ferlay J, Ward E, Forman D. Global cancer statistics. *CA Cancer J Clin* 2011;61:69-90.
 17. Statistics Korea [Internet]. Daejeon: Korean Statistical Information Service; c1999-2009 [cited 2012 Sep 12]. Available from: http://www.kosis.kr/abroad/abroad_01List.jsp.
 18. Sleeman JP, Thiele W. Tumor metastasis and the lymphatic vasculature. *Int J Cancer* 2009;125:2747-56.
 19. Sleeman JP, Cady B, Pantel K. The connectivity of lymphogenous and hematogenous tumor cell dissemination: biological insights and clinical implications. *Clin Exp Metastasis* 2012;29:737-46.
 20. Carlin BW, Harrell JH 2nd, Olson LK, Moser KM. Endobronchial metastases due to colorectal carcinoma. *Chest* 1989;96:1110-4.
 21. Pisch J, Villamena PC, Harvey JC, Rosenblatt E, Mishra S, Beattie EJ. High dose-rate endobronchial irradiation in malignant airway obstruction. *Chest* 1993;104:721-5.
 22. Quantrill SJ, Burt PA, Barber PV, Stout R. Treatment of endobronchial metastases with intraluminal radiotherapy. *Respir Med* 2000;94:369-72.
 23. Solomonov A, Rosenblatt E, Ben-Izhak O, Goralnik L, Yigla M. High-dose-rate endobronchial brachytherapy in endobronchial metastatic malignant chondroid syringoma. *Respiration* 2001;68:406-10.