Pathogenicity of viral hemorrhagic septicemia virus (VHSV) isolated from olive flounder *Paralichthys olivaceus* to masu salmon *Oncorhynchus masou*

Wi-Sik Kim, Jeong-Ho Kim*, Toyohiko Nishizawa**, and Myung-Joo Oh**†

The Fisheries Science Institute, Chonnam National University, Yeosu 556-901, Korea

*Departmen of Marine Bioscience, Gangneung-Wonju National University, Gangneung 210-702, Korea

**Department of Aqualife Medicine, Chonnam National University, Yeosu 550-749, Korea

The pathogenicity of viral hemorrhagic septicemia virus (VHSV) from olive flounder *Paralichthys olivaceus* was investigated with masu salmon *Oncorhynchus masou* fry. The cumulative mortality of fish challenged with FYeosu05 isolate at 10^{6.5} TCID₅₀/fish was 60%. No mortality was observed in fish challenged with the isolates at 10^{5.5} TCID₅₀/fish and in mock-challenged fish. The affected fish showed darkening of the body, expanded abdomen, pale gills and enlarged spleen. VHSV from 10^{6.3} to 10^{7.8} TCID₅₀/g-tissue was re-isolated from the dead fish. These results suggest that the VHSV from olive flounder is pathogenic to masu salmon fry, although with low virulence.

Key words : Viral hemorrhagic septicemia virus, Masu salmon, Pathogenicity

Viral hemorrhagic septicaemia (VHS) is an infectious disease causing extensive losses in rainbow trout *Oncorhynchus mykiss* farms in European countries (Wolf, 1988; Smail, 1999). Viral hemorrhagic septicaemia virus (VHSV), the causative agent of VHS, was not reported outside Europe until 1988, when it was isolated for the first time in North America from returning Chinook salmon *O. tshawytscha* and coho salmon *O. kisutch* (Brunson *et al.*, 1989; Hopper, 1989). Thereafter, it was reported from various marine fishes in European countries and North America (Schlotfeldt *et al.*, 1991; Meyers and Winton, 1995; Mortensen *et al.*, 1999; Hedrick *et al.*, 2003). In Far East Asia, VHSV was first isolated from free-living olive flounder *Paralichthys olivaceus*

Tel and Fax: +82-61-659-7173 E-mail: ohmj@chonnam.ac.kr in 1999 (Takano *et al.*, 2000). Since then, VHSV-infection with severe mortality has occurred frequently at olive flounder farms in Korea and Japan (Isshiki *et al.*, 2001; Kim *et al.*, 2009) and VHSV has isolated from several wild marine fish species obtained on both Korean and Japanese coasts (Watanabe *et al.*, 2002; Kim *et al.*, 2011a).

VHSV is a member of the genus *Novirhabdovirus* from the family *Rhabdoviridae* (Trdo *et al.*, 2005), and classified into four genotypes I-IV (Benmansour *et al.*, 1997; Stone *et al.*, 1997; Nishizawa *et al.*, 2002; Einer-Jensen *et al.*, 2004; Elsayed *et al.*, 2006; Gagné *et al.*, 2007; Kim *et al.*, 2011a). The Asian isolates (Korean and Japanese isolates) are classified into the genotype IVa, together with North American isolates, but are distinguishable from North American isolates by phylogenetic analyses based on the nucleotide sequences of

[†]Corresponding author: Myung-Joo Oh

viral genomes. Thus, VHSV in Far Eastern Asia could be an indigenous virus in Korean and Japanese coastal area, but have not been introduced from North America.

So far, VHSV has not been isolated and/or detected from salmonids including rainbow trout in Korea, and mariculture for rainbow trout and masu salmon *O. masou* has been initiated on the Korean coast near olive flounder farms. Although it was previously reported that Asian VHSV isolates from olive flounder were pathogenic to rainbow trout fry (Kim *et al.*, 2011b), pathogenicity of VHSV to masu salmon is remained unclear. Thus, in the present study, the pathogenicity of VHSV from olive flounder was validated using masu slamon.

Materials and Methods

Masu salmon eyed eggs were obtained from a culture farm in Gangwon Province, Korea, where there has been no history of fish virus diseases, so far. After hatching, the fish were reared up to around 1 g of body weight (0.74-1.58 g) using tap water at a wet laboratory of the Fisheries Science Institute, Chonnam National University. Prior to the experimental infection, ten fish were inspected for the presence of fish viruses by culture isolation using fathead minnow (FHM) cells and chinook salmon embryo (CHSE-214) cells.

The VHSV isolate used in this study was FYeosu05, which was isolated from moribund juveniles of olive flounder involved in a VHS epidemic at Yeosu, Korea in 2005 (Kim *et al.*, 2009). VHSV was cultured at 15 °C using FHM cells maintained in Leibovitz L-15 medium (Gibco) containing 10% (V/V) fetal bovine serum (FBS, Gibco), 150 IU/mL of penicillin G, and 100 μ g/mL of

streptomycin.

A total of 60 masu salmon were reared in three aquaria with 200 L (n=20) at 11-13.5 °C without water flowing. After being anaesthetized with AQUI-S[®] (New Zealand Ltd.), 20 fish each were intraperitoneally injected with VHSV FYeosu05 at $10^{6.5}$ and $10^{5.5}$ TCID₅₀/50 µl/fish. As a control, 20 fish were injected with 50 µl/fish of Hanks' balanced salt solution (HBSS, Gibco). Clinical signs and mortalities of the fish were monitored everyday.

Dead fish in each group and five fish in the control were submitted for titration of VHSV using FHM cells. Briefly, the pooled internal organs including the spleen, kidney, gills, and heart were aseptically collected and homogenized with 9 or 19 volumes of HBSS. After centrifugation (3,000×g, 20 min, 4°C), the supernatant was filtered through a 0.45 μ m membrane filter to submit for titration. The titration of viral infectivity was performed using 96-well microplates seeded with FHM cells. After 14 days of culture, the appearance of cytopathic effects (CPE) was evaluated to determine the 50% tissue culture infectious dose (TCID₅₀).

Results and Discussion

The time-dependent mortality rates of the infected fish are shown in Fig. 1. The fish challenged with FYeosu05 at 10^{6.5} TCID₅₀/fish began to die on the 4th day of challenge, and cumulative mortalities reached 60%. In contrast, no mortality was observed in fish challenged with FYeosu05 at 10^{5.5} TCID₅₀/fish and in mock-challenged fish. The dead and affected fish showed darkening of the body, expanded abdomen, pale

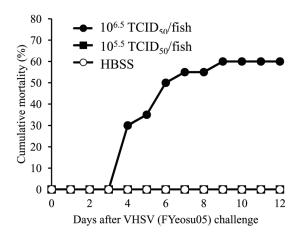

Fig. 1. Cumulative mortality of masu salmon fry experimentally infected by intraperitoneal infection with FYeosu05 isolate from olive flounder.

gills, and enlarged spleen, as well as occasional hemorrhaging in the lateral musculature (Fig. 2). These clinical signs were quite similar to those of rainbow trout affected with VHS (Yasutake, 1970, 1975; Wolf, 1988), but were consistent with those of rainbow trout infected with VHSV from olive flounder (Kim et al., 2011b). VHSV was recovered from all of the dead fish, and virus from $10^{6.3}$ to $10^{7.8}$ TCID₅₀/g-tissue was re-isolated from the dead fish (Table 1). No virus was detected in the control fish. These results suggest that the VHSV from olive flounder is pathogenic to masu salmon fry, although no mortality was observed in the fish injected with a dose of 10^{5.5} TCID₅₀/fish. These results were consistent with those of rainbow trout infected with VHSV from olive flounder (Kim et al., 2011b). It was reported that rainbow trout isolates of VHSV exhibited high virulence against rainbow trout by challenge with 10⁵ TCID₅₀/fish (Skall et al., 2004), suggesting that the virulence of the present VHSV isolate from olive flounder seems to be lower than the virulence of isolates from rainbow trout.



Fig. 2. Diseased masu salmon with pale gills (PG) and enlarged spleen (ES). Scale bar=1 cm.

Table 1. Virus isolaiton from dead maso salmon by VHSV infection

Dead fish	Virus titer (TCID ₅₀ /g)
1	7.8
2	7.6
3	7.55
4	7.35
5	7.3
6	7.3
7	7.05
8	6.85
9	6.55
10	6.35
11	6.3
12	6.3

Based on the present results, it is concluded that VHSV from olive flounder is pathogenic to masu salmon fry, although with low virulence.

Acknowledgments

This research was supported by Basic Research Program through the National Research Foundation of Korea (NRF) funded by the Ministry of Education, Science and Technology (2009-0087136).

References

Benmansour, A., Basurco, B., Monnier, A.F., Vende, P., Winton, J.R. and de Kinkelin, P.: Sequence variation of the glycoprotein gene identifies three distinct lineages within field isolates of viral haemorrhagic septicaemia virus, a fish rhabdovirus. J. Gen. Virol., 78: 2837-2846, 1997.

- Brunson, R., True, K. and Yancey, J.: VHS virus isolated at Makah National Fish Hatchery. Am. Fish Soc. Newsl., 17: 3-4, 1989.
- Einer-Jensen, K., Ahrens, P., Forsberg, R. and Lorenzen, N.: Evolution of the fish rhabdovirus viral haemorrhagic septicaemia virus. J. Gen. Virol., 85: 1167-1179, 2004.
- Elsayed, E., Faisal, M., Thomas, M., Whelan, G., Batts, W. and Winton, J.: Isolation of viral haemorrhagic septicaemia virus from muskellunge, *Esox masquinongy* (Mitchill), in Lake St Clair, Michigan, USA reveals a new sublineage of the North American genotype. J. Fish Dis., 29: 611-619, 2006.
- Gagné, N., MacKinnon, A.M., Boston, L., Souter, B., Cook-Versloot, M., Griffiths, S. and Olivier, G.: Isolation of viral haemorrhagic septicaemia virus from mummichog, stickleback, striped bass and brown trout in eastern Canada. J. Fish Dis., 30: 213-223, 2007.
- Hedrick, R.P., Batts, W.N., Yun, S., Traxler, G.S., Kaufman, J. and Winton, J.R.: Host and geographic range extensions of the North American strain of viral hemorrhagic septicemia virus. Dis. Aquat. Org., 55: 211-220, 2003.
- Hopper, K.: The isolation of VHSV from Chinook salmon at Glenwood Springs, Orcas Island, Washington. Am. Fish Soc. Newsletter, 17: 1, 1989.
- Isshiki, T., Nishizawa, T., Kobayashi, T., Nagano, T. and Miyazaki, T.: An outbreak of VHSV (viral hemorrhagic septicemia virus) infection in farmed Japan-

ese flounder *Paralichthys olivaceus* in Japan. Dis. Aquat. Org., 47: 87-99, 2001.

- Kim, W.S., Jung, S.J., Kim, J.O., Kim, D.W., Kim, J.H. and Oh, M.J.: Genetic positioning of Korean viral hemorrhagic septicemia virus (VHSV) from cultured and wild marine fishes. J. Fish Pathol., 24: 1-9, 2011a.
- Kim, W.S., Kim, S.R., Kim, D.W., Kim, J.O., Park, M.A., Kitamura, S.I., Kim, H.Y., Kim, D.H., Han, H.J., Jung, S.J. and Oh, M.J.: An outbreak of VHSV (viral hemorrhagic septicaemia virus) infection in farmed olive flounder *Paralichthys olivaceus* in Korea. Aquaculture, 296: 165-168, 2009.
- Kim, W.S., Nishizawa, T., Kim, J.H., Suebsing, R., Jung, S.J. and Oh, M.J.: Korean and Japanese isolates of viral hemorrhagic septicemia virus from olive flounder are pathogenic to rainbow trout fry. Fish Pathol., 46: 112-115, 2011b.
- Meyers, T.R. and Winton, J.R.: Viral hemorrhagic septicemia virus in North America. Annu. Rev. Fish Dis., 5: 3-24, 1995.
- Mortensen, H.F., Heuer, O.E., Lorenzen, N., Otte, L. and Olesen, N.J.: Isolation of viral haemorrhagic septicaemia virus (VHSV) from wild marine fishspecies in the Baltic Sea, Kattegat, Skagerrak and the North Sea. Virus Res., 63: 95-106, 1999.
- Nishizawa, T., Iida, H., Takano, R., Isshiki, T., Nakajima, K. and Muroga, K.: Genetic relatedness among Japanese, American and European isolates of viral hemorrhagic septicemia virus (VHSV) based on partial G and P genes. Dis. Aquat. Org., 48: 143-148, 2002.
- Schlotfeldt, H.J., Ahne, W., Jørgensen, P.E.V. and Glende, W.: Occurrence of viral haemorrhagic septicaemia in turbot (*Scophthalmus maximus*) - a natural out-

break. Bull. Eur. Assoc. Fish Pathol., 11: 105-107, 1991.

- Skall H.F., Slierendrecht W.J., King J.A. and Olesen N.J.: Experimental infection of rainbow trout Oncorhynchus mykiss with viral haemorrhagic septicaemia virus isolates from European marine and farmed fishes. Dis. Aquat. Org. 58: 99-110, 2004.
- Smail, S.A.: Viral haemorrhagic septicaemia. In Woo, P.T.K. and et Bruno, D.W., editors. Fish diseases and disorders, Vol. 3: Viral, bacterial and fungal infections. CAB International, New York, USA. pp.123-146, 1999.
- Stone, D.M., Way, K. and Dixon, P.F.: Nucleotide sequence of the glycoprotein gene of viral haemorrhagic septicaemia (VHS) viruses from different geographic areas: a link between VHS in farmed fish species and viruses isolated from North Sea cod (*Gadus morhua* L.). J. Gen. Virol., 78: 1319-1326, 1997.
- Takano, R., Nishizawa, T., Arimoto, M. and Muroga, K.: Isolation of viral haemorrhagic septicaemia virus (VHSV) from wild Japanese flounder, *Paralichthys olivaceus*. Bull. Eur. Assoc. Fish Pathol., 20: 186-192, 2000.
- Trdo, N., Benmansour, A., Calisher, C., Dietzgen, R.G., Fang, R.X., Jackson, A.O., Kurath, G., Nadin-Davis, S., Tesh, R.B. and Walker, P.J.: Family *Rhabdoviridae*. In Fauquet, C.M., Mayo, M.A., Maniloff, J., Dessel-

berger, U. and Ball, L.A., editors. Virus taxonomy: Eighth report of the international committee on taxonomy of viruses. Elsevier/Academic Press, London, United Kingdom. pp. 623-644, 2005.

- Watanabe, L., Pakingking, R.J., Iida, H., Nishizawa, T., Iida, Y., Arimoto, M. and Muroga, K.: Isolation of aquabirnavirus and viral hemorrhagic septicemia virus (VHSV) from wild marine fishes. Fish Pathol., 37: 189-191, 2002.
- Wolf, K.: Viral hemorrhagic septicemia. In Wolf, K., editor. Fish viruses and fish viral diseases. Cornell University Press, Ithaca, New York, USA. pp. 217-249, 1988.
- Yasutake, W.T.: Comparative histopathology of epizootic salmonid virus diseases. In: Snieszko, S.F. (ed) A symposium on diseases of fishes and shellfishes. American Fisheries Society, Washington DC, pp. 341-350, 1970.
- Yasutake, W.T.: Fish viral diseases: clinical, histopathological, and comparative aspects. In: Ribelin, W.E., Migaki, G. (eds) The pathology of fishes. The University of Wisconsin Press, Madison, pp. 247-271, 1975.

Manuscript Received : June 12, 2012 Revised : July 27, 2012 Accepted : July 28, 2012