

Imported Intraocular Gnathostomiasis with Subretinal Tracks Confirmed by Western Blot Assay

Ji Ho Yang¹, Moosang Kim², Eung Suk Kim³, Byoung-Kuk Na⁴, Seung-Young Yu¹ and Hyung-Woo Kwak^{1,*}

¹Department of Ophthalmology, Kyung Hee University Hospital, Seoul 130-872, Korea; ²Department of Ophthalmology, Inje University Seoul Paik Hospital, Seoul 100-032, Korea; ³Department of Ophthalmology, Eulji University Hospital, Daejeon 302-799, Korea; ⁴Department of Parasitology and Institute of Health Sciences, Gyeongsang National University School of Medicine, Jinju 660-751, Korea

Abstract: We report a case of intraocular gnathostomiasis diagnosed by western blot assay in a patient with subretinal tracks. A 15-year-old male patient complained of blurred vision in the right eye, lasting for 2 weeks. Eight months earlier, he had traveled to Vietnam for 1 week and ate raw wild boar meat and lobster. His best-corrected visual acuity was 20/20 in both eyes and anterior chamber examination revealed no abnormalities. Fundus examination showed subretinal tracks in the right eye. Fluorescein angiography and indocyanine green angiography showed linear hyperfluorescence of the subretinal lesion observed on fundus in the right eye. Ultrasound examination revealed no abnormalities. Blood tests indicated mild eosinophilia (7.5%), and there was no abnormality found by systemic examinations. Two years later, the patient visited our department again for ophthalmologic evaluation. Visual acuity remained 20/20 in both eyes and the subretinal tracks in the right eye had not changed since the previous examination. Serologic examination was performed to provide a more accurate diagnosis, and the patient's serum reacted strongly to the *Gnathostoma nipponicum* antigen by western blot assay, which led to a diagnosis of intraocular gnathostomiasis. This is the first reported case of intraocular gnathostomiasis with subretinal tracks confirmed serologically using western blot in Korea.

Key words: *Gnathostoma*, intraocular gnathostomiasis, subretinal tracks, western blot assay

INTRODUCTION

Gnathostomiasis is a parasitic zoonosis that rarely occurs in humans [1]. Thirteen species of *Gnathostoma* have been reported to date, of which 5 species such as *Gnathostoma spinigerum*, *G. nipponicum*, *G. hispidum*, *G. doloresi*, and *G. binucleatum* infect humans [2]. Humans become incidental hosts by ingesting raw fish or meat infected by the third-stage larvae and the larvae migrate through the internal organs and skin [3,4]. The mechanisms for clinical manifestations of human gnathostomiasis include mechanical damage of the host tissues caused by migration of the parasitic larvae and host responses to *Gnathostoma* toxins resembling those of protease, hyaluronidase, acetylcholine, and hemolysin [5]. Skin infection manifested by local pain and migratory swelling in the skin and subcutane-

ous tissues is the most common form of human gnathostomiasis. Of the forms of visceral gnathostomiasis, lethal meningitis is the commonest, but intraocular infection can rarely occur, even many years after the initial infection [6]. Ocular gnathostomiasis has been reported to involve the eyelid, conjunctiva, cornea, anterior chamber, and vitreous cavity. Only 24 cases of ophthalmic gnathostomiasis have been reported to date; 14 cases in the anterior segment, 6 cases in the posterior segment, and 4 cases in the orbital tissues and eyelid. Among these, subretinal tracks in the posterior segment were reported in 1 case [7].

Identification of the larvae is required for a definite diagnosis of human gnathostomiasis, but it is difficult to find the larvae. Therefore, diagnosis depends largely on clinical manifestations and history of potential ingestion of a host infected with the larvae. Recently, serologic tests, such as western blot assay, became available for diagnosis [8]. Here, we report a case of intraocular gnathostomiasis diagnosed with western blot assay in a patient with subretinal tracks observed on fundus examinations, although no larvae were found.

•Received 24 October 2011, revised 6 December 2011, accepted 9 December 2011.
*Corresponding author (hwkwak@khu.ac.kr)

CASE RECORD

A 15-year-old male patient complained of blurred vision in the right eye, which started 2 weeks earlier. He had traveled to Vietnam 8 months ago and ate raw wild boar meat and lobster during his 1-week stay there. The best-corrected visual acuity was 20/20 in both eyes. He was orthophoric with a full range of ocular movements and the pupil light reflex was normal in both eyes. Slit lamp examination revealed no abnormalities,

but fundus examination revealed irregular linear lesions in the entire fundus of the right eye and no abnormalities in the left eye. Ultrasonography and electroretinography revealed no abnormalities. Fluorescein angiography identified a linear hyperfluorescence in the lesion and indocyanine green angiography revealed engorgement of some choroidal vessels and linear hyperfluorescence in the same lesion (Fig. 1).

The patient had normal consciousness and no abnormal neurologic findings. Eosinophils were mildly elevated at 7.5%

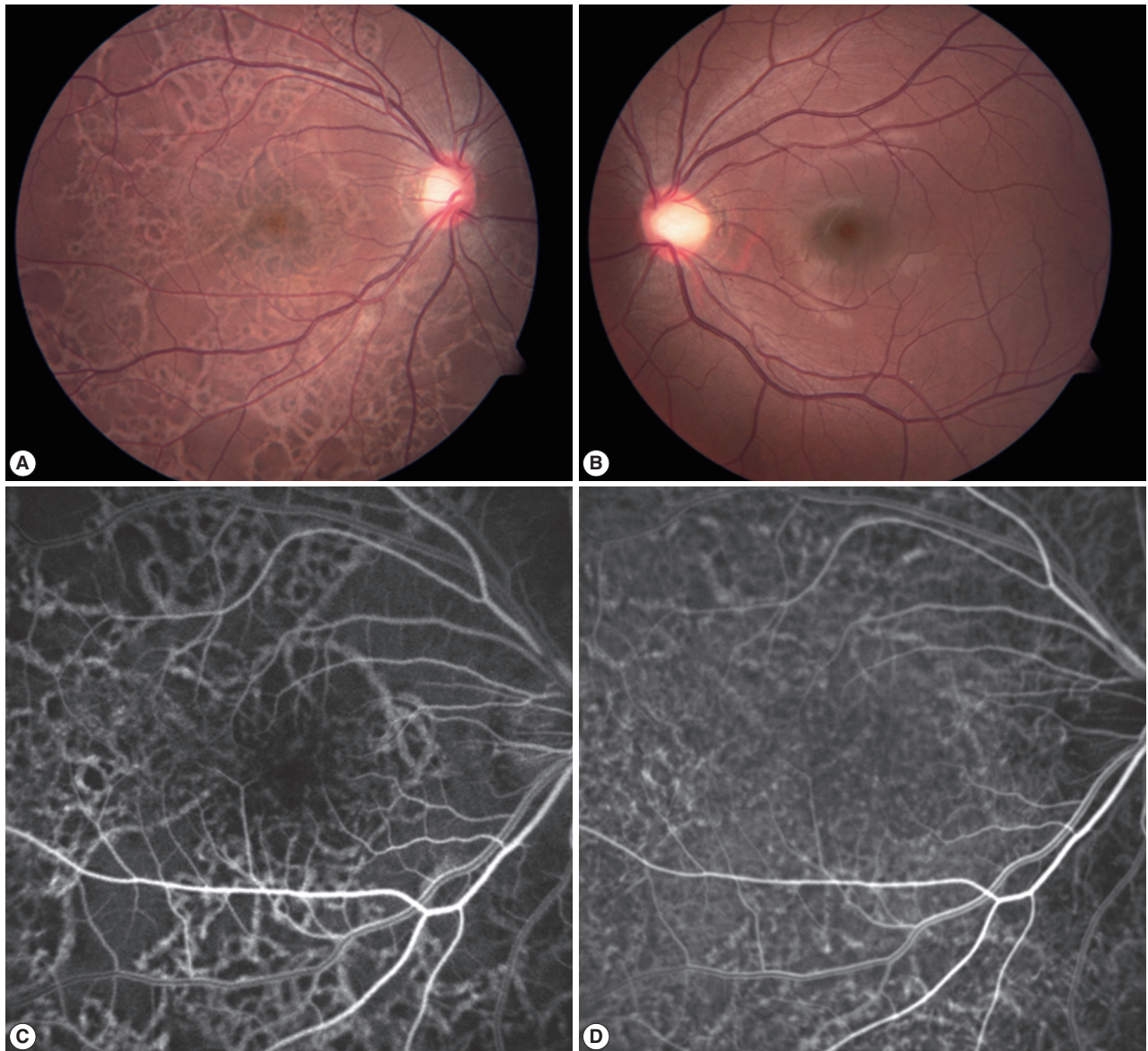

Fig. 1. Fundus photographs of both eyes of the patient, fluorescein angiography (FAG), and indocyanine green angiography (ICGA) of the patient's right eye at presentation. (A) Fundus photographs of the right eye showed criss-crossing subretinal migratory and hypopigmented tracks and multiple pigmented lesions in all quadrants at presentation. (B) Fundus photographs of the left eye showed no abnormal finding. (C) Fluorescein angiography of the right eye showed diffuse crisscrossing hyperfluorescence. (D) Indocyanine green angiography of the right eye showed diffuse crisscrossing hyperfluorescence and engorgement of some choroidal vessels.

in blood tests, but routine stool and urine examinations revealed negative for parasite infections. The patient was treated with 400 mg of albendazole (Alzente[®]; Shin Poong Pharm. Co., Seoul, Korea) twice daily for 21 days for a parasitic infection which was suspected based on the subretinal lesions in the right eye and the patient's travel history, despite the fact that we did not detect any nematode larvae. We were going to perform a surgical treatment if larvae were found in the fundus at the follow-up examination. For the following 2 months, larvae were still not observed, visual acuity remained at 20/20, and fundus examination showed no significant changes in the lesion.

Two years later, he visited our clinic again for an ophthalmic examination. Visual acuity was 20/20 in both eyes, hypopigmented linear lesions were observed across the whole fundus in the right eye on fundus examination, and subretinal tracks were observed on optical coherence tomography (Fig. 2). Because subretinal tracks can be found in several different types of parasitic infections and thus are not diagnostically specific. Based on the history and clinical infection of the patient, we suspected the infection of *Gnathostoma* spp. and performed western blot analysis. Western blot assay was carried out with the soluble lysate of *G. nipponicum*. In brief, the soluble lysate of *G. nipponicum* was separated by 10% SDS-PAGE and transferred to nitrocellulose membrane. The membrane was cut into strips and blocked with PBS supplemented with 0.05%

Tween 20 (PBST, pH 7.4) and 3% skim milk for 1 hr at room temperature. The strips were then incubated with a 1:50 or 1:100 diluted positive serum collected from a patient with gnathostomiasis, a serum from this patients, and a serum of normal healthy person for 2 hr [9]. After several washes with PBST, the strips were incubated with 1:1,000 diluted horseradish peroxidase-conjugated anti-human IgG (Sigma, St. Louis, Illinois, USA) and the immunoreactive bands were visualized with 4-chloro-1-naphthol (Sigma). Several immunoreactive bands ranged from 50-100 kDa, which suggested positive antibody responses against the antigens of the parasite, were identified (Fig. 3). Other serologic tests with molecular band for antigens from *Angiostrongylus*, *Paragonimus*, *Toxocara*, and other parasitic origins were performed. Serologic results for other parasites were negative. Collectively, we made a diagnosis of intraocular gnathostomiasis based on the history of ingesting raw wild boar meat and lobster in an endemic area of gnathostomiasis, as well as the mild eosinophilia and positive western blot assay result.

DISCUSSION

In general, intraocular parasitic infections reported to date include gnathostomiasis, toxoplasmosis, toxocariasis, *Acanthamoeba* keratitis, cysticercosis, onchocerciasis, and ophthalmomyiasis [10,11]. Symptoms of intraocular gnathostomiasis

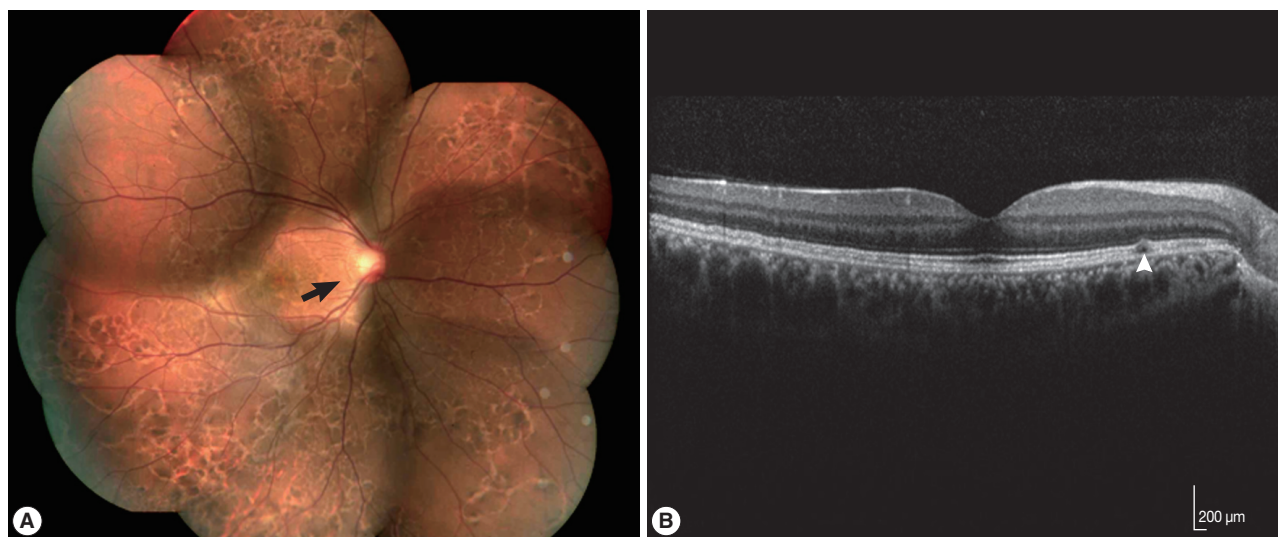

Fig. 2. Fundus photograph and optical coherence tomography (OCT) 2 years after the initial presentation (A) Photograph of the right eye showed crisscrossing subretinal migratory and hypopigmented tracks (arrow) and multiple pigmented lesions in all quadrants. (B) Optical coherence tomography of the right eye showed subretinal tracks (arrowhead) between the retinal pigment epithelium and inner segment/ outer segment of the photoreceptors.

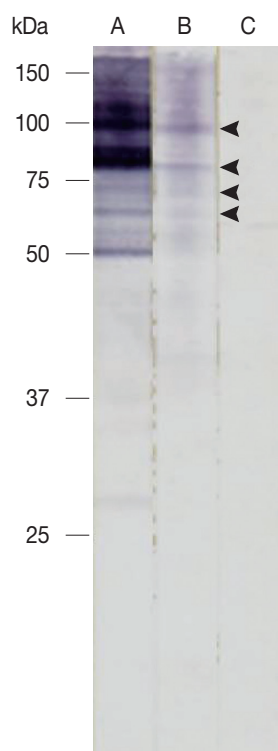

Fig. 3. Immunoblot pattern showing antibodies reactive to *Gnathostoma nipponicum* somatic antigen. (A) Positive control serum from a patient with proven gnathostomiasis, (B) Sample 1 (1 : 50 diluted serum) (C) Normal control serum. The arrowheads indicate the specific immunoreactive bands.

include lid swelling, iritis, iris atrophy, iris hole, retinal scarring (subretinal tracks), and retinal detachment. In particular, Biswas et al. [7] found that subretinal tracks were multiple yellow linear tracks, which suggested the migratory path of the subretinal parasite, and were seen subretinally in the posterior pole and in the periphery, but no parasite was actually seen.

Toxoplasmosis is the most common cause of posterior uveitis worldwide caused by *Toxoplasma gondii*. It causes focal necrotizing retinochoroiditis involving retina often associated with a preexistent chorioretinal scar and variable involvement of the vitreous, retinal blood vessel, optic nerve, and anterior segment of the eye [12]. Ocular toxocariasis is a worldwide public health problem caused by larvae of *Toxocara canis* or *Toxocara cati*. Clinically, the lesion appears as a whitish mass involving the retina and peripheral vitreous. Other signs include endophthalmitis and posterior pole granuloma [11]. A definite diagnosis of ocular toxocariasis is difficult to establish since the larvae is rarely identified from the lesion. The current gold standard to test for ocular toxocariasis is ELISA, which carries both a high sensitivity and specificity rate of approximately 90%

[13]. Park et al. [14,15] reported 6 cases of ocular toxocariasis confirmed by serology in Korea and that positive serology supported the diagnosis if clinically compatible. *Acanthamoeba* keratitis is a serious corneal infection caused by the genus *Acanthamoeba* and has been exponentially increasing in recent years correlating to the growing number of contact lens wearers, even though considered a relatively rare disease in comparison with other forms of infectious (fungal or bacterial) keratitis [11,16]. Ocular cysticercosis gets localized at eyelids, subconjunctival tissues, anterior chamber, or in the vitreous cavity. A translucent cyst with characteristic undulating movements by the cyst gives the name “living pearl”. On rupture of the cyst, the patient may develop anterior uveitis, vitritis, and rhegmatogenous retinal detachment [11]. Ocular onchocerciasis is prevalent along the river, hence it is called “river blindness”. Clinical manifestations include limbal edema, hyperemia, keratitis, bilaterally symmetrical chronic chorioretinitis [11,17]. Ophthalmomyiasis is initiated by parasitic dipterous fly larvae feeding in the host’s necrotic or living tissues. Especially, ophthalmomyiasis interna is characterized by pigmented and atrophic retinal pigment epithelium tracts in a criss-crossing pattern seen in conjunction with hemorrhage and fibrovascular proliferation. However, subretinal larvae are generally found because of 10 to 20 mm sized larvae [10]. Two likely causes of subretinal tracks include intraocular gnathostomiasis and ophthalmomyiasis [7,10]. However, a differential diagnosis between intraocular gnathostomiasis and ophthalmomyiasis is difficult, we highly suspected intraocular gnathostomiasis based on past history and fundus findings.

Gnathostomiasis is found both in endemic and non-endemic areas, which makes it an important disease not only for those who live in the endemic areas but also for those who travel to these areas [4]. Thailand, Vietnam, Myanmar, and Japan are endemic areas and some cases of gnathostomiasis were recently reported in Europe and Africa [3,18,19].

In general, gnathostomiasis causes migratory edema in the skin, but may involve other organs in the body and can even involve the central nervous system or the eye, although such cases are rare [7]. Twenty-four cases of intraocular gnathostomiasis have been reported to date and most were found in the anterior segment. Six cases involved the posterior segment, causing panuveitis or vitreous opacity (Table 1) [5-7,20-37]. One very rare case was reported, in which an extensive and irregular subretinal tracks was found that was not accompanied by chorioretinal hemorrhage [7]. The mode of entry of intraocular

Table 1. Clinical data for cases of ocular gnathostomiasis in the literature

Study [reference]	Year	Site of worm	Location
Tiwari et al. [6]	2009	Anterior chamber	India
Bhattacharjee et al. [5]	2007	Vitreous	India
Barua et al. [20]	2007	Anterior chamber	India
Chuenkongkaew et al. [21]	2007	Eyelid	Thailand
Preechawat et al. [22]	2006	Orbital tissue	Thailand
Rahman et al. [23]	2006	Iris	Bangladesh
Basak et al. [24]	2004	Vitreous	India
Xuan et al. [25]	2002	Vitreous	Vietnam
Heredia et al. [26]	2002	Anterior chamber	Mexico
Qahtani et al. [27]	2000	Anterior chamber	Canada
Kannan et al. [28]	1999	Anterior chamber	India
Rao et al. [29]	1999	Anterior chamber	India
Biswas et al. [7]	1994	Anterior chamber, vitreous	India
Sasano et al. [30]	1994	Vitreous	Japan
Funata et al. [31]	1993	Vitreous	America
Punyagupta et al. [32]	1990	Eyelid (2 cases)	Thailand
Kittiponghansa et al. [33]	1987	Anterior chamber (2 cases)	Thailand
Chhuon et al. [34]	1976	Anterior chamber	Cameroon
Khin et al. [35]	1968	Iris	Burma
Gyi et al. [36]	1960	Anterior chamber	Burma
Sen et al. [37]	1945	Iris	Bangladesh

parasites causing intraocular gnathostomiasis is not clear, but it is suspected that larvae invade through blood vessels, based on hemorrhagic spots found in the central retinal artery. In another case, the larvae might have directly invaded the subretinal space, similar to the case presented here, leaving extensive chorioretinal scars [7].

In principle, the diagnosis of intraocular gnathostomiasis is made based on the larvae found during follow-up. The larvae is about 2 mm long and 0.3 mm wide, and motile [26]. It is extremely difficult to find larvae, and many cases of intraocular gnathostomiasis are not diagnosed. Diagnosis of gnathostomiasis with no larvae detected depends on the clinical manifestations, past history of ingesting raw or semi-cooked meat or fish in endemic areas or travel sites, intermittent subcutaneous migratory swelling, and eosinophilia. Migratory skin lesions or eosinophilia, however, may not be present in intraocular gnathostomiasis [29]. Western blot assay has recently become a widely used tool for diagnosing gnathostomiasis. Designed to find IgG class antibodies in human sera, western blot assay is a very valuable diagnostic test tool due to its high sensitivity (91.6-92.9%) and specificity (87.8-93.4%), although the sensitivity and specificity may differ slightly between stud-

ies, depending on the antigens from the *Gnathostoma* species [8,18]. Ikadai et al. [38] reported that somatic antigens of *G. nipponicum* might be especially relevant in the search for a better immunogenic protein for the diagnosis of *G. nipponicum* infection.

Finding subretinal tracks does not necessarily lead to the conclusive diagnosis of parasitic disease. Subretinal tracks involving choroidal macrovessels were observed on fundus examination in 1 reported case [39]. If subretinal tracks are found, a parasitic disease is suspected, and in our case, choroidal macrovessels and other retinal vascular diseases are excluded based on the fluorescein angiographic and optical coherence tomographic findings. In addition, the travel history of the patient to the endemic area was helpful in leading to the diagnosis of a parasitic disease. Fundus findings of the subretinal tracks, however, were not diagnostically specific and mild eosinophilia in the blood count alone was not sufficient for a definitive diagnosis. We suspected the patient as having gnathostomiasis because he stayed in Vietnam for 1 week, consumed raw wild boar meat and lobster there, and the eye was involved. A serologic test for *Gnathostoma* antigen was conducted, followed by other serologic tests for *Angiostrongylus*, *Paragonimus*, *Toxocara*, and other parasites, in order to find cross reactivity with gnathostomiasis [4,15]. The serologic tests for other parasites were negative and western blot assay was used to examine the reactivity of the patient's serum to *Gnathostoma* antigen compared with a positive reference serum for gnathostomiasis. The results revealed 4 reactive bands which were identical in the 2 samples.

In this paper, we report a case of intraocular gnathostomiasis diagnosed based on rare clinical findings of subretinal tracks, past history of ingesting raw meat in an endemic area, mild eosinophilia, and positive western blot result.

ACKNOWLEDGMENTS

None of the authors has conflict of interest with the submission. No financial support was received for this submission.

REFERENCES

1. Diaz Camacho SP, Willms K, Ramos MZ, Otero MC, Nawa Y, Akahane H. Morphology of *Gnathostoma* spp. isolated from natural hosts in Sinaloa, Mexico. *Parasitol Res* 2002; 88: 639-645.
2. Kim HS, Lee JJ, Joo M, Chang SH, Chi JG, Chai JY. *Gnathostoma hispidum* infection in a Korean man returning from China. *Kore-*

- an *J Parasitol* 2010; 48: 259-261.
3. Herman JS, Chiodini PL. Gnathostomiasis, another emerging imported disease. *Clin Microbiol Rev* 2009; 22: 484-492.
 4. Rusnak JM, Lucey DR. Clinical gnathostomiasis: case report and review of English-language literature. *Clin Infect Dis* 1993; 16: 33-50.
 5. Bhattacharjee H, Das D, Medhi J. Intravitreal gnathostomiasis and review of literature. *Retina* 2007; 27: 67-73.
 6. Tiwari S, Chayani N, Rautaraya B. Intraocular *Gnathostoma spinigerum*: a case report. *Cases J* 2009; 2: 9370-9372.
 7. Biswas J, Gopal L, Sharma T, Badrinath SS. Intraocular *Gnathostoma spinigerum*. Clinicopathologic study of two cases with review of literature. *Retina* 1994; 14: 438-444.
 8. Anantaphruti MT, Nuamtanong S, Dekumyoy P. Diagnostic values of IgG4 in human gnathostomiasis. *Trop Med Int Health* 2005; 10: 1013-1021.
 9. Chai JY, Han ET, Shin EH, Park JH, Chu JP, Hirota M, Nakamura-Uchiyama F, Nawa Y. An outbreak of gnathostomiasis among Korean emigrants in Myanmar. *Am J Trop Med Hyg* 2003; 69: 67-73.
 10. Lima LH, Laud K, Rosenberg P, Tuller R, Olsen K, Yannuzzi LA. Ophthalmomyiasis with a singular subretinal track. *Am J Ophthalmol* 2010; 150: 731-736.
 11. Rathinam SR, Annamalai R, Biswas J. Intraocular parasitic infections. *Ocul Immunol Inflamm* 2011; 19: 327-336.
 12. Vasconcelos-Santos DV, Dodds EM, Oréface F. Review for disease of the year: differential diagnosis of ocular toxoplasmosis. *Ocul Immunol Inflamm* 2011; 19: 171-179.
 13. Shields JA. Ocular toxocariasis. A review. *Surv Ophthalmol* 1984; 28: 361-381.
 14. Park SP, Huh S, Magnaval JF, Park I. A case of presumed ocular toxocariasis in a 28-year old woman. *Korean J Ophthalmol* 1999; 13: 115-119.
 15. Park SP, Park I, Park HY, Lee SU, Huh S, Magnaval JF. Five cases of ocular toxocariasis confirmed by serology. *Korean J Parasitol* 2000; 38: 267-273.
 16. Xuan YH, Chung BS, Hong YC, Kong HH, Hahn TW, Chung DI. Keratitis by *Acanthamoeba triangularis*: report of cases and characterization of isolates. *Korean J Parasitol* 2008; 46: 157-164.
 17. Babalola OE. Ocular onchocerciasis: current management and future prospects. *Clin Ophthalmol* 2011; 5: 1479-1491.
 18. Laummaunwai P, Sawanyawisuth K, Intapan PM, Chotmongkol V, Wongkham C, Maleewong W. Evaluation of human IgG class and subclass antibodies to a 24 kDa antigenic component of *Gnathostoma spinigerum* for the serodiagnosis of gnathostomiasis. *Parasitol Res* 2007; 101: 703-708.
 19. Vonghachack Y, Dekumyoy P, Yoonuan T, Sa-nguankiat S, Nuamtanong S, Thaenkham U, Phommasack B, Kobayashi J, Waikagul J. Sero-epidemiological survey of gnathostomiasis in Loa PDR. *Parasitol Int* 2010; 59: 599-605.
 20. Barua P, Hazarika NK, Barua N, Barua CK, Choudhury B. Gnathostomiasis of the anterior chamber. *Indian J Med Microbiol* 2007; 25: 276-278.
 21. Chuenkongkaew W, Chirapapaisan N, Hongyok T, Yoolek A. Isolated optic neuritis from an identified *Gnathostoma spinigerum*. *Eur J Ophthalmol* 2007; 17: 130-132.
 22. Preechawat P, Wongwatthana P, Poonyathalang A, Chusattayanond A. Orbital apex syndrome from gnathostomiasis. *J Neuroophthalmol* 2006; 26: 184-186.
 23. Rahman MM, Moula MR. Gnathostomiasis: a rare nematode infection. *Mymensingh Med J* 2006; 15: 105-107.
 24. Basak SK, Sinha TK, Bhattacharya D, Hazra TK, Parikh S. Intra-vitreal live *Gnathostoma spinigerum*. *Indian J Ophthalmol* 2004; 52: 57-58.
 25. Xuan le T, Rojekittikhun W, Punpoowong B, Trang le N, Hien TV. Case report: intraocular gnathostomiasis in Vietnam. *South-east Asian J Trop Med Public Health* 2002; 33: 485-489.
 26. Baquera-Heredia J, Cruz-Reyes A, Flores-Gaxiola A, López-Pulido G, Díaz-Simental E, Valderrama-Valenzuela L. Case report: Ocular gnathostomiasis in northwestern Mexico. *Am J Trop Med Hyg* 2002; 66: 572-574.
 27. Qahtani F, Deschênes J, Ali-Khan Z, Maclean JD, Codère F, Mansour M, Burnier M Jr. Intraocular gnathostomiasis: a rare Canadian case. *Can J Ophthalmol* 2000; 35: 35-39.
 28. Kannan KA, Vasantha K, Venugopal M. Intraocular gnathostomiasis. *Indian J Ophthalmol* 1999; 47: 252-253.
 29. Rao VA, Pravin T, Parija SC. Intracameral gnathostomiasis: a first case report from Pondicherry. *J Commun Dis* 1999; 31: 197-198.
 30. Sasano K, Ando E, Nagasaka T, Kidokoro T, Kawamoto F. A case of uveitis due to *Gnathostoma* migration into the vitreous cavity. *Nihon Ganka Gakkai Zasshi* 1994; 98: 1136-1140.
 31. Funata M, Custis P, de la Cruz Z, de Juan E, Green WR. Intraocular gnathostomiasis. *Retina* 1993; 13: 240-244.
 32. Punyagupta S, Bunnag T, Juttijudata P. Eosinophilic meningitis in Thailand. Clinical and epidemiological characteristics of 162 patients with myeloencephalitis probably caused by *Gnathostoma spinigerum*. *J Neurol Sci* 1990; 96: 241-256.
 33. Kittiponghansa S, Prabripulaloong A, Pariyanoda S, Ritch R. Intracameral gnathostomiasis: a cause of anterior uveitis and secondary glaucoma. *Br J Ophthalmol* 1987; 71: 618-622.
 34. Chhuon H, Sangkim K, Voenthal Y. Mobile edema of the face and neck followed by intraocular localization of *Gnathostoma spinigerum*. *Bull Soc Pathol Exot Filiales* 1976; 69: 347-351.
 35. Khin T. Intra-ocular gnathostomiasis. *Br J Ophthalmol* 1968; 52: 57-60.
 36. Gyi K. Intra-ocular gnathostomiasis. *Br J Ophthalmol* 1960; 44: 42-45.
 37. Sen K, Ghose N. Ocular gnathostomiasis. *Br J Ophthalmol* 1945; 29: 618-626.
 38. Ikadai H, Nagai T, Yoshioka K, Nagasao J, Kudo N, Oyamada T. Characterization of monoclonal antibodies against *Gnathostoma nipponicum*. *J Parasitol* 2003; 89: 180-183.
 39. Lima LH, Laud K, Chang LK, Yannuzzi LA. Choroidal macrovesel. *Br J Ophthalmol* 2011; 95: 1333-1334.