J Korean Neurosurg Soc 52 : 567-569, 2012

Copyright © 2012 The Korean Neurosurgical Society

Case Report

Hemorrhagic Lumbar Synovial Cyst

Hyun Seok Park, M.D., Hong Bo Sim, M.D., Soon Chan Kwon, M.D., Jun Bum Park, M.D. Department of Neurosurgery, Ulsan University Hospital, University of Ulsan College of Medicine, Ulsan, Korea

Synovial cysts of the lumbar spine are an uncommon cause of back and radicular pain. These cysts most frequently present as back pain, followed by chronic progressive radiculopathy or gradual onset of symptoms secondary to spinal canal compromise. Although less common, they can also present with acute spinal cord or root compression symptoms. We report of a case in which hemorrhaging into a right L2-3 facet synovial cyst caused an acute onset of back pain and radiculopathy, requiring surgical excision.

Key Words : Lumbar spine · Synovial cyst · Hemorrhage.

INTRODUCTION

Intraspinal juxtafacet cysts (commonly, synovial or ganglion cyst) can be an uncommon cause of lower and radicular pain, neurogenic claudication, and cauda equina syndrome^{2,9,10,13)}. Spinal synovial cysts generally arise from a degenerated facet joint and often presenting as a gradual onset of back pain and potentially, chronic progressive radiculopathy. However, their pathogenesis is debatable¹¹⁾. Hemorrhage into juxtafacet cysts is a much less common occurrence, and patients may present with acute onset of symptoms^{3,13)}. We describe a case in which hemorrhage into a right L2-3 facet synovial cyst caused acute back pain and radiculopathy and required surgical excision.

CASE REPORT

A 72-year-old-woman with a past history of hypertension presented to the clinic with acute back pain radiating to the anterior surface of the right thigh and leg. There was no history of a previous traumatic event or history of anticoagulation treatment. She denied any bowel or bladder incontinence. On neurologic examination, muscle power and sensation were intact. The right straight-leg-raise test elicited pain in the leg at 30° which was exacerbated further by ankle dorsiflexion. Routine biochemical and hematological tests were within normal limit. Magnetic resonance imaging (MRI) revealed the presence of a cystic formation in the right L2-L3 facet joint with arthritis compressing the L3 right root and the dural sac (Fig. 1). In addition, the MRI displayed a hyperintense abnormality on T1weighted images and hypointense on T2-weighted images consistent with hemorrhage. No connection with the intervertebral disc was identified. Surgical excision was perfomed 2 days after admission. The posterior elements from L1 to L3 were exposed and right L2-L3 laminectomy and facetectomy were performed. A brownish mass was found in continuity with the right L2-L3 facet joint adherent to the dural sac. The extradural hematoma was visualized and evacuated, effectively decompressing the right 2 nerve root and sacral sac. Histological examination of the surgical specimen revealed a synovial cyst with hematoma. Microscopically, there was a synovial cyst with synovial cell lining, neovascularization, hemosiderin microdeposits, and blood (Fig. 2). On postoperative day 1, the patient was able to walk independently. Recovery was uneventful except for an episode of slight pain in the right leg. One month after the operation, the patient had no symptoms in her lower back and leg.

DISCUSSION

Synovial or ganglion cysts usually present in the joints of the extremities¹³⁾. Spinal synovial cyst can be defined as a soft tissue mass located extradurally along the medial border of a degenerated facet joint, especially L4-5 level^{1,4,8,11,12)}. These cysts are filled with clear or xanthochromic fluid and have a synovial-like epithelial lining with a demonstrable connection to a joint cap-

Address for reprints : Hong Bo Sim, M.D.

[•] Received : March 22, 2012 • Revised : August 28, 2012 • Accepted : December 14, 2012

Department of Neurosurgery, Ulsan University Hospital, University of Ulsan College of Medicine, 877 Bangeojinsunhwando-ro, Dong-gu, Ulsan 682-714, Korea Tel : +82-52-250-7139 Fax : +82-52-250-7138 E-mail : nssim01@gmail.com

[•] This is an Open Access article distributed under the terms of the Creative Commons Attribution Non-Commercial License (http://creativecommons.org/licenses/by-nc/3.0) which permits unrestricted non-commercial use, distribution, and reproduction in any medium, provided the original work is properly cited.

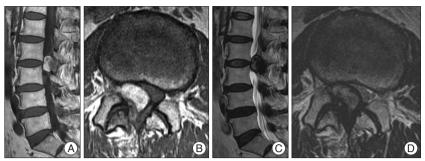

Fig. 1. Magnetic resonance images are showing the presence of a cystic mass in the right L2-L3 facet joint with arthritis compressing the L3 right root and the dural sac. There are showing a hyperintense on T1-weighted image (A and B) and hypointense on T2-weighted image (C and D) consistent with hemorrhage.

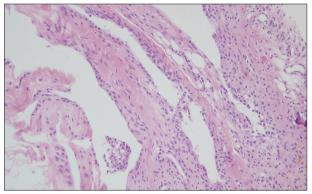

Fig. 2. Histological appearance of the hemorrhagic synovial cyst showing synovial cell lining, fibroconnective tissue with widespread hemorrhage, neoangiogenesis, and hemosiderin microdeposits (hematoxylineosin stain, ×200).

sule^{3,11}. If the synovial cell lining and the communication with a joint capsule are absent, the cyst is classified as ganglion¹¹.

Intraspinal synovial cysts are rare but have been documented with increasing frequency because of the improvement of neuroradiological imagings⁴). An MRI is considered a good modality for diagnosis. On MRI, cysts appear as well-circumscribed, epidural mass lesions that are hypo- and hyper-intense on T1 and T2 weighted images, respectfully. Bleeding into a synovial cyst may cause a sudden expansion of the cyst leading to compression of the epidural space result in root compression symptoms. Hemorrhage into a synovial cyst results in an acute increase in pain and radicular symptoms, including neurological deficits¹²⁾. Hemorrhagic presentation can be caused by anticoagulation treatment, trauma, disc herniation, vascular anomaly, and neoangiogenesis in the cyst⁴). In addition, high vascularization of the cyst can cause hemorrhage in spite of minor trauma or just spinal instability. Synovial cyst hemorrhagic events in some cases can occur despite the absence of trauma or coagulopathy¹³⁾. As a result, other yet to be determined risk factors for synovial cyst hemorrhage occurrence exist prompting the need for more studies.

The treatments for synovial cysts either involve conservative modalities or surgical treatment. Non-hemorrhagic synovial cysts are occasionally treated by percutaneous aspiration with successful resolution of symptom⁶⁾. The injection of corticosteroid agents into the facet joint may be an treatment option. Despite conservative treatment, recurrence of cyst with symptoms is frequently occurs⁶⁾. The natural history of spinal synovial cysts is unknown, but spontaneous remissions of a synovial cyst on follow up imaging with improved symptoms have been reported⁵⁾. Surgical excision with decompression is the primary treatment for lumbar hemorrhagic synovial cysts. Few cases with acute

symptoms require emergency surgery. However, pain can be treated with steroid injections and bed rest in substantial number of patients. Immediate diagnosis and appropriate surgical excision can produce good outcome^{4,7,11,12}.

We report of a case in which hemorrhage into a right L2-3 facet synovial cyst causing an acute back pain and radiculopathy. Treatment by resection of the cyst and evacuation of the hematoma led to complete neurological recovery.

CONCLUSION

Synovial cysts of the lumbar spine are an uncommon cause of back and radicular pain. Rarely, these cysts can go through hemorrhagic transformation by trauma, anti-coagulopathic state, or for unknown reasons. Hemorrhage into a cyst is an uncommon occurrence that can lead to acute symptom. In most cases, surgery is the treatment of choice for symptomatic hemorrhagic synovial cysts. Surgery involving the evacuation of the hematoma and/or cyst can result in complete resolution of acute symptoms and neurologic deficit.

References

- Arantes M, Silva RS, Romão H, Resende M, Moniz P, Honavar M, et al. : Spontaneous hemorrhage in a lumbar ganglion cyst. Spine (Phila Pa 1976) 33 : E521-E524, 2008
- 2. Bandiera S, Campanacci L, De Iure F, Bertoni F, Picci P, Boriani S : Hemorrhagic synovial lumbar cyst : a case report and review of the literature. **Chir Organi Mov 84** : 197-203, 1999
- Banning CS, Thorell WE, Leibrock LG : Patient outcome after resection of lumbar juxtafacet cysts. Spine (Phila Pa 1976) 26 : 969-972, 2001
- Cicuendez M, Alen JF, Ramos A, Lobato RD, Lagares A : Spontaneous hemorrhage into a lumbar synovial cyst. Eur Spine J 19 Suppl 2 : S190-S192, 2010
- Hsu KY, Zucherman JF, Shea WJ, Jeffrey RA : Lumbar intraspinal synovial and ganglion cysts (facet cysts). Ten-year experience in evaluation and treatment. Spine (Phila Pa 1976) 20: 80-89, 1995
- Imai K, Nakamura K, Inokuchi K, Oda H : Aspiration of intraspinal synovial cyst : recurrence after temporal improvement. Arch Orthop Trauma Surg 118 : 103-105, 1998
- Kaneko K, Inoue Y : Haemorrhagic lumbar synovial cyst. A cause of acute radiculopathy. J Bone Joint Surg Br 82: 583-584, 2000
- Kim HS, Ju CI, Kim SW : Foraminal synovial cyst associated with ankylosing spondylitis. J Korean Neurosurg Soc 50 : 54-56, 2011

- 9. Onofrio BM, Mih AD : Synovial cysts of the spine. Neurosurgery 22 : 642-647, 1988
- Pendleton B, Carl B, Pollay M : Spinal extradural benign synovial or ganglion cyst : case report and review of the literature. Neurosurgery 13 : 322-326, 1983
- Ramieri A, Domenicucci M, Seferi A, Paolini S, Petrozza V, Delfini R : Lumbar hemorrhagic synovial cysts : diagnosis, pathogenesis, and treatment. Report of 3 cases. Surg Neurol 65 : 385-390; discussion 390, 2006
- 12. Wait SD, Jones FD, Lonser RR, Lee KS : Symptomatic epidural hematoma caused by lumbar synovial cyst rupture : report of two cases and review of the literature. **Neurosurgery 56** : E1157; discussion E1157, 2005
- Xu R, Solakoglu C, Maleki Z, McGirt MJ, Gokaslan ZL, Bydon A : Hemorrhagic synovial cyst : the possible role of initial trauma and subsequent microtrauma in its pathogenesis : case report. Neurosurgery 68 : E858-E865; discussion E865, 2011