

## Disorder of Sexual Development in a Cocker Spaniel Dog: Sry-negative XX Sex Reversal

Sung-Lim Lee, Geun-Ho Maeng, Na-Hyun Kim\*, Ki-Tae Park, Hee-Chun Lee and Jae-Hoon Lee<sup>1</sup>

Research Institute of Life Sciences, College of Veterinary Medicine, Gyeongsang National University, Jinju 660-701, Korea \*Department of Pathobiology, College of Veterinary Medicine, Konkuk University, Seoul 143-701, Korea

(Accepted: October 18, 2012)

**Abstract :** A 3-year-old Cocker spaniel was presented for evaluation because of a mass protruding from the vulva. This mass confirmed the presence of an internal bone in clitoris on the radiography. We recommended to the owner of the surgical removal of the gonads and uterus as well as the excision of the enlarged clitoris and os clitoris. The dog had gonads in the region of where the ovaries were located and presented what appeared to be a bicornate uterus and ductus deferens. Histological analysis revealed a morphologically normal uterus and two testes with their epididymis and ductus deferens. Karyotyping revealed a normal female chromosome constitution (78, XX), and polymerase chain reaction (PCR) identified the absence of Sry. Based on these findings, the patient was diagnosed with Sry-negative XX sex reversal.

Key words: XX sex reversal male, hermaphrodites, Sry-negative, dog.

#### Introduction

The normal chromosome count for dogs is 78 chromosomes including the sex chromosomes. Normal mammalian sex determination begins at fertilization with establishment of chromosomal sex as either XY or XX (2). Some dogs with a normal karyotype will develop inappropriate gonadal tissue, for example, 78, XX with testicular tissue or 78, XY with ovarian tissue (2).

Individuals with disorders of gonadal sex have either an XX or an XY sex chromosomal constitution, but the karyotype does not agree with the respective gonads. This disorder is termed 'sex-reversed' (2,12). Sex reversal disorder includes XX males with bilateral testes and XX true hermaphrodite with ovotestes (14).

Sry is translocated to the X chromosome and as a result testicular tissue is developed consequently. In mice and humans, XX sex reversal can be due to the translocation of the Sry gene from the Y chromosome to the X chromosome during male meiosis (3). The genes responsible for testis induction in Sry-negative are unknown for horses, pigs and dogs.

Here, we present the case of a dog with Sry-negative XX sex reversal male. We obtained this result with the clinical, histopathological and genetic analysis of a Sry-negative XX sex reversal male.

#### Case

A 3-year-old Cocker spaniel was presented to animal medical center of Gyeongsang National University for evaluation because of a mass protruding from the vulva. The owners associated the mass with the dog's reluctance to maintain a sitting posture and another owner's complaint was urinary incontinence. The dog had never been in estrus before and exhibited male behavior in presence of bitches in estrus. Upon physical examination, a fleshy protuberance extending caudally between the labia of the vulva was detected. The upper skin of vulva was loosed like as scrotum (Fig 2C).

The results of a CBC and serum biochemical analysis were within normal ranges. Radiography confirmed the presence of an internal bone in clitoris (Fig 1). An ultrasonographic examination of the abdomen was then performed using a high frequency (12 MHz) linear transducer. The gonadal structures with the vascular structures were observed at the cranial part of the aortic bifurcation (Fig 1).

We recommended to the owner of the surgical removal of the gonads and uterus as well as the excision of the enlarged clitoris and os clitoris. The dog was premedicated with atropine (0.04 mg/kg, SC), diazepam (0.2 mg/kg, IV) and Butorphanol (0.2 mg/kg, SC). The dog was induced with propofol (6 mg/kg, IV) and maintained with isoflurane.

Laparotomy revealed two gonads resembling testis each with an epididymis and plexus pampiniformis, caudal to normal position of ovary. A complete bicornate uterus was also presented (Fig 2). Both gonads and the uterus were removed and submitted for histological evaluation. Episiotomy was

<sup>&</sup>lt;sup>1</sup>Corresponding author.

E-mail: jh1000@gnu.ac.kr

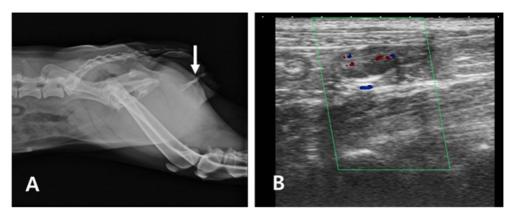

**Fig 1.** (A) Right lateral radiographic view, the linear mineralized opacity was shown (arrow). (B) The gonadal structures with the vascular structures were observed at the cranial part of the terminal of aorta.

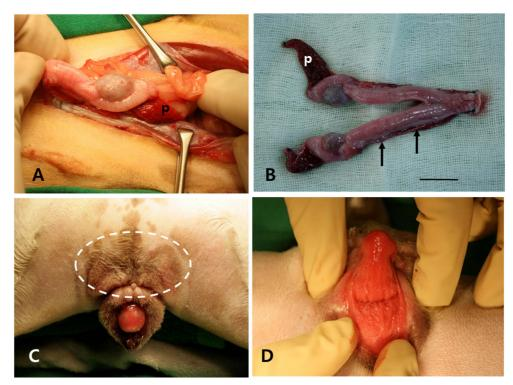

**Fig 2.** (A) Finding during surgery. The testis is connected to the epididymis and the plexus pampiniformis (p). (B) Gross appearance of the extracted uterus with the structure of ductus deferens (arrow). (C) The reddish penis-like structure protruding from the vulva is (D) an enlarged clitoris with a bone (os clitoris). Note the scrotum-like skin at the dorsal of vulva (C, dashed circles).

performed to remove the enlarged clitoris tissue. The incision was made around the base of the clitoris. The submucosal incision was closed with absorbable suture.

Histological examination revealed the morphologically normal uterus and two testes with their epididymis and ductus deferens (Fig 3). The uterus was composed of a normal layer (perimetrium, myometrium, and endometriuma) and lined by a continuous layer of cuboidal epithelial cells. Both testes were composed of non-spermatogic convoluted seminiferous tubules. Both epididymes consisted of a loose connective tissue supporting empty tubules lined by a pseudo-stratified nonciliated columnar epithelium rather than normal efferent epidydymidal ductules.

For the analysis of chromosomes, fibroblasts were isolated from uterine tissue by general primary culture. The monolayer cultured cells were arrested in metaphase by adding 0.1 ug/ml of colcemid for 1 hour and harvested using 0.25% trypsin/EDTA solution. The single cell suspension was incubated in hypotonic solution buffer (0.075 M KCl) for 45 minutes and fixed with methanol-acetic acid (3 : 1). After fixation, condensed chromosomes were spread on pre-cleaned slide glasses and stained with Giemsa solution (5). Analysis of karyotyping from cultured cells using standard cytogenetic techniques revealed a female chromosomal constitution of

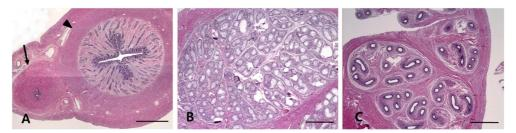

**Fig 3.** (A) Histological examination shows a ductus deferens (arrow) with epithelium and both inner circular and outer longitudinal smooth muscle layers, and the uterus (arrowhead) with thick mucosa containing glands, surrounded by myometrium and perimetirum (H&E, Bar = 2 mm). (B) A cross-section of testicular tissue, showing abundant seminiferous tubules lined by Serotoli cells and separated by fibrovascular septa and prominent Leydig cells (C) The epididymis structure. No spermatozoa are visible (H&E, Bar = 200  $\mu$ m).



**Fig 4.** (A) Representative metaphase chromosomal spread ( $1000\times$ ) taken from uterine tissue. XX (dashed circle) chromosome (2n = 78) shown by karyotyping. (B) Polymerase chain reaction analysis of XX male genomic DNA for the presence of Sry gene and X chromosome. Patient shows Sry-negative. Male control shows Sry gene (Lane 3) and X chromosome (Lane 4).

2n = 78, XX (Fig 4A).

Genomic DNA was isolated from the uterine and gonadal tissues using Exgene<sup>TM</sup>, Tissue SV kit (GeneAll Biotechnology, Korea). SRY gene and X chromosome specific region of genomic DNA were amplified by PCR. The primer pairs were used according to the previous report (Jang *et al.*, 2008). The PCR products were separated on 1% agarose gels containing ethidium bromide and visualized under ultraviolet light. PCR analysis revealed the presence of the Sry gene in the male control dog (Fig 4B, Lane 3). The patient was Sry negative (Fig 4B, Lane 1).

#### Discussion

In the XX sex reversals, chromosomal and gonadal sex do not agree and genetically female individuals have gonads with either ovarian and testicular tissue (XX true hermaphrodites) or testicular tissue alone (XX males) (10), and more recently XX sex reversals have simply been included under the broader category of the disorder of sexual development (2). In normal males the development of the testes is initiated by the Sry gene (sex determining region of the Y chromosome) located on the Y chromosome (7,13). Eighty percent of human XX males are Sry-positive (Sry-positive XX sex reversal) because of an autosomal translocation from the Y chromosome (14). The incidence of human XX males is one in 20,000 male births, and approximately 10% of such patients are Sry negative (4,16). A dog with a chromosome count of 78, XX and the formation of testes or ovotestes have been reported in at least 18 canine breeds (12). XX sex reversal was originally described in the American cocker spaniel and seems most likely in all other dog breeds (1,8,11,12,15). To date, there are no documented cases of true XY sex reversals in dogs (2). However recently, a case of 78, XY ovotesticular disorder of sex development was reported in a cloned wolf (6).

XX true hermaphrodite individuals have both ovaries and testes. Bilateral ovotestes are the most common combination of gonads, followed by one ovotestis and one ovary, with one ovotestis and one testis being the least common combination (12).

Most XX males are phenotypic females or have a partially masculinized female phenotype that varies from a normal to abnormal vulva, normal sized or enlarged clitoris (commonly with an os clitoris). XX males have testes, the entire Wolffian duct system (epididymes and vas deferentia) and a prostate (11,12).

Diagnosis of intersexuality in dogs is difficult because abnormalities in sexual development leading to intersex conditions can occur at different levels, which includes the chromosomal composition, gonadal structures and phenotypic sexual development of the animal (2,10). XX animals with female appearance but with an enlarged clitoris cannot be diagnosed as pseudohermaphrodites or as XX sex reversals. Definitive diagnosis of the disorder of sexual development minimally requires a karyotype analysis, gonadal histology, and description of genital anatomy.

The persistence of Müllerian structures in the presence of testicular tissue suggests that Mllerian inhibiting substances may be deficient or ineffective in the Cocker spaniel dog (17). For further diagnostic tests (2), hormonal or receptor assays and fluorescence in situ hybridization may be required. For dogs with this reproductive failure, further investigation is necessary to identify the gene-carrier dogs.

If clinical signs accompany the presentation, the removal of gonadal or genital tissue is recommended to treat sexreversed dogs (2). Animals are generally presented for infertility or evaluation of ambiguous genitalia, but sometimes also for other complications such as pyometra, tumor or gonadal disease (2,9,12). In this report, the dog was uncomfortable in maintaining a sitting posture and predisposed urinary problems such as cystitis and vaginitis. This may ultimately develop into pyometra.

#### Acknowledgement

This study was supported by a grant from the Next-Generation BioGreen 21 Program (No. PJ007969) and the National Research Foundation of Korea (grant No. 2011-0010252) of the Republic of Korea.

#### References

- Buijtels JJ, de Gier J, van Haeften T, Kooistra HS, Spee B, Veldhuis Kroeze EJ, Zijlstra C, Okkens AC. Minimal external masculinization in a SRY-negative XX male Podenco dog. Reprod Domest Anim 2009; 44: 751-756.
- Christensen BW. Disorders of sexual development in dogs and cats. Vet Clin North Am Small Anim Pract 2012; 42: 515-526.
- 3. de la Chapelle A. The etiology of maleness in XX men. Hum Genet 1981; 58: 105-116.
- Ergun-Longmire B, Vinci G, Alonso L, Matthew S, Tansil S, Lin-Su K, McElreavey K, New MI. Clinical, hormonal and cytogenetic evaluation of 46, XX males and review of the literature.: J Pediatr Endocrinol Metab 2005; 18: 739-748.
- 5. Jang G, Byeon YE, Kim MK, Koo OJ, Lee BC. Analysis

of SRY-negative XX true Hermaphroditism in an English Cocker Spaniel. J Vet Clin 2008; 25: 221-223.

- Kang JT, Kim HJ, Oh HJ, Hong SG, Park JE, Kim MJ, Kim MK, Jang G, Kim DY, Lee BC. SRY-positive 78, XY ovotesticular disorder of sex development in a wolf cloned by nuclear transfer. J Vet Sci 2012; 13: 211-213.
- Koopman P, Gubbay J, Vivian N, Goodfellow P, Lovell-Badge R. Male development of chromosomally female mice transgenic for Sry. Nature 1991; 351: 117-121.
- Kuiper H, Bunck C, Gunzel-Apel AR, Drogemuller C, Hewicker-Trautwein M, Distl O. SRY-negative XX sex reversal in a Jack Russell Terrier: a case report. Vet J 2005; 169: 116-117.
- Matsuu A, Hashizume T, Kanda T, Nagano M, Sugiyama A, Okamoto Y, Hikasa Y. A case of persistent Mullerian duct syndrome with sertoli cell tumor and hydrometra in a dog. J Vet Med Sci 2009; 71: 379-381.
- Meyers-Wallen VN. Genetics of sexual differentiation and anomalies in dogs and cats. J Reprod Fertil Suppl 1993; 47: 441-452.
- Meyers-Wallen VN, Patterson DF. XX sex reversal in the American cocker spaniel dog: phenotypic expression and inheritance. Hum Genet 1988; 80: 23-30.
- Meyers-Wallen VN, Schlafer D, Barr I, Lovell-Badge R, Keyzner A. Sry-negative XX sex reversal in purebred dogs. Mol Reprod Dev 1999; 53: 266-273.
- Patel M, Dorman KS, Zhang YH, Huang BL, Arnold AP, Sinsheimer JS, Vilain E, McCabe ER. Primate DAX1, SRY, and SOX9: evolutionary stratification of sex-determination pathway. Am J Hum Genet 2001; 68: 275-280.
- Pereira ET, de Almeida JC, Gunha AC, Patton M, Taylor R, Jeffery S. Use of probes for ZFY, SRY, and the Y pseudoautosomal boundary in XX males, XX true hermaphrodites, and an XY female. J Med Genet 1991; 28: 591-595.
- Rota A, Cucuzza AS, Iussich S, Delorenzi L, Parma P. The case of an Sry-negative XX male Pug with an inguinal gonad. Reprod Domest Anim 2010; 45: 743-745.
- Sarafoglou K, Ostrer H. Clinical review 111: familial sex reversal: a review. J Clin Endocrinol Metab 2000; 85: 483-493.
- Selden JR, Moorhead PS, Koo GC, Wachtel SS, Haskins ME, Patterson DF. Inherited XX sex reversal in the cocker spaniel dog. Hum Genet 1984; 67: 62-69.

# 코커 스파니엘 개에서 발생한 성-발달장애: Sry-negative XX 성전환

### 이성림 · 맹근호 · 김나현\* · 박기태 · 이희천 · 이재훈

경상대학교 생명과학연구원, \*건국대학교 수의과대학

**요 약**: 3세령 코커 스파니엘 개가 질의 종괴를 평가하기 위해서 내원하였다. 이 종괴는 방사선 상에서 음경골이 있는 음핵이 확인 되었다. 생식선과 확장된 음핵의 제거를 보호자에게 추천하였다. 수술적으로 제거하는 동안 정관과 자궁 둘다 관찰 되었으며, 난소가 있어야 할 곳에서 정소형태의 생식선이 관찰 되었다. 조직병리학적인 평가에서 정상 적인 자궁과 고환과 부고환조직, 정관이 확인 되었다. 핵형분석에서는 정상적인 암컷의 염색체 (78, XX)를 보였고, PCR 에서 Sry 가 나타나지 않았다. 이 결과들을 바탕으로 본 환축은 Sry-negative XX 성전환으로 진단되었다.

주요어 : XX 성전환 수컷, Sry-negative, 반음양, 개