

Epidural Catheter Malposition in a Failed Epidural Anesthesia Confirmed by Computed Tomography

Department of Anesthesiology and Pain Medicine, College of Medicine, Soonchunhyang University, Seoul, Korea

Se Jin Lee, MD, Sang Ho Kim, MD, Sun Young Park, MD, Mun Gyu Kim, MD, Bo II Jung, MD, and Si Young Ok, MD

We report a case of failed epidural anesthesia despite successful identification of the epidural space, loss of resistance technique, hanging drop method and drip infusion. This case evaluated the use of computed tomography to confirm epidural catheter position, which showed the catheter accidentally positioned at the T2 lamina. Because epidural anesthesia can even after successful procedure using standardized techniques such as loss of resistance, we recommend performing the procedure under fluoroscopic guidance to improve success rate and patient safety. (Korean J Pain 2011; 24: 44-47)

Key Words:

catheter malposition, epidural anesthesia, epidural space.

Methods to identify the epidural space in epidural puncture include loss of resistance technique to air or normal saline, hanging drop method [1], ultrasound-guided method [2-4], pressure-guided method [5], drip infusion method [6,7], Queckenstedt test method [8], and use of acoustic device [9], or nerve stimulator [10]. Among these, loss of resistance technique is used most frequently. In this report, epidural anesthesia failed while performing high level thoracic epidural anesthesia for arteriovenous bridge graft of the upper arm in a chronic renal failure patient even though loss of resistance technique, hanging drop method, and drip infusion method were all successful.

We report a case in which an epidurogram and cervical and thoracic computed tomography were performed to verify the location of the epidural catheter; the result showed that the catheter had failed to penetrate through the ligamentum flavum and had been positioned in the T2 lamina erecter spinae muscle.

CASE REPORT

The 67-year old, male patient (164 cm, 70 kg) with chronic renal failure was supposed to undergo arteriovenous bridge graft of the upper arm for hemodialysis under high level thoracic epidural anesthesia. Patient history revealed that he underwent coronary bypass graft six years ago and was taking antihypertensive agents and insulin for hypertension and diabetes. Blood tests performed after

Correspondence to: Sang Ho Kim, MD

Received January 20, 2011. Revised January 27, 2011. Accepted January 27, 2011.

Department of Anesthesiology and Pain Medicine, College of Medicine, Soonchunhyang University, 22, Daesagwan-gil, Yongsan-gu, Seoul 140-743, Korea

Tel: +82-2-709-9114, Fax: +82-2-790-0394, E-mail: pc@schmc.ac.kr

[☺] This is an open-access article distributed under the terms of the Creative Commons Attribution Non-Commercial License (http:// creativecommons.org/licenses/by-nc/3.0/), which permits unrestricted non-commercial use, distribution, and reproduction in any medium, provided the original work is properly cited.

Copyright © The Korean Pain Society, 2011

hemodialysis on the day before the operation showed hemoglobin 11.3 g/dl, hematocrit 36.3%, glucose 202 mg/dl, Na 136 mmol/L, K 5.2 mmol/L, Cl 97 mmol/L, BUN 43 mg/dl, and creatinine 4.5 mg/dl. Test results on the day of the operation showed that the platelet count and coagulation profile (prothrombin time, International Normalized Ratio, activated partial thromboplastin time, fibrinogen) were in the normal ranges.

When the patient arrived at the operation room, blood pressure was 135/89 mmHg, and heart rate was 64 bpm. The high level thoracic epidural anesthesia was performed in the sitting position, and an assistant supported both shoulders of the patient so that the patient could lower his head to the maximum (Fig. 1). The first prominent spinous process of the cervical spine, which is the C6 spinous process, was identified [11]. Referring to that, local infiltration of 2% lidocaine 2 ml was performed in the middle line between the T1 and T2 spinous processes. Then, for the loss of resistance technique, a 5 ml glass syringe was connected to a 17-G Tuohy needle (ARROW[®], Arrow International Inc., USA), and the needle was moved to the epidural space by the midline approach. When it moved into the 4.5 cm position from the skin, the plunge of the glass syringe was sucked inside, and the hanging drop method was performed at that position. As a result, the epidural space was positively identified, the loss of resistance technique to air was performed to verify that the loss of resistance was positive, and the drip infusion method showed that the

normal saline was dropping at a rate of one drop per second or higher.

After that, an 18-G epidural catheter (ARROW[®], Arrow International Inc., USA) was inserted through the Tuohy needle. The epidural catheter was inserted without particular resistance up to 3 cm inside the epidural space. After fixing the catheter, the patient's position was altered to the supine position, and 1% lidocaine 3 ml containing 1:200,000 epinephrine was injected through the catheter as the test dose. There was no change in blood pressure and heart rate at five minutes after the test injection. The sensory change on both upper arm medial sides was not accurately verified since the patient was unable to cooperate well. For epidural anesthesia, a mixture of 0.375% ropivacaine 15 ml and fentanyl 50 µg was injected through the epidural catheter. Pin-prick tests at 5, 10, 15 and 20 minutes after drug injection showed that pain had not been alleviated at all, and vital signs were not changed.

Judging that the epidural anesthesia failed, general anesthesia was performed under the agreement of the patient. To induce general anesthesia, 2% lidocaine 2 mlpropofol 2 mg/kg-atracurium 0.6 mg/kg was intravenously injected, and the anesthesia was maintained with O_2-N_2O- desflurane. The operation was carried out for 1.5 hours, and epidural anesthesia failure was reconfirmed when the patient complained of pain in the operated region in the

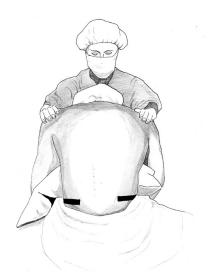

Fig. 1. Sitting position with the neck flexed and arms crossed for thoracic epidural puncture.

Fig. 2. Hemodialysis catheter insertion state and median sternotomy state due to CABG. Thin catheter is located in T1-2 intervertebral space, with contrast materials injected in soft tissue failing to demonstrate typical epidurogam.

recovery room. To find out the causes of the epidural anesthesia failure, iohexol 5 ml was injected through the epidural catheter and radiographic images were taken (Fig. 2). However, since the accurate position of the catheter was not found, cervical and thoracic computed tomography (CT) was performed after ensuring the patient that the hospital would cover the cost of the CT and receiving agreement from the patient and caregiver. CT findings revealed that the catheter had entered between T1 and T2 but failed to penetrate into the ligamentum flavum, proceeded along the T2 right lamina, and was eventually positioned within the erecter spinae muscle after converting the direction backwards (Fig. 3).

DISCUSSION

Anesthesiologists sometimes experience a situation where epidural anesthesia fails even when the loss of resistance and hanging drop methods have been successful and the catheter has been inserted without any particular difficulty [12].

Rissanen [13] and Sharrock [14] reported that pseudo loss of resistance or false positive loss of resistance may appear when the Tuohy needle is advanced to a region where a cavity has been formed due to degeneration of the interspinous ligament. Gupta et al. [15] reported pseudo positive loss of resistance due to subcutaneous emphysema generated after chest damage. Lirk et al. [16] reported that embryologically generated fissures from the lack of midline fusion of ligamentum flavum were found in the cervical spine region about 51–74% and thoracic vertebra region about 2–21%, respectively, and the mean area of fissures was 1.0 ± 0.3 mm. They also mentioned that the un– certain loss of resistance that takes place by such a fis– sure can probably cause dural puncture or spinal cord damage.

To solve this problem, Kil et al. [2] measured the depth of the epidural space by means of ultrasonic waves before operation children and infants aged seven or less, applied the drip infusion method for epidural puncture and re-

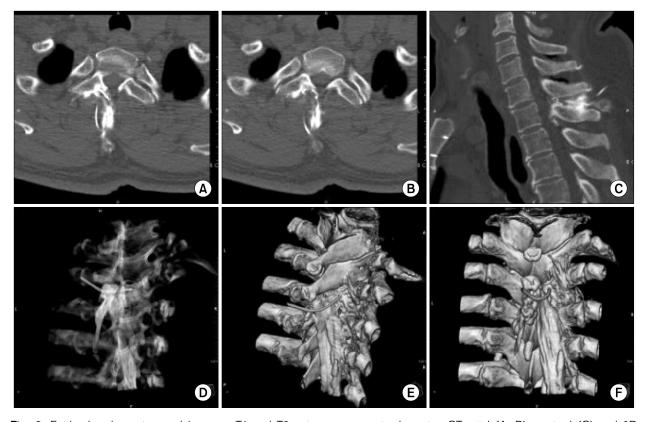

Fig. 3. Epidural catheter inserted between T1 and T2 spinous process in the spine CT axial (A, B), sagittal (C) and 3D (D-F) views. Instead of crossing ligamentum flavum, epidural catheter navigated T2 right vertebral lamina and turned to the erector spinae muscle.

ported that epidural puncture was successful by one-time trial in 179/180 patients (99.4%). Yamashita and Tsuji [17] applied the drip infusion method to identify the epidural space in 350 infants (300 in the spinal region and 50 in the thoracic vertebra region) under the age of nine and reported that it was accurately performed in 342 infants (97.7%).

However, in our case, although we performed the drip infusion method to avoid the problems of pseudo positive loss of resistance method listed previously, the Tuohy needle was unable to penetrate through the ligamentum flavum, the catheter deviated to the spinal lamina region at the entrance of the ligamentum flavum, and it proceeded into the near erecter spinae muscle, as revealed by cervical and thoracic CT. The methods used to verify accurate needle placement - hanging drop, loss of resistance, and drip infusion - were performed in the space just before the ligamentum flavum. Thus, the operator mistakenly considered this to be the epidural space and inserted the catheter, which led to the failure of the epidural anesthesia. The reason why the results from all three methods were found to be positive is unclear. As described previously, possible causes include the accompaniment of interspinous ligament degeneration or tissue breakdown by fluid overload due to chronic renal failure [18].

Clinically, epidural anesthesia sometimes fails even when the loss of resistance and hanging drop tests show positive results, and the catheter is inserted without any particular difficulty. Although C-arm guidance is employed from time to time, it is undeniably true that epidural anesthesia is most often performed without an imaging instrument. We identified the causes of epidural anesthesia failure using CT and recommend the use of C-arm guidance for epidural anesthesia, if possible, to reduce the frequency of pseudo positive cases of the loss of resistance.

REFERENCES

- Howell TK, Prosser DP, Harmer M. A change in resistance? A survey of epidural practice amongst obstetric anaesthetists. Anaesthesia 1998; 53: 238–43.
- Kil HK, Cho JE, Kim WO, Koo BN, Han SW, Kim JY. Prepuncture ultrasound-measured distance: an accurate reflection of epidural depth in infants and small children. Reg Anesth Pain Med 2007; 32: 102–6.
- 3. Rapp HJ, Folger A, Grau T. Ultrasound-guided epidural

catheter insertion in children. Anesth Analg 2005; 101: 333-9.

- Kim SH, Lee KH, Yoon KB, Park WY, Yoon DM. Sonographic estimation of needle depth for cervical epidural blocks. Anesth Analg 2008; 106: 1542–7.
- Suwa T, Inomata S, Saito S, Toyooka H. Pressure-guided method for identification of the epidural space in children. Anesthesiology 1998; 89: 546-8.
- Matsuda K, Identification of the epidural space using a drip infusion set, Masui 1977; 26: 956–7.
- Yamashita M, Tsuji M. Identification of the epidural space in children. The application of a micro-drip infusion set. Anaesthesia 1991; 46: 872-4.
- Yokoyama T, Ushida T, Yamasaki F, Inoue S, Sluka KA. Epidural puncture can be confirmed by the Quecken– stedt–test procedure in patients with cervical spinal canal stenosis, Acta Anaesthesiol Scand 2008; 52: 256–61.
- Lechner TJ, van Wijk MG, Maas AJ, van Dorsten FR, Drost RA, Langenberg CJ, et al. Clinical results with the acoustic puncture assist device, a new acoustic device to identify the epidural space. Anesth Analg 2003; 96: 1183–7.
- Tsui BC, Gupta S, Finucane B. Confirmation of epidural catheter placement using nerve stimulation. Can J Anaesth 1998; 45: 640-4.
- Lee YB, Kim SY, Park JT, Han YK, Yoon KB. On the accuracy of cervicothoracic vertebral level determination by palpation of spinous processes. Korean J Anesthesiol 1999; 37: 608–12.
- Uchino T, Hagiwara S, Iwasaka H, Kudo K, Takatani J, Mizutani A, et al. Use of imaging agent to determine postoperative indwelling epidural catheter position. Korean J Pain 2010; 23: 247–53.
- Rissanen PM. The surgical anatomy and pathology of the supraspinous and interspinous ligaments of the lumbar spine with special reference to ligament ruptures. Acta Orthop Scand Suppl 1960; 46: 1–100.
- Sharrock NE. Recordings of, and an anatomical explanation for, false positive loss of resistance during lumbar extradural analgesia. Br J Anaesth 1979; 51: 253–8.
- Gupta B, Sharma S, D'souza N, Kaur M. Pseudo loss of resistance in epidural space localization. Saudi J Anaesth 2010; 4: 117–8.
- Lirk P, Kolbitsch C, Putz G, Colvin J, Colvin HP, Lorenz I, et al. Cervical and high thoracic ligamentum flavum frequently fails to fuse in the midline. Anesthesiology 2003; 99: 1387–90.
- Yamashita M, Tsuji M. Identification of the epidural space in children. The application of a micro-drip infusion set. Anaesthesia 1991; 46: 872-4.
- Rimmelé T, Kellum JA. Oliguria and fluid overload. Contrib Nephrol 2010; 164: 39–45.