Diastema closure with direct composite: architectural gingival contouring

Yeon-Hwa Kim, Yong-Bum Cho*

Department of Conservative Dentistry, Dankook University College of Dentistry, Cheonan, Korea

ABSTRACT

One of the most challenging task in closing anterior diastema is avoiding "black triangle" between the teeth.

This paper reports a case that the closure of diastema in anterior teeth could be successfully accomplished using direct adhesive restorations and gingival recontouring. The traditional technique using Mylar strip was modified to increase the emergence profile with natural contours at the gingival-tooth interface. Mylar strip was extended out of the sulcus by approximately 1 mm high from the gingival margin, and a small cotton pellet was used to provide the emergence contour. This modified approach is acceptable for the clinical situation. [J Kor Acad Cons Dent 2011;36(6):515-520.]

Key words: Black triangle: Contact point: Diastema closure: Emergence profile: Gingival contouring
-Received 12 August 2011: revised 18 October 2011: accepted 18 October 2011-

INTRODUCTION

Anterior diastema may compromise the harmony of a patient's smile. Among the suggested options for diastema closure such as orthodontics, restorative dentistry, and prosthodontics, it is appreciable that restorative approach is the simplest, fastest, most predictable, and lowest solution. But, handling composite freehand requires skillful practice and it may be considered as a disadvantage to some operators. Also, one of the difficulties encountered is closing diastema without creating "black triangles". It is especially difficult with wide gingival embrasure and thick gingival biotype. To prevent the formation of a black triangle between the teeth when closing diastema, it requires careful considerations in the

gingival architecture based on the concepts of cervical contouring and location of the contact point.

A number of studies were conducted to investigate the factors that influence the presence of the interdental papilla. The last long been known that the distance from the contact point (CP) to the alveolar bone crest (BC) is a significant determinant in whether a papilla will fill the interdental space. Tarnow *et al.* reported that interdental papilla were often present when the CP-BC distance was 5 mm. The last statement of the last st

In order to determine the appropriate location of the contact point, a non-invasive method to measure the distance between the bone crest and the gingival crest was accomplished. Also, the traditional technique using Mylar strip was modified to increase the emergence profile with natural contours at the gingi-

Kim YH, DDS, Graduate Student; Cho YB, DDS, PhD, Professor, Department of Conservative Dentistry, Dankook University College of Dentistry, Cheonan, Korea

*Correspondence to Yong-Bum Cho, DDS, PhD.

Professor, Department of Conservative Dentistry, Dankook University College of Dentistry, 201 Manghyang-ro, Dongnam-gu, Cheonan, Korea 330-714

TEL, +82-41-550-1966; FAX, +82-41-550-1963; E-mail, raindrop@dku.edu

Copyright © 2011 Korean Academy of Conservative Dentistry

val-tooth interface. This paper is to describe a case report in which the diastema closure was accomplished using direct adhesive restorations and gingival tissue recontouring technique.

CASE REPORT

A 30-year-old male came to the department of conservative dentistry, Dankook university dental hospital, complaining about the space in the middle of front teeth. A clinical examination revealed 2 mm space between maxillary central incisors, with favorable gingival hygiene (Figure 1). The patient didn't want orthodontic or prosthodontic considerations. The treatment plan to attain an esthetically favorable relation between the maxillary anterior teeth involved closing the diastema, nonsurgical gingival contouring of the interdental papilla using composite resin restorations.

A small piece of a temporary radiopaque material (Caviton, GC, Tokyo, Japan) was located between the teeth for the landmark of determining the proper position of the contact point. Periapical radiographs were taken by using a paralleling technique with a film holder (XCP,Dentsply-Rinn, Elgin, IL, USA). Files were transferred to a personal computer and examined with a resolution of 1,024 × 768 pixels (Figure 2a). The length from the most coronal por-

tion of the crestal bone to the radiopaque material was measured with the Photoshop CS2. Also, the length from the bottom of the radiopaque material to incisal edge of the central incisors was measured.

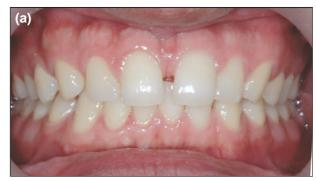

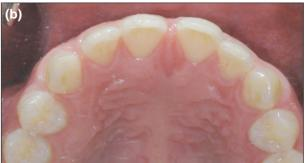

Figure 1. Preoperative intraoral photographs.

(a) Frontal view, (b) Occlusal view.

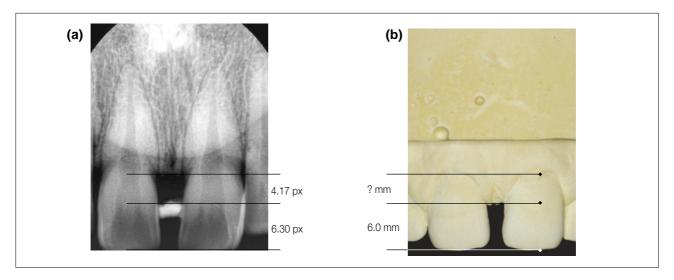

Figure 2. The length was obtained from the ratio, comparing values of radiograph and the cast.

A study model was fabricated to measure the actual length between the top of the papilla and incisal edge of the central incisors. The actual length between the crestal bone and the top of papilla was calculated using a proportional expression. The actual papilla length was 3.97 mm (Figure 2b). Based on the distance, the contact point was defined approximately 5.0 mm from the bone crest. The study model was mocked up so that a plan of proposed esthetic treatment could be presented to the patient. The analysis of the length and the width of the upper central incisors demonstrated an unfavorable proportion after the closure with composite resin (Figure 3). But, the patient was satisfied with the result of the study model. Therefore, the closure using direct composite resin was decided.

In this case, because of the large space and thick gingival biotype, the increase of emergence profile was difficult. Willhite suggested the diastema closure using a narrowed Mylar strip and cotton pellet to increase the emergence profile and gingival tissue recontouring. Accordingly, this procedure was applied in this case. The patient was anesthetized, and teeth were isolated with insertion of a gingival retraction cord (Figure 4a). A Mylar strip was cut lengthwise to extend out of the sulcus by approximately 1 mm and then was placed in a particular fashion. The narrowed strip was fully seated into the sulcus and a small cotton pellet was placed between the tooth and the Mylar strip, and gently packed into the sulcus (Figure 4b). After 5 minutes, cotton pellet was removed to gain the empty space through the gingi-

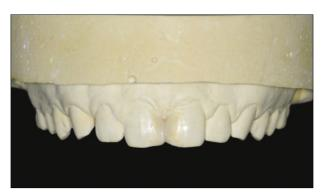

Figure 3. The dental cast was waxed up to establish the shape of the restoration.

val contouring (Figure 4c).

The narrowed Mylar strip was then set aside. The tooth surface was etched with 37% phosphoric acid for 15 seconds. After water rinsing followed by the application of an adhesive, the narrow Mylar strip was replaced, and the tooth was built up with composite resin, shade A2 (Filtek Z-250 Universal Restorative, 3M ESPE, St. Paul, MN, USA). After curing, the Mylar strip was released and the first increment checked. The narrowed Mylar strip was used for gingival contour to the contact point and the remaining contour was sculpted using a full width Mylar strip (Figure 5a). Finishing and polishing were accomplished with Sof-Lex disks and Sof-Lex strips (3M ESPE, Figure 5b). Same procedures were carried out on the opposite tooth (Figure 5c).

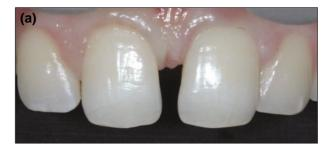

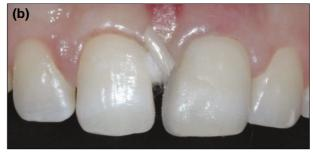

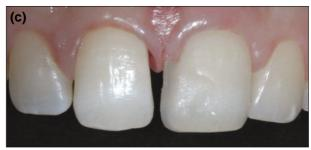

Figure 4. (a) Isolation with a retraction cord, (b) The strip was fully seated and a small cotton pellet was placed, (c) After removal, leaving the space.

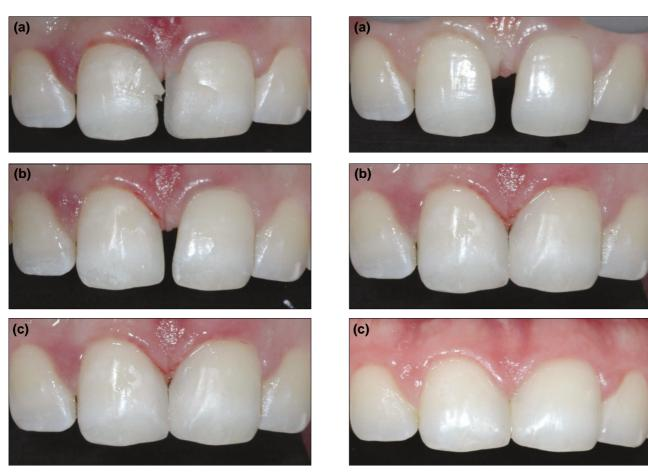

Figure 5. (a) After resin build up to the contact point, (b) Completion of resin build-up of #11, (c) Completion of resin build-up of #21.

Figure 6. (a) Preoperative photograph, (b) Postoperative photograph, (c) Follow-up after 3 months.

Diastema closure in central incisors can be successfully accomplished using direct adhesive restorations and gingival re-contouring (Figures 6a, 6b, 7). After 3 months later, interdental space was filled with interdental papilla (Figure 6c).

DISCUSSION

Diastema closure with direct resin is a recommended procedure, which is frequently accomplished in clinic. However, in cases where there is a wide space between the teeth, the simple closure may not offer a natural and pleasant solution to the patient. The remodeling with composite resin can solve the problem of tooth architecture, but because of an unwanted black triangle between the teeth, such remodeling

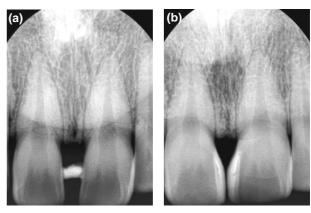

Figure 7. (a) Preoperative periapical radiograph, (b) Postoperative periapical radiograph.

may not solve the problem of gingival architecture.²

In this case, it is necessary to choose procedures that induce the formation of interdental papilla between the teeth, reestablishing harmony between soft and hard tissues. According to studies, when the distance between the contact point and the bone crest is of 5.0 mm or less, interdental papilla is present. A soft temporary radiopaque restorative material, periapical radiographs and study model were used to verify the papilla length. Based on such a distance, the contact point was defined as being at approximately 5.0 mm from the bone crest.

De Araujo et al. inserted a needle into the gingival tissue until reaching the bone crest. 10 A rubber stop was used to indicate the penetration depth of the needle in the tissue. But, this method is needed to anesthetize, and is painful. The method using a soft temporary radiopaque restorative material and periapical radiographs is non-invasive and more useful. Lee et al. validated a method of measuring the length of the interdental papilla non-invasively, using radiopaque material and a periapical radiograph. 11 They used a 5 mm metal ball attached to the teeth for reference material. Martegani et al. used a self-made resin device carrying the 5 mm radiographic metal piece. In this case, the actual length of study model was used to verify magnification. Study model was also used for a correct diagnosis and treatment planning.

The narrowed Mylar strip and cotton pellet were useful for controlling emergence and gingival contour. The narrowed Mylar strip was easy to access of resin instrument and improved visibility. A small cotton pellet reduced capacity to relapse into original gingival shape and provided some additional working time for composite placement. Therefore, this modified approach is acceptable for the clinical situation.

Conflict of Interest: No potential conflict of interest relevant to this article was reported.

REFERENCES

- 1. Blatz MB, Hürzeler MB, Strub JR. Reconstruction of the lost interproximal papilla-presentation of surgical and nonsurgical approaches. *Int J Periodontics Restorative Dent* 1999:19:395-406.
- Helvey GA. Closing diastemas and creating artificial gingiva with polymer ceramics. Compend Contin Educ Dent 2002:23:983-998.
- 3. Tarnow DP, Magner AW, Fletcher P. The effect of the distance from the contact point to the crest of bone on the presence or absence of the interproximal dental papilla. *J Periodontol* 1992:63:995-996.
- Kurth JR, Kokich VG. Open gingival embrasure after orthodontic treatment in adults: prevalence and etiology. Am J Orthod Dentofacial Orthop 2001:120:116-123.
- 5. Wu YJ, Tu YK, Huang SM, Chan CP. The influence of the distance from the contact point to the crest of bone on the presence of the interproximal dental papilla. *Chang Gung Med J* 2003:26:822-828.
- 6. Cho HS, Jang HS, Kim DK, Park JC, Kim HJ, Choi SH, Kim CK, Kim BO. The effects of interproximal distance between roots on the existence of interdental papillae according to the distance from the contact point to the alveolar crest. *J Periodontol* 2006:77: 1651-1657.
- Martegani P, Silvestri M, Mascarello F, Scipioni T, Ghezzi C, Rota C, Cattaneo V. Morphometric study of the interproximal unit in the esthetic region to correlate anatomic variables affecting the aspect of soft tissue embrasure space. J Periodontol 2007:78:2260-2265.
- Chang LC. Assessment of parameters affecting the presence of the central papilla using a non-invasive radiographic method. J Periodontol 2008:79:603-609.
- 9. Willhite C. Diastema closure with freehand composite: controlling emergence contour. *Quintessence Int.* 2005:36:138-140.
- 10. De Araujo EM Jr, Fortkamp S, Baratieri LN. Closure of diastema and gingival recontouring using direct adhesive restorations: a case report. *J Esthet Restor Dent* 2009:21:229-240.
- 11. Lee DW, Kim CK, Park KH, Cho KS, Moon IS. Non-invasive method to measure the length of soft tissue from the top of the papilla to the crestal bone. J Periodontol 2005:76:1311-1314.

국문초록

레진 직접법을 이용한 치가이개의 수복: 치은 형태 회복술

김연화·조용범*

단국대학교 치과대학 치과보존학교실

전치부 치간이개를 치료할 때 가장 어려운 것은 레진으로 축성 후 치아 사이의 "black triangle" 없이 치간공극을 메우는 것이다. 이를 위해서는 치경부 형태와 접촉점의 위치에 기초하여 치은 형태를 결정하는 것이 중요하다. 이 증례보고는 적절한 접촉점을 형성하기 위해 비침습적 방법을 사용하여 접촉점의 위치를 설정하였다.

또한 치은-치아 사이에 위치한 Mylar strip을 이용한 기존의 방법을 바꾸어 자연스러운 형태를 갖도록 변형하였다. Mylar strip을 치은연 상방으로 약 1 mm 정도 되게 치은열구에 위치시키고 작은 면구를 치은과 그 사이에 위치시켜 출현윤곽 (emergence contour)을 부여하였다. 이와 같은 변형된 방법은 적절한 출현윤곽과 치은형태를 형성하는데 유용하였으며, 임상 적용에 유효하였다.

주요단어: 접촉점; 출현윤곽; 치간이개; 치은형성