# Angioleiomyoma of the Nasal Septum: A Case Report

Joon-Hyuk Choi, Jun-Mo Kim, Yong-Dae Kim\*

Department of Pathology and \*Department of Otorhinolaryngology College of Medicine, Yeungnam University, Daegu, Korea

### -Abstract-

Angioleiomyoma of the sinonasal tract is a rare benign tumor. We report a case of angioleiomyoma of the nasal septum in a 51-year-old woman who complained of frequent epistaxis for 3 months. Surgicalexcision was performed. The excised specimen was  $0.7 \times 0.5 \times 0.4$  cm in size, well circumscribed, grayish white, rubbery, and soft. Histological examination showed thick-walled blood vessels and smooth muscle cell proliferation. No nuclear atypia or mitoses were present.

Key Words: Angioleiomyoma, Vascular leiomyoma, Nasal cavity

#### Introduction

Angioleiomyoma (vascular leiomyoma) is an uncommon, benign tumor. It usually occurs on the extremities, especially the lower extremities.<sup>1)</sup> Occurrence in the nasal cavity is extremely rare.<sup>2)</sup> There is a peak of occurrence in the 6th decade. The turbinates are affected most frequently.<sup>2)</sup> Angioleiomyomas are characterized by mature, well-differentiated smooth muscle cells mixed with thick-walled vessels.<sup>3)</sup> Angioleiomyomas of the nasal cavity have rarely been described in the English literature.<sup>4-7)</sup> To our knowledge, seven cases of angioleiomyoma of the nasal cavity have been reported in the Korean literature.<sup>8-12)</sup> We report a case of angioleiomyoma that occurred in the nasal septum of a 51-year-old woman and offer a review of the relevant medical literature.

### Case Report

A 51-year-old woman presented with frequent

책임저자 : Joon-Hyuk CHoi, Department of Pathology, Yeungnam University College of Medicine, 317-1, Daemyungdong, Nam-gu, Daegu Tel: (053) 620-3335. Fax: (053) 656-1429, E-mail: joonhyukchoi@ynu.ac.kr - Angioleiomyoma of the Nasal Septum: A Case Report -

Reference	Age/Sex	Size (cm)	Site	Symptoms
Lee et al. <sup>8)</sup>	45/F	1.0	Left inferior turbinate	Epistaxis
Lee et al. <sup>9)</sup>	40/M	$1.5 \times 1.0 \times 1.0$	Left nasal dorsum	Nasal mass
Kim <i>et al.</i> <sup>10)</sup>	60/F	2.0×1.2×0.9	Right inferior turbinate	Rhinorrhea, sneezing
Park <i>et al.</i> <sup>11)</sup>	42/F	1.4	Left nasal vestibule	Epistaxis
Park et al. <sup>11)</sup>	67/M	2.0×1.5	Left lateral nasal wall	Nasal obstruction
Kim <i>et al.</i> <sup>12)</sup>	70/F	2.5×1.5	Left inferior turbinate	Epistaxis, headache
Present case	51/F	0.7×0.5×0.4	Left nasal septum	Epistaxis

Table 1. Summary of angioleiomyoma of the nasal cavity in Korean literature

epistaxis for 3 months. She had suffered from snoring, occasional headaches, and nasal dryness. She had no prior surgical history. On physical examination, a 0.7 cm, papillomatous mass was present at the left anterior nasal septum. Laboratory findings were within normal limits. On plain radiologic examination, no specific lesion was found. The clinical impression was a nasal papilloma. The mass was excised. It measured 0.7 ×  $0.5 \times 0.4$  cm in size. On sectioning, the cut surface was well-circumscribed, grayish white, rubbery, and soft(Fig. 1). No capsulation

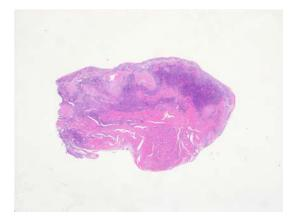

Fig. 1. Whole mount section. The tumor is well circumscribed (Hematoxylin-eosin stain, ×10).

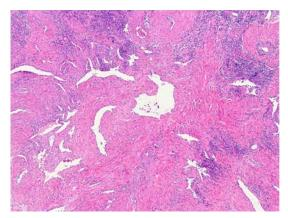

Fig. 2. Microscopic finding. The tumor is composed of thick-walled vessels and smooth muscle cells proliferation. Lymphocytes and plasma cells are infiltrated (Hematoxylin-eosin stain, ×40).

was noted. On histological examination, the tumor was characterized by thick-walled blood vessels and smooth muscle cell proliferation (Fig. 2). Lymphocytes and plasma cells infiltrated the subepithelial connective tissue. The smooth muscles of the thick-walled blood vessels blended with the surrounding smooth muscle tissue of the tumor (Fig. 3). The smooth muscle cells were spindle-shaped and had cigar-shaped, blunt-ended nuclei with eosinophilic cytoplasm. No

– Joon Hyuk Choi · Jun Mo Kim · Yong Dae Kim –

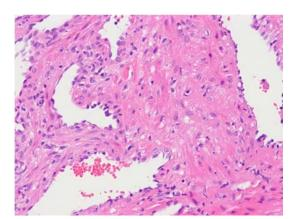

Fig. 3. Microscopic finding. The smooth muscle in the wall of the vessels blends with surrounding smooth muscle tissue of the tumor. The smooth muscle cells have cigar-shaped, blunt ended nuclei with eosinophilic cytoplasm (Hematoxylin-eosin stain, ×200).

mitoses or nuclear atypia were present, and no necrosis was noted. On immunohistochemical staining, the smooth muscle cells showed diffuse positivity for smooth muscle actin and were negative for CD34, estrogen receptor, and progesterone receptor(Fig. 4).

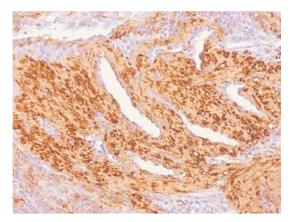

Fig. 4. Microscopic finding. The smooth muscle cells are positive for smooth muscle actin (Immunohistochemical stain, ×100).

The endothelial cells of the thick-walled blood vessels were positive for CD34. A histopathological diagnosis of angioleiomyoma was made. The patient has remained recurrence-free over a period of 6 months.

## Discussion

Angioleiomyomas account for approximately 4.4% of all benign soft tissue tumors.<sup>1)</sup> Most angioleiomyomas occur in the extremities, especially the lower extremities. Angioleio-myomas of the sinonasal tract are very rare. Although subcutaneous angioleiomyomas are commonly painful, tumors occurring in the nasal cavity are not known to be painful.<sup>10)</sup>

Grossly, angioleiomyomas are sharply demarcated, spherical, gray-white or brown nodules, and most of them are less than 2 cm in diameter.<sup>1)</sup> Histologically, angioleiomyomas are composed of thick-walled blood vessels and smooth muscle cell proliferations. Angioleiomyomas are classified into three subtypes according to the dominant histologic pattern; solid, venous, or cavernous. According to this classification, the angioleiomyomas reported by Hachisuga et al.<sup>13)</sup> were classified into 374 cases (66%) of the solid type, 127 cases (23%) of the venous type, and 61 cases (11%) of the cavernous type. The present case was venous type.

Most of the cases reported in the nasal cavity have derived from the inferior or middle turbinate. A summary of angioleiomyomas of the nasal cavity reported in the Korean literature is shown in Table 1. Tumor locations included the inferior turbinate in three patients, nasal dorsum in one patient, nasal vestibule in one patient, lateral nasal wall in one patient, and nasal septum in one patient. Symptoms included epistaxis in four patients, nasal mass in one patient, rhinorrhea and sneezing in one patient, and nasal obstruction in one patient. Tumor sizes ranged from 0.7 cm to 2.5 cm (mean, 1.6 cm).

The origin of angioleiomyomas of the sinonasal area is uncertain. They may arise from smooth muscle elements in the nasal cavity or from embryonic tissue remnants.<sup>14)</sup> In the nasal cavity, smooth muscles are present as either the piloerector muscles of the vestibule or in the walls of blood vessels. The blood vessels in angioleiomyomas are difficult to classify because they are not altogether typical of veins or arteries.<sup>15)</sup> Their thick walls and small lumens are reminiscent of arteries, but they consistently lack internal and external elastic laminae.

Marioni et al.<sup>14)</sup> described a case of a progesterone receptor-positive, estrogen receptornegative nasal angioleiomyoma and suggested that the growth of this tumor may be hormone-dependent. Progesterone receptors may influence angioleiomyoma development.<sup>13, 16)</sup> In the present case, the tumor showed negativity for both progesterone receptors and estrogen receptors. On cytogenetic studies, angioleiomyomas have near-diploid karyotypes, but no consistent abnormalities have been detected.<sup>1)</sup>

The differential diagnosis of angioleiomyoma includes glomus tumor, angiolipoma, and leiomyosarcoma.<sup>3)</sup> In glomus tumors, the constituent cells are round rather than elongate, and the cytoplasm is not fibrillar. Fat may be found in angioleiomyomas,<sup>17)</sup> and this can cause them to be confusedwith angiolipomas. However, angiolipomas lack smooth muscle, and thrombi are commonly present in the vessels of angiolipomas. Angioleiomyomas can be distinguished from leiomyosarcomas by the characteristic vessels, small size, and lack of mitotic activity and nuclear atypia.

Angioleiomyomas are benign, but very rarely they can recur locally after simple excision. Simple local excision is curative. In the series of Hachisuga et al,<sup>13)</sup> only two patients had recurrence, although their follow-up data were incomplete. The patient in the current study showed no evidence of recurrence at the 6-month follow-up visit.

In summary, angioleiomyomas may be rarely encountered in the nasal cavity. Clinically, they present as small nodules. Surgical excision is important for diagnosis and treatment.

# 요 약

혈관평활근종은 주로 팔다리에 발생하는 양

– Joon Hyuk Choi · Jun Mo Kim · Yong Dae Kim –

성 종양으로 비강에 발생하는 경우는 매우 드 물다. 저자들은 코중격에 발생한 혈관평활근종 1예를 경험하였기에 문헌 고찰과 함께 보고한 다. 51세 여자가 잦은 코피를 주소로 내원하였 다. 왼쪽 코중격에 경계가 좋은 종괴가 관찰되 었다. 종괴에 대한 절제를 시행하였다. 절제된 종괴는 0.7 × 0.5 × 0.4 cm 크기였으며 회백 색을 띠었다. 조직학적으로 종괴는 두꺼운 혈 관벽을 가진 혈관과 민무늬근육세포의 증식으 로 구성되어 있었다. 민무늬근육세포는 방추형 으로 시가형태의 핵을 가졌으며 세포질은 호산 성이었다.

#### References

- Hashimoto H, Quade B. Angioleiomyoma. In: Fletcher CDM, Unni K, Mertens F. WHO classification of tumors. Pathology and genetics of tumors of soft tissue tumours. Lyon: IARC Press; 2002. p.128–9.
- Fanburg-Smith JC, Thompson LDR. Benign soft tissue tumors. In: Hamilton SR, Aaltonen LA. WHO classification of tumors. Pathology and genetics of tumors of head and neck tumours. Lyon: IARC Press; 2005. p.46.
- Kempson RL, Fletcher CDM, Evans HL, Hendrickson MR, Silbey RK: Atlas of tumor pathology. Tumor of the soft tissues. 3rd series, Washignton, D.C: AFIP; 2001. p.242–3.
- Sawada Y. Angioleiomyoma of the nasal cavity. J Oral Maxillofac Surg 1990 Oct;48 (10):1100-1.
- Khan MH, Jones AS, Haqqani MT. Angioleiomyoma of the nasal cavity – report of a case and review of the literature. J Laryngol Otol 1994 Mar;108(3):244-6.
- 6. Nall AV, Stringer SP, Baughman RA. Vascular

leiomyoma of the superior turbinate: first reported case. Head Neck 1997 Jan;19(1):63-7.

- Campelo VE, Neves MC, Nakanishi M, Voegels RL. Nasal cavity vascular leiomyoma: case report and literature review. Rev Bras Otorrinolaringol (Engl Ed) 2008 Jan-Feb;74(1): 147–50.
- Lee HM, Kim JM, Chu HS, Lee SH. A Case of Angiomyoma of the inferior turbinate. Korean J Otolaryngol – Head Neck Surg 2002 Dec;45(12):1193–5.
- Lee KH, Cho JS, Lee IY, Chang MK. A case of angioleiomyoma of the nasal dorsum. Korean J Otolaryngol – Head Neck Surg 2003 Jan;46(1):85–7.
- Kim SJ, Hong SH, Roh MS. Angioleiomyoma of the nasal cavity: a case report. Korean J Pathol 2004 Jun;38(3):181–3.
- Park CS, Cho JH, Kim SW, Park YJ. Two cases of angioleiomyoma arising from the lateral nasal wall. J Rhinol 2005 May;12(1): 58–61.
- Kim YH, Youn SJ, Lee YJ, Kim JS. A case of angiomyoma of the inferior turbinate. J Rhinol 2008 May;15(1):62–4.
- Hachisuga T, Hashimoto H, Enjoji M. Angioleiomyoma. A clinicopathologic reappraisal of 562 cases. Cancer 1984 Jul 1;54(1):126–30.
- Marioni G, Marchese-Ragona R, Fernandez S, Bruzon J, Marino F, Staffieri A. Progesterone receptor expression in angioleiomyoma of the nasal cavity. Acta Otolaryngol 2002 Jun;122 (4):408–12.
- Weiss SW, Goldblum JR: Enzinger and Weiss's soft tissue tumors. 5th ed. St. Louis: Mosby; 2008. p520–2.
- Di Tommaso L, Scarpellini F, Salvi F, Ragazzini T, Foschini MP. Progesterone receptor expression in orbital cavernous hemangiomas. Virchows Arch 2000 Mar;436

- Angioleiomyoma of the Nasal Septum: A Case Report -

(3):284-8.

17. Murono S, Ohmura T, Sugimori S, Furukawa M. Vascular leiomyoma with abundant adipose cells of the nasal cavity. Am J Otolaryngol 1998 Jan-Feb;19(1):50-3.