

Viability of preserved *Cryptosporidium baileyi* oocysts

Chan-Gu SURL¹⁾, Se-Min KIM¹⁾ and Hyeon-Cheol KIM^{2)*}

¹⁾Department of Veterinary Medicine, College of Veterinary Medicine, Chonbuk National University, Jeonju, 561-756,

²⁾Department of Parasitology, College of Animal Resources Sciences, Kangwon National University, Chuncheon 200-701, Korea

Abstract: The present study was undertaken to determine the viability and infectivity of oocysts of *Cryptosporidium baileyi* that had been stored from 1 to 40 months at 4°C preserved in 2.5% potassium dichromate solution. Oocysts of *C. baileyi* were purified from the feces of experimentally infected chickens using discontinuous sucrose gradients. Subsequently, the purified oocysts were suspended in 2.5% potassium dichromate solution at a concentration of 1×10^7 organism/ml, and their viabilities were assessed by nucleic acid staining, histologic examination, and infectivity to 2-day-old chickens. All chickens inoculated with oocysts that had been stored for 1-18 months developed patent infections, while chickens infected with older oocysts remained uninfected. Between 5.8% and 82.2% of the oocysts, stored at 4°C in 2.5% potassium dichromate solution, were found to be viable, as determined by nucleic acid staining. Parasite colonization in the bursa of Fabricius was detected in the microvillus border of bursal epithelium. The finding that *C. baileyi* oocysts remain infective to chickens for at least 18 months offers important time-saving advantages to investigators who frequently require large numbers of oocysts.

Key words: *Cryptosporidium baileyi*, chicken, viability

INTRODUCTION

Cryptosporidium baileyi is a coccidian parasite that infects the microvillous regions of the digestive tract, the respiratory tract, and the conjunctiva, causing the loss of epithelial cells and the infiltration of adjacent lamina propria by inflammatory cells. Rhee et al. (1997) reported that *C. baileyi* infection produces diffuse chronic superficial purulent bursitis with mild to moderate lymphocyte depletion in the lymphoid follicles of bursa of Fabricius (BF) in young chickens. *C. baileyi* infection has an immunosuppressive effect on Newcastle disease, infectious bronchitis, and on *Brucella abortus* in young chickens. It is possible that *C. baileyi* infection suppresses the development of

humoral immunity in chicks. Today, *Cryptosporidium* spp. are ubiquitously distributed in world and the disease has been described in over 79 host species (Mosier and Oberst, 2000). Cryptosporidiosis is recognized as an important food and waterborne disease, which may have significant consequences for public health (Lorenzo-Lorenzo et al., 1993). In birds, cryptosporidiosis can cause respiratory or enteric infections, and the parasite has been reported in over 30 bird species (Sreter and Varga, 2000). Despite the high prevalence and clinical significance of cryptosporidiosis in broiler chickens, no effective chemotherapy, vaccine, or other control method is available (Sreter et al., 1997). Thus, knowledge of factors affecting the survival and infectiveness of *Cryptosporidium baileyi* oocysts are important with respect to epidemiology and infection control, as well as for the more mundane purpose of storing

• Received 9 September 2003, accepted after revision 5 November 2003.

*Corresponding author (e-mail: advs@kangwon.ac.kr)

organisms for research purposes.

Oocysts of *Cryptosporidium* spp. used for experimental purpose are commonly stored in 2.5% potassium dichromate solution at 4°C. According to Yang et al. (1996), *C. parvum* oocysts stored under these conditions remain infectious to mice for at least 18 months. Rhee and Park (1996) reported that *C. muris* oocysts stored at 5°C lost their infectiveness as early as 6.5 months and that oocysts stored at -70°C were successfully maintained for 15 months. However, the preservation of *C. baileyi* oocysts was unsuccessful. Our investigation was undertaken to determine the viability of *C. baileyi* after the oocysts had been stored for 1-40 months under the conditions described above, in 2-day-old chickens.

MATERIALS AND METHODS

Animals and parasites

In the present study, two-day-old chickens were used. The *C. baileyi* oocysts used in this study were originally isolated from the domestic chicken, *Gallus gallus*, and serially passed to 2-day-old SPF chickens after an interval of 2 months (Rhee et al., 1991). To produce oocysts for preservation, 2-day-old SPF chickens were inoculated orally with 1×10^6 *C. baileyi* oocysts, and oocysts were purified from feces using discontinuous sucrose gradients (Arrowood and Sterling, 1987). The purified oocysts were divided into 20 aliquots (2×10^7 oocysts/aliquot) and stored in 2.5% potassium dichromate solution at 4°C. Prior to infecting chickens, the oocysts were washed with distilled water (DW) to remove the potassium dichromate. To examine the viability of *C. baileyi*

oocysts, 45 chickens were randomly divided into three groups of 15, and housed in different isolation cages (Table 1). The first group of chickens was infected with preserved *C. baileyi* oocysts, the second group with freshly harvested oocysts, and the third group served as a control and was untreated. Each chicken was inoculated intragastrically with 1×10^6 purified oocysts in a volume of 200 μ l of DW. These experiments were performed during the experimental period at intervals of 2 months.

The animals were housed in wire-floored cages, and the cages were placed on trays containing a 5mm depth of 1.8% potassium dichromate solution to prevent feces from drying out. For histologic examination, 5 chickens were sacrificed from each group at 10-days postinoculation (PI).

Viability assay

The viability of preserved oocysts was determined by nucleic acid staining, histology and by their ability to develop patent infections in chickens.

1. Nucleic acid staining

Using the procedure described by Kim and Healey (2001), preserved 1×10^5 oocysts were incubated with 250 μ moles the nucleic acid dye SYTO-9 (Molecular Probes, Eugene, Oregon) in microcentrifuge tubes at 37°C for 60 min in the dark. Oocysts were examined then under fluorescent microscopy, and a total of 200 intact oocysts and/or empty shells were counted: Positive staining represents dead cells. The percentages of viable oocysts were calculated according to the equation: $\{(number\ unstained\ oocysts) \div (number\ oocysts - number\ empty\ shells)\} \times 100$. Five determinations were performed per sample.

Table 1. Experimental design

Group	Infection	Oocyst shedding intensities	Histologic examination	Treatment
1 ^{a)}	preserved oocysts	7-14 days (10) ^{c)}	10-days (5) ^{d)}	Experimental
2 ^{b)}	Freshly harvested oocysts	7-14 days (10)	10-days (5)	Positive control
3	-	7-14 days (10)	10-days (5)	Normal control

^{a)}The chickens of group 1 were inoculated intragastrically with 1×10^6 oocysts after preservation (2-40 months) at intervals of 2-months, respectively.

^{b)}The chickens of group 2 were infected with freshly harvested oocysts at intervals of 2-months, respectively.

^{c)}Fecal collection from 10 chickens.

^{d)}Five chickens were sacrificed.

2. Oocyst shedding in infected chickens

Rhee et al. (1991) reported that a large number of oocysts were found in fecal samples obtained from inoculated chickens on days 8-14 PI. To monitor the oocyst shedding discharge rate, fecal collection from the 10 chickens of all groups was started on day 7 and continued daily until the 14th days PI. The volume of collected fecal samples has not considered because the chickens were removed from their cages and held in a laminar hood to allow collection of all fecal samples. Feces were sieved through a succession of steel mesh screens, the smallest of which had a pore size of 250 μm . Subsequently, oocysts were harvested using discontinuous sucrose gradients, and washed in 0.025 M phosphate buffered saline. The purified oocysts were then resuspended in 2.5% potassium dichromate solution and stored at 4°C and later counted using a hemocytometer under a microscope.

3. Histologic examination

Chickens were necropsied at day 10 PI. BFs obtained from each bird were fixed in 10% formalin, embedded in paraffin, sectioned, and stained with hematoxylin-eosin. Tissue samples were examined by randomly selecting 5 follicles and counting the number of parasites on each epithelium. The average number of parasites per follicle was then calculated. The index of infection was determined on a scale of 0 to 3 as follows: 0 = no parasite observed; 1 = small numbers of parasites focally distributed in the tissues (10% of the tissue colonized); 2 = moderate numbers of parasites widely distributed throughout the tissues (10% to 50% of the tissue colonized); 3 = large numbers of parasites widely distributed throughout the tissues (> 50% of the tissue colonized).

RESULTS

Fig. 1 shows the viability of preserved oocysts, as determined by nucleic acid SYTO-9 staining. The percentage of live oocysts in the fresh sample was $88.4\% \pm 2.58$ before preservation. After 18 months of preservation at 4°C in 2.5% potassium dichromate solution, oocyst viability did not decrease, whereas all the oocysts treated at 37°C for 60 min were dead (data

not shown). However, the viability of oocysts preserved for 20 months was significantly reduced ($5.8\% \pm 1.87$) versus fresh oocysts ($88.4\% \pm 2.58$), 22-40 months old oocysts was 0%.

Infection intensities were determined by

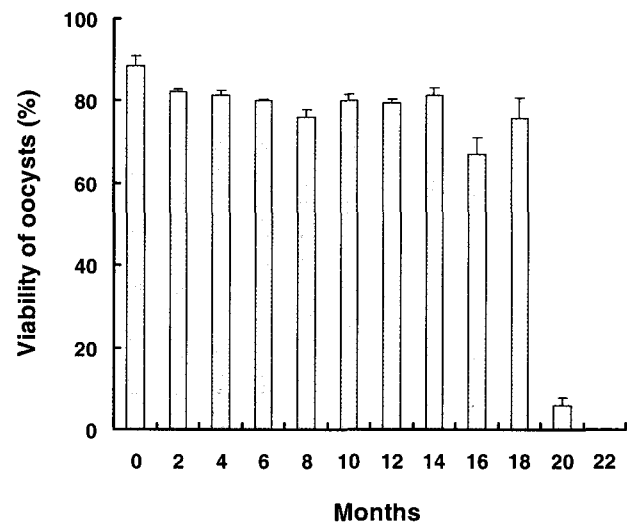

Fig. 1. Viability of preserved *Cryptosporidium baileyi* oocysts by nucleic acid dye SYTO-9 stain. *C. baileyi* oocysts had been stored at 4°C in 2.5% potassium dichromate. Data are presented as the mean + SD.

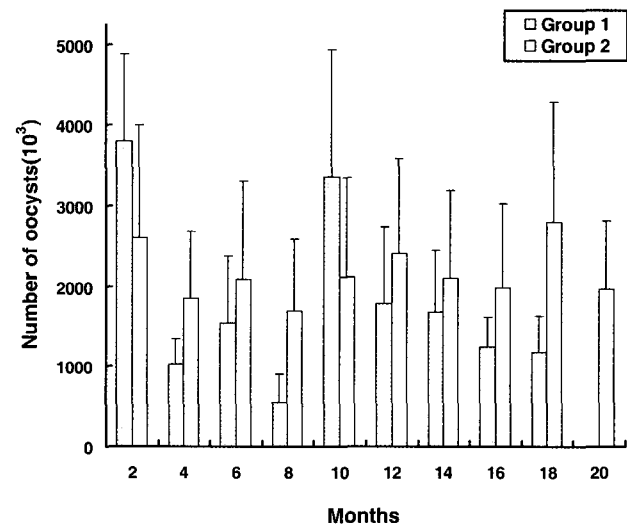

Fig. 2. Patterns of *Cryptosporidium baileyi* oocysts shedding intensity in the chickens of groups 1 (experimental) and 2 (positive control). The first group of chickens was infected with preserved oocysts, the second group with freshly harvested oocysts. Data are presented as the mean + SD.

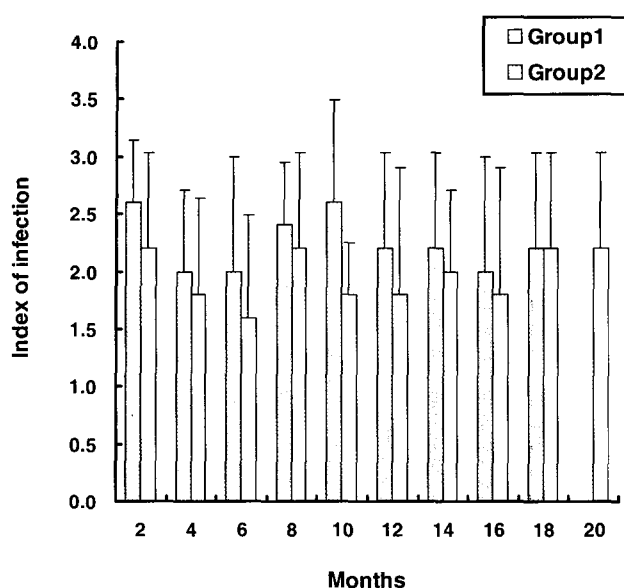

Fig. 3. Parasite colonization of the bursa of Fabricius in the chickens (Groups 1 and 2). The index of infection was determined as follows: 0, no parasite observed; 1, small numbers of parasites (10% of the tissue colonized); 2, moderate numbers of parasites (10 to 50% of the tissue colonized); 3, large numbers of parasites (> 50% of the tissue colonized). Data are presented as the mean + SD.

quantifying oocyst shedding (Fig. 2). The oocyst shedding intensities of group 1 were not significantly different, from those of group 2. The chickens of group 1, which were infected with 2-18 month preserved oocysts, continued to discharge large numbers of oocysts in their feces during the experimental period, as did chickens of the group 2, but chickens infected with 20-40 months old oocysts and control chickens (uninoculated) remained uninfected.

As shown in Fig. 3, on day 10 PI, the developmental presence of *C. baileyi* was detected in the microvillous border of the bursal epithelium of chickens in groups 1 and 2. The scores of parasite colonization in the bursa of Fabricius were not different throughout the experimental period. Infection was mediated via heterophils infiltrating the epithelium and adjacent lamina propria. No *C. baileyi* was observed in the uninoculated chickens.

DISCUSSION

In general, the storage of protozoa at low temperature is a highly effective means of long-term preservation. Although the effects of different preservatives on the viability of *C. parvum* oocysts have been reported (Robertson et al., 1992), the most commonly used and possibly the best preservative is 2.5% potassium dichromate solution (Fayer et al., 1990), and its effect on the viability of *C. parvum* oocysts is not well established. Earlier reports indicated that, while *C. parvum* oocysts began to lose infectivity at 4 to 6 months when stored at 4°C in this preservative (Sherwood et al., 1982), others remained viable for 6-9 months (Fayer et al., 1990).

On the other hand, oocysts of *C. parvum* were infective in immunosuppressed adult C57BL/6N mice after storage for 18 months, at 4°C in 2.5% potassium dichromate solution (Yang et al., 1996). Rhee and Park (1996) reported that *C. muris* oocysts stored at 5°C in 2.5% potassium dichromate solution lost their ability to infect at 6.5 months. However, to the best of our knowledge, no studies on the infectiveness of preserved *C. baileyi* oocysts have been conducted.

This study shows that infectivity of preserved *C. baileyi* oocyst was affected by temperature and storage time, and oocysts stored for 18 months under this condition were found to produce patent infections in young chickens.

Yang et al. (2000) reported that a single viable oocyst can induce patent *C. parvum* infections in immunosuppressed C57BL/6N adult mice, but it is unclear why oocysts stored at 4°C for 20 months did not infect chickens. Although the number of live oocysts after 20 months of storage was significantly reduced, the number of viable oocysts was still high enough to infect chickens. Belosevic et al. (1997) reported that nucleic acid viability assay produces results similar to animal infection experiments. Indeed, compared to other in vitro viability assays, nucleic acid dye staining is a rapid and convenient method for determining protozoan viability. Several methods have been used to examine the viabilities of parasites (Belosevic et al., 1997), however, animal infectivity

assays provides the best direct evidence about the ability of a parasite to infect a host.

Observations made in the present study concerning the infectiveness of *C. baileyi* after storage are in agreement with those made by Yang et al. (1996) about of *C. parvum*. *C. baileyi* oocysts in 2.5% potassium dichromate at 4°C were found to remain infectious to 2-day old broiler chickens after storage for 18 months.

REFERENCES

- Arrowood MJ, Sterling CR (1987) Isolation of *Cryptosporidium* oocysts and sporozoites using discontinuous sucrose and isopycnic Percoll gradients. *J Parasitol* **73**: 314-319.
- Belosevic M, Guy RA, Taghi-Kilani R, et al. (1997) Nucleic acid stains as indicators of *Cryptosporidium parvum* oocyst viability. *Int J Parasitol* **27**: 787-798.
- Fayer R, Speer, CA, Dubey JP (1990) General biology of *Cryptosporidium*. In Dubey, J.P., Speer, C.A. and Fayer, R. (Eds.), *Cryptosporidiosis of Man and Animals*, pp 1-30. CRC Press, Boca Raton, FL.
- Kim HC, Healey MC (2001) Infectivity of *Cryptosporidium parvum* oocysts following cryopreservation. *J Parasitol* **87**: 1191-1194.
- Lorenzo-Lorenzo MJ, Ares-Mazas ME, Villacorta-Martinez de Maturana I, Duran-Oreiro D. (1993) Effect of ultraviolet disinfection of drinking water on the viability of *Cryptosporidium parvum* oocysts. *J Parasitol* **79**: 67-70.
- Mosier DA, Oberst RD (2000) Cryptosporidiosis. A global challenge. *Ann N Y Acad Sci* **916**: 102-111.
- Rhee JK, Kim HC, Park BK (1997) Effects of *Cryptosporidium baileyi* infection on the bursa of Fabricius in chickens. *Korean J Parasitol* **35**: 181-187.
- Rhee JK, Park BK (1996) Survival of *Cryptosporidium muris* (strain MCR) oocysts under cryopreservation. *Korean J Parasitol* **34**: 155-157.
- Rhee JK, Seu YS, Park BK (1991) Isolation and identification of *Cryptosporidium* from various animals in Korea. III. Identification of *Cryptosporidium baileyi* from Korean chicken. *Korean J Parasitol* **29**: 315-324.
- Robertson LJ, Campbell AT, Smith HV (1992) Survival of *Cryptosporidium parvum* oocysts under various environmental pressures. *Appl Environ Microbiol* **58**: 3494-3500.
- Sherwood D, Angus KW, Snodgrass DR, Tzipori S (1982) Experimental cryptosporidiosis in laboratory mice. *Infect Immun* **38**: 471-475.
- Sreter T, Hornok S, Varga I, Beksi L, Szell Z. (1997) Attempts to immunize chickens against *Cryptosporidium baileyi* with *C. parvum* oocyst and Paracox™ vaccine. *Folia Parasitol (Praha)* **44**: 77-80.
- Sreter T, Varga I (2000) Cryptosporidiosis in birds. A review. *Vet Parasitol* **87**: 261-279.
- Yang S, Healey MC, Du C (1996) Infectivity of preserved *Cryptosporidium parvum* oocysts for immunosuppressed adult mice. *FEMS Immunol Med Microbiol* **13**: 141-145.
- Yang S, Benson SK, Du C, Healey MC (2000) Infection of immunosuppressed C57BL/6N adult mice with a single oocyst of a *Cryptosporidium parvum*. *J Parasitol* **86**: 884-887.